Contents lists available at ScienceDirect



International Journal of Surgery Case Reports

journal homepage: www.elsevier.com/locate/ijscr



Case report Adrenal Leiomyoma: A case report

Sujan Sharma^a, Sujan Timilsina^{a,*}, Surya Prakash Joshi^a, Anil Bist^a, Suraj Shrestha^a, Sansar Babu Tiwari^b

^a Maharajgunj Medical Campus, Institute of Medicine, Kathmandu, Nepal

^b Department of Pathology, Tribhuvan University Teaching Hospital, Institute of Medicine, Kathmandu, Nepal

ARTICLE INFO	A B S T R A C T		
<i>Keywords:</i> Adrenal gland Leiomyoma Mesenchymal Retroperitoneum	Introduction and importance: Adrenal Leiomyomas are infrequent tumors with only a few cases reported to date. They are difficult to differentiate from malignant adrenal tumors due to non-specific findings on clinical ex- amination and imaging studies. <i>Case presentation</i> : We discuss the case of a 49-year old male who had been experiencing generalized abdominal pain for 14 months and was found to have a mass on ultrasonography. Further evaluation with Contrast- enhanced Computerized Tomography (CECT) revealed an uneven soft tissue density mass in the retroperito- neal region of the left side. The histopathological examination of the excised mass was suggestive of a mesen- chymal tumor, which was further confirmed as leiomyoma by immunohistochemistry. <i>Clinical discussion</i> : Adrenal Leiomyomas are rare smooth muscle tumors that present with heterogeneously enhancing mass on radiologic imaging. On histopathological examination, spindle cells arranged in lobules and fascicles can be appreciated. Positive staining for desmin and smooth muscle actin in immunohistochemistry confirms the diagnosis.		
	<i>Conclusion</i> : Identification of the type of tumor in any adrenal mass is challenging pertaining to the non-specific findings on imaging studies. So, prompt surgical resection is the mainstay of the treatment.		

1. Introduction

Leiomyomas are benign mesenchymal tumors originating from smooth muscles. Adrenal Leiomyomas are uncommon tumors with a median age of involvement at 34.5 years and a female preponderance. Immunodeficient states, such as HIV-AIDS, are one of the most common risk factors for this tumor [1]. These tumors are difficult to distinguish from malignant adrenal tumors due to non-specific findings on clinical examination and imaging studies. These tumors are usually identified as incidentalomas during ultrasonography (USG) and computerized tomography (CT) scans of the abdomen and pelvis [2]. A definitive diagnosis of such incidentalomas is made by histopathological examination and immunohistochemical studies of the specimen [3].

Here, we present a case of an incidental finding of left adrenal leiomyoma in a 49-year male who presented with abdominal pain and nonspecific symptoms like loss of appetite, and weight loss. This work has been reported in line with the SCARE criteria [4].

2. Case presentation

A 49-year male presented in the outpatient department with the complaint of insidious onset generalized abdominal pain for fourteen months. The pain was continuous, unrelieved by analgesics, and was associated with few episodes of nausea and vomiting. He had a loss of appetite and had lost 12 kg of body weight over the past 14 months. He denied having burning micturition during this period. He is on medication for Hypertension and Type-2 Diabetes Mellitus for 8 years. He is a non-smoker and doesn't consume alcohol or any recreational drugs. Moreover, there was no similar illness in his parents and siblings.

On examination, he was afebrile and his vitals were stable along with normal blood pressure of 138/84 mmHg. The abdomen was soft and non-tender, with no renal angle pain or any palpable mass. Examination of other systems was grossly intact. Table 1 shows the results of laboratory tests of blood parameters. And a urine routine examination showed 10–14 RBCs (Red Blood Cells) per high power field.

He underwent USG of the abdomen and pelvis to determine the cause of his abdominal pain, which revealed a heterogeneous mass with

https://doi.org/10.1016/j.ijscr.2021.106249

Received 19 June 2021; Received in revised form 24 July 2021; Accepted 26 July 2021 Available online 29 July 2021

^{*} Corresponding author at: Maharajgunj Medical Campus, Institute of Medicine, P.O. Box: 1524, Kathmandu, Nepal. *E-mail addresses:* sharmasujan@iom.edu.np (S. Sharma), sujan.s10@iom.edu.np (S. Timilsina), surya.joshi091@iom.edu.np (S.P. Joshi).

^{2210-2612/© 2021} The Authors. Published by Elsevier Ltd on behalf of IJS Publishing Group Ltd. This is an open access article under the CC BY-NC-ND license (http://creativecommons.org/licenses/by-nc-nd/4.0/).

Table 1

Laboratory values of blood investigations.

S.N.	Blood parameters	Obtained value	Reference range
1.	Hemoglobin(Hb)	11.5 g/dl	14–18 g/dl
2.	Total Leukocyte Count(TLC)	5900/µl	4000–1100/µl
3	Platelet count	204,000/µl	150,000–300,000∕ µl
4.	Urea	6.9 mmol/l	1.8–7.1 mMol/l
5.	Creatinine	188 µmol/l	60–130 µmol/l
6.	Sodium	135 mEq/l	135–145 mEq/l
7.	Potassium	4.1 mEq/l	3.5-5.2 mEq/l
8.	Prothrombin time(PT)	12.6 s	10–13 s
9.	International normalized ratio (INR)	0.93	0.9–1.15
10.	Random Blood Sugar(RBS)	5 mMol/l	3.8-7.8 mMol/l
11.	Alanine transferase(ALT)	14 U/l	5–45 U/l
12.	Aspartate Aminotransferase	13 U/l	5–40 U/1
	(AST)		
13.	Alkaline Phosphatase(ALP)	71 U/l	<306 U/l
14.	Total bilirubin(TB)	22 g/l	3–21 g/l
15.	Direct Bilirubin (DB)	6 g/l	0–5 g/l

suspected necrotic changes above the left kidney. For further characterization of mass, CECT of the abdomen and pelvis was done which showed an irregular soft tissue density mass in the retroperitoneal region of the left side measuring approximately 6 cm \times 4 cm infiltrating the posterior aspect of the body of the stomach, medial aspect of the adrenal gland, right crus of the diaphragm and splenic artery and renal vein. Also, the mass was abutting the pancreas and abdominal aorta with a loss of the fat plane. Post-contrast study shows heterogeneous enhancement with central poorly enhancing areas, likely necrotic changes (Fig. 1). With suspicion of pheochromocytoma, the patient's 24-hr urine examination was done which revealed Vanillylmandelic acid (VMA) level of 24.27 (normal range < 13.6 mg/24 h) and Metanephrine level of 83.04 (normal range = 73–808 µg/24 h).

Thus, with a preoperative diagnosis of left adrenal mass, laparoscopic left adrenalectomy along with resection of mass from the invading renal vein was planned. During the surgery, resection of the invading mass from the renal vein caused excessive bleeding rendering the patient hemodynamically unstable. The renal vein was irreparably damaged and bleeding was uncontrollable. Thus, the vascular supply to the left adrenal gland and left kidney was ligated and the adrenal and kidney were mobilized from the surrounding area and removed. The tumor was a large lobulated, well-defined mass encasing the left renal vein and surrounded by a desmoplastic reaction. Thus resected specimen was sent for histopathological examination (Fig. 2).

The gross specimen was sent for histopathological investigation as two specimens. The first specimen was a left kidney with perinephric fat

with an intact capsule measuring $11.5 \text{ cm} \times 9 \text{ cm} \times 5 \text{ cm}$. The cut section showed grey-brown renal parenchyma with well-maintained corticomedullary differentiation. The second specimen was a globular left adrenal gland measuring 8 cm \times 6 cm 3.5 cm with a rough and irregular surface which showed encapsulated grey-white solid homogeneous areas without hemorrhage and necrosis. Contrary to the presumptive post-operative diagnosis, histological examination of the adrenal specimen showed circumscribed mass composed of spindle cells arranged in fascicles and bundles with oval cigar-shaped nuclei, vesicular chromatin, and inconspicuous nucleoli. Occasional mitotic figures are also seen (Fig. 3). Microscopic examination of the renal specimen showed unremarkable kidney tissues with preserved architecture. The renal vein stump resection margin was free of tumor. Confirmation of the adrenal leiomyoma is done with immunohistochemistry which showed moderately strong cytoplasmic desmin and SMA (Smooth Muscle Actin) positivity whereas S-100 is negative in the tumor cells (Fig. 4).

The postoperative period was uneventful and the patient recovered well. His vitals were stable at the time of discharge. All appropriate laboratory parameters had normalized before discharge. The patient is on regular follow-up, doing well, and is satisfied with the treatment.

3. Clinical discussion

Leiomyoma is a benign tumor that usually arises in organs where smooth muscle cells are abundant [5]. The uterus and gastrointestinal tract have been the most reported sites [6–8]. Adrenal leiomyoma is a rare solid tumor that develops from the smooth muscle of the adrenal vein and its tributaries [6,9]. Due to the increased precision of imaging modalities (USG and CT scans) the detection of adrenal masses has risen [8].

Adrenal masses usually present as flank pain, with or without radiation, palpable flank mass, and hematuria [2]. Our patients presented with generalized abdominal pain for 14 months which was continuous and was not relieved by analgesics.

Pheochromocytoma, Cortical Carcinoma, Adrenal leiomyoma present with heterogeneously enhancing masses on different imaging modalities but cannot be differentiated solely based on imaging [10,11]. Generally, Adrenal leiomyoma does not exhibit metabolic activity [5]. In our case, there was an increase in the level of VMA i.e. 24.37 mg with a normal value of metanephrine on a 24-hr urine examination so keeping pheochromocytoma as a differential, the biopsy was sent for histopathological and immunohistochemical studies to confirm the nature of the tumor.

On gross pathologic examination, adrenal leiomyoma presents as a firm, well-circumscribed tan mass with central hyalinization and the histology reveals spindle cells with a bland appearance against a background of hyalinization and fibrosis [6]. Similarly in our case, the cut

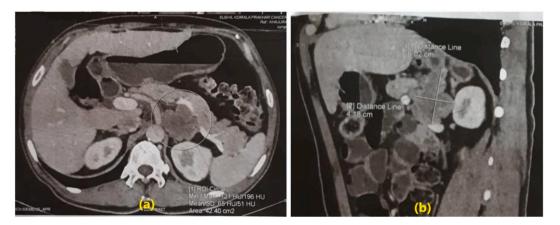

Fig. 1. (a): Transverse section CECT of abdomen & pelvis showing an adrenal mass in the left retroperitoneum. (b): Sagittal section CECT of abdomen & pelvis showing left-sided adrenal mass.

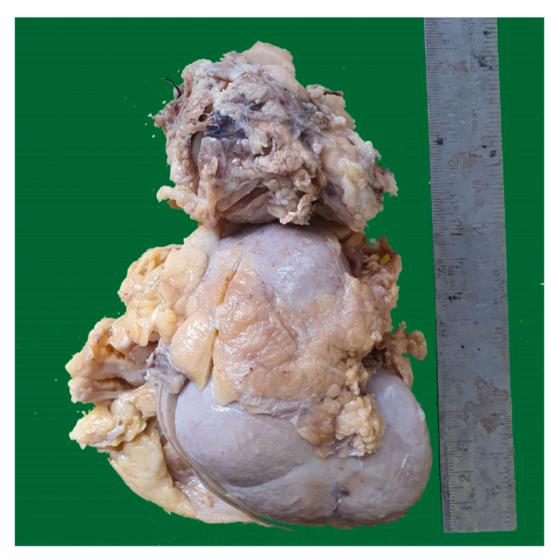

Fig. 2. Gross specimen of the left kidney and adrenal gland showing enlarged adrenal gland.

section showed encapsulated grey-white solid homogeneous firm areas with whorling patterns. Histopathological examination showed a wellcircumscribed mass composed of spindle cells arranged in fascicles and bundles with oval to cigar-shaped nuclei, vesicular chromatin, and inconspicuous nucleoli which were suggestive of mesenchymal tumor of the adrenal gland.

Immunohistochemically, leiomyoma has positive desmin and SMA with negative S-100 which plays a vital role in confirmation [12]. Our case also had similar findings on immunohistochemistry which helped to make a final diagnosis of Adrenal leiomyoma.

Complete surgical excision is the gold standard for the treatment of adrenal leiomyoma [5,13]. Indications for surgical resection of adrenal masses include patients presenting with symptoms of biochemically functioning tumors and/or masses greater than 6 cm in diameter and mass less than 4 cm and/or non-functioning masses require follow-up postoperatively [2]. The surgical resection can be carried out through laparoscopic, hand-assisted laparoscopic, and open transabdominal techniques [12–14]. In our case, the removal of invasive tumor mass in the renal vein caused irreparable damage to its leading to uncontrollable bleeding and hemodynamic instability. So, laparoscopic left adrenalectomy with left nephrectomy was done. The tumor was resected with a negative tumor margin so the prognosis is good.

4. Conclusion

Adrenal leiomyomas are extremely rare tumors that are discovered as incidental findings. Imaging studies are non-specific and identification of the type of tumor is often challenging. So, prompt surgical resection of the mass along with the histopathological examination and immunohistochemical studies should be done as a part of both therapeutic and diagnostic purposes.

Ethical approval

Not required.

Funding

None

CRediT authorship contribution statement

Sansar Babu Tiwari (SBT), Surya Prakash Joshi (SPJ), Suraj Shrestha (SS)= Study concept, Data collection, and surgical therapy for the patient

Sujan Sharma (SS), Sujan Timilsina (ST), Surya Prakash Joshi (SPJ), Anil Bist(AB) = Writing- original draft preparation

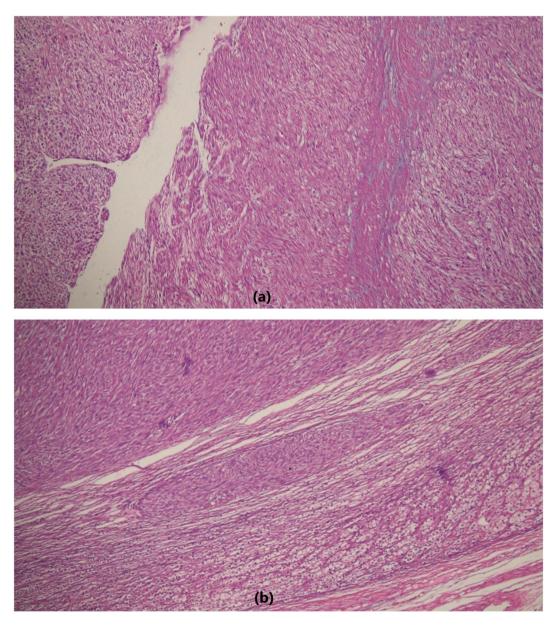

Fig. 3. Fascicles and bundles of tumor cells showing cigar-shaped nuclei H&E X40 (a), well-circumscribed tumor cells with native adrenal cortical cells H&E X100 (b).

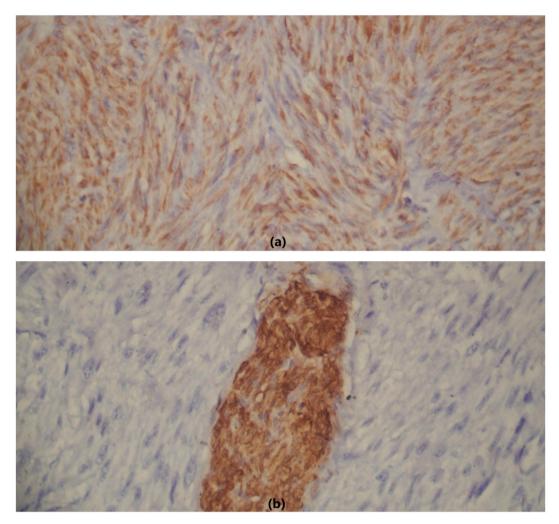

Fig. 4. These tumor cells show moderate-intensity cytoplasmic positivity for SMA (a) and S-100 negativity [Note the S100 positive nerve bundle which acts as an internal control] (b).

Sujan Timilsina (ST), Sujan Sharma (SS), Suraj Shrestha
(SS) = Editing and writing

Sansar Babu Tiwari (SBT)= Senior author and manuscript reviewer All the authors read and approved the final manuscript.

Guarantor

Sujan Sharma accepts full responsibility for the work and/or the conduct of the study, has access to the data, and controls the decision to publish.

Registration of research studies

Not applicable

Consent for publication

Written informed consent was obtained from the patient for publication of this case report and accompanying images. A copy of the written consent is available for review by the Editor-in-Chief of this journal on request.

Provenance and peer review

Not commissioned, externally peer-reviewed.

Declaration of competing interest

None

Acknowledgment

None.

References

- [1] M. Sakellariou, D. Dellaportas, M. Peppa, D. Schizas, E. Pikoulis, K. Nastos, Review of the literature on leiomyoma and leiomyosarcoma of the adrenal gland: a systematic analysis of case reports, In Vivo 34 (5) (2020) 2233–2248, https://doi. org/10.21873/invivo.12034.
- [2] S.V. Pramod, S. Siregar, F. Safriadi, B.S. Hernowo, G.I. Firdaus, The largest adrenal leiomyoma: a case report and literature review, Urol Case Rep. 29 (2020), 101106, https://doi.org/10.1016/j.eucr.2019.101106.
- [3] M. Corti, L. De Carolis, A. Campitelli, G.A. Haab, L.O. Veliz, Adrenal leiomyoma: a rare tumor presented as an incidentaloma in a patient with AIDS, Available from: Mathews J. HIV/AIDS (2) (2016) 1-4 https://www.mathewsopenaccess.com/scho larly-articles/adrenal-leiomyoma-a-rare-tumor-presented-as-an-incidentaloma-i n-a-patient-with-aids.pdf.
- [4] SCARE Group, R.A. Agha, T. Franchi, C. Sohrabi, G. Mathew, A. Kerwan, The SCARE 2020 guideline: updating consensus Surgical CAse REport (SCARE) guidelines, Int. J. Surg. 84 (2020) 226–230, https://doi.org/10.1016/j. ijsu.2020.10.034.
- [5] S.V. Parelkar, N.P. Sampat, B.V. Sanghvi, et al., Case report of bilateral adrenal leiomyoma with review of literature, Pediatr. Surg. Int. 29 (6) (2013) 655–658, https://doi.org/10.1007/s00383-013-3264-1.
- [6] J. Lin, M.J. Wasco, M. Korobkin, G. Doherty, T.J. Giordano, Leiomyoma of the adrenal gland presenting as a non-functioning adrenal incidentaloma: case report

S. Sharma et al.

and review of the literature, Endocr. Pathol. 18 (4) (2007) 239–243, https://doi.org/10.1007/s12022-008-9013-7.

- [7] S. Nishida, A. Tanimura, S. Takasaki, et al., Surgically resected adrenal leiomyoma: report of a case, Surg. Today 25 (5) (1995) 455–457, https://doi.org/10.1007/ BF00311827.
- [8] M. Alteer, B.H. Ascott-Evans, M. Conradie, Leiomyoma: a rare cause of adrenal incidentaloma, J. Endocrinol. Metab. Diabetes S. Afr. 18 (1) (2013) 71–74, https:// doi.org/10.1080/22201009.2013.10872308.
- [9] Armed forces Institute of Pathology (U.S.), E.E. Lack, Universities associated for research and education in pathology, in: Tumors of the Adrenal Gland and Extraadrenal Paraganglia, Amer Registry of Pathology, 1997, 468p.
- [10] D. Meher, D. Dutta, R. Giri, M. Kar, Adrenal leiomyoma mimicking adrenal malignancy: diagnostic challenges and review of literature, J. Endocrinol. Metab. 5 (5) (2015) 304–308, https://doi.org/10.14740/jem318w.
- [11] D. Albano, F. Agnello, F. Midiri, et al., Imaging features of adrenal masses, Insights Imaging 10 (1) (2019) 1, https://doi.org/10.1186/s13244-019-0688-8.
- [12] K.E. Gibbs, A. White, R. Kaleya, Laparoscopic management of an adrenal leiomyoma in an AIDS patient. A case report and review of the literature, JSLS 9 (3) (2005) 345–348. https://www.ncbi.nlm.nih.gov/pubmed/16121885.
- [13] A.C.-M. Khor, N. Rajaratnam, Bilateral adrenal leiomyoma: a rare tumor with unusual presentation, J. Endocrinol. Metab. 10 (3–4) (2020) 106–109, https://doi. org/10.14740/jem655.
- [14] T.-H. Chang, Y.-C. Lee, C.-C. Liu, C.-H. Huang, W.-J. Wu, Adrenal leiomyoma treated by hand-assisted laparoscopic adrenalectomy: a case report, Kaohsiung J. Med. Sci. 22 (11) (2006) 575–579, https://doi.org/10.1016/S1607-551X(09) 70355-9.