OPEN

Injury of the Arcuate Fasciculus in the Dominant Hemisphere in Patients With Mild Traumatic Brain Injury

A Retrospective Cross-Sectional Study

Sung Ho Jang, MD, Ah Young Lee, MD, and So Min Shin, MD

Abstract: Little is known about injury of the arcuate fasciculus (AF) in patients with mild traumatic brain injury (TBI). We investigated injury of the AF in the dominant hemisphere in patients with mild TBI, using diffusion tensor tractography (DTT).

We recruited 25 patients with injury of the left AF among 64 righthanded consecutive patients with mild TBI and 20 normal control subjects. DTTs of the left AF were reconstructed, and fractional anisotropy (FA), apparent diffusion coefficient (ADC), and fiber number of the AF were measured.

Among 64 consecutive patients, 25 (39%) patients showed injury of the left AF. The patient group showed lower FA value and fiber number with higher ADC value than the control group (P < 0.05). On K-WAB evaluation, aphasia quotient and language quotient were 95.9 ± 4.1 (range 85-100) and 95.0 ± 5.4 (range 80-100), respectively. However, 23 (92.0%) of 25 patients complained of language-related symptoms after TBI; paraphasia in 12 (48.0%) patients, deficits of comprehension in 4 (16.0%) patients, deficits of speech production in 1 (4.0%) patient, and >2 language symptoms in 6 (24.0%) patients.

We found that a significant number (39%) of patients with mild TBI had injury of the AF in the dominant hemisphere and these patients had mild language deficit. These results suggest that DTT could provide useful information in detecting injury of the AF and evaluation of the AF using DTT would be necessary even in the case of a patient with mild TBI who complains of mild language deficit.

(Medicine 95(9):e3007)

Abbreviations: ADC = apparent diffusion coefficient, AF = arcuate fasciculus, AQ = aphasia quotient, DTT = diffusion tensor tractography, FA = fractional anisotropy, GCS = Glasgow

Editor: Kai Wu.

- From the Department of Physical Medicine and Rehabilitation, College of Medicine, Yeungnam University, Daemyungdong, Namku, Taegu, Republic of Korea.
- Correspondence: Department of Physical Medicine and Rehabilitation, College of Medicine, Yeungnam University, Daemyungdong, Namku, Taegu, Republic of Korea (e-mail: nocturne27@naver.com).
- Author contributions: SHJ—study concept and design, manuscript development and writing; AYL—acquisition and analysis of data; SMS study concept and design, acquisition and analysis of data, manuscript authorization.

Disclosures: The authors report no disclosures relevant to the manuscript Funding: this work was supported by the National Research Foundation

(NRF) of Korea Grant funded by the Korean Government (MSIP) (2015R1A2A2A01004073).

The authors have no conflicts of interest to disclose.

Copyright © 2016 Wolters Kluwer Health, Inc. All rights reserved. This is an open access article distributed under the Creative Commons Attribution-NonCommercial-NoDerivatives License 4.0, where it is permissible to download, share and reproduce the work in any medium, provided it is properly cited. The work cannot be changed in any way or

used commercially. ISSN: 0025-7974

DOI: 10.1097/MD.000000000003007

coma scale, K-WAB = Korean version of the Western Aphasia Battery, LOC = loss of consciousness, LQ = language quotient, MMSE = mini-mental status examination, PTA = posttraumatic amnesia, ROI = region of interest, TBI = traumatic brain injury.

INTRODUCTION

Traumatic brain injury (TBI) is a major cause of neurological disability in adults worldwide.¹ TBI is classified as mild, moderate, and severe according to the severity, and mild TBI has been reported in 75% to 85% of cases of TBI.^{2–5} Patients with mild TBI frequently experience various neurological symptoms derived from neural injury.^{6–9} Previous studies have reported that 80% to 100% of patients with TBI had some forms of language deficit.^{10,11} However, little is known about the incidence and the pathogenetic mechanisms of language deficits in mild TBI.¹² In addition, patients with mild TBI rarely show significant abnormality on standardized language assessment tools.¹³ As a result, language deficits in patients with mild TBI have been overlooked so far.

The arcuate fasciculus (AF) is an important neural tract for language with the inferior fronto-occipital fasciculus.^{14–16,20} Various language deficits including conduction aphasia can be caused by injury of the AF.^{17,20} Therefore, precise estimation of the state of the AF in patients with language deficits following mild TBI is clinically important because it would be useful for clinicians in setting precise rehabilitative strategy and predicting prognosis of language deficits.^{17,18,20}

Recent development of diffusion tensor tractography (DTT), which is derived from diffusion tensor imaging (DTI), has enabled 3-dimensional reconstruction of the architecture and integrity of the neural tracts at the subcortical level.¹⁹ Injury of the neural tracts in patients with mild TBI, which is not detected on conventional MRI, has been demonstrated in many studies using DTT.^{6,8,9,20} However, so far, little is known about injury of the AF.¹²

In the present study, we attempted to investigate injury of the AF in the dominant hemisphere in patients with mild TBI using DTT.

METHOD

Subjects

Twenty-five right-handed patients with mild TBI (9 men, 16 women; mean age 43.4 ± 14.8 , range 19-64) and 20 age- and sex-matched right-handed healthy control subjects (10 men, 10 women; mean age 40.25 ± 13.6 , range 21-63) were recruited for the study. Patients were recruited among 64 right-handed consecutive patients with mild TBI who were admitted to the rehabilitation department of a university hospital, according to the following inclusion criteria: (1) loss of consciousness (LOC) for <30 min, post-traumatic amnesia (PTA) for \leq 24 hours, and initial Glasgow Coma Scale score of 13 to 15,^{2,4} (2) no brain

Received: July 14, 2015; revised: January 29, 2016; accepted: February 11, 2016.

lesion on conventional magnetic resonance imaging, (3) the time of head trauma: >18 years old, (4) left AF injury which was defined in terms of DTT parameters (the fiber number or FA value of the left AF deviated >2 SDs from the value of the control group) or DTT configuration (the integrity of the left AF was discontinued or the left AF was not reconstructed), (5) no symptoms related to injury of the corticobulbar tract, dysarthria, (6) no cognitive impairment to rule out the effect of cognition on the result of language evaluation as assessed by the Mini-Mental State Examination (MMSE ≥ 25),²¹ (7) no previous history of neurologic or psychiatric disease, and (8) no oromotor dysfunction or language disorder before the head trauma. The study was conducted retrospectively, and the Institutional Review Board of the Yeungnam University Hospital approved the study protocol.

Language Evaluation

The aphasia quotient (AQ) and language quotient (LQ) of K-WAB, the Korean version of the Western Aphasia Battery, were used for assessment of language deficit (range 0–100th percentile, severity criteria; mild: 80–99, mild to moderate: 60-79, moderate: 40-59, moderate to severe: 20-39, severe: $0-19^{22}$) at mean 5.57 ± 6.57 months after the trauma. Both the reliability and validity of the K-WAB are well established.²³ In addition, patients were also asked to describe any language symptoms which have been started since the onset of the trauma.

Diffusion Tensor Imaging and Tractography

DTI scanning was performed at an average of 5.49 ± 6.57 months after head trauma using a 6-channel head coil on a 1.5 T Philips GyroscanIntera (Philips Healthcare, Best, The Netherlands) with single-shot, spin echo-planar imaging. Sixty-seven contiguous sections were acquired for each of the 32 noncollinear diffusion-sensitizing gradients. Imaging parameters were as follows: acquisition matrix = 96×96 ; reconstructed to 192×192 ; field of view = $240 \text{ mm} \times 240 \text{ mm}$; TR = 10,726 ms; TE = 76 ms; parallel imaging reduction factor (SENSE factor) = 2; EPI factor = 59; b = 1000 s/mm^2 ; NEX = 1; slice gap = 0 mm and a slice thickness = 2.5 mm.

Eddy current-induced image distortions were removed using affine multiscale 2-dimensional registration at the Oxford Centre for FMRIB Software Library (FSL; www.fmrib.ox.ac.uk/fls).24 DTI studio software (CMRM, Johns Hopkins Medical Institute, Baltimore, MD) was used for evaluation of the left AF,²⁵ based on the fiber assignment continuous tracking (FACT) algorithm and the multiple-ROIs approach. Using the method of Nucifora et al and Vernooij et al,^{26,27} 2 ROIs were selected for tracking of the AF (i.e., the seed region of interest was located in the deep white matter of the posterior parietal area of the superior longitudinal fascicle and the target region of interest was located in the posterior temporal lobe) and fiber tracts passing through both ROIs were designated as the final tracts of interest. Termination criteria used for fiber tracking were FA < 0.2 and angle <60. The values of fiber number, fractional anisotropy (FA), and apparent diffusion coefficient (ADC) of the reconstructed left AF were measured. The patients were classified according to 3 groups based on the severity of the left AF injury. (1) The AF was not reconstructed. The nonreconstruction of the AF was confirmed by lowering the FA value to 0.1 and placing only 1 region of interest along the AF pathway. (2) The AF was discontinued between Broca's and Wernicke's area. (3) The integrity of the AF was preserved but severely narrowed (Figure 1).

Statistical Analysis

All statistical analyses were performed using the Statistical Package for the Social Sciences for Windows (SPSS, Version 17.0; Chicago). The Mann–Whitney test was used for comparison of differences in DTT parameters (fiber number, FA, and ADC) between the patient group and healthy group. The level of statistical significance was set at P < 0.05.

RESULTS

Among 64 consecutive patients with the same inclusion criteria, 25 (39%) patients with injury of the left AF were recruited. The demographic data of the patients are summarized in Table 1. The causes of TBI were as follows: motor vehicle accidents (21 patients), falls (2 patients), and hit by falling objects (2 patients).

The patient group showed a significantly lower FA value and fiber number compared with the control group (P < 0.05). By contrast, a significantly higher ADC value was observed in the patient group compared with the control group (P < 0.05) (Table 2). A summary of the AQ and LQ of K-WAB and language symptoms is shown in Table 3. On K-WAB evaluation, AQ and LQ were 95.9 ± 4.1 (range 85-100) and 95.0 ± 5.4 (range 80–100), respectively. Fourteen (56.0%) of 25 patients showed an abnormal score in terms of AQ and LQ of K-WAB (severity criteria-mild: 80-99, mild to moderate: 60-79, moderate: 40-59, moderate to severe: 20-39, severe: $0-19^{22}$) and all 14 patients corresponded to mild language impairment (80-99%ile) on K-WAB. According to DTT, among 25 patients, 10 patients showed discontinuation of the left AF, and 15 patients showed narrowing of the left AF. In the patients with the discontinued left AF, the mean AQ and LQ were 96.46 ± 4.75 and 96.16 ± 4.50 , respectively, and in the patients with the narrowed AF, the mean AQ and LQ were 96.09 ± 3.65 and 95.81 ± 5.98 , respectively.

Twenty-three (92.0%) of 25 patients complained of language-related symptoms after the trauma. The most common symptom was paraphasia in 12 (48.0%) patients. They confuse the words or replace 1 word with another real word or feel difficulty in word-finding. Four (16.0%) patients complained of deficits of comprehension when they communicate, and 1 (4.0%) patients felt difficulty in making sentences while speaking. Six (24.0%) patients complained of >2 language symptoms (paraphasia and deficits of comprehension: 4 [16.0%]; deficits of comprehension and repetition: 1 [4.0%]; paraphasia and deficits of speech production: 1 [4.0%]).

DISCUSSION

In this study, we investigated injury of the AF in the dominant hemisphere on DTT in patients with mild TBI. AF injury was defined in terms of DTT parameters (fiber number or FA value of the left AF deviated >2 SDs from the value of the control group) or DTT configuration (the integrity of the left AF was disrupted or the left AF was not reconstructed). The results were as follows: (1) among 64 consecutive patients with the same inclusion criteria, 25 (39%) patients showed injury of the left AF, (2) in the group analysis, the patient group showed lower FA value and fiber number with higher ADC value than the control group, and (3) 14 (56%) of 25 patients showed an

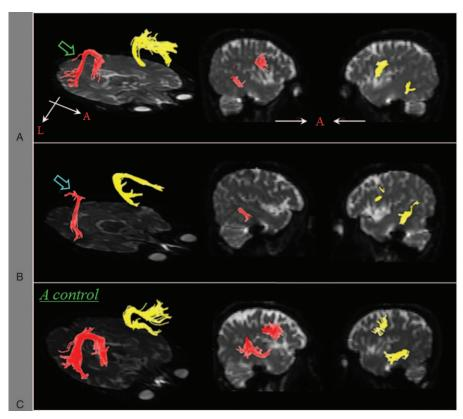

FIGURE 1. Diffusion tensor tractography for the arcuate fasciculus (right AF: yellow color, left AF: red color)—(A) a patient with decreased fiber number of the left AF (green arrow); (B) a patient with a discontinued left AF (blue arrow); (C) a normal subject. AF = arcuate fasciculus.

abnormal score on K-WAB and all 14 patients corresponded to the mild language impairment (80–99%ile) on K-WAB.

In the individual analysis, among 64 consecutive righthanded patients with mild TBI, injury of the left AF was

TABLE 1. Demographic Data of Patient and Control Group

	Patient Group	Control Group
Age (y)	43.4 (14.8)	40.3 (13.6)
Sex (n)		
Male:female	9:16	10: 10
Duration of LOC (min)	7.3 (9.7)	
Duration of PTA (min)	22.6 (51.6)	
GCS score	15.0 (0.0)	15.0 (0.0)
MMSE score	28.1 (1.7)	29.8 (0.5)
Vector (n [%])		
Car driver TA	8 [32.0]	
Passenger TA	7 [28.0]	
Pedestrian TA	3 [12.0]	
Bicycle rider TA	3 [12.0]	
Fall down	2 [8.0]	
Hit by falling object	2 [8.0]	

Values are presented as number or mean (±standard deviation).

GCS = Glasgow coma scale, LOC = loss of consciousness, min = minute, MMSE = mini mental state examination, N = number, PTA = post-traumatic amnesia, TA = traffic accident.

demonstrated on DTT in 25 (39%) patients. Results of the group analysis showed that the FA value and the fiber number were decreased and the ADC value was increased in the patient group compared with the control group. FA, ADC, and fiber number have been frequently used for evaluation of the state of a neural pathway in patients with brain injury.^{19,28,29} The FA value indicates the degree of directionality of water diffusion, therefore, indicates the white matter organization.^{19,28,29} The ADC value means the degree of water diffusion, which increases in some pathology such as vasogenic edema or axonal damage.^{19,28,29} By contrast, the fiber number indicates the existing number of voxels in a neural tract.³⁰ Therefore, the decreased FA value or fiber number with the increased ADC

TABLE2.Comparison	of [Diffusion	Tensor T	ractography
Parameters of Left Arcu	ate I	Fasciculus	Between	the Patient
and Control Group				

	Patient Group	Control Group	Р
Fractional anisotropy	0.45* (0.03)	0.48 (0.02)	0.004
Apparent diffusion coefficient	0.77* (0.04)	0.74 (0.02)	0.043
Fiber number	870.5* (350.9)	2270.1 (445.6)	0.001

Values are presented as mean (\pm standard deviation). *P < 0.05.

TABLE	3.	Scores	on	the	Korean	Version	of	the	Western
Aphasia	ı Ba	attery ar	nd L	angu	lage Syn	nptoms o	of Pa	atien	ts

Score of K-WAB	Patient Group		
Aphasia quotient	95.9 (4.1)		
Language quotient	95.0 (5.4)		
Clinical manifestations (n [%])			
Paraphasia	12 (48.0)		
Deficits of comprehension	4 (16.0)		
Deficits of speech production	1 (4.0)		
Deficits of repetition	0 (0.0)		
More than 2 of above	6 (24.0)		
Nonspecific	2 (8.0)		

Values are presented as number or mean (standard deviation).

 $K\text{-}WAB\!=\!Korean$ version of the Western Aphasia Battery, $N\!=\!number.$

value confirms injury of the AF. Consequently, it appears that the results of the group analysis on DTT parameters were consistent with the results of the individual analysis.

Only 14 (56.0%) of 25 patients who had injury of the left AF showed an abnormal score on K-WAB (cut off value: <99%ile).22 In addition, the language abnormality on K-WAB was mild: the mean AQ and LQ were 95.9%ile (range 0-100%ile) and 95.0%ile (range 0-100%ile), respectively. Especially, in particular, even the mean AQ of K-WAB results of the patients who showed discontinuation of the left AF were 96.46%ile. In comparison with previous studies of stroke patients, the mean values of AQ in the group of stroke patients with discontinued AF in the dominant hemisphere were $52.43 \pm 25.75\%$ ile³¹ and $41.60 \pm 24.50\%$ ile,³² respectively,. We can confirm that the language deficit in patients with injury of the left AF following mild TBI was much milder than stroke patients. On the other hand, these results suggest that more detailed language evaluation tools might be necessary for patients with mild TBI although K-WAB is a commonly used language evaluation tool.33

Since the introduction of DTI, many studies have reported on the usefulness of DTT for evaluation of the AF in patients with brain injury; however, most studies focused on stroke.^{12,18,31,32,34–38} Regarding TBI, to the best of our knowledge, only 2 studies have reported on injury of the AF.^{12,36} In 2009, Wesson reported on a patient with mild TBI who showed conduction aphasia due to narrowing of the left AF on DTT following a blast injury.¹² Recently, Liegeois et al³⁶ investigated language function and DTT parameters of the AF, uncinate fasciculus, and the corpus callosum in 32 patients with mild to moderate-severe TBI and found that long-term outcome regarding poor language following TBI could be predicted by changes in tractography-derived properties of the 3 language neural tracts described above. As a result, this is the first original study to investigate injury of the AF in patients with mild TBI. However, several limitations of this study should be considered. First, this study included a relatively small number of patients and did not include long-term follow up DTI data. Therefore, further long-term follow-up studies including a larger number of patients and DTI data to elucidate natural course and prognosis should be encouraged. Second, we recruited patients who had visited the rehabilitation department of a university hospital. Therefore, it is possible that among all patients with mild TBI, patients with severe clinical manifestations might be included in this study. Third, although DTI is a powerful anatomic imaging tool which can visualize the gross fiber architecture, because regions of fiber complexity and crossing can prevent full reflection of the underlying fiber architecture by DTT, it may underestimate or overestimate the fiber tracts.^{39,40} Finally, the fact that we did not analyze the other neural tracts which are involved in language function is another limitation in this study.

In conclusion, we investigated injury of the AF in the dominant hemisphere on DTT in patients with mild TBI and found that a significant number (39%) of patients with mild TBI had injury of the AF in the dominant hemisphere and these patients had mild language deficit. These results suggest that DTT could provide useful information in detecting injury of the AF, which could not be detected on conventional brain MRI in patients with mild TBI. Furthermore, evaluation of the AF using DTT would be necessary even in the case of a patient with mild TBI who complains of mild language deficit. Further studies on the other various neural tracts should be encouraged.

REFERENCES

- Maas Al SN, Bullock R. Moderate and severe traumatic brain injury in adults. *Lancet Neurol.* 2008;7:728–741.
- Alexander MP. Mild traumatic brain injury: pathophysiology, natural history, and clinical management. *Neurology*. 1995;45:1253–1260.
- Cassidy JD, Carroll LJ, Peloso PM, et al. Incidence, risk factors and prevention of mild traumatic brain injury: results of the WHO Collaborating Centre Task Force on Mild Traumatic Brain Injury. *J Rehab Med.* 2004:(43 suppl):28–60.
- De Kruijk JR, Twijnstra A, Leffers P. Diagnostic criteria and differential diagnosis of mild traumatic brain injury. *Brain Injury*. 2001;15:99–106.
- Styrke J, Stalnacke BM, Sojka P, et al. Traumatic brain injuries in a well-defined population: epidemiological aspects and severity. *J Neurotrauma*. 2007;24:1425–1436.
- Bazarian JJ, Zhong J, Blyth B, et al. Diffusion tensor imaging detects clinically important axonal damage after mild traumatic brain injury: a pilot study. *J Neurotrauma*. 2007;24:1447–1459.
- Kwon HG, Jang SH. Delayed gait disturbance due to injury of the corticoreticular pathway in a patient with mild traumatic brain injury. *Brain Injury*. 2014;28:511–514.
- Lipton ML, Gellella E, Lo C, et al. Multifocal white matter ultrastructural abnormalities in mild traumatic brain injury with cognitive disability: a voxel-wise analysis of diffusion tensor imaging. J Neurotrauma. 2008;25:1335–1342.
- Rutgers DR, Toulgoat F, Cazejust J, et al. White matter abnormalities in mild traumatic brain injury: a diffusion tensor imaging study. *Am J Neuroradiol.* 2008;29:514–519.
- Rabinowitz AR, Levin HS. Cognitive sequelae of traumatic brain injury. *Psychiatr Clin N Am.* 2014;37:1–11.
- 11. Sarno MT. The nature of verbal impairment after closed head injury. J Nerv Ment Dis. 1980;168:685–692.
- Wesson Ashford J, Yu Zhang AR, Wang Han, et al. Mild traumatic brain injury and conduction aphasia from a close proximity blast resulting in arcuate fasciculus damage diagnosed on DTI tractography. *Mil Med.* 2009;174:v–vi.
- 13. Bernstein DM. Recovery from mild head injury. *Brain Injury*. 1999;13:151–172.
- Dick AS, Tremblay P. Beyond the arcuate fasciculus: consensus and controversy in the connectional anatomy of language. *Brain*. 2012;135(pt 12):3529–3550.

- Geschwind N. The organization of language and the brain. Science. 1970;170:940–944.
- Makris N, Pandya DN. The extreme capsule in humans and rethinking of the language circuitry. *Brain Struct Funct*. 2009;213:343–358.
- Bernal B, Ardila A. The role of the arcuate fasciculus in conduction aphasia. *Brain.* 2009;132(pt 9):2309–2316.
- Kim SH, Lee DG, You H, et al. The clinical application of the arcuate fasciculus for stroke patients with aphasia: a diffusion tensor tractography study. *Neuro Rehab.* 2011;29:305–310.
- Mori S, Crain BJ, Chacko VP, et al. Three-dimensional tracking of axonal projections in the brain by magnetic resonance imaging. *Ann Neurol.* 1999;45:265–269.
- Jang SH. Diffusion tensor imaging studies on arcuate fasciculus in stroke patients: a review. Front Hum Neurosci. 2013;7:749.
- Folstein MF, Folstein SE, McHugh PR. Mini-mental state. A practical method for grading the cognitive state of patients for the clinician. J Psychiatr Res. 1975;12:189–198.
- Kim HH, Na DL. Revised Korean-version of Western Aphasia Battery (K-WAB). Seoul: Paradise Welfare Foundation; 2012.
- Shewan CM, Kertesz A. Reliability and validity characteristics of the Western Aphasia Battery (WAB). J Speech Hear Disord. 1980;45:308–324.
- Smith SM, Jenkinson M, Woolrich MW, et al. Advances in functional and structural MR image analysis and implementation as FSL. *Neuro Image*. 2004;23(suppl 1):S208–S219.
- Jiang H, van Zijl PC, Kim J, et al. DtiStudio: resource program for diffusion tensor computation and fiber bundle tracking. *Comput Methods Programs Biomed.* 2006;81:106–116.
- Nucifora PG, Verma R, Melhem ER, et al. Leftward asymmetry in relative fiber density of the arcuate fasciculus. *Neuroreport*. 2005;16:791–794.
- Vernooij MW, Smits M, Wielopolski PA, et al. Fiber density asymmetry of the arcuate fasciculus in relation to functional hemispheric language lateralization in both right- and left-handed healthy subjects: a combined fMRI and DTI study. *Neuro Image*. 2007;35:1064–1076.
- Assaf Y, Pasternak O. Diffusion tensor imaging (DTI)-based white matter mapping in brain research: a review. J Mol Neurosci. 2008;34:51–61.

- Neil JJ. Diffusion imaging concepts for clinicians. J Magn Reson Imaging. 2008;27:1–7.
- Pagani E, Agosta F, Rocca MA, et al. Voxel-based analysis derived from fractional anisotropy images of white matter volume changes with aging. *Neuro Image*. 2008;41:657–667.
- Kim SHJS. Prediction of aphasia outcome using diffusion tensor tractography for arcuate fasciculus in stroke. Am J Neuroradiol. 2013;34:785–790.
- Tak HJ, Jang SH. Relation between aphasia and arcuate fasciculus in chronic stroke patients. *BMC Neurol.* 2014;14:46.
- Shin YI, Yoon LJ, Kim JA, et al. KL. The survey outcome meausres in department of rehabilitation medicine in hospitals of Korea. *Brain Neurorehab.* 2013;6:17–25.
- Breier JI, Hasan KM, Zhang W, et al. Language dysfunction after stroke and damage to white matter tracts evaluated using diffusion tensor imaging. *Am J Neuroradiol.* 2008;29:483–487.
- Hosomi A, Nagakane Y, Yamada K, et al. Assessment of arcuate fasciculus with diffusion-tensor tractography may predict the prognosis of aphasia in patients with left middle cerebral artery infarcts. *Neuroradiology.* 2009;51:549–555.
- Liegeois FJ, Mahony K, Connelly A, et al. Pediatric traumatic brain injury: language outcomes and their relationship to the arcuate fasciculus. *Brain Lang.* 2013;127:388–398.
- Schlaug G, Marchina S, Norton A. Evidence for plasticity in whitematter tracts of patients with chronic Broca's aphasia undergoing intense intonation-based speech therapy. *Ann N Y Acad Sci.* 2009;1169:385–394.
- Zhang Y, Wang C, Zhao X, et al. Diffusion tensor imaging depicting damage to the arcuate fasciculus in patients with conduction aphasia: a study of the Wernicke–Geschwind model. *Neurol Res.* 2010;32:775–778.
- Lee SK, Kim DI, Kim J, et al. Diffusion-tensor MR imaging and fiber tractography: a new method of describing aberrant fiber connections in developmental CNS anomalies. *Radiographics*. 2005;25:53–65.
- Parker GJ, Alexander DC. Probabilistic anatomical connectivity derived from the microscopic persistent angular structure of cerebral tissue. *Philos Trans R Soc Lond B Biol Sci.* 2005;360:893– 902.