

Letter to the Editor



A Case of Late-Onset De Novo Huntington's Disease Diagnosed via ¹⁸F-FDG PET

Jae Young Joo ,¹ Sun Young Chae ,² Jae Seung Kim ,³ Hyung-Ji Kim ¹

¹Department of Neurology, Uijeongbu Eulji Medical Center, Eulji University School of Medicine, Uijeongbu, Korea

²Department of Nuclear Medicine, Uijeongbu Eulji Medical Center, Eulji University School of Medicine, Uijeongbu, Korea

³Department of Nuclear Medicine, Asan Medical Center, University of Ulsan College of Medicine, Seoul, Korea



Received: Aug 4, 2024

Revised: Sep 5, 2024

Accepted: Sep 24, 2024

Published online: Oct 14, 2024

Correspondence to

Hyung-Ji Kim

Department of Neurology, Uijeongbu Eulji Medical Center, Eulji University School of Medicine, 712 Dongil-ro, Uijeongbu 11759, Korea.

Email: garailsikzip@gmail.com

© 2024 Korean Dementia Association

This is an Open Access article distributed under the terms of the Creative Commons Attribution Non-Commercial License (<https://creativecommons.org/licenses/by-nc/4.0/>) which permits unrestricted non-commercial use, distribution, and reproduction in any medium, provided the original work is properly cited.

ORCID iDs

Jae Young Joo

<https://orcid.org/0000-0003-2485-6105>

Sun Young Chae

<https://orcid.org/0000-0002-8066-4821>

Jae Seung Kim

<https://orcid.org/0000-0003-1710-1185>

Hyung-Ji Kim

<https://orcid.org/0000-0002-9163-4927>

Funding

This research was supported by a grant (grant number: 2021R1A2C3009056) of National Research Foundation (NRF) funded by the Ministry of Science and ICT, Republic of Korea. It was also supported by a grant (grant number: HU22C0031) of the Korea Dementia Research Project through the Korea Dementia

Dear Editor,

Huntington's disease (HD) is a rare inherited neurodegenerative disease that is primarily characterized by chorea, cognitive decline, and psychiatric symptoms. Patients undergoing late-onset HD exhibit mild clinical symptoms.¹ Herein, we report a case of late-onset HD diagnosed using brain ¹⁸F-fluorodeoxyglucose positron emission tomography (FDG PET) imaging instead of other evaluations in a patient who complained of cognitive decline.

A 70-year-old female with progressive cognitive decline visited our memory clinic. She complained of difficulty in performing activities of daily living. The caregiver reported that the patient had impaired memory and difficulty in managing simple household chores. Additionally, the patient complained of experiencing involuntary movement of both hands during the last 4 to 5 years. There was no family history of dementia or movement disorders. The patient denied having any psychiatric symptoms. This denial was supported by the caregiver. The patient had a history of rheumatoid arthritis, asthma, and hypertension. The patient was administered propranolol for involuntary movement. We performed several tests as well as brain imaging to evaluate cognitive decline. In the Korean version of the Mini-Mental State Examination, the initial score was 24 and the Global Deterioration Scale score was 3. Although the Seoul Neuropsychological Screening Battery (SNSB) conducted to assess cognitive function in detail indicated a decline in frontal/executive function, verbal and visual memory functions were relatively preserved. She failed to perform alternating hand movements and the fist-edge-palm test. After one year, we performed a follow-up with the SNSB. Visuospatial function and frontal/executive functions were slightly aggravated compared to those of the previous year (**Supplementary Fig. 1**). Magnetic resonance imaging (MRI), which was performed to assess cognitive decline, revealed an acute-to-subacute infarction in the left inferior frontal sulcus (**Fig. 1A**). ¹⁸F-florbetaben amyloid PET performed for further cognitive evaluation confirmed negative amyloid deposition with a global standardized uptake value ratio of 0.949 by Neurophet SCALE PET (cut-off value for amyloid positivity, 1.27) (**Fig. 1B**). FDG PET revealed diffuse hypometabolism in the bilateral striata and mild hypometabolism in the bilateral medial prefrontal cortex (**Fig. 1C**).

The movement disorder clinic of our hospital confirmed that the patient's involuntary movements were more likely to be chorea than tremors. Based on cognitive decline, chorea, and FDG PET results, HD was suspected and genetic testing was performed. HD was

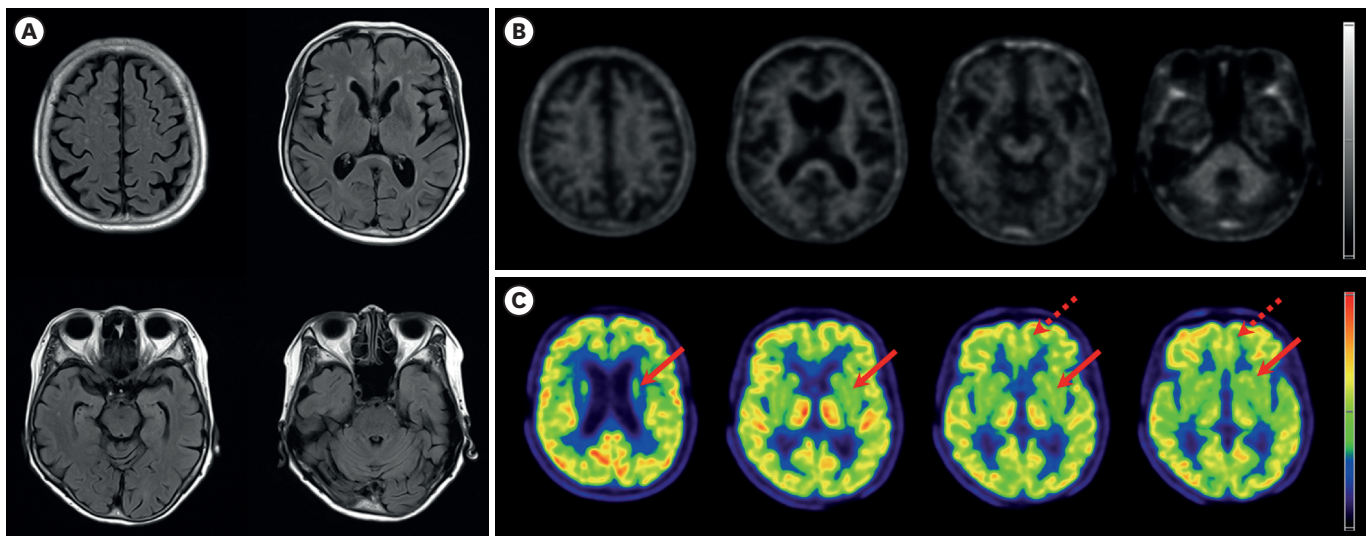

Fig. 1. Brain magnetic resonance imaging, amyloid, and FDG PET images. (A) Transaxial brain MR images revealing no significant caudate or putaminal atrophy. (B) Transaxial amyloid PET images showing negative amyloid deposition. (C) Transaxial FDG PET images revealing diffuse hypometabolism in the bilateral striatum (arrows) and mild hypometabolism in bilateral medial prefrontal cortices (dotted arrows). FDG PET: ¹⁸F-fluorodeoxyglucose positron emission tomography.

Research Center (KDRC) funded by the Ministry of Health & Welfare and Ministry of Science and ICT, Republic of Korea.

Conflict of Interest

The authors have no financial conflicts of interest.

Authors Contributions

Formal analysis: Chae SY; Project administration: Kim JS; Resources: Kim JS; Visualization: Chae SY; Writing - original draft: Joo JY; Writing - review & editing: Kim HJ.

confirmed by 40 cytosine-adenine-guanine (CAG) repeats in one allele and 17 repeats in the other allele.

Clinical manifestations of HD occur mainly in patients in their 30s and 40s. However, approximately 2%–30% of patients with such manifestations are over 60 years old.² A previous study aimed at assessing the prevalence of HD in Korea found that approximately 40% of patients diagnosed with HD were in their 60s or older.³ Late-onset HD (≥60 years) is characterized by mild motor symptoms, a lack of family history, and relatively low CAG repeats.¹ It may be difficult to suspect HD in patients with mild motor symptoms or cognitive decline. The first clinical symptoms in approximately 7% of patients with late-onset HD appear to be cognitive symptoms. Thus, accurate evaluation of cognitive decline is important.¹ Currently, there are no appropriate clinical scales to classify cognitive decline in HD characterized by executive dysfunction, which can occur in young adults. HD dementia, which differs from other types of dementia, is characterized by a decline in executive function. Previous studies have reported that cognitive decline in HD is associated with a decline in executive function.^{2,4} In this case, the patient showed a significant decrease in executive function, consistent with results of previous studies.^{2,4}

HD can be diagnosed via genetic testing. Neuroimaging might also be useful for diagnosing HD. Atrophy of the caudate head is typically the most important finding.² PET imaging is also helpful for diagnosing HD. In patients with HD, caudate and cortical metabolism are decreased.^{5,6} In our case, while the brain MRI did not show significant atrophy of the caudate or putamen, FDG-PET revealed significantly decreased metabolism in the bilateral striatum and mild hypometabolism in bilateral medial prefrontal cortices. Notably, hypometabolism in the bilateral medial prefrontal cortex was correlated with executive function. Moreover, cognitive decline was not associated with amyloid depositions.

In this study, we used the Neurophet SCALE PET for quantitative analysis of amyloid PET. Neurophet SCALE PET is a quantitative PET analysis tool that uses deep learning-based

MRI segmentation. Compared to previously used methods such as PETsurfer, this program demonstrates a relatively higher accuracy and provides an easier means to obtain quantitative values of PET.⁷ This study was approved by the Institutional Review Board of Uijeongbu Eulji Medical Center (#UEMC 2023-02-010).

In conclusion, since patients with late onset HD might not have severe clinical symptoms, it is necessary to accurately determine cognitive decline. FDG-PET maybe helpful in the diagnosis of HD.

SUPPLEMENTARY MATERIAL

Supplementary Fig. 1

In the SNSB, the initial test (A) indicated a decline in frontal/executive function, with verbal and visual memory functions relatively preserved. After one year (B), visuospatial functions and frontal/executive functions were slightly aggravated compared to those of the previous year.

REFERENCES

1. Oosterloo M, Bijlsma EK, van Kuijk SM, Minkels F, de Die-Smulders CE. Clinical and genetic characteristics of late-onset Huntington's disease. *Parkinsonism Relat Disord* 2019;61:101-105. [PUBMED](#) | [CROSSREF](#)
2. Stoker TB, Mason SL, Greenland JC, Holden ST, Santini H, Barker RA. Huntington's disease: diagnosis and management. *Pract Neurol* 2022;22:32-41. [PUBMED](#) | [CROSSREF](#)
3. Lee CY, Ro JS, Jung H, Kim M, Jeon B, Lee JY. Increased 10-year prevalence of Huntington's disease in South Korea: an analysis of medical expenditure through the national healthcare system. *J Clin Neurol* 2023;19:147-155. [PUBMED](#) | [CROSSREF](#)
4. Pfalzer AC, Watson KH, Ciriogio AE, Hale L, Diehl S, McDonell KE, et al. Impairments to executive function in emerging adults with Huntington disease. *J Neurol Neurosurg Psychiatry* 2023;94:130-135. [PUBMED](#) | [CROSSREF](#)
5. Pagano G, Niccolini F, Politis M. Current status of PET imaging in Huntington's disease. *Eur J Nucl Med Mol Imaging* 2016;43:1171-1182. [PUBMED](#) | [CROSSREF](#)
6. Michels S, Buchholz HG, Rosar F, Heinrich I, Hoffmann MA, Schweiger S, et al. 18F-FDG PET/CT: an unexpected case of Huntington's disease. *BMC Neurol* 2019;19:78. [PUBMED](#) | [CROSSREF](#)
7. Lee J, Ha S, Kim REY, Lee M, Kim D, Lim HK. Development of amyloid PET analysis pipeline using deep learning-based brain MRI segmentation-A comparative validation study. *Diagnostics (Basel)* 2022;12:623. [PUBMED](#) | [CROSSREF](#)