## **Clinical Image**

Multiple cranial nerve enhancement in a case of neuronal ceroid lipofuscinosis type 8

Hanin Alsini, MD, Reem Zakzouk, MD, Khaled Hundallah, MD, Brahim Tabarki, MD.

4 year-old boy, born of consanguineous parents, with a normal birth, and developmental history. He was referred to our clinic with history of ataxia, and exhibited no signs of seizures, visual impairment, or cognitive decline. Physical examination revealed an ataxic gait, and normal cranial nerves. Ophthalmological examination of both eyes revealed healthy optic discs. On the electroretinogram, the ABC wave was present of deformed shape and small amplitude, suggestive of left side visual pathway (retinal) abnormality. Electroencephalogram showed no epileptiform discharges. T2-weighted brain magnetic resonance imaging (MRI) revealed multiple areas of white-matter hyper-intensity, as well as thalamic hypo-intensity (Figure 1). Post-contrast axial T1 weighted imaging (Figure 2) showed smooth enhancement of the cranial nerves, and cauda equina. Whole-exome sequencing revealed a homozygous pathogenic variant in the *CLN8* gene (c.709G>A, p.(Gly237Arg).

The MRI appearance of abnormal cranial nerve enhancement in MRI can be seen in various diseases ranging from common infectious, demyelinating, neoplastic, and autoimmune diseases, to rare neurodegenerative diseases.1 Neuronal ceroid lipofuscinoses (NCL) are the most common neurodegenerative disorders of childhood that involve the accumulation of lysosomal storage material. Although imaging findings of CLN8 has not been extensively described, reports have shown similar features compared to other CLN subtypes with presence of T2/FLAIR hyperintensity in the periventricular and deep white matter, subinsular regions, and posterior limb of internal capsule; along with T2 hypointense thalami, cerebral and cerebellar atrophy. Cranial nerve enhancement in NCL however has not been described in literature to the best of our

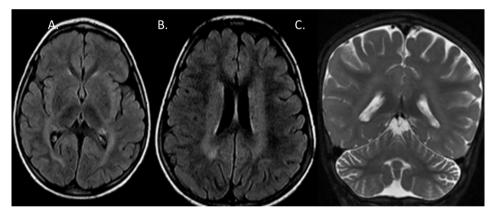

Figure 1 - Brain MRI. A) Axial FLAIR imaging shows hypointense thalami and hyperintense insular / sub-insular region and posterior limb of the internal capsule, B) hyper-intense periventricular and deep white matter. C) Coronal T2-weighted MR imaging shows mild cerebellar volume loss

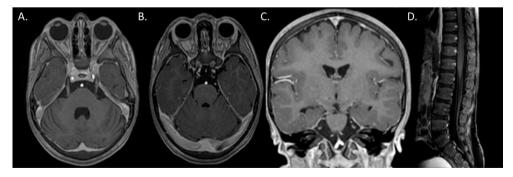

Figure 2 - Brain MRI. A, B) Axial T1-weighted MR with contrast shows striking enhancement of the trigeminal and abducens nerves bilaterally. C) Coronal T1 C+ MPRAGE MR reformat shows enhancement of facial and trigeminal nerves. D) Sagittal T1 C+ Fat suppressed MR of the lumbar spine shows nerve root enhancement

doi: 10.17712/nsj.2022.1.20210107



knowledge.<sup>2</sup> Cranial nerve enhancement in *CLN8* suggests secondary autoimmunity, and inflammatory response in the central nervous system, as described in the literature in a mouse model of NCL.<sup>3</sup> The reason for cranial nerve enhancement in our case in unclear, and may suggest an inflammatory process, as has been described in a mouse model of NCL.

Received 22nd August 2021. Accepted 1st December 2021.

From the Division of Paediatrics Neurology (Alsini, Hundallah, Tabarki), Department of Paediatrics; and the Division of Neuroradiology (Zakzouk), Department of Radiology, Prince Sultan Military Medical City, Riyadh, Kingdom of Saudi Arabia. Address correspondence and reprint request to: Dr. Hanin Alsini, Division of

Neurology, Department of Paediatrics, Prince Sultan Military Medical, Riyadh, Kingdom of Saudi Arabia. E-mail: haalsini@hotmail.com Orcid ID: https://orcid.org/0000-0003-1350-9669

## References

- Saremi F, Helmy M, Farzin S, Zee CS, Go JL. MRI of cranial nerve enhancement. Am J Roentgenol 2005; 185: 1487-1497.
- Biswas A, Krishnan P, Amirabadi A, Blaser S, Mercimek-Andrews S, Shroff M. Expanding the Neuroimaging Phenotype of Neuronal Ceroid Lipofuscinoses. *AJNR Am J Neuroradiol* 2020; 41: 1930-1936.
- 3. Xiong J, Kielian T. Microglia in juvenile neuronal ceroid lipofuscinosis are primed toward a pro-inflammatory phenotype. *J Neurochem* 2013; 127: 245-258.

## Authorship entitlement

Excerpts from the Uniform Requirements for Manuscripts Submitted to Biomedical Journals updated November 2003.

Available from www.icmje.org

The international Committee of Medical Journal Editors has recommended the following criteria for authorship; these criteria are still appropriate for those journals that distinguish authors from other contributors.

Authorship credit should be based on 1) substantial contributions to conception and design, or acquisition of data, or analysis and interpretation of data; 2) intellectual content; and 3) final approval of the version to be published. Authors should meet conditions 1, 2, and 3.

Acquisition of funding, collection of data, or general supervision of the research group, alone, does not justify authorship.

An author should be prepared to explain the order in which authors are listed.