Malignant paranasal sinus schwannoma

Sharlene Castanheira Pádua¹, Vítor Yamashiro Rocha Soares², André Luís de Queiroz³, Márcio Nakanishi⁴, Luiz Augusto Nascimento⁵

Keywords: epistaxis, nasal obstruction, paranasal sinus neoplasms.

INTRODUCTION

Malignant schwannomas are tumors that arise from the Schwann cells of the peripheral nerves¹. They represent 10% of all soft-tissue sarcomas, and are rare in the head and neck region. The extremities, trunk and thorax are the locations most commonly affected. When their origin is the paranasal sinuses, the trigeminal nerve is usually involved². The interest in these tumors is their rarity and nonspecific symptoms in the nasal cavity. This means that they remain unsuspected and are often diagnosed late²³.

CASE REPORT

A 57-year-old smoker and heavy drinker, who was a truck driver, came to the Otorhinolaryngology and Head and Neck Surgery Service of Brasília University Hospital presenting nasal obstruction, rhinorrhea and epistaxis of three years duration in the right nasal cavity (RNC), along with ipsilateral facial pain. Two months earlier, he noticed epiphora and exophthalmia in his right eye with unaffected visual acuity, but with hearing loss in his right ear. Physical examination showed a bent nose, with left axis deviation of the nasal septum, and a friable mass inside the RNC, showing hemorrhagic spots. Computed tomography (CT) on the paranasal sinus revealed a voluminous mass in the RNC, extending as far as the pterygopalatine fossa, measuring approximately 60 x 70 x 20 mm and eroding the medial wall of the maxillary sinus, the lamina papyracea, the anterior and posterior ethmoid cells and part of the wing of the sphenoid bone (Figure 1A-B).

Endoscopic resection of the mass was attempted and a friable brownish lesion with its epicenter probably in the posterior ethmoid was seen, along with infiltration of adjacent tissue. A biopsy was performed and the histopathological examination revealed a malignant neoplasia represented by atypical fusiform cells in a fascicular arrangement, with great alternation of cellularity and areas with intense collagen deposition, and with frequent mitotic figures and focal areas of necrosis. Immunohistochemical analysis showed positivity for the S-100 protein and type IV collagen (Figure 1C-D). The histological and immunohistochemical findings were compatible with malignant tumors of the peripheral nerve sheath.

The patient then underwent another procedure to check on the surgical margin status, using an open approach via lateral rhinotomy. The orbit was preserved. There wasn't tumor infiltration beyond the margin of resection. Postoperative radiotherapy was administered to reduce the risk of the disease recurrence. Up to the present moment (24 months after the operation), the patient has not presented any signs of tumor recurrence or distant metastases.

DISCUSSION

Malignant schwannomas are sarcomas that arise from Schwann cells of the peripheral nerves. They

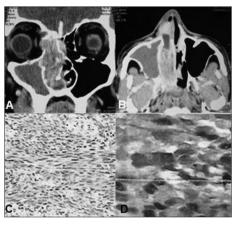

Figure 1. Contrast-enhanced axial (A) and coronal (B) computed tomography of the paranasal sinus, showing a voluminous mass in the right nasal cavity that extended as far as the pterygopalatine fossa, with erosion of the medial wall of the maxillary sinus, lamina papyracea and anterior and posterior ethmoid cells. Histopathological examination revealed a malignant neoplasm represented by atypical fusiform cells in fascicular arrangement, with great alternation of cellularity (HE, 40x) (C). Immunohistochemical analysis showed positivity for the S-100 protein (D).

represent approximately 10% of soft-tissue sarcomas, and are unusual in the head and neck region (8% of the cases)^{1,2}. The most common locations are the extremities, trunk, chest and retroperitoneum^{1,2}. Several studies have shown that malignant schwannomas in the nasal cavity, paranasal sinus and nasopharynx are rare^{3,4}. In the latter region, the ethmoid and maxillary sinuses are most often affected, the nasal fossa and sphenoid sinus come next and the frontal sinus is rarely affected⁵. There are few cases of benign schwannomas in national literature⁶, just Pinto et al.⁷ cited an unique case of ethmoid malignant schwannoma in a study about nasal and paranasal sinuses malignant tumors.

Malignant schwannomas of the paranasal sinuses usually originate in the trigeminal nerve, usually from the ophthalmic or maxillary division and their terminal branches². Individuals in their fourth and fifth decades are more often affected, and there is no preference for sex or race¹. They can occur alone, but are associated with von Recklinghausens disease in 30% of the cases, and usually evolve from malignant transformation of neurofibroma^{12,5,8}.

Microscopically, malignant tumors of the peripheral nerve sheath are characterized by layers of fusiform cells, with indistinct outlines and a moderate amount of cytoplasm. The nuclei are ovoid or fusiform with cellular and atypical pleomorphism. The mittoic activity level is variable and indicates the aggressiveness of the tumor^{1,3,8}. Immunohistochemical analysis is positive for the S-100 protein. The differential diagnosis is made

with fibrosarcoma, malignant fibrous histiocytoma, benign schwannoma, capillary hemangioma, hemangiopericytoma and other tumors^{2,3,8}.

B.IOR

The standard treatment consists of resection of the tumor with safety margins. Lymph node disease occurs infrequently. Distant metastases may involve the lungs. and are associated with intracranial invasion^{3,5}. The role of radiotherapy and chemotherapy remains controversial. However, some authors have indicated radiotherapy in cases in which the tumor cannot be completely resected². In the present, we indicated radiotherapy to reduce the risk of disease recurrence because it was performed piece meal endoscopic resection and histopathological study evidenced infiltration of adjacent tissue. The five-year survival rate is 65.7% among individuals presenting malignant schwannoma alone and falls by 30% when associated with type 1 neurofibromatosis. Other prognostic factors include the degree of cell pleomorphism, level of mitotic activity and size of the primary tumor^{23,8}. The present case did not present type 1 and presented an excellent result from surgery combined with radiation therapy. Currently, the patient does not present any signs of tumor recurrence or distant metastases.

FINAL COMMENTS

Malignant tumors of the peripheral nerves sheath are rare in the head and neck region. The definitive diagnosis is only given through histological and immunohistochemical evaluations, with positive findings of S-100 positive. The standard treatment consists of complete resection of the tumor, with safety margins.

REFERENCES

- Ghosh BC, Ghosh L, Huvos AG, Fortner JG. Malignant schwannoma. A clinicopathologic study. Cancer. 1973;31(1):184-90.
- Mannan AA, Singh MK, Bahadur S, Hatimota P, Sharma MC. Solitary malignant schwannoma of the nasal cavity and paranasal sinuses: report of two rare cases. Ear Nose Throat J. 2003;82(8):634-6.
- Perzin KH, Panyu H, Wechter S. Nonepithelial tumors of the nasal cavity, paranasal sinuses and nasopharynx. A clinicopathologic study. XII: Schwann cell tumors (neurilemoma, neurofibroma, malignant schwannoma). Cancer. 1982; 50(10):2193-202.
 Sercarz JA, Mark RJ, Tran L, Storper I, Calcaterra TC. Sarcomas of
- Sercarz JA, Mark RJ, Tran L, Storper I, Calcaterra TC. Sarcomas of the nasal cavity and paranasal sinuses. Ann Otol Rhinol Laryngol. 1994;103(9):699-704.
- Khademi B, Owji SM, Khosh KJ, Mohammadianpanah M, Gandomi B. Description of a neural sheath tumor of the trigeminal nerve: immunohistochemical and electron microscopy study. São Paulo Med J. 2006;124(6):333-5.
- Guimarães RES, Becker HMG, Silva CDLE, Crossara PFTB, Ferreira Jr CA, Saltes PGO, et al. Schwannoma nasal com extensão intracraniana. Relato de Caso. Rev Bras Otorrinolaringol. 2000;66(3):279-82.
- Pinto JA, Pinto HCF, Felippu A. Cirurgia combinada craniofacial para tumores malignos do nariz e seios paranasais Resultados. Rev Bras Otorrinolaringol. 1996; 62(2):112-20.
- Hamakawa H, Kayabara H, Sumida T, Tanioka H. Mandibular malignant schwannoma with multiple spinal metastases: a case report and a review of the literature. J Oral Maxillofac Surg. 1998;56(10):1191-6.

¹ Graduation (Otorhinolaryngologist, Brasília University).

² Graduation (Otorhinolaryngology Medical Resident, Brasília University).

³ Graduation (Assistant Professor, Department of Otorhinolaryngology and Head and Neck Surgery, Brasilia University).

⁴ PhD in Sciences, ENT Department, University of São Paulo (Adjunct Professor, Department of Otorhinolaryngology and Head and Neck Surgery, Brasília University). ⁵ PhD in Surgery, ENT Department, Federal University of São Paulo (Adjunct Professor, Department of Otorhinolaryngology and Head and Neck Surgery, Brasília University).

Brasília University Hospital Department of Otorhinolaryngology - Head and Neck Surgery.

Send correspondence to: Vítor Yamashiro Rocha Soares. SGAN, Via L2 Norte, Quadra 604/605, Asa Norte, HUB, Anexo III. CEP: 70840-050.

Tel: 55 (61) 8130-0972. Email: vyrsoares@yahoo.com.br

Paper submitted to the BJORL-SGP (Publishing Management System - Brazilian Journal of Otorhinolaryngology) on May 30, 2011;

and accepted on October 11, 2011. cod. 7974.