



The Progress in the Treatment of Hepatocellular Carcinoma With Portal Vein Tumor Thrombus

Fangzhou Luo^{1,2,3,4,5†}, Mengxia Li^{1,2,3,4,5†}, Jun Ding^{1,2,3,4,5} and Shusen Zheng^{1,3,4,5*}

¹ Division of Hepatobiliary and Pancreatic Surgery, Department of surgery, The First Affiliated Hospital, Zhejiang University School of Medicine, Hangzhou, China, ² School of Medicine, Zhejiang University, Hangzhou, China, ³ NHC Key Laboratory of Combined Multi-Organ Transplantation, Hangzhou, China, ⁴ Key Laboratory of the Diagnosis and Treatment of Organ Transplantation, Research Unit of Collaborative Diagnosis and Treatment For Hepatobiliary and Pancreatic Cancer, Chinese Academy of Medical Sciences, Hangzhou, China, ⁵ Key Laboratory of Organ Transplantation, Research Center for Diagnosis and Treatment of Hepatobiliary Diseases, Hangzhou, China

OPEN ACCESS

Edited by:

Rohini Mehta, BioReliance, United States

Reviewed by:

Qiao Ke, Mengchao Hepatobiliary Hospital, China Antonia Digklia, Centre Hospitalier Universitaire Vaudois (CHUV), Switzerland

*Correspondence:

Shusen Zheng shusenzheng@zju.edu.cn [†]These authors share first authorship

Specialty section:

This article was submitted to Gastrointestinal Cancers, a section of the journal Frontiers in Oncology

Received: 30 November 2020 Accepted: 08 September 2021 Published: 23 September 2021

Citation:

Luo F, Li M, Ding J and Zheng S (2021) The Progress in the Treatment of Hepatocellular Carcinoma With Portal Vein Tumor Thrombus. Front. Oncol. 11:635731. doi: 10.3389/fonc.2021.635731 Hepatocellular carcinoma (HCC) is one of most prevalent cancer and is a serious healthcare issue worldwide. Portal vein tumor thrombus (PVTT) is a frequent complication and remains as the blockage in the treatment of HCC with high recurrence rate and poor prognosis. There is still no global consensus or standard guideline on the management of HCC with PVTT. In western countries, Sorafenib and Lenvatinib are recommended as the first-line treatment options for HCC patients with PVTT where this condition is now regarded as BCLC Stage C regardless of PVTT types. However, there is growing evidence that supports the close relationship of the extent of PVTT to the prognosis of HCC. Besides the targeted therapy, more aggressive treatment modalities have been proposed and practiced in the clinic which may improve the prognosis of HCC patients with PVTT and prolong the patients' survival time, such as transarterial chemoembolization, radiotherapy, hepatic resection, liver transplantation, and various combination therapies. Herein, we aim to review and summarize the advances in the treatment of HCC with PVTT.

Keywords: hepatocellular carcinoma, portal vein tumor thrombus, transarterial chemoembolization, radiotherapy, liver transplantation, targeted therapy

INTRODUCTION

Liver cancer is the sixth most commonly diagnosed cancer and the fourth cause of cancer-related deaths worldwide (1). In the last decade, the incidence and mortality of liver cancer keep increasing rapidly (2–4). In 2008, an estimated number of 748,300 new liver cancer cases and 695,900 deaths occurred globally (2). According to global cancer statistics, nearly 841,000 new liver cancer cases and 782,000 deaths were estimated to occur in 2018 (4).

Hepatocellular carcinoma (HCC) is the major histological subtype, accounting for 75% - 85% of cases among the primary liver cancers, while intrahepatic cholangiocarcinoma and other rare types only account for 10% - 15% of cases (4). The symptoms of early HCC are often imperceptible, and about 70% - 80% of patients are already in the advanced stage at the time of diagnosis (5, 6). The overall outcome of HCC still remains unsatisfactory, especially when the HCC is accompanied by the invasion of intrahepatic vessels (the portal vein or hepatic vein branches). It is one of the most

1

common complications of advanced HCC and has been proven to be closely related with the poor prognosis (7).

Portal vein tumor thrombus (PVTT) is the most frequent form of macrovascular invasion that occurs in 44.0% - 62.2% of HCC patients (8), while the incidence of hepatic vein tumor thrombus (HVTT) (1.4% – 4.9%) (9) or the inferior vena cava/intra-right atrial tumor thrombus (3% - 4%) is rare (10). Llovet et al. (11) analyzed the natural history of HCC patients associated with PVTT and reported that the median survival time (MST) was only 2.7 months without treatment. Giannelli et al. (12) retrospectively analyzed 150 HCC patients and found that the occurrence of PVTT was the most important and reliable negative prognostic factor (P<0.01). Recently, Mahringer-Kunz et al. (13) carried out a retrospective cohort study of 1317 HCC patients. The results showed that 484 patients presented with PVTT and it counted for 36.8% of the cases. The MST of patients with PVTT was 7.2 months, which was significantly shorter than the patients without PVTT (35.7 months, P < 0.001). The study found that the degree of PVTT is not a determined factor, because even the minor PVTT could lead to a very poor prognosis of HCC patients. Taken together, PVTT is an independent risk factor and associated with a dismal prognosis in HCC patients.

At present, there is still no global consensus or standard guidelines on the management of HCC with PVTT. According to the Barcelona Clinic for Liver Cancer (BCLC) staging system and treatment guidelines which are widely used in Europe and America, HCC patients with PVTT are regarded as BCLC Stage C which strongly indicates an advanced stage of the disease (7, 14-17). These guidelines recommend Sorafenib as the standard first-line treatment option but the effect is modest (18). In recent years, Lenvatinib was also approved and recommended as the first-line therapy for HCC (7). In order to improve the prognosis of HCC patients with PVTT, the more aggressive treatment modalities have been proposed in the Asia-Pacific region (6, 19, 20). Besides the small molecular targeted therapy, transarterial chemoembolization (TACE), radiotherapy (RT), hepatic resection, and liver transplantation (LT) have been practiced in the clinical and recognized gradually. Herein, we aim to review and summarize the advances in the diagnosis and treatment of HCC with PVTT.

DIAGNOSIS AND CLASSIFICATION OF PVTT

On the basis of the diagnosis of HCC, we need to distinguish PVTT from Portal vein thrombus (PVT) which usually occurred in cirrhosis patients and is important for the selection of treatment and the prognosis of HCC. Pathological analysis remains the gold standard to diagnose PVTT so far, but the clinical diagnosis mainly relies on computed tomography (CT) scan and magnetic resonance imaging (MRI) (21, 22). Kim et al. (23) retrospectively analyzed the gadoxetic acid-enhanced MR imaging of 366 HCC patients, and found that the characteristic imaging features of PVTT group were the enhancement, vessel expansion, continuity of the tumor, increased T2 signal intensity, and diffusion restriction. Agarwal et al. (24) presented a case report and put forward that ¹⁸F-FDG PET/CT scan has good diagnostic performance in differentiating the malignant from benign thrombus. This view was subsequently validated by Wu et al. (25). Recently, by evaluating the radiographic features and clinical characteristics, Sherman et al. (26) found that the alphafetoprotein (AFP) >1000 ng/dL, venous expansion, thrombus enhancement, neovascularity, and adjacent to HCC were the characteristics of PVTT. They further proposed a noninvasive diagnostic criterion named the A-VENA criteria. The presence of 3 or more of these criteria could accurately differentiate PVTT from PVT (26).

The prognosis of HCC is not only related to the existence of PVTT, but also closely related to the extent of PVTT (27). Various classification systems for PVTT have been developed in different centers (28-32). Currently, there are two PVTT classification systems which are widely used in clinical practice (Table 1, Figure 1). The Japanese Vp classification (28, 33) is the first PVTT classification system which comprises five grades based on the extent of PVTT: 1) Vp0 for no PVTT; 2) Vp1 for tumor thrombus involving segmental PV; 3) Vp2 for tumor thrombus involving the second-order branches of PV; 4) Vp3 for tumor thrombus involving the first-order branches of PV; and 5) Vp4 for tumor thrombus involving the main trunk and/or contralateral branch of PV. In the Asia-Pacific, the more applicable classification system is the Chinese Cheng's classification (29, 30). It classifies PVTT macroscopically into four types based on the medical imaging results: 1) Type I, the tumor thrombus invades segmental PV or above. If the postoperative pathological result shows that the tumor thrombus is confined to microvascular, it is classified as Type I_0 ; 2) Type II, the tumor thrombus invades the right or/and left PV; 3) Type III, the tumor thrombus invades the main PV; and 4) Type IV, the tumor thrombus invades the superior mesenteric vein. Recently, Cao et al. (34) proposed a decision tree algorithm-

TABLE 1	Classifications	of PVTT.
---------	-----------------	----------

Extent of tumor thrombus	Japanese Vp classification	Chinese Cheng's classification
no PVTT	VpO	NA
microvascular	NA	Type I _o
segmental PV or above	Vp1	Type I
the second-order branches of PV	Vp2	Type I
the right or left PV	Vp3	Type II
the right and left PV	Vp4	Type II
the main trunk	Vp4	Type III
the superior mesenteric vein	Vp4	Type IV

PVTT, portal vein tumor thrombus; PV, portal vein; NA, not available.

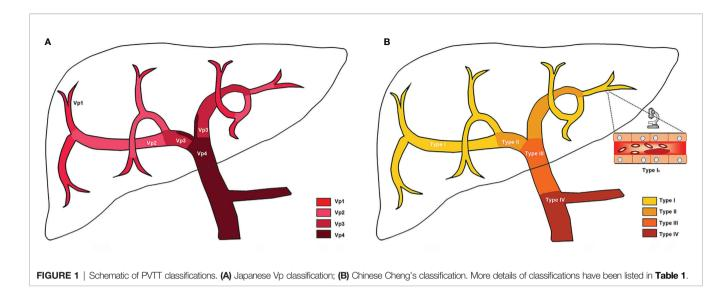

based classification system by comprehensively considering both the extent of PVTT and HVTT, and generated 13 vascular invasion sub-classes. The classification system enables to personalize the management of HCC patients with vascular invasion, but its performance needs further assessment in more clinical studies.

TREATMENT

Targeted Therapy

Considering the damage to liver function, limited survival benefits and patients' drug intolerance, the traditional cytotoxic chemotherapy is not routinely recommended to HCC patients with PVTT. Targeted therapy remains the main option of systemic therapy for the patients.

Sorafenib, an oral small- molecule multi-kinase inhibitor, is the first approved targeted drug for treatment of HCC patients with PVTT based on two phase III randomized, double-blind, and placebo-controlled trials (18, 35). The MST of patients treated with Sorafenib alone was 10.7 months based on the result of the Sorafenib HCC Assessment Randomized Protocol (SHARP) study. Moreover, the MST was 6.5 months in Asia-Pacific region study, the survival time has only been prolonged for 2 - 3 months compared with placebo (18, 35, 36). In SHARP trial and Asia-Pacific population study, the stable disease (SD) and disease control rate (DCR) were 71% and 43%, 54% and 35.3%, respectively (18, 35). Bruix et al. (37) carried out an exploratory pooled analysis based on the two placebo-controlled in phase III studies. They observed that hepatitis C patients had a greater survival benefit who mainly distributed in the West. Without extrahepatic metastasis and lower neutrophil-tolymphocyte ratio were also positive prognostic factors. The vascular invasion and high AFP were strong prognostic factors for poor outcome. In summary, sorafenib provides a survival benefit in HCC patients with PVTT but the effect is less than satisfactory.

In addition, the effect of Sorafenib in real-world clinical practice may be worse than the trials due to the selection bias. Jeong et al. (38) investigated the practical effect in 30 HCC patients with PVTT who received sorafenib monotherapy. The MST was 3.1 months and only 3 (10.0%) patients responded partially. SD and DCR were 30.0% and 33.3% respectively and were lower than the data from SHARP and Asia-Pacific trials. The common adverse events of Sorafenib are hand-foot skin reaction and gastrointestinal upset. Hepatic damage occurs occasionally, however it may lead to severe consequences (38, 39). In order to elucidate the safety and efficacy of Sorafenib monotherapy on HCC with PVTT, Kuo et al. (40) enrolled and analyzed 113 patients' clinical data, including 56 (49.5%) Vp3 and 57 (50.5%) Vp4. The incidence rate of hepatic decompensation was 18.2% and 37% for Vp3 patients and Vp4 patients, respectively (p = 0.028). Multivariate analysis indicated that Vp4 (p = 0.041) and baseline AFP \geq 200 ng/ml (p = 0.032) were the associated factors with hepatic decompensation. Therefore, they suggested that Sorafenib should not be recommended as the first-line treatment for Vp4 patients with higher AFP, which was consistent with the previous viewpoint by the Japan Society of Hepatology (JSH) (41). Additionally, a phase III randomized study (STORM trial) of Sorafenib as adjuvant treatment after resection or ablation for HCC indicated that Sorafenib is not an effective intervention (42). A phase III STAH trial showed that Sorafenib plus TACE tended to prolong overall survival (OS) for HCC patients with PVTT compared with Sorafenib alone, although it is not statistically significant (43).

Lenvatinib is a novel anti-angiogenesis multi-kinase inhibitor which had shown its antitumor activity against advanced HCC on the basis of a randomized phase 3 noninferiority trial (44). Compared to Sorafenib, Lenvatinib was non-inferior in MST (13.6 vs. 12.3 months, HR 0.92, 95% CI 0.79 – 1.06), which had higher objective response rate (24.1% vs. 9.2%, OR 3.13, 95% CI 3.59 – 7.01, p <0.0001) and longer progression-free survival (7.4 vs. 3.7 months, HR 0.66, 95% CI 0.57 – 0.77, p < 0.0001) with acceptable toxicity. The most common adverse events were

hypertension, diarrhea, decreased appetite, and decreased weight. Recently, Lenvatinib had been approved as the firstline treatment for unresectable HCC in the European Union, America, Japan and China currently (44-46). A case of advanced HCC was reported by Takeda et al. (47), In this case, the radiological examination showed clearly portal vein invasion, after 11 months of Lenvatinib monotherapy, the PVTT was undetectable, and vascularization of the main tumor was disappeared. The patient remained alive for more than 5 years after the initiation of Lenvatinib monotherapy. This case showed that Lenvatinib monotherapy might be a considerable therapy. But there were also some toxic effects during the treatment period, such as thrombocytopenia and proteinuria. Whether the curative effect of Lenvatinib was prior to other small molecule inhibitors or not was unclear, needing further investigation and long-term observation.

Beyond Sorafenib and Lenvatinib, there are several targeted drugs that have been studied and applied clinically as the secondline therapy for HCC patients with PVTT (48). Regorafenib is the first drug which demonstrated the efficacy for Sorafenibintolerant patients, although the MST was only 10.6 months (placebo: 7.8 months, HR = 0.63, p < 0.0001) (49). Hypertension and hand-foot skin reaction were the most common grade 3 or 4 adverse events (49). Apatinib, a selective inhibitor of vascular endothelial growth factor receptor (VEGFR)-2 with low price, had shown the safety and survival benefit in HCC patients with PVTT when combined with TACE (50). At present, Hu et al. (51) attempt to perform a multicenter, open-label, randomized controlled trial to assess the efficacy and safety of stereotactic body RT (SBRT) combined with Camrelizumab and Apatinib for HCC patients with PVTT. The efficacy of Cabozantinib in the previously treated patients with advanced HCC was evaluated in a phase 3 randomized trial. The results showed that the MST of Cabozantinib group was longer than placebo group, but with higher rate of high-grade adverse events (52). Ramucirumab, an anti-VEGFR2 monoclonal antibody, has demonstrated clinical benefit for HCC patients with AFP > 400 ng/ml in the recent phase 3 trial (REACH-2) (53). The development of new drugs is advancing and finding the biomarkers to predict responses to immunotherapies is the focus of future research (54).

TACE

TACE is considered as a standard locoregional treatment option and is widely used to treat unresectable HCC by many clinical practice guidelines (7, 19, 55). However, TACE was not administered to HCC patients with PVTT due to the potential risk of liver failure resulting from ischemia after TACE (56). The view is changing gradually with the development of medicine. Lee et al. (57) conducted a prospective controlled study and proposed that PVTT patients may benefit from TACE when the patients' liver function was at good level (Child-Pugh A) and adequate collateral circulation around the occluded PV has been established. Then, more studies about TACE applied in PVTT patients were performed and the results are similar. Chung et al. (58) retrospectively analyzed the survival data of 125 HCC patients with PVTT from 2003 to 2007, which showed improved MST for TACE group compared to supportive care group (5.6 vs. 2.2 months, P < 0.001). Another two prospective studies also confirmed that TACE had more survival benefit compared with conservative treatment (7.1 vs. 4.1 months, P < 0.001; 8.67 vs. 1.4 months, P < 0.001) (59, 60). Thus, for some HCC patients with PVTT, after careful selection, those patients with good liver function and well-establishment collateral circulation might be acquire more benefits from TACE than supportive care.

Research indicates that the extent of PVTT might affect the therapeutic effect of TACE. Silva et al. (61) made a meta-analysis involving 13 trials which comprised 1,933 patients to evaluate the safety and efficacy of TACE in the treatment of HCC with PVTT. Results showed that the MST was 8 (5-15) months, the incidence of liver failure and post-treatment complications were 1% and 18%, respectively. Patients with PVTT in main portal vein trunk had worse survival than with segmental PVTT (p < 0.001), but the modified RECIST criteria response rates were similar. Xiang et al. conducted a multicenter retrospective study in 1,040 patients. The results showed that TACE could significantly improve the OS rate than the other best supportive care for type I-III patients but not type IV (62). In addition, Kim et al. (63) assessed survival data of 331 HCC patients with segmental PVTT who underwent TACE as an initial treatment, and found four risk factors were related to the dismal OS after TACE: a major tumor burden (up-to-11criteria out), extrahepatic spread, Child-Pugh class B, and no response to TACE (stable disease or progressive disease). The study suggested that TACE should not be recommended for patients with 2 - 4 risk factors due to the poor prognosis. Yang et al. (64) retrospectively analyzed the clinical data of 379 HCC patients with PVTT who were treated with TACE as the first-line treatment, and found that patients with positive lipiodol deposition in PVTT was associated with an improved survival. In summary, for carefully evaluated HCC patients with PVTT, TACE could be a safe considerable treatment modality and the degree of lipiodol deposit in PVTT may help to assess the prognosis after TACE.

Though TACE might be an option for HCC patients with PVTT according to above researches, the efficacy of TACE alone is still limited given the MST is less than 10 months. TACE plus other treatments as a new therapeutic strategy, may improve the survival of HCC patients with PVTT. Takano et al. (65) reported a case of HCC patient with PVTT who received curative hepatectomy after TACE and sorafenib, and the disease-free survival (DFS) time was more than 12 months. A meta-analysis of 25 trials involving 2,577 patients showed that 1-year survival rate for the TACE plus RT group was significantly better than that of the TACE alone group (OR 1.36, 95% CI 1.19 - 1.54) (66). Similarly, another meta-analysis of 5 studies involving 973 patients showed that 6-month and 1-year OS rate for the TACE plus sorafenib group were significantly better than that of the TACE alone group (OR 3.47, 95% CI 2.47 - 4.89; OR 3.10, 95% CI 2.22 - 4.33). Chu et al. (67) used propensity score matching analysis to compare the effectiveness of TACE plus RT and TACE plus sorafenib groups in the treatment of HCC patients with PVTT, and found that PFS and OS did not differ significantly between these two combined strategies.

In addition, the effectiveness of TACE is associated with the embolizing agents. TACE with drug-eluting beads has been applied in clinical but its effects need more researches to support (68). Hepatic arterial infusion chemotherapy (HAIC), another locoregional treatment, much like TACE, may be another option for advanced HCC patients which showed a better response and improved prognosis compared to sorafenib in previous studies (69, 70). The conclusion was validated by a retrospective study which showed that the PFS of HCC patients with main PVTT in HAIC group was significantly longer than in sorafenib group (1.9 vs. 6.0 months, p<0.001) (71). By means of meta-analysis, Liu et al. (72) also demonstrated that HAIC is superior to sorafenib in HCC patients with PVTT, especially in type III - IV patients (Cheng's classification). However, the study showed that HAIC was more likely to cause myelosuppression. Of note, the efficacy and safety of HAIC must be evaluated in multicenter randomized controlled trials.

Radiation Therapy

In the past, RT was not regarded as a feasible treatment for HCC patients with PVTT because of the liver's poor tolerance to radiation (73). But this opinion has been changed with the rapid development of precision radiotherapy technology and application of new radioisotope. Several prospective and retrospective studies have applied RT to HCC management and shown that RT could improve the prognosis, especially in patients with PVTT (74–76). The therapeutic method divided into two forms according to different administration pathways: the external beam radiation therapy and selective internal radiation therapy.

External Radiotherapy

Advanced external radiation techniques could deliver a higher radiation dosage to the targeted regions without damage to the adjacent normal liver, including three-dimensional conformal RT (3D-CRT), intensity modulated RT (IMRT), SBRT and proton beam RT. Yu et al. (77) explored the role of external RT in the treatment of HCC patients with PVTT and showed that the objective response rate was 40% to 60% and the MST was 15 to 20 months in responders. The review presented that RT could be an effective local treatment modality. In a prospective study of Kishi et al. (78), preoperative SBRT targeting PVTT in HCC patients showed high pathological response rate and low toxicity. Postoperative RT also could improve survival outcomes for patients with resectable HCC and PVTT. Wei et al. (79) conducted an open-label randomized controlled study to evaluate the efficacy of neoadjuvant 3D-CRT in HCC patients with PVTT after hepatectomy. Results showed that the 1- and 2years OS rates were significantly better in the neoadjuvant 3D-CRT group than the surgery-alone group (75.2% and 27.4% vs. 43.1% and 9.4%, P<0.001). Another randomized controlled trial showed that postoperative adjuvant IMRT could significantly improve the 1-, 2-, and 3-years OS rates (76.9%, 19.2%, and 11.5% vs. 26.9%, 11.5% and 0%, P=0.005) (80).

In clinical practice, several studies indicated that adding RT to combined treatment could improve survival for HCC patients with PVTT. Positive PVTT response to combined treatment was the most significant prognostic factor for PFS (HR 0.33, 95% CI 0.25-0.42, P < 0.001) (81). Li et al. (82) made a network metaanalysis of 15 studies involving 2,359 patients to evaluate the efficacy and safety of different modalities in patients with advanced HCC and PVTT. These modalities included SBRT, HAIC, sorafenib, TACE, SBRT plus TACE, 3D-RT plus HAIC or TACE, and TACE plus sorafenib. Results showed that RT combined with HAIC or TACE produced better survival benefit than other regimens. Im et al. (83) reported a retrospective study about 985 HCC patients with PVTT who received RT and demonstrated that RT with combined treatment is a better approach which had better OS than without combined treatment. Wu et al. (84) also suggested that compared with TACE or RT alone, RT plus TACE is a better choice in treating advanced HCC patients with PVTT. After comparing the MST of patients who received RT-TACE and TACE-RT (13.2 vs.7.4 months, P = 0.020), Li et al. (85) suggested that RT followed by TACE is a better combined therapy strategy for HCC patients with PVTT. Besides treatment methods, radiation dose is another important factor which is still controversial in clinical practice. Im et al. (83) demonstrated that the equivalent RT dose >45 Gy was a significant positive factor for OS. Due to the liver's high sensitivity to radiation, the best radiation dose should be confirmed in further prospective studies.

Internal Radiotherapy

Iodine-125 (¹²⁵I) seed implantation, a type of brachytherapy, has been widely applied in treating HCC patients with PVTT and the treatment responses are favorable. Clinically, ¹²⁵I seed implantation is always applied in the combination with TACE or portal vein stent (86, 87). Yuan et al. (87) made a metaanalysis of 8 studies involving 1,098 patients to evaluate the efficacy and safety of ¹²⁵I seed implantation in HCC patients with PVTT. Results showed that compared with TACE alone, ¹²⁵I seed implantation plus TACE can significantly improve patients' survival rate (HR 0.27, 95% CI 0.14 - 0.40, p=0.000), reduce patient's mortality risk (HR 0.46, 95% CI 0.37 - 0.54, p=0.000), and did not increase the incidence of adverse event (OR 1.07, 95% CI 0.92 – 1.25, p=0.262). The recommended dose of $^{\rm 125}I$ is more than 110 Gy. Another retrospective study showed that combining endovascular implantation of 125I seed with stent placement, TACE, and sorafenib may provide better OS and PFS than TACE plus sorafenib in HCC patients with PVTT (88).

Transarterial radioembolization (TARE) with yttrium-90 (90 Y) is a special treatment which successfully interweaves the microembolic procedure and RT. The available evidence showed that TARE is a safe and effective therapy for HCC patients with PVTT. The response rate ranges from 50% to 75%, and the MST is approximately 10 months (89). Two phase III trials showed that the OS of TARE and sorafenib were not significantly different (90, 91). A meta-analysis involving 17 studies showed that the 6-month and 1-year OS rate were 76% and 47% in TARE group, more than in sorafenib group (54% and 24%) (92). The incidence of grade 3 or 4 adverse events in TARE group was lower than in sorafenib group (9% *vs.* 28%, P = 0.129). Abdominal pain, nausea and fatigue were the frequent adverse events of TARE (92). Thus, the tolerance of TARE may help to

recommend its clinical use. Spreafico et al. (93) found that bilirubin level, extension of PVTT and tumor burden were firmly associated with prognosis of patients with HCC and PVTT treated with TARE, and proposed to build a prognostic stratification to identify suitable candidates. The effectiveness of the prognostic model had been validated by two retrospective single-center study (94, 95), and should be further evaluated in prospective studies.

Compared with external radiotherapy, internal radiotherapy is a more invasive radiotherapy. However, internal radiotherapy has a high dose and continuous release radiation for PVTT and low damage to the nearby normal liver tissues. Especially for patients with malignant stenosis or occlusion of the portal vein, internal radiotherapy plus portal vein stent could not only greatly alleviate the portal hypertension, but also prevent the reinvasion of PVTT into the portal vein (96-98). For HCC patients with PVTT, the selection of external radiotherapy or internal radiotherapy remains unclear. In a retrospective study, Tan et al. (96) showed that internal radiotherapy plus TACE had longer OS than external radiotherapy plus TACE (13.1 vs. 8.0 months, p= 0.021). Internal radiation therapy might be more effective but also more invasive. Most of HCC patients with PVTT are at the end stage, the doctors need to evaluate the condition of specific patients carefully, to choose a better therapy.

Surgical Resection

Liver resection is the main treatment for patients with HCC that may offer the best chance of cure (7). However, the presence of PVTT, regardless of the extent, has been viewed as a contraindication of surgery by BCLC staging system in western countries (15). Therefore, most patients lost the chance for radical operation and the possibility of cure is almost zero. However, with the advances in surgical technologies and improvements in perioperative management, aggressive surgical resection has been proposed and adopted to treat some selected HCC patients with PVTT in several center. Surgical treatment has been considered as a possible choice when the primary tumor and PVTT could be completely resected, without distant metastasis and damage to liver function (5). Hepatectomy and thrombectomy are carried out according to the location and extent of tumor and PVTT. The en bloc resection of PVTT with tumor is considered when the PVTT lies within the liver resection line (Type I – II or Vp1 – Vp3), including segmental hepatectomy and hemihepatectomy. When the PVTT lies beyond the resection line (Type III – IV or Vp4), hepatectomy plus thrombectomy could be considered. Portal vein resection and reconstruction should be performed when the PVTT invading the main portal vein wall (99-101).

Up to now, a number of studies have evaluated the efficacy of surgical treatment on the disease, especially in Asian liver centers. Kokudo et al. (102) published a large retrospective study of 6,474 HCC patients with PVTT in Japan, including 2,093 patients who underwent liver resection and 4,381 patients who received other therapeutic interventions. Results showed that the MST of surgical group was significantly longer than that of non-surgical group (2.87 vs. 1.10 years, P < 0.001) with good

liver function (Child-Pugh A). A further subgroup analysis indicated that liver resection could result in survival benefits as long as the PVTT is limited to a first-order branch (Vp1 - Vp3). However, the benefit was not significant in patients whose PVTT affected the main trunk or contralateral branch (Vp4). Similar results were reported by Wang et al. (103). They retrospectively analyzed 1,580 HCC patients with PVTT from four largest tertiary hospitals in China and figured out that the treatment was an independent risk factor of OS. The MST of the surgical group for types I and II patients were 15.9 and 12.5 months respectively, significantly longer than nonsurgical counterparts. What's more, TACE plus RT may provide more survival benefit to types III patients than surgical treatment (8.9 vs. 6.0 months, P=0.063). A similar result is obtained by Chen et al. (104). In a word, HCC patients with PVTT could benefit from surgery but the prognosis is affected by the extent of PVTT.

In order to identify which factors might affect the survival outcome, Huo et al. (99) retrospectively analyzed the clinical data of 487 HCC patients with PVTT who underwent liver reresection. Results showed that the liver function and tumor differentiation were risk factors of short-term and longer-term survival respectively, while AFP was associated with both shortterm and longer-term survivals. Zhang et al. (105) developed an EHBH/PVTT scoring system to guide the HCC patients' selections with PVTT (Vp1 - Vp3) who could benefit from negative margin (R0) liver reresection. The score was calculated by using total bilirubin (\geq 17.1 µmol/L=1), AFP (\geq 20 µg/L=2), tumor diameter (3-5 cm=1, >5 cm=2), and satellite lesions (Yes=1). Liver resection was recommended for patients when EHBH-PVTT score \leq 3. After analyzing a nationwide database of 1,590 HCC patients with PVTT who underwent liver resection, Chen et al. (106) found that the actual 3-year survival rate of patients was 11.7%. The independent prognostic factors of longterm survival included total bilirubin, AFP, types of hepatectomy, extent of PVTT, intraoperative blood loss, tumor diameter, tumor encapsulation, R0 resection, liver cirrhosis, adjuvant TACE, postoperative early recurrence (< 1 year), and recurrence treatments. In addition, postoperative adjuvant TACE could improve the survival of HCC patients with PVTT (107).

The surgical technique may be an important factor which influences the prognosis. "Liver resection first" is the most common major operation performed on HCC patients, PVTT is often removed after hepatectomy in previous studies which concluding that type III/IV PVTT patients were unable to gain a survival advantage through surgery. Ban et al. (108) performed tumor thrombectomy prior to the hepatectomy for 19 Vp4 patients. The 3- and 5-year OS rates in the study were 41.8% and 20.9% respectively, which were significantly higher than in other studies. Peng et al. (100) put forward a concept of "thrombectomy first", which means the PVTT should be removed prior to liver resection when it is located in the main PV, the bifurcation or the contralateral PV. They subsequently shared three types III/IV (Vp4) cases which were treated with "thrombectomy first" method and achieved good long-term survival, the DFS were 13, 9 and 4.6 years respectively (100).

The new surgical technique may improve the management of HCC patients with PVTT, especially for type III/IV PVTT patients. The efficacy of "thrombectomy first" approach should be further validated in multi-center and randomized trials.

Liver Transplantation

Compared to liver resection, LT can not only completely resect the lesion but also restore liver function. As a curative treatment for HCC patients, the indication of LT is expanding. Lots of studies indicated patients beyond the conventional Milan criteria are also suitable for LT, but in most studies, PVTT remains as an absolute contraindication due to the high rate of recurrence and poor prognosis (109–111). In recent years, several centers tried to do LT in HCC patients accompanied by PVTT, and the clinical data have shown that LT can provide survival benefit for selected HCC patients with PVTT. Herein, we reviewed the related literature and crested a summary in **Table 2**.

TABLE 2 | Liver transplantation for HCC patients with PVTT.

Xu et al. (124) considered that LT was an efficient treatment but palliative treatment for HCC patients with PVTT. They retrospectively analyzed the survival data of 24 HCC patients with PVTT who received deceased donor LT (DDLT), and compared it with 27 patients who underwent liver resection. The OS rates at 6-month, 1-and 2-year were 66.7%, 29.5% and 23.6% for the LT group, and 33.3%, 22.2% and 14.8% for the resection group (P=0.0335), respectively. But the tumor recurrence rate was as high as 66.7% for the LT group. Zhou et al. (122) compared the therapeutic effects of LT and other therapies on HCC patients with PVTT. Results showed that the 1-, 3-year OS rate in LT group were 30% and 10%, which was better than the conservative treatment (12% and 4%), but inferior to resection combined with adjuvant chemotherapy (70% and 20%). Our previous study showed that pretransplant AFP level and 18 F-FDG standard uptake value (SUV max) were independent risk factors for HCC recurrence

Author. Country Study design N (Enrollment Treatment Downstaging Classification Survival time **DFS** rate OS rate Period) before LT of PVTT (n) (1-,3-,5-year) Year (1-,3-,5-year) Yang, 2020 44.4%,40.0%, China Retrospective 75 (2016-DDLT NA Vp2-3 (47) NA 74.1%. (112) study 2018) NA 65.4%. NA 28.6% 21.4% Vp4 (28) NA 64.3% NA 30.6%, NA 30 (2004-Assalino. Switzerland Retrospective DDI T/ Yes Vp1 (7); Vp2 NA 63.3%. 56.3%. 76.7%. 2020 (113) study 2018) IDIT (12): Vp3 (5): 56.3% 66 2% 59 6% Hepatic vein (6) Soin, 2020 46 (2006-LDLT 77%. 77%. 82%. 57%. India Prospective Yes Vp1 (1); Vp2 NA (114)study 2017) (12); Vp3 (11); 51% 57% Vp4 (1) 80%, 59%, Vp1 (5); Vp2 63%, 48%, No NA (13); Vp3 (3); 40% 48% Vp4 (0) Jeng, 2018 1 (2013) DDI T DES is more than 20 NA China Case report Yes Type II NA (115)months Levi, 2017 4 (2002-2015) DDLT Vp1 (3); Vp3 (1) Median DFS: 39.1 NA NA Italy Case series Yes (6–76) months (116)Lee, 2017 11 (2009-LDLT Yes Vp3 (3); Vp4 (1) Mean DFS: 8.3 (1-63.6%, 45.5%, 72.7%, Korea Retrospective 2013) Vp2 (3); Vp3 (1); 45.5% 63.6%, 63.6% (117)study No 20) months Vp4 (3) Jeong, 2017 Retrospective 17 (2007-LDLT Vp2 (7); Vp3 (7); NA 70.6%, 57.8%, 87.45%, Korea Yes (118) study 2014) Vp4 (1); Hepatic NA 60.5%, NA vein (2) Choi, 2017 Korea Retrospective 34 (2005-IDIT NA Type I (27) NA 68.2%, 63.9%, 85%, 60.3%, (119)study 2015) 63.9% 50.3% NA 28.6%. 14.3%. 71.4%. Type II (7) 14.3% 14.3%, 14.3% Han, 2016 Korea Retrospective 8 (2011-2012) LDLT Yes Type II, Type III MST: 33 (22-48) 87.5%, NA, NA (120)study months NA Ettorre, 2010 Italy Case report 1 (2009) DDLT Yes Type II survival for more than NA NA (121)4 years Zhou, 2011 DDLT Type II (6); Type 30.0%, Retrospective 12 (2003-MST: 7 months NA China No 10.0%, NA (122) study 2010) III (6) Type I₀ (12); Wang, 2010 China Retrospective 62 (2001-DDLT NA NA 29.6%, 13.4%, NA 2007) Type I-III (50) (123)study NA Xu, 2004 24 (1999-DDLT MST: 8 months 23.2%, NA, China Retrospective NA Type II (14); 29.5%. NA. (124) 2003) Type III (10) NA NA study

PVTT, portal vein tumor thrombus; DDLT, deceased donor liver transplantation; LDLT, living donor liver transplantation; MST, median survival time; DFS, disease free survival; OS, overall survival; NA, not available.

fonc.2021.635731. The study also proposed that patients with AFP < 1000 ng/mL and SUV max < 5 might be suitable for LT.

Given the shortage of donor organs, DDLT is still limited in the treatment of HCC patients with PVTT. In recent years, the number of living donor LT (LDLT) is increasing, which provided a therapeutic option for curing HCC patients with PVTT. Choi et al. (119) retrospectively analyzed 34 HCC patients with PVTT who underwent LDLT. The 1-, 3- and 5-year OS and DFS rates for segmental PVTT group were 85%, 60.3%, 50.3% and 68.2%, 63.9%, 63.9%, respectively, which were higher than lobar PVTT group (71.4%, 14.3%, 14.3% and 28.6%, 14.3%, 14.3%, respectively). They proposed that segmental PVTT could benefit from LT, especially when the AFP level less than 100 ng/mL. Similar result was reported by Lee et al. (117). The 5-year OS rates and DFS rates were 63.6% and 45.5% in their study. They proposed that PVTT is not an absolute contraindication for LDLT. LDLT was considered to be a curative treatment option when the PVTT did not extend into the main PV and the multiplication of AFP and protein induced by vitamin K absence/antagonist-II (PIVKA) score is less than 20000. Therefore, LT can improve the survival of HCC patients with PVTT, especially for carefully selected recipients.

Bridging treatment before LT could help HCC patients with PVTT downstage to meet the qualifications for LT, such as TACE, HAIC, TARE, CCRT (125). Chapman et al. (126) reported 17 HCC patients with macrovascular invasion underwent LT after successful downstaging to within the Milan criteria through TACE. The result was satisfied, the 5-year OS rate was up to 93.8%. Levi Sandri et al. (116) reported 4 patients in BCLC stage C received TARE with ⁹⁰Y before LT. Result showed patients had a complete response for the PVTT and eventually accepted LT, the median DFS was 39.1 months. A similar case reported by Ettorre et al. (121, 125) showed that an HCC patient with PVTT was successfully downstaged through TARE and received LT, then survived for more than four years. Another typical case reported by Jeng et al. (115) showed that an HCC patient with tumor thrombus invading right main PV received DDLT after successful downstaging by multimodal treatments, and the survival time was more than 20 months without tumor recurrence or metastasis. Assalino et al. (113) conducted a multi-center retrospective cohort study and demonstrated that HCC patients could be considered for LT when the vascular invasion achieved radiological complete regression after locoregional therapies and the pretransplant AFP < 10 ng/ml.

Downstaging treatment is also suitable for LDLT. Han et al. (120) reported 8 HCC patients with PVTT who accepted LDLT after successful downstaging of tumor through CCRT and HAIC. The MST was 33 months. Moreover, Jeong et al. (118) reported 17 HCC patients with major vascular invasion who received LDLT after combined treatment modalities. The DFS rates and OS rate at 1- and 3-year were 70.6% and 57.8%, 87.4 and 60.5%, respectively. Recently, Soin et al. (114) shared treatment experience with LDLT in HCC patients with PVTT. Compared to the patients without the downstaging before LDLT, the 1-, 3- and 5-year DFS rates were improved in patients with successful downstaging (77%, 77%, and 51% *vs.* 63%, 48%, and 40%,

P=0.35), although without statistical significance. Taken together, these results demonstrate that the downstaging could actually improve survival of HCC patients with PVTT before LT.

All in all, LT could be a promising treatment modality for HCC patients with PVTT. Downstage treatment for these patients is quite important. Combined therapy before LT seems to play an important role in the downstaging strategy for LT candidates. However, the number of related studies is still less. More prospective studies and randomized controlled trials are needed to assess the application value of LT in HCC patients with PVTT. In addition, it is urgently necessary to develop a scoring system to identify suitable candidates for LT.

Other Strategies

Besides, with the development of immunotherapy in the area of cancer therapy, the combination of small molecular targeted therapy and immunotherapy might be a promising direction. Programmed death 1 (PD1) inhibitors have gained great success in some types of cancer treatment. For hepatocellular carcinoma treatment, PD-1 inhibitors showed promising clinical activity in phase 1/2 studies (127, 128). However, the response rates were range of 15-20% in single-agent treatment studies, they did not improve overall survival, either (129, 130). It has been reported that antiVEGF therapies could reduce VEGFmediated immunosuppression within the tumor and its microenvironment (131-133). So, anti-VEGF therapies might also enhance the anti PD-1 or anti PD-L1 efficacy by reversing immunosuppression in tumor (134, 135). Bevacizumab, a monoclonal antibody, which targets VEGF (136), inhibits angiogenesis, and showed response rates of 13 to 14% in single agent phase 2 studies (137-140). Atezolizumab, which targets PDL1 to prevent interaction with receptors PD1 and B71, activate T-cell in immunotherapy. The combination of atezolizumab and bevacizumab showed a promising antitumor ability with acceptable side effect in treatment of untreated unresectable hepatocellular carcinoma. The reported response rate was 36%, and the median progression free survival was 7 months (141). Another global, multicenter, phase 3 randomized trial, IMbrave150 showed us inspiring results. Compare to sorafenib treatment alone, the overall survival at 12 months was 67.2% in combo therapy group, but 54.6% in sorafenib group, median progressionfree survival was 6.8 months (95% CI, 5.7 - 8.3) and 4.3 months (95% CI, 4.0 - 5.6), respectively. Grade 3 or 4 adverse events occurred in 56.5% of 329 patients who received at least one dose of atezolizumab-bevacizumab and in 55.1% of 156 patients who received at least one dose of sorafenib. Serious adverse events occurred more frequently with atezolizumab-bevacizumab (125 patients, 38.0%) than with sorafenib (48 patients, 30.8%) (142). Though atezolizumab plus bevacizumab therapy prolong overall survival and PFS in unresectable hepatocellular carcinoma patients, the high rate of serious side effects needs to be on the alert.

CONCLUSION

In conclusion, PVTT remains as the blockage in the treatment of HCC, which contributes in the high recurrence rate and poor prognosis. Besides Sorafenib and Lenvatinib, no other standard treatment regimen is currently available for HCC with PVTT.

For these patients with HCC and PVTT, the surgery, TACE, RT and various combination therapies were effective and safety choices, which could help to prolong the survival time and promote the quality of life. LT may be a curative treatment option for highly selected patients, especially LDLT. In the future, larger scale randomized trials are needed to develop better treatment strategy to manage HCC patients with PVTT.

AUTHOR CONTRIBUTIONS

FL and ML collected related papers and drafted the manuscript. FL drafted the figures. JD participated in the design of the review.

REFERENCES

- Fitzmaurice C, Allen C, Barber RM, Barregard L, Bhutta ZA, Brenner H, et al. Global, Regional, and National Cancer Incidence, Mortality, Years of Life Lost, Years Lived With Disability, and Disability-Adjusted Life-Years for 32 Cancer Groups, 1990 to 2015: A Systematic Analysis for the Global Burden of Disease Study. *JAMA Oncol* (2017) 3(4):524–48. doi: 10.1001/ jamaoncol.2016.5688
- Jemal A, Bray F, Center MM, Ferlay J, Ward E, Forman D. Global Cancer Statistics. CA Cancer J Clin (2011) 61(2):69–90. doi: 10.3322/caac.20107
- Torre LA, Bray F, Siegel RL, Ferlay J, Lortet-Tieulent J, Jemal A. Global Cancer Statistics, 2012. CA Cancer J Clin (2015) 65(2):87–108. doi: 10.3322/ caac.21262
- Bray F, Ferlay J, Soerjomataram I, Siegel RL, Torre LA, Jemal A. Global Cancer Statistics 2018: GLOBOCAN Estimates of Incidence and Mortality Worldwide for 36 Cancers in 185 Countries. CA Cancer J Clin (2018) 68 (6):394–424. doi: 10.3322/caac.21492
- Cheng S, Chen M, Cai J. Chinese Expert Consensus on Multidisciplinary Diagnosis and Treatment of Hepatocellular Carcinoma With Portal Vein Tumor Thrombus: 2016 Edition. *Oncotarget* (2017) 8(5):8867–76. doi: 10.1159/000503685
- Cheng S, Chen M, Cai J, Sun J, Guo R, Bi X, et al. Chinese Expert Consensus on Multidisciplinary Diagnosis and Treatment of Hepatocellular Carcinoma With Portal Vein Tumor Thrombus (2018 Edition). *Liver Cancer* (2020) 9 (1):28–40. doi: 10.1159/000503685
- EASL Clinical Practice Guidelines. Management of Hepatocellular Carcinoma. J Hepatol (2018) 69(1):182–236. doi: 10.1016/j.jhep.2018.03.019
- Zhang ZM, Lai EC, Zhang C, Yu HW, Liu Z, Wan BJ, et al. The Strategies for Treating Primary Hepatocellular Carcinoma With Portal Vein Tumor Thrombus. *Int J Surg (London England)* (2015) 20:8–16. doi: 10.1016/ j.ijsu.2015.05.009
- Zhang XP, Liu YC, Chen ZH, Sun JX, Wang K, Chai ZT, et al. Postoperative Adjuvant Transarterial Chemoembolization Improves Outcomes of Hepatocellular Carcinoma Associated With Hepatic Vein Invasion: A Propensity Score Matching Analysis. *Ann Surg Oncol* (2019) 26(5):1465– 73. doi: 10.1245/s10434-019-07223-z
- Wang Y, Yuan L, Ge RL, Sun Y, Wei G. Survival Benefit of Surgical Treatment for Hepatocellular Carcinoma With Inferior Vena Cava/Right Atrium Tumor Thrombus: Results of a Retrospective Cohort Study. Ann Surg Oncol (2013) 20(3):914–22. doi: 10.1245/s10434-012-2646-2
- Llovet JM, Bustamante J, Castells A, Vilana R, Ayuso Mdel C, Sala M, et al. Natural History of Untreated Nonsurgical Hepatocellular Carcinoma: Rationale for the Design and Evaluation of Therapeutic Trials. *Hepatology* (1999) 29(1):62–7. doi: 10.1002/hep.510290145
- Giannelli G, Pierri F, Trerotoli P, Marinosci F, Serio G, Schiraldi O, et al. Occurrence of Portal Vein Tumor Thrombus in Hepatocellular Carcinoma Affects Prognosis and Survival. A Retrospective Clinical Study of 150 Cases. *Hepatol Res* (2002) 24(1):50. doi: 10.1016/s1386-6346(02)00027-x
- 13. Mahringer-Kunz A, Steinle V, Duber C, Weinmann A, Koch S, Schmidtmann I, et al. Extent of Portal Vein Tumour Thrombosis in

SZ was responsible for the supervision of the work. All authors contributed to the article and approved the submitted version.

FUNDING

Innovative Research Groups of National Natural Science Foundation of China (No. 81721091), National S&T Major Project (No. 2017ZX10203205), Zhejiang International Science and Technology Cooperation Project (NO.2016C04003), Research Unit Project of Chinese Academy of Medical Sciences (2019-I2M-5-030), and Grant from Health Commission of Zhejiang Province (JBZX-202004).

Patients With Hepatocellular Carcinoma: The More, the Worse? *Liver Int* (2019) 39(2):324–31. doi: 10.1111/liv.13988

- Llovet JM, Bru C, Bruix J. Prognosis of Hepatocellular Carcinoma: The BCLC Staging Classification. Semin Liver Dis (1999) 19(3):329–38. doi: 10.1055/s-2007-1007122
- Forner A, Reig M, Bruix J. Hepatocellular Carcinoma. Lancet (2018) 391 (10127):1301–14. doi: 10.1016/S0140-6736(18)30010-2
- Forner A, Reig ME, de Lope CR, Bruix J. Current Strategy for Staging and Treatment: The BCLC Update and Future Prospects. *Semin Liver Dis* (2010) 30(1):61–74. doi: 10.1055/s-0030-1247133
- Marrero JA, Kulik LM, Sirlin CB, Zhu AX, Finn RS, Abecassis MM, et al. Diagnosis, Staging, and Management of Hepatocellular Carcinoma: 2018 Practice Guidance by the American Association for the Study of Liver Diseases. *Hepatology* (2018) 68(2):723–50. doi: 10.1002/hep.29913
- Llovet JM, Ricci S, Mazzaferro V, Hilgard P, Gane E, Blanc JF, et al. Sorafenib in Advanced Hepatocellular Carcinoma. N Engl J Med (2008) 359(4):378–90. doi: 10.1056/NEJMoa0708857
- Omata M, Cheng AL, Kokudo N, Kudo M, Lee JM, Jia J, et al. Asia-Pacific Clinical Practice Guidelines on the Management of Hepatocellular Carcinoma: A 2017 Update. *Hepatol Int* (2017) 11(4):317–70. doi: 10.1007/s12072-017-9799-9
- Xie D-Y, Ren Z-G, Zhou J, Fan J, Gao Q. 2019 Chinese Clinical Guidelines for the Management of Hepatocellular Carcinoma: Updates and Insights. *Hepatob Surg Nutr* (2020) 9(4):452–63. doi: 10.21037/hbsn-20-480
- Tublin ME, Dodd GD, Baron RL. Benign and Malignant Portal Vein Thrombosis: Differentiation by CT Characteristics. *AJR Am J Roentgenol* (1997) 168(3):719–23. doi: 10.2214/ajr.168.3.9057522
- Ahn JH, Yu JS, Cho ES, Chung JJ, Kim JH, Kim KW. Diffusion-Weighted MRI of Malignant Versus Benign Portal Vein Thrombosis. *Korean J Radiol* (2016) 17(4):533–40. doi: 10.3348/kjr.2016.17.4.533
- Kim JH, Lee JM, Yoon JH, Lee DH, Lee KB, Han JK, et al. Portal Vein Thrombosis in Patients With Hepatocellular Carcinoma: Diagnostic Accuracy of Gadoxetic Acid-Enhanced MR Imaging. *Radiology* (2016) 279 (3):773–83. doi: 10.1148/radiol.2015150124
- 24. Agarwal KK, Shah D, Shah N, Mayank M. Differentiation of Malignant Thrombus From Bland Thrombus of the Portal Vein in Patient With Hepatocellular Carcinoma on 18F-FDG PET Ct. *Clin Nucl Med* (2017) 42 (11):e472–4. doi: 10.1097/RLU.000000000001840
- Wu B, Zhang Y, Tan H, Shi H. Value of F-FDG PET/CT in the Diagnosis of Portal Vein Tumor Thrombus in Patients With Hepatocellular Carcinoma. *Abdominal Radiol (New York)* (2019) 44(7):2430–5. doi: 10.1007/s00261-019-01997-2
- Sherman CB, Behr S, Dodge JL, Roberts JP, Yao FY, Mehta N. Distinguishing Tumor From Bland Portal Vein Thrombus in Liver Transplant Candidates With Hepatocellular Carcinoma: The A-VENA Criteria. *Liver Transpl* (2019) 25(2):207–16. doi: 10.1002/lt.25345
- Sun JX, Shi J, Li N, Guo WX, Wu MC, Lau WY, et al. Portal Vein Tumor Thrombus Is a Bottleneck in the Treatment of Hepatocellular Carcinoma. *Cancer Biol Med* (2016) 13(4):452–8. doi: 10.20892/j.issn.2095-3941.2016.0059

- The General Rules for the Clinical and Pathological Study of Primary Liver Cancer. Liver Cancer Study Group of Japan. Jpn J Surg (1989) 19(1):98–129. doi: 10.1007/BF02471576
- Shuqun C, Mengchao W, Han C, Feng S, Jiahe Y, Guanghui D, et al. Tumor Thrombus Types Influence the Prognosis of Hepatocellular Carcinoma With the Tumor Thrombi in the Portal Vein. *Hepato-gastroenterology* (2007) 54 (74):499–502.
- Shi J, Lai EC, Li N, Guo WX, Xue J, Lau WY, et al. A New Classification for Hepatocellular Carcinoma With Portal Vein Tumor Thrombus. *J Hepatobiliary Pancreat Sci* (2011) 18(1):74–80. doi: 10.1007/s00534-010-0314-0
- Xu JF, Liu XY, Wang S, Wen HX. Surgical Treatment for Hepatocellular Carcinoma With Portal Vein Tumor Thrombus: A Novel Classification. *World J Surg Oncol* (2015) 13:86. doi: 10.1186/s12957-015-0493-x
- 32. Jiang JF, Lao YC, Yuan BH, Yin J, Liu X, Chen L, et al. Treatment of Hepatocellular Carcinoma With Portal Vein Tumor Thrombus: Advances and Challenges. *Oncotarget* (2017) 8(20):33911–21. doi: 10.18632/ oncotarget.15411
- 33. Kudo M, Kitano M, Sakurai T, Nishida N. General Rules for the Clinical and Pathological Study of Primary Liver Cancer, Nationwide Follow-Up Survey and Clinical Practice Guidelines: The Outstanding Achievements of the Liver Cancer Study Group of Japan. *Dig Dis (Basel Switzerland)* (2015) 33 (6):765–70. doi: 10.1159/000439101
- 34. Cao F, Shen L, Qi H, Xie L, Song Z, Chen S, et al. Tree-Based Classification System Incorporating the HVTT-PVTT Score for Personalized Management of Hepatocellular Carcinoma Patients With Macroscopic Vascular Invasion. *Aging* (2019) 11(21):9544–55. doi: 10.18632/aging.102403
- 35. Cheng AL, Kang YK, Chen Z, Tsao CJ, Qin S, Kim JS, et al. Efficacy and Safety of Sorafenib in Patients in the Asia-Pacific Region With Advanced Hepatocellular Carcinoma: A Phase III Randomised, Double-Blind, Placebo-Controlled Trial. *Lancet Oncol* (2009) 10(1):25–34. doi: 10.1016/S1470-2045 (08)70285-7
- 36. European Association For The Study Of The L, European Organisation For R, Treatment Of C. EASL-EORTC Clinical Practice Guidelines: Management of Hepatocellular Carcinoma. J Hepatol (2012) 56(4):908–43. doi: 10.1016/j.jhep.2011.12.001
- 37. Bruix J, Cheng AL, Meinhardt G, Nakajima K, De Sanctis Y, Llovet J. Prognostic Factors and Predictors of Sorafenib Benefit in Patients With Hepatocellular Carcinoma: Analysis of Two Phase III Studies. J Hepatol (2017) 67(5):999–1008. doi: 10.1016/j.jhep.2017.06.026
- Jeong SW, Jang JY, Shim KY, Lee SH, Kim SG, Cha SW, et al. Practical Effect of Sorafenib Monotherapy on Advanced Hepatocellular Carcinoma and Portal Vein Tumor Thrombosis. *Gut Liver* (2013) 7(6):696–703. doi: 10.5009/gnl.2013.7.6.696
- Ogasawara S, Kanai F, Obi S, Sato S, Yamaguchi T, Azemoto R, et al. Safety and Tolerance of Sorafenib in Japanese Patients With Advanced Hepatocellular Carcinoma. *Hepatol Int* (2011) 5(3):850–6. doi: 10.1007/ s12072-010-9249-4
- 40. Kuo YH, Wu IP, Wang JH, Hung CH, Rau KM, Chen CH, et al. The Outcome of Sorafenib Monotherapy on Hepatocellular Carcinoma With Portal Vein Tumor Thrombosis. *Invest New Drugs* (2018) 36(2):307–14. doi: 10.1007/s10637-017-0468-6
- 41. Kudo M, Matsui O, Izumi N, Iijima H, Kadoya M, Imai Y, et al. JSH Consensus-Based Clinical Practice Guidelines for the Management of Hepatocellular Carcinoma: 2014 Update by the Liver Cancer Study Group of Japan. *Liver Cancer* (2014) 3(3-4):458–68. doi: 10.1159/000343875
- Bruix J, Takayama T, Mazzaferro V, Chau GY, Yang J, Kudo M, et al. Adjuvant Sorafenib for Hepatocellular Carcinoma After Resection or Ablation (STORM): A Phase 3, Randomised, Double-Blind, Placebo-Controlled Trial. *Lancet Oncol* (2015) 16(13):1344–54. doi: 10.1016/S1470-2045(15)00198-9
- Park JW, Kim YJ, Kim DY, Bae SH, Paik SW, Lee YJ, et al. Sorafenib With or Without Concurrent Transarterial Chemoembolization in Patients With Advanced Hepatocellular Carcinoma: The Phase III STAH Trial. J Hepatol (2019) 70(4):684–91. doi: 10.1016/j.jhep.2018.11.029
- 44. Kudo M, Finn RS, Qin S, Han KH, Ikeda K, Piscaglia F, et al. Lenvatinib Versus Sorafenib in First-Line Treatment of Patients With Unresectable Hepatocellular Carcinoma: A Randomised Phase 3 Non-Inferiority Trial. *Lancet* (2018) 391(10126):1163–73. doi: 10.1016/S0140-6736(18)30207-1

- Al-Salama ZT, Syed YY, Scott LJ. Lenvatinib: A Review in Hepatocellular Carcinoma. Drugs (2019) 79(6):665–74. doi: 10.1007/s40265-019-01116-x
- Nair A, Reece K, Donoghue MB, Yuan WV, Rodriguez L, Keegan P, et al. FDA Supplemental Approval Summary: Lenvatinib for the Treatment of Unresectable Hepatocellular Carcinoma. *Oncologist* (2021) 26(3):e484–91. doi: 10.1002/onco.13566
- 47. Takeda H, Nishijima N, Nasu A, Komekado H, Kita R, Kimura T, et al. Long-Term Antitumor Effect of Lenvatinib on Unresectable Hepatocellular Carcinoma With Portal Vein Invasion. *Hepatol Res* (2019) 49(5):594–9. doi: 10.1111/hepr.13294
- Chen Z, Xie H, Hu M, Huang T, Hu Y, Sang N, et al. Recent Progress in Treatment of Hepatocellular Carcinoma. Am J Cancer Res (2020) 10 (9):2993–3036.
- Bruix J, Qin S, Merle P, Granito A, Huang YH, Bodoky G, et al. Regorafenib for Patients With Hepatocellular Carcinoma Who Progressed on Sorafenib Treatment (RESORCE): A Randomised, Double-Blind, Placebo-Controlled, Phase 3 Trial. *Lancet* (2017) 389(10064):56–66. doi: 10.1016/S0140-6736(16) 32453-9
- Liu C, Xing W, Si T, Yu H, Guo Z. Efficacy and Safety of Apatinib Combined With Transarterial Chemoembolization for Hepatocellular Carcinoma With Portal Venous Tumor Thrombus: A Retrospective Study. *Oncotarget* (2017) 8(59):100734–45. doi: 10.18632/oncotarget.20140
- Hu Y, Qin T, Li S, Zhang T, Xue J. Efficacy and Safety of SBRT Combined With Camrelizumab and Apatinib in HCC Patients With PVTT: Study Protocol of a Randomized Controlled Trial. *Front Oncol* (2020) 10:1589. doi: 10.3389/fonc.2020.01589
- Abou-Alfa GK, Meyer T, Cheng AL, El-Khoueiry AB, Rimassa L, Ryoo BY, et al. Cabozantinib in Patients With Advanced and Progressing Hepatocellular Carcinoma. N Engl J Med (2018) 379(1):54-63. doi: 10.1056/NEJMoa1717002
- Zhu AX, Kang YK, Yen CJ, Finn RS, Galle PR, Llovet JM, et al. Ramucirumab After Sorafenib in Patients With Advanced Hepatocellular Carcinoma and Increased Alpha-Fetoprotein Concentrations (REACH-2): A Randomised, Double-Blind, Placebo-Controlled, Phase 3 Trial. *Lancet Oncol* (2019) 20 (2):282–96. doi: 10.1016/S1470-2045(18)30937-9
- Llovet JM, Montal R, Sia D, Finn RS. Molecular Therapies and Precision Medicine for Hepatocellular Carcinoma. Nat Rev Clin Oncol (2018) 15 (10):599–616. doi: 10.1038/s41571-018-0073-4
- Heimbach JK, Kulik LM, Finn RS, Sirlin CB, Abecassis MM, Roberts LR, et al. AASLD Guidelines for the Treatment of Hepatocellular Carcinoma. *Hepatology* (2018) 67(1):358–80. doi: 10.1002/hep.29086
- Yamada R, Sato M, Kawabata M, Nakatsuka H, Nakamura K, Takashima S. Hepatic Artery Embolization in 120 Patients With Unresectable Hepatoma. *Radiology* (1983) 148(2):397–401. doi: 10.1148/radiology.148.2.6306721
- 57. Lee HS, Kim JS, Choi IJ, Chung JW, Park JH, Kim CY. The Safety and Efficacy of Transcatheter Arterial Chemoembolization in the Treatment of Patients With Hepatocellular Carcinoma and Main Portal Vein Obstruction. A Prospective Controlled Study. *Cancer* (1997) 79(11):2087–94. doi: 10.1002/(SICI)1097-0142(19970601)79:11<2087::AID-CNCR5>3. 0.CO;2-M
- 58. Chung GE, Lee JH, Kim HY, Hwang SY, Kim JS, Chung JW, et al. Transarterial Chemoembolization can be Safely Performed in Patients With Hepatocellular Carcinoma Invading the Main Portal Vein and may Improve the Overall Survival. *Radiology* (2011) 258(2):627–34. doi: 10.1148/ radiol.10101058
- 59. Luo J, Guo RP, Lai EC, Zhang YJ, Lau WY, Chen MS, et al. Transarterial Chemoembolization for Unresectable Hepatocellular Carcinoma With Portal Vein Tumor Thrombosis: A Prospective Comparative Study. Ann Surg Oncol (2011) 18(2):413–20. doi: 10.1245/s10434-010-1321-8
- 60. Niu ZJ, Ma YL, Kang P, Ou SQ, Meng ZB, Li ZK, et al. Transarterial Chemoembolization Compared With Conservative Treatment for Advanced Hepatocellular Carcinoma With Portal Vein Tumor Thrombus: Using a New Classification. *Med Oncol* (2012) 29(4):2992–7. doi: 10.1007/s12032-011-0145-0
- Silva JP, Berger NG, Tsai S, Christians KK, Clarke CN, Mogal H, et al. Transarterial Chemoembolization in Hepatocellular Carcinoma With Portal Vein Tumor Thrombosis: A Systematic Review and Meta-Analysis (PVT). *HPB* (2017) 19(8):659–66. doi: 10.1016/j.hpb.2017.04.016

- 62. Xiang X, Lau WY, Wu ZY, Zhao C, Ma YL, Xiang BD, et al. Transarterial Chemoembolization Versus Best Supportive Care for Patients With Hepatocellular Carcinoma With Portal Vein Tumor Thrombusa Multicenter Study. Eur J Surg Oncol J Eur Soc Surg Oncol Br Assoc Surg Oncol (2019) 45(8):1460–7. doi: 10.1016/j.ejso.2019.03.042
- 63. Kim JH, Shim JH, Yoon HK, Ko HK, Kim JW, Gwon DI. Chemoembolization Related to Good Survival for Selected Patients With Hepatocellular Carcinoma Invading Segmental Portal Vein. *Liver Int* (2018) 38(9):1646–54. doi: 10.1111/liv.13719
- 64. Yang Z, Zou R, Zheng Y, Qiu J, Shen J, Liao Y, et al. Lipiodol Deposition in Portal Vein Tumour Thrombus Predicts Treatment Outcome in HCC Patients After Transarterial Chemoembolisation. *Eur Radiol* (2019) 29 (11):5752–62. doi: 10.1007/s00330-019-06157-0
- 65. Takano M, Kokudo T, Miyazaki Y, Kageyama Y, Takahashi A, Amikura K, et al. Complete Response With Sorafenib and Transcatheter Arterial Chemoembolization in Unresectable Hepatocellular Carcinoma. World J Gastroenterol (2016) 22(42):9445–50. doi: 10.3748/wjg.v22.i42.9445
- 66. Huo YR, Eslick GD. Transcatheter Arterial Chemoembolization Plus Radiotherapy Compared With Chemoembolization Alone for Hepatocellular Carcinoma: A Systematic Review and Meta-Analysis. JAMA Oncol (2015) 1(6):756–65. doi: 10.1001/jamaoncol.2015.2189
- 67. Chu HH, Kim JH, Shim JH, Yoon SM, Kim PH, Alrashidi I. Chemoembolization Plus Radiotherapy Versus Chemoembolization Plus Sorafenib for the Treatment of Hepatocellular Carcinoma Invading the Portal Vein: A Propensity Score Matching Analysis. *Cancers* (2020) 12 (5):1116. doi: 10.3390/cancers12051116
- Gorodetski B, Chapiro J, Schernthaner R, Duran R, Lin M, Lee H, et al. Advanced-Stage Hepatocellular Carcinoma With Portal Vein Thrombosis: Conventional Versus Drug-Eluting Beads Transcatheter Arterial Chemoembolization. *Eur Radiol* (2017) 27(2):526–35. doi: 10.1007/ s00330-016-4445-9
- Lin CC, Hung CF, Chen WT, Lin SM. Hepatic Arterial Infusion Chemotherapy for Advanced Hepatocellular Carcinoma With Portal Vein Thrombosis: Impact of Early Response to 4 Weeks of Treatment. *Liver Cancer* (2015) 4(4):228–40. doi: 10.1159/000367737
- Moriguchi M, Aramaki T, Tanaka T, Itoh Y. Hepatic Arterial Infusion Chemotherapy: A Potential Therapeutic Option for Hepatocellular Carcinoma With Portal Vein Tumor Thrombus. *Liver Cancer* (2018) 7 (2):209–10. doi: 10.1159/000488156
- Ahn YE, Suh SJ, Yim HJ, Seo YS, Yoon EL, Kim TH, et al. Comparison of Sorafenib Versus Hepatic Arterial Infusion Chemotherapy-Based Treatment for Advanced Hepatocellular Carcinoma With Portal Vein Tumor Thrombosis. *Gut Liver* (2021) 15(2):284–94. doi: 10.5009/gnl19367
- 72. Liu M, Shi J, Mou T, Wang Y, Wu Z, Shen A. Systematic Review of Hepatic Arterial Infusion Chemotherapy Versus Sorafenib in Patients With Hepatocellular Carcinoma With Portal Vein Tumor Thrombosis. J Gastroenterol Hepatol (2020) 35(8):1277–87. doi: 10.1111/jgh.15010
- Lawrence TS, Robertson JM, Anscher MS, Jirtle RL, Ensminger WD, Fajardo LF. Hepatic Toxicity Resulting From Cancer Treatment. *Int J Radiat Oncol Biol Phys* (1995) 31(5):1237–48. doi: 10.1016/0360-3016(94) 00418-K
- Hawkins MA, Dawson LA. Radiation Therapy for Hepatocellular Carcinoma: From Palliation to Cure. *Cancer* (2006) 106(8):1653–63. doi: 10.1002/cncr.21811
- Klein J, Dawson LA. Hepatocellular Carcinoma Radiation Therapy: Review of Evidence and Future Opportunities. *Int J Radiat Oncol Biol Phys* (2013) 87 (1):22–32. doi: 10.1016/j.ijrobp.2012.08.043
- Lau WY, Sangro B, Chen PJ, Cheng SQ, Chow P, Lee RC, et al. Treatment for Hepatocellular Carcinoma With Portal Vein Tumor Thrombosis: The Emerging Role for Radioembolization Using Yttrium-90. Oncology (2013) 84(5):311–8. doi: 10.1159/000348325
- Yu JI, Park HC. Radiotherapy as Valid Modality for Hepatocellular Carcinoma With Portal Vein Tumor Thrombosis. World J Gastroenterol (2016) 22(30):6851–63. doi: 10.3748/wjg.v22.i30.6851
- 78. Kishi N, Kanayama N, Hirata T, Ohira S, Wada K, Kawaguchi Y, et al. Preoperative Stereotactic Body Radiotherapy to Portal Vein Tumour Thrombus in Hepatocellular Carcinoma: Clinical and Pathological Analysis. *Sci Rep* (2020) 10(1):4105. doi: 10.1038/s41598-020-60871-0

- 79. Wei X, Jiang Y, Zhang X, Feng S, Zhou B, Ye X, et al. Neoadjuvant Three-Dimensional Conformal Radiotherapy for Resectable Hepatocellular Carcinoma With Portal Vein Tumor Thrombus: A Randomized, Open-Label, Multicenter Controlled Study. J Clin Oncol (2019) 37(24):2141–51. doi: 10.1200/JCO.18.02184
- Sun J, Yang L, Shi J, Liu C, Zhang X, Chai Z, et al. Postoperative Adjuvant IMRT for Patients With HCC and Portal Vein Tumor Thrombus: An Open-Label Randomized Controlled Trial. *Radiother Oncol J Eur Soc Ther Radiol Oncol* (2019) 140:20–5. doi: 10.1016/j.radonc.2019.05.006
- 81. Yu JI, Park JW, Park HC, Yoon SM, Lim DH, Lee JH, et al. Clinical Impact of Combined Transarterial Chemoembolization and Radiotherapy for Advanced Hepatocellular Carcinoma With Portal Vein Tumor Thrombosis: An External Validation Study. *Radiother Oncol J Eur Soc Ther Radiol Oncol* (2016) 118(2):408–15. doi: 10.1016/j.radonc.2015.11.019
- Li MF, Leung HW, Chan AL, Wang SY. Network Meta-Analysis of Treatment Regimens for Inoperable Advanced Hepatocellular Carcinoma With Portal Vein Invasion. *Ther Clin Risk Manage* (2018) 14:1157–68. doi: 10.2147/TCRM.S162898
- Im JH, Yoon SM, Park HC, Kim JH, Yu JI, Kim TH, et al. Radiotherapeutic Strategies for Hepatocellular Carcinoma With Portal Vein Tumour Thrombosis in a Hepatitis B Endemic Area. *Liver Int* (2017) 37(1):90–100. doi: 10.1111/liv.13191
- 84. Wu FX, Lu HR, Zhu SL, Li ZH, Zou L, Bai T, et al. Efficacy of Three-Dimensional Conformal Radiotherapy Combined With Transarterial Chemoembolization for Hepatocellular Carcinoma With Portal Vein Tumor Thrombus. OncoTargets Ther (2016) 9:7141–7. doi: 10.2147/ OTT.S113161
- 85. Li X, Guo W, Guo L, Lau WY, Ge N, Wang K, et al. Should Transarterial Chemoembolization be Given Before or After Intensity-Modulated Radiotherapy to Treat Patients With Hepatocellular Carcinoma With Portal Vein Tumor Thrombus? A Propensity Score Matching Study. Oncotarget (2018) 9(36):24537–47. doi: 10.18632/oncotarget.25224
- Wu YF, Wang T, Yue ZD, Zhao HW, Wang L, Fan ZH, et al. Stents Combined With Iodine-125 Implantation to Treat Main Portal Vein Tumor Thrombus. *World J Gastrointest Oncol* (2018) 10(12):496–504. doi: 10.4251/ wjgo.v10.i12.496
- Yuan D, Gao Z, Zhao J, Zhang H, Wang J. (125)I Seed Implantation for Hepatocellular Carcinoma With Portal Vein Tumor Thrombus: A Systematic Review and Meta-Analysis. *Brachytherapy* (2019) 18(4):521–9. doi: 10.1016/j.brachy.2019.01.014
- Zhang ZH, Liu QX, Zhang W, Ma JQ, Wang JH, Luo JJ, et al. Combined Endovascular Brachytherapy, Sorafenib, and Transarterial Chemobolization Therapy for Hepatocellular Carcinoma Patients With Portal Vein Tumor Thrombus. *World J Gastroenterol* (2017) 23(43):7735–45. doi: 10.3748/ wjg.v23.i43.7735
- Liu PH, Huo TI, Miksad RA. Hepatocellular Carcinoma With Portal Vein Tumor Involvement: Best Management Strategies. *Semin Liver Dis* (2018) 38 (3):242–51. doi: 10.1055/s-0038-1666805
- Chow PKH, Gandhi M, Tan SB, Khin MW, Khasbazar A, Ong J, et al. SIRveNIB: Selective Internal Radiation Therapy Versus Sorafenib in Asia-Pacific Patients With Hepatocellular Carcinoma. J Clin Oncol (2018) 36 (19):1913–21. doi: 10.1200/JCO.2017.76.0892
- 91. Vilgrain V, Pereira H, Assenat E, Guiu B, Ilonca AD, Pageaux GP, et al. Efficacy and Safety of Selective Internal Radiotherapy With Yttrium-90 Resin Microspheres Compared With Sorafenib in Locally Advanced and Inoperable Hepatocellular Carcinoma (SARAH): An Open-Label Randomised Controlled Phase 3 Trial. *Lancet Oncol* (2017) 18(12):1624– 36. doi: 10.1016/S1470-2045(17)30683-6
- 92. Kim PH, Choi SH, Kim JH, Park SH. Comparison of Radioembolization and Sorafenib for the Treatment of Hepatocellular Carcinoma With Portal Vein Tumor Thrombosis: A Systematic Review and Meta-Analysis of Safety and Efficacy. *Korean J Radiol* (2019) 20(3):385–98. doi: 10.3348/kjr.2018.0496
- Spreafico C, Sposito C, Vaiani M, Cascella T, Bhoori S, Morosi C, et al. Development of a Prognostic Score to Predict Response to Yttrium-90 Radioembolization for Hepatocellular Carcinoma With Portal Vein Invasion. J Hepatol (2018) 68(4):724–32. doi: 10.1016/j.jhep.2017.12.026
- Mosconi C, Cucchetti A, Pettinato C, Golfieri R, Cappelli A. Validation of Response to Yttrium-90 Radioembolization for Hepatocellular Carcinoma

With Portal Vein Invasion. J Hepatol (2018) 69(1):259-60. doi: 10.1016/ j.jhep.2018.02.027

- 95. Bargellini I, Scalise P, Boni G, Traino CA, Bozzi E, Lorenzoni G, et al. Yttrium-90 Radioembolization for Hepatocellular Carcinoma With Portal Vein Invasion: Validation of the Milan Prognostic Score. J Vasc Intervent Radiol JVIR (2020) 31(12):2028–32. doi: 10.1016/j.jvir.2020.06.027
- 96. Tan Z, Lu J, Zhu G, Chen L, Wang Y, Zhang Q, et al. Portal Vein Irradiation Stent Plus Chemoembolization Versus External Radiotherapy Plus Chemoembolization in Hepatocellular Carcinoma With Portal Vein Tumour Thrombus: A Retrospective Study. *Cardiovasc Intervent Radiol* (2021) 44(9):1414–22. doi: 10.1007/s00270-021-02889-z
- Chuan-Xing L, Xu H, Bao-Shan H, Yong L, Pei-Jian S, Xian-Yi Y, et al. Efficacy of Therapy for Hepatocellular Carcinoma With Portal Vein Tumor Thrombus: Chemoembolization and Stent Combined With Iodine-125 Seed. *Cancer Biol Ther* (2011) 12(10):865–71. doi: 10.4161/cbt.12.10.17676
- Lin J, Jiang H, Yang W, Jiang N, Zheng Q, Huang N, et al. Predictive Factors of Benefit From Iodine-125 Brachytherapy for Hepatocellular Carcinoma With Portal Vein Tumor Thrombosis. *Brachytherapy* (2019) 18(2):233–9. doi: 10.1016/j.brachy.2018.10.002
- Huo L, Wei W, Yan Z, Lei Z, Xie Y, Gong R, et al. Short-Term and Long-Term Outcomes of Liver Resection for HCC Patients With Portal Vein Tumor Thrombus. *Cell Biosci* (2019) 9:23. doi: 10.1186/s13578-019-0285-z
- 100. Peng SY, Wang XA, Huang CY, Li JT, Hong DF, Wang YF, et al. Better Surgical Treatment Method for Hepatocellular Carcinoma With Portal Vein Tumor Thrombus. World J Gastroenterol (2018) 24(40):4527–35. doi: 10.3748/wjg.v24.i40.4527
- 101. Zhang XP, Gao YZ, Chen ZH, Wang K, Cheng YQ, Guo WX, et al. In-Hospital Mortality After Surgical Resection in Hepatocellular Carcinoma Patients With Portal Vein Tumor Thrombus. J Cancer (2019) 10(1):72–80. doi: 10.7150/jca.27102
- 102. Kokudo T, Hasegawa K, Matsuyama Y, Takayama T, Izumi N, Kadoya M, et al. Survival Benefit of Liver Resection for Hepatocellular Carcinoma Associated With Portal Vein Invasion. J Hepatol (2016) 65(5):938–43. doi: 10.1016/j.jhep.2016.05.044
- 103. Wang K, Guo WX, Chen MS, Mao YL, Sun BC, Shi J, et al. Multimodality Treatment for Hepatocellular Carcinoma With Portal Vein Tumor Thrombus: A Large-Scale, Multicenter, Propensity Mathching Score Analysis. *Medicine* (2016) 95(11):e3015. doi: 10.1097/MD. 0000000000003015
- 104. Chen XP, Qiu FZ, Wu ZD, Zhang ZW, Huang ZY, Chen YF, et al. Effects of Location and Extension of Portal Vein Tumor Thrombus on Long-Term Outcomes of Surgical Treatment for Hepatocellular Carcinoma. Ann Surg Oncol (2006) 13(7):940–6. doi: 10.1245/ASO.2006.08.007
- 105. Zhang XP, Gao YZ, Chen ZH, Chen MS, Li LQ, Wen TF, et al. An Eastern Hepatobiliary Surgery Hospital/Portal Vein Tumor Thrombus Scoring System as an Aid to Decision Making on Hepatectomy for Hepatocellular Carcinoma Patients With Portal Vein Tumor Thrombus: A Multicenter Study. *Hepatology* (2019) 69(5):2076–90. doi: 10.1002/hep.30490
- 106. Chen ZH, Zhang XP, Lu YG, Li LQ, Chen MS, Wen TF, et al. Actual Long-Term Survival in HCC Patients With Portal Vein Tumor Thrombus After Liver Resection: A Nationwide Study. *Hepatol Int* (2020) 14(5):754–64. doi: 10.1007/s12072-020-10032-2
- 107. Liu F, Guo X, Dong W, Zhang W, Wei S, Zhang S, et al. Postoperative Adjuvant TACE-Associated Nomogram for Predicting the Prognosis of Resectable Hepatocellular Carcinoma With Portal Vein Tumor Thrombus After Liver Resection. Int J Biol Sci (2020) 16(16):3210–20. doi: 10.7150/ ijbs.46896
- 108. Ban D, Shimada K, Yamamoto Y, Nara S, Esaki M, Sakamoto Y, et al. Efficacy of a Hepatectomy and a Tumor Thrombectomy for Hepatocellular Carcinoma With Tumor Thrombus Extending to the Main Portal Vein. J Gastrointest Surg (2009) 13(11):1921–8. doi: 10.1007/s11605-009-0998-0
- 109. Mazzaferro V, Regalia E, Doci R, Andreola S, Pulvirenti A, Bozzetti F, et al. Liver Transplantation for the Treatment of Small Hepatocellular Carcinomas in Patients With Cirrhosis. N Engl J Med (1996) 334(11):693–9. doi: 10.1056/ NEJM199603143341104
- 110. Mazzaferro V, Llovet JM, Miceli R, Bhoori S, Schiavo M, Mariani L, et al. Predicting Survival After Liver Transplantation in Patients With Hepatocellular Carcinoma Beyond the Milan Criteria: A Retrospective,

Exploratory Analysis. Lancet Oncol (2009) 10(1):35-43. doi: 10.1016/ S1470-2045(08)70284-5

- 111. Xu X, Lu D, Ling Q, Wei X, Wu J, Zhou L, et al. Liver Transplantation for Hepatocellular Carcinoma Beyond the Milan Criteria. *Gut* (2016) 65 (6):1035–41. doi: 10.1136/gutjnl-2014-308513
- 112. Yang Z, Luo FZ, Wang S, Lerut J, Zhuang L, Li QY, et al. Alpha-Fetoprotein and (18)F-FDG Standard Uptake Value Predict Tumor Recurrence After Liver Transplantation for Hepatocellular Carcinoma With Portal Vein Tumor Thrombosis: Preliminary Experience. *Hepatob Pancreat Dis Int* (2020) 19(3):229–34. doi: 10.1016/j.hbpd.2020.03.009
- Assalino M, Terraz S, Grat M, Lai Q, Vachharajani N, Gringeri E, et al. Liver Transplantation for Hepatocellular Carcinoma After Successful Treatment of Macrovascular Invasion - A Multi-Center Retrospective Cohort Study. *Transpl Int* (2020) 33(5):567–75. doi: 10.1111/tri.13586
- 114. Soin AS, Bhangui P, Kataria T, Baijal SS, Piplani T, Gautam D, et al. Experience With LDLT in Patients With Hepatocellular Carcinoma and Portal Vein Tumor Thrombosis Postdownstaging. *Transplantation* (2020) 104(11):2334–45. doi: 10.1097/TP.000000000003162
- 115. Jeng KS, Huang CC, Chung CS, Lin CK, Teng CJ, Shueng PW, et al. Transplantation After Successful Downstaging by Multimodal Treatments of American Joint Committee on Cancer Stage IIIB Hepatocellular Carcinoma With Portal Vein Thrombi: A Case Report. *Transplant Proc* (2018) 50(9):2882–4. doi: 10.1016/j.transproceed.2017.11.081
- 116. Levi Sandri GB, Ettorre GM, Colasanti M, De Werra E, Masciana G, Ferraro D, et al. Hepatocellular Carcinoma With Macrovascular Invasion Treated With Yttrium-90 Radioembolization Prior to Transplantation. *Hepatob Surg Nutr* (2017) 6(1):44–8. doi: 10.21037/hbsn.2017.01.08
- 117. Lee KW, Suh SW, Choi Y, Jeong J, Yi NJ, Kim H, et al. Macrovascular Invasion Is Not an Absolute Contraindication for Living Donor Liver Transplantation. *Liver Transpl* (2017) 23(1):19–27. doi: 10.1002/lt.24610
- 118. Jeong Y, Shin MH, Yoon SM, Song GW, Kim KH, Ahn CS, et al. Liver Transplantation After Transarterial Chemoembolization and Radiotherapy for Hepatocellular Carcinoma With Vascular Invasion. J Gastrointest Surg (2017) 21(2):275–83. doi: 10.1007/s11605-016-3302-0
- 119. Choi HJ, Kim DG, Na GH, Hong TH, Bae SH, You YK, et al. The Clinical Outcomes of Patients With Portal Vein Tumor Thrombi After Living Donor Liver Transplantation. *Liver Transpl* (2017) 23(8):1023–31. doi: 10.1002/lt.24782
- 120. Han DH, Joo DJ, Kim MS, Choi GH, Choi JS, Park YN, et al. Living Donor Liver Transplantation for Advanced Hepatocellular Carcinoma With Portal Vein Tumor Thrombosis After Concurrent Chemoradiation Therapy. *Yonsei Med J* (2016) 57(5):1276–81. doi: 10.3349/ymj.2016.57.5.1276
- 121. Ettorre GM, Santoro R, Puoti C, Sciuto R, Carpanese L, Antonini M, et al. Short-Term Follow-Up of Radioembolization With Yttrium-90 Microspheres Before Liver Transplantation: New Perspectives in Advanced Hepatocellular Carcinoma. *Transplantation* (2010) 90(8):930–1. doi: 10.1097/TP.0b013e3181f10f04
- 122. Zhou Q, Wang Y, Zhou X, Peng B, Yang J, Liang L, et al. Prognostic Analysis for Treatment Modalities in Hepatocellular Carcinomas With Portal Vein Tumor Thrombi. Asian Pac J Cancer Prev (2011) 12(11):2847–50.
- 123. Wang XZ, Song SH, Teng F, Wang GH, Guo WY, Shi XM, et al. A Single-Center Retrospective Analysis of Liver Transplantation on 255 Patients with Hepatocellular Carcinoma. *Clinical Transplantation* (2010) 24(6):752–7. doi: 10.1111/j.1399-0012.2009.01172.x
- 124. Xu X, Zheng SS, Liang TB, Wang WL, Jin J, Shen Y, et al. Orthotopic Liver Transplantation for Patients With Hepatocellular Carcinoma Complicated by Portal Vein Tumor Thrombi. *Hepatob Pancreat Dis Int* (2004) 3(3):341–4.
- 125. Ettorre GM, Levi Sandri GB, Santoro R, Lepiane P, Colasanti M, Vennarecci G. Bridging and Downstaging to Transplantation in Hepatocellular Carcinoma. *Future Oncol (London England)* (2014) 10(15 Suppl):61–3. doi: 10.2217/fon.14.226
- 126. Chapman WC, Majella Doyle MB, Stuart JE, Vachharajani N, Crippin JS, Anderson CD, et al. Outcomes of Neoadjuvant Transarterial Chemoembolization to Downstage Hepatocellular Carcinoma Before Liver Transplantation. Ann Surg (2008) 248(4):617–25. doi: 10.1097/SLA. 0b013e31818a07d4
- 127. Zhu AX, Finn RS, Edeline J, Cattan S, Ogasawara S, Palmer D, et al. Pembrolizumab in Patients With Advanced Hepatocellular Carcinoma Previously Treated With Sorafenib (KEYNOTE-224): A Non-Randomised,

Open-Label Phase 2 Trial. Lancet Oncol (2018) 19(7):940-52. doi: 10.1016/ S1470-2045(18)30351-6

- 128. El-Khoueiry AB, Sangro B, Yau T, Crocenzi TS, Kudo M, Hsu C, et al. Nivolumab in Patients With Advanced Hepatocellular Carcinoma (CheckMate 040): An Open-Label, Non-Comparative, Phase 1/2 Dose Escalation and Expansion Trial. *Lancet* (2017) 389(10088):2492–502. doi: 10.1016/S0140-6736(17)31046-2
- 129. Finn RS, Ryoo BY, Merle P, Kudo M, Bouattour M, Lim HY, et al. Pembrolizumab As Second-Line Therapy in Patients With Advanced Hepatocellular Carcinoma in KEYNOTE-240: A Randomized, Double-Blind, Phase III Trial. J Clin Oncol (2020) 38(3):193–202. doi: 10.1200/ JCO.19.01307
- Yau T, Park JW, Finn RS, Cheng AL, Mathurin P, Edeline J, et al. LBA38_PR
 CheckMate 459: A Randomized, Multi-Center Phase III Study of Nivolumab (NIVO) vs Sorafenib (SOR) as First-Line (1L) Treatment in Patients (Pts) With Advanced Hepatocellular Carcinoma (aHCC). Ann Oncol (2019) 30:v874–5. doi: 10.1093/annonc/mdz394.029
- 131. Voron T, Colussi O, Marcheteau E, Pernot S, Nizard M, Pointet AL, et al. VEGF-A Modulates Expression of Inhibitory Checkpoints on CD8+ T Cells in Tumors. J Exp Med (2015) 212(2):139–48. doi: 10.1084/jem.20140559
- 132. Motz GT, Santoro SP, Wang LP, Garrabrant T, Lastra RR, Hagemann IS, et al. Tumor Endothelium FasL Establishes a Selective Immune Barrier Promoting Tolerance in Tumors. *Nat Med* (2014) 20(6):607–15. doi: 10.1038/nm.3541
- 133. Roland CL, Dineen SP, Lynn KD, Sullivan LA, Dellinger MT, Sadegh L, et al. Inhibition of Vascular Endothelial Growth Factor Reduces Angiogenesis and Modulates Immune Cell Infiltration of Orthotopic Breast Cancer Xenografts. *Mol Cancer Ther* (2009) 8(7):1761–71. doi: 10.1158/1535-7163.MCT-09-0280
- Hegde PS, Wallin JJ, Mancao C. Predictive Markers of Anti-VEGF and Emerging Role of Angiogenesis Inhibitors as Immunotherapeutics. Semin Cancer Biol (2018) 52(Pt 2):117–24. doi: 10.1016/j.semcancer.2017.12.002
- 135. Wallin JJ, Bendell JC, Funke R, Sznol M, Korski K, Jones S, et al. Atezolizumab in Combination With Bevacizumab Enhances Antigen-Specific T-Cell Migration in Metastatic Renal Cell Carcinoma. Nat Commun (2016) 7:12624. doi: 10.1038/ncomms12624
- 136. Ferrara N, Hillan KJ, Novotny W. Bevacizumab (Avastin), a Humanized Anti-VEGF Monoclonal Antibody for Cancer Therapy. *Biochem Biophys Res Commun* (2005) 333(2):328–35. doi: 10.1016/j.bbrc.2005.05.132

- 137. Siegel AB, Cohen EI, Ocean A, Lehrer D, Goldenberg A, Knox JJ, et al. Phase II Trial Evaluating the Clinical and Biologic Effects of Bevacizumab in Unresectable Hepatocellular Carcinoma. J Clin Oncol (2008) 26(18):2992– 8. doi: 10.1200/JCO.2007.15.9947
- 138. Boige V, Malka D, Bourredjem A, Dromain C, Baey C, Jacques N, et al. Efficacy, Safety, and Biomarkers of Single-Agent Bevacizumab Therapy in Patients With Advanced Hepatocellular Carcinoma. *Oncologist* (2012) 17 (8):1063–72. doi: 10.1634/theoncologist.2011-0465
- 139. Finn RS, Zhu AX. Targeting Angiogenesis in Hepatocellular Carcinoma: Focus on VEGF and Bevacizumab. *Expert Rev Anticancer Ther* (2009) 9 (4):503–9. doi: 10.1586/era.09.6
- 140. Chen DS, Hurwitz H. Combinations of Bevacizumab With Cancer Immunotherapy. Cancer J (Sudbury Mass) (2018) 24(4):193–204. doi: 10.1097/ PPO.000000000000327
- 141. Hsu CH, Lee MS, Lee KH, Numata K, Stein S, Verret W, et al. LBA7 -Randomised Efficacy and Safety Results for Atezolizumab (Atezo) + Bevacizumab (Bev) in Patients (Pts) With Previously Untreated, Unresectable Hepatocellular Carcinoma (HCC). Ann Oncol (2019) 30:ix187.
- 142. Finn RS, Qin S, Ikeda M, Galle PR, Ducreux M, Kim TY, et al. Atezolizumab Plus Bevacizumab in Unresectable Hepatocellular Carcinoma. N Engl J Med (2020) 382(20):1894–905. doi: 10.1056/NEJMoa1915745

Conflict of Interest: The authors declare that the research was conducted in the absence of any commercial or financial relationships that could be construed as a potential conflict of interest.

Publisher's Note: All claims expressed in this article are solely those of the authors and do not necessarily represent those of their affiliated organizations, or those of the publisher, the editors and the reviewers. Any product that may be evaluated in this article, or claim that may be made by its manufacturer, is not guaranteed or endorsed by the publisher.

Copyright © 2021 Luo, Li, Ding and Zheng. This is an open-access article distributed under the terms of the Creative Commons Attribution License (CC BY). The use, distribution or reproduction in other forums is permitted, provided the original author(s) and the copyright owner(s) are credited and that the original publication in this journal is cited, in accordance with accepted academic practice. No use, distribution or reproduction is permitted which does not comply with these terms.