

Contents lists available at ScienceDirect

Clinical Neurophysiology Practice

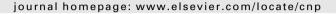



Review article

Characteristics and clinical significance of delta brushes in the EEG of premature infants



Kimberley Whitehead a,*, Ronit Pressler b,c, Lorenzo Fabrizi a

- ^a Department of Neuroscience, Physiology and Pharmacology, University College London, London, United Kingdom
- ^b Department of Clinical Neurophysiology, Great Ormond Street Hospital, London, United Kingdom
- ^c Department of Clinical Neuroscience, UCL Great Ormond Street Institute for Child Health, London, United Kingdom

ARTICLE INFO

Article history: Received 16 September 2016 Received in revised form 10 November 2016 Accepted 18 November 2016 Available online 5 December 2016

Keywords: Delta brushes Spontaneous activity transients Neonatal EEG

ABSTRACT

Delta brushes are the hallmark of the EEG of premature infants. They are readily recognisable because of their characteristic appearance and are a key marker of neural maturation. However they are sometimes inconsistently described in the literature making identification of abnormalities challenging. The goal of this review is to provide an overview of research findings on this topic in the last five decades. Firstly, the characteristic features of delta brushes are described, including the developmental trajectory of their incidence and how they are modulated by vigilance state in normal neonates. Secondly, their clinical significance is discussed including how abnormalities in their incidence or appearance indicate particular pathophysiology. We propose that (i) the effect of age and vigilance state on the frequency, amplitude and topography of delta brushes, and (ii) heterogeneity within the cohorts of 'normal' premature infants studied, may explain the very variable descriptions of delta brush characteristics in the literature. By explicitly taking these factors into consideration to explain delta brush variability, the presented summary facilitates the clinical electrodiagnostic and prognostic use of delta brush abnormalities as a biomarker.

© 2016 International Federation of Clinical Neurophysiology. Published by Elsevier B.V. This is an open access article under the CC BY-NC-ND license (http://creativecommons.org/licenses/by-nc-nd/4.0/).

Contents

1.	Definition and characteristics (Table 1)					
	1.1.	Slow frequency component	13			
	1.2.	Fast frequency component	13			
	1.3.	Incidence	14			
	1.4.	Topographical distribution	14			
2.	Elicite	d delta brushes	14			
3.	Clinica	Clinical significance of delta brushes (Table 2)				
	3.1.	Acute-stage abnormality: depressed EEG	15			
	3.2.	Chronic-stage abnormality: dysmaturity	16			
	3.3.	Chronic stage abnormality: disorganised EEG	16			
	3.4.	The effect of prematurity, alone, on delta brush characteristics	16			
4.	Conclusion					
	Confli	Conflict of interest				
	Ackno	wledgements	17			
	Refere	ences	17			

E-mail addresses: k.whitehead@ucl.ac.uk (K. Whitehead), r.pressler@ucl.ac.uk (R. Pressler), l.fabrizi@ucl.ac.uk (L. Fabrizi).

^{*} Corresponding author.

Table 1Characteristics of delta brushes according to post-menstrual age.

PMA (weeks)	24-27	28-30	31-32	33-34	35-36	37–38	39-40
Incidence	+/_	++	++	+++	++	+	+/-
Frequency of delta wave	<1 Hz	<1 Hz	≤2 Hz	≤2 Hz	≤2 Hz	≤2 Hz	≤2 Hz
Amplitude of delta wave	++	+++	+++	++	++	+	+
Peak fast frequency	12-14 Hz	14-16 Hz	14-20 Hz	16-20 Hz	16-20 Hz	10-15 Hz	10-15 Hz
Topography	Diffuse; central	Diffuse; central	Diffuse; central; temporal-occipital	Diffuse; central; temporal-occipital	Temporal occipital > central	Temporal- occipital	Temporal- occipital
Effect of vigilance state	AS > Wake > QS	AS > Wake > QS	AS > Wake > QS	QS > Wake = AS	QS > Wake = AS	QS mainly	QS only

PMA = post-menstrual age; AS = active sleep; QS = quiet sleep.

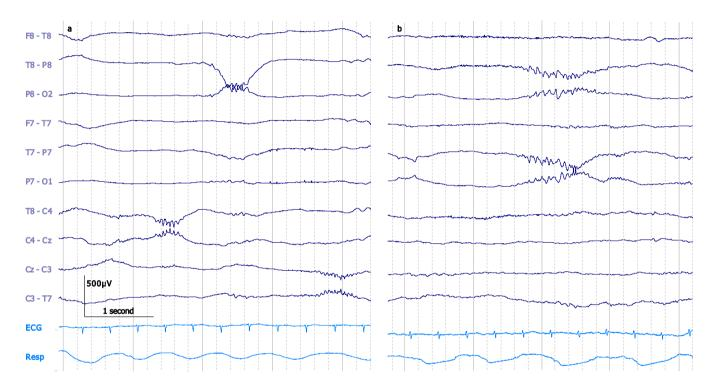

Fig. 1. a: Pericentral and posterior temporal delta brushes in a 29 + 6 weeks PMA neonate during quiet sleep. b: Bilateral posterior temporal delta brush in a 34 + 6 weeks PMA neonate during active sleep. Both traces: bipolar montage. 30 μV/mm. 0.1–70 Hz bandpass; 50 Hz notch filter.

1. Definition and characteristics (Table 1)

The neonatal EEG is strikingly different from the EEG recorded in later infancy; it presents a range of distinctive features which change rapidly with maturation. The hallmark of the premature neonatal EEG is the delta brush; review of their incidence and appearance is an important part of the clinical neurophysiological assessment of hospitalised infants. In this review we will refer to the age of the infants in terms of post-menstrual age (PMA) which is gestational age measured from the time of the last menstrual period + postnatal age (Tsuchida et al., 2013).

1.1. Slow frequency component

Delta brushes are transient patterns characterised by a slow delta wave with superimposed fast activity. The underlying slow activity is up to 1.5 Hz with a lower threshold variously stated as 0.3 Hz (Volpe, 1995; André et al., 2010; Noachtar et al., 1999; Scher, 2006), 0.5 Hz (D'Allest and André, 2002) or 0.8 Hz (Tharp et al., 1981). The frequency of the slow activity increases with

advancing PMA, but remains within the delta range, reaching 1–2 Hz by 32–34 weeks (D'Allest and André, 2002; André et al., 2010). The duration of delta brush activity is from 0.5 s to an upper limit of between 1.5 s (Conde et al., 2005) and 5 s from 31 weeks (Radvanyi-Bouvet et al., 1987). The amplitude of the delta wave ranges from 50 μ V to an upper limit of 250–300 μ V (Lamblin et al., 1999; André et al., 2010; Tsuchida et al., 2013) and peaks in amplitude at 30–31 weeks (D'Allest and André, 2002) before decreasing with age.

1.2. Fast frequency component

The delta wave of a delta brush has a superimposed set of fast frequencies, usually on a steeply ascending slope (Tolonen et al., 2007; Watanabe et al., 1999; Conde et al., 2005; Fig. 1b). This over-riding fast activity has been heterogeneously quantified as 8–20 Hz (Tharp et al., 1981; Biagioni et al., 1994), 8–22 Hz (Lombroso, 1979), 8–25 Hz (Milh et al., 2007), 10–20 Hz (Scher, 2006; Boylan, 2007), 14–24 Hz (Goldie et al., 1971), 18–22 Hz (Volpe, 1995; Koszer et al., 2006), >8 Hz (Lamblin et al., 1999;

André et al., 2010) or as 'alpha-beta' which implies 8-30 Hz (Hellström-Westas and Rosén, 2010). The standardised neonatal EEG terminology of the American Clinical Neurophysiology Society (Tsuchida et al., 2013) defines the over-riding fast activity as being 8–12 Hz or 18–22 Hz, but references Lamblin et al.'s (1999) French language paper, which only specifies that the superimposed fast activity is >8 Hz. Spectral decomposition of neonatal EEG bursts reveals a rapid fall-off in power above 24 Hz (Myers et al., 2012) suggesting that frequencies above 24 Hz are not present to a significant extent, although minimal gamma-range frequencies are possible (Milh et al., 2007).

The peak frequency in the delta brush fast activity band increases from 12–14 Hz at 27 weeks, 14–16 Hz at 28–32 weeks (Anderson et al., 1985), peaking at 16–20 Hz at 32–35 weeks (Niedermeyer, 2005) and falling to 10–15 Hz from 36 weeks (Volpe, 1995; Niedermeyer, 2005). The frequency of fast activity is also affected by vigilance state: bursts during quiet sleep have a slightly lower peak frequency (Myers et al., 2012).

The amplitude of the superimposed fast activity is at least $10\text{--}20\,\mu\text{V}$ (Lombroso, 1979; Conde et al., 2005) reaching up to $60\,\mu\text{V}$ (Lamblin et al., 1999; André et al., 2010; Scher, 2006) or occasionally $100\,\mu\text{V}$ (Tharp et al., 1981). Again, amplitude varies according to post-menstrual age; Volpe (1995) observes particularly high voltages at 34–35 weeks.

1.3. Incidence

Delta brushes can be present from 24 weeks (Tsuchida et al., 2013; Hahn and Tharp, 2005) but are usually seen from 28-30 weeks (Lamblin et al., 1999; Boylan et al., 2008; Niedermeyer, 2005; Vecchierini et al., 2007). Their peak incidence is at 32-35 weeks (Boylan et al., 2008; Hahn and Tharp, 2005; Lamblin et al., 1999; D'Allest and André, 2002; André et al., 2010; Hahn and Tharp, 2005) and they disappear between 38 and 42 weeks (Koszer et al., 2006; Hahn and Tharp, 2005; Boylan et al., 2008). During early prematurity they are more frequent during active than quiet sleep. From 29 to 34 weeks this changes and delta brushes are more frequent, and of higher amplitude, in quiet than active sleep (Goldie et al., 1971; Lombroso, 1979; Watanabe and Iwase, 1972; Scher, 2006; Koszer et al., 2006; Tharp et al., 1981; André et al., 2010). At later post-menstrual ages (34-42 weeks), although scattered delta brushes may be present during active sleep and wakefulness, quiet sleep is the only state in which they are prominent (Goldie et al., 1971; D'Allest and André, 2002; Niedermeyer, 2005; Statz et al., 1982). In general, the reduction of delta brush occurrence correlates with the emergence of clear vigilance state differentiation (Colonnese et al.,

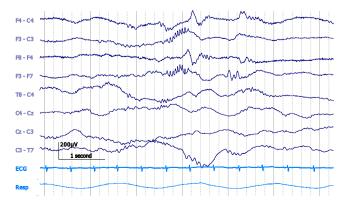

Fig. 2. Frontal delta brush in 34 + 5 PMA neonate during active sleep. Bipolar montage. $20 \,\mu\text{V/mm}$. DC-70 Hz bandpass; $50 \,\text{Hz}$ notch filter.

2010; Mirmiran et al., 2003), suggesting a relationship between these two developmental features.

Delta brushes can also occur during wakefulness, but have been scarcely reported, probably because premature infants only spend 2–4% of their time in this vigilance state (Curzi-Dascalova et al., 1993). A single study reports that the frequency of delta brushes during wakefulness is more than during quiet sleep but less than during active sleep until 33 weeks. From 34 to 42 weeks, delta brushes occur during wakefulness as often as during active sleep (Watanabe and Iwase, 1972).

1.4. Topographical distribution

Several authors have gone beyond assessing overall incidence of delta brushes across post-menstrual age and have described the peak incidence of particular delta brush topographies. Delta brushes are diffuse (Lamblin et al., 1999) or prominent pericentrally between 29-34 weeks (Volpe, 1995; Boylan, 2007), involving also temporal-occipital regions from 30-34 weeks (D'Allest and André, 2002; Hahn and Tharp, 2005; Arichi et al., 2016; André et al., 2010; Tolonen et al., 2007) (Fig. 1a and b). From 36 weeks, when delta brushes are starting to reduce overall, the pericentral topography is absent or extremely scarce (Volpe, 1995; Watanabe and Iwase, 1972). Meanwhile, temporal and occipital delta brushes persist until full-term age (37-42 weeks). Delta brushes in the frontal regions are the least common (Milh et al., 2007; Watanabe and Iwase, 1972; Whitehead et al., 2016), but occasionally occur up until 36 weeks (Watanabe and Iwase, 1972) (Fig. 2). Delta brush topographies can have specific frequency characteristics: pericentral delta brushes have a higher mean overriding fast frequency compared to other locations between 27 and 32 weeks (Anderson et al., 1985).

Only two studies have described differences in delta brush topography between vigilance states (Watanabe and Iwase, 1972; Whitehead et al., 2016). However, a fuller quantification of their topographic distribution may facilitate the monitoring of neurophysiological mechanisms for brain development (Myers et al., 2012). Between 31 and 42 weeks, temporal-occipital delta brushes are the most common topography during wakefulness and active sleep while pericentral delta brushes, when present, are mostly seen during quiet sleep (Whitehead et al., 2016; Watanabe and Iwase, 1972). Between 33 and 38 weeks, occipital delta brushes are the type least enhanced by quiet sleep (Watanabe and Iwase, 1972).

Delta brushes are usually considered as static events; few studies have addressed their propagation dynamics. They have been characterised as occurring asynchronously in homologous areas of the two hemispheres (Hahn and Tharp, 2005) or as local events that have a tendency to spread (Khazipov and Luhmann, 2006). Spontaneous activity transients (SATs), a term that encompasses delta brushes but also other mixed-frequency activity bursts, appear to propagate from temporal-occipital to frontal areas according to onset times at different EEG derivations (Vanhatalo et al., 2005; Vanhatalo and Kaila, 2010). Overall, SATs are found to be focal in premature neonates and to develop, towards full-term age, into a partially synchronous activity that involves both hemispheres (Tolonen et al., 2007).

2. Elicited delta brushes

Delta brushes occur spontaneously, but can also be triggered by peripheral sensory stimuli. The topography of stimulated delta brushes has been shown to coarsely relate to stimulus modality. In neonates <35 weeks, visual stimuli elicit occipital delta brushes (Colonnese et al., 2010) and auditory stimuli evoke mid-temporal

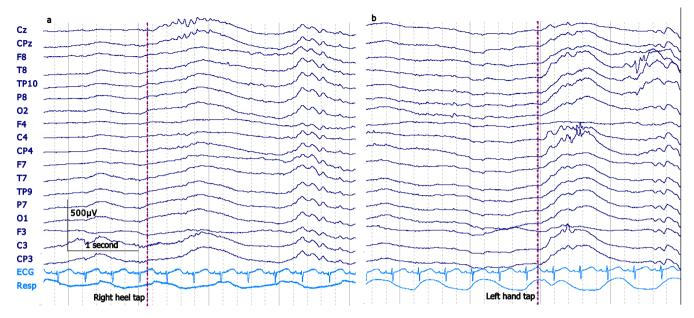

Fig. 3. Elicited delta brushes in a 32 + 5 weeks PMA neonate during active sleep seen at the midline following right heel tap (a) and predominantly at the contralateral midcentral electrodes following a left palm tap (b). Both traces: Fz reference montage. 25 µV/mm. DC-70 Hz bandpass; 50 Hz notch filter.

Table 2 Delta brush abnormalities and their significance

Detta brush abhormances and their significance.				
Delta brush abnormality	Possible significance of delta brush abnormality			
+ add-on features	significance of add-on features			
Absence or attenuation of alpha-beta frequencies, including delta brushes	Unclear clinical significance Acute-stage abnormality			
+ loss of theta frequencies	Poorer prognosis			
Incidence of delta brushes ≥2 weeks immature for PMA	Unclear clinical significance Chronic-stage dysmature abnormality: most associated with cognitive impairment			
+ follows >3 weeks acute EEG depression	Poorer prognosis			
+ >4 weeks dysmature	Poorer prognosis			
+ presence of seizures	Not predictive of poor outcome			
+<37 weeks PMA	Interpret with caution, especially if <2. weeks			
Deformed delta brushes	Unclear clinical significance			

are expected

+ >4 weeks postnatal age

+ pronounced anterior spread + temporal sawtooth waves or delta brushes past the age at which they

Reduced amplitude 8-20 Hz compared to normal values Effect of prematurity, especially if born <29 weeks: unclear clinical

Chronic-stage disorganised

white matter damage

Poorer prognosis

abnormality: most associated with

Associated with higher PVL grade

Strengthens clinical suspicion of

abnormal maturational process

significance

PMA = post-menstrual age.

delta brushes (Chipaux et al., 2013). At 29-31 weeks, stroking the hand or foot elicits pericentral delta brushes preferentially located at the contralateral mid-central or vertex electrode respectively (Milh et al., 2007). Preliminary data obtained by our own group using tap stimulation indicate that delta brushes with the same somatotopic pattern can also be seen at 32-33 weeks (Fig. 3) (unpublished). Noxious heel lances can elicit delta brushes at the mid-temporal regions (Fabrizi et al., 2011) from 28 weeks; this activity is replaced by a mature vertex evoked potential between 32 and 35 weeks (Hartley et al., 2016; Fabrizi et al., 2011).

3. Clinical significance of delta brushes (Table 2)

Because delta brushes are a prominent feature of the EEG in premature neonates, deviation from their normal developmental trajectory and untimely absence or presence facilitate the recognition of aberrant EEG patterns and is diagnostically and prognostically useful (Table 2). EEG abnormalities can be separated into acute stage and chronic stage abnormalities.

3.1. Acute-stage abnormality: depressed EEG

EEG depression includes attenuated faster activity, as well as decreased continuity, and is often defined as an acute-stage EEG abnormality (Okumura et al., 2002). After a brain insult, alphabeta rhythms like those in delta brushes are initially reduced. This is followed, in the most abnormal cases, with loss of theta rhythms, leaving only delta waves (Watanabe et al., 1999). Mild EEG depression suggests suboptimal clinical outcome when it lasts for over three weeks and/or is followed by an EEG with an immature appearance considering the neonate's post-menstrual age (Hayakawa et al., 1997). Acute-stage EEG abnormalities are seen in 65% of neonates with periventricular leukomalacia and are most specific (less false positives) if seen from postnatal day 5 (Okumura et al., 1999).

As delta brushes are an abundant feature of normal EEGs in premature neonates, their absence facilitates the recognition of a depressed EEG (Holmes and Lombroso, 1993). A low voltage pattern without delta brushes was found to be associated with major neurological sequelae in 4/5 infants. Conversely, in infants with the same pattern overlaid with some normal features, such as delta brushes, this was not predictive of outcome. For example, while 7/23 neonates had major sequelae, a further 7/23 (i.e. exactly the same proportion) developed normally (Tharp et al., 1981). There is a trend towards a greater incidence of delta brushes in premature neonates who had normal outcome but this only reached statistical significance in EEGs at 33-34 weeks (Biagioni et al., 1994). A diminished incidence of delta brushes in neonates with major ultrasound lesions is observed in the first week of life; this reduced occurrence of delta brushes is most marked in neonates born at 31–32 weeks in whom this finding persists until 36 weeks (Conde et al., 2005). A further study found that in 4/5 neonates with later cognitive impairment, EEG maturation had arrested between 28 and 34 weeks, including absence of the expected increase in delta brushes during this developmental period (Hayakawa et al., 1997). The absence of delta brushes in EEGs recorded at 33–34 weeks is seen almost exclusively in infants who died or had abnormal sequelae but typically in combination with other grossly abnormal EEG features (Tharp et al., 1981). However, when delta brushes are absent at ages at which they are expected, some authors caution against necessarily interpreting this as abnormal (Boylan et al., 2008).

3.2. Chronic-stage abnormality: dysmaturity

EEGs are defined as dysmature if they present patterns which are at least 2 weeks immature for the neonate's post-menstrual age (Holmes and Lombroso, 1993; André et al., 2010; Tsuchida et al., 2013; Hahn and Tharp, 2005) and this is considered a chronic-stage EEG abnormality (Watanabe et al., 1999). The number of delta brushes is one of the features used as a benchmark to determine EEG maturity. Normative values for delta brush incidence have been proposed (Lombroso, 1979; Watanabe and Iwase, 1972) to quantify the degree of abnormality (Holmes and Lombroso, 1993). Despite this, some authors argue that dysmaturity is difficult to ascertain in infants <37 weeks because the normal EEG during prematurity is more variable than at full-term age (Tharp, 1990). Most studies which refer to delta brushes assess absolute number or proportion of bursts containing fast activity. The amplitude of the underlying delta wave (Biagioni et al., 1994; Conde et al., 2005) and the over-riding fast (Biagioni et al., 1994) do not correlate with the presence of major ultrasound lesions or clinical outcome and are therefore not used as markers of maturity.

The presence of prominent delta brushes during quiet and active sleep in term-age neonates is considered 'mildly abnormal' and requires a follow-up EEG (Tharp, 1990). Persistent EEG dysmaturity in neonates, over serial recordings, is believed to indicate cortical (rather than white matter) injury and correlates with poor

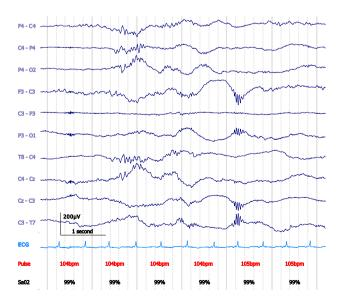

Fig. 4. Dysmature EEG with profuse delta brushes in a 37 + 3 weeks PMA neonate (day 1 of life) with intracerebral haemorrhage and right central-parietal seizures, prior to the establishment of sleep cycling. No psychoactive medications had yet been administered. At day 10, dysmaturity was still present. The neonate had a normal outcome at 2 years of age. Bipolar montage. 15 μ V/mm. 0.1–70 Hz bandpass; 50 Hz notch filter.

cognitive outcome (Lombroso, 1985; Holmes and Lombroso, 1993; Okumura et al., 2002) with a positive correlation between severity of dysmaturity and severity of outcome (Karch et al., 1981; Biagioni et al., 1996). The presence of severe dysmaturity has a high specificity (93.8%) but a low sensitivity (50%) for mild or severe neurological abnormalities at ≥12 months (Biagioni et al., 1996). All five neonates with later cognitive impairment had delta brushes after 39 weeks along with other features of dysmaturity (Hayakawa et al., 1997). Using delta brush incidence, alongside three other EEG measures, to assess dysmaturity, 83% of neonates with bronchopulmonary dysplasia associated with a dysmature EEG at 37-42 weeks had a poor outcome, compared to 23% with normal EEGs (Hahn and Tharp, 1990). On the other hand, EEG dysmaturity has been followed by normal outcome, but in only one study of three subjects (Tharp et al., 1981). The absence of all chronic-stage abnormalities in neonates born between 25 and 32 weeks is associated with entirely normal (92%) or borderline (6%) mental development (Okumura et al., 2002).

EEG burst rate peaks at a later age in neonates with hypoxic ischemic encephalopathy (HIE) compared to controls (Ranasinghe et al., 2015) but dysmaturity in full-term neonates with HIE can be associated with normal outcome (Holmes et al., 1982). Also in neonates with seizures, there is no relationship between EEG dysmaturity and outcome (Fig. 4) (Lombroso and Holmes, 1993), possibly because seizures can induce temporary dysmaturity of the background EEG (Lombroso, 1975).

3.3. Chronic stage abnormality: disorganised EEG

A pathological chronic-stage disorganised EEG presents abnormal morphology of background activities (Okumura et al., 2002). Deformed cog-shaped delta brushes are the most typical representation of this EEG abnormality (André et al., 2010; Watanabe et al., 1999; Tich et al., 2007; Kidokoro et al., 2006). They are defined as spindle-like, fast spiky wave bursts in the 13-20 Hz range (Kidokoro et al., 2006; André et al., 2010), they lack smoothness, their peak to peak amplitude is >400 μ V and they have a wider base than normal delta brushes (Tich et al., 2007). Their presence necessitates follow-up EEGs, in which EEG dysmaturity such as persistent delta brushes or temporal sawtooth waves, will strengthen the preliminary diagnosis of an abnormal maturational process (Tich et al., 2007).

The disorganised pattern of deformed delta brushes is observed most frequently between postnatal days 6-21 in neonates born at 28-33 weeks (Okumura et al., 1999). A disorganised EEG is more likely to be associated with normal cognitive development than a dysmature EEG but is closely related to periventricular leukomalacia (Okumura et al., 2002). In neonates with a disorganised pattern 43-93% have periventricular leukomalacia and develop cerebral palsy according to the severity of the EEG abnormality (Okumura et al., 2002; Okumura et al., 1999; Kidokoro et al., 2006), particularly if it persists beyond four weeks of postnatal age (Hayakawa et al., 1997; Watanabe et al., 1999). The anterior spread of the deformed delta brushes correlates with the degree of periventricular leukomalacia (Kidokoro et al., 2006). However, 'deformed' delta brushes are also observed in healthy pre-term neonates. In fact in the frontal regions there is no difference in the amount of 'deformed' delta brushes observed between healthy neonates and those with periventricular leukomalacia (Kidokoro et al., 2006).

3.4. The effect of prematurity, alone, on delta brush characteristics

Most authors summarise that there is little or no difference between the EEGs of infants born at term and normal infants grown to term after premature delivery (Volpe, 1995; Tsuchida et al., 2013), although spectral analysis has shown lower EEG

power in theta, alpha and beta bands for the prematurely born, while delta activity was comparable (Scher et al., 1992). Only one study specifically compared the characteristics of delta brushes in infants born very pre-term without major ultrasound lesions, with those in neonates of the same post-menstrual age who were born later (Conde et al., 2005). Delta brushes persisted for longer in infants born at <29 weeks and, in addition, the amplitude of the over-riding fast activity was reduced in those born <27 weeks. However, EEGs of neonates born at >29 weeks were no different from those of later-born control infants (Conde et al., 2005).

4. Conclusion

Delta brushes are the most well-known feature of the pre-term EEG. However, since the 1970s, there have been discrepancies between authors on key facts such as the age of their peak incidence and their most common topographies in normal neonates. This review highlights concordant findings in normal babies, while briefly summarising where authors differ. The effect of age and vigilance state on the frequency, amplitude and topography of delta brushes may explain their very variable descriptions in the literature. In addition, the wide variety of 'normal' findings in premature babies may arise from studies lacking the long-term follow-up necessary to establish that a baby is truly neurologically and cognitively normal (Biagioni et al., 1994). The second part of the review describes the clinical relevance of delta brushes. The clinical scenarios are discussed in which appreciation of delta brush abnormalities has been found to be diagnostically and/or prognostically useful. In summary, there is a large literature on delta brushes. Once delta brush variability is taken into consideration, their easy identification and striking abundance in the pre-term period makes them a viable biomarker of acute or chronic neurological impairment.

Conflict of interest

None.

Acknowledgements

We would like to thank Dr Janet Rennie, Dr Giles Kendall and Dr Sean Mathieson for sharing the neonatal case illustrated by Fig. 4. We would also like to thank the families who participated in our neonatal EEG research program and contributed to Figs. 1–3. This work was supported by the Medical Research Council (MR/L019248/1).

References

- Anderson, C.M., Torres, F., Faoro, A., 1985. The EEG of the early premature. Electroencephalogr. Clin. Neurophysiol. 60 (2), 95–105. http://dx.doi.org/ 10.1016/0013-4694(85)90015-X.
- André, M., Lamblin, M.-D., d'Allest, A.M., Curzi-Dascalova, L., Moussalli-Salefranque, F., Tich, S.N.T., Vecchierini-Blineau, M.-F., Wallois, F., Walls-Esquivel, E., Plouin, P., 2010. Electroencephalography in premature and full-term infants. Developmental features and glossary. Clin. Neurophysiol. 40 (2), 59–124. http://dx.doi.org/10.1016/j.neucli.2010.02.002.
- Arichi, T., Barone, G., Whitehead, K., Lee, A., Padormo, F., Edwards, D., Fabrizi, L., Identification of cortical generators of spontaneous activity in the preterm brain with EEG-fMRI. Poster 1992 Human Brain Mapping congress 2016. https://wwb.aievolution.com/hbm1601/index.cfm?do=abs.pubSearchAbstracts.
- Biagioni, E., Bartalena, L., Biver, P., Pieri, R., Cioni, G., 1996. Electroencephalographic dysmaturity in preterm infants: a prognostic tool in the early postnatal period. Neuropediatrics 27 (6), 311–316. http://dx.doi.org/10.1055/s-2007-973800.
- Biagioni, E., Bartalena, L., Boldrini, A., Cioni, G., Giancola, S., Ipata, A.E., 1994. Background EEG activity in preterm infants: correlation of outcome with selected maturational features. Electroencephalogr. Clin. Neurophysiol. 91 (3), 154–162. http://dx.doi.org/10.1016/0013-4694(94)90065-5.

- Boylan, G., Murray, D., Rennie, J., 2008. The normal EEG and aEEG. In: Rennie, J., Hagmann, C., Robertson, N. (Eds.), Neonatal Cerebral Investigation. second ed. Cambridge University Press.
- Boylan, G.B., 2007. Neurophysiology of the neonatal period. In: Pressler, R., Binnie, C., Cooper, R., Robinson, R. (Eds.), Neonatal and Paediatric Clinical Neurophysiology. Churchill Livingstone Elsevier.
- Chipaux, M., Colonnese, M.T., Mauguen, A., Fellous, L., Mokhtari, M., Lezcano, O., Milh, M., et al., 2013. Auditory stimuli mimicking ambient sounds drive temporal 'delta-brushes' in premature infants. PLoS ONE 8 (11), e79028. http://dx.doi.org/10.1371/journal.pone.0079028.
- Colonnese, M.T., Kaminska, A., Minlebaev, M., Milh, M., Bloem, B., Lescure, S., Moriette, G., Chiron, C., Ben-Ari, Y., Khazipov, R., 2010. A conserved switch in sensory processing prepares developing neocortex for vision. Neuron 67 (3), 480–498. http://dx.doi.org/10.1016/j.neuron.2010.07.015.
- Conde, J.R.C., de Hoyos, A.L.R., Martínez, E.D., Campo, C.G., Pérez, A.M., Borges, A.A. H., 2005. Extrauterine life duration and ontogenic EEG parameters in preterm newborns with and without major ultrasound brain lesions. Clin. Neurophysiol. 116 (12), 2796–2809. http://dx.doi.org/10.1016/j.clinph.2005.08.020.
- Curzi-Dascalova, L., Figueroa, J.M., Eiselt, M., Christova, E., Virassamy, A., Dàllest, A. M., Guimarâes, H., Gaultier, C., Dehan, M., 1993. Sleep state organization in premature infants of less than 35 weeks' gestational age. Pediatr. Res. 34 (5), 624–628. http://dx.doi.org/10.1203/00006450-199311000-00013.
- D'Allest, A.M., André, M., 2002. Electroencephalography. In: Hanson, M., Evrard, P., Rodeck, C., Lagercrantz, H. (Eds.), The Newborn Brain: Neuroscience and Clinical Applications. first ed. Cambridge University Press.
- Fabriži, L., Slater, R., Worley, A., Meek, J., Boyd, S., Olhede, S., Fitzgerald, M., 2011. A shift in sensory processing that enables the developing human brain to discriminate touch from pain. Curr. Biol. 21 (18), 1552–1558. http://dx.doi.org/10.1016/j.cub.2011.08.010.
- Goldie, L., Svedsen-Rhodes, U., Easton, J., Roberton, N.R.C., 1971. The development of innate sleep rhythms in short gestation infants. Dev. Med. Child Neurol. 13 (1), 40–50. http://dx.doi.org/10.1111/j.1469-8749.1971.tb03030.x.
- Hahn, J.S., Tharp, B.R., 1990. The dysmature EEG pattern in infants with bronchopulmonary dysplasia and its prognostic implications. Electroencephalogr. Clin. Neurophysiol. 76 (2), 106–113. http://dx.doi.org/10.1016/0013-4694(90)90208-2.
- Hahn, J.S., Tharp, B.R., 2005. Neonatal and Paediatric Encephalography. In: Aminoff Michael, J. (Ed.), Electrodiagnosis in Clinical Neurology. fifth ed. Elsevier.
- Hartley, C., Moultrie, F., Gursul, D., Hoskin, A., Adams, E., Rogers, R., Slater, R., 2016. Changing balance of spinal cord excitability and nociceptive brain activity in early human development. Curr. Biol. 26 (15). http://dx.doi.org/10.1016/j. cub.2016.05.054.
- Hayakawa, F., Okumura, A., Kato, T., Kuno, K., Watanabe, K., 1997. Disorganized patterns: chronic-stage EEG abnormality of the late neonatal period following severely depressed EEG activities in early preterm infants. Neuropediatrics 28 (5), 272–275. http://dx.doi.org/10.1055/s-2007-973713.
- Hayakawa, F., Okumura, A., Kato, T., Kuno, K., Watanabe, K., 1997. Dysmature EEG pattern in EEGs of preterm infants with cognitive impairment: maturation arrest caused by prolonged mild CNS depression. Brain Dev. 19 (2), 122–125. http://dx.doi.org/10.1016/S0387-7604(96)00491-3.
- Hellström-Westas, L., Rosén, I., 2010. Electroencephalography and amplitude-integrated EEG. In: Lagercrantz, H., Hanson, M., Ment, L., Peebles, D. (Eds.), The Newborn Brain: Neuroscience and Clinical Applications. second ed. Cambridge University Press.
- Holmes, G.L., Lombroso, C.T., 1993. Prognostic value of background patterns in the neonatal EEG. J. Clin. Neurophysiol. 10 (3), 323–352.
- Holmes, G., Rowe, J., Hafford, J., Schmidt, R., Testa, M., Zimmerman, A., 1982.

 Prognostic value of the electroencephalogram in neonatal asphyxia.

 Electroencephalogr. Clin. Neurophysiol. 53 (1), 60–72. http://dx.doi.org/10.1016/0013-4694(82)90106-7.
- Karch, D., Kindermann, E., Arnold, G., 1981. The prognostic significance of determining bioelectric brain maturity in newborn infants with perinatal complication. Klin. Padiatr. 193 (4), 301–304.
- Khazipov, R., Luhmann, H.J., 2006. Early patterns of electrical activity in the developing cerebral cortex of humans and rodents. Trends Neurosci. 29 (7), 414–418. http://dx.doi.org/10.1016/j.tins.2006.05.007.
- Kidokoro, H., Okumura, A., Watanabe, K., 2006. Abnormal brushes in preterm infants with periventricular leukomalacia. Neuropediatrics 37 (5), 265–268. http://dx.doi.org/10.1055/s-2006-924614.
- Koszer, S.E., Moshé, S.L., Holmes, G.L., 2006. Visual analysis of the neonatal electroencephalogram. In: Holmes, G.L., Moshé, S.L., Royden Jones, H., Jr. (Eds.), Clinical Neurophysiology of Infancy, Childhood, and Adolescence. Butterworth Heinemann Elsevier.
- Lamblin, M.-D., André, M., Challamel, M.J., Curzi-Dascalova, L., d'Allest, A.M., De Giovanni, E., Moussalli-Salefranque, F., et al., 1999. Électroencéphalographie du nouveau-né prématuré et à terme. Aspects maturatifs et glossaire. Clin. Neurophysiol. 29 (2), 123–219. http://dx.doi.org/10.1016/S0987-7053(99) 80051-3.
- Lombroso, C.T., 1975. Neurophysiological observations in diseased newborns. Biol. Psychiatry 10 (5), 527–558.
- Lombroso, C.T., 1979. Quantified electrographic scales on 10 pre-term healthy newborns followed up to 40–43 weeks of conceptional age by serial polygraphic recordings. Electroencephalogr. Clin. Neurophysiol. 46 (4), 460–474. http://dx.doi.org/10.1016/0013-4694(79)90147-0.
- Lombroso, C.T., Holmes, G.L., 1993. Value of the EEG in neonatal seizures. J. Epilepsy 6 (1), 39–70. http://dx.doi.org/10.1016/S0896-6974(05)80010-6.

- Lombroso, C.T., 1985. Neonatal polygraphy in full-term and premature infants: a review of normal and abnormal findings. J. Clin. Neurophysiol. 2 (2), 105–156.
- Milh, M., Kaminska, A., Huon, C., Lapillonne, A., Ben-Ari, Y., Khazipov, R., 2007. Rapid cortical oscillations and early motor activity in premature human neonate. Cereb. Cortex 17 (7), 1582–1594. http://dx.doi.org/10.1093/cercor/bhl069.
- Mirmiran, M., Maas, Y.G.H., Ariagno, R.L., 2003. Development of fetal and neonatal sleep and circadian rhythms. Sleep Med. Rev. 7 (4), 321–334.
- Myers, M.M., Grieve, P.G., Izraelit, A., Fifer, W.P., Isler, J.R., Darnall, R.A., Stark, R.I., 2012. Developmental profiles of infant EEG: overlap with transient cortical circuits. Clin. Neurophysiol. 123 (8), 1502–1511. http://dx.doi.org/10.1016/ i.clinph.2011.11.264.
- Niedermeyer, E., 2005. Maturation of the EEG: development of waking and sleep patterns. In: Neidermeyer, E., Lopes Da Silva, F. (Eds.), Electroencephalography: Basic Principles, Clinical Applications, and Related Fields. fifth ed. Lippincott Williams and Wilkins.
- Noachtar, S., Binnie, C., Ebersole, J., Mauguière, F., Sakamoto, A., Westmoreland, B., 1999. A glossary of terms most commonly used by clinical electroencephalographers and proposal for the report form for the EEG findings. In: Deuschl, G., Eisen, A. (Eds.), Recommendations for the Practice of Clinical Neurophysiology: Guidelines of the International Federation of Clinical Physiology (EEG Suppl. 52).
- Okumura, A., Hayakawa, F., Kato, T., Kuno, K., Watanabe, K., 1999. Positive rolandic sharp waves in preterm infants with periventricular leukomalacia: their relation to background electroencephalographic abnormalities. Neuropediatrics 30 (6), 278–282. http://dx.doi.org/10.1055/s-2007-973505.
- Okumura, A., Hayakawa, F., Kato, T., Kuno, K., Watanabe, K., 2002. Developmental outcome and types of chronic-stage EEG abnormalities in preterm infants. Dev. Med. Child Neurol. 44 (11), 729–734.
- Radvanyi-Bouvet, M.-F., de Bethmann, O., Monset-Couchard, M., Fazzi, E., 1987. Cerebral lesions in early prematurity: EEG prognostic value in the neonatal period. Brain Dev. 9 (4), 399–405. http://dx.doi.org/10.1016/S0387-7604(87)
- Ranasinghe, S., Or, G., Wang, E.Y., Levins, A., McLean, M.A., Niell, C.M., Chau, V., et al., 2015. Reduced cortical activity impairs development and plasticity after neonatal hypoxia ischemia. J. Neurosci. 35 (34), 11946–11959. http://dx.doi. org/10.1523/JNEUROSCI.2682-14.2015.
- Scher, M.S., 2006. Electroencephalography of the newborn: normal features. In: Holmes, G.L., Moshé, S.L., Royden Jones, H., Jr. (Eds.), Clinical Neurophysiology of Infancy, Childhood, and Adolescence. Butterworth Heinemann Elsevier.
- Scher, M.S., Steppe, D.A., Dahl, R.E., Asthana, S., Guthrie, R.D., 1992. Comparison of EEG sleep measures in healthy full-term and preterm infants at matched conceptional ages. Sleep 15 (5), 442–448.
- Statz, A., Dumermuth, G., Mieth, D., Duc, G., 1982. Transient EEG patterns during sleep in healthy newborns. Neuropediatrics 13 (3), 115–122.

- Tharp, B.R., 1990. Electrophysiological brain maturation in premature infants: an historical perspective. J. Clin. Neurophysiol. 7 (3), 302–314.
- Tharp, B.R., Cukier, F., Monod, N., 1981. The prognostic value of the electroencephalogram in premature infants. Electroencephalogr. Clin. Neurophysiol. 51 (3), 219–236. http://dx.doi.org/10.1016/0013-4694(81)
- Tich, S.N.T., d'Allest, A.M., Touzery de Villepin, A., de Belliscize, J., Walls-Esquivel, E., Salefranque, F., Lamblin, M.D., 2007. Pathological features of neonatal EEG in preterm babies born before 30 weeks of gestational age. Clin. Neurophysiol. 37 (5), 325–370. http://dx.doi.org/10.1016/j.neucli.2007.10.001.
- Tolonen, M., Palva, J.M., Andersson, S., Vanhatalo, S., 2007. Development of the spontaneous activity transients and ongoing cortical activity in human preterm babies. Neuroscience 145 (3), 997–1006. http://dx.doi.org/10.1016/j.neuroscience.2006.12.070.
- Tsuchida, T.N., Wusthoff, C.J., Shellhaas, R.A., Abend, N.S., Hahn, C.D., Sullivan, J.E., Nguyen, S., et al., 2013. American clinical neurophysiology society standardized EEG terminology and categorization for the description of continuous EEG monitoring in neonates: report of the American Clinical Neurophysiology Society Critical Care Monitoring Committee. J. Clin. Neurophysiol. 30 (2), 161–173. http://dx.doi.org/10.1097/WNP.0b013e3182872b24.
- Vanhatalo, S., Palva, M., Andersson, S., Rivera, C., Voipio, J., Kaila, K., 2005. Slow endogenous activity transients and developmental expression of K*-Cl-Cotransporter 2 in the immature human cortex. Eur. J. Neurosci. 22 (11), 2799–2804. http://dx.doi.org/10.1111/j.1460-9568.2005.04459.x.
- Vanhatalo, S., Kaila, K., 2010. Emergence of spontaneous and evoked electroencephalographic activity in the human brain. In: Lagercrantz, Hugo, Hugo, Mark Hanson, Ment, Laura, Peebles, Donald (Eds.), The Newborn Brain: Neuroscience and Clinical Applications. second ed. Cambridge University Press.
- Vecchierini, M.-F., André, M., d'Allest, A.M., 2007. Normal EEG of premature infants born between 24 and 30 weeks gestational age: terminology, definitions and maturation aspects. Clin. Neurophysiol. 37 (5), 311–323. http://dx.doi.org/ 10.1016/j.neucli.2007.10.008.
- Volpe, J., 1995. Specialised studies in the neurological evaluation. In: Neurology of the Newborn. third ed. W.B. Saunders Company.
- Watanabe, K., Iwase, K., 1972. Spindle-like fast rhythms in the EEGs of low-birthweight infants. Dev. Med. Child Neurol. 14 (3), 373–381. http://dx.doi.org/10.1111/j.1469-8749.1972.tb02603.x.
- Watanabe, K., Hayakawa, F., Okumura, A., 1999. Neonatal EEG: a powerful tool in the assessment of brain damage in preterm infants. Brain Dev. 21 (6), 361–372. http://dx.doi.org/10.1016/S0387-7604(99)00034-0.
- Whitehead, K., Laudiano-Dray, P., Meek, J., Fabrizi, L., Topography and function of spontaneous EEG transients in neonates is organised by vigilance state. Poster 1993 Human Brain Mapping congress 2016. https://ww5.aievolution.com/hbm1601/index.cfm?do=abs.pubSearchAbstracts.