



Spinal Dysraphisms: A New Anatomical–Clinicoradiological Classification

Amarnath Chellathurai¹ Gopinathan Kathirvelu² Philson J. Mukkada³ Kiruthika Rajendran¹
Rajashree Ramani¹

¹Department of Radiodiagnosis, Government Stanley Medical College, Chennai, Tamil Nadu, India

²Department of Radiodiagnosis, Government Kilpauk Medical College, Chennai, India

³Department of Radiodiagnosis, ACS Medical College, Chennai, India

Address for correspondence Amarnath Chellathurai, MD, FRCR, Department of Radiodiagnosis, Government Stanley Medical College, Chennai, 600001, Tamil Nadu, India (e-mail: amarrd02@yahoo.co.in).

Indian J Radiol Imaging 2021;31:809–829.

Abstract

Background Spinal dysraphisms refer to the congenital abnormalities of the spine and spinal cord due to aberrations in the processes of gastrulation, primary neurulation, and secondary neurulation. Embryology of many complex spinal dysraphisms are yet poorly understood and there is no agreeable anatomical–clinicoradiological classification with inclusion of recently documented and complex spinal dysraphisms.

Aims and Objectives The main objective of this study was to review the imaging features of spinal dysraphisms with a better understanding of embryological abnormalities and propose a new classification inclusive of all complex and unusual dysraphisms based on anatomical and clinicoradiological correlation.

Materials and Methods This was a retrospective single institutional observational study of 391 cases of spinal dysraphism for 10 years in our institution. Of 391 cases included in the study, 204 were males and 187 were females. Also, 123 cases belonged to the 0–6 months age group, 38 cases belonged to the 7–12 months age group, 156 belonged to the 1–5 years age group, 39 cases belonged to the 6–10 years age group, and 35 cases belonged to 10–20 years age group.

Results An anatomical–clinicoradiological analysis of cases yielded a high proportion of cases of spinal lipomas, including lipomyeloceles and lipomyelomeningoceles (31.3%) and posterior myelomeningocele (14.2%). Anterior myelocoele (0.2%), sacral chordoma (0.2%), and intrasacral meningocele (0.2%) formed the least proportion of cases. A new classification was proposed based on the analysis of acquired data.

Conclusion A structured approach in imaging spinal dysraphism is necessary for imaging evaluation in recent years. The proposed new classification based on clinicoradiological correlation and anatomic location is inclusive of unusual and complex dysraphisms.

Keywords

- ▶ spinal dysraphism
- ▶ embryology
- ▶ magnetic resonance imaging
- ▶ open spinal dysraphism
- ▶ closed spinal dysraphism

published online
January 11, 2022

DOI <https://doi.org/10.1055/s-0041-1741100>.
ISSN 0971-3026.

© 2022. Indian Radiological Association. All rights reserved.
This is an open access article published by Thieme under the terms of the Creative Commons Attribution-NonDerivative-NonCommercial-License, permitting copying and reproduction so long as the original work is given appropriate credit. Contents may not be used for commercial purposes, or adapted, remixed, transformed or built upon. (<https://creativecommons.org/licenses/by-nc-nd/4.0/>)
Thieme Medical and Scientific Publishers Pvt. Ltd., A-12, 2nd Floor, Sector 2, Noida-201301 UP, India

Introduction

Spinal dysraphism is a group of diverse conditions that have variable imaging patterns. The purpose of this study was to analyze unusual and complex dysraphism and propose a new classification based on clinoradiological correlation and anatomical location. There is a necessity for detailed embryological knowledge for a better understanding of imaging.

Embryology

Spinal dysraphism results from aberrations in the closely linked embryological processes occurring between the gestational weeks 2 and 6, namely, gastrulation (2–3 weeks), primary neurulation (3–4 weeks), and secondary neurulation (5–6 weeks).^{1,2} The level of coordination between these processes explains why the abnormal development of one structure will be associated with the maldevelopment of the other. The spinal cord up to the level of S2 (9/10th of the cord) is formed by primary neurulation and the spinal cord distal to it (terminal 1/10th) is formed by secondary neurulation.

Gastrulation

By the end of the second gestational week (post-fertilization), the inner cell mass of the blastocyst produces a bilaminar disc composed of two layers—epiblast facing the amniotic cavity and the hypoblast facing the yolk sac (→Fig. 1). Gastrulation is the process of conversion of the

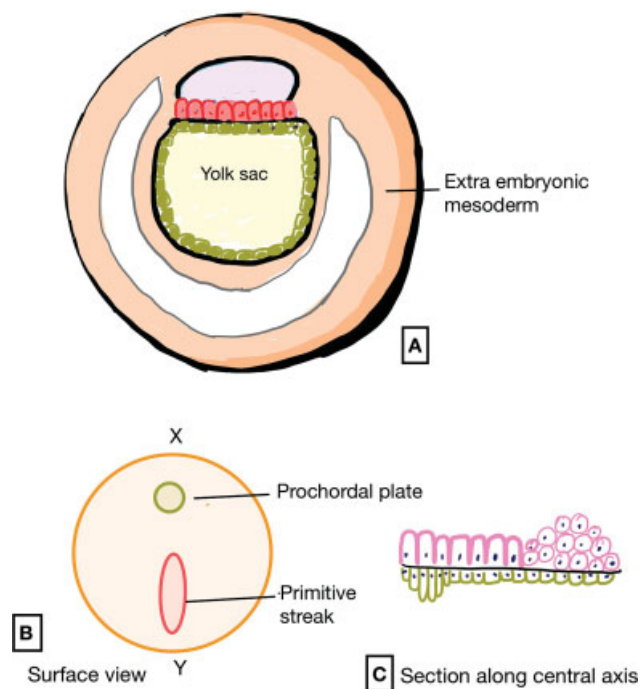

Fig. 1 Bilaminar Disc. (A) Bilaminar disc with the development of the amniotic cavity and the primary yolk sac followed by formation of the primitive streak in (B) and (C).

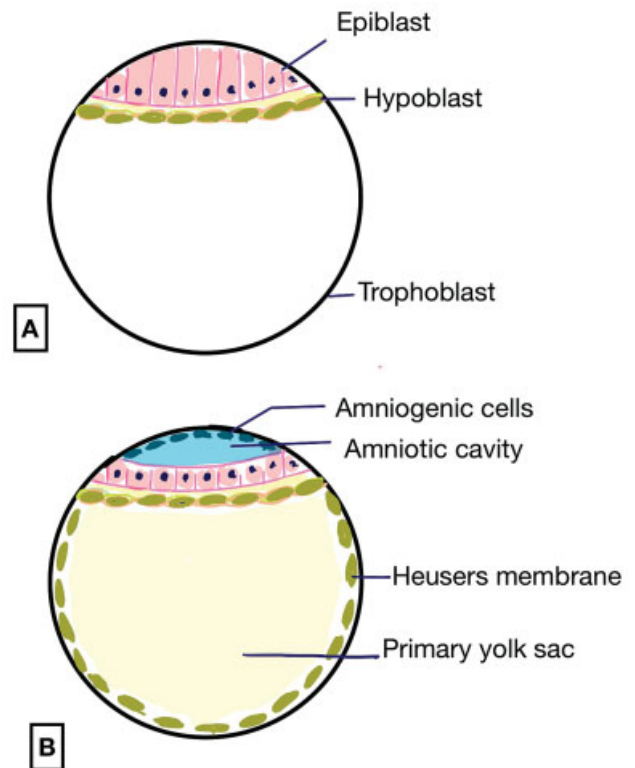

Fig. 2 Formation of the primitive streak (A) showing the formation of the extra embryonic mesoderm and (B) and (C) showing the development of the prochordal plate from the hypoblast, cranially and the primitive streak from the cells of the epiblast, caudally. The formation of the Hensen's node at one end of the primitive streak establishes it to be the cranial end of the primitive streak.

bilaminar disc into a trilaminar disc initiated by a primitive streak. A narrow group of cells arises from the epiblast at the caudal end of the embryo forming the primitive streak (→Fig. 2). A rapidly proliferating group of cells forms at one end of the primitive streak. This nodular proliferation surrounding a small primitive pit, known as Hensen's node defines the cephalic end of the primitive streak. The primitive node, which is a depression at the cranial end of the streak, contains cells that are important for establishing the embryonic axes. Epiblast cells migrate toward and through the streak and node, detach and form two new layers ventral to the remaining epiblast. The early cells passing through the streak displace the original hypoblast to form the endoderm, whereas cells migrating slightly later create a new middle layer, the mesoderm (→Fig. 3). The mesodermal cells organize in the midline to form the notochordal process, which develops to become the notochord (→Fig. 4). The sequential stages of notochordal development include one where the notochordal process fuses with the endoderm (intercalation), creating a communication of the central canal of the notochordal process with the yolk sac. This communication is called the primitive neurenteric canal/canal of Kovalevsky. Notochord initiates the process of neurulation by inducing the formation of the neural plate from overlying ectoderm cells. Thus, the neural plate is derived from the ectoderm and forms in the central

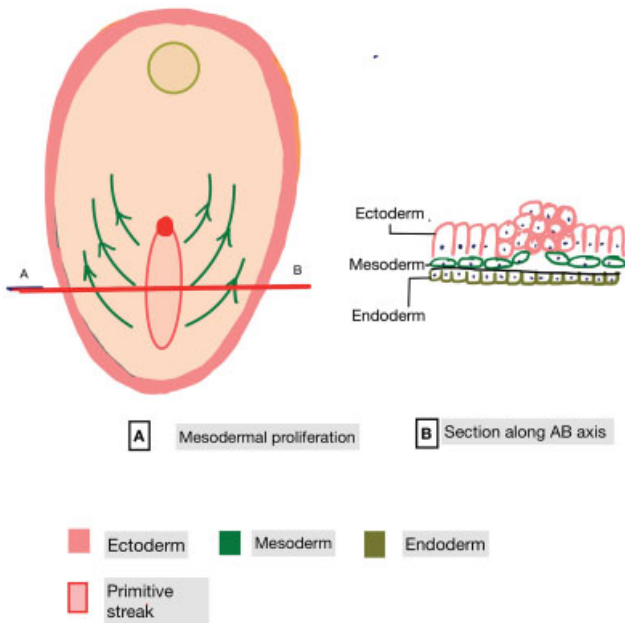

Fig. 3 (A) Surface view showing mesodermal proliferation and coronal view (B) showing the formation of the trilaminar disc with ectoderm, endoderm, and mesoderm.

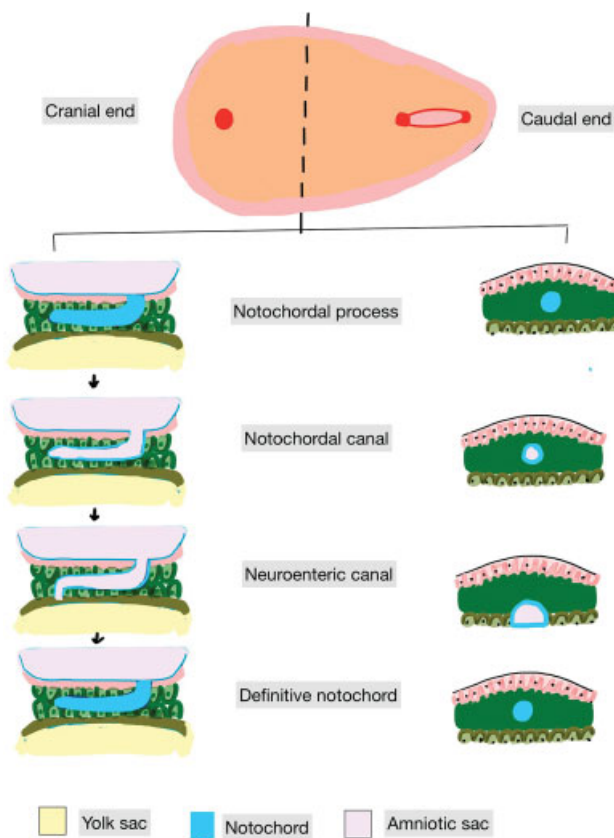

Fig. 4 Formation of the definitive notochord.

part of this upper layer. The remainder of the ectoderm surrounding the neural plate forms the epidermis.³ Thus, gastrulation and neurulation continue simultaneously in the human embryo.

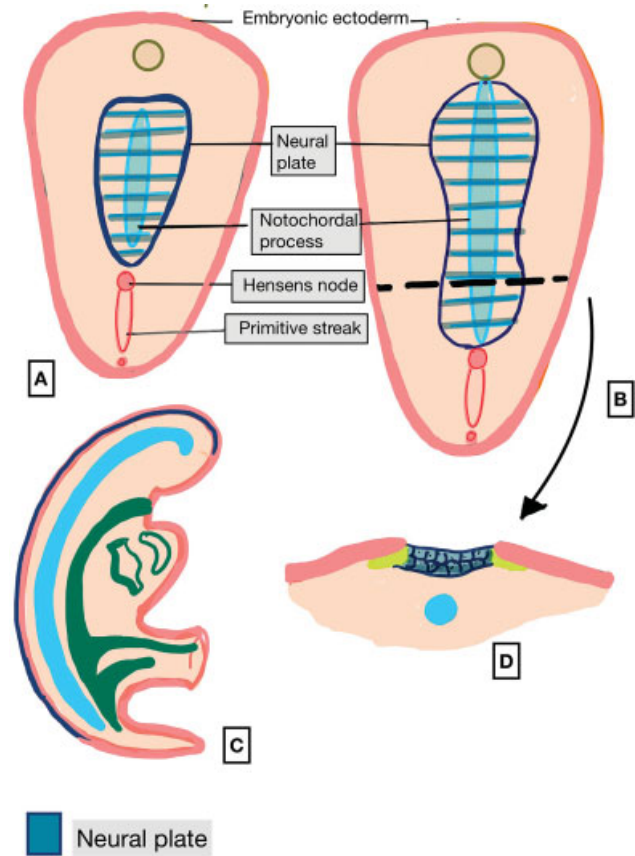

Fig. 5 Formation of the neural plate from the ectoderm overlying the notochord.

Primary Neurulation

The neural plate (→ Fig. 5) elevates to form the neural folds creating a neural groove in the midline. Pairs of somites, representing collections of underlying mesoderm that appear on either side of the neural groove, form the vertebrae. This mesoderm helps support the elevating neural folds. Lateral borders of the neural plate elevate into neural folds, which later fuse in the midline to form the neural tube. Elevation occurs by the proliferation of underlying mesoderm and hyaluronic acid. After elevation, the neural folds furrow to form a neural groove, the edges of which eventually close to form a cord (→ Fig. 6). This occurs through the formation of hinge points using microfilaments and microtubules. Neural tube closure first occurs near the junction of the hindbrain and spinal cord at the level of the fifth somite. It then proceeds in a zipper-like fashion cranially and caudally (→ Fig. 6E). The open regions of the neural tube are called the anterior (cranial) and posterior (caudal) neuropores. Cranial neuropore is closed on day 25, whereas the caudal neuropore is closed on day 28.³ On neural tube closure, overlying non-neural epidermal cells form the ectodermal layer of the skin, whereas the neuroectoderm cells reorganize to form the roof of the neural tube. Primary neurulation is responsible for establishing brain and spinal cord regions down to the lowest sacral levels (probably up

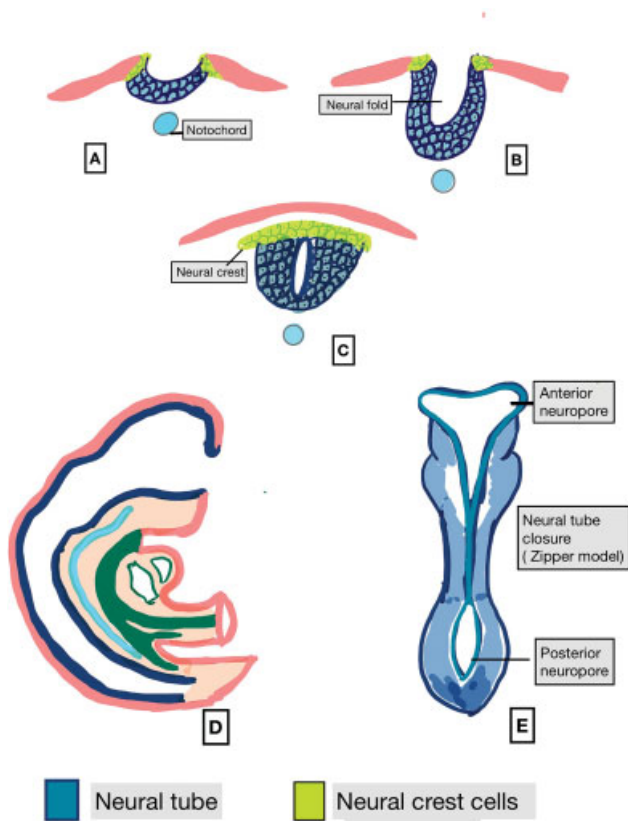

Fig. 6 Primary neurulation. (A, B, and C) Furrowing and in-folding of the neural groove overlying the notochord with subsequent formation of the neural tube in (D) and zipper-like closure (E).



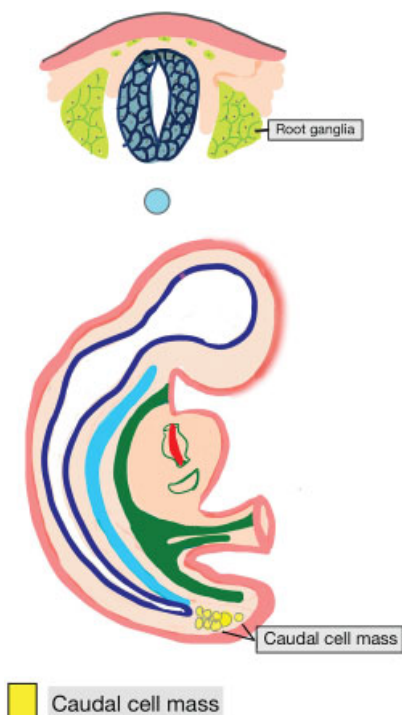

Fig. 7 Neural tube closure with neural crest cells on either side beginning to form root ganglia and leptomeninges.

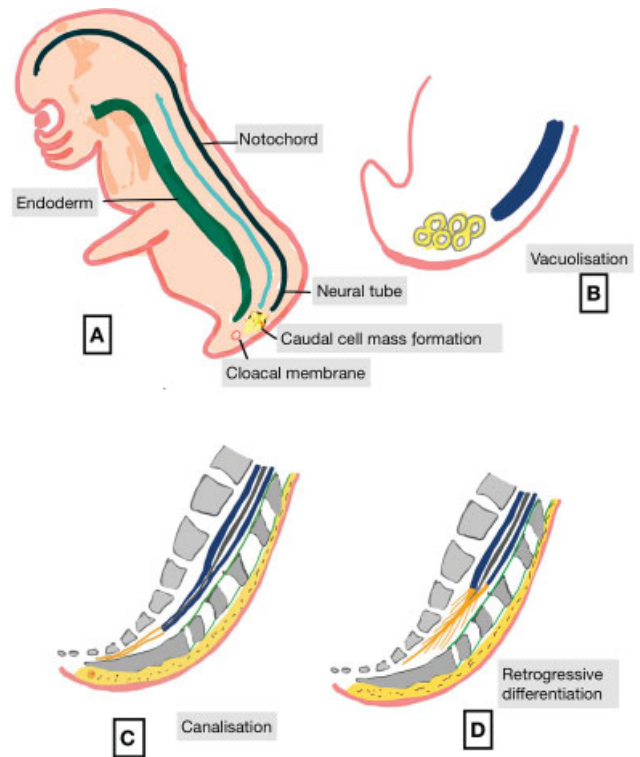

Fig. 8 Stages of secondary neurulation beginning just as the posterior neuropore closes. (A) Formation of caudal cell mass, (B) vacuolization, (C) canalization and (D) retrogressive differentiation resulting in the formation of the lower 1/10th of the spinal cord.

to the level of S2). Neural crest cells on either side form accessory neural tissue⁴ (→Fig. 7).

Secondary Neurulation

This process helps in the development of the cord caudal to the S2 level. A caudal cell mass of undifferentiated, totipotent mesodermal cells initially appears at the caudal end at the end of primary neurulation; it subsequently undergoes vacuolization, canalization (→Fig. 8C) and finally become continuous with the cranial part of the tube initially formed by primary neurulation.⁴ Part of the caudal cell mass undergoes retrogressive differentiation to form filum terminale, terminal ventricle, the tip of conus medullaris, the sacrum, and coccyx.⁵ By the third month of gestation, the spinal cord extends the entire length of the developing spinal column. There is an apparent ascent of the cord causing the conus medullaris to recede cranially due to rapid growth of the vertebral column. A ventriculus terminalis of the central canal is found within the lumbar enlargement during secondary neurulation.

The various anomalies occurring due to aberrations in each stage of embryological development have been summarized in →Table 1.

Materials and Methods

Study Design

This was a retrospective single institutional observation study.

Table 1 A review of embryological events and their abnormalities

Time period	Embryological stages	Probable embryological abnormalities	Spinal dysraphism
Day 12–20	<p>Gastrulation: The paired mesodermal primordia formed during gastrulation subsequently integrate along the midline to form the notochordal process. The notochord helps in the beginning of neurulation. Later, the notochord persists as the nucleus pulposus of the intervertebral discs</p>	<p>1. Disorders of notochord formation A) Caudal notochord and caudal cell mass formation affected resulting in a high position and abnormal termination of conus medullaris. B) Intermediate notochord dysgenesis Error in positional imprinting of migration of chorda: mesodermal cells through the primitive pit and into the ectoderm-endoderm interface could activate the abnormal apoptosis resulting in dysgenetic segment</p>	<p>Caudal regression syndrome (Type I) Segmental Spinal Dysgenesis</p>
	<p>The transient neurenteric canal/canal of Kovalevsky is a transient communication of the amnion through the notochordal canal to the yolk sac during notochordal formation at days 16–17</p>	<p>2. Disorders of notochord integration A) Persistent connection between ectoderm and endoderm results in splitting of the spinal cord. Abnormalities during these stages produce the spectrum of dorsal-enteric spinal anomalies. Currently, the most widely accepted theory suggests a primary notochord defect, resulting in secondary changes to the paraxial mesoderm, which is responsible for the formation of the spinal column, giving rise to a medial interosseous space. Through this space, the endoderm and the underlying primitive intestine herniate, adhere to the dorsal ectoderm, and eventually rupture out. B) Splitting of the spinal cord into two hemicords In type I diastematomyelia, the intervening primitive streak develops into a bony bar or cartilage, resulting in two hemicords in different dural sacs separated by an osseocartilaginous septum. Each of them includes a central canal, one dorsal, and one ventral root. In type II diastematomyelia, the primitive streak is resorbed or forms a fibrous septum with the hemicords lying within the same dural sac</p>	<p>Dorsal enteric fistula Neuroenteric cysts Dorsal enteric sinus Dorsal enteric diverticulum Diastematomyelia</p>
		<p>3. Disorders of notochord duplication Duplication of notochord results in the extreme end of split cord malformations (split notochord syndrome).</p>	<p>Vertebral duplication -Vertebral duplication implies the presence of double cords. Unlike type I Diastematomyelia, Each cord had its own spinal canal within its own set of vertebrae</p>
Weeks 3 and 4 (Day 17–27)	<p>Primary neurulation The spinal cord up to the level of S2 is formed by primary neurulation. The process of neural tube formation (neurulation) occurs simultaneously with the separation of the neuroectoderm from the surface ectoderm, which is called disjunction</p>	<p>1. Premature disjunction Inclusion of mesoderm in the neural tube secondary to premature separation of the ectoderm and neural placode, with mesoderm preventing tube closure results in this spectrum.</p>	<p>Lipomyelomeningocele Lipomyelocele Type 1 Spinal Lipoma Intramedullary Lipoma</p>

(Continued)

Table 1 (Continued)

Time period	Embryological stages	Probable embryological abnormalities	Spinal dysraphism
		2. Complete nondisjunction of cutaneous ectoderm from neural ectoderm	Myelomeningocele Myelocele
		3. Focal nondisjunction of cutaneous ectoderm from neural ectoderm with “pull” of the cutaneous ectoderm toward the developing neural tube. ⁸	Dorsal dermal sinus
		4. Focal nondisjunction between cutaneous and neural ectoderms. Developing scleromyotomes push the neural tube ventrally with resulting “stretch” of the neural tissue still attached to the cutaneous ectoderm ⁸	Limited dorsal myeloschisis
Week 5 and 6 (Day 26)	Secondary neurulation and retrogressive differentiation Helps in formation of lower sacral and coccygeal cord. By the third gestational month, the spinal cord extends the entire length of the developing spinal column. The elongation of the vertebral column is so rapid that it results in an apparent ascent of the cord causing the conus medullaris to recede cranially	Caudal cell mass formation is affected Interim focal expansion of the central canal known as ventriculus terminalis is found within the lumbar enlargement during secondary neurulation. Syrinx herniating through the posterior vertebral defect into a posterior meningocele Intrathecal cystic lesion arising as a protrusion of the arachnoid through a congenitally weak area in the dura. Mostly these are extradural in location, causing compression of the bony sacral canal, associated with Tarlov cysts and caudal regression syndrome Defective apoptosis during late secondary neurulation results in a persistent medullary cord Abnormal junctional neurulation between primary and secondary neurulation Abnormal mesenchymal differentiation/inclusion	Caudal regression syndrome Ventriculus terminalis Posterior myelocystocele Intrasacral meningocele Retained Medullary Cord Type 2 Spinal Lipomas Type 3, Type 4 Spinal Lipomas, Intramedullary Lipomas
		Combined anomalies of gastrulation and primary neurulation Incomplete separation of caudal eminence from hindgut endoderm during late gastrulation hinders hindgut development and also affects the mesenchymal condensation around the neural tube producing sacral bony defects ⁹ The underlying genetic defects and abnormalities in molecular signaling produce associated anomalies in multiple organ systems ¹⁰	Hemi myelomeningocele Hemi myelocele OEIS, VACTERL, Currarino's triad
Weeks 3–5	The development of vertebrae begins at the time of development of notochord. The mesoderm surrounding the notochord separates into paraxial, lateral, and intermediate mesoderm. The paraxial mesoderm develops into 42 pairs of somites. Each somite then differentiates into a sclerotome and a dermomyotome. Sclerotome forms a skeleton of the vertebral column while dermomyotome forms muscle and dermis of the skin	Mesodermal maldevelopment around the neural tube and notochord -failure of development of mesoderm around the neural tube and notochord, results in anterior/lateral vertebral body defects along with anterior dysplasia of meninges resulting in these spectra of anomalies. Another possible theory is midline persistent neurenteric canal (failure of closure), through which there is herniation of cord structures. ¹¹	Anterior myelomeningocele Anterior meningocele Anterior myelocele Anterior myelocystocele Anterior lipomyelocele Anterior lipomyelomeningocele

Study Population

A total of 391 children, whose imaging and clinical features were consistent with spinal dysraphism from January 2011 to January 2020 in Stanley Medical College, Chennai, were included in the study. Postoperative spinal dysraphism is excluded from the study. Images with motion artifacts are excluded from the study. Adults (>20 years) were not included in the study. Cutaneous and subcutaneous hemangiomas, lipomas, other fibrovascular lesions, and acrochordons were included under cutaneous stigmata.

Data Acquisition

Magnetic resonance imaging (MRI) spine was performed as per the institutional protocol through (MRI, MR Magnetom aera, 1.5 T, 48 channel Siemens, Erlangen, Germany).

The MRI spine protocol was as follows:

- 1) MR myelogram in sagittal and coronal planes
- 2) T1, T2, short T1 inversion recovery images, T1 fat-suppression in sagittal sections with the field of view including the entire spine with a slice thickness of 3 mm and slice gap of 0.3 mm
- 3) T1- and T2-weighted images in the axial section of the spine. In all cases, in addition to the whole spine sagittal images, focused axial sections of malformed cord segment, with the same 3 mm—slice thickness and 0.3 mm gap, were imaged for clear visualization of the spinal cord.

The MR images were systematically analyzed by two experienced radiologists. Clinical manifestations in other systems were not analyzed. Association with Arnold Chiari malformations and other vertebral, rib anomalies were not analyzed.

Demographic Data

Out of 391 cases included in the study, 204 were males and 187 were females.

In total, 123 cases belonged to the 0–6 months age group, 38 cases belonged to the 7–12 months age group, 156 belonged to the 1–5 years age group, 39 cases belonged to the 6–10 years age group, and 35 cases belonged to 10–20 years age group.

Results

(► Table 2)

Discussion

Terminology and Classification

Spina bifida: The term spina bifida classically refers to the defective fusion of posterior spinal bony elements. The spectrum of cases in the study included bony defects in the anterior arch as well.

Neural placode: Segment of non-neurulated embryonic neural tissue, which is arrested at the neural plate stage.

Open and closed spinal dysraphism: The neural placode is exposed through a skin defect in the midline in an open

Table 2 Proportion of spinal dysraphisms in the study*

Condition	Number of cases*	Proportion
Posterior myelomeningocele	64	14.2%
Posterior myelocele	7	1.5%
Anterior myelocele	1	0.2%
Anterior myelomeningocele	3	0.66%
Posterior Hemimyelomeningocele	2	0.4%
Posterior Lipomyelomeningocele	15	3.33%
Posterior lipomyelocele	25	5.5%
Anterior lipomyelocele	3	0.66%
Anterior myelocystocele	7	1.55%
Posterior myelocystocele	10	2.22%
Posterior meningocele	20	4.44%
Type 1, Type 2, Type 3 spinal lipomas	56	12.4%
Type 4 Spinal Lipoma	19	4.2%
Intramedullary lipoma	3	0.56%
Low lying cord	20	4.44%
Limited dorsal myeloschisis (saccular and Flat)	24	5.3%
Retained medullary cord	15	3.3%
Persistent terminal ventricle	6	1.13%
Dorsal dermal sinus	23	4.3%
Dorsal enteric fistula	2	0.4%
Neurenteric cyst	8	1.7%
Dermoid/epidermoid cysts	6	1.3%
Cervical diastematomyelia	3	0.66%
Thoracic diastematomyelia	17	3.7%
Lumbar diastematomyelia	27	6.0%
Type 1	4	0.8%
Type 2	14	3.1%
Complex	3	0.6%
Partial	6	1.3%
Caudal regression syndrome	13	2.9%
Segmental spinal dysgenesis	11	2.4%
Vertebral duplication	3	0.66%
Intrasacral meningocele	1	0.2%
Sacroccygeal teratoma	9	2.0%
Sacral chordoma	1	0.2%

*Of the total 391 cases analyzed, two or more simultaneously occurring aberrations were seen to occur in 71 cases bringing the total number of pathological entities that we could analyze, to 450 which could then be analyzed and classified under the proposed new classification (► Table 5).

spinal dysraphism. There is no exposed neural tissue in the case of a closed spinal dysraphism.

Posterior spinal dysraphism: These are defects of the laminae and the spinous process of the vertebrae and/or the intervening mesenchymal elements.

Anterior spinal dysraphism: These are defects in the vertebral body/pedicles/neural foramina of the vertebrae and/or the intervening mesenchymal elements.

Dysraphism is confined to the spinal canal with or without a dural defect.

Primary defects involving multiple (more than 2) anatomical compartments: (prevertebral mesenchyme, anterior spinal bony elements, spinal canal, posterior spinal bony elements, postvertebral mesenchyme, and other organ systems)

Nondysraphic masses of the spinal region: Tumors with a close association with the notochord and the neural tube with neurulation remaining unaffected.

Cutaneous Stigmata of Spinal Dysraphism: Skin Predicts the Spine

Larger defects are usually obvious, whereas small or occult malformations causing tethering of the cord may be asymptomatic at birth. Also, 69.1% of patients in our study had a cutaneous marker of spinal dysraphism, most commonly in the lumbosacral region. Hence, the first steps in diagnosis are these clinical cues such as the presence or absence of an exposed neural placode, the presence of a subcutaneous mass, or a dermal sinus in case of closed dysraphisms. A combination of cutaneous markers is possible (► **Table 3**). A low-lying (<2.5 cm from anal verge) sacral dimple may not always be associated with underlying spinal dysraphism (► **Table 4**).⁷

Table 3 Skin Stigmata and commonly associated conditions

Cutaneous marker	Associated condition
Hypertrichosis (Faun tail)	Split cord malformation
Sacral dimple	Dorsal dermal sinus
Subcutaneous lipoma	Lipomyelomeningocele
Absent or asymmetric gluteal cleft	Sacral agenesis
Others	Non-specific occult dysraphism

Table 4 Skin stigmata of occult spinal dysraphism

High probability of underlying dysraphism	Low probability
Hypertrichosis (Faun tail nevus) Dimples (atypical large dimples > 2.5 cm from the anal verge) Acrochordons/pseudotails/true tails Subcutaneous lipomas Hemangioma Aplasia cutis or scar Dermoid cyst or sinus	Capillary malformation (port-wine stain) Telangiectasia Hyperpigmentation Melanocytic nevi Low-lying sacral dimple (<2.5 cm from the anal verge)

An embryological knowledge of these complex inter-linked processes, although necessary, is often confusing while arriving at a diagnosis. Hence, the need for a simpler and more practical anatomical–neuroradiological classification (► **Table 5**).

Table 5 Anatomical–clinoradiological classification of spinal dysraphism (Stanley Hospital classification)

<p>1)Posterior spinal dysraphism Posterior: Open spinal dysraphism: Myelomeningocele Myelocele Hemi myelomeningocele Hemi myelocele Posterior: Closed spinal dysraphism With subcutaneous mass: Meningocele Saccular limited dorsal myeloschisis Myelocystocele Posterior lipomyelocele (spinal lipoma Types IB, IIB, IIIB,) Posterior lipomyelomeningocele (spinal lipoma type VB) Without subcutaneous mass: With cutaneous stigmata other than a dermal sinus: Nonsaccular limited dorsal myeloschisis Post vertebral neurenteric cysts With dermal sinus: Dorsal dermal sinus 2)Anterior spinal dysraphism: Anterior myelomeningocele Anterior meningocele Anterior myelocele Anterior myelocystocele Anterior lipomyelocele (spinal lipoma type IC, IIC, IIIC) Anterior lipomyelomeningocele (spinal lipoma type VA) Intrasacral meningocele Prevertebral neurenteric cysts 3)Dysraphism confined to the spinal canal: Intramedullary spinal lipoma Intradural lipomas Type Ia, Type IIa, IIb Type IIIa Type IV–IVA-apical, IVB: mid filar and IV C: filar tip Lipomas Tight filum terminale (type IVD) Intrasacral meningocele Persistent terminal ventricle Retained medullary cord Split cord malformations Types 1 and 2 diastematomyelia Composite type diastematomyelia Partial type diastematomyelia Neuroenteric cysts (Epi)dermoid/dermoid Segmental spinal dysgenesis: type 1 4) Dysraphism involving multiple anatomical compartments Dorsal enteric fistula Vertebral duplication Caudal regression syndrome Segmental spinal dysgenesis: type 2 OEIS, VACTERL, Currarino’s triad associations 5) Nondysraphic masses of the spinal region Sacrococcygeal teratoma Sacral chordoma</p>

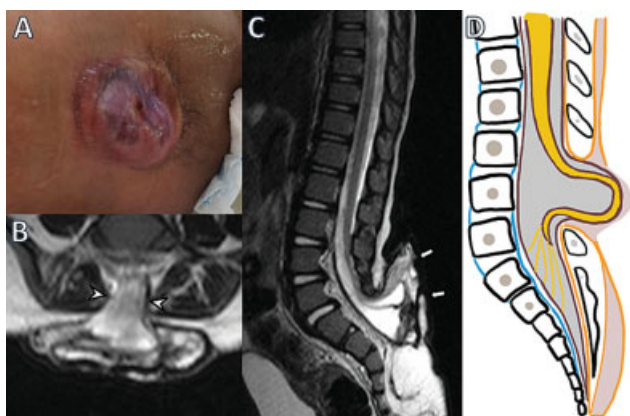

Fig. 9 Posterior myelomeningocele. (A) Image shows neural tissue and CSF directly exposed to the environment in the lumbar region. (B–D) T2 axial, sagittal images, and illustration show the spinal cord herniating in a CSF-filled sac (arrows) through a defect in the posterior vertebral elements (arrowheads).

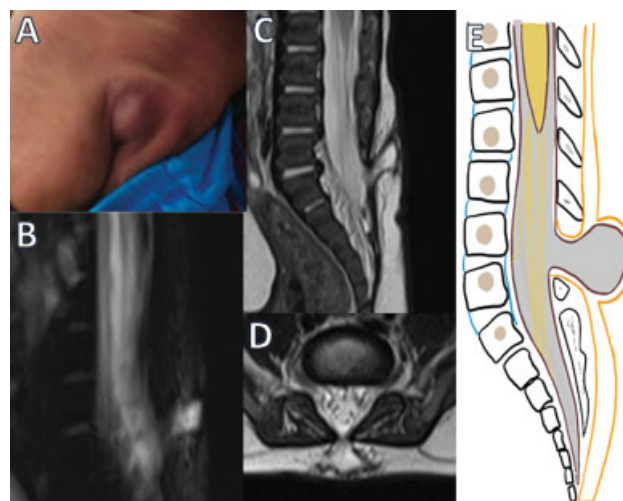

Fig. 10 Posterior meningocele. (A) Clinical image showing the skin covered swelling in the lumbar region. (B) Myelogram, (C) T2 sagittal, and (D) T2 axial images, and (E) illustration shows CSF-filled sac herniating through a defect in the posterior vertebral elements. There is no neural tissue within the herniated sac.

A Review of the Anomalies and Associated Findings

Myelomeningocele and Myelocele: These are classified under open dysraphisms. The most common type of open spinal dysraphism is myelomeningocele (► Fig. 9). The neural placode protrudes above the skin surface in case of a myelomeningocele due to cystic dilatation of subarachnoid space whereas a myelocele does not protrude above the skin surface.

Most are located at the lumbosacral level, and the placode is terminal (below the S2 level). A midline skin defect causes the external surface of the placode to be directly visible on inspection.

The nerve roots originate from this surface and course obliquely through the subarachnoid space to reach their corresponding neural foramina. Because both are exposed to the skin surface, ulceration and risk of infection are more, which increases the mortality rate. Hence, surgery is needed soon after birth or even before birth with exit. Preoperative imaging with MRI helps in better anatomic characterization and assessing the associated abnormalities Chiari malformations, syrinx, hydrocephalus, and split cord malformations. In the proposed classification, meningoceles and myelomeningoceles have been further classified into those extending anteriorly and those extending posteriorly.

Myelomeningocele is almost always associated with Chiari 2 malformation.

McLone and Knepper¹³ proposed a theory to explain this consistent association. CSF leaks freely through the spinal defect into the amniotic sac because the neural tube remains non-neurulated. The resulting chronic CSF hypotension causes failure of expansion of the rhombencephalic vesicle, causing a lack of induction of the perineural mesenchyme of the posterior cranial fossa. Both the cerebellum and brain stem eventually are forced to develop within a smaller than normal posterior fossa and consequently herniate through the tentorial groove and the foramen magnum.

Hemimyocele and Hemimyelomeningocele

These are extremely rare. These occur when a myelomeningocele or myelocele is associated with diastematomyelia and one hemicord fails to neurulate.

Meningocele

Meningoceles are herniation of CSF-filled sacs lined by dura and arachnoid. When it occurs through a posterior bony spina bifida, they are called posterior meningoceles. The most common are lumbar or sacral posterior meningoceles (► Fig. 10); therefore, thoracic and even cervical meningoceles may be found. The spinal cord is not contained within the meningocele although it may be tethered to its neck. Most of these are extradural in location, causing compression of the bony sacral canal. A few reported meningoceles may be a dome stalk variety of saccular limited dorsal myeloschisis.⁸

Anterior Neural Tube Defects

Myelocele, myelomeningocele, myelocystocele, meningoceles, and lipomyeloceles usually occur posteriorly. When these lesions occur anteriorly or laterally with defects in the vertebral body, pedicles or neural foraminae, they are collectively called anterior neural tube defects. Golden and Chernoff hypothesized multiple sites of anterior neural tube closure and that anterior neural tube defects occur either due to failure of closure to occur or from the failure of two closures to meet. Another possibility would be due to CSF pulsation resulting in herniation through anteriorly located cleft in the vertebra.

Anterior Myelocystocele

Herniation of dilated cord with syrinx (hydro melic cord) through anterior vertebral defect is called anterior myelocystocele (► Fig. 11). Meningocele requires a simple surgical repair, whereas myelocystocele requires untethering of cord,



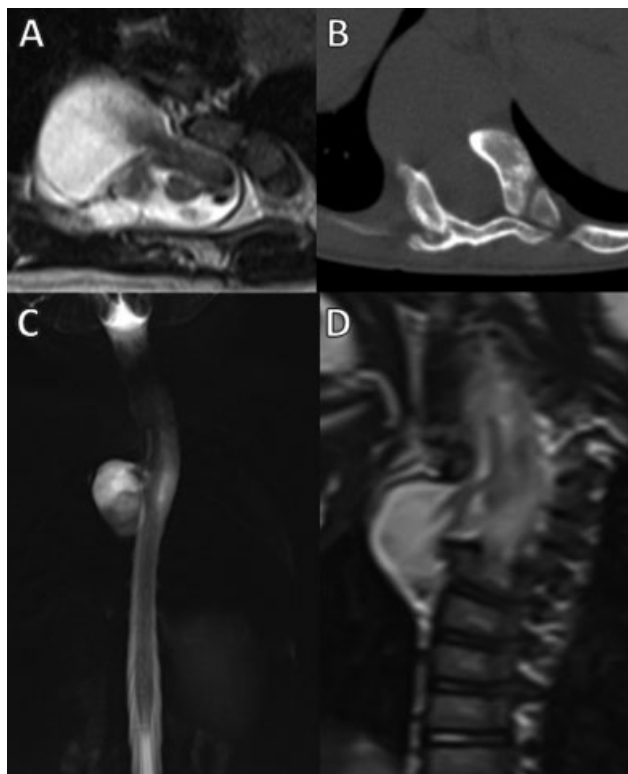

Fig. 11 Anterior thoracic myelocystocele. (A) T2 axial and (D) T2 coronal images with (C) myelogram and (B) axial CT section showing an anterior vertebral defect with the herniation of a hydromelic dilated cord into a CSF-filled sac anterolaterally.

decompression of syrinx along with excision, and repair of myelocystocele.²⁵

Anterior Myelomeningocele

Posterior myelomeningoceles are more common in the lumbosacral region (80%). Anterior myelomeningoceles (→ **Fig. 12**) are rarely seen in the sacral region and very rarely seen in the thoracic/cervical region. The embryology behind this is an incomplete development of mesoderm around the

neural tube, which results in the anterior defect through which there is herniation of meninges and other contents.

Multiple lateral thoracic meningoceles are usually associated with neurofibromatosis (85%). Patients may present with sudden breathlessness secondary to rupture of meningocele resulting in hydrothorax.

Myelocystocele

Myelocystoceles occur due to herniation of dilated central canal forming terminal syringohydromyelia (syringocele) through a posterior (→ **Fig. 13**) or anterior vertebral defect into an expanded CSF-filled dural sheath (meningocele). It usually results from defective secondary neurulation that affects the CSF flow dynamics. The inner terminal syrinx communicates with the central canal of the spinal cord and the outer meningocele is continuous with the spinal subarachnoid space. The syringocele and meningocele usually do not communicate with each other.¹⁴ Although classified as terminal and non-terminal myelocystocles earlier, many of the “non terminal” myelocystocles were found to be the saccular type of limited dorsal myeloschisis. Thus, it is recommended to stick to the term “myelocystocele (anterior/posterior).

Spinal Lipomas

The embryonic genesis of spinal lipoma cases is marked by a premature disjunction between the neural and cutaneous ectoderm during the process of primary neurulation. Embryologists often consider closed caudal spinal lesions to be the result of failed secondary neurulation. But still, some confusion in terms of the embryogenesis of spinal lipomas remains.

Spinal lipomas: Embryologically, Type I is defined as pure primary neurulation failure; Type II ranges from primary to secondary neurulation failure; Type III consists of secondary neurulation failure (early phase); and Type IV is defined as secondary neurulation failure (late phase)¹². This classification of spinal lipomas based on the embryonic stage has the potential for clinical use and agrees well with

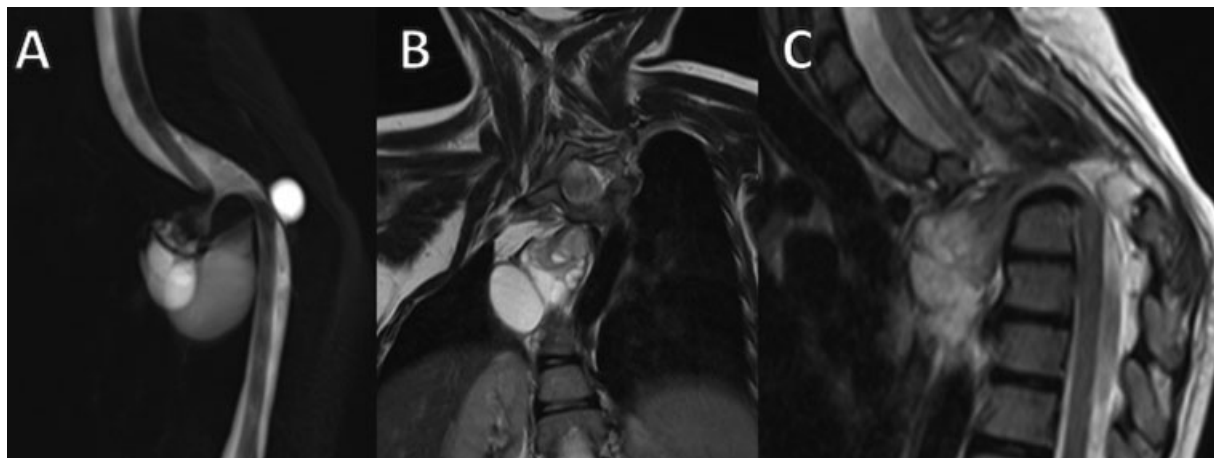

Fig. 12 Anterior herniation of the cord (anterior myelomeningocele). (A) Myelogram, (B) T2 sagittal and (C) T2 coronal images showing an anterior vertebral defect with herniation of the cord and a CSF-filled sac anteriorly into the prevertebral space. There is also a neurenteric cyst noted in the myelogram (A).

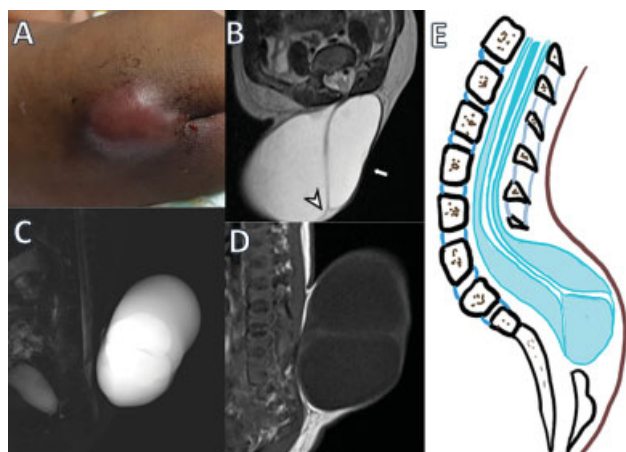

Fig. 13 Posterior myelocystocele. (A) Image shows skin-covered swelling in the lumbar region. (B) Myelogram, (C) T2 axial, (D) and T1 sagittal images and (E) illustration shows the cord with a dilated central canal (syrinx, arrowheads) within the CSF-containing sac (arrows), which has herniated posteriorly through a vertebral defect.

both clinical and surgical findings.¹² However, we have now added subtypes to include the extension of the lipoma posteriorly (IB/IIB/IIBB) and anteriorly (IC/IIC/IIIC) respectively as lipomyeloceles to add on to the previous classification. The rare intramedullary lipomas can be classified as type VI Spinal lipomas (►Fig. 17) (►Table 6).

Type I: Primary Neurulation Failure

Type I spinal lipoma is one in which the lipoma–cord interface occurs on the dorsal surface of the spinal cord (**Type IA**), while the conus medullaris is located distally or ventrally with respect to the caudal end of the lipoma. It may be found extending dorsally (**Type IB**) or ventrally (**Type IC**) through a spinal defect as **lipomyeloceles** and be associated with a tethered cord. They are usually seen in the lumbosacral region. Large lipomas may cause cord displacement. On MRI, lipomas follow the signal intensity of subcutaneous fat on all sequences (►Fig. 14).

Type II: Failed Neurulation Between the Primary and Secondary Stages

Type II spinal lipomas include the transitional and chaotic lipomas that have a clearly discernible demarcation with the cord surface cranially but caudally either involve the conus medullaris, entangle the nerve roots of the cauda equina, or along with unpredictable involvement of the ventral fat as in the case of chaotic lipomas (Type IID). They may extend dorsally (Type IIB) or ventrally as lipomyeloceles too (Type IIC) (►Fig. 14).

The Type I spinal lipomas are formed purely by failed primary neurulation; the conus medullaris is left unaffected. The tapered shape of the end of the spinal cord suggests the presence of the conus medullaris. In contrast, a sharp tapered end to the spinal cord is not clearly discernible in Type II spinal lipomas. Dural lipomatosis occurring due to factors such as steroid abuse is a differential to be considered in the case of diffuse fatty proliferation.

Type III: Early Phase Secondary Neurulation Failure

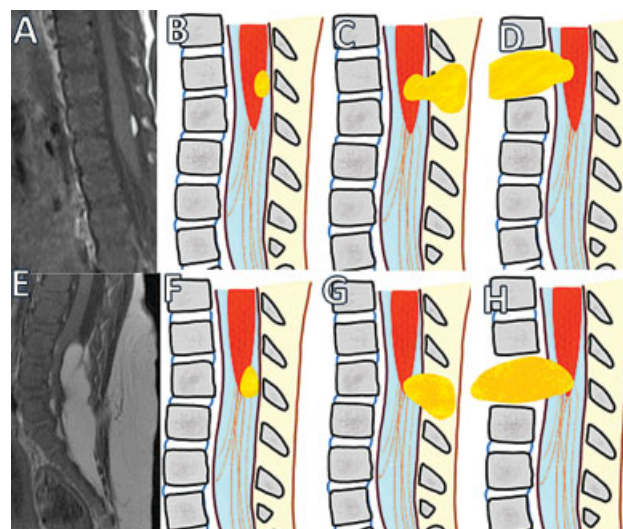

Fig. 14 Lipoma, Types I and II. (A) T2 sagittal image showing an intraspinal lipoma attached to the dorsal cord above the conus medullaris: this is type I. Illustrations show type (B) IA, (C) IB, and (D) IC variants. (E) T1 sagittal image shows a lipoma attached to the cauda equina: Type II. Illustrations show type (F) IIA, (G) IIB, and (H) IIC.

This type of spinal lipoma involves the conus medullaris and is always distal to the origin of the last branch of the spinal nerves on the cord. The caudal end of the conus is unformed and directly connects to the spinal lipoma. The lipoma extends in the caudal direction and usually remains intradural (Type IIIa). Earlier classifications propounded that in contrast to Type II, in Type III spinal lipomas, there is never a pathological spina bifida or dural defect due to the lipoma. A few of our cases showed extension of these caudal lipomas posteriorly and anteriorly as lipomyeloceles and hence, we have added types IIIB and IIIC, respectively (►Fig. 15), to indicate this extension.

Type IV: Late Phase Secondary Neurulation Failure

In this type, the spinal lipoma is located in the filum terminale. The caudal end of the conus medullaris is clearly discernible (►Fig. 15). On imaging filar lipoma appears hyperintense on T1- and T2-weighted images.

Lipomas of the filum terminale could be further classified (►Fig. 15) as Type IVA: abutting the apex of the conus medullaris; apical lipoma that requires meticulous dissection during surgery; Type IVB: mid filar lipomas with normal-appearing/thickened filum terminale cranially and caudally; and Type IVC: filar tip lipomas that were always associated with a low-lying cord and tethered cord syndromes among the cases analyzed.

Tight Filum Terminale (Type IVD Lipoma)

It is characterized by shortening and hypertrophy of filum terminale that cause tethering of cord and impairs the ascent of conus medullaris. Embryologically, the defect lies in retrogressive differentiation during secondary neurulation.

On imaging, it is characterized by a thick filum terminale (►Fig. 16) due to fibrous or fatty infiltration (thickness

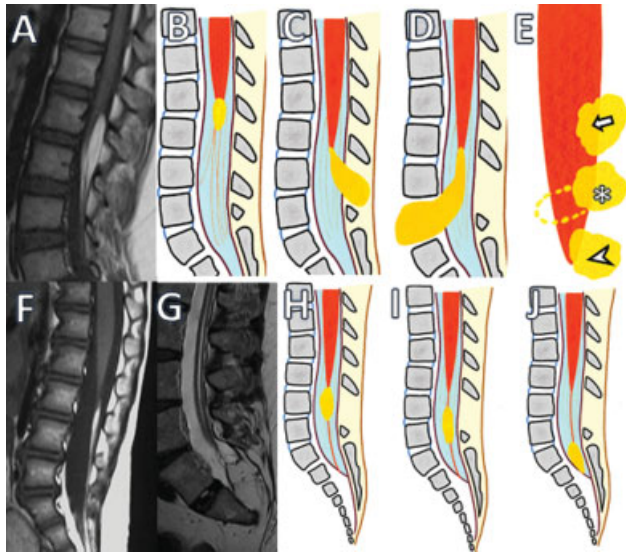

Fig. 15 Conal (Type III) and filar (Type IV) lipomas. (A) T1 sagittal image showing a tethered cord with a lipoma attached to the conus of the cord: conal lipoma. Illustrations show type (B) IIIA, (C) IIIB, and (D) IIIC variants. (E) The location of dorsal (arrow), transitional (star, dotted lines indicate chaotic variant), and conal (arrowhead) lipomas. (F) T1 sagittal image shows a lipoma attached to the apex of the cord and filum terminale: apical filar lipoma. (G) T2 sagittal image shows a hydromelic low-lying cord with a lipoma attached to the tip of the filum terminale: terminal lipoma. (H) Type IVA: apical filar lipoma, (I) Type IVB: mid filar lipoma, (J) Type IVC: filar tip lipoma.

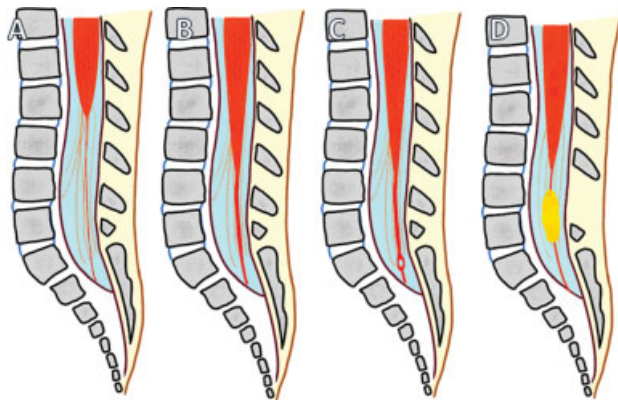

Fig. 16 Variability in the ending of the cord. (A) Normal termination of the cord, with a thin filum. (B) Thick filum terminale. (C) Cyst of the filum terminale. (D) Lipoma of the filum terminale.

measuring > 2 mm at L5–S1) and a low-lying conus medullaris.

Also, 1.5% to 5% of the normal adult population may show fat within filum terminale on MRI and hence the finding is considered a normal variant unless it is associated with tethered cord syndrome.^{15,16}

Lipomyelocele and Lipomyelomeningocele

Lipomyeloceles and lipomyelomeningoceles are characterized by a subcutaneous fatty mass located above the intergluteal crease and usually extending asymmetrically into one buttock.

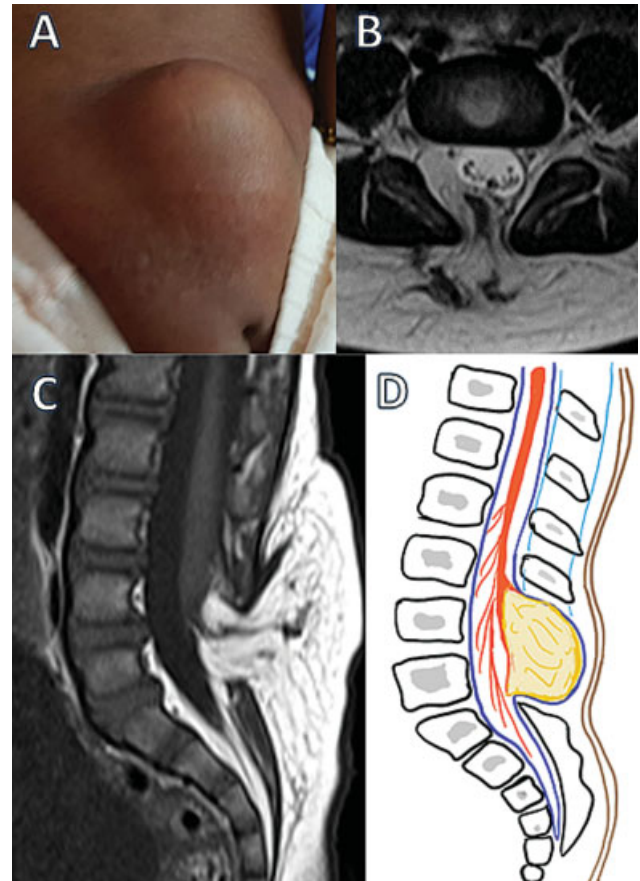

Fig. 17 Posterior lipomyelocele. (A) Image showing a skin-covered swelling in the lumbar region. (B) T2 axial and (C) T1 sagittal images and illustration (D) showing an intraspinal lipoma herniating into the subcutaneous fat through a posterior spina bifida.

In a lipomyelocele (lipomyeloschisis), the placode–lipoma interface lies within the spinal canal (→ Fig. 17) and may extend over several vertebral levels. There is continuity of the intraspinal lipoma with the subcutaneous fat through a posterior bony spina bifida.¹⁷ Any of the types I, II, and III spinal lipomas may present as a lipomyelocele.

In lipomyelomeningoceles, the placode–lipoma interface lies outside the spinal canal because of expansion of the underlying subarachnoid spaces, resulting in a posterior meningocele. Anterior and posterior lipomyelomeningoceles can be classified as **Va** and **Vb**, respectively, (→ Fig. 19).

Type VI: Intramedullary lipoma (→ Fig. 18): integration of mesenchymal elements within the developing spinal cord results in the unusual intramedullary lipomas.¹⁸

Retained Medullary Cord

Defective apoptosis during late secondary neurulation results in a persistent medullary cord (→ Fig. 21). An absent filum terminale is characteristic of most RMCs.¹⁹ They appear like a robust cord-like structure attached from the conus to the cul-de-sac. An altered shape of the conus is visible.

They are often misread as a low-lying conus or a tight filum terminale (→ Table 7). Although MRI signal intensity characteristics are the same as a low-lying conus making preoperative diagnosis difficult, intraoperative

Table 6 Spinal lipomas (►Fig. 20)

Type I	Intradural lipomas above the level of Conus (Lipoma: placode interface within the dura)
	IA: Those lipomas that are dorsal to the cord or extend cranially/caudally/around the spinal cord; entirely confined to the intradural space
	IB: Dorsal extension as a lipomyelocele
	IC: Ventral extension as a lipomyelocele
Type II	Transitional and chaotic lipomas
	IIA: Transitional lipoma above the last dorsal root entry zone of the conus
	IIB: Dorsal extension as a lipomyelocele
	IIC: Ventral extension as a lipomyelocele
	II D: Involving ventral fat and entangling the nerve roots: chaotic lipoma
Type III	Conal lipomas arising from the level of conus medullaris below the level of last dorsal root entry zone
	III A: Confined to intradural space
	IIIB: Dorsal extension as a lipomyelocele
	IIIC: Ventral extension as a lipomyelocele
Type IV	Filar lipomas: Lipomas of the filum terminale
	IV A: Apical lipoma
	IV B: Mid filar lipoma
	IV C: Filar tip lipoma
	IV D: Tight filum terminale
Type V	Lipomyelomeningocele: Lipoma- placode interface outside the spinal canal
	V A- Anterior lipomyelomeningocele
	V B- Posterior lipomyelomeningocele
Type VI	Intramedullary lipoma

neuromonitoring helps distinguish between the two as an RMC is non-functional with no electrical activity. The symptoms are essentially due to associated cord tethering.

Few variants (►Fig. 21) may show an hourglass shape with the non-functional medullary cord located caudal to the conus with an intervening short filum terminale. A few cases of association with a subcutaneous meningocele or a dermal sinus have been known.²⁸ A few other cases showing an RMC associated with a lipoma are known.

Filar cysts: The etiology of filar cysts is unclear; however, it is postulated that it may be a pseudocyst-like structure formed by arachnoid reflections. Another theory says that could be a true cyst that is a different remnant of the terminal ventricle. Filar cysts are thought to be of no clinical significance and are a normal variant. They are located within the filum, in the midline, just distal to the conus medullaris. The difference in location helps to distinguish between the persistent terminal ventricle. Sometimes, these cysts are not well demonstrated on MRI.

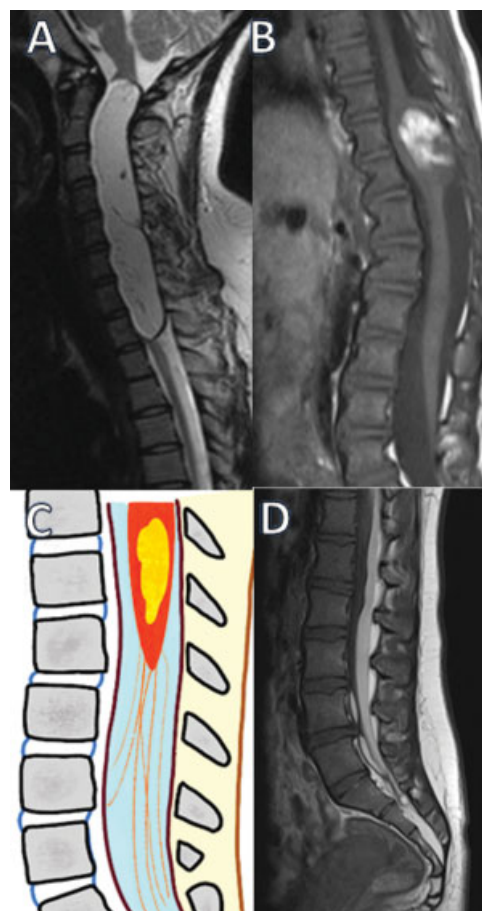

Fig. 18 Intramedullary lipoma and dural lipomatosis (A) T2 sagittal image showing an intramedullary lipoma expanding the cord: **Type VI**. (B) T1 sagittal image showing an intramedullary lipoma noted within a low-lying cord. These are illustrated in (C). (D) T1 sagittal images showing proliferation of fat within the dural space, displacing and compressing the cord anteriorly.

Dermal Sinus

It is an epithelial-lined fistulous communication between the CNS or its meningeal covering and skin. It results from the focal incomplete disjunction between neuroectoderm and cutaneous ectoderm. Clinically, a midline dimple or ostium is found on the cutaneous surface and is commonly associated with cutaneous stigmata of underlying occult spinal dysraphism-like hairy nevus, hemangioma, or hyperpigmentation. The tract then ascends and opens into the spinal canal. Dermal sinus may be associated with intraspinal dermoid or epidermoid, which shows variable imaging findings depending on their contents. Dermoids usually appear hyperintense on both T1- and T2-weighted images, while epidermoids are hypointense on T1-weighted and hyperintense on T2-weighted images. CNS infection is a common complication because of fistulous communication and hence these cases require early surgical repair.

The dermal sinus is lined by squamous epithelium which is absent in the case of limited dorsal myeloschisis. Cord tenting is unusual at the site of attachment (►Fig. 23).

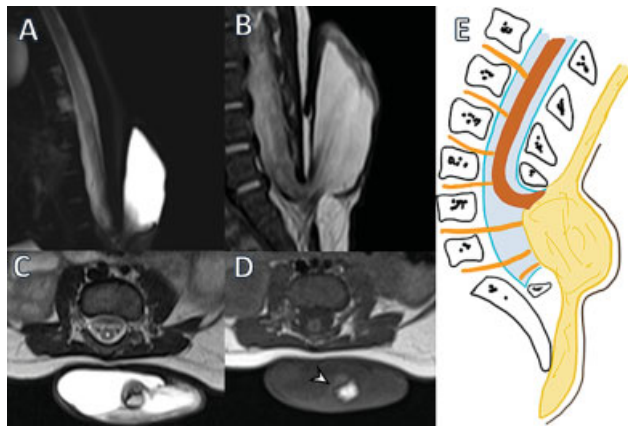

Fig. 19 Lipomyelomeningocele. (A) Myelogram, (B) T2 sagittal, and (C) T2 and (D) T1 axial images shows the herniation of the cord through the posterior spinal defect. A lipoma is noted in (D) with the lipoma placode interface located outside the spinal canal (arrow-head). This is a lipomyelomeningocele, as illustrated in (E).

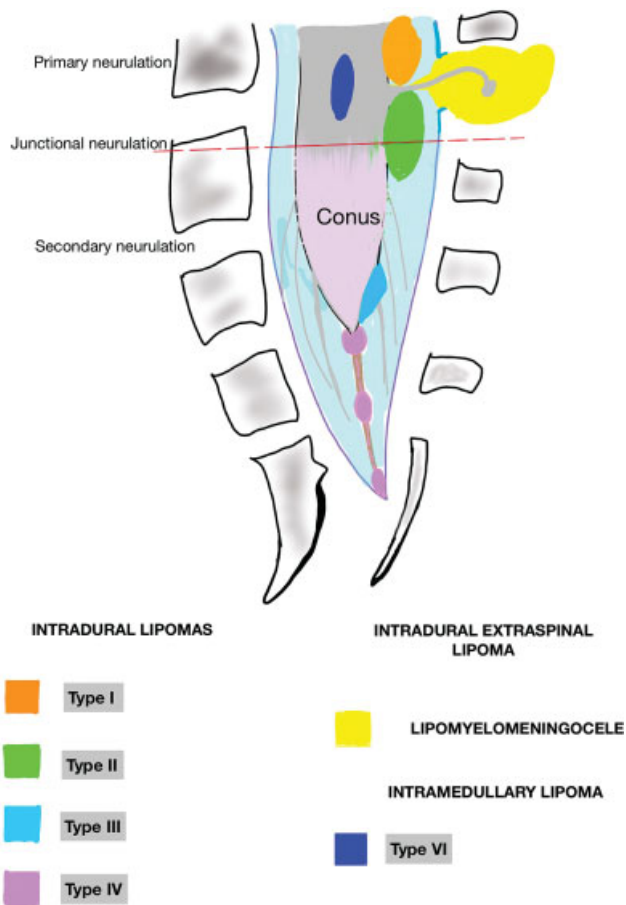

Fig. 20 Spinal lipomas: a summary.

Limited Dorsal Myeloschisis

Limited dorsal myeloschisis (LDM) is a closed form of spinal dysraphism, characterized by the presence of a fibroneural or fibrovasculoneural tract connecting the skin lesion to the underlying spinal cord. It may be confused with congenital dermal sinus²⁰ (→ Fig. 24).

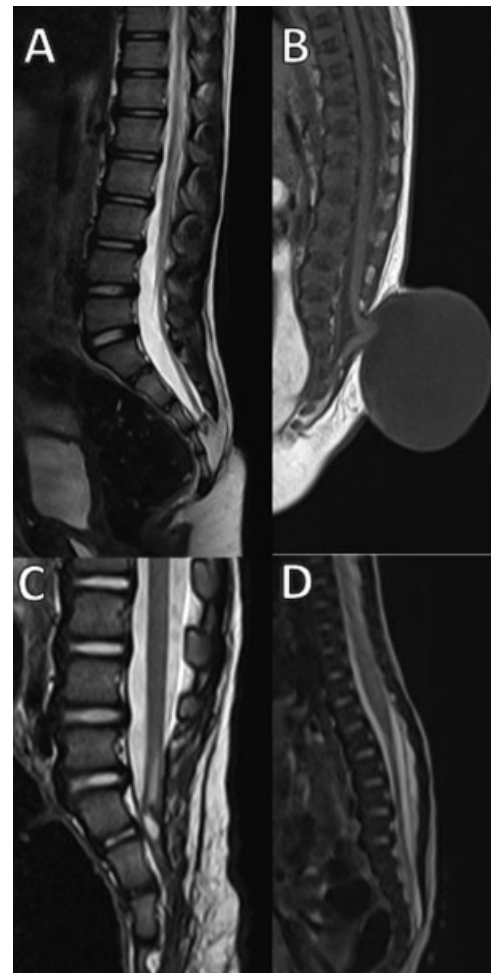

Fig. 21 Retained medullary cord. (A) T2 sagittal image showing a low-lying cord attached to a terminal lipoma by a thick, robust filum terminale. (B) T1 sagittal image showing a low-ending cord herniating into a CSF-filled sac. This is a cystomyelocele with possible RMC. (C) T2 sagittal image showing split cord malformation with a ventriculus terminalis cyst. (D) T2 sagittal image showing a low-lying cord with thick, robust filum terminale attaching to the cul-de-sac and altered conus shape.

Saccular LDMs (→ Fig. 25) occur due to accompanying hydromyelia of the fibroneural tract (swelling of the basal neural nodule with CSF or a dome-stalk type of saccular LDM). Nonsaccular “flat” LDMs may have cutaneous stigmata such as a pit, flat membrane, or a crater too. The fibroneural tract tethers the spinal cord (→ Fig. 26) causing characteristic tenting and the associated neurological symptoms.

A pearly white membranous crater is a characteristic cutaneous marker called ‘Cigarette burn mark. Other common stigmata are dimple, pit, hypertrichosis, and hemangioma.

Low-lying cord: Persistent cord termination below L2–L3 after the first month of life in a full-gestation infant is abnormally low-lying. Axial T1-weighted images are most accurate in determining the conus level. The probability of tethered cord syndrome is more when a low-lying cord is associated with a tight filum terminale (→ Fig. 27).

Tethered cord: It is a clinical syndrome usually associated with closed spinal dysraphism-like spinal lipomas (→ Fig. 14),

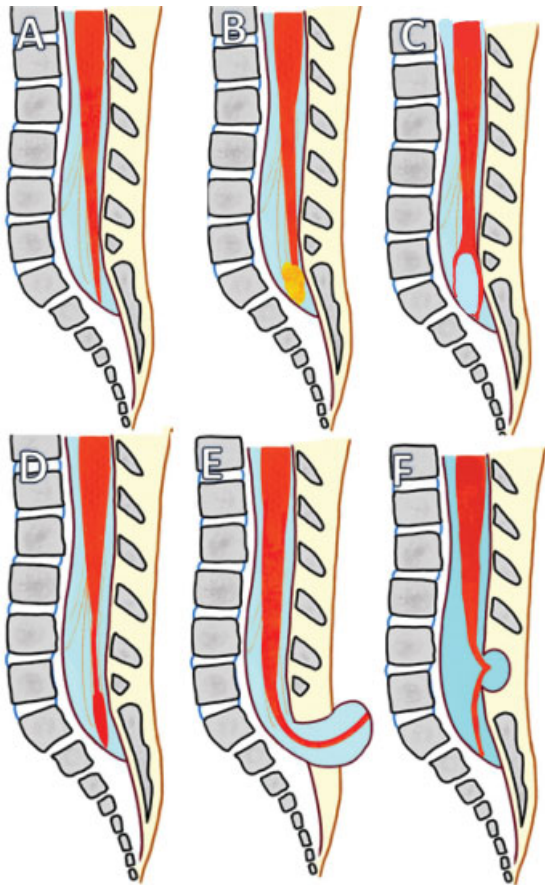

Fig. 22 Retained medullary cord (A) Thickened, abnormally low termination of cord without a clearly demarcated conus. (B) With apical lipoma. (C) With ventriculus terminalis cyst (D) Hour glass configuration of thickened conus. (E) Myelocystocele with herniation of the cord. (F) Partial herniation of the cord into the myelocystocele sac.

Table 7 RMCs and a close differential diagnosis: tight filum terminale

Retained Medullary Cord	Tight Filum Terminale
The shape of the conus altered/not demarcated	Conus shape unaffected
Low-lying conus	Low-lying/normal conus
Usually associated with tethered cord syndrome	Usually associated with tethered cord syndrome
Histological findings of RMCs include a dense glioneuronal core along with fibrofatty elements, an ependymal-lined central cavity, and vestigial nerve roots ¹⁹	No evidence of glioneuronal elements on Histopathology

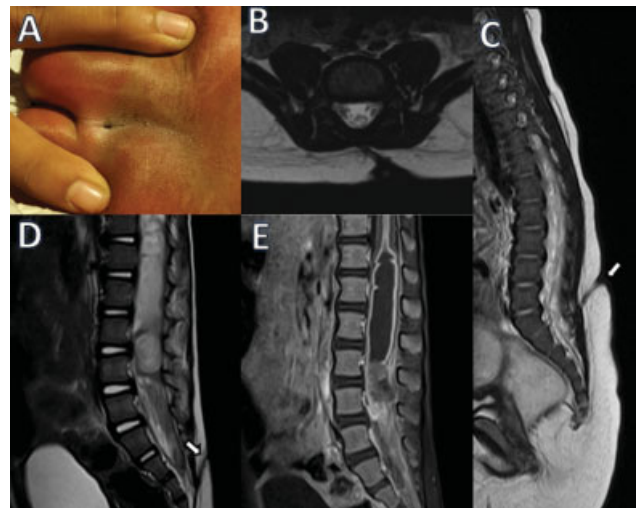

Fig. 23 Dorsal dermal sinus. (A) Patient presented with a midline opening above the gluteal cleft. (B) T1 axial MinIP, (C) T2 sagittal images showing a hypointense tract extending from the skin opening into the spinal canal. (D) Different patient shows thickened T2 hypointense thickened tract with an ill-defined T2 hyperintensity within the spinal canal. (E) On contrast, there is thick peripheral enhancement. This is a dorsal dermal sinus with intraspinal abscess, due to infection.

Table 8 Differences between a Limited dorsal myeloschisis and Congenital Dermal sinus

Limited dorsal myeloschisis (LDM)	Congenital dorsal dermal sinus (CDS)
Closed skin defect	Tract with lumen communicating with the skin opening
Fewer chances of infection and fewer neurological defects; hence, surgery needed only in cases of tethering	More chances of infection, more number of neurological defects, surgery even in asymptomatic cases in view of ascending infections
Tract: Intrathecal tracts clearly visible	Tract: Intrathecal tracts not visible
Attachment site: Clearly seen as hypointense round structure adhering to the dorsal aspect of the spinal cord above conus medullaris	Attachment site: variable and not clearly visible
Dorsal tenting of the spinal cord seen in nearly all patients	Dorsal tenting of the spinal cord is rare
Tethering is more common	Tethering is less common
Dermoid and (epi)dermoids are rare	Dermoid and (epi)dermoids are more common

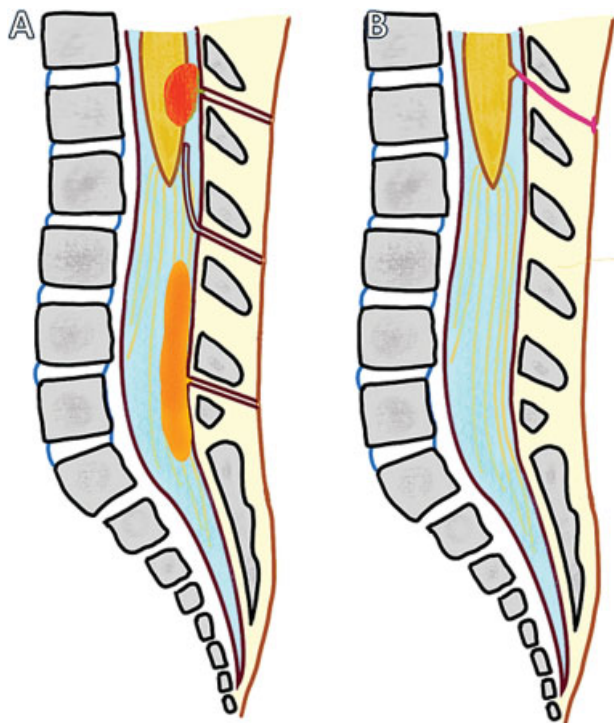

Fig. 24 Flat LDM vs. dorsal dermal sinus. (A) Illustration shows an epithelium lined tract communicating from the skin to the spinal canal. An external opening is noted at the skin. Associated epidermoid cyst and complications such as intraspinal abscess are shown. (B) Illustration shows a flat LDM, where a fibroneural stalk attaches from the skin to the spinal cord, causing tenting of the cord at its junction.

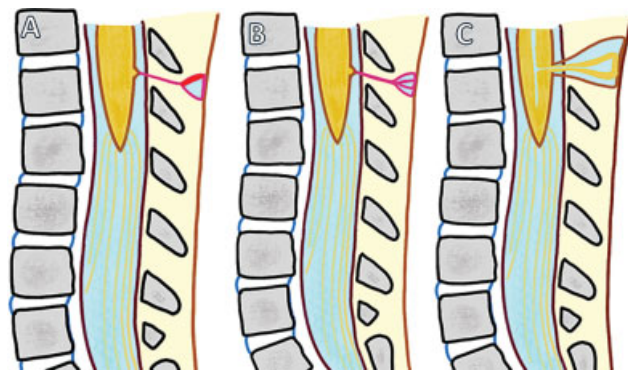

Fig. 25 Saccular LDM vs. cystomyelocele. (A) Illustration showing a thin fibroneural stalk attaching to the dome of a subcutaneous CSF-filled sac: dome stalk variant of saccular LDM. In (B), CSF fills and distends the canal of the fibroneural stalk, leading to a segmental myelocystocele variant of saccular LDM. (C) Illustration representing a myelocystocele, a different entity where the cord along with a dilated central canal herniates through a posterior defect.

the tight filum terminale (►Fig. 16 D), split cord malformations (►Fig. 32), caudal regression syndrome (►Fig. 35), limited dorsal myeloschisis (►Fig. 25A) meningoceles/meningomyeloceles (►Fig. 9) due to anchoring of the spinal cord/neural placode or filum terminale to the surrounding tissues occurring primarily or secondary to scarring or formation of a dermoid post-surgery and not just due to a low-lying

cord or a thick filum terminale. The tethering causes functional neurological deterioration resulting in motor and sensory dysfunction, muscle atrophy, urinary incontinence, decreased or hyperactive reflexes, spastic gait, and other deformities.

Persistent fifth ventricle: Evidence of a fifth ventricle not accompanied by other pathologies is a frequent finding that does not have pathological significance during the first 5 years of life.²¹ It is located immediately above the filum terminale and without contrast enhancement, differentiating it from other cystic lesions of the conus medullaris (►Fig. 22C).

Disorders of Midline Notochordal Integration

The process of fusion of paired notochordal anlagen to form a single midline notochordal process is called midline notochordal integration. Any abnormality at this stage results in longitudinal cord splitting. The most important conditions in this group are neurenteric cysts, dorsal enteric fistula (►Fig. 28), and diastematomyelia.

Dorsal enteric fistula and neurenteric cyst: The most severe form of disorder of midline notochordal integration is a dorsal enteric fistula, which is a fistulous communication between dorsal skin surface and bowel.

The spectrum of dorsal enteric remnants consists of (1) dorsal enteric fistula, (2) dorsal enteric sinus, (3) dorsal enteric cyst (neurenteric cyst), and (4) dorsal enteric diverticulum.

The dorsal enteric fistula (►Fig. 29) is due to a persistent connection between the endoderm and ectoderm, resulting in the splitting of the notochord. The fistula traverses the prevertebral soft tissue, the vertebral bodies, and the spinal canal with its contents. Any portion of this tract may involute or become fibrous, leading to a fistula or a cyst.

A Neurenteric cyst (►Fig. 30) is a localized form of dorsal enteric fistula. These cysts are typically seen in the extramedullary intradural compartment of the cervicothoracic spine; however, may be seen in other locations such as subcutaneous, intramedullary, or prevertebral planes. On MRI, neurenteric cysts usually appear iso-to-hyperintense to CSF on both T1- and T2-weighted images due to high protein content and show absent contrast enhancement.²²

An isolated (epi)dermoid appearing T2 hyperintense is an unusual differential in the case of intraspinal neurenteric cysts. The dermoid/epidermoid occurs due to epithelial rests within the neural tube (►Fig. 31).

The dorsal enteric sinus, a remnant of the posterior portion of the tract, has an opening on the skin surface. Dorsal enteric cysts are trapped remnants of the middle portion of the tract, found in the intraspinal or paraspinal compartments.

The dorsal enteric diverticulum is a tubular diverticulum arising from the bowel and represents a remnant of the anterior portion of the tract

There exists a high incidence of associated urogenital malformations and anorectal malformations.

Diastematomyelia

It is the most common form of defective midline notochordal integration. Due to defective midline integration, there are

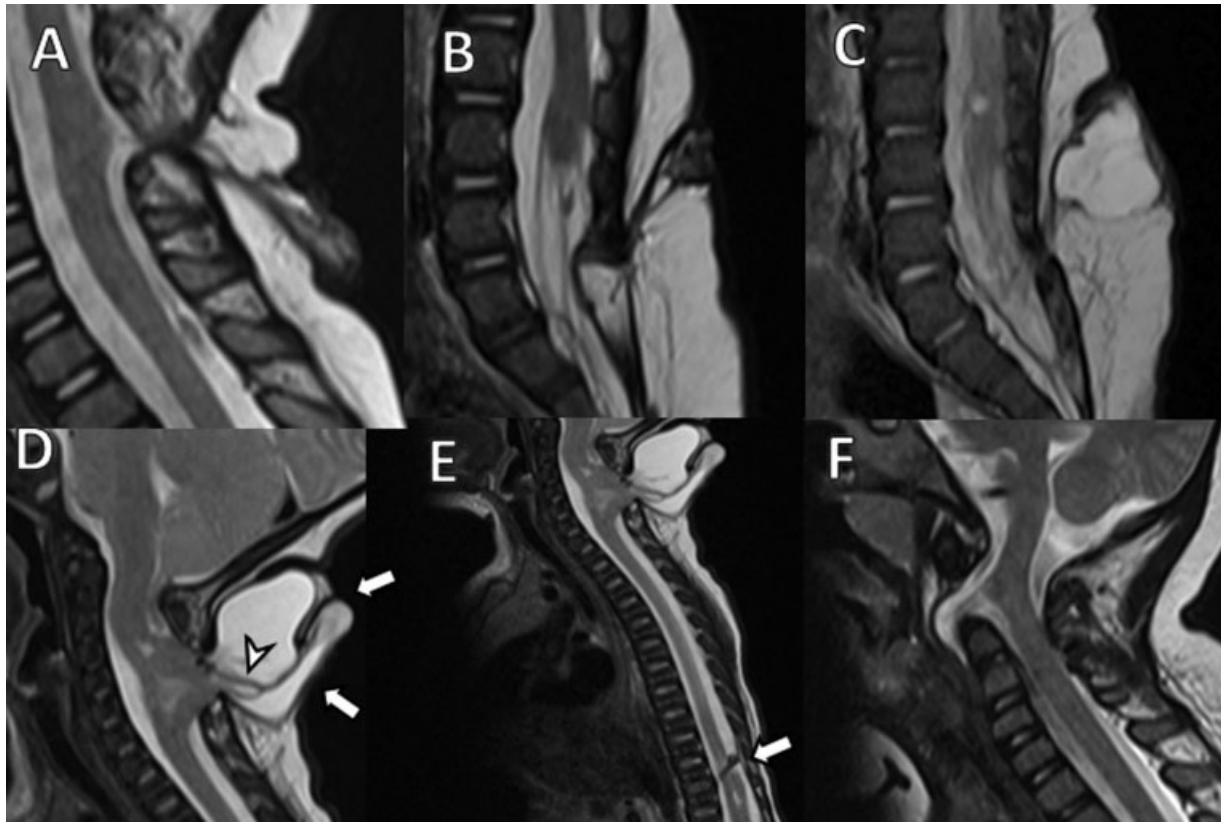

Fig. 26 Limited dorsal myeloschisis. (A) T2 sagittal image shows a linear fibroneural track extending from a flat subcutaneous component to the cervical spinal canal, with tenting at the junction. (B) T2 sagittal image showing similar lesion in the lumbar region: these are flat (non-saccular) LDM. (C) T2 sagittal image showing a linear fibroneural track extending from the spinal canal to the dome of the dilated sac in the subcutaneous plane. This is the dome stalk variant of saccular LDM. (D, E) T2 sagittal images of a different patient show a sacular LDM with cystomyelocele, with the CSF tracking into the dilated central canal of the fibroneural track (black arrowheads) surrounded by a CSF filled sac (small white arrows). Tenting of the cord without extension of the cord itself is seen in (D) (large white arrows). (F) Figure shows a fibroneural tract passing anteriorly into a CSF-filled sac: possibly an anterior LDM.

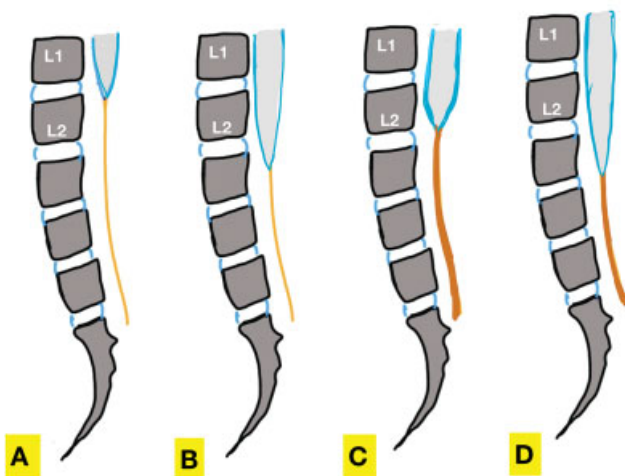

Fig. 27 Low-lying cord: the spectrum. (A) Normal cord termination with normal filum terminale. (B) Low-lying cord with a normal filum terminale. (C) Normal cord termination with a thick filum terminale. (D) Low-lying cord tight filum terminale.

two notochordal processes each of which induces the formation of separate neural plates with primitive streak tissue in between them. The development of the primitive streak tissue decides the type of diastematomyelia.

Pang et al. coined a new term called split cord malformations and divided it into two types. In type I diastematomyelia, the intervening primitive streak develops into a bone or cartilage, resulting in two hemicords in different dural sacs separated by an osseocartilaginous septum. Each of them includes a central canal, one dorsal, and one ventral root (→ Fig. 32). Type 1 is more common than type II. In type II diastematomyelia, the primitive streak is reabsorbed or forms a fibrous septum with the hemicords lying within the same dural sac. Diastematomyelia is commonly associated with vertebral anomalies and hydromyelia. A high-lying hairy tuft over a child's back is a reliable indicator for underlying diastematomyelia.

Diastematomyelia can be classified into three types depending on location 1) lumbar (most common), 2) lumbosacral, 3) thoracolumbar, and 4) cervicothoracic.

Composite types of split cord malformations (multi-level split cord malformations) are those with multiple levels of split cord in the same patient. Another classification, depending on the length of involvement, is divided into short-segment and long-segment types. When the split cord malformation is partial, it is called partial diastematomyelia (spinal cord cleft), seen associated with Klippel-Feil syndrome.²³ Split cord malformations include a wide

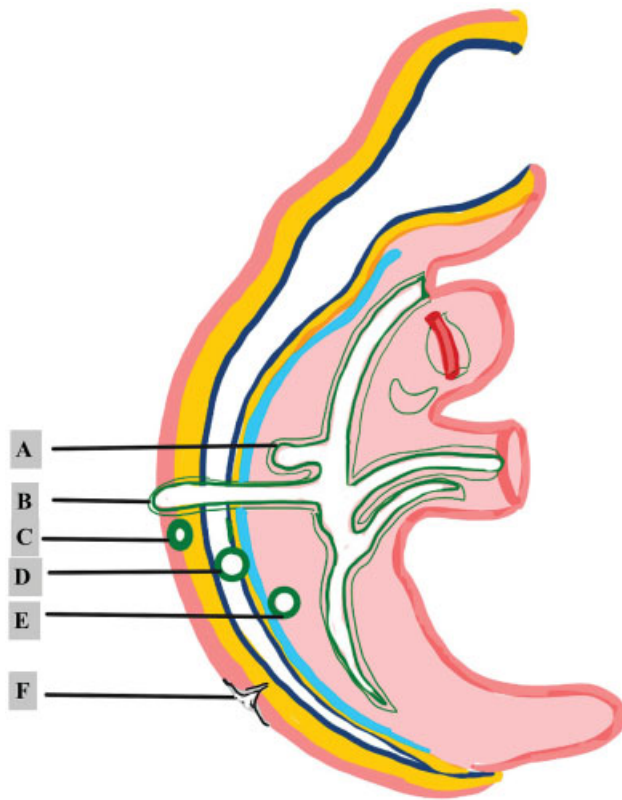

Fig. 28 Spectrum of neuroenteric remnants. (A) Dorsal enteric diverticulum. (B) Dorsal enteric fistula (C) Postvertebral neuroenteric cyst. (D) Intraspinal neuroenteric cyst. (E) Prevertebral neuroenteric cyst. (F) Dorsal enteric sinus.

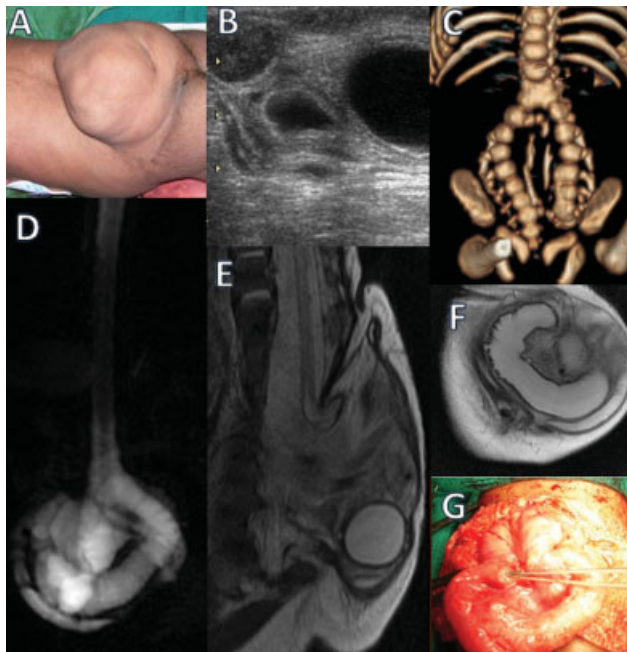

Fig. 29 Dorsoenteric fistula. (A) Patient presented with a large swelling over the back. (B) Ultrasonogram showing multiple dilated bowel loops within the swelling. (C) CT VRT image showing the split vertebral column with duplication of the vertebral bodies with posterior vertebral defect. (D) Myelogram, (E) T2 sagittal, (F) T2 coronal images showing herniation of bowel loops through the split cord. (G) Intraoperative image showing multiple herniated loops.

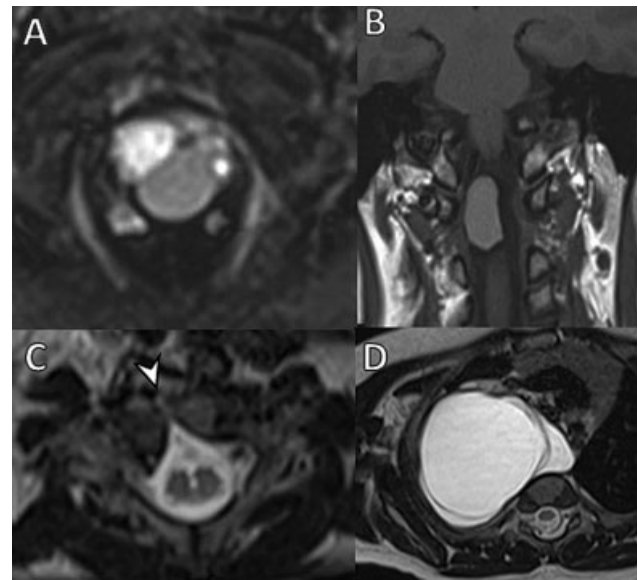

Fig. 30 Neuroenteric cyst. (A) T1 coronal image and (B) T2 axial image showing neuroenteric cyst appearing iso-to-hyperintense to CSF on both T1- and T2-weighted images. (C, D) T2 axial images showing an anterior mediastinal cystic lesion, communicating with the spinal canal through a vertebral cleft (arrowhead).

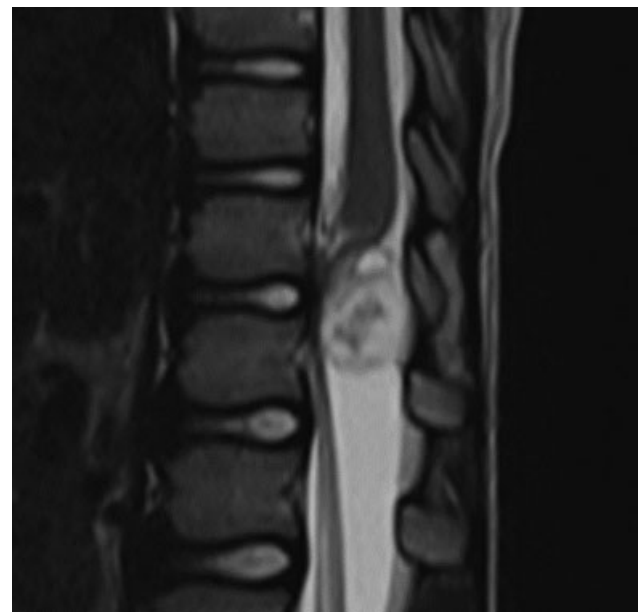

Fig. 31 Intraspinal dysraphism: epidermoid. (A) T2 sagittal image showing a heterogenous, T2 hyperintense mass lesion within the dural space compressing the cord anteriorly. This is an epidermoid cyst. Dermoids and epidermoids are differential diagnoses and to be considered for a neuroenteric cyst.

spectrum of spinal abnormalities, which may range from simple diastematomyelia to complete duplication of the spinal column with two hemicords.

Vertebral Duplication

Vertebral duplication of split cord malformation (SCM) is a rare abnormality. Affected individuals present with clinical pictures ranging from mild-to-very severe symptoms which

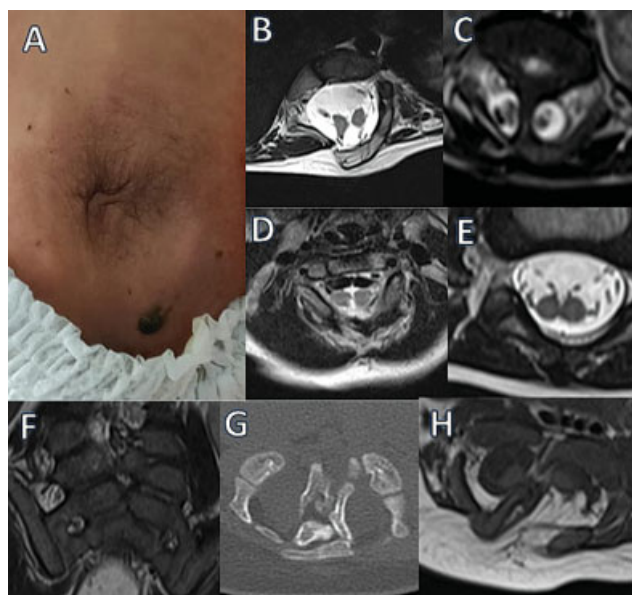

Fig. 32 Diastematomyelia. (A) Image shows hypertrichosis (fawn's tail) over the lumbar region. (B) T2 axial image showing diastematomyelia with a common dural sac: type 1. (C) T2 axial image showing diastematomyelia with a bony bar separating the hemicords: type 2. (D) T2 axial image showing type 1 diastematomyelia at the cervical level, a rare entity. (E) T2 axial image showing the cord cleft without splitting of the hemicords. (F) T1 coronal and (G) CT images showing duplication of the vertebral column. (H) There is a lipoma attached to the left hemicord, with the herniation of the lipoma and hemicord posteriorly through the spinal defect.

may be associated with gastrointestinal abnormalities such as neurenteric fistula, omphalocele or neurologic abnormalities such as myelomeningocele. Dorsolumbar and lumbar regions are the most affected sites. Vertebral duplication as such has double cords which are not separated by a septum unlike in Type 1 diastematomyelia but may be associated with diastematomyelia at a different level (→ Fig. 32F, G). Each cord had its own spinal canal within its own set of vertebrae.

Segmental spinal dysgenesis: Segmental spinal dysgenesis is characterized by a localized deformity of the thoracolumbar, lumbar, lumbosacral spine, which is associated with localized agenesis/dysgenesis spine and spinal cord. This occurs due to an abnormality of an intermediate segment of notochord occurring during gastrulation. SSD is a rare, complex, congenital, closed spinal dysraphism that meets the following criteria²⁶: (1) presence of congenital paraparesis/paraplegia with lower limb abnormalities; (2) multiple (more than one) formation and segmentation anomalies of the vertebra with or without kyphoscoliosis; (3) absent or malformed segment of the spinal cord and underlying nerve roots involving any spinal segment from the cervical to sacral region; and (4) visualization of the segment of spinal cord distal to the interrupted cord (→ Fig. 33).

It usually requires a multidisciplinary management approach based not only on the extent and severity of the dysgenetic cord but also on the cause (type 1 primary cord hypoplasia or type 2 secondary cord hypoplasia due to dysmorphic vertebra) of the spinal dysgenesis for further surgical management.²⁶



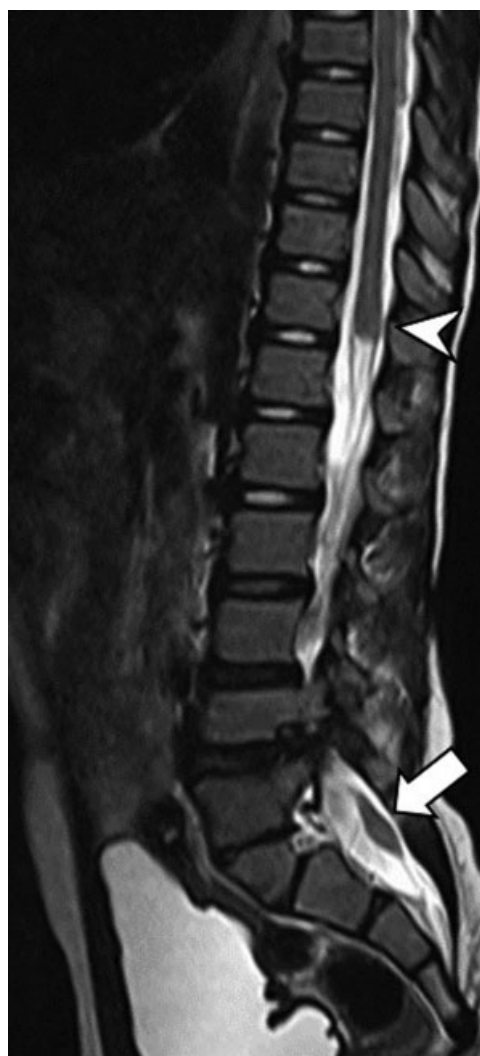

Fig. 33 Segmental spinal dysgenesis. T2 sagittal image showing focal dysgenesis of the spinal cord, with a rounded termination of the upper segment (arrowhead) and an abnormal sacral segment (arrow)

Caudal agenesis/caudal regression syndrome: It is characterized by partial or total agenesis of the spinal column and is commonly associated with genital anomalies, anal imperforation, pulmonary hypoplasia, renal aplasia or dysplasia, and limb abnormalities. This may be associated with syndromic complexes such as OEIS, VACTERL, and the Currarino triad (partial sacral agenesis, anorectal malformation, and presacral mass), wherein aberrations from the stage of midline notochordal integration and mesodermal proliferation result in combined abnormalities (→ Fig. 34).⁹

A low crown-rump length may be the first sign of CRS in the first trimester. At later stages, there is the abrupt interruption of the spine at dorsal, lumbar, or sacral level with femurs fixed in a "V" pattern.

Caudal regression syndrome is broadly divided into two types. In type I caudal regression syndrome, both caudal cell mass and notochord formation are affected, resulting in the high position (D12 vertebra) and abnormal termination of conus medullaris. There is an association of vertebral aplasia in the majority of patients.

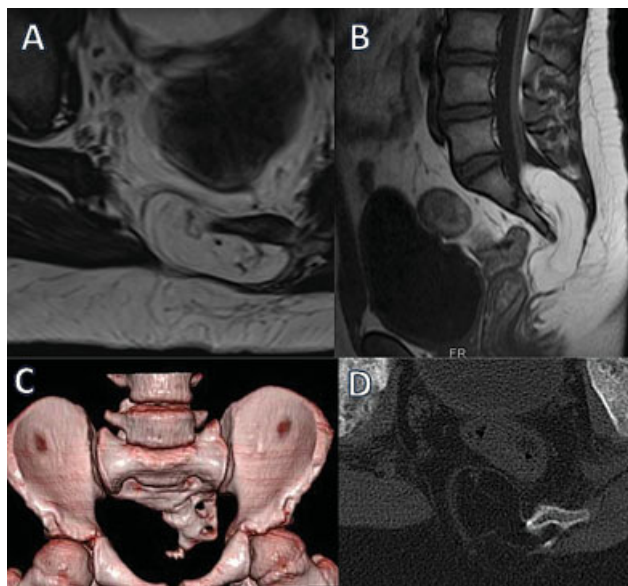

Fig. 34 Anterior lipomyelocele and an absent right hemisacrum. (A) T2 axial and (B) T1 sagittal images showing a lipoma with the lipoma: placode interface lying within the spinal canal. The lipoma herniates anteriorly and to the right through an absent right hemisacrum. The triad of sacral defect, anorectal malformation, and anterior spinal mass is Currarino's triad.

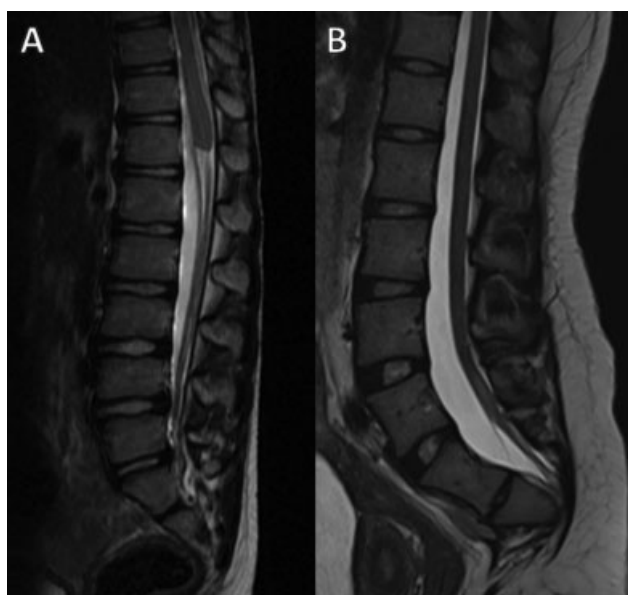

Fig. 35 Caudal regression syndrome. (A) T2 sagittal image showing the high position of a bulbous conus medullaris with abnormal termination and partial sacral agenesis. This is Type 1 caudal regression syndrome. (B) T2 sagittal image showing a low-lying cord tethered by a thick filum terminale, with partial sacral agenesis. This is type 2 caudal regression syndrome.

In type II caudal regression syndrome, there is abnormal development of the caudal cell mass with unaffected true notochord formation. Hence, there is defective secondary neurulation with normal primary neurulation. As a result, only the most caudal part of conus medullaris is absent in type II CA (– Fig. 35). Vertebral dysgenesis is less severe in these cases and these patients present with tethered cord syndrome as the conus in these cases is stretched and

tethered. In the case of lumbosacral classification, Pang's classification (1993) describes five types:

Type I: Total sacral agenesis (some lumbar vertebrae are missing)

Type II: Total sacral agenesis (lumbar vertebrae are not involved)

Type III: Subtotal sacral agenesis, S1 present

Type IV: Hemisacrum

Type V: Coccygeal agenesis²⁴

Sacrococcygeal Teratoma

Although sacrococcygeal teratoma is a tumor, the embryological origin is from the pluripotent cells of caudal cell mass. This tumor usually presents as a large complex solid–cystic mass caudal to the coccyx. Most of them are benign and contain derivatives from all three germ layers. Based on the presence of external and internal components, they are divided into four types: Type 1: primarily external, type 2: Equal external and internal portions, Type 3: primarily internal, and Type 4: entirely internal.

This could be diagnosed in antenatal ultrasound. In MRI, the mass has variable appearance depending on the internal contents, namely, fat, soft tissue, fluid, or calcium with a heterogeneous enhancement of solid components of the mass on post-contrast study.

The migration of pluripotent cells to unusual locations such as the level of cervical, dorsal, or lumbosacral vertebrae may also result in teratomas.²⁸

Spinal/Sacral Chordoma

Spinal/sacral chordomas are aggressive rare malignant masses of notochordal origin presenting as a firm mass.²⁹ They occur most commonly in the sacrococcygeal region (30–35%). They present as a large destructive T1/T2 heterointense lesion with SWI/GE showing variable intralesional hemorrhage, suggested by the presence of a blooming artifact.

Limitations

We have not analyzed the cutaneous manifestations and other system manifestations. We have not made a detailed analysis of vertebral anomalies and associated Arnold Chiari malformations. We have not analyzed the follow-up images of the patients after surgery.

Conclusion

We have tried to provide a structured approach in imaging of spinal dysraphism, with special emphasis and inclusion of recently documented unusual and complex dysraphisms, and proposed a new classification. Further study and verification are necessary to establish the clinical utility of the proposed system.

Presentation at a Meeting

Organization: 74th Annual Conference of IRIA: Dr. N. G. Gaddekar oration, 2021.

Place: Bengaluru
Date: Jan 21 to 24, 2021

Authors' Contributions

Conception and design, acquisition of data, data analysis and interpretation, manuscript editing and reviewing and final approval.

References

- Patel S, Barkovich AJ. Analysis and classification of cerebellar malformations. *Am J Neuroradiol* 2002;23(07):1074–1087
- Tortori-Donati P, Rossi A, Cama A. Spinal dysraphism: a review of neuroradiological features with embryological correlations and proposal for a new classification. *Neuroradiology* 2000;42(07):471–491
- Sadler TW. Embryology of neural tube development. *Am J Med Genet C Semin Med Genet* 2005;135C(01):2–8
- Moore K. Congenital Abnormalities of the Spine. In: Coley BD, ed. *Caffey's Pediatric Diagnostic Imaging*. Philadelphia, PA: Elsevier Saunders; 2013:449–60
- Melvin EC, George TM, Worley G, et al; NTD Collaborative Group. Genetic studies in neural tube defects. *Pediatr Neurosurg* 2000;32(01):1–9
- Chellathurai A, Ayyamperumal B, Thirumaran R, Kathirvelu G, Muthaiyan P, Kannappan S. Segmental spinal dysgenesis-"redefined". *Asian Spine J* 2019;13(02):189–197
- Gomi A, Oguma H, Furukawa R. Sacrococcygeal dimple: new classification and relationship with spinal lesions. *Childs Nerv Syst* 2013;29(09):1641–1645
- Pang D, Zovickian J, Oviedo A, Moes GS. Limited dorsal myelomelia: a distinctive clinicopathological entity. *Neurosurgery* 2010;67(06):1555–1579, discussion 1579–1580
- Dias MS, Azizkhan RG. A novel embryogenetic mechanism for Currarino's triad: inadequate dorsoventral separation of the caudal eminence from hindgut endoderm. *Pediatr Neurosurg* 1998;28(05):223–229
- Reutter H, Hilger AC, Hildebrandt F, Ludwig M. Underlying genetic factors of the VATER/VACTERL association with special emphasis on the "Renal" phenotype. *Pediatr Nephrol* 2016;31(11):2025–2033
- Dias MS, Walker ML. The embryogenesis of complex dysraphic malformations: a disorder of gastrulation? *Pediatr Neurosurg* 1992;18(05–06):229–253
- Morota N, Ihara S, Ogiwara H. New classification of spinal lipomas based on embryonic stage. *J Neurosurg Pediatr* 2017;19(04):428–439. Doi: 10.3171/2016.10
- McLone DG, Knepper PA. The cause of Chiari II malformation: a unified theory. *Pediatr Neurosci* 1989;15(01):1–12
- Kumar J, Afsal M, Garg A. Imaging spectrum of spinal dysraphism on magnetic resonance: a pictorial review. *World J Radiol* 2017;9(04):178–190
- Uchino A, Mori T, Ohno M. Thickened fatty filum terminale: MR imaging. *Neuroradiology* 1991;33(04):331–333 [PMID: 1922748 DOI: 10.1007/BF00587817]
- Brown E, Matthes JC, Bazan C III, Jinkins JR. Prevalence of incidental intraspinal lipoma of the lumbosacral spine as determined by MRI. *Spine* 1994;19(07):833–836
- Rossi A, Biancheri R, Cama A, Piatelli G, Ravegnani M, Tortori-Donati P. Imaging in spine and spinal cord malformations. *Eur J Radiol* 2004;50(02):177–200
- Patwardhan V, Patanakar T, Patkar D, Armao D, Mukherji SK. MR imaging findings of intramedullary lipomas. *Am J Roentgenol* 2000;174(06):1792–1793
- Pang D, Zovickian J, Moes GS. Retained medullary cord in humans: late arrest of secondary neurulation. *Neurosurgery* 2011;68(06):1500–1519, discussion 1519. Doi: 10.1227/NEU.0b013e31820ee282
- Lee SM, Cheon JE, Choi YH, et al. Limited dorsal myelomelia and congenital dermal sinus: comparison of clinical and MR imaging features. *AJNR Am J Neuroradiol* 2017;38(01):176–182
- Coleman LT, Zimmerman RA, Rorke LB. Ventriculus terminalis of the conus medullaris: MR findings in children. *Am J Neuroradiol* 1995;16(07):1421–1426
- Alrabeeah A, Gillis DA, Giacomantonio M, Lau H. Neurenteric cysts—a spectrum. *J Pediatr Surg* 1988;23(08):752–754
- Vieira VLG, Bertholdo D. Klippel-Feil syndrome accompanied by partial cleft of the cervical spine: a not-so-unusual combination? *Radiol Bras* 2019;52(01):65–66
- Pang D. Sacral agenesis and caudal spinal cord malformations. *Neurosurgery* 1993;32(05):755–778, discussion 778–779
- Muthukumar N. Thoracic myelocystoceles—two variants. *Acta Neurochir (Wien)* 2006;148(07):751–756, discussion 756
- Chellathurai A, Ayyamperumal B, Thirumaran R, Kathirvelu G, Muthaiyan P, Kannappan S. Segmental Spinal Dysgenesis—"Redefined". *Asian Spine J* 2019;13(02):189–197
- Morioka T, Murakami N, Kanata A, Tsukamoto H, Suzuki SO. Retained medullary cord with sacral subcutaneous meningocele and congenital dermal sinus. *Childs Nerv Syst* 2020;36(02):423–427
- Kosmaidou-Aravidou Z, Siabalioti G, Karpathios S, Grigori P, Panani A. Prenatal diagnosis of a cervical teratoma with a cytogenetic study. *J Matern Fetal Neonatal Med* 2006;19(06):377–379
- D'Amore T, Boyce B, Mesfin A. Chordoma of the mobile spine and sacrum: clinical management and prognosis. *J Spine Surg* 2018;4(03):546–552