

# **Extrauterine Listeriosis in the Gravid Mouse Influences Embryonic Growth and Development**

M. Mitsu Suyemoto<sup>1</sup>, Terri S. Hamrick<sup>1na</sup>, Patricia A. Spears<sup>1</sup>, John R. Horton<sup>1nb</sup>, Ida M. Washington<sup>2nc</sup>, Edward A. Havell<sup>1</sup>, Luke B. Borst<sup>1</sup>, Paul E. Orndorff<sup>1\*</sup>

1 Department of Population Health and Pathobiology, College of Veterinary Medicine, North Carolina State University, Raleigh, North Carolina, United States of America, 2 Department of Biomedical Sciences, College of Veterinary Medicine, North Carolina State University, Raleigh, North Carolina, United States of America

### **Abstract**

Gravid mice and other rodents inoculated with *Listeria monocytogenes* typically fail to clear an intrauterine infection and either succumb or expel their intrauterine contents. We took advantage of this property to investigate the effects of an extrauterine infection on parameters of pregnancy success. Pregnant mice were selected for our study if they showed no clinical signs of listeriosis following oral inoculation at 7.5 gestational days (gd), and had no detectable intrauterine colony forming units (cfu) at near term (18.5 gd). The range of oral doses employed was 10<sup>6</sup>-10<sup>8</sup> cfu per mouse for two listerial serotype strains (4nonb and 1/2a). At all doses, inoculation resulted in a decrease in average near-term (18.5 gd) fetal weight per litter compared to sham inoculated controls. Additionally, embryonic death (indicated by intrauterine resorptions) was exhibited by some inoculated mice but was absent in all sham inoculated animals. In parallel experiments designed to detect possible loss of placental function, gravid uteruses were examined histopathologically and microbiologically 96 h after oral inoculation. Placental lesions were associated with high (> 10<sup>6</sup>), but not low (< 10<sup>2</sup>) or absent intrauterine cfu. In vitro, mouse embryonic trophoblasts were indistinguishable from mouse enterocytes in terms of their sensitivity to listerial exposure. A model consistent with our observations is one in which products (host or bacterial) generated during an acute infection enter embryos transplacentally and influences embryonic survival and slows normal growth in utero.

Citation: Suyemoto MM, Hamrick TS, Spears PA, Horton JR, Washington IM, et al. (2013) Extrauterine Listeriosis in the Gravid Mouse Influences Embryonic Growth and Development. PLoS ONE 8(8): e72601. doi:10.1371/journal.pone.0072601

Editor: Roy Martin Roop II, East Carolina University School of Medicine, United States of America

Received April 8, 2013; Accepted July 10, 2013; Published August 14, 2013

Copyright: © 2013 Suyemoto et al. This is an open-access article distributed under the terms of the Creative Commons Attribution License, which permits unrestricted use, distribution, and reproduction in any medium, provided the original author and source are credited.

**Funding:** Grants R03Al064217, R21Al064333 and 1R21Al083838 from the National Institutes of Health funded the research contained in this manuscript. The funders had no role in study design, data collection and analysis, decision to publish, or preparation of the manuscript.

Competing interests: The authors have declared that no competing interests exist.

- \* E-mail: paul orndorff@ncsu.edu
- a Current address: Department of Pharmaceutical Sciences, School of Pharmacy, Campbell University, Buies Creek, North Carolina, United States of America
- ¤b Current address: Institute for Genome Sciences and Policy, Duke University, Durham, North Carolina, United States of America
- ¤c Current address: Office of Animal Care, Seattle Children's Research Institute, Seattle, Washington, United States of America

# Introduction

Foodborne listeriae that escape the intestinal lumen, enter the circulation and multiply in the liver and spleen [1]. Microorganisms that are not quickly eliminated, re-enter the circulation and infect other vital organs [2]. In these instances, nongravid hosts typically experience neurological complications; whereas, gravid individuals have complications of pregnancy [3]. Ample experimental evidence from rodent models indicates that a gravid individual is the equal of her nonpregnant counterpart in containing the initial infection to the liver and spleen, but the disease takes a devastating turn when escaping listeriae colonize the gravid uterus [4–6]. This is due to the uterus serving as an immunologically privileged nidus that perpetuates infection [7] from the time of blastocyst

implantation and subsequently through embryonic development [8]. The effect of an extrauterine infection on pregnancy success is unclear even though, in rodents, the uterus is relatively resistant to infection compared to the liver and spleen [4,5,8,9]. In orally inoculated gravid mice, the rate of intrauterine infection is *ca*. half that of the liver and spleen [5].

Mice have an 18.5-20 gestation day (gd) period and development takes place most rapidly between 5.5 and 9.5 days. During this period the embryo is highly susceptible to toxic hematogenously borne agents [10] and can serve as a sensitive indicator of the effects of an extrauterine listerial infection. This is particularly true in animals with hemochorial placentation (humans, rodents [11]) where blood borne infectious agents, and their products, come into direct contact with embryonic trophoblastic cells [12]. In mice orally

inoculated at 7.5 gd, the intrauterine infection rate (determined ca. 96 h post inoculation) is indistinguishable from the death rate in animals inoculated in parallel and allowed to proceed to term [5]. Similarly, in other rodents, there is no indication that an intrauterine infection can be effectively cleared without expulsion of the intrauterine contents [7]. These results imply that inoculated gravid animals that lack signs of disease during gestation are those most likely to have experienced an extrauterine infection.

Herein, we report that orally inoculated gravid animals that showed no signs of infection, or any evidence of intrauterine colonization produced near term fetuses of lower average weight and had an increased incidence of embryo resorptions. We found no histological evidence of placental damage during acute extrauterine infections and no evidence that mouse embryonic trophoblasts were unusually sensitive to listerial exposure in vitro.

# **Materials and Methods**

### **Ethics Statement**

This study was carried out in strict accordance with the recommendations in the Guide for the Care and Use of Laboratory Animals of the National Institutes of Health. The study was approved by the North Carolina State University Institutional Animal Care and Use Committee (Assurance Number: A3331-01).

## **Bacterial strains and growth conditions**

The mouse oral virulent *L. monocytogenes* serotype 4nonb strains F6214-1, PAS351 [5], and F6212 (referred to as G9599 by Pine et al. [13]) were employed as well as the serotype 1/2a strain 10403S [14]. PAS351 is a genetically marked version of F6214-1 employed in inoculations in a 1:1 mixture. In some experiments, a 1:1 mixture of F6214-1 and PAS351 was used in order to detect possible infectious bottlenecks [8]. This precaution proved unnecessary and total listerial numbers are presented unless otherwise indicated. Bacteria were propagated at 37° C, in brain heart infusion (BHI) broth, or BHI broth supplemented with 1.5% agar (Difco). Broth cultures were grown overnight with shaking. The resulting stationary phase culture was subcultured and grown with shaking to logarithmic phase (OD<sub>600</sub> 0.3-0.6).

## Timed pregnant mice

CD-1 mouse pairings were carried out by housing one male with three females in the evening. Pregnant mice were identified by the presence of a postcoital vaginal plug the following morning. Gestational days (gd) were established based on an initial 0.5 gd determination the morning following mating. Sets of nonpregnant and 6.5 gd pregnant mice were inoculated either orally or intragastrically with the doses and strains of *L. monocytogenes* specified in the Results section.

### Inoculations and organ infectivity

Bacteria were harvested by centrifugation and the pellet resuspended in phosphate buffered saline (PBS). Colony

forming units [cfu] were determined as previously described [5]. Mice were orally inoculated with a 20  $\mu$ l volume after depriving them of water for 2 h [15] or via gavage as previously described [5]. Organ infectivity, including intrauterine infection, was determined at various time points using methods previously described [15].

### Histological methods

In those instances where the gravid uteruses were examined histologically, one uterine horn was fixed in 10% neutral buffered formalin, processed into paraffin, sectioned and stained for microscopic examination, as previously described [5]. Histological assessments were conducted by a veterinary pathologist (author LB) blinded to infection status. Lesions, when present, were confined to the placenta with no histologic changes noted in the embryos. For each mouse, histologic evidence of inflammation and infection were scored for 5 embryo/placental units as follows: Inflammatory changes consisting of neutrophilic infiltration into the placenta, fibrin deposition, and necrosis were subjectively scored for severity (normal = 0, mild =1, moderate =2 and severe =3). Intrauterine infection was assessed separately using Gram-stained sections and the presence or absence of listerial organisms was scored as 0 (absent) or 1 (present) in 5 embryo/placental units. Aggregate uterine inflammation and infection scores for each mouse were created by summing scores of the 5 embryo/ placental units.

### Cell lines and cell culture methods

The mouse enterocyte cell line, MODE K [16], was propagated as a monolayer under conditions previously described [5]. The mouse trophoblastic cell line, SM10 [17,18], was propagated as a monolayer in RPMI 1640 medium containing 5% FBS, 1 mM sodium pyruvate, 50  $\mu M$  2-mercaptoethanol.

# Listerial plaque assays on MODE K and SM10 monolayers

Bacteria were suspended in 1.0 ml of Dulbecco's Modified Eagle Medium (DMEM) and 5% FBS at various concentrations were added to monolayers in 6 well (35 mM) tissue culture plates for 10 min. Subsequent listerial removal and incubation in the presence of gentamicin sulfate (5  $\mu$ g/ml) was as described in Hamrick et al. [5]. Plaques were detected and enumerated as previously described [19].

## Statistical analysis

Standard deviation of the mean was calculated with the aid of the Microsoft Excel STDEV function. Standard error was calculated by dividing the standard deviation by the square root of the number of samples. Significant differences between means were determined using Student's t test with the aid of the Excel's TTEST function and Fisher's exact test with the aid of GraphPad Prism® version 5.04. Linear regression analysis was done using Excel's LINEST, FTEST, STEYX functions. The alpha error probability threshold was P <0.05.

**Table 1.** Pregnancy outcomes from gravid mice showing no signs of listeriosis and culture-negative intrauterine contents.

					Total			Number of		
		Number of	Mice with		number of		Average viable	mice with	Average	Average
Strain	Dose per	mice	viable	Average litter	viable	Average viable	fetal weight (g)	resorbed	resorptions pe	r resorptions per
inoculated	mouse'	examined	fetuses	size°	fetuses	fetal weight (g)	per litter	embryos	gravid mouse	viable fetus
Sham	0	5	5	14.2 ± 1.9	71	1.43 ± 0.15	1.43 ± 0.07	0	0	0
F6212	1 x 10 <sup>6</sup>	3	3	$14.0 \pm 3.6$	42	1.34 ± 0.08	1.34 ± 0.06	2	1	0.07
F6212	1 x 10 <sup>7</sup>	2	1	15.0 ± (0)	15	1.28 ± 0.05	1.29 ± (0)	1	4	0.53
F6212	1 x 10 <sup>8</sup>	4	4	14.5 ± 2.4	58	1.31 ± 0.12	1.31 ± 0.00	0	0	0
10403S	1 x 10 <sup>7</sup>	5	4	13.3 ± 1.5	53	1.33 ± 0.13	1.34 ± 0.11	1	2.6	0.25

Average values significantly different from the sham inoculated group are in bold.

- a. Mice were intragastrically inoculated the colony forming units (cfu) denoted, or sham inoculated with PBS at 6.5 gd as described in the text.
- b. Only litters with viable fetuses are considered. Only viable fetuses were counted in litter size determinations. ± denotes standard deviation (SD). A parenthetical SD indicates that a single litter was examined and consequently could not be included in the statistical analysis.
- c. Calculations were made by summing the average fetal weight per litter and diving by the number of gravid animals in each group. A parenthetical SD value indicates that a single litter was examined and consequently could not be included in the statistical analysis.
- d. One mouse inoculated with F6212 at 1 x  $10^7$  cfu and one mouse inoculated with 10403S had only resorbed embryos, no viable ones.

#### Results

### The influence of extrauterine listeriae on pregnancy

Gravid animals, gavage inoculated at 7.5 gd with varying doses of two different listerial serogroup strains, were sacrificed at 18.5 gd (near term). Among the animals that showed no clinical signs of infection were those that were visibly gravid by 18.5 gd. Other inoculated animals that showed no clinical signs of infection were found, at necropsy, to have never been pregnant, or in 2 cases, had resorbed all their embryos. Homogenates of the entire uterus and intrauterine contents of all mice (excluding nonpregnant individuals) yielded no detectable listeriae. Mice that displayed clinical signs of infection (e.g., piloerection, huddling) either died or exhibited hemorrhaging and expulsion before the 18.5 gd near-term time point. In gravid asymptomatic mice, we noted (Table 1) that average litter size was not influenced by listerial inoculation at any dose or strain employed. However, other parameters of fetal well-being showed significant differences between the sham and listeriae inoculated mice. In particular, gravid mice inoculated with strain F6212 had litters with significantly lower average fetal near-term weights than sham inoculated mice-regardless of dose. Gravid mice inoculated with strain 10403S. although showing a similar reduction in average pup weight per litter, had means that were not distinguishably different. If the average weight of all pups was considered, rather than the average weight per litter, then inoculation with either strain resulted in pups of significantly lower birthweight.

In addition to the lower fetal weights, embryo resorption was only observed in inoculated animals. At some inoculation doses, resorption rates, calculated as resorptions per viable fetus, occurred at rates significantly higher than in sham inoculated animals (refer to Table 1). Resorption site morphology and size indicated that the resorptions occurred within 48-72 h of inoculation.

# Uterine histological examination 96 h following oral inoculation at 6.5 gd

One uterine horn from each of 5 orally inoculated gravid mice (each receiving ca. 2 x 108 cfu of strain F6214-1) was examined histologically. At the time of sacrifice 96 h later, all five mice exhibited detectable cfu in their colon contents, spleen, and (with one exception) liver (Table 2). Two of the mice had intrauterine listerial cfu detected in the uterine horn taken for microbiological analysis. Evaluation of the horn taken for histologic examination revealed no lesions in the placenta and embryos from mice that showed no cfu in their opposite uterine horn (e.g., mouse 2, Figure 1A). However, lesions consisting of suppurative inflammation and necrosis with intralesional bacilli were readily detected in the animal with the highest intrauterine listerial cfu (mouse 7, Figure 1B). The mouse having comparatively few uterine cfu (mouse 5, Table 2) appeared histologically normal using our scoring system and indistinguishable from mice having no detectable cfu.

### Trophoblast sensitivity to listerial exposure in vitro

Mouse embryonic trophoblastic cells (SM10) were compared to mouse enterocyte cells (MODE K) for their ability to provide a protective environment for listerial growth over a wide range of exogenous listerial doses. We reasoned that, if listerial exposure was detrimental to the host cell's ability to support growth, then it would be reflected most quantitatively in a loss of plaquing efficiency due to a loss of the cell's ability to exclude gentamicin. Linear regression analysis revealed that MODE K and SM10 monolayers were indistinguishable (F test) in their ability to effectively support gentamicin protected intracellular growth over a wide exposure range with no demonstrable loss of plaquing efficiency ( $\mathbb{R}^2 > 0.95$ ) with dose (Figure 2) or loss of monolayer integrity (Figure 2 inset).

**Table 2.** Listerial cfu in mouse tissues 96 h post inoculation<sup>a</sup>

		cfu recove	red from:	_	Histopathology scores		
Mouse							
reference							
number	Uterus	Spleen	Liver	Colon	Inflammati	on Infection	
2	0	1.15 x 10 <sup>3</sup>	5.00 x	5.00 x	0	0	
2			10¹	10¹		U	
3	0	7.80 x 10 <sup>3</sup>	5.45 x	3.50 x	0	0	
3			10 <sup>3</sup>	10 <sup>2</sup>		U	
5	7.00 x	2.50 x 10 <sup>5</sup>	1.80 x	7.50 x	0	0	
5	10 <sup>2</sup>	2.50 X 10°	10 <sup>5</sup>	10 <sup>2</sup>	U	U	
6	0	9.85 x 10 <sup>3</sup>	0	3.00 x	0	0	
0			U	10 <sup>2</sup>		U	
7	5.90 x	4.90 x 10 <sup>6</sup>	1.90 x	3.75 x	6	3	
1	10 <sup>6</sup>	4.90 X 10°	10 <sup>6</sup>	10 <sup>4</sup>	6	3	

<sup>&</sup>lt;sup>a</sup> Nine mice at 6.5 gestational days were orally inoculated with ca. 2 x 10<sup>s</sup> cfu of strain F6214-1. Four mice were later found not to be pregnant. Results from the remaining 5 mice are tabulated.

### **Discussion**

Most descriptions of gestational listeriosis concentrate on fetal loss or the neonatal complications attendant with intrauterine colonization. Very little is known about uncomplicated listeriosis in which the infection remains extrauterine. Nevertheless, the effects could be profound, especially early in gestation where 50% of spontaneous abortions before 20 gestational weeks (i.e., miscarriages-the most common form of pregnancy loss [20]) are of uncertain etiology [21]. In the present study, we examined populations of clinically normal gravid mice that had been intragastrically inoculated with L. monocytogenes to see if there was an influence of an extrauterine infection on pregnancy success. Untoward effects were readily detected. The effects could not be attributed simply to placental damage or to or to a hypersensitivity of trophoblasts to listerial exposure. A model most consistent with our observations is one in which detrimental products (host or bacterial) generated during an acute subclinical infection enter the embryo through a fully functioning placenta.

Examination of inoculated gravid mice revealed that litter size was not detectably influenced. Since litter size influences birth weight, the constant litter size allowed us to directly compare the average near-term weights of pups from individual mothers (i.e., each n equals a gravid animal with pups of an average birth weight) as well as in aggregate (i.e., each n equals an individual pup with a specific birth weight). Regardless of the type of analysis employed, there was a striking reduction in near-term birthweight associated with inoculation of listerial strain F6212. Strain 10403S exhibited an influence on birth weight if pups were compared in aggregate but not if compared by individual mother. In contrast to the

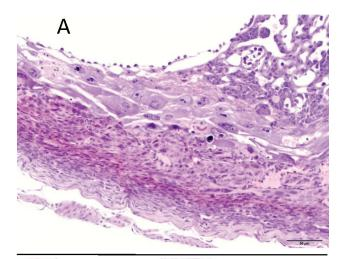

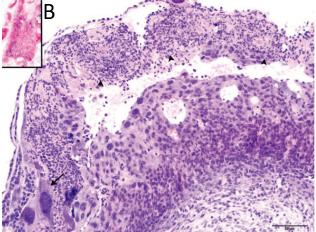

Figure 1. Histological examination of conceptuses from mice with intrauterine and extrauterine infections. Hematoxylin/eosin stained sections of the conceptuses from two of five mice identified in Table 2 are shown. (A) Uterus and placenta (200x magnification) of mouse 2 with no detected uterine cfu: no lesions were noted. (B) Uterus and placenta (200x magnification) from mouse 7, showing > 106 uterine listerial cfu. The arrow heads denote inflammation and necrosis indicated by the degenerative neutrophils mixed with cellular debris and fibrin that have focally effaced the chorionic plate. The arrow identifies an infected giant trophoblast that has intracellular gram positive rods (see Gram-stained inset: 1000x).

doi: 10.1371/journal.pone.0072601.g001

serogroup 4 strains we employed (F6212, F6214-1), the serogroup 1/2a strain employed (10403S) is regarded as attenuated in mice via the oral route because of its failure to effectively translocate from the intestinal lumen [5,22,23]. Any influence on development would thus be attributable to a luminal translocating factor. Alternatively, our prior studies indicate that strain 10403S exhibits a degree of luminal escape, especially in pregnant animals [5]. This escape may be sufficient to produce the effects witnessed.

b. Cfu are tabulated per organ (limit of detection 50 cfu per organ).

c. Sum of scores for 5 embryos obtained from each mouse as determined in a blinded study described in the text.

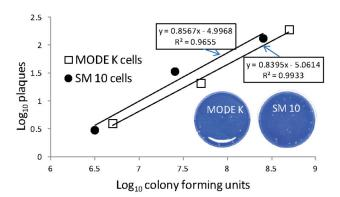

Figure 2. Linear regression analysis of plaquing efficiency supported by MODE K (enterocyte) and SM10 (trophoblast) monolayers. Listerial strain F6214-1 was employed in the comparison. The inset shows representative monolayers with listerial plaques on each cell type for comparison. MODE K designates our mouse enterocyte cell line and SM10 our mouse trophoblast cell line.

doi: 10.1371/journal.pone.0072601.g002

An embryo resorption rate was readily calculated in the inoculated animals but no resorptions occurred in the sham inoculated animals. Resorptions are analytically valuable because the size and appearance of the resorption site allows an accurate estimate of the time the embryo stopped developing [24]. In all cases herein noted, resorption occurred within 48-72 h post inoculation (a period corresponding to the acute listerial infection [5]).

When employing graded doses ( $10^6$ - $10^9$  cfu) of strain F6212, we found that even at the lowest dose employed ( $ca.\,0.01~LD_{50}$  in gravid animals [5]) an influence on mean fetal weight and resorption rate could be readily detected. However, there was no trend toward progressively lower birth weights and increased resorption rates with dose. The lack of a trend is likely due to our requirement that all enrolled animals show no disease signs. That is, some animals clearly had to resist larger inoculating doses than others, but all had to share the common trait of doing this successfully.

# References

- Melton-Witt JA, Rafelski SM, Portnoy DA, Bakardjiev AI (2012) Oral infection with signature-tagged *Listeria monocytogenes* reveals organspecific growth and dissemination routes in guinea pigs. Infect Immun 80: 720-732. doi:10.1128/IAI.05958-11. PubMed: 22083714.
- Farber JM, Peterkin PI (1991) Listeria monocytogenes, a food-borne pathogen. Microbiol Rev 55: 476-511. PubMed: 1943998.
- 3. Orndorff PE, Hamrick TS, Smoak IW, Havell EA (2006) Host and bacterial factors in listeriosis pathogenesis. Vet Microbiol 114: 1-15. doi:10.1016/j.vetmic.2005.12.003. PubMed: 16414211.
- Bakardjiev AI, Stacy BA, Portnoy DA (2005) Growth of Listeria monocytogenes in the guinea pig placenta and role of cell-to-cell spread in fetal infection. J Infect Dis 191: 1889-1897. doi: 10.1086/430090. PubMed: 15871123.
- Hamrick TS, Horton JR, Spears PA, Havell EA, Smoak IW et al. (2003) Influence of pregnancy on the pathogenesis of listeriosis in mice inoculated intragastrically. Infect Immun 71: 5202-5209. doi:10.1128/ IAI.71.9.5202-5209.2003. PubMed: 12933865.
- Redline RW, Lu CY (1987) Role of local immunosuppression in murine fetoplacental listeriosis. J Clin Invest 79: 1234-1241. doi:10.1172/ JCI112942. PubMed: 3104403.

Mechanistically, resorption and low birthweight could be caused by a loss of placental function or by the structure's effective transfer of compounds produced (or induced) by circulating listeriae. We found no histologic evidence of placental damage in the absence of listerial intrauterine colonization. Similarly, we found no evidence that listerial exposure impaired mouse trophoblast monolayer function or appearance when compared to a control mouse enterocyte monolayer. These results suggest that placental function is not easily lost by simple listerial exposure--such as during a transient bacteremia.

Our present model is that a listerial infection generates products (bacterial or host derived) that cross the placenta slow normal embryonic growth (producing lower birthweights) and less frequently, produce embryonic death. In mice, the products of other infectious agents associated with resorptions and fetal growth impairment (in particular, periodontal member of the Campylobacter genus [25,26]) have been proposed to act through lipopolysaccharide (LPS)-stimulated TNF- $\alpha$ production to produce resorptions [27]. Whereas these infections are typically chronic and involve intrauterine colonization, it is possible that, in the gram positive listeriae, wall teichoic acid and lipoteichoic acid may act similarly to LPS. Also, it is well known that TNF-α production is associated with listerial infection in mice [28]. In a recent report on the role of T regulatory cells in murine fetal wastage during listerial infection by Rowe et al. [29], the authors note an extrauterine effect on fetal resorptions following intravenous inoculation of low doses of strain 10403S at midgestation (10.5 gd), that are (in part) similar to the effects reported here. The authors suggest an immune mediated detrimental effect on fetal viability. Further studies, with well defined host and listerial mutants (e.g., teichoic acid mutants), may identify and better define the factors involved.

# **Author Contributions**

Conceived and designed the experiments: MMS TSH IMW EAH PEO. Performed the experiments: MMS TSH PAS JRH IMW EAH LBB PEO. Analyzed the data: MMS TSH PAS IMW EAH LBB PEO. Wrote the manuscript: PAS EAH PEO.

- Bakardjiev AI, Theriot JA, Portnoy DA (2006) Listeria monocytogenes traffics from maternal organs to the placenta and back. PLOS Pathog 2: e66. doi:10.1371/journal.ppat.0020066. PubMed: 16846254.
- Suyemoto MM, Spears PA, Hamrick TS, Barnes JA, Havell EA et al. (2010) Factors associated with the acquisition and severity of gestational listeriosis. PLOS ONE 5: e13000. doi:10.1371/journal.pone. 0013000. PubMed: 20885996.
- Poulsen KP, Faith NG, Steinberg H, Czuprynski CJ (2011) Pregnancy reduces the genetic resistance of C57BL/6 mice to *Listeria* monocytogenes infection by intragastric inoculation. Microb Pathog 50: 360-366. doi:10.1016/j.micpath.2011.02.003. PubMed: 21320586.
- Chernoff N, Kavlock RJ (1982) An in vivo teratology screen utilizing pregnant mice. J Toxicol Environ Health 10: 541-550. doi: 10.1080/15287398209530275. PubMed: 7161814.
- Robbins JR, Bakardjiev AI (2012) Pathogens and the placental fortress. Curr Opin Microbiol 15: 36-43. doi:10.1016/j.mib.2011.11.006. PubMed: 22169833.
- Zeldovich VB, Robbins JR, Kapidzic M, Lauer P, Bakardjiev AI (2011) Invasive Extravillous Trophoblasts Restrict Intracellular Growth and

- Spread of *Listeria monocytogenes*. PLOS Pathog 7: e1002005. PubMed: 21408203.
- Pine L, Malcolm GB, Plikaytis BD (1990) Listeria monocytogenes intragastric and intraperitoneal approximate 50% lethal doses for mice are comparable, but death occurs earlier by intragastric feeding. Infect Immun 58: 2940-2945. PubMed: 2117576.
- Conlan JW (1997) Neutrophils and tumour necrosis factor-alpha are important for controlling early gastrointestinal stages of experimental murine listeriosis. J Med Microbiol 46: 239-250. doi: 10.1099/00222615-46-3-239. PubMed: 9126825.
- Spears PA, Suyemoto MM, Palermo AM, Horton JR, Hamrick TS et al. (2008) A Listeria monocytogenes mutant defective in bacteriophage attachment is attenuated in orally inoculated mice and impaired in enterocyte intracellular growth. Infect Immun 76: 4046-4054. doi: 10.1128/IAI.00283-08. PubMed: 18559424.
- Vidal K, Grosjean I, evillard JP, Gespach C, Kaiserlian D (1993) Immortalization of mouse intestinal epithelial cells by the SV40-large T gene. Phenotypic and immune characterization of the MODE-K cell line. J Immunol Methods 166: 63-73. doi: 10.1016/0022-1759(93)90329-6. PubMed: 7693823.
- Sharma RK (1998) Mouse trophoblastic cell lines: I--Relationship between invasive potential and TGF-beta 1. In Vivo 12: 431-440. PubMed: 9827348.
- Bowen JA, Hunt JS (1999) Expression of cell adhesion molecules in murine placentas and a placental cell line. Biol Reprod 60: 428-434. doi:10.1095/biolreprod60.2.428. PubMed: 9916011.
- Spears PA, Suyemoto MM, Hamrick TS, Wolf RL, Havell EA et al. (2011) In vitro properties of a *Listeria monocytogenes* bacteriophage-resistant mutant predict Its efficacy as a live oral vaccine strain. Infect Immun 79: 5001-5009. doi:10.1128/IAI.05700-11. PubMed: 21930759.
- Zinaman MJ, Clegg ED, Brown CC, O'Connor J, Selevan SG (1996) Estimates of human fertility and pregnancy loss. Fertil Steril 65: 503-509. PubMed: 8774277.

- Brown S (2008) Miscarriage and Its Associations. Semin Reprod Med 26: 391-400. doi:10.1055/s-0028-1087105. PubMed: 18825607.
- Lecuit M, Vandormael-Pournin S, Lefort J, Huerre M, Gounon P et al. (2001) A transgenic model for listeriosis: role of internalin in crossing the intestinal barrier. Science 292: 1722-1725. doi:10.1126/science. 1059852. PubMed: 11387478.
- Wollert T, Pasche B, Rochon M, Deppenmeier S, van den Heuvel J et al. (2007) Extending the host range of *Listeria monocytogenes* by rational protein design. Cell 129: 891-902. doi:10.1016/j.cell. 2007.03.049. PubMed: 17540170.
- Papaioannou VE, Behringer RR (2012) Early embryonic lethality in genetically engineered mice: diagnosis and phenotypic analysis. Vet Pathol 49: 64-70. doi:10.1177/0300985810395725. PubMed: 21233329.
- Bobetsis YA, Barros SP, Lin DM, Arce RM, Offenbacher S (2010) Altered gene expression in murine placentas in an infection-induced intrauterine growth restriction model: a microarray analysis. J Reprod Immunol 85: 140-148. doi:10.1016/j.jri.2010.04.001. PubMed: 20478622.
- O'Sullivan AM, Doré CJ, Coid CR (1988) Campylobacters and impaired fetal development in mice. J Med Microbiol 25: 7-12. doi: 10.1099/00222615-25-1-7. PubMed: 2961890.
- Gendron RL, Nestel FP, Lapp WS, Baines MG (1990) Lipopolysaccharide-induced fetal resorption in mice is associated with the intrauterine production of tumour necrosis factor-alpha. J Reprod Fertil 90: 395-402. doi:10.1530/jrf.0.0900395. PubMed: 2250238.
- Havell EA (1987) Production of tumor necrosis factor during murine listeriosis. J Immunol 139: 4225-4231. PubMed: 3693903.
- Rowe JH, Ertelt JM, Xin L, Way SS (2012) Listeria monocytogenes cytoplasmic entry induces fetal wastage by disrupting maternal Foxp3+ regulatory T cell-sustained fetal tolerance. PLOS Pathog 8: e1002873. PubMed: 22916020.