

## Review Article

# Advances in Imaging for Atrial Fibrillation Ablation

**Andrew D'Silva<sup>1</sup> and Matthew Wright<sup>1,2</sup>**

<sup>1</sup> Cardiovascular Division, Kings College London BHF Centre, NIHR Biomedical Research Centre at Guy's and St. Thomas' NHS Foundation Trust, London WC2R 2LS, UK

<sup>2</sup> Department of Cardiology, Rayne Institute, St. Thomas' Hospital, Westminster Bridge Road, London SE1 7EH, UK

Correspondence should be addressed to Matthew Wright, matthew.wright@kcl.ac.uk

Received 1 December 2010; Accepted 30 December 2010

Academic Editor: Allan G. Farman

Copyright © 2011 A. D'Silva and M. Wright. This is an open access article distributed under the Creative Commons Attribution License, which permits unrestricted use, distribution, and reproduction in any medium, provided the original work is properly cited.

Over the last fifteen years, our understanding of the pathophysiology of atrial fibrillation (AF) has paved the way for ablation to be utilized as an effective treatment option. With the aim of gaining more detailed anatomical representation, advances have been made using various imaging modalities, both before and during the ablation procedure, in planning and execution. Options have flourished from procedural fluoroscopy, electroanatomic mapping systems, preprocedural computed tomography (CT), magnetic resonance imaging (MRI), ultrasound, and combinations of these technologies. Exciting work is underway in an effort to allow the electrophysiologist to assess scar formation in real time. One advantage would be to lessen the learning curve for what are very complex procedures. The hope of these developments is to improve the likelihood of a successful ablation procedure and to allow more patients access to this treatment.

## 1. Introduction

Atrial fibrillation (AF) is the commonest cardiac arrhythmia and carries with it significant morbidity and mortality, specifically increasing risk of stroke and heart failure.

With increasing age, AF becomes a more prevalent problem, from 0.5% at 50–59 years to almost 9% at age 80–89 years from US registry data [1]. Figures as high as 17% in those aged 84 years and above have been quoted from European populations [2]. The associated economic burden is considerable and accounts for approximately 1% of the UK's National Health Service (NHS) budget currently, which is expected to rise two-fold in the next 25 years [3].

Management of AF requires individual tailoring to each patient, considering rhythm versus rate control strategies, and managing embolic risk. Since the introduction of the new European Society of Cardiology guidelines on the management of AF, the potential application of catheter ablation has expanded. Catheter ablation is recommended for those patients who are symptomatic and have failed at least one antiarrhythmic medication [4].

However, considering patients with minimal or no heart disease, who are symptomatic with paroxysmal AF, the

relative safety of the technique in the hands of experienced operators make it suitable for catheter ablation to be considered as an initial therapy in this selected population. Moreover, given the frequent and serious adverse effects associated with long-term amiodarone treatment, in younger patients it is reasonable to consider catheter ablation as an alternative.

Given the complexity and invasive nature of AF ablation, with the small risk of severe complications, there must be sufficient potential benefit to justify the procedure for each individual. Patients with either persistent AF or long-standing persistent AF tend to require extensive and repeated ablation procedures. In addition, in patients with structural heart disease (congestive heart failure, coronary artery disease, and left ventricular hypertrophy) success with catheter ablation is more difficult to achieve. Therefore in these groups, given the lack of a clear benefit-risk ratio, it seems reasonable to recommend that they should be refractory to antiarrhythmic medication before ablation is considered [4].

Interestingly, there is evidence that patients with AF-related comorbidity may gain from a primary ablation strategy. In those with heart failure, left atrial ablation

conferred significant improvements in ejection fraction and functional end-points such as exercise tolerance [5, 6]. The atrial contribution to the ejection fraction achieved by restoring sinus rhythm in this setting is around 10% [7].

## 2. Ablation Strategies

The initial strategy of catheter ablation for atrial fibrillation spawned from the success of the surgical maze procedure, where the atria are cut into electrically disconnected pieces that are too small to sustain AF [8, 9]. From 1995 to 1997, the most common technique employed was the right atrial maze ablation, which enjoyed limited success [9, 10].

Since the demonstration, in 1998, that the majority of patients with paroxysmal AF have the arrhythmia originating from pulmonary vein ectopy [11], catheter ablation has become a far more successful and common intervention. In the US, approximately 50,000 ablations are performed per year, with 60,000 AF ablations in Europe per year.

Unfortunately, at present, there exists a substantial unmet demand for catheter ablation due to the lack of centres with operators able to perform the procedure. Catheter ablation is technically demanding and operators require a high degree of skill and experience, integrated with an intimate knowledge of anatomy and electrophysiology of the left atrium. This leads to long training times for an electrophysiologist to become fully trained in AF ablation. Even in the hands of the most proficient, success rates for a single ablation procedure for paroxysmal AF are only in the magnitude of 60–85% [12, 13]. For persistent AF, pulmonary vein isolation alone is able to maintain sinus rhythm in only 10–30% of patients [14–16].

There are a few possibilities to account for procedure failure. The first is that the pulmonary vein was not truly isolated at the index procedure. The second is that the ablated tissue recovers conduction and the third relies on the development of a new connection. The most likely cause for pulmonary vein reconnection is the first, inadequate lesion delivery at the original procedure. Factors contributing to this include poor catheter stability, inability to achieve transmural lesions, and acute tissue oedema which can cause both temporary isolation and limits power delivery to underlying tissue [17].

In the case of persistent AF, the lower success rates may be attributed to the atria being, more commonly, larger and having more fibrosis [18]. The electrical remodelling that occurs with persistent AF changes the substrate for arrhythmia, so that success with a curative ablation approach, in comparison to paroxysmal AF, is more likely to depend on targeting additional triggers within atrial substrates outside the pulmonary veins [19–21]. As such, often more than one ablation procedure is required to achieve electrical isolation, including the delivery of left atrial linear lesions [22]. Two such useful lines are the left atrial roof line and the lateral mitral isthmus line [23, 24].

Adding complexity to the achievement of successful pulmonary vein isolation is the variable anatomy of the pulmonary veins. Normally, the left atrium has four pulmonary veins draining into it, right and left superior and inferior

veins; however, anatomical variants exist. Commonly, these include an additional right middle vein (present in 23% of cases), common ostia (e.g., a left common ostia is seen in 35% of cases) and, less commonly, pulmonary veins that connect to the left atrium by its roof. Successful outcome is determined by the ability to completely electrically isolate these veins [25–27].

Technology has a role here to tackle these factors and improve the success of ablation procedures. Specifically, advances in imaging allow better anatomical localization of left atrial structures to guide lesion delivery and prevent complications. These, although rare, can be devastating.

When procedures are performed in high-volume centres by high-volume operators, outcomes are better, and major complication rates have been reported in the order of 2–3% [7, 28–33]. However, on a worldwide scale, major complications may be as high as 6% [34]. These may range from complications relating to any vascular access procedure to transient ischaemic attack, stroke, pulmonary vein stenosis, atrio-oesophageal fistula formation, valve damage, cardiac tamponade, and death [4].

## 3. Imaging to Help the Electrophysiologist

At present, no imaging modality can serve as a substitute to operator experience and appreciation of each patient's individual anatomy. There is no definitive evidence that any imaging tool used in addition to simple fluoroscopy leads to improved patient outcomes. However, the learning curve to AF ablation is substantial, and advanced imaging modalities may accelerate this process, provide a safety aspect to less experienced operators, and make ablation procedures easier and quicker.

Every clinical electrophysiology (EP) laboratory is equipped with an X-ray system designed to provide fluoroscopic imaging of the heart. For many years this was the only form of procedural imaging available, occasionally being supplemented with transoesophageal and transthoracic echocardiography in limited cases. Common to all X-ray imaging, although cardiac catheters are well visualised, the soft tissue of myocardium is not. Imaging of the cardiac chambers is indirect through relation to the cardiac silhouette (Figure 1). Even with the limited information gained, selective pulmonary venous angiography is able to help to delineate the pulmonary venous antrum and guide ablation. The walls of the left atrium can be indirectly assessed by bolus injection of contrast, which can be augmented by manoeuvres that minimize atrial emptying such as adenosine or rapid ventricular pacing. Critically, during ablation procedures, fluoroscopy can be used to detect complications from the procedure, such as cardiac tamponade where the excursion of the cardiac silhouette decreases before the development of any clinical compromise in the patient [35]. Inadvertent pericardial puncture and aortic puncture can be identified with characteristic flows of contrast. However, the major disadvantage of using X-ray fluoroscopy as the sole imaging modality is that all images obtained are two-dimensional representations of three-dimensional structures.

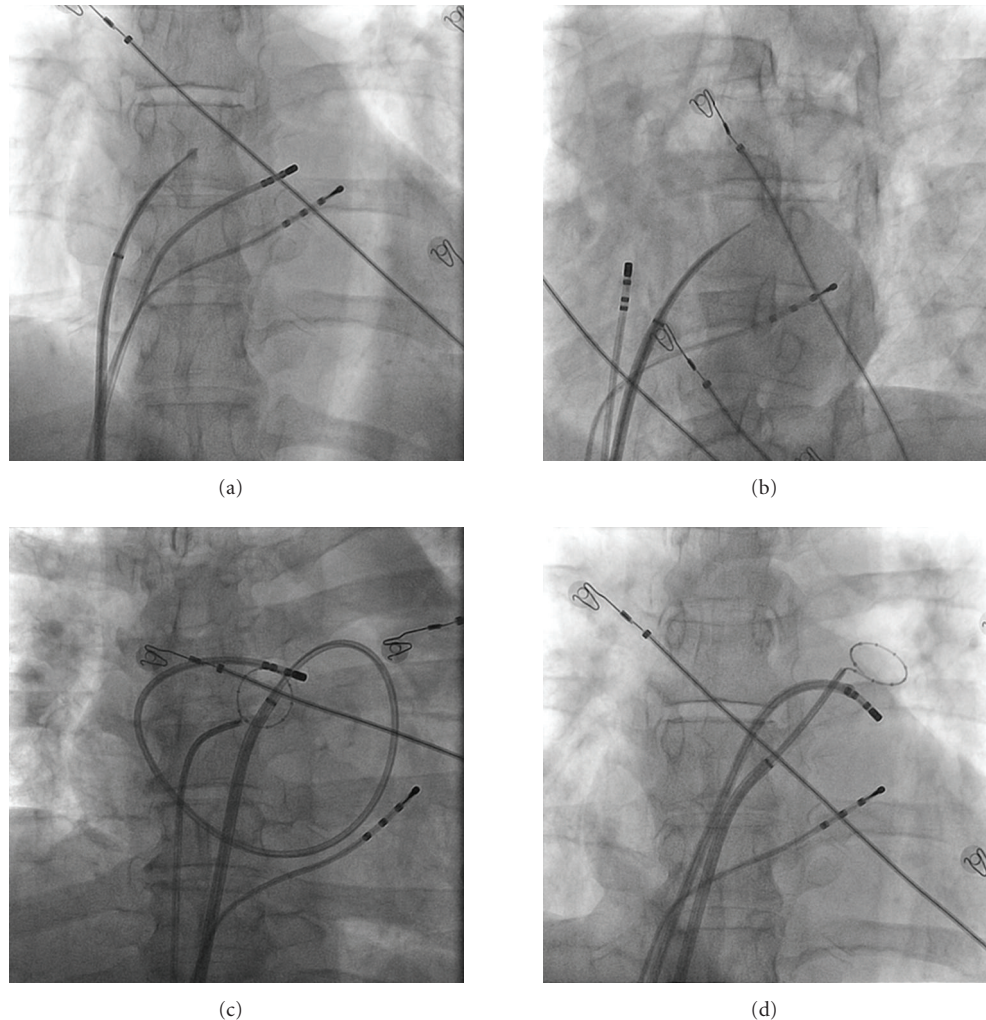

FIGURE 1: Fluoroscopy as a sole imaging modality. Fluoroscopy is still one of the most widely used imaging modalities to guide ablation. Considerable experience is needed to interpret the images and perform a safe procedure. (a) Demonstrates staining of the interatrial septum prior to transseptal puncture (b), at which point a small amount of contrast can just be seen in the left atrium after being injected via the transseptal needle. In (c) a large loop has been made by the ablation catheter, which opposes to the walls of the left atrium. In (d) the ablation catheter is at the ostium of the left superior pulmonary vein with the circular mapping catheter in the left superior vein. The difficulty that fluoroscopy has in visualising soft tissue is apparent.

#### 4. Electroanatomic Imaging Modalities

To combat some of these problems, electroanatomic mapping systems were developed. These systems used magnetic fields or changes in impedance to generate a three-dimensional geometric map of the left atrium. In this way the ablation catheter is localised in three-dimensional space. As with most imaging technologies in their infancy, the maps generated were fairly crude representations of the complex left atrial anatomy (Figure 2).

Further developments of the imaging systems have led to more accurate representations of the left atrium. The first that came into use for the planning of ablation procedures was preprocedural computed tomography (CT). Although the images obtained of the left atrium were of great value to the operator, unfortunately, CT images could not be displayed concurrently with the fluoroscopic

imaging acquired in the electrophysiology lab during the procedure initially. Sophisticated software was used to bridge the gap by development of systems capable of overlaying the segmented CT images of the left atrium directly onto the live fluoroscopy screen [36] or into a 3D electroanatomic mapping system [37–42]. For the electrophysiologist, this brought the beginning of 3D representation of individual patient's cardiac anatomy into the procedural lab, displayed over real-time fluoroscopy. A secondary benefit was that extracardiac structures could also be visualized, such as the oesophagus. When ablating in the posterior wall of the left atrium, one of the most feared and lethal complications that can occur is the formation of an oesophageal fistula [43–45]. By displaying the relationship of the oesophagus to the left atrium, adjustments can be made to the energy delivered through ablation lesions, aiming to minimize this risk.

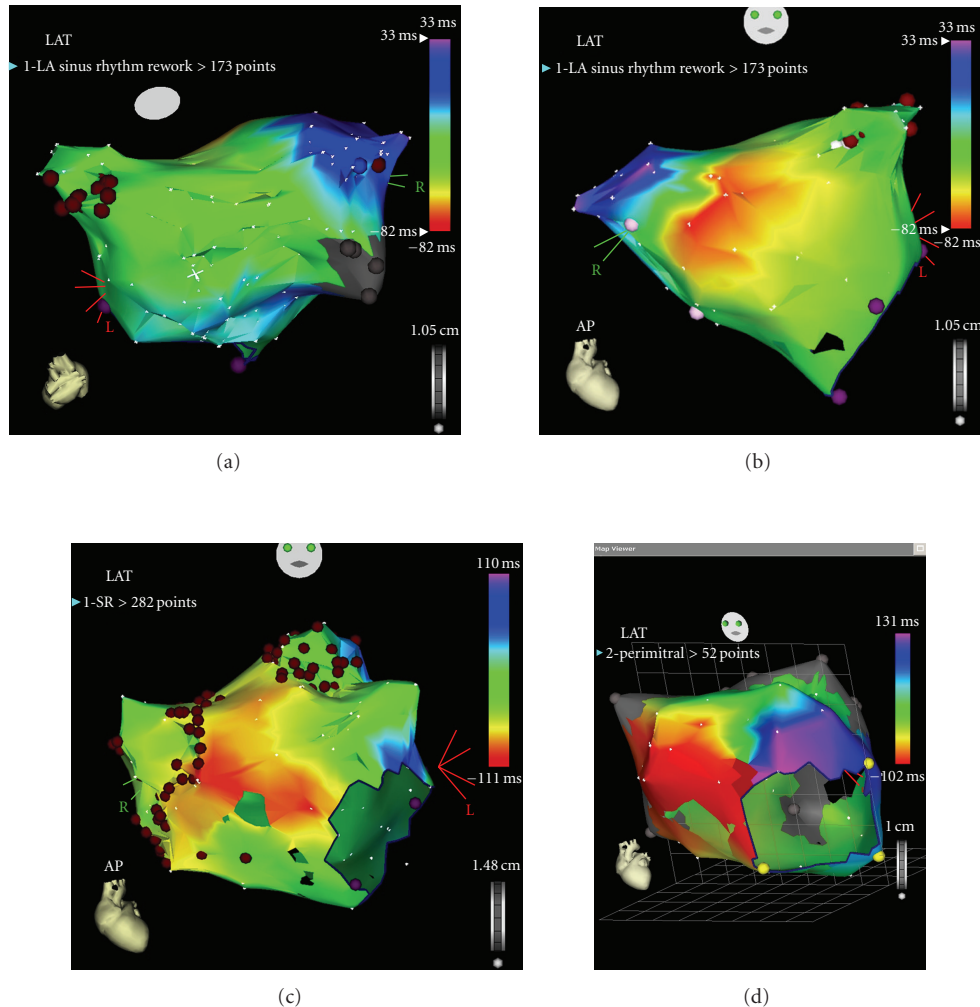

FIGURE 2: 3D electroanatomic imaging. The CARTO system uses small magnets in the tip of the catheter that are able to accurately locate the tip of the catheter within a small magnetic field created by magnets placed under the patient. Using this system, the catheter is moved within the patient's heart to build a 3D shell. Activation timing can be allocated to each point that has been collected to form activation maps. The 3D representation of the left atrium with this early system is still somewhat from a true representation. (a, b) Demonstrate a posteroanterior and anteroposterior views of a reconstructed left atrium. Ablation lesions have been added during ablation in (c). (d) Is an activation map of the left atrium in a patient with perimitral flutter. The different colours represent isochrones of activation. The entire cycle length can be seen around the mitral annulus.

This integrated system requires manual registration of the segmented left atrium to the patient with various methods available to achieve this. Despite this adjustment, images are remarkably accurate to within 0.3 mm [46]. However, registration of the 3D images is sometimes difficult due to changes that have occurred between the CT scan taking place and the ablation procedure. This underlies one of the most important limitations of this imaging modality. The usual lag time between CT scan and ablation procedure is a matter of days. During this time the patient's rhythm may have changed, the volume status of the patient is likely to be different, and, most importantly, the patient's position on the procedure table is different to that in the CT scanner. These changes may affect the left atrium; however, it is not known whether they produce clinically relevant differences.

Superseding CT imaging, with the aim of overcoming these difficulties, rotational angiography was developed [25, 26, 47–50]. One major advantage is that this modality utilizes the fluoroscopy system that is routinely available in the electrophysiology lab. With rotational angiography, the left atrium is isocentred and opacified with contrast, which can be achieved in a variety of ways [25, 47, 51], then the C-arm rotates around the patient in a 240° arc over 4 seconds. The data set created is read by the electrophysiology system in the same way as a preprocedural CT scan. As such, imaging is performed during the procedure and displayed on the live fluoroscopy screen (Figure 3).

Registration accuracy is not a concern; this can be checked rapidly by placing a catheter within the superior pulmonary veins and looking for the drop off between

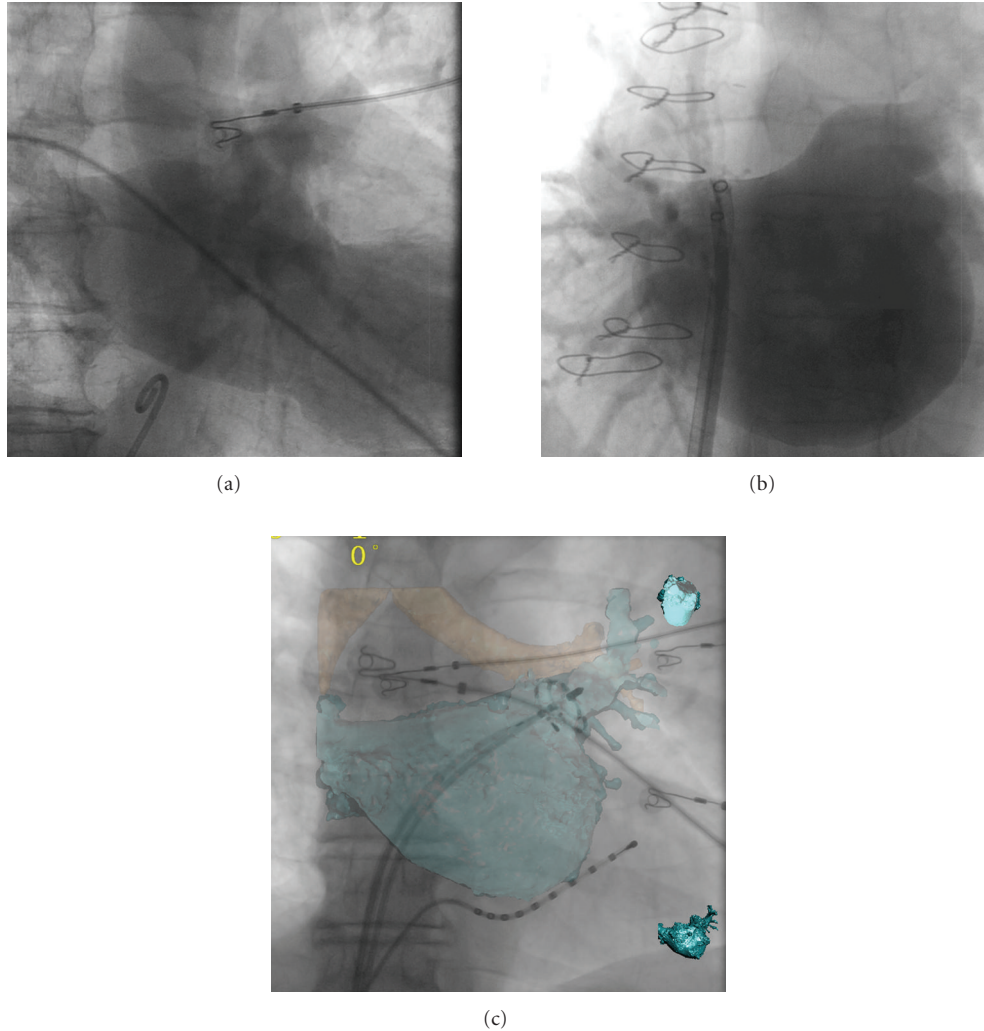

FIGURE 3: Rotational angiography. A tremendous improvement on fluoroscopy was the development of rotational angiography. Here the C-arm used for fluoroscopy rapidly rotates around the patient while contrast opacifies the left atrium. ((a) Contrast injected in the right atrium and then a delay of 8 seconds until the LA opacifies, (b) direct injection into the left atrium), following segmentation of the resulting dataset, which is semiautomatic; a 3D anatomical accurate shell can then be superimposed on the live fluoroscopy (c) to aid with ablation, or exported to other mapping systems.

the pulmonary vein ostium and the left atrial body. If the patient moves during the procedure, the anatomy can be re-registered quickly, using the trachea as an anatomical landmark [52]. Another advantage of rotational angiography over CT is that the radiation dose to the patient is less.

The operator is able to see the exact position of critical structures including the ostia of the pulmonary veins, any anomalous pulmonary veins, and the ridge between the left atrial appendage and the left superior vein. This has the potential to improve the success of pulmonary vein isolation through accurate anatomical planning and also avoid pulmonary vein stenosis, which occurs in around 1–3% of cases [53], when ablation is performed inside the pulmonary vein.

These imaging tools have yet to translate into clear improvement in patient outcomes [54, 55]. In one retrospective study, there was a suggestion that 3D electroanatomical

systems with integrated CT imaging led to better procedural outcomes [37]. The same group later published a prospective randomised trial, which did not demonstrate any difference in patient outcomes when CT integration was employed [41]. As the authors concluded, procedural success is dependent on the successful isolation of pulmonary veins, regardless of the technology used to achieve it. This has further been backed up by data on patients undergoing lung transplantation. In patients receiving double lung transplantation (which results in “isolation” of all pulmonary veins) virtually no patients (0.5%) went on to have AF compared to 30% of similar patients undergoing either single lung transplantation or thoracic surgery [56].

Comparing Carto XP to rotational angiography, a two-centre study, with over 90 patients, demonstrated equivalent results in procedural success and fluoroscopy times. A further study by the same group did not demonstrate any differences

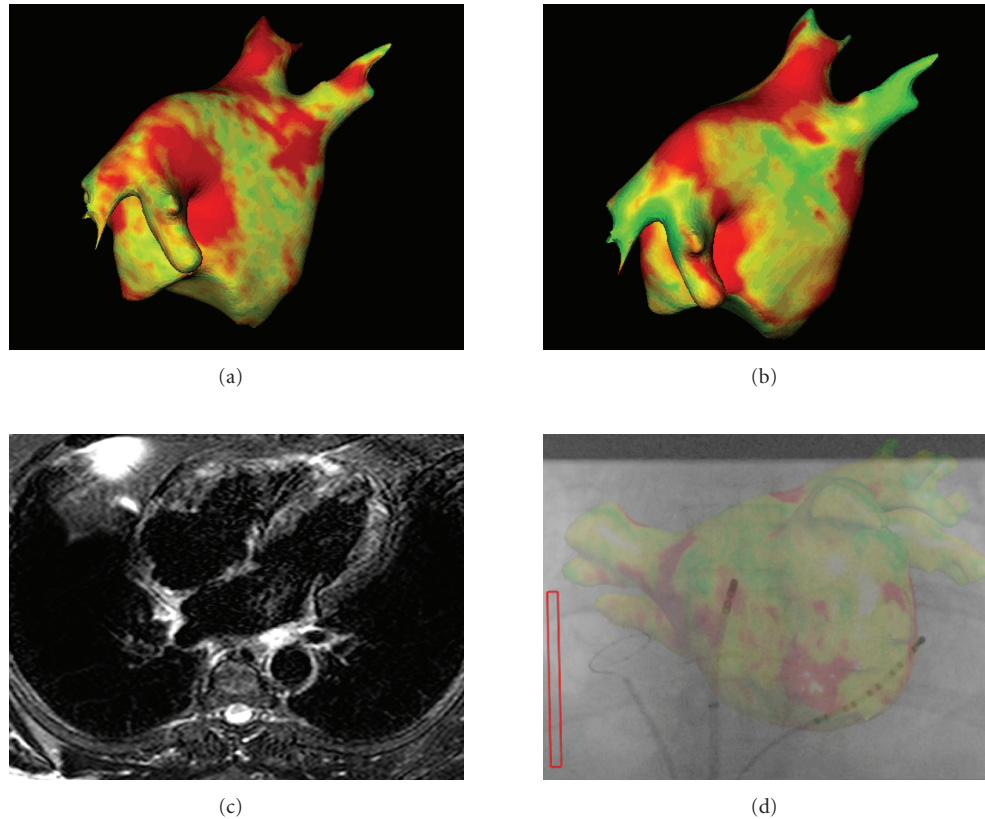

FIGURE 4: Left atrial magnetic resonance imaging. Postprocedural imaging of the left atrium with delayed enhancement ((a, b)) and T2 weighted (c) to assess left atrial scar and oedema, respectively. The raw image is processed to obtain a 3D representation of the anatomy, with colour-coded representation, which is thought to represent scar formation and oedema. The images may help guide ablation (d). Images courtesy of Ben Knowles and Kawal Rhode, Kings College London and St. Thomas' Hospital.

in procedural or clinical outcome when comparing patients who had the procedure using rotational angiography or a 3D electroanatomic imaging system [52].

## 5. Lesion Formation

Despite these tremendous advances in imaging, there is one important area that has not seen comparable growth. This is in the assessment of tissue contact, which is a key determinant of successful lesion development [57].

Currently, systems are being developed to assess and control tissue contact, including robotic [58–61] or magnetic catheter navigations [62–64] and sensors in the catheter tip detecting force [65, 66].

However, at present, forms of lesion assessment are indirect, using changes in tissue impedance, diminution of local electrogram voltage and assessment of contact force.

Magnetic Resonance (MR) imaging shows promise in its ability to visualize scar formation in the left atrium [67–72]. Currently in its infancy for studying the left atrium, interesting reports have emerged in its use following ablation procedures. In a case report, a gap identified in a linear lesion seen on preprocedural MR was found to be responsible for an atrial tachycardia. Ablation at this gap, achieving

physiological block of the line, resulted in termination of the arrhythmia [73].

Cardiac MRI has been used to investigate the correlation between points of energy delivery and scar formation. One study showed that 20% of sites where energy was thought to have been delivered had no evidence of scar formation [74]. Furthermore, another study demonstrated that oedema formation might contribute to pulmonary vein isolation acutely. Therefore, on resolution of oedema, the possibility of pulmonary vein reconduction arises [72].

At present, the clinical information provided by MR on lesion formation is only available following the procedure (Figure 4). In the future, MR imaging may allow real-time imaging of the catheter; however, real-time lesion assessment has not yet been developed [75]. Real-time assessment of the ablation lesion is currently regarded as a holy grail in electrophysiology. Recent work in a sheep model has demonstrated that ultrasound, integrated into an ablation catheter, was able to detect changes in tissue structure that correlate with tissue necrosis [76]. This novel integrated ultrasound catheter was tested in an in vivo sheep model, using both atrial and ventricular lesions. Impressively, for lesions up to 5 mm in depth, accurate real-time myocardial imaging could be used to differentiate between tissue necrosis and viable

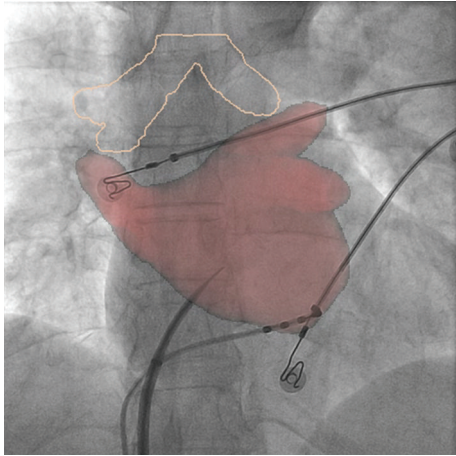

FIGURE 5: Real-time respiratory-gated motion compensation. A system is being developed whereby the 3D shell of the left atrium (either from CT/MR or rotational angiography) moves during the ablation in response to respiratory motion. This example demonstrates how the trachea is automatically tracked. Image courtesy of Kawal Rhode, Kings College London and St. Thomas' Hospital.

tissue. Although this shows promise, further work with this technology is required in clinical trials.

## 6. Conclusions

Over recent years, technological advances in the field have been astounding; the EP lab of the future has even more possibilities. Currently overlaid 3D images are static; however, in the future, real-time visualisation of cardiac contraction and diaphragmatic movement (Figure 5) holds the possibility of more accurate catheter placement and avoiding inadvertent ablation within the pulmonary veins. New information from MR images relaying anatomical areas of fibrosis could be projected onto the 3D lab images.

Advances in imaging provide much greater anatomical detail of myocardium, which is only half of the story. Electrophysiology is the integration of discrete anatomical structures with discrete electrical properties. Work on software prototypes is currently underway, which will allow electrical data from the EP recording system to be displayed in colour-coded format on the 3D overlay [77]. This could allow for dominant frequency mapping and wavelet analysis in AF in an effort to localise areas critical to the AF process, as well as demonstrating complete conduction block across linear lesions with ease [77].

In summary, imaging tools in current use give the electrophysiologist information that could be obtained by using simple fluoroscopy and possessing considerable operator experience. The success of an AF ablation procedure is crucially dependent on pulmonary vein isolation; it is the accurate understanding of each patient's anatomy that ensures this. Detailed anatomical imaging affords the operator an insight into the complex anatomy of the left atrium and makes the goal more readily achievable, although there is a lack of evidence translating this into improved

patient outcomes. Assessments of tissue contact and lesion development remain outside the grasp of the practicing electrophysiologist; however, this may change in years to come. Ultimately, these technologies need to demonstrate proven benefit to patients in procedural success and reducing complications, when compared to current practice.

## Acknowledgment

The authors acknowledge financial support from the Department of Health via the National Institute for Health Research (NIHR) comprehensive Biomedical Research Centre award to Guy's & St. Thomas' NHS Foundation Trust in partnership with King's College London and King's College Hospital NHS Foundation Trust.

## References

- [1] E. J. Benjamin, D. Levy, S. M. Vaziri, R. B. D'Agostino, A. J. Belanger, and P. A. Wolf, "Independent risk factors for atrial fibrillation in a population-based cohort. The Framingham Heart Study," *Journal of the American Medical Association*, vol. 271, no. 11, pp. 840–844, 1994.
- [2] M. Reardon and A. J. Camm, "Atrial fibrillation in the elderly," *Clinical Cardiology*, vol. 19, no. 10, pp. 765–775, 1996.
- [3] S. Stewart, N. Murphy, A. Walker, A. McGuire, and J. J. V. McMurray, "Cost of an emerging epidemic: an economic analysis of atrial fibrillation in the UK," *Heart*, vol. 90, no. 3, pp. 286–292, 2004.
- [4] A. J. Camm, P. Kirchhof, G. Y. H. Lip et al., "Guidelines for the management of atrial fibrillation: the Task Force for the Management of Atrial Fibrillation of the European Society of Cardiology (ESC)," *European Heart Journal*, vol. 31, no. 19, pp. 2369–2429, 2010.
- [5] L. F. Hsu, P. Jaïs, P. Sanders et al., "Catheter ablation for atrial fibrillation in congestive heart failure," *The New England Journal of Medicine*, vol. 351, no. 23, pp. 2373–2383, 2004.
- [6] M. N. Khan, P. Jaïs, J. Cummings et al., "Pulmonary-vein isolation for atrial fibrillation in patients with heart failure," *The New England Journal of Medicine*, vol. 359, no. 17, pp. 1778–1785, 2008.
- [7] K. Nademanee, M. C. Schwab, E. M. Kosar et al., "Clinical outcomes of catheter substrate ablation for high-risk patients with atrial fibrillation," *Journal of the American College of Cardiology*, vol. 51, no. 8, pp. 843–849, 2008.
- [8] J. L. Cox, R. B. Schuessler, H. J. D'Agostino et al., "The surgical treatment of atrial fibrillation: III. Development of a definitive surgical procedure," *Journal of Thoracic and Cardiovascular Surgery*, vol. 101, no. 4, pp. 569–583, 1991.
- [9] P. Kirchhof and L. Eckardt, "Atrial fibrillation: ablation of atrial fibrillation: for whom and how?" *Heart*, vol. 96, pp. 1325–1330, 2010.
- [10] R. J. Hunter and R. J. Schilling, "Long-term outcome after catheter ablation for atrial fibrillation: safety, efficacy and impact on prognosis," *Heart*, vol. 96, no. 16, pp. 1259–1263, 2010.
- [11] M. Haïssaguerre, P. Jaïs, D. C. Shah et al., "Spontaneous initiation of atrial fibrillation by ectopic beats originating in the pulmonary veins," *The New England Journal of Medicine*, vol. 339, no. 10, pp. 659–666, 1998.
- [12] S. K. Mainigi, W. H. Sauer, J. M. Cooper et al., "Incidence and predictors of very late recurrence of atrial fibrillation after

- ablation," *Journal of Cardiovascular Electrophysiology*, vol. 18, no. 1, pp. 69–74, 2007.
- [13] M. Hocini, P. Sanders, P. Jaïs et al., "Techniques for curative treatment of atrial fibrillation," *Journal of Cardiovascular Electrophysiology*, vol. 15, no. 12, pp. 1467–1471, 2004.
- [14] H. Oral, C. Scharf, A. Chugh et al., "Catheter ablation for paroxysmal atrial fibrillation: segmental pulmonary vein ostial ablation versus left atrial ablation," *Circulation*, vol. 108, no. 19, pp. 2355–2360, 2003.
- [15] H. Oral, B. P. Knight, M. Özaydin et al., "Segmental ostial ablation to isolate the pulmonary veins during atrial fibrillation: feasibility and mechanistic insights," *Circulation*, vol. 106, no. 10, pp. 1256–1262, 2002.
- [16] C. S. Elayi, A. Verma, L. Di Biase et al., "Ablation for longstanding permanent atrial fibrillation: results from a randomized study comparing three different strategies," *Heart Rhythm*, vol. 5, no. 12, pp. 1658–1664, 2008.
- [17] T. Okada, T. Yamada, Y. Murakami et al., "Prevalence and severity of left atrial edema detected by electron beam tomography early after pulmonary vein ablation," *Journal of the American College of Cardiology*, vol. 49, no. 13, pp. 1436–1442, 2007.
- [18] Y. Blaauw and H. J. G. M. Crijns, "Atrial fibrillation: treatment of atrial fibrillation," *Heart*, vol. 94, no. 10, pp. 1342–1349, 2008.
- [19] M. Wright, M. Haïssaguerre, S. Knecht et al., "State of the art: catheter ablation of atrial fibrillation," *Journal of Cardiovascular Electrophysiology*, vol. 19, no. 6, pp. 583–592, 2008.
- [20] M. Haïssaguerre, M. Hocini, P. Sanders et al., "Localized sources maintaining atrial fibrillation organized by prior ablation," *Circulation*, vol. 113, no. 5, pp. 616–625, 2006.
- [21] R. Nieuwlaat, S. B. Olsson, G. Y. H. Lip et al., "Guideline-adherent antithrombotic treatment is associated with improved outcomes compared with undertreatment in high-risk patients with atrial fibrillation. The Euro Heart Survey on Atrial Fibrillation," *American Heart Journal*, vol. 153, no. 6, pp. 1006–1012, 2007.
- [22] S. Knecht, M. Hocini, M. Wright et al., "Left atrial linear lesions are required for successful treatment of persistent atrial fibrillation," *European Heart Journal*, vol. 29, no. 19, pp. 2359–2366, 2008.
- [23] P. Jaïs, M. Hocini, L. F. Hsu et al., "Technique and results of linear ablation at the mitral isthmus," *Circulation*, vol. 110, no. 19, pp. 2996–3002, 2004.
- [24] M. Hocini, P. Jaïs, P. Sanders et al., "Techniques, evaluation, and consequences of linear block at the left atrial roof in paroxysmal atrial fibrillation: a prospective randomized study," *Circulation*, vol. 112, no. 24, pp. 3688–3696, 2005.
- [25] C. Kriatselis, M. Tang, M. Roser, E. Fleck, and H. Gerds-Li, "A new approach for contrast-enhanced X-ray imaging of the left atrium and pulmonary veins for atrial fibrillation ablation: rotational angiography during adenosine-induced asystole," *Europace*, vol. 11, no. 1, pp. 35–41, 2009.
- [26] C. Kriatselis, M. Tang, S. Nedijs, M. Roser, H. Gerds-Li, and E. Fleck, "Intraprocedural reconstruction of the left atrium and pulmonary veins as a single navigation tool for ablation of atrial fibrillation: a feasibility, efficacy, and safety study," *Heart Rhythm*, vol. 6, no. 6, pp. 733–741, 2009.
- [27] S. Y. Ho, J. A. Cabrera, V. H. Tran, J. Farré, R. H. Anderson, and D. Sánchez-Quintana, "Architecture of the pulmonary veins: relevance to radiofrequency ablation," *Heart*, vol. 86, no. 3, pp. 265–270, 2001.
- [28] M. Bhargava, L. Di Biase, P. Mohanty et al., "Impact of type of atrial fibrillation and repeat catheter ablation on long-term freedom from atrial fibrillation: results from a multicenter study," *Heart Rhythm*, vol. 6, no. 10, pp. 1403–1412, 2009.
- [29] E. Zado, D. J. Callans, M. Riley et al., "Long-term clinical efficacy and risk of catheter ablation for atrial fibrillation in the elderly," *Journal of Cardiovascular Electrophysiology*, vol. 19, no. 6, pp. 621–626, 2008.
- [30] A. Cheema, C. R. Vasamreddy, D. Dalal et al., "Long-term single procedure efficacy of catheter ablation of atrial fibrillation," *Journal of Interventional Cardiac Electrophysiology*, vol. 15, no. 3, pp. 145–155, 2006.
- [31] N. Dagres, G. Hindricks, H. Kottkamp et al., "Complications of atrial fibrillation ablation in a high-volume center in 1,000 procedures: still cause for concern?" *Journal of Cardiovascular Electrophysiology*, vol. 20, no. 9, pp. 1014–1019, 2009.
- [32] M. D. O'Neill, M. Wright, S. Knecht et al., "Long-term follow-up of persistent atrial fibrillation ablation using termination as a procedural endpoint," *European Heart Journal*, vol. 30, no. 9, pp. 1105–1112, 2009.
- [33] C. Pappone, S. Rosanio, G. Augello et al., "Mortality, morbidity, and quality of life after circumferential pulmonary vein ablation for atrial fibrillation: outcomes from a controlled nonrandomized long-term study," *Journal of the American College of Cardiology*, vol. 42, no. 2, pp. 185–197, 2003.
- [34] R. Cappato, H. Calkins, S. A. Chen et al., "Worldwide survey on the methods, efficacy, and safety of catheter ablation for human atrial fibrillation," *Circulation*, vol. 111, no. 9, pp. 1100–1105, 2005.
- [35] K. Nanthakumar, G. N. Kay, V. J. Plumb et al., "Decrease in fluoroscopic cardiac silhouette excursion precedes hemodynamic compromise in intraprocedural tamponade," *Heart Rhythm*, vol. 2, no. 11, pp. 1224–1230, 2005.
- [36] S. Knecht, H. Skali, M. D. O'Neill et al., "Computed tomography-fluoroscopy overlay evaluation during catheter ablation of left atrial arrhythmia," *Europace*, vol. 10, no. 8, pp. 931–938, 2008.
- [37] P. M. Kistler, K. Rajappan, M. Jahngir et al., "The impact of CT image integration into an electroanatomic mapping system on clinical outcomes of catheter ablation of atrial fibrillation," *Journal of Cardiovascular Electrophysiology*, vol. 17, no. 10, pp. 1093–1101, 2006.
- [38] H. Zhong, J. M. Lacomis, and D. Schwartzman, "On the accuracy of CartoMerge for guiding posterior left atrial ablation in man," *Heart Rhythm*, vol. 4, no. 5, pp. 595–602, 2007.
- [39] E. Bertaglia, G. Brandolino, F. Zoppo, F. Zerbo, and P. Pascotto, "Integration of three-dimensional left atrial magnetic resonance images into a real-time electroanatomic mapping system: validation of a registration method," *Pacing and Clinical Electrophysiology*, vol. 31, no. 3, pp. 273–282, 2008.
- [40] G. M. Feuchtner, W. Dichtl, T. DeFrance et al., "Fusion of multislice computed tomography and electroanatomical mapping data for 3D navigation of left and right atrial catheter ablation," *European Journal of Radiology*, vol. 68, no. 3, pp. 456–464, 2008.
- [41] P. M. Kistler, K. Rajappan, S. Harris et al., "The impact of image integration on catheter ablation of atrial fibrillation using electroanatomic mapping: a prospective randomized study," *European Heart Journal*, vol. 29, no. 24, pp. 3029–3036, 2008.
- [42] J. Steinhagen, P. H. van der Voort, L. R. C. Dekker, R. W. M. Bullens, H. van den Bosch, and A. Meijer, "Three-dimensional



- CT overlay in comparison to cartomerge for pulmonary vein antrum isolation," *Journal of Cardiovascular Electrophysiology*, vol. 21, no. 6, pp. 634–639, 2010.
- [43] B. Sonmez, E. Demirsoy, N. Yagan et al., "A fatal complication due to radiofrequency ablation for atrial fibrillation: atrio-esophageal fistula," *Annals of Thoracic Surgery*, vol. 76, no. 1, pp. 281–283, 2003.
- [44] M. I. Scanavacca, A. D'Avila, J. Parga, and E. Sosa, "Left atrial-esophageal fistula following radiofrequency catheter ablation of atrial fibrillation," *Journal of Cardiovascular Electrophysiology*, vol. 15, no. 8, pp. 960–962, 2004.
- [45] C. Pappone, H. Oral, V. Santinelli et al., "Atrio-esophageal fistula as a complication of percutaneous transcatheter ablation of atrial fibrillation," *Circulation*, vol. 109, no. 22, pp. 2724–2726, 2004.
- [46] R. Manzke, C. Meyer, O. Ecabert et al., "Automatic segmentation of rotational X-ray images for anatomic intra-procedural surface generation in atrial fibrillation ablation procedures," *IEEE Transactions on Medical Imaging*, vol. 29, no. 2, pp. 260–272, 2010.
- [47] M. V. Orlov, "How to perform and interpret rotational angiography in the electrophysiology laboratory," *Heart Rhythm*, vol. 6, no. 12, pp. 1830–1836, 2009.
- [48] A. Thiagalingam, R. Manzke, A. D'Avila et al., "Intraprocedural volume imaging of the left atrium and pulmonary veins with rotational X-ray angiography: implications for catheter ablation of atrial fibrillation," *Journal of Cardiovascular Electrophysiology*, vol. 19, no. 3, pp. 293–300, 2008.
- [49] G. Nölker, K. J. Gutleben, H. Marschang et al., "Three-dimensional left atrial and esophagus reconstruction using cardiac C-arm computed tomography with image integration into fluoroscopic views for ablation of atrial fibrillation: accuracy of a novel modality in comparison with multislice computed tomography," *Heart Rhythm*, vol. 5, no. 12, pp. 1651–1657, 2008.
- [50] C. Meyer, R. Manzke, J. Peters et al., "Automatic intra-operative generation of geometric left atrium/pulmonary vein models from rotational X-ray angiography," *Medical Image Computing and Computer-Assisted Intervention*, vol. 11, no. 2, pp. 61–69, 2008.
- [51] J. H. Gerds-Li, M. Tang, C. Kriatselis et al., "Rapid ventricular pacing to optimize rotational angiography in atrial fibrillation ablation," *Journal of Interventional Cardiac Electrophysiology*, vol. 26, no. 2, pp. 101–107, 2009.
- [52] S. Knecht, M. Wright, S. Akrikakis et al., "Prospective randomized comparison between the conventional electroanatomical system and three-dimensional rotational angiography during catheter ablation for atrial fibrillation," *Heart Rhythm*, vol. 7, no. 4, pp. 459–465, 2010.
- [53] R. Cappato, H. Calkins, S. A. Chen et al., "Prevalence and causes of fatal outcome in catheter ablation of atrial fibrillation," *Journal of the American College of Cardiology*, vol. 53, no. 19, pp. 1798–1803, 2009.
- [54] E. Bertaglia, P. D. Bella, C. Tondo et al., "Image integration increases efficacy of paroxysmal atrial fibrillation catheter ablation: results from the CartoMerge Italian registry," *Europace*, vol. 11, no. 8, pp. 1004–1010, 2009.
- [55] D. Caponi, A. Corleto, M. Scaglione et al., "Ablation of atrial fibrillation: does the addition of three-dimensional magnetic resonance imaging of the left atrium to electroanatomic mapping improve the clinical outcome? A randomized comparison of Carto-Merge vs. Carto-XP three-dimensional mapping ablation in patients with paroxysmal and persistent atrial fibrillation," *Europace*, vol. 12, no. 8, pp. 1098–1104, 2010.
- [56] G. Lee, H. Wu, J. M. Kalman et al., "Atrial fibrillation following lung transplantation: double but not single lung transplant is associated with long-term freedom from paroxysmal atrial fibrillation," *European Heart Journal*, vol. 31, no. 22, pp. 2774–2782, 2010.
- [57] F. H. M. Wittkampf and H. Nakagawa, "RF catheter ablation: lessons on lesions," *Pacing and Clinical Electrophysiology*, vol. 29, no. 11, pp. 1285–1297, 2006.
- [58] D. G. Latcu, P. Ricard, N. Zarqane et al., "Robotic magnetic navigation for ablation of human arrhythmias: initial experience," *Archives of Cardiovascular Diseases*, vol. 102, no. 5, pp. 419–425, 2009.
- [59] L. Di Biase, Y. Wang, R. Horton et al., "Ablation of atrial fibrillation utilizing robotic catheter navigation in comparison to manual navigation and ablation: single-center experience," *Journal of Cardiovascular Electrophysiology*, vol. 20, no. 12, pp. 1328–1335, 2009.
- [60] W. Saliba, V. Y. Reddy, O. Wazni et al., "Atrial fibrillation ablation using a robotic catheter remote control system: initial human experience and long-term follow-up results," *Journal of the American College of Cardiology*, vol. 51, no. 25, pp. 2407–2411, 2008.
- [61] S. Ernst, "Robotic approach to catheter ablation," *Current Opinion in Cardiology*, vol. 23, no. 1, pp. 28–31, 2008.
- [62] W. T. Katsiyannis, D. P. Melby, J. L. Matelski, V. L. Ervin, K. L. Laverence, and C. C. Gornick, "Feasibility and safety of remote-controlled magnetic navigation for ablation of atrial fibrillation," *American Journal of Cardiology*, vol. 102, no. 12, pp. 1674–1676, 2008.
- [63] L. Di Biase, T. S. Fahmy, D. Patel et al., "Remote magnetic navigation: human experience in pulmonary vein ablation," *Journal of the American College of Cardiology*, vol. 50, no. 9, pp. 868–874, 2007.
- [64] M. N. Faddis, J. Chen, J. Osborn, M. Talcott, M. E. Cain, and B. D. Lindsay, "Magnetic guidance system for cardiac electrophysiology: a prospective trial of safety and efficacy in humans," *Journal of the American College of Cardiology*, vol. 42, no. 11, pp. 1952–1958, 2003.
- [65] A. Thiagalingam, A. D'Avila, L. Foley et al., "Importance of catheter contact force during irrigated radiofrequency ablation: evaluation in a porcine ex vivo model using a force-sensing catheter," *Journal of Cardiovascular Electrophysiology*, vol. 21, no. 7, pp. 806–811, 2010.
- [66] K. Yokoyama, H. Nakagawa, D. C. Shah et al., "Novel contact force sensor incorporated in irrigated radiofrequency ablation catheter predicts lesion size and incidence of steam pop and thrombus," *Circulation. Arrhythmia and electrophysiology*, vol. 1, no. 5, pp. 354–362, 2008.
- [67] T. J. Badger, M. Daccarett, N. W. Akoum et al., "Evaluation of left atrial lesions after initial and repeat atrial fibrillation ablation; lessons learned from delayed-enhancement MRI in repeat ablation procedures," *Circulation: Arrhythmia and Electrophysiology*, vol. 3, no. 3, pp. 249–259, 2010.
- [68] N. M. Segerson, M. Daccarett, T. J. Badger et al., "Magnetic resonance imaging-confirmed ablative debulking of the left atrial posterior wall and septum for treatment of persistent atrial fibrillation: rationale and initial experience," *Journal of Cardiovascular Electrophysiology*, vol. 21, no. 2, pp. 126–132, 2010.
- [69] T. J. Badger, R. S. Oakes, M. Daccarett et al., "Temporal left atrial lesion formation after ablation of atrial fibrillation," *Heart Rhythm*, vol. 6, no. 2, pp. 161–168, 2009.
- [70] T. J. Badger, Y. A. Adjei-Poku, N. S. Burgon et al., "Initial experience of assessing esophageal tissue injury and recovery using

- delayed-enhancement MRI after atrial fibrillation ablation,” *Circulation: Arrhythmia and Electrophysiology*, vol. 2, no. 6, pp. 620–625, 2009.
- [71] R. S. Oakes, T. J. Badger, E. G. Kholmovski et al., “Detection and quantification of left atrial structural remodeling with delayed-enhancement magnetic resonance imaging in patients with atrial fibrillation,” *Circulation*, vol. 119, no. 13, pp. 1758–1767, 2009.
- [72] B. R. Knowles, D. Caulfield, M. Cooklin et al., “3-D visualization of acute RF ablation lesions using MRI for the simultaneous determination of the patterns of necrosis and edema,” *IEEE Transactions on Biomedical Engineering*, vol. 57, no. 6, pp. 1467–1475, 2010.
- [73] V. Y. Reddy, E. J. Schmidt, G. Holmvang, and M. Fung, “Arrhythmia recurrence after atrial fibrillation ablation: can magnetic resonance imaging identify gaps in atrial ablation lines?” *Journal of Cardiovascular Electrophysiology*, vol. 19, no. 4, pp. 434–437, 2008.
- [74] J. E. Taclas, R. Nezafat, J. V. Wylie et al., “Relationship between intended sites of RF ablation and post-procedural scar in AF patients, using late gadolinium enhancement cardiovascular magnetic resonance,” *Heart Rhythm*, vol. 7, no. 4, pp. 489–496, 2010.
- [75] S. Nazarian, A. Kollandaivelu, M. M. Zviman et al., “Feasibility of real-time magnetic resonance imaging for catheter guidance in electrophysiology studies,” *Circulation*, vol. 118, no. 3, pp. 223–229, 2008.
- [76] M. Wright, E. Harks, S. Deladi et al., “Real time lesion assessment using a novel combined ultrasound and radiofrequency ablation catheter,” *Heart Rhythm*. In press.
- [77] M. Wright, R. Bullens, M. Haïssaguerre, P. Jaïs, O. Leonard, and M. O’Neill, “Catheter ablation of persistent AF: integrating advanced imaging and mapping solutions,” *MedicaMundi*, vol. 53, no. 3, pp. 10–85, 2009.