## CASE REPORT

**Open Access** 



## Mitral valve nonbacterial thrombotic endocarditis: a rare multi-surgery-tolerant survivor of Trousseau's syndrome

Yoshiharu Soga<sup>1\*</sup>, Kaoru Taira<sup>2</sup>, Akira Sugimoto<sup>3</sup>, Manabu Kurosawa<sup>4</sup>, Hiromasa Kira<sup>1</sup>, Takamitsu Su<sup>1</sup>, Kazuhiko Doi<sup>1</sup>, Akira Nakano<sup>3</sup> and Yoshihiro Himura<sup>3</sup>

## Abstract

**Background:** Few previous reports have documented cases of nonbacterial thrombotic endocarditis associated with Trousseau's syndrome for which surgery proved possible for both the primary tumor and the cardiac lesion. The effectiveness of direct oral anticoagulants in patients with Trousseau's syndrome has also received scant attention.

**Case presentation:** A 69-year-old man with repeated episodes of cerebral infarction was diagnosed as having nonbacterial thrombotic endocarditis after mitral valve replacement surgery. Stroke recurred preoperatively under apixaban administration. A stomach biopsy also identified gastric adenocarcinoma, and gastric surgery was performed on the 40th postoperative day. The patient was discharged from the hospital and has been free of thromboembolism under a regime of subcutaneous heparin self-injection thereafter.

**Conclusions:** We have reported a rare multi-surgery-tolerant survivor of Trousseau's syndrome in whom subcutaneous heparin injection was useful for preventing thromboembolic events over a long period.

Keywords: Trousseau's syndrome, Nonbacterial thrombotic endocarditis, Direct oral anticoagulant, Heparin, Cardiac surgery

## Background

Trousseau's syndrome is defined as unexplained thrombotic events that precede a diagnosis of occult visceral malignancy [1]. Among various etiologies, nonbacterial thrombotic endocarditis (NBTE) has increasingly been recognized as a potentially life-threatening source of thromboembolism [2].

We present an extremely rare case of Trousseau's syndrome in which the patient had undergone surgery for gastric adenocarcinoma following mitral valve replacement for NBTE. The patient was heparinized and survived for 18 months without recurrence of thromboembolism.

## **Case presentation**

A 69-year-old male was admitted to a hospital in June 2016 because of right arm asthenia and dysarthria and was diagnosed as having cerebral infarction in the left

Full list of author information is available at the end of the article

middle cerebral artery area along with deep vein thrombosis. ECG demonstrated normal sinus rhythm and echocardiography revealed no intra-cardiac thrombus or vegetation. The patient was discharged from the hospital following administration of apixaban.

In August 2016, the patient was readmitted to the hospital because of recurrent right arm asthenia and dysarthria. MRI revealed multiple cerebral infarctions in not only the bilateral cerebral hemispheres but also the cerebellum. Trousseau's syndrome was suspected at this time. Apixaban administration was stopped and an intravenous drip of heparin was started. Echocardiography revealed mild mitral regurgitation with vegetation on the mitral valve. Although the laboratory data suggested no evidence of infection, ceftriaxone and gentamicin were added as a precaution against infective endocarditis. The patient was then referred to our hospital for surgery.

A CT scan revealed a left renal infarction and multiple swollen lymph nodes around both the abdominal aorta and stomach with antral hypertrophy, suggesting an advanced gastric cancer or lymphoma. As the vegetation showed no



© The Author(s). 2018 **Open Access** This article is distributed under the terms of the Creative Commons Attribution 4.0 International License (http://creativecommons.org/licenses/by/4.0/), which permits unrestricted use, distribution, and reproduction in any medium, provided you give appropriate credit to the original author(s) and the source, provide a link to the Creative Commons license, and indicate if changes were made.

<sup>\*</sup> Correspondence: sogakin@dd.iij4u.or.jp

<sup>&</sup>lt;sup>1</sup>Department of Cardiovascular Surgery, Nagahama City Hospital, Nagahama, Japan

change despite the heparin and antibiotics therapy, cardiac surgery was performed on day 5 after referral. Extracorporeal circulation was instituted employing aortic and bicaval cannulation. After aortic cross-clamping, the mitral valve was exposed via a left atriotomy. Both mitral leaflets had vegetation on the surface, and major vegetation 15 mm in width was evident on the anterior leaflet (Fig. 1). These were resected in their entirety and replaced with a 25-mm Epic bioprosthesis (Abbott). Continuous intravenous heparin administration was resumed on the following day, aiming for an activated partial thromboplastin time of between 40 and 50 s. Histologic analysis revealed that the vegetations were thrombi covered with vascular endothelium and that the mitral leaflet tissue was not damaged (Fig. 2). On the basis of these findings, the patient was diagnosed as having NBTE.

An endoscopic stomach biopsy was performed on the seventh postoperative day, and histologic analysis revealed non-solid poorly differentiated adenocarcinoma with components of signet-ring cell carcinoma and moderately differentiated tubular adenocarcinoma. The patient was definitively diagnosed as having Trousseau's syndrome and, subsequently, transferred to the department of surgery. A Billroth I distal gastrectomy was performed, and a continuous intravenous heparin drip was

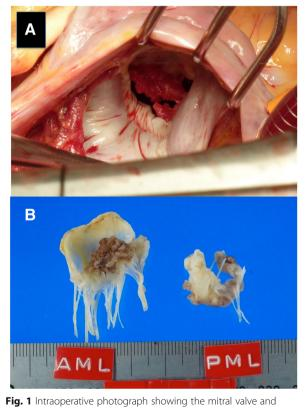

vegetation on the both mitral leaflets (**a**). Representative photographs of the extracted mitral leaflets (**b**)

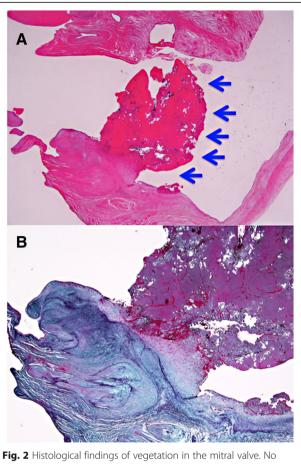

rig. 2 instological infairings of vegetation in the initial value. No neutrophil infiltration or bacterial agglomeration is evident. Arrows indicate vegetation (hematoxylin and eosin stain, magnification  $\times$  10) (a). No value tissue damage was seen (Elastica Masson stain, magnification  $\times$  20) (b)

employed during the operation. Histologic analysis revealed poorly differentiated adenocarcinoma with a component of moderately differentiated tubular adenocarcinoma and metastatic tumor cells in the dissected lymph nodes (T4aN3bM0; stage IIIb). Further histologic analysis using alcian blue staining confirmed the presence of mucin in the tumor.

Subcutaneous heparin injection was introduced on day 8 after the gastric surgery, and the patient was discharged from our hospital in October after acquisition of the self-injection technique. During this long hospitalization, no thromboembolic events were observed. Chemotherapy was started in November. The patient has survived for 18 months after the diagnosis of Trousseau's syndrome without any recurrence of thromboembolism.

## Discussion

Trousseau's syndrome often occurs in patients with carcinoma of the pancreas, ovary, and lung. As mucin-producing adenocarcinoma from the gut or lung is commonly associated with NBTE [3, 4], NBTE can be one of the important primary episodes leading to a diagnosis of Trousseau's syndrome.

The pathogenesis of NBTE is not fully understood, but the lesions classically occur in areas of high flow on valve leaflets. Blood flow may therefore contribute to the location of vegetation [3]. It has been advocated that the pathogenesis may involve tissue factors and tumor-associated cysteine protease activity, tumor hypoxia, carcinoma mucin activity associated with platelet aggregation, and oncogene activation related to hypercoagulability [1]. Of these, production of mucin by carcinoma is thought to play an important role in the onset of Trousseau's syndrome [5, 6].

Histological examination of the resected valve remains the gold standard for diagnosis of NBTE. Culture-negative endocarditis can only be excluded histologically when there is a lack of acute valvular inflammation and absence of fungi or bacteria [7].

According to the latest European guidelines for NBTE, surgical intervention, valve debridement, and/or reconstruction are often not recommended unless the patient presents with recurrent thromboembolism despite well-controlled anticoagulation. Other indications for valve surgery are the same as for infective endocarditis. In the context of cancer, a multidisciplinary approach is recommended [8]. Valve surgery was indicated for the present patient because the size of the vegetation had not changed despite anticoagulation.

There have been few reported cases of NBTE with Trousseau's syndrome in which cardiac surgery has been possible [9]. One major reason may be that most tumors are at an advanced stage at the time of detection. Indeed, Cestari et al. investigated patients with Trousseau's syndrome in whom stroke had been the primary event and reported that the median survival was 4.5 months from the diagnosis of stroke; 25% of the patients died within 30 days [10].

According to the above guidelines, if there is no contraindication, NBTE patients should be anticoagulated with unfractionated or low-molecular-weight heparin or warfarin, although there is little evidence to support this strategy [8]. Some investigators do not recommend warfarin usage because of the presence of non-vitamin K-dependent agents that may induce thrombotic coagulopathy [11]. Few studies have investigated the effectiveness of direct oral anticoagulants in patients with Trousseau's syndrome. Dabigatran has been reported to be ineffective for prevention of recurrent ischemic stroke [12]. In the present patient, stroke recurred under apixaban administration preoperatively. Accordingly, we chose heparin, and no recurrent thromboembolic events were subsequently observed in the patient.

### Conclusion

We have reported a rare multi-surgery-tolerant survivor of Trousseau's syndrome in whom **s**ubcutaneous heparin injection was useful for preventing thromboembolic events over a long period.

#### Availability of data and materials

Data sharing is applicable to this article.

#### Authors' contributions

YS prepared the manuscript. KT, HK, TS, and KD participated in the surgery. MK analyzed the pathologic specimens. AS, AN, and YH contributed to diagnosis and postoperative care. All authors read and approved the final manuscript.

#### Ethics approval and consent to participate

This report was approved by the Institutional Review Board of Nagahama City Hospital.

#### Consent for publication

Written informed consent was obtained from the patient for the publication of this case report and any accompanying images.

#### **Competing interests**

The authors declare that they have no competing interests.

### **Publisher's Note**

Springer Nature remains neutral with regard to jurisdictional claims in published maps and institutional affiliations.

#### Author details

<sup>1</sup>Department of Cardiovascular Surgery, Nagahama City Hospital, Nagahama, Japan. <sup>2</sup>Department of Surgery, Nagahama City Hospital, Nagahama, Japan. <sup>3</sup>Department of Cardiology, Hikone Municipal Hospital, 1882 Yasaka-cho, Hikone, Shiga 522-8539, Japan. <sup>4</sup>Department of Pathology, Nagahama City Hospital, 313 Oh-inui-cho, Nagahama, Shiga 526-8580, Japan.

#### Received: 23 July 2018 Accepted: 21 August 2018 Published online: 29 August 2018

#### References

- Varki A. Trousseau's syndrome: multiple definitions and multiple mechanisms. Blood. 2007;110:1723–9.
- Asopa S, Patel A, Khan OA, Sharma R, Ohri SK. Non-bacterial thrombotic endocarditis. Eur J Cardiothorac Surg. 2007;32:696–701.
- El-Shami K, Griffiths E, Streiff M. Nonbacterial thrombotic endocarditis in cancer patients: pathogenesis, diagnosis, and treatment. Oncologist. 2007;12:518–23.
- Bedikian A, Valdiviesco M, Luna M, Bodey GP. Nonbacterial thrombotic endocarditis in cancer patients with or without concomitant disseminated intravascular coagulation. Med Pediatr Oncol. 1978;4:149–57.
- Wahrenbrock M, Borsig L, Le D, Varki N, Varki A. Selectin-mucin interactions as a probable molecular explanation for the association of Trousseau syndrome with mucinous adenocarcinoma. J Clin Invest. 2003;112:853–62.
- Falanga A, Panova-Noeva M, Russo L. Procoagulant machanisms in tumor cells. Best Pract Res Clin Haematol. 2009;22:49–60.
- Ozcan C, Miller EJ, Russell KS, Dewar ML, Rosenfeld LE, Conn NH. An unusual case of nonbacterial thrombotic (marantic) endocarditis. J Thorac Cardiovasc Surg. 2009;137:239–41.
- Habib G, Lancellotti P, Antunes MJ, Bongiorni MG, Casalta JP, Del Zotti F, et al. 2015 ESC Guidelines for the management of infective endocarditis: The Task Force for the Management of Infective Endocarditis of the European Society of Cardiology (ESC). Endorsed by: European Association for Cardio-Thoracic Surgery (EACTS), the European Association of Nuclear Medicine (EANM). Eur Heart J. 2015;36:3075–128.
- Kaneyuki D, Matsuura K, Ueda H, Kohna H, Kanbe M, Matsumiya G. Surgical management of nonbacterial thrombotic endocarditis in malignancy. Surg Case Rep. 2017;3:60.
- Cestari DM, Weine DM, Panageas KS, Segal AZ, DeAngelis LM. Stroke in patients with cancer. Incidence Etiol Neurol. 2004;62:2025–30.

- Bell WR, Starksen NF, Tong S, Porterfield JK. Trousseau's syndrome. Devastating coagulopathy in the absence of heparin. Am J Med. 1985; 79:423–30.
- Yoshida K, Kimura T, Aburakawa Y, Suzuki Y, Kuroda K, Yahara O. Recurrent ischemic stroke in a patient with the Trousseau syndrome treated with dabigatran. J Stroke Cerebrovasc Dis. 2014;23:1724–6.

# Submit your manuscript to a SpringerOpen<sup>⁰</sup> journal and benefit from:

- ► Convenient online submission
- ► Rigorous peer review
- ► Open access: articles freely available online
- ► High visibility within the field
- ► Retaining the copyright to your article

Submit your next manuscript at > springeropen.com