

## Research Article

# Identification and Containment of a Cluster of Two *Bacillus cereus* Infections in a Neonatal Intensive Care Unit

Cihan Papan <sup>1,2</sup>, Kai Förster,<sup>1</sup> Reinhard Herterich,<sup>3</sup> Andreas Schulze,<sup>1</sup> Sören Schubert,<sup>4</sup> and Andreas W. Flemmer<sup>1</sup>

<sup>1</sup>Div. Neonatology, University Children's Hospital and Perinatal Center, Ludwig Maximilian University Munich, Munich, Germany

<sup>2</sup>Pediatric Infectious Diseases, Medical Faculty Mannheim, Heidelberg University, Mannheim, Germany

<sup>3</sup>Children's Hospital Landshut, Landshut, Germany

<sup>4</sup>Max-von-Pettenkofer-Institute Munich, Ludwig Maximilian University Munich, Germany

Correspondence should be addressed to Cihan Papan; [cihan.papan@medma.uni-heidelberg.de](mailto:cihan.papan@medma.uni-heidelberg.de)

Received 1 October 2018; Accepted 2 January 2019; Published 20 January 2019

Academic Editor: Maria Luisa Ricci

Copyright © 2019 Cihan Papan et al. This is an open access article distributed under the Creative Commons Attribution License, which permits unrestricted use, distribution, and reproduction in any medium, provided the original work is properly cited.

We report a cluster of invasive *Bacillus cereus* infections in a neonatal intensive care unit. We describe the clinical course of two infected patients, one of whom died of severe pneumonia after successfully being weaned from ECMO. Environmental analyses failed to yield a common source. Molecular characterization confirmed the homogeneity of both isolates. Rigorous hygiene control and adequate therapy enabled the containment of the cluster.

## 1. Introduction

Progress in neonatal medicine has improved the outcome for prematurely born children. Still, mortality and morbidity remain high. Due to the immaturity of their immune system, premature newborns are particularly susceptible to severe infections. Outbreaks especially in the setting of a neonatal intensive care unit (NICU) gained strong media attention [1] in the past years. An outbreak is defined by the World Health Organization as an “unexpected increase in cases” [2] and by the German Infectious Diseases Protection Act and the Robert Koch Institute (the German Center for Disease Control and Prevention) as “at least 2 infected patients linked in time and space” [3]. The majority of publications focused on larger outbreaks of common nosocomial pathogens, such as *Staphylococcus aureus*, or Gram-negative bacteria such as *Klebsiella pneumoniae* [4], while some ubiquitously distributed bacteria are probably underestimated. One such underestimated microorganism is *Bacillus cereus*, a Gram-positive, rod-shaped, spore-building bacterium, closely related to *Bacillus anthracis* and encountered

ubiquitously. Its spores are capable of overcoming extreme conditions such as drought, radiation, freeze, or heat. An arsenal of exoenzymes and toxins confers pathogenicity, such as hemolysins, phospholipases, emesis-inducing toxins, and several enterotoxins [5]. *B. cereus* can colonize the gastrointestinal (GI) tract of humans but is also able to cause GI tract infection or food poisoning [5]. Previously, *B. cereus* was mostly regarded as contaminating patient samples with little or no relevance. In recent years, several cases of clinically relevant *B. cereus* infections in neonates were reported, underlining the medical importance of this bacterium in immunocompromised hosts [6]. Neonatal *B. cereus* infections, such as sepsis [7], pneumonia [8], meningitis or meningoencephalitis [9], and enterocolitis [10], have high case-fatality rates [11] and possibly relevant long-term sequelae [12]. Other susceptible cohorts are, e.g., children with oncologic diseases [13], whereas in rare cases, infections have occurred in seemingly immunocompetent individuals [14]. Here, we report a cluster in a NICU involving two patients with invasive *B. cereus* infections.

## 2. Methods

**2.1. Study Design and Patients.** We performed a retrospective study to analyze a cluster of *B. cereus* infections within the setting of an NICU. During the cluster period, a total of 12 patients were hospitalized. A positive case was defined as a *B. cereus* finding in a clinically indicated or surveillance specimen.

**2.2. Setting.** The NICU at the University Hospital Ludwig Maximilian University Munich, Germany, is a level-3 unit with 16 intensive care beds (Figure 1) specialized in the care for extremely preterm infants and infants with severe respiratory disease. It is equipped to provide extracorporeal membrane oxygenation (ECMO) therapy and is affiliated to a large perinatal center with approximately 4000 births a year. All patients in the unit are routinely examined once a week for colonization by pathogenic, multiresistant bacteria by taking swabs from nasopharynx, inguinal, and rectal skin.

**2.3. Microbiological and Molecular Investigations.** Microbiological specimens were taken from the affected patients and their environment. From all other patients hospitalized at the time, surveillance swabs were collected twice weekly as described above. In order to quantify the risk of *B. cereus* colonization before and after the cluster, surveillance records of all patients treated at the NICU during 3.5 years prior and 3.5 years after the cluster were reviewed. Positive findings were identified by culture and subsequent matrix-assisted laser desorption/ionization time-of-flight mass spectrometry (MALDI-TOF MS) (Bruker LT Microflex MALDI-TOF MS and Bruker Biotyper 3.0 system software, Bruker Daltonics, Bremen, Germany). Antimicrobial susceptibility testing (AST) included disk-diffusion system and minimum inhibitory concentration (MIC) determination using Etest system (bioMérieux, Nürtingen, Germany). To further analyze detected pathogens, random amplified polymorphic DNA polymerase chain reaction (RAPD-PCR) was performed.

## 3. Results

**3.1. Report of the Cases.** Patient #1 (P#1) was born at 37 5/7 weeks of gestation (birth weight 2700 g) and transferred to our hospital on the fifth day of life (DOL) for extracorporeal membrane oxygenation (ECMO) after congenital diaphragmatic hernia closure. Upon arrival, ceftazidime, vancomycin, and fluconazole were started. ECMO was maintained for five days, after which the respiratory situation stabilized. On the third day after being removed from ECMO, the endotracheal tube had to be replaced due to obstruction. The patient showed more desaturations, increased endotracheal secretion, and a higher need of oxygen and iNO. Serum levels of C-reactive protein (CRP) and interleukin-6 were elevated (Figure 2(a)). Chest X-ray revealed patchy consolidations. Blood culture yielded Gram-positive rods, further identified as *Bacillus cereus*. According to the AST result, antibiotic therapy was switched to

meropenem, vancomycin, and fosfomycin. The cardiorespiratory situation worsened; vasopressor therapy and intensified ventilation were required. A second ECMO was discussed with the parents but rejected due to the overall poor prognosis. Thus, palliative care was initiated on the eighth day after ECMO, and the patient died. Autopsy revealed pyogenic tracheobronchitis, necrotizing bronchiolitis and pneumonia, with diffuse alveolar desquamations.

Patient #2 (P#2) was born two days after P#1 at 27 1/7 weeks of gestation (birth weight 815 g) due to chorioamnionitis and was initially supported with noninvasive ventilation. Due to increasing FiO<sub>2</sub>, the patient was intubated and underwent surfactant application on the first DOL and later received dexamethasone over a two-day period before extubation was performed on the seventh DOL. On the 17th DOL, the patient presented with a fever of 38.4°C and increasing FiO<sub>2</sub>. Chest X-ray revealed increased bilateral shadowing. The patient had to be intubated again. Vancomycin and ceftazidime were initiated (Figure 2(a)). Microbiological work-up yielded *Bacillus cereus* with low count in the tracheal aspirate. Blood cultures remained sterile. According to the AST result, the therapy was switched to vancomycin and meropenem and continued for 15 days. No further complications occurred.

**3.2. Environmental Investigations.** There were no changes concerning staff or procedural standards prior to the cluster. No other patient was colonized or infected by *B. cereus* during this time. The analysis of the patients' environment, which included the microbiological work-up of milk powder, parenteral nutrition, and medication of P#1 as well as breast milk of P#2's mother failed to detect *B. cereus*. In the analysis of the time before and after the cluster, no cases of *B. cereus* infection or colonization in the NICU were detected.

**3.3. Microbiological and Molecular Investigations.** Positive blood cultures (Bactec, BD, Heidelberg, Germany) as well as respiratory specimen and swabs were streaked out on Columbia agar plates on chocolate agar. Bacterial colonies grown over night showed strong hemolysis. The isolates were characterized phenotypically as facultative anaerobic, endospore-forming, gram-positive rods. Identification by MALDI-TOF MS revealed *Bacillus cereus* in both cases.

Both isolates showed good susceptibility to imipenem, meropenem, vancomycin, linezolid, and levofloxacin applying the PK/PD (nonspecies related) breakpoints from the EUCAST breakpoint tables for interpretation of MICs and zone diameters version 4.0. To determine whether the two cases were caused by an identical strain, the isolates were genotyped using RAPD-PCR analysis as described previously [15]. For the RAPD analysis, two primers (OPA 18, OPB 18) generated qualitative RAPD profiles. The strains isolated from both patients were identical and distinguishable from control strains obtained from other patients and from the ATCC 11778 type strain (Figure 2(b)).

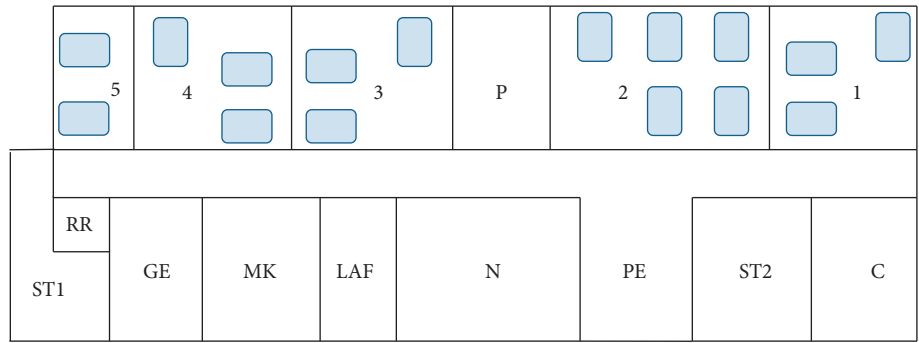

C = cleaning room  
 GE = guest entry  
 LAF = laminar-air flow bench for drug preparation  
 MK = milk kitchen  
 N = nursing headquarter  
 P = cabinet of physicians  
 PE = personnel entry  
 RR = restroom for personnel  
 ST1/2 = storage 1/2

FIGURE 1: Schematic plan of the neonatal intensive care unit.



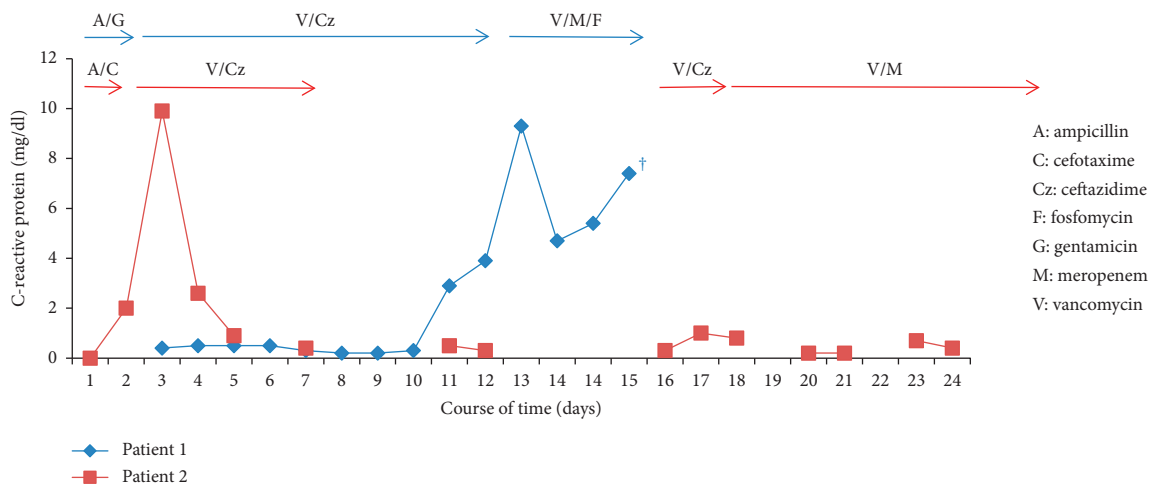

(a)



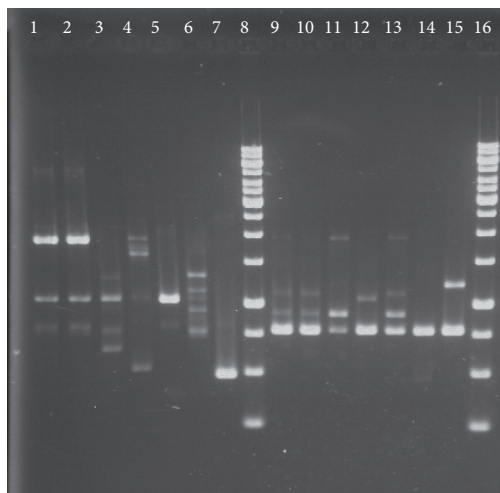

Lane 1	B13_086024 (patient 1)	
Lane 2	B13_086078 (patient 2)	
Lane 3	<i>B. cereus</i> (B3472)*	RAPD-
Lane 4	<i>B. cereus</i> (B4296)*	Primer
Lane 5	<i>B. cereus</i> (B4902)*	OPA 18
Lane 6	<i>B. cereus</i> (B00_032590)*	
Lane 7	<i>B. cereus</i> ATCC 11778**	
Lane 8	1 Kb Ladder	
Lane 9	B13_086024 (patient 1)	
Lane 10	B13_086078 (patient 2)	
Lane 11	<i>B. cereus</i> (B3472)*	RAPD-
Lane 12	<i>B. cereus</i> (B4296)*	Primer
Lane 13	<i>B. cereus</i> (B4902)*	OPB 18
Lane 14	<i>B. cereus</i> (B00_032590)*	
Lane 15	<i>B. cereus</i> ATCC 11778**	
Lane 16	1 Kb Ladder	

(b)

FIGURE 2: (a) C-reactive protein for both patients, over time and respective antibiotic therapy; (b) *Bacillus cereus* molecular strain typing by RAPD-PCR. \**B. cereus* control strains from the clinical specimen; \*\**B. cereus* ATCC type strain as further control.

**3.4. Infection Control Assessment.** Patient and environmental screening were implemented. Both patients were isolated, and the use of aprons and gloves was ordered. Review of hand hygiene practices among nursing staff and physicians did not identify breeches. Yet, reeducation was enforced. For surfaces, disinfectants effective against spores were used.

#### 4. Discussion

We report a cluster of *B. cereus* infections in two neonates, linked in time, space, and strain, aggravating a pulmonary hypertension with a fatal outcome in one of the two newborns.

Our report is limited by the lack of an identified source. Yet, *B. cereus* spores are ubiquitous, and no NICU can be regarded as sterile since parents are involved in the daily care and bonding with their children, e.g., by kangaroo care. This may create a different profile of microbial exposure, in contrast to adult intensive care units. Studies have shown that microbial transfer occurs from parents to the children during intense skin-to-skin contact, but also from inanimate hospital environments to infants, suggesting transfer via the parents' or healthcare workers' hands [16, 17].

Even though there was no immediate proximity, P#2 in room 3 became symptomatic six days after disease onset in P#1 in room 4 and only one day after P#1 had deceased, suggesting a horizontal transfer through the medical staff. Since parents are offered shared rooms in close vicinity to the NICU, one could also speculate on an interparental transfer of pathogens. Furthermore, it is remarkable yet elusive how P#1 could be infected despite sufficient vancomycin levels, but the presence of several risk factors for a severe course rendered both patients especially vulnerable: undergoing ECMO and an organ specific susceptibility (lung hypoplasia and ventilator-induced lung injury) for P#1, prematurity and corticosteroid therapy for P#2, and the presence of invasive devices for both. Remarkably, the pathogen was found in a sterile compartment in P#1, but only in the tracheal aspirate in P#2, which could have been possibly contaminated. Taking the clinical and laboratory findings into consideration, and in knowledge of P#1, this result was appreciated as clinically relevant. However, it must be considered that the respiratory worsening could have been due to the inflammatory response of the premature lungs, which is typically encountered at the 10th to 14th DOL. Nevertheless, both effects could also have taken place simultaneously.

Despite increasing reports in recent years, *B. cereus* has gotten little attention. Schwab et al. analyzed data from the German national nosocomial infection surveillance system for neonatology and estimated 26 to 61 outbreaks to occur annually in German NICUs [18]. Most outbreaks in their analysis were caused by *Staphylococcus aureus* and *Enterococcus* spp., followed by different Gram-negative bacteria and *Candida albicans*. However, none of these outbreaks was linked to *B. cereus*. In an older analysis utilizing an outbreak database, outbreak-database.com, Gastmeier et al. showed that the source of infections remains elusive in almost half of

all NICU outbreaks [19]. Outbreaks caused by *B. cereus* are rare, but possibly underreported, due to the notion of its insignificance. Also, the decision to publish or withhold data may be influenced by small sample sizes, the lack of an identified source, or the fear of negative publicity [19].

Awareness has to be raised for the role of *B. cereus* in immunocompromised hosts. Gram-positive rods in sterile compartments, also in airways with a matching clinical picture—distinct from the early-onset neonatal listeriosis—should be used as an indication in order to adapt infection control measures and reevaluate therapy with respect to a possible *B. cereus* infection.

#### Data Availability

The data used to support the findings of this study are included within the article.

#### Disclosure

Sören Schubert and Andreas W. Flemmer are the co-senior authors.

#### Conflicts of Interest

The authors declare that they have no conflicts of interest.

#### Acknowledgments

We thank all physicians and nurses who took care of the patients. We are grateful to Alexa Lauer, M.Sc., for proof-reading the manuscript. We acknowledge the financial support by Deutsche Forschungsgemeinschaft within the funding programme Open Access Publishing, by the Baden-Württemberg Ministry of Science, Research and the Arts and by Ruprecht-Karls-Universität Heidelberg.

#### References

- [1] C. Härtel, A. Hartz, L. Bahr et al., "Media stories on NICU outbreaks lead to an increased prescription rate of third-line antibiotics in the community of neonatal care," *Infection Control and Hospital Epidemiology*, vol. 37, no. 8, pp. 924–930, 2016.
- [2] G. Ducel, J. Fabry, and L. Nicolle, *Prevention of Hospital-Acquired Infections: A Practical Guide*, World Health Organization, Geneva, Switzerland, 2002, <http://www.who.int/csr/resources/publications/drugresist/en/whocdscsreph200212.pdf?ua=1>.
- [3] Robert Koch-Institut, "Nosokomiale Ausbrüche," 2016, [https://www.rki.de/de/content/infekt/ausbrueche/nosokomial/nosokomial\\_ausbrueche\\_node.html](https://www.rki.de/de/content/infekt/ausbrueche/nosokomial/nosokomial_ausbrueche_node.html).
- [4] J. Johnson and C. Quach, "Outbreaks in the neonatal ICU," *Current Opinion in Infectious Diseases*, vol. 30, no. 4, pp. 395–403, 2017.
- [5] E. J. Bottone, "Bacillus cereus, a volatile human pathogen," *Clinical Microbiology Reviews*, vol. 23, no. 2, pp. 382–398, 2010.
- [6] A. H. Gaur and J. L. Shenep, "The expanding spectrum of diseases caused by Bacillus cereus," *Pediatric Infectious Disease Journal*, vol. 20, no. 5, pp. 533–534, 2001.
- [7] N. Ramarao, L. Belotti, S. Deboscker et al., "Two unrelated episodes of Bacillus cereus bacteremia in a neonatal intensive

- care unit," *American Journal of Infection Control*, vol. 42, no. 6, pp. 694-695, 2014.
- [8] G. P. Jevon, W. M. Dunne, M. J. Hicks, and C. Langston, "Bacillus cereus pneumonia in premature neonates," *Pediatric Infectious Disease Journal*, vol. 12, no. 3, pp. 251-252, 1993.
- [9] N. Manickam, A. Knorr, and K. L. Muldrew, "Neonatal meningoencephalitis caused by *Bacillus cereus*," *Pediatric Infectious Disease Journal*, vol. 27, no. 9, pp. 843-846, 2008.
- [10] A. M. Wendelboe, C. Smelser, C. A. Lucero, and L. C. McDonald, "Cluster of necrotizing enterocolitis in a neonatal intensive care unit: New Mexico, 2007," *American Journal of Infection Control*, vol. 38, no. 2, pp. 144-148, 2010.
- [11] R. Lotte, A.-L. Hérisse, Y. Berrouane et al., "Virulence analysis of *Bacillus cereus* isolated after death of preterm neonates, Nice, France, 2013," *Emerging Infectious Diseases*, vol. 23, no. 5, pp. 845-848, 2017.
- [12] D. Drazin, D. Lehman, and M. Danielpour, "Successful surgical drainage and aggressive medical therapy in a preterm neonate with *Bacillus cereus* meningitis," *Pediatric Neurosurgery*, vol. 46, no. 6, pp. 466-471, 2011.
- [13] A. H. Gaur, C. C. Patrick, J. A. McCullers et al., "Bacillus cereus bacteremia and meningitis in immunocompromised children," *Clinical Infectious Diseases*, vol. 32, no. 10, pp. 1456-1462, 2001.
- [14] C. Hernaiz, A. Picardo, J. I. Alos, and J. L. Gomez-Garces, "Nosocomial bacteremia and catheter infection by *Bacillus cereus* in an immunocompetent patient," *Clinical Microbiology and Infection*, vol. 9, no. 9, pp. 973-975, 2003.
- [15] S. Lechner, R. Mayr, K. P. Francis et al., "Bacillus weihenstephanensis sp. nov. is a new psychrotolerant species of the Bacillus cereus group," *International Journal of Systematic Bacteriology*, vol. 48, no. 4, pp. 1373-1382, 1998.
- [16] B. Brooks, B. A. Firek, C. S. Miller et al., "Microbes in the neonatal intensive care unit resemble those found in the gut of premature infants," *Microbiome*, vol. 2, no. 1, p. 1, 2014.
- [17] T. Conceicao, M. Aires de Sousa, M. Miragaia et al., "Staphylococcus aureus reservoirs and transmission routes in a Portuguese Neonatal Intensive Care Unit: a 30-month surveillance study," *Microbial Drug Resistance*, vol. 18, no. 2, pp. 116-124, 2012.
- [18] F. Schwab, C. Geffers, B. Piening, S. Haller, T. Eckmanns, and P. Gastmeier, "How many outbreaks of nosocomial infections occur in German neonatal intensive care units annually?," *Infection*, vol. 42, no. 1, pp. 73-78, 2014.
- [19] P. Gastmeier, A. Loui, S. Stamm-Balderjahn et al., "Outbreaks in neonatal intensive care units - they are not like others," *American Journal of Infection Control*, vol. 35, no. 3, pp. 172-176, 2007.