

Since January 2020 Elsevier has created a COVID-19 resource centre with free information in English and Mandarin on the novel coronavirus COVID-19. The COVID-19 resource centre is hosted on Elsevier Connect, the company's public news and information website.

Elsevier hereby grants permission to make all its COVID-19-related research that is available on the COVID-19 resource centre - including this research content - immediately available in PubMed Central and other publicly funded repositories, such as the WHO COVID database with rights for unrestricted research re-use and analyses in any form or by any means with acknowledgement of the original source. These permissions are granted for free by Elsevier for as long as the COVID-19 resource centre remains active.

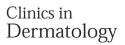



COVID-19: Important Updates and Developments Edited by Franco Rongioletti, MD, and Leonard J. Hoenig, MD

Addendum to: Eruption as a clinical manifestation of COVID-19: Photographs of a patient



We recently described a 26-year-old patient with presumptive coronavirus disease 2019 (COVID-19) who presented with a facial eruption that had a distinctly violaceous color typical of pernio. We now report that, 2 months after the onset of signs and clinical manifestations, the patient underwent a COVID-19 antibody assay, and it was positive, thus confirming the presumptive clinical diagnosis of COVID-19.

Leonard J. Hoenig, MD Private Practice, Hollywood, Florida, USA E-mail address: gooddocljh@gmail.com Frederick A. Pereira, MD
Department of Dermatology, Icahn School of Medicine at
Mount Sinai, New York, New York, USA
Department of Dermatology, New York Medical College
School of Medicine, Touro College and University System,
Valhalla, New York, USA

Reference

 Hoenig LJ, Pereira FA. Eruption as a clinical manifestation of COVID-19: Photographs of a patient. Clin Dermatol 2020;38:502-505.

^{*} Corresponding author.