

Precocious Puberty Associated with Testicular Hormone-secreting Leydig Cell Tumor

Eid Alagha¹, Shahd E. Kafi¹, Mohamed Abdelmaksoud Shazly¹, Abdulmoein Al-Agha¹

1. Pediatrics, King Abdulaziz University Hospital, Jeddah, SAU

✉ **Corresponding author:** Abdulmoein Al-Agha, aagha@kau.edu.sa

Abstract

Leydig cell tumors (LCTs) are rare testicular tumors that may be a cause of precocious puberty in males. We present a 5-year-old boy with a five-month history of pubic hair appearance associated with an increase in penile length, scrotal hyperpigmentation, change in body odor, and bone age advanced by two years. His hormonal tests revealed the diagnosis of pseudo precocious puberty. Testicular ultrasound showed a unilateral right testicular enlargement. Surgery was performed to remove the mass. Histopathology confirmed the diagnosis of LCT. This case report highlights the importance of consideration of testicular tumors in boys with precocious puberty.

Categories: Endocrinology/Diabetes/Metabolism, Pediatrics

Keywords: leydig cell tumor, pseudo precocious puberty, testicular tumors, male children

Introduction

Leydig cell tumors (LCTs) are a sex cord-stromal gonadal tumor which arise from Leydig cells [1]. They are rare tumors with an incidence of 1%-3% of all testicular tumors [2] and represent only 1% of all solid tumors affecting children. There are 0.5-2 reported testicular tumors per 100,000 children and adolescents [3]. LCTs occur in about 3%-6% of pre-pubertal boys. However, they are considered the most common hormonal secreting testicular tumors [4]. A majority of pediatric LCTs present between the ages of five to 10 years, and the clinical picture mainly consists of pseudo-precocious puberty symptoms [5]. Although they are mostly unilateral, bilateral tumors occur in 3%-10% of the cases [6]. LCT is usually considered a benign pediatric tumor, but malignancy is seen in 10% of the reported cases. Ultrasonography has an important role in evaluating patients with suspected testicular tumors [7]. Surgical removal of the mass is curative in LCT and is usually associated with regression of puberty signs [8]. This case is of a 5-year-old boy who presented with precocious puberty resulting from an LCT.

Case Presentation

A 5-year-old boy was brought to the pediatric endocrinology clinic with a five-month history of pubic hair appearance associated with aggressiveness, increased penile length, and change in body odor. He was a product of full-term, normal vaginal delivery, with uneventful medical and surgical histories. There was no family history of endocrine tumors or precocious puberty. On examination, his vitals were unremarkable. Pubic hair and genitalia were Tanner stage II and the volume of each testis was 4 ml (Figure 1). Hormonal assay results are shown in Table 1. The gonadotropin-releasing hormone (GnRH) stimulation test showed a high testosterone level but no luteinizing hormone (LH) peak response. A two-year advanced bone age, together with laboratory investigations confirmed the diagnosis of pseudo precocious puberty (Figure 2).

Received 12/16/2019

Review began 12/18/2019

Review ended 12/19/2019

Published 12/22/2019

© Copyright 2019

Alagha et al. This is an open access article distributed under the terms of the Creative Commons Attribution License CC-BY 3.0., which permits unrestricted use, distribution, and reproduction in any medium, provided the original author and source are credited.

How to cite this article

Alagha E, Kafi S E, Shazly, et al. (December 22, 2019) Precocious Puberty Associated with Testicular Hormone-secreting Leydig Cell Tumor. Cureus 11(12): e6441. DOI 10.7759/cureus.6441

Non-classical congenital adrenal hyperplasia (NCAH) was excluded by an adrenocorticotrophic hormone (ACTH) stimulation test (Table 2). Testicular Doppler ultrasound (US) revealed a unilateral enlargement of the right testis. Surgical removal of the tumor was performed. Histopathology confirmed the diagnosis of LCT (Figure 3).

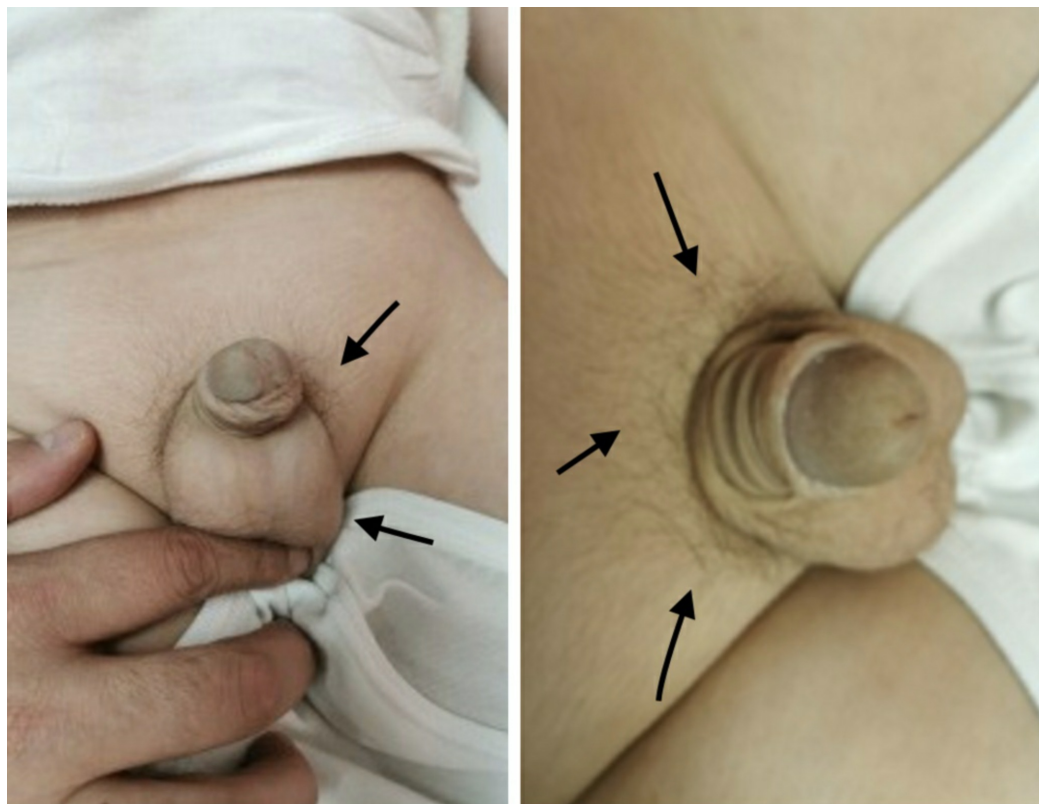

FIGURE 1: Pubic hair appearance and genital development (Tanner stage II - arrows)

Test	time	Result
Follicular stimulating hormone	0 min	0.2
	15 min	1.8
	30 min	2.5
	45 min	3.1
	60 min	4
	90 min	4.6
	120 min	5.1
Luteinizing hormone	0 min	0.2
	15 min	0.5
	30 min	0.7
	45 min	0.8
	60 min	0.9
	90 min	1
	120 min	1
Testosterone		7.7
		7.6

TABLE 1: Hormonal assays including GnRH stimulation test confirming the diagnosis of pseudo precocious puberty

GnRH: gonadotropin-releasing hormone.



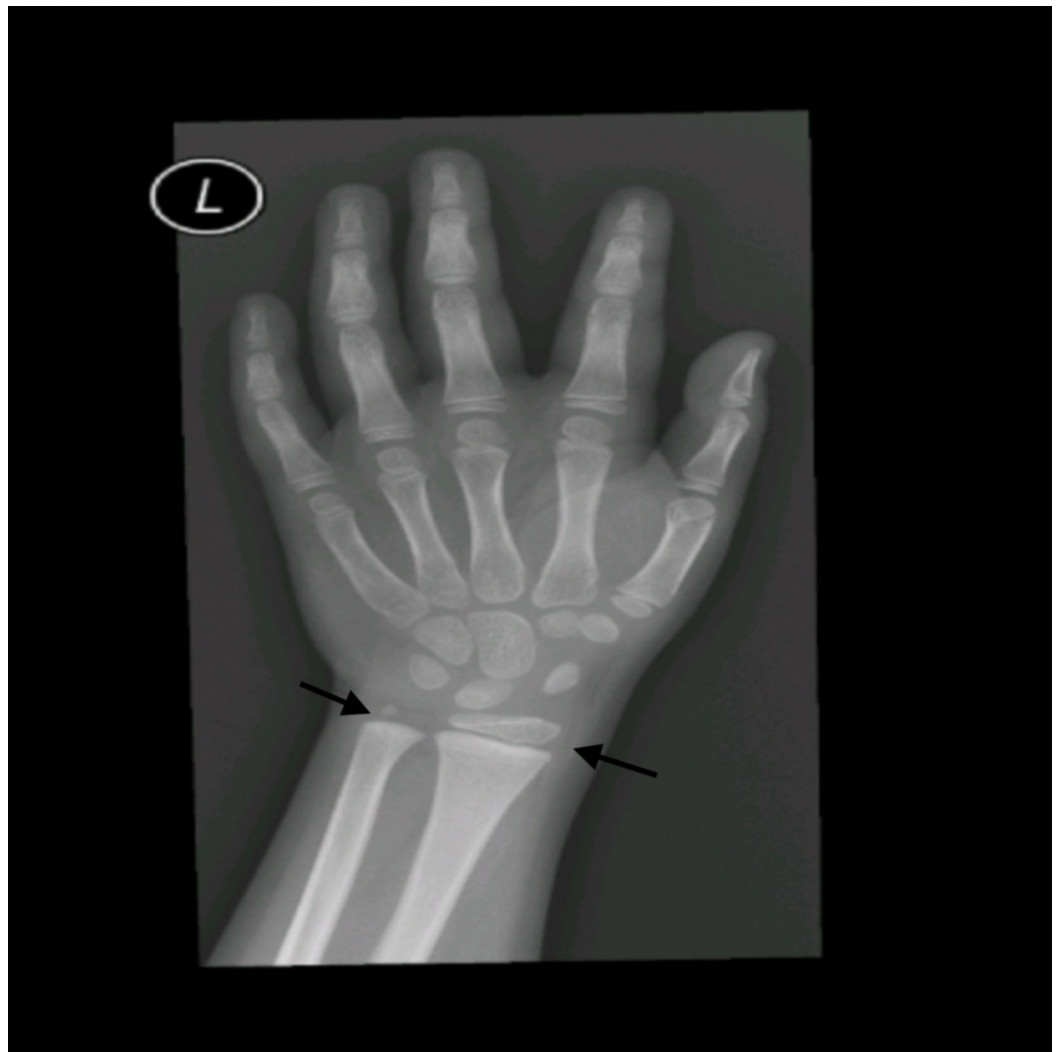

FIGURE 2: Bone age imaging reveals two-year advanced age

Hormone	0 min	30 min	60 min
17 OH progesterone	2.9 ng/ml	3.6 ng/ml	3.9 ng/ml
cortisol	348.6 nmol/l	734nmol/l	859.4 nmol/l
DHEA-S	0.54 umol/l	-	-
ACTH	2.12 pmol/l	-	-

TABLE 2: Synacthen stimulation test excluding possibility of non-classical congenital adrenal hyperplasia

DHEA: dehydroepiandrosterone sulfate; 17-OH-progesterone: 17-hydroxyprogesterone; ACTH: adrenocorticotrophic hormone.

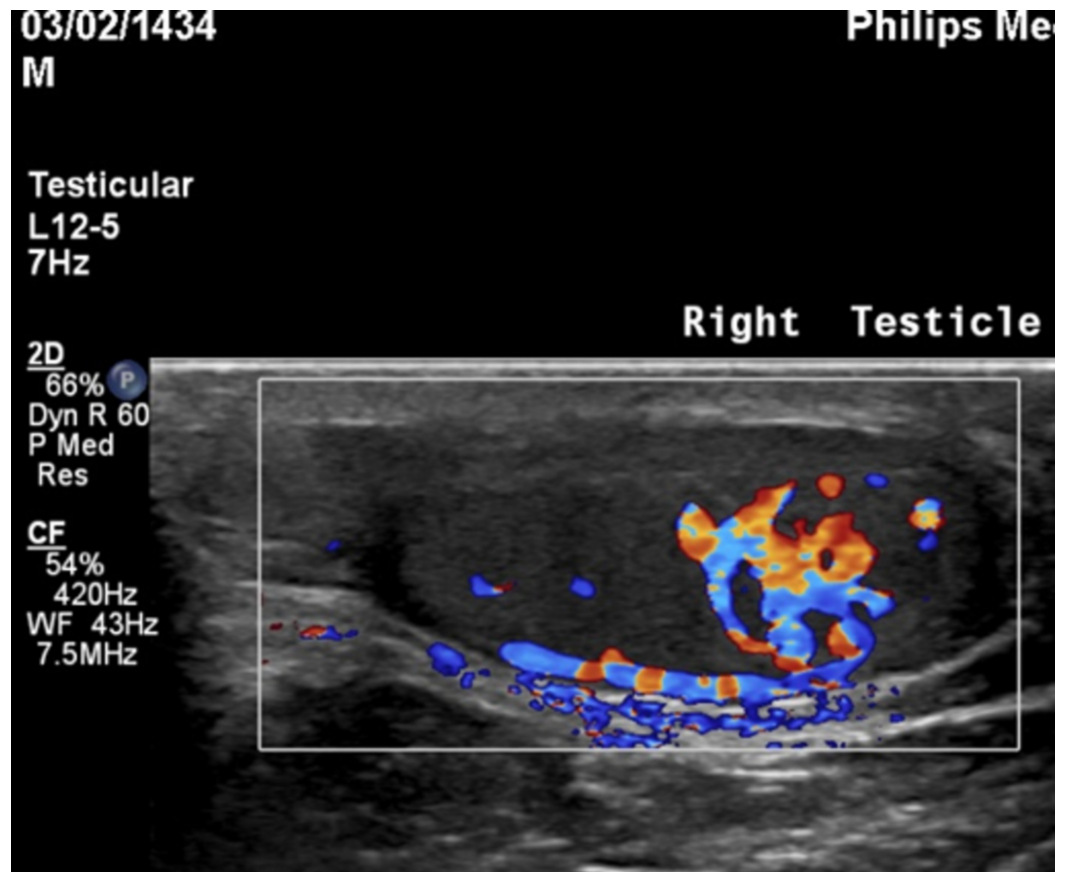

FIGURE 3: Testicular ultrasound shows right testicular mass

Discussion

This case demonstrates a rare instance of precocious pseudo puberty caused by an LCT. While testicular tumors in adults are a widely discussed topic, there is a significant shortage of data about prepubertal testicular tumors. Testicular tumors are rare in pediatric patients and account for only 1% of solid tumors among this age group [9]. Prepubescent testicular tumors have unique characteristics that distinguish them from their counterparts among adults and post-pubertal adolescents, including clinical presentation, epidemiology, and prevalence of histologic types [10-11].

Testicular tumors are subdivided into germ-cell tumors (teratoma, epidermoid cyst, and yolk sac tumors) and sex-cord stromal cell tumors (Sertoli-cell, Leydig-cell, and juvenile-granulosa cell tumors) [11]. LCTs with the active secretion of testosterone represent only 1%-3% of all testicular tumors. A majority of these tumors occur in middle-aged men with less than one-quarter of the cases in prepubertal children [12]. Most pediatric cases present with pseudo precocious puberty with a palpable mass in the testes, high testosterone, and low gonadotropin levels [13]. LCTs account for 10% of all cases of pseudo precocious puberty, with gynecomastia occurring in 10%-15% of these cases [14]. Ultrasound of the scrotum plays a major role in the diagnosis of LCT and can show the echogenicity of the mass and the degree of differentiation in comparison to surrounding tissues [15]. The conventional treatment for LCT is inguinal radical orchiectomy with lymphadenectomy if associated regional lymph nodes are involved. However, emerging evidence shows promising results using testes-preserving surgery with outcomes comparable to orchiectomy in prepubertal children [12-13,15].

Precocious puberty in boys is defined as the presence of testicular enlargement, penile growth,

or pubic hair before the age of nine. Causes of precocious puberty can be categorized into two distinctive entities; central, or “true” precocious puberty, which involves an increase in GnRH, and peripheral, or “pseudo” precocious puberty, which occurs in a setting of low levels of GnRH. Central precocious puberty involves premature activation of the hypothalamic-pituitary-gonadal axis, and interaction between the central nervous system and various endocrine glands yields a sequential pattern of development of secondary sexual characteristics which is most often accompanied by a growth spurt [16]. In pseudo precocious puberty, changes are mediated by endogenous or exogenous sex steroid hormones independent of GnRH stimulation. There is a broad spectrum of congenital and acquired etiologies that can cause pseudo precocious puberty. Congenital adrenal hyperplasia is by far the most common congenital cause; other less common causes include McCune-Albright syndrome (MAS) and familial male-limited precocious puberty (FMPP). Acquired causes include adrenal, testicular, and rarely, human chorionic gonadotropin (HCG) or LH-secreting tumors in boys [17-18].

A literature review revealed several similar cases of prepubertal boys with LCTs presenting with precocious pseudo puberty manifested by increased penile length and various signs of androgenization [19-20]. Méndez-Gallart et al. stressed the crucial role of scrotal ultrasound in the diagnosis of precocious pseudo puberty in the absence of a palpable testicular mass [15]. Lignitz et al. suggested early treatment with GnRH following orchiectomy owing to the common presentation of central precocious puberty after the treatment of LCT [19].

Although rare, LCT is an important cause of precocious pseudo puberty in children. Testicular ultrasound can aid in early diagnosis and treatment in order to decrease the psychological and somatic impact of precocious puberty on prepubertal children.

Conclusions

Although rare, LCT is an important cause of precocious pseudo puberty in children. Testicular ultrasound can aid in early diagnosis and treatment in order to decrease the psychological and somatic impact of precocious puberty on prepubertal children.

Additional Information

Disclosures

Human subjects: Consent was obtained by all participants in this study. **Conflicts of interest:** In compliance with the ICMJE uniform disclosure form, all authors declare the following: **Payment/services info:** All authors have declared that no financial support was received from any organization for the submitted work. **Financial relationships:** All authors have declared that they have no financial relationships at present or within the previous three years with any organizations that might have an interest in the submitted work. **Other relationships:** All authors have declared that there are no other relationships or activities that could appear to have influenced the submitted work.

References

1. Criscuolo T, Sinisi AA, Perrone L, Graziani M, Bellastella A, Faggiano M: Isosexual precocious pseudopuberty secondary to a testosterone-secreting Leydig cell testicular tumour: true isosexual development early after surgery. *Andrologia*. 1986, 18:175-185. [10.1111/j.1439-0272.1986.tb01757.x](https://doi.org/10.1111/j.1439-0272.1986.tb01757.x)
2. Sesterhenn IA, Jacobsen GK, Chevillat J, et al.: Sex cord/gonadal stromal tumours. *World Health Organization Classification of Tumours: Pathology and Genetics of Tumours of the Urinary System and Male Genital Organs*. Eble JN, Sauter G, Epstein JI, Sesterhenn IA (ed): IARC Press, Lyon; 2004. 245.
3. Castillo Orihuela SY, Valle Cabanillas KE: Leydig cell testicular tumour presenting as

- isosexual precocious pseudopuberty in a 5-year-old boy. *Endocrinol Metab Int J*. 2017, 5:168-170. <https://doi.org/10.15406/emij.2017.05.00109>
4. Ghazi AA, Rahimi F, Ahadi MM, Sadeghi-Nejad A: Development of true precocious puberty following treatment of a Leydig cell tumor of the testis. *J Pediatr Endocrinol Metab*. 2001, 14:1679-82. <https://doi.org/10.1515/jpem.2001.14.9.1679>
 5. Mameli C, Selvaggio G, Cerini C, Bulfamante G, Madia C, Riccipettoni G, Zuccotti GV: Atypical Leydig cell tumor in children: report of 2 cases. *Pediatrics*. 2016, 138:e20160151. <https://doi.org/10.1542/peds.2016-0151>
 6. Verrotti A, Penta L, Zenzeri L, Lucchetti L, Giovenali P, De Feo P: True precocious puberty following treatment of a Leydig cell tumor: two case reports and literature review. *Front Pediatr*. 2015, 3:93. <https://doi.org/10.3389/fped.2015.00093>
 7. Ilondo MM, van den Mooter F, Marchal G, et al.: A boy with Leydig cell tumour and precocious puberty: ultrasonography as a diagnostic aid. *Eur J Pediatr*. 1981, 137:221-27. <https://doi.org/10.1007/bf00441322>
 8. Santos-Silva R, Bonito-Vítor A, Campos M, Fontoura M: Gonadotropin-dependent precocious puberty in an 8-year-old boy with Leydig cell testicular tumor. *Horm Res Paediatr*. 2014, 82:133-37. <https://doi.org/10.1159/000358084>
 9. Sugita Y, Clarnette TD, Cooke-Yarborough C, Chow CW, Waters K, Hutson JM: Testicular and paratesticular tumours in children: 30 years' experience. *ANZ J Surg*. 1999, 69:505-08. <https://doi.org/10.1046/j.1440-1622.1999.01612.x>
 10. Nerli RB, Ajay G, Shivangouda P, Pravin P, Reddy M, Pujar VC: Prepubertal testicular tumors: our 10 years experience. *Indian J Cancer*. 2010, 47:292-95. <https://doi.org/10.4103/0019-509x.64730>
 11. Ahmed HU, Arya M, Muneer A, Mushtaq I, Sebire NJ: Testicular and paratesticular tumours in the prepubertal population. *Lancet Oncol*. 2010, 11:476-483. [https://doi.org/10.1016/s1470-2045\(10\)70012-7](https://doi.org/10.1016/s1470-2045(10)70012-7)
 12. Metcalfe PD, Farivar-Mohseni H, Farhat W, McLorie GO, Khoury A, Bägli DJ: Pediatric testicular tumors: contemporary incidence and efficacy of testicular preserving surgery. *J Urol*. 2003, 170:2412-16. <https://doi.org/10.1097/01.ju.0000097383.09743.f9>
 15. Carmignani L, Salvioni R, Gadda F, et al.: Long-term followup and clinical characteristics of testicular Leydig cell tumor: experience with 24 cases. *J Urol*. 2006, 176:2040-43. <https://doi.org/10.1016/j.juro.2006.07.005>
 14. Coppes MJ, Rackley R, Kay R: Primary testicular and paratesticular tumors of childhood. *Med Pediatr Oncol*. 1994, 22:329-40. <https://doi.org/10.1002/mpo.2950220506>
 15. Méndez-Gallart R, Bautista A, Estevez E, Barreiro J, Evgenieva E: Leydig cell testicular tumour presenting as isosexual precocious pseudopuberty in a 5 year-old boy with no palpable testicular mass. *Clin Res Pediatr*. 2010, 19:19-23. <https://doi.org/10.1297/cpe.19.19>
 16. Marshall WA, Tanner JM: Variations in the pattern of pubertal changes in boys. *Arch Dis Child*. 1970, 45:13-23. <https://doi.org/10.1136/adc.45.239.13>
 17. Eugster EA: Peripheral precocious puberty: causes and current management. *Horm Res Paediatr*. 2009, 71:64-67. <https://doi.org/10.1159/000178041>
 18. Atay Z, Yesilkaya E, Erdeve SS, et al.: The etiology and clinical features of non-CAH gonadotropin-independent precocious puberty: a multicenter study. *J Clin Endocrinol Metab*. 2016, 101:1980-88. <https://doi.org/10.1210/jc.2015-3500>
 19. Lignitz S, Partsch CJ, Wudy SA, Hartmann MF, Pohlenz J: Clinical and metabolic findings in a 6-year-old boy with a Leydig cell tumour. *Acta Paediatr*. 2011, 100:e280-e282. <https://doi.org/10.1111/j.1651-2227.2011.02338.x>
 20. Mukhopadhyay M, Das C, Sarkar S, Mukhopadhyay B, Mukhopadhyay B, Patra R: Leydig cell tumor of testis in a child: an uncommon presentation. *J Indian Assoc Pediatr Surg*. 2017, 22:181-83. https://doi.org/10.4103/jiaps.jiaps_4_17