WÛ

# World Journal of Gastroenterology

Submit a Manuscript: https://www.f6publishing.com

World J Gastroenterol 2022 August 14; 28(30): 4152-4162

DOI: 10.3748/wjg.v28.i30.4152

ISSN 1007-9327 (print) ISSN 2219-2840 (online)

ORIGINAL ARTICLE

# **Retrospective Study** Cumulative incidence and risk factors for pouch adenomas associated with familial adenomatous polyposis following restorative proctocolectomy

Hyo Seon Ryu, Chang Sik Yu, Young Il Kim, Jong Lyul Lee, Chan Wook Kim, Yong Sik Yoon, In Ja Park, Seok-Byung Lim, Jin Cheon Kim

Specialty type: Gastroenterology and hepatology

## Provenance and peer review:

Unsolicited article; Externally peer reviewed.

Peer-review model: Single blind

# Peer-review report's scientific quality classification

Grade A (Excellent): 0 Grade B (Very good): B, B Grade C (Good): C, C, C Grade D (Fair): 0 Grade E (Poor): 0

P-Reviewer: Di Leo A, Italy; M'Koma AE, United States; Roncucci L, Italy; Sulbaran MN, Brazil

Received: March 3, 2022 Peer-review started: March 3, 2022 First decision: April 11, 2022 Revised: April 24, 2022 Accepted: July 18, 2022 Article in press: July 18, 2022 Published online: August 14, 2022



Hyo Seon Ryu, Chang Sik Yu, Young II Kim, Jong Lyul Lee, Chan Wook Kim, Yong Sik Yoon, In Ja Park, Seok-Byung Lim, Jin Cheon Kim, Division of Colon and Rectal Surgery, Department of Surgery, University of Ulsan College of Medicine, Asan Medical Center, Seoul 05505, South Korea

Corresponding author: Chang Sik Yu, MD, PhD, Professor, Division of Colon and Rectal Surgery, Department of Surgery, University of Ulsan College of Medicine, Asan Medical Center, 88 Olympic-ro 43-gil, Songpa-gu, Seoul 05505, South Korea. csyu@amc.seoul.kr

# Abstract

# BACKGROUND

The emergence of restorative total proctocolectomy has significantly reduced the lifetime colorectal cancer risk associated with familial adenomatous polyposis (FAP). However, adenomas may develop in the ileal pouch over time and may even progress to carcinoma. We evaluated the cumulative incidence, time to development, and risk factors associated with ileal pouch adenoma.

# AIM

To evaluate the cumulative incidence, time to development, and risk factors associated with pouch adenoma.

# **METHODS**

In this retrospective, observational study conducted at a tertiary center, 95 patients with FAP who underwent restorative proctocolectomy at our center between 1989 and 2018 were consecutively included. The mean follow-up period was 88 mo.

# RESULTS

Pouch adenomas were found in 24 (25.3%) patients, with a median time of 52 mo to their first formation. Tubular adenomas were detected in most patients (95.9%). There were no high-grade dysplasia or malignancies. Of the 24 patients with pouch adenomas, 13 had all detected adenomas removed. Among the 13 patients who underwent complete adenoma removal, four (38.5%) developed recurrence. Among 11 (45.8%) patients with numerous polyps within the pouch, seven



(63.6%) exhibited progression of pouch adenoma. The cumulative risks of pouch adenoma development at 5, 10, and 15 years after pouch surgery were 15.2%, 29.6%, and 44.1%, respectively. Severe colorectal polyposis (with more than 1000 polyps) was a significant risk factor for pouch adenoma development (hazard ratio, 2.49; 95% confidence interval: 1.04-5.96; P = 0.041).

## CONCLUSION

Pouch adenomas occur at a fairly high rate in association with FAP after restorative proctocolectomy, and a high colorectal polyp count is associated with pouch adenoma development.

**Key Words:** Adenomatous polyposis coli; Familial adenomatous polyposis; Adenoma; Intestinal polyps; Proctocolectomy, restorative; Ileal pouch anal anastomosis

©The Author(s) 2022. Published by Baishideng Publishing Group Inc. All rights reserved.

**Core Tip:** This is a retrospective study that evaluated the cumulative incidence and risk factors for pouch adenoma in association with familial adenomatous polyposis following restorative proctocolectomy. The incidence of pouch adenoma was 25.3%, and the cumulative risk 15 years after pouch surgery was 44.1%. Severe colorectal polyposis was a significant risk factor for pouch adenoma development. In our series, 62% of adenomas did not recur after endoscopic removal, but 63% of patients under observation showed progression. There was no spontaneous adenoma diminution or disappearance. Close endoscopic pouch surveillance is essential, and new pouch adenoma management guidelines are needed.

**Citation:** Ryu HS, Yu CS, Kim YI, Lee JL, Kim CW, Yoon YS, Park IJ, Lim SB, Kim JC. Cumulative incidence and risk factors for pouch adenomas associated with familial adenomatous polyposis following restorative proctocolectomy. *World J Gastroenterol* 2022; 28(30): 4152-4162 **URL:** https://www.wjgnet.com/1007-9327/full/v28/i30/4152.htm

DOI: https://dx.doi.org/10.3748/wjg.v28.i30.4152

# INTRODUCTION

Familial adenomatous polyposis (FAP) is a genetic syndrome caused by an adenomatous polyposis coli (*APC*) gene mutation that has an incidence of 1 in 10000 births[1]. This genetic variation is characterized by extensive polyposis in the colon and rectum, and patients with FAP have a lifetime colorectal cancer risk of 100% by the age of 35 to 40 years[2]. Hence, prophylactic surgical intervention is required for these individuals, and the currently favorable therapeutic option is a total proctocolectomy and ileal pouch-anal anastomosis (TPC/IPAA)[2]. TPC/IPAA increases life expectancy among patients with FAP by eliminating their metachronous colorectal cancer risk[3]. The postoperative disease course is determined by extracolonic manifestations, including duodenal adenoma and carcinoma, and desmoid tumors[4].

Cancers of the terminal ileum are extremely rare, and this region thus represents a far lower disease risk than the remaining rectal mucosa after ileorectal anastomosis. Notably, however, several studies have found a 35%-57% incidence of ileal pouch adenomas associated with FAP, which can progress to malignancy[5-11]. Given that most of these prior studies involved small sample sizes and were retrospective in nature, definitive results on these cancers are lacking, and the risk factors associated with pouch adenoma development remain to be established. Although these data are limited, the pouch adenoma incidence is reported to be quite high; therefore, long-term periodic surveillance is required. Most clinical guidelines recommend annual endoscopic surveillance of the anal transition zone (ATZ) mucosa after TPC/IPAA as a surgical management strategy for FAP patients. According to the National Comprehensive Cancer Network guidelines, this surveillance interval should be shortened to 6 mo if the adenoma is large or has advanced histology. However, there are currently no specific criteria directing more frequent surveillance. Moreover, with the currently implemented management approaches for pouch adenoma, uncertainty remains regarding the specific indications for endoscopic or surgical intervention[12-14]. More information is, therefore, needed regarding the incidence, natural course, and risk factors associated with pouch adenoma.

We investigated the cumulative incidence and time to development of pouch adenomas. In an FAP cohort after TPC/IPAA, we analyzed the clinical factors associated with pouch adenoma development.

Zaishidene® WJG | https://www.wjgnet.com

# MATERIALS AND METHODS

## Study sample

Data on all patients with FAP who underwent pouch surgery at Asan Medical Center, Seoul, South Korea between November 1989 and December 2018 were identified from the hospital database. The FAP patients were identified by the presence of more than 100 colorectal adenomas. The indication for TPC/IPAA was FAP with or without malignancy. We excluded patients with attenuated FAP with fewer than 100 polyps (as per histopathology reports), as well as patients who did not receive TPC/IPAA. Demographic data, surgical details, original histopathology, and details of follow-up pouch endoscopic and pathologic findings were captured retrospectively. The definition of pouch adenoma included lesions that occurred in the ileum above the anastomosis site. Pouch adenoma progression was defined as an increase in the number or size of these lesions, as well as the development of dysplasia or malignancy, evident on histopathological examination. The severity of the duodenal polyposis in each case was assessed using the Spigelman classification [15] (Table 1). The study protocol was approved by the institutional review board of Asan Medical Center (registration No. 2021-0309) in accordance with the Declaration of Helsinki.

## Surgical techniques of IPAA

An anal mucosectomy leaving a short rectal muscular cuff above the dentate line and transanal handsewn ileoanal anastomosis were performed for 72 of our enrolled FAP patients (75.8%). The remaining 23 patients (24.2%) underwent double-stapled anastomosis adjacent to the dentate line at the ATZ. The pouch construction in all patients was J-shaped using two ileal limbs of 15 cm in length.

## Follow-up protocols

The regular follow-up protocols for our study patients included clinical examinations, pouch and upper gastrointestinal endoscopy, and abdominoperineal computed tomography. Pouch endoscopy was performed within 1 postoperative year. Subsequently, for patients who underwent a mucosectomy, endoscopic examinations were performed once every 2 years in the absence of any polyps. If polyps were observed during endoscopic follow-up, they were removed regardless of size. In patients with multiple polyps, those larger than 5 mm in diameter were removed, or a biopsy specimen was collected. More intensive follow-up was performed, at intervals of 6-12 mo, if warranted by the size, number, or pathologic characteristics of identified polyps. Patients with colorectal cancer in our cohort were followed at 6-mo intervals for 5 years and annually thereafter. Additionally, testing for carcinoembryonic antigens was conducted every 6 mo, and chest computed tomography was performed annually.

#### Statistical analysis

The quantitative variables in this study are expressed as medians with interquartile ranges (IQRs) or ranges, and categorical variables are summarized as frequencies and percentages. The clinicopathological variables for the patients with and without pouch adenomas were compared using the Kruskal-Wallis test and Fisher's exact test. The time to pouch adenoma formation was defined as the time from the date of surgery to the date of detection of the first histologically confirmed adenoma. Pouch adenoma-free survival was calculated using the Kaplan-Meier method. Multivariate Cox regression analysis based on backward elimination was used to assess the impact of variables on pouch adenoma-free survival with adjustment for variables reported to be associated with pouch adenoma-free survival in previous reports (colorectal polyp burden, time interval after IPAA, presence of desmoid tumors, and presence of gastric polyps and duodenal adenomas) in addition to basic patient characteristics, such as age and sex. Hazard ratios (HRs) with 95% confidence intervals (CIs) were also calculated. Statistical significance was established with a two-sided test at P < 0.05. All statistical analyses were performed using SPSS Statistics for Windows, version 25.0 (IBM Corp., Armonk, NY, United States).

# RESULTS

A total of 175 patients with FAP who underwent pouch surgery were identified from the hospital database. Among these patients, we excluded 48 with attenuated FAP with fewer than 100 polyps according to histopathology reports. We also excluded six patients who underwent total colectomy procedures with ileorectal anastomosis, two who underwent end-ileostomy without ileal pouches, and one whose pouch was removed due to postoperative bleeding. We further excluded 23 patients who did not undergo postoperative follow-up sigmoidoscopy. The final study cohort, thus, comprised 95 patients with FAP who underwent TPC/IPAA (Figure 1).

The characteristics of the 95 FAP patients enrolled in this study are summarized in Table 2. The median follow-up period after pouch surgery was 88 mo (IQR, 61-141 mo). The median age at the time of IPAA was 32 years (IQR, 24-41 years). The median number of follow-up endoscopies was 5 (IQR, 3-7).



# Table 1 Characteristics of familial adenomatous polyposis patients analyzed in this study

Variable	
Age at time of IPAA [yr, median (IQR)]	32 (24-41)
Sex, n (%)	
Male	52 (54.7)
Female	42 (45.3)
No. of colorectal polyps [ <i>n</i> , median (IQR)]	350 (150-700)
Type of anastomosis, $n$ (%)	
Hand-sewn with mucosectomy	72 (75.8)
Double stapling	23 (24.2)
No. of surveillances [n, median (IQR)]	
Upper GI endoscopy	5 (2-8)
Sigmoidoscopy	5 (3-7)
Pouch adenomas, n (%)	24 (25.3)
Time to pouch adenoma onset [mo, median (IQR)]	52 (28.3-114.3)
ATZ adenomas, n (%)	7 (7.4)
Gastric polyps, <i>n</i> (%)	70 (73.7)
Duodenal adenomas, n (%)	46 (48.5)
Spigelman stage, n (%)	
I	24 (25.3)
п	12 (12.6)
ш	10 (10.5)
IV	0
Missing data	49 (51.6)
Desmoid tumors, n (%)	23 (24.2)
Colorectal cancer at time of IPAA, $n$ (%)	43 (45.3)
Colon	24 (55.8)
Rectum	19 (44.2)

IPAA: Ileal pouch anal anastomosis; IQR: Interquartile range; ATZ: Anal transition zone; GI: Gastrointestinal.

We observed that 24 (25.3%) of our study patients had adenomas that had been histologically confirmed in the pouch mucosa above the anastomosis. The median time to first pouch adenoma detection was 52 mo (IQR, 28.3-114.3 mo). Adenomas arising from the ATZ below the anastomosis were detected in seven (7.4%) patients. Upper gastrointestinal endoscopy was also performed for all patients. Gastric polyps were present in 70 (73.3%) patients; these were mainly fundic gland polyps (75.7%) as per biopsy results. Duodenal adenomas were confirmed in 46 (48.5%) patients. Twenty-four, 12, and 10 patients were classified as having Spigelman stages I, II, and III lesions, respectively, and there were no stage IV cases. Twenty-three (24.2%) patients developed desmoid tumors. At the time of surgery, 43 (45.3%) patients had colorectal cancer.

#### Mutation analysis

Information on the underlying germline mutation was available for 40 (42.1%) FAP patients, among whom 28 (70.0%) harbored APC mutations, most commonly within exon 15 of the APC gene (64.3%). No significant difference was found in terms of the distribution of germline mutations between patients with and without pouch adenomas (P = 0.21).

#### Presence and distribution of pouch adenomas

The cumulative incidences of pouch adenomas at 5, 10, and 15 years after IPAA were 15.2%, 29.6%, and 44.1% (95%CI: 7.2%-22.4%, 15.8%-41.1%, and 25.3%-58.2%), respectively (Figure 2). Among the 24



Table 2 Clinical characteristics of study p	atients according to presence of pouch ad	enomas	
Characteristic	Presence of pouch adenomas (n = 24)	Absence of pouch adenomas ( <i>n</i> = 71)	P value
Age at time of IPAA [yr, median (IQR)]	29 (20-40)	32 (26-41)	0.10
Sex (male), <i>n</i> (%)	16 (66.7)	36 (50.7)	0.17
No. of colorectal polyps [ <i>n</i> , median (IQR)]	700 (325-1000)	250 (110-500)	0.001
Colorectal polyps < 1000, $n$ (%)	16 (66.7)	64 (90.1)	0.006
Colorectal polyps $\geq$ 1000, <i>n</i> (%)	8 (33.3)	7 (9.9)	
Time interval after IPAA [mo, median (IQR)]	142 (106-199)	116 (91-175)	0.01
Mucosectomy, n (%)	19 (79.2)	53 (74.6)	0.66
Gastric polyps, <i>n</i> (%)	19 (79.2)	51 (71.8)	0.49
Gastric polyp burden, <i>n</i> (%)			0.31
< 20	13 (54.2)	41 (57.7)	
20-49	0	11 (15.5)	
≥ 50	6 (25.0)	0	
Duodenal adenomas, n (%)	16 (66.7)	30 (42.3)	0.039
Spigelman stage, n (%)			0.30
I	6 (37.5)	18 (60.0)	
п	6 (37.5)	6 (20)	
Ш	4 (25.0)	6 (20)	
Desmoid tumor, n (%)	4 (16.7)	19 (26.8)	0.32
NSAIDs use, <i>n</i> (%)	1 (4.2)	14 (19.7)	0.07
Colorectal cancer, $n$ (%)	9 (37.5)	34 (47.9)	0.38

IPAA: Ileal pouch anal anastomosis; NSAIDs: Nonsteroidal anti-inflammatory drugs; IQR: Interquartile range.

patients with pouch adenomas, 13 (54.2%) had fewer than 12 countable lesions, whereas others had numerous polyps within the pouch. All countable adenomas were removed endoscopically regardless of size. Only one patient had to undergo a transanal excision to remove a pouch adenoma 31 mm in diameter. The median value of the maximum diameter was 3 mm (range, 2.0-31.0 mm). Tubular adenomas were detected in 23 (95.9%) patients, and tubule-villous adenomas were detected in two (8.4%) patients. There were no cases of high-grade dysplasia or malignancy in our study sample. During follow-up for the 13 patients who underwent complete removal of all detected adenomas, eight (61.5%) patients had no recurrence, and four (38.5%) developed recurrent adenomas, which were endoscopically resected. The remaining patient in this group was lost to follow-up, and the disease course after adenoma removal was not documented. For the 11 (45.8%) patients with numerous polyps within the pouch, only those larger than 5 mm were removed, and surveillance biopsy specimens were collected. In four (36.4%) patients, the adenomas remained unchanged, while seven (63.6%) patients exhibited pouch adenoma progression (Figure 3).

# Clinical characteristics of study patients with and without pouch adenomas

Comparisons of the clinical characteristics among the FAP patients according to the presence of pouch adenomas are presented in Table 2. Compared with patients without adenomas, the pouch adenoma group had a significantly higher mean number of colorectal polyps at the time of surgery (700 vs 250, P = 0.001). Severe polyposis involving more than 1000 colorectal polyps was also significantly more common in the pouch adenoma group (P = 0.006). Additionally, patients with pouch adenomas (relative to those without pouch adenomas) were more likely to have duodenal adenomas (66.7% vs 42.3%, P = (0.039). There was no significant intergroup difference in the Spigelman adenoma stage distributions (P =0.30) and no differences in the gastric polyp status (absent or present) or gastric polyp burden. Nonsteroidal anti-inflammatory drug (NSAID) treatment for desmoid tumors-including with celecoxib and meloxicam - was more common among patients without pouch adenomas, but this difference was not statistically significant (4.2% vs 19.7%, P = 0.07). There were no differences between the clinical characteristics of the study patients when stratified by the presence of colorectal cancer at the time of surgery (P = 0.38).



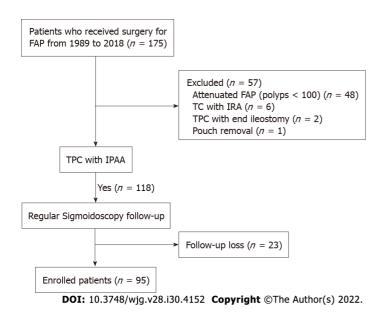

Figure 1 Patient selection flow chart. FAP: Familial adenomatous polyposis; TPC: Total proctocolectomy; IPAA: Ileal pouch-anal anastomosis; IRA: Ileorectal anastomosis.

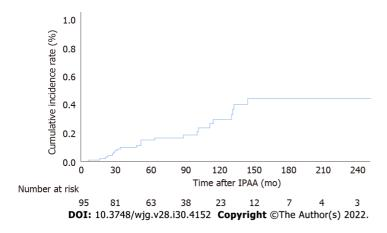

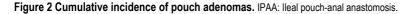

#### Associations between different clinical factors and pouch adenoma-free survival

Associations between different patient factors and pouch adenoma-free survival were evaluated (Table 3). Among the clinical factors analyzed, multivariate analysis revealed severe colorectal polyposis (with more than 1000 polyps) to be a significant risk factor for pouch adenoma development (HR, 2.49; 95% CI: 1.04-5.96; P = 0.041) (Figure 4). The presence of gastric polyps or a duodenal adenoma had no significant association with pouch adenoma development (P = 0.28 and 0.54, respectively).

# DISCUSSION

TPC/IPAA is now being implemented as a standard treatment to eliminate the risk of colorectal cancer in patients with FAP. However, the postoperative development of adenomas in the ileal pouch in these individuals has raised new concerns about appropriate postoperative surveillance and management approaches. In this study cohort, the incidence of pouch adenoma was 25.3% at a median follow-up of 88 mo (IQR, 61-141 mo) after IPAA. The cumulative risk of pouch adenoma was 15.2%, 29.6%, and 44.1% at 5, 10, and 15 years after TPC/IPAA, respectively. There were no cases of high-grade dysplasia or carcinoma in our cohort. We found that a higher colorectal polyp burden at the time of surgery was positively associated with the occurrence of pouch adenoma formation (P = 0.001). These results are consistent with the findings reported in prior studies[9,10,16-18].

Several potential risk factors associated with pouch adenoma development have been investigated previously, but they remain controversial. Consistent with the findings of Tonelli et al[10], we found in



#### Ryu HS et al. Incidence and risk factors for pouch adenoma

Variable	Univariate analysis		Multivariable analysis	
	HR (95%CI)	<i>P</i> value	HR (95%CI)	<i>P</i> value
Age	0.97 (0.93-1.01)	0.12		
Sex (male)	1.46 (0.62-3.44)	0.39		
No. of colorectal polyps (≥ 1000)	2.80 (1.18-6.63)	0.019	2.49 (1.04-5.96)	0.041
Time interval after IPAA	0.996 (0.99-1.003)	0.29		
Mucosectomy	1.54 (0.56-4.24)	0.40		
Gastric polyps	1.73 (0.64-4.68)	0.28		
Duodenal adenoma	2.31 (0.99-5.41)	0.54	2.08 (0.88-4.93)	0.10
Spigelman stage		0.15		
I-II	2.27 (0.92-5.55)	0.07		
III-IV	2.46 (0.73-8.25)	0.14		
Desmoid tumor	0.82 (0.28-2.44)	0.72		
NSAID use	0.29 (0.04-2.13)	0.22		
Colorectal cancer	0.58 (0.25-1.37)	0.21		

IPAA: Ileal pouch anal anastomosis; NSAIDs: Nonsteroidal anti-inflammatory drugs; HR: Hazard ratio; CI: Confidence interval.

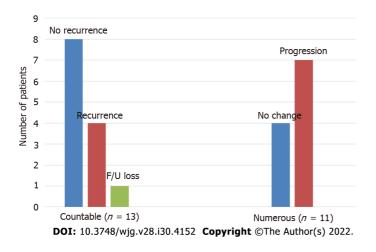

Figure 3 Progression of pouch adenomas. Patients in the countable group had all adenomas removed, and numerous groups were only undergoing surveillance biopsy.

our present analyses that a high colorectal polyp count at the time of IPAA was positively associated with pouch adenoma development. This result is likely to be assumed to be more aggressive disease. However, other authors have not observed an association between the severity of colonic disease and development of pouch adenoma[5].

Mutations of the *APC* gene predispose the carrier to benign polyps and malignancies in the upper gastrointestinal tract. Therefore, the risk of developing small bowel adenomas remains in these individuals even after TPC/IPAA. In this context, gastric or duodenal adenomas may be relevant to development of pouch adenoma. Ganschow *et el*[9] analyzed these variables previously and found that the presence of a gastric adenoma was a significant risk factor for developing a pouch adenoma (P = 0.0019). Several investigator groups have also reported that the presence of a duodenal adenoma is associated with pouch adenoma formation[10,16]. Tonelli *et al*[10] observed that the severity of duodenal polyposis was also relevant in this regard. As with the findings of other studies, our experience has been that patients who develop pouch adenomas are more likely to have had duodenal adenomas, although this was not observed to be a significant risk factor in our present multivariate analysis.

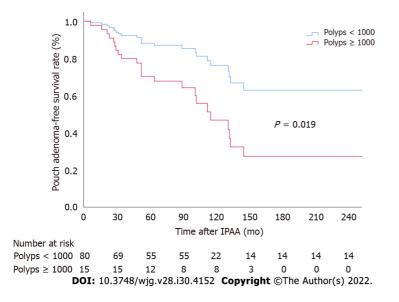

Figure 4 Pouch adenoma-free survival according to colorectal polyp burden at the time of ileal pouch-anal anastomosis. IPAA: Ileal pouchanal anastomosis.

There has been little research conducted on the association between the site of an *APC* mutation and the occurrence of pouch adenoma. No such association has been identified in earlier studies[9,10,16], nor was such an association identified in our present analysis. However, in previous reports and in our present series, *APC* mutation data were not available for all subjects. Moreover, the low number of patients who underwent this mutation analysis in our present series and in prior study cohorts could not yield the statistical power needed to determine whether the *APC* mutation site is associated with the tendency to develop pouch adenomas. Additionally, a recently published study of genotype-phenotype associations between *APC* mutations and pouch adenomas found that patients with either indel/deletion mutations or exon 15 mutations had a higher tendency for pouch adenoma formation (*P* = 0.002 and 0.019, respectively)[19]. Hence, further larger-scale research is required to investigate the association between underlying germline mutations and pouch adenoma development.

Several authors have implicated colonic metaplasia of the ileal mucosa - an adaptive response of the neorectum – as a predisposing condition to the onset of ileal adenoma development<sup>[20]</sup>. Advanced adenomas with high-grade dysplasia were observed in about 18% of previous study samples[5,18]. However, no case of an advanced adenoma was detected in our present study cohort, possibly because adenomas were aggressively removed from our patients, even if small. If ileal pouch adenomas progress to carcinoma, following the classic adenoma-carcinoma sequence, a higher number and larger size of polyps may be associated with the severity of the dysplasia. Tajika et al[18] reported that the postoperative time interval was significantly associated with the maximum ileal pouch adenoma size (P =0.0214). Progression of a pouch adenoma to invasive carcinoma appears to be rare, with an incidence of less than 1% in patients that undergo IPAA[8,9,19]. Moreover, the majority of carcinomas observed after IPAA arise in the residual rectal mucosa or anal canal, although several cases of carcinoma inside the ileal pouch have been described in the past few years [18]. Tonelli et al [10] found that the development of malignancy in the terminal ileum can present with a rapid disease course and does not seem to follow the classic adenoma-carcinoma sequence. In some patients, ileal polyps are not detected by endoscopic follow-up until the development of a pouch carcinoma, and the mean interval between pouch construction and the diagnosis of carcinoma can be very short (range, 3-16.4 years).

Clinically, the treatment of pouch adenomas depends on the number, size, shape, and histological features – as for the gastric or duodenal polyps. According to the American Society for Gastrointestinal Endoscopy and British Society of Gastroenterology guidelines, all types of gastric or duodenal polyps detected *via* endoscopy need to be sampled using biopsy forceps for evaluation[21-23]. In the case of adenomatous polyps, these guidelines recommend complete endoscopic removal when it is safe to do so, given the higher probability of malignant transformation[22,23]. Endoscopic follow-up should be repeated at 6 mo for incompletely resected polyps or for those with high-grade dysplasia; it can be conducted again at 12 mo for all other polyps[22]. Although the data are currently limited, 62% of our cohort did not develop adenoma recurrence after adenoma removal, whereas 63% of our patients under observation showed progression. There was no spontaneous diminution or disappearance of any adenoma in our study cohort. Hence, it is important to be aware of the risk of pouch neoplasia when caring for FAP patients after IPAA, and – to enable evaluation and treatment at the same time – we recommend endoscopic resection when the adenoma is detected. If numerous polyps are present, random biopsy sampling is required, and polyps larger than 5 mm should be removed.

Interestingly, our FAP patients who used NSAIDs as a treatment for desmoid tumors rarely developed pouch adenomas. This finding is presumed to be related to the chemopreventive effect of these drugs. Chemoprevention with NSAIDs is a treatment option considered to facilitate the management of the remaining rectum or pouch in selected postoperative patients<sup>[13]</sup>. In a prior randomized controlled study, patients with FAP and attenuated FAP treated with celecoxib following prophylactic surgery showed reductions in polyp number and diameter[24]. NSAIDs may thus be considered if not all of the numerous polyps within the pouch can be removed, although there are currently no Food and Drug Administration-approved drugs for this indication.

There were some limitations to this study. First, this was a retrospective cohort study with a small sample size, and there may have been unknown confounders. However, as we were investigating a rare disease, there have been few studies to date that have analyzed a substantial number of affected patients. Therefore, in relative terms, our sample size was large, and the patients were followed for a considerable length of time. A second limitation was that whereas all of the patients had a clinical phenotype of 100 or more colorectal polyps and biopsy-confirmed FAP, APC genetic mutation analysis was only performed for about 50% of the patients. This limited the strength of our findings related to these mutations. Additionally, there was no consistent endoscopic treatment standard in our cohort. When a polyp was countable, it was removed regardless of its size. In patients with multiple polyps, however, the individual judgment of the endoscopist determined whether to perform endoscopic resection or observation. The indications used for polyp removal were, therefore, not clear.

Overall, our study findings provide further evidence for the need for standardized endoscopic surveillance of FAP patients following TPC/IPAA. Pouch endoscopy should be performed yearly for these patients, and standardized biopsy and removal protocols are needed if pouch adenomas are observed. Furthermore, surveillance should be tailored depending on the presence and characteristics of the pouch adenoma. In the future, validation of whether an annual endoscopic interval is appropriate is required, as is an evaluation of the feasibility and effectiveness of endoscopic resection of a pouch adenoma.

# CONCLUSION

In conclusion, pouch adenomas occur at a fairly high rate over time in association with FAP after IPAA. A high colorectal polyp count increases the risk of developing a pouch adenoma in this patient population. In our experience, the progression of pouch adenomas to high-grade dysplasia or carcinoma is rare. However, this risk is not negligible, and the long-term risk of this cannot presently be well quantified. Close surveillance of the pouch should thus be mandatory, and new guidelines for the management of pouch adenomas are essential.

# ARTICLE HIGHLIGHTS

#### Research background

Restorative total proctocolectomy is now being implemented as a standard treatment to eliminate the risk of colorectal cancer in patients with familial adenomatous polyposis (FAP). However, the postoperative development of adenomas in the ileal pouch in these individuals has raised new concerns about appropriate postoperative surveillance and management approaches.

#### Research motivation

More information is needed regarding the incidence, natural course, and risk factors associated with pouch adenoma.

#### Research objectives

To investigate the cumulative incidence and time to development of pouch adenomas and analyze the clinical factors associated with pouch adenoma development among patients with FAP after restorative proctocolectomy.

#### Research methods

A retrospective cohort study was carried out with 95 consecutive patients with FAP who underwent restorative proctocolectomy at Asan Medical Center (Seoul, South Korea) from November 1989 to December 2018.

#### Research results

The cumulative risks of pouch adenoma development at 5, 10, and 15 years after pouch surgery were 15.2%, 29.6%, and 44.1%, respectively. Severe colorectal polyposis (with more than 1000 polyps) was a



significant risk factor for pouch adenoma development (hazard ratio, 2.49; 95% confidence interval: 1.04-5.96; P = 0.041).

#### Research conclusions

We recommend endoscopic resection when the adenoma is detected. If numerous polyps are present, random biopsy sampling is required, and polyps larger than 5 mm should be removed. Close surveillance of the pouch should be mandatory, and new guidelines for the management of pouch adenomas are required.

#### Research perspectives

In the future, validation of whether an annual endoscopic interval is appropriate is required, as is an evaluation of the feasibility and effectiveness of endoscopic resection of a pouch adenoma.

# FOOTNOTES

Author contributions: Ryu HS designed and performed the research and wrote the paper; Yu CS designed the research and supervised the report; Kim YI, Lee JL, Kim CW, Yoon YS, Park IJ, Lim SB, and Kim JC provided clinical advice and supervised the report.

Institutional review board statement: The protocol for this research project has been approved by a suitably constituted ethics committee of the institution (Committee of Asan Medical Center, Approval No. 2021-0309), and it conforms to the provisions of the Declaration of Helsinki.

Informed consent statement: Patients were not required to give informed consent to the study because the analysis used anonymous clinical data that were obtained after each patient agreed to treatment by written consent.

Conflict-of-interest statement: This study did not receive a specific grant from any funding agency in the public, commercial, or not-for-profit sectors.

Data sharing statement: No additional data are available.

**Open-Access:** This article is an open-access article that was selected by an in-house editor and fully peer-reviewed by external reviewers. It is distributed in accordance with the Creative Commons Attribution NonCommercial (CC BY-NC 4.0) license, which permits others to distribute, remix, adapt, build upon this work non-commercially, and license their derivative works on different terms, provided the original work is properly cited and the use is noncommercial. See: https://creativecommons.org/Licenses/by-nc/4.0/

#### Country/Territory of origin: South Korea

**ORCID number:** Hyo Seon Ryu 0000-0003-2606-9973; Chang Sik Yu 0000-0001-9401-9981; Young II Kim 0000-0002-0212-9196; Jong Lyul Lee 0000-0002-5878-8000; Chan Wook Kim 0000-0002-2382-0939; Yong Sik Yoon 0000-0002-3196-8423; In Ja Park 0000-0001-5355-3969; Seok-Byung Lim 0000-0001-8824-4808; Jin Cheon Kim 0000-0003-4823-8619.

S-Editor: Yan JP L-Editor: Wang TQ P-Editor: Yan JP

# REFERENCES

- 1 Bisgaard ML, Fenger K, Bülow S, Niebuhr E, Mohr J. Familial adenomatous polyposis (FAP): frequency, penetrance, and mutation rate. Hum Mutat 1994; 3: 121-125 [PMID: 8199592 DOI: 10.1002/humu.1380030206]
- Nieuwenhuis MH, Mathus-Vliegen LM, Slors FJ, Griffioen G, Nagengast FM, Schouten WR, Kleibeuker JH, Vasen HF. 2 Genotype-phenotype correlations as a guide in the management of familial adenomatous polyposis. Clin Gastroenterol Hepatol 2007; 5: 374-378 [PMID: 17368237 DOI: 10.1016/j.cgh.2006.12.014]
- 3 Koskenvuo L, Ryynänen H, Lepistö A. Timing of prophylactic colectomy in familial adenomatous polyposis. Colorectal Dis 2020; 22: 1553-1559 [PMID: 32441460 DOI: 10.1111/codi.15151]
- Half E, Bercovich D, Rozen P. Familial adenomatous polyposis. Orphanet J Rare Dis 2009; 4: 22 [PMID: 19822006 DOI: 10.1186/1750-1172-4-22]
- Friederich P, de Jong AE, Mathus-Vliegen LM, Dekker E, Krieken HH, Dees J, Nagengast FM, Vasen HF. Risk of 5 developing adenomas and carcinomas in the ileal pouch in patients with familial adenomatous polyposis. Clin Gastroenterol Hepatol 2008; 6: 1237-1242 [PMID: 18848811 DOI: 10.1016/j.cgh.2008.06.011]
- Pommaret E, Vienne A, Lefevre JH, Sogni P, Florent C, Desaint B, Parc Y. Prevalence and risk factors for adenomas in the ileal pouch and the afferent loop after restorative proctocolectomy for patients with familial adenomatous polyposis. Surg Endosc 2013; 27: 3816-3822 [PMID: 23636532 DOI: 10.1007/s00464-013-2980-x]



- 7 Zahid A, Kumar S, Koorey D, Young CJ. Pouch adenomas in Familial Adenomatous Polyposis after restorative proctocolectomy. Int J Surg 2015; 13: 133-136 [PMID: 25498488 DOI: 10.1016/j.ijsu.2014.11.048]
- Boostrom SY, Mathis KL, Pendlimari R, Cima RR, Larson DW, Dozois EJ. Risk of neoplastic change in ileal pouches in familial adenomatous polyposis. J Gastrointest Surg 2013; 17: 1804-1808 [PMID: 23949425 DOI: 10.1007/s11605-013-2319-x]
- 9 Ganschow P, Trauth S, Hinz U, Schaible A, Büchler MW, Kadmon M. Risk Factors Associated With Pouch Adenomas in Patients With Familial Adenomatous Polyposis. Dis Colon Rectum 2018; 61: 1096-1101 [PMID: 30086059 DOI: 10.1097/DCR.00000000001157]
- 10 Tonelli F, Ficari F, Bargellini T, Valanzano R. Ileal pouch adenomas and carcinomas after restorative proctocolectomy for familial adenomatous polyposis. Dis Colon Rectum 2012; 55: 322-329 [PMID: 22469800 DOI: 10.1097/DCR.0b013e318241e6f2]
- Tajika M, Niwa Y, Bhatia V, Tanaka T, Ishihara M, Yamao K. Risk of ileal pouch neoplasms in patients with familial 11 adenomatous polyposis. World J Gastroenterol 2013; 19: 6774-6783 [PMID: 24187452 DOI: 10.3748/wjg.v19.i40.6774]
- Vasen HF, Möslein G, Alonso A, Aretz S, Bernstein I, Bertario L, Blanco I, Bülow S, Burn J, Capella G, Colas C, Engel C, 12 Frayling I, Friedl W, Hes FJ, Hodgson S, Järvinen H, Mecklin JP, Møller P, Myrhøi T, Nagengast FM, Parc Y, Phillips R, Clark SK, de Leon MP, Renkonen-Sinisalo L, Sampson JR, Stormorken A, Tejpar S, Thomas HJ, Wijnen J. Guidelines for the clinical management of familial adenomatous polyposis (FAP). Gut 2008; 57: 704-713 [PMID: 18194984 DOI: 10.1136/gut.2007.136127]
- 13 National Comprehensive Cancer Network. NCCN Genetic/Familial High-Risk Assessment: Colorectal. 2020. Available from: http://www.nccn.org/
- 14 Stjepanovic N, Moreira L, Carneiro F, Balaguer F, Cervantes A, Balmaña J, Martinelli E; ESMO Guidelines Committee. Electronic address: clinicalguidelines@esmo.org. Hereditary gastrointestinal cancers: ESMO Clinical Practice Guidelines for diagnosis, treatment and follow-up<sup>†</sup>. Ann Oncol 2019; 30: 1558-1571 [PMID: 31378807 DOI: 10.1093/annonc/mdz233]
- 15 Spigelman AD, Williams CB, Talbot IC, Domizio P, Phillips RK. Upper gastrointestinal cancer in patients with familial adenomatous polyposis. Lancet 1989; 2: 783-785 [PMID: 2571019 DOI: 10.1016/s0140-6736(89)90840-4]
- 16 Parc YR, Olschwang S, Desaint B, Schmitt G, Parc RG, Tiret E. Familial adenomatous polyposis: prevalence of adenomas in the ileal pouch after restorative proctocolectomy. Ann Surg 2001; 233: 360-364 [PMID: 11224623 DOI: 10.1097/00000658-200103000-00009]
- van Duijvendijk P, Vasen HF, Bertario L, Bülow S, Kuijpers JH, Schouten WR, Guillem JG, Taat CW, Slors JF. 17 Cumulative risk of developing polyps or malignancy at the ileal pouch-anal anastomosis in patients with familial adenomatous polyposis. J Gastrointest Surg 1999; 3: 325-330 [PMID: 10481126 DOI: 10.1016/s1091-255x(99)80075-4]
- 18 Tajika M, Tanaka T, Ishihara M, Hirayama Y, Oonishi S, Mizuno N, Kuwahara T, Okuno N, Matsumoto S, Ooshiro T, Kinoshita T, Komori K, Bhatia V, Hara K, Yatabe Y, Niwa Y. Long-term outcomes of metachronous neoplasms in the ileal pouch and rectum after surgical treatment in patients with familial adenomatous polyposis. Endosc Int Open 2019; 7: E691-E698 [PMID: 31073536 DOI: 10.1055/a-0849-9465]
- Kariv R, Rosner G, Fliss-Isakov N, Gluck N, Goldstein A, Tulchinsky H, Zelber-Sagi S. Genotype-Phenotype Associations 19 of APC Mutations With Pouch Adenoma in Patients With Familial Adenomatous Polyposis. J Clin Gastroenterol 2019; 53: e54-e60 [PMID: 29099467 DOI: 10.1097/MCG.000000000000950]
- 20 Corfield AP, Warren BF, Bartolo DC, Wagner SA, Clamp JR. Mucin changes in ileoanal pouches monitored by metabolic labelling and histochemistry. Br J Surg 1992; 79: 1209-1212 [PMID: 1467907 DOI: 10.1002/bjs.1800791139]
- Burke CA, Beck GJ, Church JM, van Stolk RU. The natural history of untreated duodenal and ampullary adenomas in 21 patients with familial adenomatous polyposis followed in an endoscopic surveillance program. Gastrointest Endosc 1999; **49**: 358-364 [PMID: 10049420 DOI: 10.1016/s0016-5107(99)70013-1]
- 22 Goddard AF, Badreldin R, Pritchard DM, Walker MM, Warren B; British Society of Gastroenterology. The management of gastric polyps. Gut 2010; 59: 1270-1276 [PMID: 20675692 DOI: 10.1136/gut.2009.182089]
- Yang J, Gurudu SR, Koptiuch C, Agrawal D, Buxbaum JL, Abbas Fehmi SM, Fishman DS, Khashab MA, Jamil LH, Jue 23 TL, Law JK, Lee JK, Naveed M, Qumseya BJ, Sawhney MS, Thosani N, Wani SB, Samadder NJ. American Society for Gastrointestinal Endoscopy guideline on the role of endoscopy in familial adenomatous polyposis syndromes. Gastrointest Endosc 2020; 91: 963-982.e2 [PMID: 32169282 DOI: 10.1016/j.gie.2020.01.028]
- Cruz-Correa M, Hylind LM, Romans KE, Booker SV, Giardiello FM. Long-term treatment with sulindac in familial 24 adenomatous polyposis: a prospective cohort study. Gastroenterology 2002; 122: 641-645 [PMID: 11874996 DOI: 10.1053/gast.2002.31890]





# Published by Baishideng Publishing Group Inc 7041 Koll Center Parkway, Suite 160, Pleasanton, CA 94566, USA Telephone: +1-925-3991568 E-mail: bpgoffice@wjgnet.com Help Desk: https://www.f6publishing.com/helpdesk https://www.wjgnet.com

