Original Article



Treatment of neglected femoral neck fractures using the modified dynamic hip screw with autogenous bone and bone morphogenetic protein-2 composite materials grafting

Dasheng Lin, Shenjia Zuo, Lin Li, Lei Wang, Kejian Lian

ABSTRACT

Background: The neglected femoral neck fracture is one where there has been a delay of more than 30 days to seek medical help from the time of the original injury. Salvage procedures, such as osteotomy and other treatment options such as vascularized and nonvascularized bone grafts have high failure rates and arthroplasty procedures are not ideal, given the patient's young age and higher levels of activity. We designed a hollow bone graft dynamic hip screw (Hb-DHS) (modified DHS, Hb-DHS) for use in neglected femoral neck fractures. This study evaluates the efficacy and safety of the modified dynamic hip screw (DHS) with autogenous bone and bone morphogenetic protein 2 (BMP-2) composite materials grafting for the treatment of the neglected femoral neck fractures.

Materials and Methods: A prospective study was carried out in twenty patients of neglected femoral neck fractures treated with the modified DHS with autogenous bone and BMP-2 composite materials grafting between July 2007 and February 2010. There were 14 men and 6 women with a mean age of 29.6 years (range 19–42 years). The mean time from injury to surgery was 9.7 weeks (range 6–16 weeks). The operation time, intraoperative blood loss, fracture healing time, Harris scoring for hip function and complications were recorded to evaluate treatment effects.

Results: The mean operation time was 75.8 min (range 55–100 min) with mean intraoperative blood loss volume of 105 mL (range 70–220 mL). The mean time to union was 17 weeks (range 12–24 weeks). One patient did not achieve union, and two patients had avascular necrosis of the femoral head. This patient with nonunion underwent intertrochanteric osteotomy. In patients with avascular necrosis one required total hip arthroplasty, the other did not require intervention at the last followup. A total of 14 patients (70%) had excellent results, 2 (10%) had good, 1 (5%) had moderate and 3 (15%) had poor results.

Conclusion: The modified DHS with autogenous bone and BMP-2 composite materials grafting for the treatment of neglected femoral neck fractures was effective and had less complications.

Key words: Bone graft, dynamic hip screw, femoral neck fractures, fixation, bone morphogenic protein **MeSH terms:** Femur, femoral neck fractures, autograft, bone screws

Department of Orthopaedic Surgery, The Affiliated Southeast Hospital of Xiamen University, Orthopaedic Center of People's Liberation Army, Zhangzhou 363000, China

Address for correspondence: Dr. Kejian Lian,

Department of Orthopaedic Surgery, The Affiliated Southeast Hospital of Xiamen University, Orthopaedic Center of People's Liberation Army, Zhangzhou 363000, China. E-mail: mgss17@163.com

Access this article online					
Quick Response Code:					
	Website: www.ijoonline.com				
	DOI: 10.4103/0019-5413.156211				

INTRODUCTION

The neglected femoral neck fracture is one where there has been a delay of more than 30 days to seek medical help from the time of the original injury.¹ This complication may lead to collapse of the femoral head and osteoarthritis. Salvage procedures, such as osteotomy and other treatment options such as vascularized and nonvascularized bone grafts have high failure rates and arthroplasty procedures are not ideal, given the patient's young age and higher levels of activity.^{2,3} We designed a hollow bone graft dynamic hip screw (Hb-DHS) (modified DHS, Hb-DHS) for use in neglected femoral neck fractures. It was shown in previous study that the Hb-DHS promotes femoral neck bone union, stimulates trabecular bone formation, increases bone mineral density with reliable internal fixation in an experimental study.⁴ Thus nonunion and femoral head avascular necrosis could be greatly decreased. The purpose of this study was to evaluate the efficacy and safety of the Hb-DHS with autogenous bone and bone morphogenetic protein 2 (BMP-2) composite materials grafting for the treatment of the neglected femoral neck fractures in young adults.

MATERIALS AND METHODS

Implant details

We have designed a Hb-DHS, for which we have obtained a patent (patent number: 201110146729.6). This device is made of titanium alloy and is divided into a head, middle and end sections. The head section, which is threaded and has some holes in it, is used to fix the femoral head. Autogenous bone and BMP-2 composite materials are inserted into the middle section, which has a flabellum-like-cavity. The diameter of the head and middle sections are 13 mm. The end section is inserted into a 135° angle plate [Figure 1].

20 patients of neglected femoral neck fractures were treated with the modified DHS with autogenous bone and BMP-2 composite materials grafting from July 2007 to February 2010. There were 14 men and 6 women with a mean age of 29.6 years (range 19–42 years). 11 patients had right side involvement and 9 patients had a left side involvement. The mode of trauma included motor vehicle accident (n = 11), fall from height (n = 9). The mean time from injury to surgery was 9.7 weeks (range 6–16 weeks). Sandhu's classification was used in the classification of

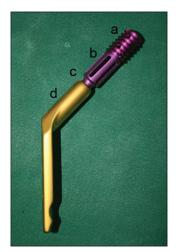

Figure 1: Clinical photograph of hollow-bone-graft dynamic hip screws. (a) The head section, which is threaded and has some holes in it, is used to fix the femoral head. (b) The middle section, which has a flabellum-like-cavity for autogenous bone and bone morphogenetic protein 2 composite materials. (c) The end section, which connects 135° angle plate. (d) The 135° angle plate

the fractures.⁵ There were 11 patients of stage I and 9 in stage II [Table 1]. The study was approved by the ethics committee. Anteroposterior and lateral radiographs of the hip joint were taken in all patients and computerized tomography examinations were obtained if necessary.

Operative procedure

All the patients were operated using fracture table in supine position under general or spinal anesthesia through anterolateral Watson-Jones approach. After fracture reduction under direct vision, the capsular incision was not closed. Satisfactory reduction (<5 mm of displacement and/or $<10^{\circ}$ of angulation in any plane) was confirmed by fluoroscopy before internal fixation. A 2.0 mm guide wire using an appropriate angle guide, (usually $125^{\circ}-135^{\circ}$), was introduced at the level of the lesser trochanter. It is important that the wire should not be positioned too anteriorly or posteriorly from its entry portal and should be central in the femoral head on the anteroposterior and the lateral X-rays into the femoral head. A triple reamer type device reams a path for the screw into the femoral head and also the lateral cortex for the plate barrel junction. The autogenous iliac-crest graft and BMP-2 (Hangzhou Jiuyuan Gene Engineering Co., Ltd., Hangzhou, China) composite materials were filled into the flabellum-like-cavity of a Hb-DHS [Figure 2], and fixation was achieved with Hb-DHS. Addition of a derotational screw placed in the cranial part of the femoral neck superior to the Hb-DHS in all the patients can improve the rotational stability of the construct.

Postoperative treatment and followup assessment

Patients were mobilized and instructed to use toe-touch weight-bearing with crutches or a walker for 12 weeks. Patients progressed to full weight-bearing when they had the strength and the balance to do so. They were instructed to



Figure 2: Clinical photograph of the autogenous bone and bone morphogenetic protein 2 composite materials filled into hollow-bone-graft dynamic hip screws

Sex	Age (year)	Sandhu's classification	Time from injury to surgery (weeks)	Time to heal (weeks)	Followup (months)	Harris hip score	Complication
Male	22	Stage I	8	16	32	Excellent	1
Male	34	Stage II	10	18	27	Excellent	1
Male	30	Stage I	7	15	24	Excellent	1
Female	23	Stage II	13	/	24	Poor	Nonunion
Female	22	Stage II	12	12	25	Excellent	1
Male	19	Stage I	11	17	32	Good	/
Male	26	Stage I	6	14	27	Excellent	1
Male	31	Stage I	9	16	30	Excellent	/
Male	30	Stage II	9	15	28	Poor	Avascular necrosis
Female	37	Stage II	15	24	26	Excellent	1
Male	32	Stage I	8	20	30	Moderate	/
Female	39	Stage I	7	14	24	Excellent	/
Male	32	Stage II	12	18	28	Excellent	/
Male	28	Stage II	16	22	31	Excellent	/
Female	42	Stage I	8	18	28	Good	/
Male	35	Stage II	12	15	24	Excellent	/
Male	29	Stage II	9	20	25	Excellent	1
Male	35	Stage I	8	17	32	Poor	Avascular necrosis
Female	25	Stage I	7	16	27	Excellent	/
Male	21	Stage I	6	16	30	Excellent	1

Lin, et al.: Treatment of neglected femoral neck fractures

wean off from crutch support when they were able to walk without a substantial limp.⁷ They were called for followup at 6 months, 1 year and 2 years.

Clinically they were assessed for pain, limitations of movements and limb length discrepancy. Radiologically the degree of union, loss of fracture alignment, trabecular integrity at the fracture site, late segmental collapse and the presence of avascular necrosis were observed. Avascular necrosis was assessed according to criteria of Ficat.⁸ Patients were evaluated by the Harris hip scoring system.⁹

RESULTS

The mean followup period was 27.7 months (range 24–32 months). There were no intraoperative complications related to this technique. The mean operation time was 75.8 minutes (range 55-100 minutes) with mean intraoperative blood loss volume of 105 mL (range 70–220 mL). The direct radiography of all patients showed that the position of the implants was good and the screw did not pull out of the femoral head. In postoperative radiographs the quality of femoral neck reduction was assessed by Haidukewych *et al.*¹⁰ Fracture reduction was classified as excellent (<2 mm of displacement and <5° of angulation in any plane), good (2–5 mm of displacement and/or 5°–10° of angulation), fair (>5–10 mm of displacement and/or >10°–20° of angulation), or poor (>10 mm of displacement and/or >20° of angulation, or any varus). Postoperative success of

implant placement was excellent in fifteen cases, good in three and fair in two cases.

The mean time to union was 17 weeks (range 12–24 weeks) [Figures 3A-D and 4]. One patient (stage II) did not achieve union and two patients (one was stage I and other was stage II) had avascular necrosis of the femoral head during their followup. The patient with nonunion was taken up for intertrochanteric osteotomy in the 12th postoperative month. This patient was considered as having a poor outcome. The patient with avascular necrosis stage II required total hip replacement while the other did not require any intervention till the last followup. These were considered as poor outcome [Table 1].

According to the Harris hip score, 14 patients (70%) had excellent results, 2 (10%) had good, 1 (5%) had moderate and 3 (15%) had poor results [Table 1].

DISCUSSION

Salvaging the femoral head for young adults (age <60 years) with neglected femoral neck fracture is challenging. In geriatric patients (age \geq 60 years), hemiarthroplasty or total hip arthroplasty often results in a satisfactory outcome. In younger patients, joint replacements are less ideal because of higher functional demands. The beneficial effects of valgus osteotomy, fibular grafting with internal fixation, vascularized bone grafting and muscle pedicle bone grafting

in enhancing and promoting union of neglected femoral neck fractures has been documented in the literature.^{1,3,11} However, valgus osteotomy has two important problems. Shortening, limp and a decreased range of movement are common, probably because of increased pressures on the femoral head leading to degenerative disease or osteonecrosis. Second, there is potential risk of nonunion at the osteotomy site. Fibular grafting with internal fixation, vascularized bone grafting and muscle pedicle bone grafting have donor site complications plus these techniques are highly technical and require microsurgical facilities and experience.¹²

In consideration of the above, our research group designed a new device in collaboration with Double Engine Medical Material Co. Ltd., (Xiamen, China) to

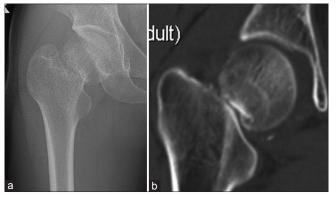

Figure 3A: Radiographs of a right femoral neck fracture in a man aged 22 years. The time from injury to surgery was 8 weeks. (a and b) Preoperative X-ray and computerized tomography showing nonunion in femoral neck fracture

produce it. The device is an improved DHS. The head section of the Hb-DHS is threaded, has some holes and is used to fix the femoral head, possibly with less capsular and intramedullary pressure than there is with the traditional DHS. The middle section of the Hb-DHS has a flabellum-like-cavity into which autogenous bone and BMP-2 composite materials are inserted to decrease nonunion and chances of femoral head AVN and also to promote creeping substitution of bone and to some extent, augment bone trabecular volume and bone mineral density. Moreover, the diameter of the head and middle sections are 13 mm, which is significantly greater than for the traditional DHS and therefore provides reliable internal fixation. The end section of the Hb-DHS inserts into a 135° angle plate. In this study, the method involved the use of autogenous iliac-crest graft and BMP-2

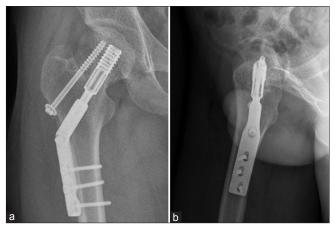

Figure 3C: (a and b) The anteroposterior and lateral position X-ray at 16 weeks after surgery showing union

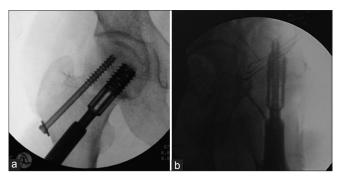

Figure 3B: (a and b) Peroperative fluoroscopic view anteroposterior and lateral showing reduction and implant *in situ*

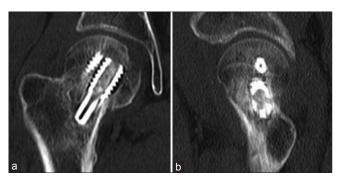

Figure 3D: (a and b) Computerized tomography at 16 weeks after surgery

Authors	Year	Number of patients	Method	Nonunion, %	Avascular necrosis, %	Good functional outcome, %
Kalra <i>et al.</i> ¹³	2001	20	Osteotomy	15	10	75
Huang ¹⁴	1986	16	Osteotomy	0	25	81
Nagi <i>et al.</i> ¹²	1998	40	Fibular grafting with internal fixation	5	12	70
Baksi ¹⁵	1986	56	Vascularized bone grafting	11	67	82
This study	2013	20	Modified dynamic hip screw	5	10	80

Table 2: Neglected femoral neck fractures in young adults - a comparison of the literatures

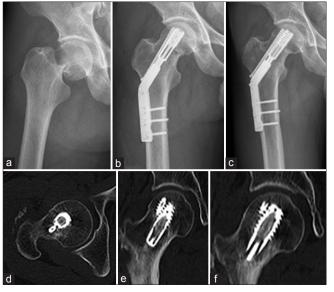

Figure 4: (a) Preoperative x-ray showing femoral neck fracture in a man aged 21 years. The time from injury to surgery was 6 weeks (b) X-ray anteroposterior view on the day of surgery (c) X-ray anteroposterior view at 16 weeks post surgery showing union (d-f) CT at 16 weeks post surgery showing union

composite materials which promote fracture healing. The "two in one" mode of bone grafting with autogenous iliac-crest graft and BMP-2 enhances stimulation of bone induction. The overall rate of nonunion for patients in this series was 5%. Regarding avascular necrosis, the overall rate in our series was 10%. Meanwhile, the reoperation rate in our series was 10%. Compariing with available literature [Table 2], this study showed a low incidence of nonunion and femoral head AVN in the treatment of neglected femoral neck fractures.¹³⁻¹⁵

However, once bone healing has occurred, Hb-DHS may have certain drawbacks in that it would be more difficult to remove than other internal devices. In the future, it may be possible to substitute absorbable materials such as porous tantalum for the titanium alloy. In addition our study sample size is low, the long term curative effect requires further research.

In summary, our study demonstrates that the modified DHS with autogenous bone and BMP-2 composite materials grafting show a low incidence of nonunion and femoral head avascular necrosis complication, and is suitable for the treatment of the neglected femoral neck fractures in young adults.

REFERENCES

- 1. Roshan A, Ram S. The neglected femoral neck fracture in young adults: Review of a challenging problem. Clin Med Res 2008;6:33-9.
- 2. Sandhu HS, Sandhu PS, Kapoor A. Neglected fractured neck of the femur: A predictive classification and treatment by osteosynthesis. Clin Orthop Relat Res 2005;14-20.
- 3. Kapoor A, Deety LV, John VZ, Devadoss S, Devadoss A. Management of neglected femoral neck fractures and nonunions using a novel triple surgery combination: An Indian experience. Int J Low Extrem Wounds 2012;11:49-58.
- 4. Shen JZ, Yao JF, Lin DS, Lian KJ, Ding ZQ, Lin B, *et al.* Hollow-bone-graft dynamic hip screw can fix and promote bone union after femoral neck fracture: An experimental research. Int J Med Sci 2012;9:916-22.
- 5. Sandhu HS. Management of fracture neck of femur. Indian J Orthop 2005;39:130-6.
- Andrew H, Crenshaw JR. Surgical techniques and approaches. In: Canale ST, editor. Campbell's Operative Orthopaedics. 10th ed., Vol. 1. Philadelphia: Mosby Company; 2003. p. 61-2.
- 7. Lin D, Lian K, Ding Z, Zhai W, Hong J. Proximal femoral locking plate with cannulated screws for the treatment of femoral neck fractures. Orthopedics 2012;35:e1-5.
- 8. Ficat RP. Idiopathic bone necrosis of the femoral head. Early diagnosis and treatment. J Bone Joint Surg Br 1985;67:3-9.
- 9. Harris WH. Traumatic arthritis of the hip after dislocation and acetabular fractures: Treatment by mold arthroplasty. An end-result study using a new method of result evaluation. J Bone Joint Surg Am 1969;51:737-55.
- 10. Haidukewych GJ, Rothwell WS, Jacofsky DJ, Torchia ME, Berry DJ. Operative treatment of femoral neck fractures in patients between the ages of fifteen and fifty years. J Bone Joint Surg Am 2004;86:1711-6.
- 11. Kainth GS, Yuvarajan P, Maini L, Kumar V. Neglected femoral neck fractures in adults. J Orthop Surg (Hong Kong) 2011;19:13-7.
- 12. Nagi ON, Dhillon MS, Goni VG. Open reduction, internal fixation and fibular autografting for neglected fracture of the femoral neck. J Bone Joint Surg Br 1998;80:798-804.
- 13. Kalra M, Anand S. Valgus intertrochanteric osteotomy for neglected femoral neck fractures in young adults. Int Orthop 2001;25:363-6.
- 14. Huang CH. Treatment of neglected femoral neck fractures in young adults. Clin Orthop Relat Res 1986;117-26.
- 15. Baksi DP. Internal fixation of ununited femoral neck fractures combined with muscle-pedicle bone grafting. J Bone Joint Surg Br 1986;68:239-45.

How to cite this article: Lin D, Zuo S, Li L, Wang L, Lian K. Treatment of neglected femoral neck fractures using the modified dynamic hip screw with autogenous bone and bone morphogenetic protein-2 composite materials grafting. Indian J Orthop 2015;49:342-6.

Source of Support: The study was supported by key projects from Nanjing Military Region (no. 10MA073), **Conflict of Interest:** None.