



## Case Report

## Placental pathology in an unsuspected case of mucopolidosis type II with secondary hyperparathyroidism in a premature infant

Parith Wongkittichote<sup>a</sup>, Garland Michael Upchurch<sup>b</sup>, Louis P. Dehner<sup>b</sup>, Timothy Wood<sup>c</sup>, Jorge L. Granadillo<sup>a,\*</sup><sup>a</sup> Division of Genetics and Genomic Medicine, Department of Pediatrics, Washington University School of Medicine, St Louis, MO, United States of America<sup>b</sup> Department of Pathology and Immunology (Lauren V. Ackerman Laboratory of Surgical Pathology), Washington University School of Medicine, St Louis, MO, United States of America<sup>c</sup> Greenwood Genetic Center, Greenwood, SC, United States of America

## ARTICLE INFO

## Keywords:

Mucopolidosis type II  
GNPTAB-related disorders  
Trophoblastic lipidosis

## ABSTRACT

Mucopolidosis type II (MLII, MIM 252500) is a lysosomal storage disorders caused by defects in *GNPTAB* gene which encodes alpha and beta subunits of *N*-acetylglucosamine (GlcNAc)-1-phosphotransferase. Neonatal presentation includes coarse facial features, restricted postnatal growth, generalized hypotonia, gingival hypertrophy and multiple skeletal anomalies. Here we present a case of a 26-week gestational age preterm infant with MLII who did not exhibit the typical facial features at birth; however, the diagnosis was suggested from abnormal placental pathology showing trophoblastic lipidosis and initial skeletal abnormalities from chest radiograph revealing generalized diffuse severe bone demineralizing disease and multiple fractures. Biochemical testing revealed elevation of plasma lysosomal enzymes. Homozygous pathogenic variant, designated c.3505\_3504del, was discovered from *GNPTAB* sequencing. Her course was complicated by respiratory distress, secondary hyperparathyroidism, abdominal distention and feeding difficulties. Urine mucopolysaccharides analysis revealed mild elevation of total and individual glycosaminoglycan species in a non-specific pattern. To our knowledge, our case is the most premature example of mucopolidosis type II that has ever been reported to date. This report highlights the importance of placental pathological studies in the diagnosis of lysosomal storage disorders.

## 1. Introduction

Mucopolidosis type II (MLII, also known as I-cell disease), along with mucopolidosis type III alpha/beta (MLIII $\alpha/\beta$ ) and mucopolidosis type III gamma (MLIII $\gamma$ ), are lysosomal storage disorders caused by defects in *N*-acetylglucosamine (GlcNAc)-1-phosphotransferase [1,2]. GlcNAc-1-phosphotransferase is a hexameric enzyme composed of 2 alpha, 2 beta and 2 gamma subunits [2,3]. *GNPTAB* encodes the alpha and beta subunits, while *GNPTG* encodes the gamma subunit [4,5]. This enzyme catalyzes the phosphorylation of mannose residues on glycan chains to form mannose-6-phosphate, which is required for targeting lysosomal enzymes to lysosomes [6]. The defect of GlcNAc-1-phosphotransferase causes hypersecretion of lysosomal enzymes leading to the elevation of multiple acid hydrolase activities in the serum and their deficiency in the lysosomes. [7]. The subsequent accumulation of intracellular materials results in cellular dysfunction and eventually tissue and organ

damage [8].

*GNPTAB* is located at chromosome 12q23.2 and contains 21 exons. Pathogenic variants in *GNPTAB* cause MLII (MIM 252500) and MLIII $\alpha/\beta$  (MIM 252600) [2,9]. MLII is characterized by neonatal onset of coarse facial features, restricted postnatal growth, generalized hypotonia, gingival hypertrophy and multiple skeletal abnormalities including thoracic deformity, clubfeet, long bone deformity, hip dislocation, and cardiac valvular abnormalities [1,10–14]. MLIII $\alpha/\beta$  is a later-onset form which is typically diagnosed around three years of age and has slower progression [1,10–14]. Those with MLIII $\alpha/\beta$  typically live into early adulthood, while most patients with MLII die in early childhood, usually with respiratory compromise [15]. Genotype-phenotype correlation has been established in MLII and MLIII $\alpha/\beta$ . Variants that severely affect enzyme function have been shown to be associated with more severe phenotypes [1,16].

Previous studies have reported abnormal placental lipid

\* Corresponding author at: Division of Genetics and Genomic Medicine, Department of Pediatrics, Washington University School of Medicine, 1 Children's place, St Louis, MO 63110, United States of America.

E-mail address: [granad.j@wustl.edu](mailto:granad.j@wustl.edu) (J.L. Granadillo).

<https://doi.org/10.1016/j.ymgmr.2021.100747>

Received 8 January 2021; Received in revised form 14 March 2021; Accepted 14 March 2021

2214-4269/© 2021 Published by Elsevier Inc. This is an open access article under the CC BY-NC-ND license (<http://creativecommons.org/licenses/by-nc-nd/4.0/>).

accumulation in newborns with mucopolysaccharidoses and other lysosomal storage diseases [17–19]. We present the case of a premature newborn with MLII who at birth did not exhibit any of the typical dysmorphic features including those of the facies. It was on the basis of the placental examination and radiographic findings of the chest that the diagnosis of I-cell disease was suspected and subsequently corroborated through biochemical and genetic testing.

## 2. Materials and methods

### 2.1. Case report

The patient was a 3-day-old female who was admitted to the neonatal intensive care unit due to prematurity at 26 weeks of gestation to a 26-year-old G1 P0 mother whose pregnancy was complicated by prolonged premature rupture of membranes, preterm labor, recurrent urinary tract infections and renal calculi. Family history was otherwise unremarkable. Prenatal ultrasound at 25 weeks of gestation was reported as normal. Her birth weight was 1000 g (90th percentile); birth length was 36.5 cm (94th percentile) and head circumference was 23 cm (44th percentile). APGAR scores were 6 and 9 at 1 and 5 minutes of life, respectively. She was started on continuous positive airway pressure (CPAP) due to prematurity and was later transitioned to non-invasive positive pressure ventilation (NIPPV) due to desaturations. She was begun on a course of ampicillin and gentamicin due to prolonged rupture of membranes. Her physical examination was unremarkable without coarse facial features; however, a chest radiograph revealed generalized diffuse severe bone demineralization and multiple fractures, which raised concern for hyperparathyroidism. Further evaluation revealed mildly elevated ionized calcium (5.26 mg/dL, normal range 3.90–5.20 mg/dL), an elevated parathyroid hormone (PTH) level (471 pg/mL, normal range 14–72 pg/mL), mildly low 25-hydroxyvitamin D (17 ng/mL, normal range 20–100 ng/mL), elevated magnesium (3.2 mg/dL, normal range 1.4–2.5 mg/dL), normal phosphorus (4.5 mg/dL, normal range 4.0–9.0 mg/dL) and elevated alkaline phosphatase (832 units/L, normal range 110–320 mg/dL). Maternal calcium, magnesium, phosphorus, PTH and 25-hydroxyvitamin D were within the normal range. PTH in subsequent studies of the proband showed improvement to suggest secondary hyperparathyroidism. Vitamin D was initiated with subsequent decrease in PTH level and normalization occurred at 8 weeks of age; however, alkaline phosphatase has remained elevated. She developed significant abdominal distention which improved with decrease feeding volume. Oral feeds were initiated at 14 weeks of life; however she struggled to achieve caloric goal. Gastrostomy tube was placed prior to discharge. In terms of respiratory support, she was later transitioned from NIPPV to nasal cannula; however, she developed desaturation on room air. She was then discharged at 16 weeks of life with low-flow nasal cannula. She failed auditory brainstem response (ABR) test. Repeat audiologic study revealed mild-to-moderate bilateral conductive hearing loss.

### 2.2. Molecular and biochemical analysis

Genetic testing for *GNPTAB* was performed on the index patient and her parents by Prevention Genetics (Marshfield, WI). Genomic DNA was extracted from buccal swabs of the proband as well as the parents. DNA corresponding to these regions was captured using an optimized set of DNA hybridization probes. Captured DNA was sequenced using Illumina's Reversible Dye Terminator (RDT) platform (Illumina, San Diego, CA, USA). Regions with insufficient coverage by next-generation sequencing (NGS) were covered by Sanger sequencing. Copy number variants (CNVs) were detected from NGS data utilizing a CNV calling algorithm that compares mean read depth and distribution for each target in the test sample against multiple matched controls. The depth of coverage was more than 20× for all coding exons of *GNPTAB*, *GNPTC* and *NAPGA*, plus approximately 10 bases flanking of noncoding DNA.

Lysosomal enzyme testing was performed by Lysosomal Diseases Testing Laboratory, Thomas Jefferson University (Philadelphia, PA) [20]. Urine mucopolysaccharidosis analysis and urinary oligosaccharide analysis were performed by Greenwood Genetic Center (Greenwood, SC) using mass spectrometry based methods [21–23]. Total glycosaminoglycans were measured using dye binding methods.

### 2.3. Gross and microscopic examination of the placenta

Gross examination with prosection of the placenta was performed by standard surgical pathology techniques. The weight of the placental disc with trimmed fetal membranes was measured and compared to a standard reference range of placental weights for reported fetal gestational age at birth. Placental sections submitted for microscopic examination were formalin fixed/paraffin embedded and cut slides were hematoxylin and eosin stained using standard histology techniques and were examined by light microscopy. An additional section of placenta was fixed in glutaraldehyde for electron microscopy by standard techniques, performed using standard techniques at the Washington University School of Medicine Department of Pathology and Immunology electron microscopy facility.

## 3. Results

### 3.1. Placental pathology

Gross examination showed a 12.5 × 12.0 × 2.7 cm singleton placenta with an attached segment of unremarkable trivascular umbilical cord inserting paracentrally 4.2 cm from the placental disc margin. Attached membranes were opaque with eccentric rupture 2.5 cm from the nearest placental disc margin. The fetal surface was pink in color with gross sub-amniotic hemorrhage. The maternal surface was disrupted. Trimmed weight of the placenta was 183.6 g which was small for pre-term female neonates born at 26 weeks gestational age and corresponding to less than the 10th percentile for gestational age. Sections of the placental disc showed no additional gross findings.

Microscopic examination showed a trivascular umbilical cord and fetal membranes showed no histopathologic abnormality. The chorionic villi with appropriate maturation for gestational age revealed fine vacuolization of syncytiotrophoblasts and stromal expansion by multi-vacuolated Hofbauer cells (fetal macrophages) (Fig. 1). Extensive cytoplasmic vacuolization of Hofbauer cells with some electron dense material within the vacuoles was identified ultrastructurally (Fig. 2). These vacuoles were most consistent with lysosomes containing lipid suggestive of mucopolysaccharidoses, namely MLII [17] or mucopolysaccharidosis type IV [18].

### 3.2. Biochemical and molecular analysis

Lysosomal enzyme testing in leukocytes was normal; however, plasma lysosomal enzymes including β-galactosidase, β-mannosidase, α-L-fucosidase, α-mannosidase and α-glucosaminidase activities were substantially elevated; this finding is consistent with MLII or MLIIIα/β. Targeted sequencing revealed that the patient was homozygous for a pathogenic variant in *GNPTAB*, denoted NM\_024312.5: c.3505\_3504del (p.Leu1168Glnfs\*5). This variant has been previously reported to be causative for MLII. Both parents were found to be heterozygotes.

Urine mucopolysaccharides analysis revealed a non-specific pattern (Table 1). At 2 days of life, all individual GAGs, including chondroitin sulfate (CS), heparan sulfate (HS), dermatan sulfate (DS) and keratan sulfates (KS) were elevated, with normal total GAGs. Repeat study at 2 months of age consistently showed elevation of CS, HS and KS. The total GAGs were also elevated, while DS normalized. A similar pattern was noted in two additional samples taken at 2 months of age.

Urinary oligosaccharide analysis demonstrated significant elevations (3.6–11.3 times) of a sialylated oligosaccharide marker



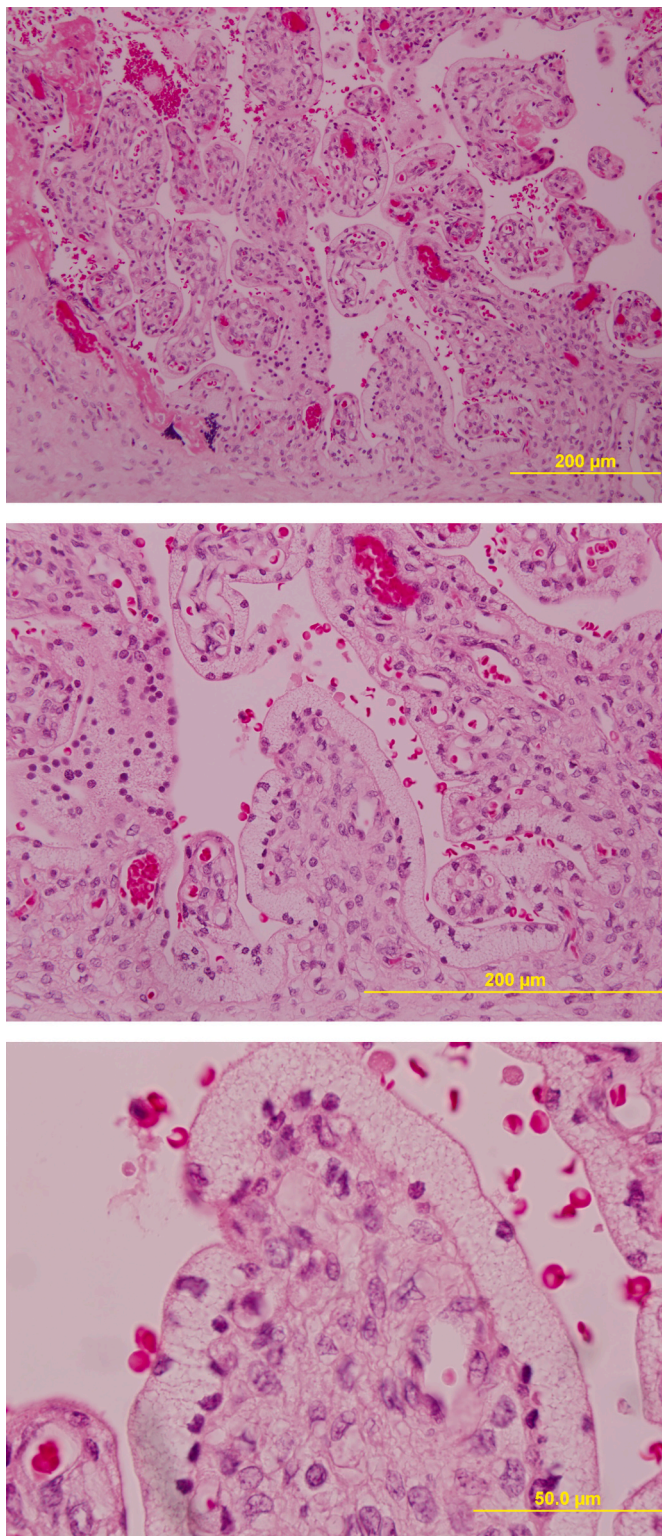

**Fig. 1.** Hematoxylin and Eosin section showing trophoblastic lipidosis. Foamy vacuolization surrounding the periphery of the villus was noted, corresponding to lysosomal lipid inclusions.

(Neu5Ac1Hex3HexNAc2) in all four urine samples. Other markers (Hex1HexNAc1, Hex3HexNAc1, Hex3HexNAc2) were elevated in most samples but to a lesser degree (1–3.3 times).



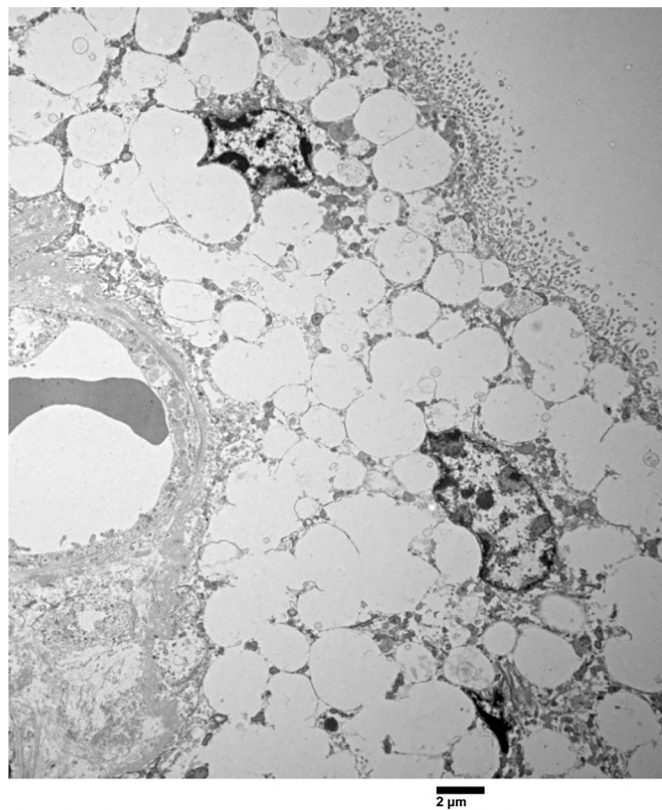

**Fig. 2.** Electron micrograph of placental villus. Trophoblastic lipidosis was shown, consistent with lysosomal lipid inclusions.

#### 4. Discussion

The placental examination provides the opportunity to identify both maternal and fetal findings which correlate a variety of pregnancy associated complications from maternal vascular malperfusion with intrauterine growth restriction to fetal infections of various types in the presence of fetal hydrops. Our case illustrates that clinically pertinent findings (and subsequent diagnoses made) are by no means restricted to these narrow diagnostic categories and can include a number of biochemical disorders – namely inborn errors of lipid metabolism. It has been appreciated for some time that electron microscopy is especially useful in a variety of inherited lipid storage disorders with the lysosomal accumulation of metabolic material in Hofbauer cells as it does elsewhere in fetal macrophages in the liver, spleen and lymph nodes [24]. Here we present a case where the findings of placental lipidosis raised concern for an inborn error of lipid metabolism, which was further confirmed by electron microscopic studies showing lysosomal lipid inclusions as well as biochemical and genetic evidence of MLII. While MLII is a rare genetic disease, even rarer are reports in the literature of diagnoses being made based on placental findings [17,18,25].

A diagnosis of MLII is usually suspected based on clinical characteristics include early signs of dysmorphic features and abnormal skeletal findings which may be present at birth to early infancy [10]. However, our case demonstrated that coarse facial features can be mild or even absent in preterm newborns with MLII, but may develop later. Skeletal findings, in combination with abnormal placental pathology, can lead to the early recognition of MLII.

Spontaneous abortion and stillbirth have been reported among cases with MLII [26,27]. In a cohort of individuals diagnosed with MLII, Cathey SS et al. reported that two out of 14 had preterm deliveries [10]. Aborted fetuses were found to have abnormal placental pathology with extensive cytoplasmic vacuolization of chorionic villi [27]. MLII might increase the risk of stillbirth and preterm labor, partially due to

**Table 1**

Urine mucopolysaccharides and oligosaccharides profiles in the proband. Red text indicates abnormal levels.

	Normal range	Unit	D2	D55	D61	D68
Chondroitin Sulfate	0–36.81	g/mol creatinine	79.89	61.35	64.52	57.16
Dermatan Sulfate	0–18.47	g/mol creatinine	21.55	12.83	14.32	12.66
Heparan Sulfate	0–5.28	g/mol creatinine	19.10	8.14	6.66	11.52
Keratan Sulfate	0–18.8	ug/mg creatinine	23.64	27.49	30.87	39.14
Total GAGs	0–53	mg/mmol creatinine	33.33	68.35	90.15	66.39
Neu5Ac1Hex3HexNAc2	0.08–0.72	Relative response	7.4	8.1	2.6	3.8
Hex1HexNAc1	12.0–60.3	Relative response	106.4	104.4	60.0	68.5
Hex3HexNAc1	7.4–33.6	Relative response	54.2	39.2	26.6	35.3
Hex3HexNAc2	1.6–4.2	Relative response	13.7	8.4	5.5	6.6

placental injury from accumulation of storage material.

Our patient also had transient secondary hyperparathyroidism, which has been previously reported in association with MLII [28–31]. The initially elevated PTH later normalized; however, alkaline phosphatase has remained elevated, similar to previously reported examples [29,30]. The cause of this endocrine abnormality is currently unclear. Sathasivam, *et al*, proposed that abnormal placental structure and function may lead to impaired placental calcium transport and subsequent secondary hyperparathyroidism and ricket-like bone changes [31]. Alternatively, David-Vizcarra, *et al*, hypothesized that GlcNAc-1-phosphotransferase deficiency causes defective targeting of one of the components of PTH signal transduction, leading to tissue PTH hypersensitivity and PTH hypersecretion from disrupted biofeedback [30].

Abnormal elevation of GAGs has been reported in the settings of MLII and MLIII $\alpha/\beta$  patients [31]. One patient was reported to have elevation of DS, HS and KS, while another patient was found to have only DS elevation. Our patient showed elevated total and individual GAGs. This pattern differs from previous studies with the elevation of CS, HS, and KS. Additionally, abnormal urinary oligosaccharides have been reported in MLII and MLIII $\alpha/\beta$  patients [21]. Our patient showed persistent elevations of a sialylated oligosaccharide and to a lesser degree other non-sialylated oligosaccharides. The abnormal levels of GAGs and oligosaccharides in mucopolidoses are less significant than those in mucopolysaccharidoses and glycoproteinoses, respectively; however, in conjunction with other clinical features, mild nonspecific elevation of both tests can support a diagnosis of MLII. Additionally our data show these mild elevations persist over multiple samples and are present in the first week of life.

We have described a premature infant who was diagnosed with MLII on the basis of placental lipidosis, skeletal findings and subsequent genetic confirmation. To our knowledge, this patient is the most premature patient with MLII to date that has been reported. Given the absence of classical craniofacial features at the time of diagnosis, this report has highlighted the importance of placental pathological examination in cases of unsuspected disorders especially of an inherited metabolic nature.

#### Author contributions

Parith Wongkittichote and Jorge L. Granadillo were involved in obtaining consent and in paper concept and design. Parith Wongkittichote and Garland Michael Upchurch were involved in drafting and revising manuscript. Louis P. Dehner, Timothy Wood, and Jorge L. Granadillo were involved in review and editing manuscript.

#### Details of funding

This research did not receive any specific grant from funding agencies in the public, commercial, or not-for-profit sectors.

#### Details of ethics approval

Ethics approval was not required for this study.

#### A patient consent statement

Consent was obtained from the patient's family for publication of this report.

#### Availability of data and materials

Not applicable.

#### Declaration of Competing Interest

The authors declare no conflict of interest.

#### Acknowledgement

We thank patient's family for their cooperation with this case report.

#### References

- [1] J.G. Leroy, S.S. Cathey, M.J. Friez, GNPTAB-related disorders. 2008 Aug 26 [Updated 2019 Aug 29], in: M.P. Adam, H.H. Ardinger, R.A. Pagon (Eds.), GeneReviews®, University of Washington, Seattle, WA, 1993–2020 [Internet]. Available from: <https://www.ncbi.nlm.nih.gov/books/NBK1828/>.
- [2] M. Kudo, M.S. Brem, W.M. Canfield, Mucopolidosis II (I-cell disease) and mucopolidosis IIIA (classical pseudo-hurler polydystrophy) are caused by mutations in the GlcNAc-phosphotransferase alpha/beta -subunits precursor gene, *Am. J. Hum. Genet.* 78 (3) (2006) 451–463, <https://doi.org/10.1086/500849>.
- [3] M. Bao, J.L. Booth, B.J. Elmendorf, W.M. Canfield, Bovine UDP-N-acetylglucosamine:lysosomal-enzyme N-acetylglucosamine-1-phosphotransferase. I. Purification and subunit structure, *J. Biol. Chem.* 271 (49) (1996) 31437–31445, <https://doi.org/10.1074/jbc.271.49.31437>.
- [4] M. Kudo, M. Bao, A. D'Souza, et al., The alpha- and beta-subunits of the human UDP-N-acetylglucosamine:lysosomal enzyme N-acetylglucosamine-1-phosphotransferase [corrected] are encoded by a single cDNA [published correction appears in *J Biol Chem.* 2005 Dec 23;280(51):42476], *J. Biol. Chem.* 280 (43) (2005) 36141–36149, <https://doi.org/10.1074/jbc.M509008200>.
- [5] A. Raas-Rothschild, V. Cormier-Daire, M. Bao, et al., Molecular basis of variant pseudo-hurler polydystrophy (mucopolidosis IIIc), *J. Clin. Invest.* 105 (5) (2000) 673–681, <https://doi.org/10.1172/JCI5826>.
- [6] R. Couso, L. Lang, R.M. Roberts, S. Kornfeld, Phosphorylation of the oligosaccharide of uteroferrin by UDP-GlcNAc:glycoprotein N-acetylglucosamine-1-phosphotransferases from rat liver, *Acanthamoeba castellanii*, and *Dictyostelium discoideum* requires alpha 1,2-linked mannose residues, *J. Biol. Chem.* 261 (14) (1986) 6326–6331.
- [7] K. Kollmann, S. Pohl, K. Marschner, et al., Mannose phosphorylation in health and disease, *Eur. J. Cell Biol.* 89 (1) (2010) 117–123, <https://doi.org/10.1016/j.ejcb.2009.10.008>.
- [8] T.M. Cox, M.B. Cachón-González, The cellular pathology of lysosomal diseases, *J. Pathol.* 226 (2) (2012) 241–254, <https://doi.org/10.1002/path.3021>.
- [9] T. Braulke, S. Pohl, S. Storch, Molecular analysis of the GlcNAc-1-phosphotransferase, *J. Inher. Metab. Dis.* 31 (2) (2008) 253–257, <https://doi.org/10.1007/s10545-008-0862-5>.
- [10] S.S. Cathey, J.G. Leroy, T. Wood, et al., Phenotype and genotype in mucopolidoses II and III alpha/beta: a study of 61 probands, *J. Med. Genet.* 47 (1) (2010) 38–48, <https://doi.org/10.1136/jmg.2009.067736>.
- [11] M. Yang, S.Y. Cho, H.D. Park, et al., Clinical, biochemical and molecular characterization of Korean patients with mucopolidosis II/III and successful prenatal diagnosis, *Orphanet. J. Rare Dis.* 12 (1) (2017) 11. . Published 2017 Jan 17, <https://doi.org/10.1186/s13023-016-0556-2>.
- [12] T. Alegra, F. Sperb-Ludwig, N.R. Guarany, et al., Clinical characterization of Mucopolidoses II and III: a multicenter study, *J. Pediatr. Genet.* 8 (4) (2019) 198–204, <https://doi.org/10.1055/s-0039-1697605>.
- [13] Y. Wang, J. Ye, W.J. Qiu, et al., Identification of predominant GNPTAB gene mutations in Eastern Chinese patients with mucopolidosis II/III and a prenatal

- diagnosis of mucopolipidosis II, *Acta Pharmacol. Sin.* 40 (2) (2019) 279–287, <https://doi.org/10.1038/s41401-018-0023-9>.
- [14] T. Otomo, T. Muramatsu, T. Yorifuji, et al., Mucopolipidosis II and III alpha/beta: mutation analysis of 40 Japanese patients showed genotype-phenotype correlation, *J. Hum. Genet.* 54 (3) (2009) 145–151, <https://doi.org/10.1038/jhg.2009.3>.
- [15] R. Edmiston, S. Wilkinson, S. Jones, K. Tylee, A. Broomfield, I.A. Bruce, I-cell disease (mucopolipidosis II): a case series from a tertiary paediatric centre reviewing the airway and respiratory consequences of the disease, *JIMD Rep.* 45 (2019) 1–8, [https://doi.org/10.1007/8904\\_2018\\_130](https://doi.org/10.1007/8904_2018_130).
- [16] R.V. Velho, F.L. Harms, T. Danyukova, et al., The lysosomal storage disorders mucopolipidosis type II, type III alpha/beta, and type III gamma: update on GNPTAB and GNPTG mutations, *Hum. Mutat.* 40 (7) (2019) 842–864, <https://doi.org/10.1002/humu.23748>.
- [17] J. Rapola, P. Aula, Morphology of the placenta in fetal I-cell disease, *Clin. Genet.* 11 (2) (1977) 107–113, <https://doi.org/10.1111/j.1399-0004.1977.tb01286.x>.
- [18] G. Kohn, E. Sekeles, J. Arnon, A. Ornoy, Mucopolipidosis IV: prenatal diagnosis by electron microscopy, *Prenat. Diagn.* 2 (4) (1982 Oct) 301–307, <https://doi.org/10.1002/pd.1970020410>.
- [19] N. Brunetti-Pierrri, A. Mian, R. Luetckhe, B.H. Graham, Intrauterine growth retardation and placental vacuolization as presenting features in a case of GM1 gangliosidosis, *J. Inherit. Metab. Dis.* 30 (5) (2007) 823, <https://doi.org/10.1007/s10545-007-0628-5>.
- [20] D.A. Wenger, Williams C: screening for lysosomal disorders, in: F.A. Hommes (Ed.), *Techniques in Diagnostic Human Biochemical Genetics. A Laboratory Manual*, Wiley-Liss, New York, NY, 1991, pp. 587–617.
- [21] B. Xia, G. Asif, L. Arthur, M.A. Pervaiz, X. Li, R. Liu, R.D. Cummings, M. He, Oligosaccharide analysis in urine by maldi-tof mass spectrometry for the diagnosis of lysosomal storage diseases, *Clin. Chem.* 59 (9) (2013 Sep) 1357–1368, <https://doi.org/10.1373/clinchem.2012.201053> (Epub 2013 May 15).
- [22] H. Zhang, S.P. Young, D.S. Millington, Quantification of glycosaminoglycans in urine by isotope-dilution liquid chromatography-electrospray ionization tandem mass spectrometry, *Curr. Protoc. Hum. Genet.* (2013), <https://doi.org/10.1002/0471142905.hg1712s76>. Chapter 17:Unit 17.12.
- [23] R. Huang, S. Cathey, L. Pollard, T. Wood, UPLC-MS/MS analysis of urinary free oligosaccharides for lysosomal storage diseases: diagnosis and potential treatment monitoring, *Clin. Chem.* 64 (12) (2018 Dec) 1772–1779, <https://doi.org/10.1373/clinchem.2018.289645>. Epub 2018 Sep 10, 30201803.
- [24] C.J. Jones, M. Lendon, L.E. Chawner, E. Jauniaux, Ultrastructure of the human placenta in metabolic storage disease, *Placenta* 11 (5) (1990) 395–411, [https://doi.org/10.1016/s0143-4004\(05\)80215-2](https://doi.org/10.1016/s0143-4004(05)80215-2) (Erratum in: *Placenta* 1991 Mar-Apr;12(2): 183).
- [25] D.B. Chapel, B. Choy, P. Pytel, A.N. Husain, R.R. Lastra, Mucopolipidosis type II affecting 1 fetus and placental disk of a Dichorionic-Diamnionic twin gestation: a case report and review of the literature, *Int. J. Gynecol. Pathol.* 38 (4) (2019 Jul) 346–352, <https://doi.org/10.1097/PGP.0000000000000506>.
- [26] P. Aula, J. Rapola, S. Autio, K. Raivio, O. Karjalainen, Prenatal diagnosis and fetal pathology of I-cell disease (mucopolipidosis type II), *J. Pediatr.* 87 (2) (1975 Aug) 221–226, [https://doi.org/10.1016/s0022-3476\(75\)80583-x](https://doi.org/10.1016/s0022-3476(75)80583-x).
- [27] M. Koga, T. Ishihara, Y. Hoshii, F. Uchino, K. Matsuo, Y. Yamashita, Histochemical and ultrastructural studies of inclusion bodies found in tissues from three siblings with I-cell disease, *Pathol. Int.* 44 (3) (1994 Mar) 223–229, <https://doi.org/10.1111/j.1440-1827.1994.tb02596.x>.
- [28] C. Leyva, M. Buch, K.J. Wierenga, G. Berkovitz, T. Seeherunvong, A neonate with mucopolipidosis II and transient secondary hyperparathyroidism, *J. Pediatr. Endocrinol. Metab.* 32 (12) (2019 Dec 18) 1399–1402, <https://doi.org/10.1515/jpem-2019-0162>.
- [29] M.H. Lin, P. Pitukcheewanont, Mucopolipidosis type II (I-cell disease) masquerading as rickets: two case reports and review of literature, *J. Pediatr. Endocrinol. Metab.* 25 (1–2) (2012) 191–195, <https://doi.org/10.1515/jpem-2011-0429>.
- [30] G. David-Vizcarra, J. Briody, J. Ault, M. Fietz, J. Fletcher, R. Savarirayan, M. Wilson, J. McGill, M. Edwards, C. Munns, M. Alcausin, S. Cathey, D. Silience, The natural history and osteodystrophy of mucopolipidosis types II and III, *J. Paediatr. Child Health* 46 (6) (2010 Jun) 316–322, <https://doi.org/10.1111/j.1440-1754.2010.01715.x> (Epub 2010 Mar 29).
- [31] A. Sathasivam, L. Garibaldi, R. Murphy, J. Ibrahim, Transient neonatal hyperparathyroidism: a presenting feature of mucopolipidosis type II, *J. Pediatr. Endocrinol. Metab.* 19 (6) (2006 Jun) 859–862, <https://doi.org/10.1515/jpem.2006.19.6.859>.