CASE REPORT

Open Access

CrossMark

A severe case of neuro-Sjögren's syndrome induced by pembrolizumab

Jaqueline Ghosn¹⁺, Alex Vicino⁵⁺, Olivier Michielin², George Coukos^{2,3}, Thierry Kuntzer⁵ and Michel Obeid^{1,4,6*}

Abstract

Background: The prevalence of connective tissue disease (CTD) induced by immune checkpoint inhibitors (CPIs) in the absence of pre-existing autoimmunity is unknown.

Case presentation: We report the case of a melanoma patient treated for 8 months with pembrolizumab who developed a subacute ataxic sensory neuronopathy (SNN), including a right trigeminal neuropathy. Salivary gland biopsy showed inflammatory changes suggestive of Sjögren's syndrome, while brain MRI revealed enhancement of the right trigeminal ganglia. A high level of protein and pleocytosis was found in the cerebrospinal fluid, with negative cultures. Nerve conduction studies revealed the absence of sensory nerve action potentials in the upper and lower limbs and reduced motor responses in the upper limbs, fulfilling criteria for SNN. Blood tests revealed an important inflammatory syndrome, hemolytic anemia, elevation of total IgG levels and the presence of ANA autoantibodies specific to anti-SSA (52 and 60 kd). All these elements were absent before the initiation of the treatment with pembrolizumab. Initially, there was a clinical response following intravenous frontline methylprednisone, but the subacute relapse required the introduction of second-line treatment with intravenous immunoglobulins and then rituximab, which led to a quick clinical improvement.

Conclusions: Herein, we describe the first case of a patient who developed a typical SNN as a complication of severe neuro-Sjögren's syndrome induced by pembrolizumab treatment.

Keywords: Checkpoint inhibitors, Immune-related adverse events, Pembrolizumab, PD-1, Neuro-Sjögren's syndrome

Background

Immune checkpoint inhibitors (CPIs) have transformed the prognosis of several advanced malignancies, establishing new standards of care for both adjuvant and metastatic settings. The use of CPIs is associated with a large spectrum of immune side effects, known as immune-related adverse events (irAEs), which may affect every organ [1]. The immunological mechanisms beyond irAEs have not been completely elucidated [1]. Pembrolizumab is a highly selective antiprogrammed cell death 1 (PD-1) humanized monoclonal antibody. The incidence of connective tissue disease (CTD) induced by CPIs treatment is unknown, while that of neurologic irAEs has been reported to be approximately 2.9% [2, 3].

⁺Jaqueline Ghosn and Alex Vicino contributed equally to this work. ¹Department of Medicine, Division of Immunology and Allergy, Lausanne University Hospital CHUV, Rue du Bugnon 46, CH-1011 Lausanne, Switzerland ⁴Vaccination and Immunotherapy Center, Lausanne University Hospital CHUV, Rue du Bugnon 17, CH-1011 Lausanne, Switzerland Full list of author information is available at the end of the article Almost 40 to 50% of these cases are associated with concomitant autoimmune response affecting other organs, such as hepatitis, colitis and hypothyroidism. Frequently, neurological irAEs arise within 6-12 weeks from the initiation of CPIs, although onset may be delayed and even occur after the discontinuation of CPIs [2]. The related neurologic toxicity spectrum involves a wide variety of clinical presentations affecting both the central and peripheral nervous systems, including myopathies, neuromuscular junction disorders, symmetrical length and non-length-dependent peripheral neuropathies (including axonal and demyelinating polyradiculoneuropathies), asymmetric mononeuritis multiplex, cerebellar ataxia and bilateral internuclear ophthalmoplegia [2]. Herein, we report the first case of induced CTD in the form of severe neuro-Sjögren's syndrome in a patient treated with pembrolizumab.



© The Author(s). 2018 **Open Access** This article is distributed under the terms of the Creative Commons Attribution 4.0 International License (http://creativecommons.org/licenses/by/4.0/), which permits unrestricted use, distribution, and reproduction in any medium, provided you give appropriate credit to the original author(s) and the source, provide a link to the Creative Commons license, and indicate if changes were made. The Creative Commons Public Domain Dedication waiver (http://creativecommons.org/publicdomain/zero/1.0/) applies to the data made available in this article, unless otherwise stated.

^{*} Correspondence: michel.obeid@chuv.ch

Case presentation

A 69-year-old female patient diagnosed with acral lentiginous melanoma of the left foot, pT3a pN2a cM0 R0, stage IIIA, was treated by amputation of the first toe with complete resection. Four years later, she developed histologically confirmed multiple in-transit metastases requiring recurrent excisions. The disease continued to progress, with cutaneous and lymph node metastases. She was enrolled in a clinical trial combining pembrolizumab and T-VEC (*talimogene laherparepvec*, a GM-CSF-expressing oncolytic HSV-1 virus) administered by seven intralesional injections [4]. The patient had no known prior autoimmune disorders and had no neurologic manifestations prior to the CPI treatment.

Four months after the first dose of pembrolizumab, the patient developed several vitiligo lesions, followed by abnormal sensation with tingling and numbness of fingers and hands suggestive of bilateral carpal tunnel syndrome 1 month later. Symptomatic treatment was proposed, but neurological manifestation worsened progressively. At this time, the patient was considered in complete remission and denied having any sicca syndrome, leading to the discontinuation of pembrolizumab after having received eleven administrations.

Between eight and 10 months after the first dose of pembrolizumab, she developed painful tingling sensations in the hands and feet with pseudoathetoid (waver) movements in the arms and hands and a progressive unsteady gait. She was admitted to the hospital for worsening neurologic symptoms and was first seen by the neurologist.

On examination, she had a loss of sensation of the right face, generalized absence of deep reflexes, and loss of vibration and positional senses in the index and big toes. Nerve conduction studies revealed the absence of sensory nerve action potentials (SNAPs) in the upper and lower limbs and reduced compound muscle action potentials for the median and ulnar nerves but not for the peroneal and tibial nerves. The brain MRI revealed enhancement of the right trigeminal Gasser's ganglia and its mandibular branch (Fig. 1a and b). The cerebrospinal fluid (CSF) analysis showed a high level of protein (1317 mg/l, normal: < 460) and pleocytosis (92 leuko $cytes/\mu l$, normal: < 5), with negative cultures, suggestive of aseptic meningitis as CSF PCR testing was negative for herpes-simplex types 1 and 2, varicella-zoster, cytomegalovirus, Epstein-Barr virus, HHV-6 and polyoma JC-virus. Extensive work-up excluded infection with HIV, Borrelia burgdorferi, syphilis and hepatitis viruses. A diagnosis of sensory neuronopathy (SNN) was considered probable based on the pattern of her neuropathy with a Camdessanche's score of 11 (normal: < 6.5) [5].

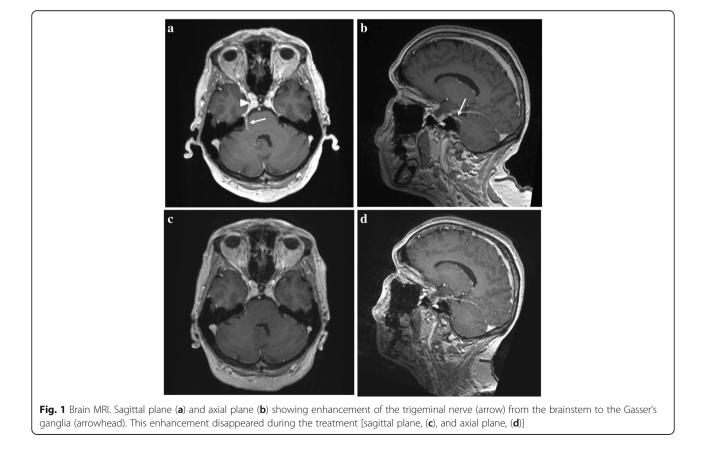

The patient was at this time restricted to a wheelchair, unable to stand and walk, and the overall neuropathy limitations scale (ONLS) was 9 out of 12 (disability in both arms preventing all function, requires wheelchair to travel 10 m, but able to stand up and walk 1 m) [6]. The patient received intravenous pulses of methylprednisolone (1 g/d) for 5 days and improved progressively over 2 weeks, with an ONLS score passing from 9 to 5 (moderate disability in the upper limbs; walks with unilateral aid for 10 m). She was discharged to a rehabilitation center.

One month later, the patient was readmitted to the hospital for severe ataxic relapse, with an ONLS score of 11, and was restricted to her bed. Investigations were completed by an ¹⁸FDG-PET-CT that found no signs of melanoma recurrence. Blood testing revealed an important inflammatory syndrome with CRP levels at 18 mg/l (normal: < 10; erythrocyte sedimentation rate > 110 mm/h(normal: < 20); hemolytic anemia hemoglobin at 98 g/l (normal: 117 to 157), with haptoglobin at 0.1 g/l (normal: 0.3 to 2.0), LDH at 286 U/l (normal: 135 to 214), total bilirubin at 67 µmol/l (normal: 0 to 21), lymphopenia at 0.8 G/l, an elevation of the total IgG levels to 29.9 g/l, (normal: 7.00 to 14.50) and presence of autoantibodies such as antinuclear antibodies (ANAs): anti-SSA (52 kd at 48 CU, normal level: < 20, and 60 kd at 108 CU, normal level: < 20). A panel of 45 antibodies involved in neurologic paraneoplastic syndromes was negative, including antineuronal (anti-HU and anti-Yo) and antiganglioside antibodies (such as GQ1b). The following analyses were negative or normal: antineutrophil cytoplasmic antibodies (ANCAs): c-ANCA proteinase (PR3), p-ANCA myeloperoxidase (MPO) and atypical ANCA (x or a-ANCA); rheumatoid factor; blood complement C3/C4; creatine kinase; urine spot with proteinuria and creatininuria; creatinemia and serum electrolytes. Of note, ANAs were negative in the serum sample that had been collected prior to the initiation of pembrolizumab. A biopsy of the accessory salivary glands (ASGB) showed abnormal interstitial sclerosis with a focus of >50 lymphocytes/4 mm² (Chisholm and Mason's score of 3 out of 4) (Fig. 2). The findings above led to a diagnosis of an induced Sjögren's syndrome (6 points according to the 2016 ACR/EULAR classification criteria for Sjögren's syndrome) [7] associated with peripheral nervous system impairment.

After this relapse, an empirical "upfront" treatment with pulses of intravenous methylprednisolone at 1 g/d and immunoglobulins at 0.4 g/kg (both for 5 days) were introduced in combination with acyclovir (which was stopped after negative HSV PCR results in the CSF). In the absence of clinical improvement, a second-line treatment was initiated with cyclophosphamide at 15 mg/kg (one dose) in association with oral prednisone at 60 mg/ d. Once the neuro-Sjögren diagnosis was established, cyclophosphamide was replaced with rituximab administered at 375 mg/m² per dose once a month (for 4 administrations at weeks 0, 2, 6 and 10). The decision to change the therapy was made based on the similar

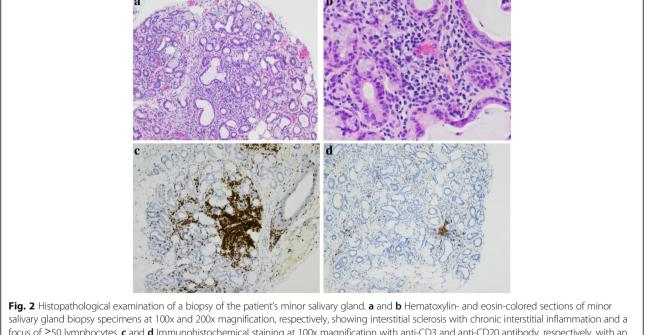

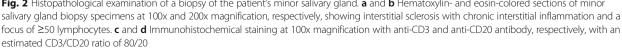

efficacy of rituximab and cyclophosphamide for the treatment of the neurologic manifestations of Sjögren's syndrome and to minimize the risk of T cell suppression and melanoma recurrence.

The clinical improvement was then rapid, with a progressive amelioration of the ONLS score from 11 to 5. The biological parameters improved in parallel, such as normalization of the levels of hemoglobin, total bilirubin, IgG and erythrocyte sedimentation rate (Fig. 3). The brain MRI showed a marked regression of the enhancement of the trigeminal nerve (Fig. 1c and d).

After six monthly rituximab infusions, we observed the total disappearance of B-cells in a second salivary gland biopsy and normalization of the biological markers, but the patient had persistent neurological deficits, with the absence of deep reflexes, loss of sensation in the distal part of the extremities, and imbalance when walking with bilateral aid for 10 m.

Discussion and conclusions

Our patient developed subacute neurologic manifestations characterized by painful sensory sensations, pseudoathetoid movements in the arms and hands and a progressive unsteady gait. Deep reflexes and SNAPs were absent, fulfilling the diagnostic criteria of a sensory neuronopathy [5]. SNNs are known for their frequent association with dysimmune disorders including paraneoplastic mechanisms [8]. In our case, the patient was considered in complete remission of her melanoma when sensory manifestations appeared, and repeated work-ups did not suggest a paraneoplastic cause. Among the other dysimmune SNNs, the most frequent association is with Sjögren's syndrome, accounting for 15–20% of cases in the literature [9]. In our patient, the onset of the neurologic symptoms began 12–14 weeks after CPI initiation, which was slightly delayed compared to the typical neurologic irAEs described in other studies [2], and she presented continued worsening despite the discontinuation of CPIs. This time presentation and outcome are similar to what is observed in complicated neuro-Sjögren's syndrome and typically require second-line treatment with cyclophosphamide or rituximab. Patients with inflammatory SNN may benefit from immunomodulatory or immunosuppressive treatment if they are administered in a timely manner, and it has been demonstrated that improvement in the disease is possible if patients are treated within 2 months, hence the need for prompt referral to an expert center [10].

Nerve conduction studies, particularly reduced SNAP amplitude, are valuable markers for the diagnosis of SNN [8]. The reduced amplitude of these potentials reflects the sensory neuronal degeneration and is an early parameter for detecting the consequence of the inflammatory changes occurring in the dorsal root ganglia (Gasser's ganglia is the specific structure dedicated for the face).

In our case, despite a total normalization of the induced inflammation including biological and radiological parameters, the neurological recovery remains partial. One possible explanation is that the delayed treatment of the induced ongoing dysimmune reaction caused irreversible neuronal loss.

Some inflammatory aspects of Sjögren's syndrome are well characterized, such as the lymphoplasmacytic cell infiltration of the salivary glands [11]. A predominant lymphocytic T-cell infiltration (approximately 80%) was found in our patient, in opposition to the dysimmune

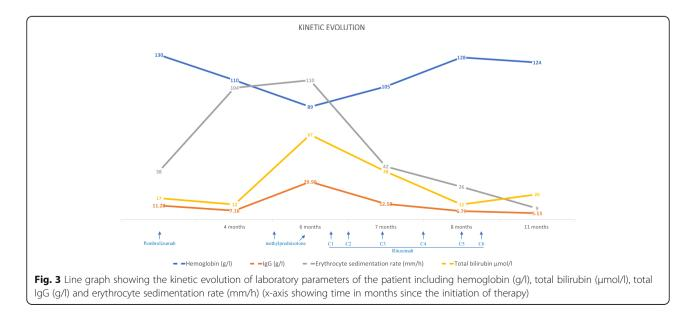

mechanisms implicated in the Sjögren's-associated SNN that have not been fully elicited. However, some immuno-pathological features underlying several forms of neuropathy have been reported by describing the destruction of sensory ganglion cells by lymphocytic infiltration [8]. In our case, except for the ASGB, we do not have other biopsies and in particular no available neuromuscular tissues to assess this point. Other hypotheses have also been mentioned, in particular that the presence of certain "unidentified" antigens primarily responsible for Sjögren's syndrome could be universally "shared" among the target neural tissues.

Rash, pruritus and vitiligo are the most common skin toxicities reported in CPI treatment, and they occurred early in our patient. The occurrence of vitiligo in melanoma patients receiving immunotherapy is associated with an improved and durable anti-tumor response and better survival [12]. Indeed, the patient has remained in complete remission despite the early discontinuation of immunotherapy. Hematologic irAEs induced by CPIs are relatively uncommon, but cases of autoimmune hemolytic anemia, thrombotic thrombocytopenic purpura and autoimmune thrombocytopenia have been reported [13–15]. In the case of our patient, the origin of the hemolytic anemia could be secondary to the Sjögren's syndrome, although a direct attribution to pembrolizumab cannot be excluded.

The frequency of CTD fully induced by CPI treatment remains unknown. In contrast, a few reports have estimated the incidence of CTD associated with CPI treatment to be approximately 0.7% (3 out of 447 patients) [16]. However, all three reported patients had pre-existing positive ANAs in serum samples collected prior to CPI initiation, with two patients exhibiting pre-existing anti-SSA (despite the absence of any clinical symptoms for a sicca syndrome or lupus), which was not the case in the serum of our patient, who was free from any type of autoantibodies (absence of ANA, SSA 52 and 60 kd) before CPI initiation. Therefore, we concluded that it was not a decompensation of a pre-existing Sjögren's syndrome but presumably Sjögren's syndrome induced by pembrolizumab. To the best of our knowledge, this is the first reported patient who developed Sjögren's syndrome induced by pembrolizumab treatment without demonstrated pre-existing autoimmunity and complicated by severe neurological manifestations with a disabling sensory neuronopathy. A possible synergetic implication of the concomitant T-VEC injections in the irAEs cannot be formally excluded since this oncolytic herpes virus encoding for GM-CSF may attract dendritic cells to the injection site, which can process the tumor antigens, leading to cytotoxic T cell antigen presentation that may stimulate an immune response. Indeed, it was reported that 1% to 10% of TVEC-injected patients developed anemia and immune-mediated events (such as vasculitis, pneumonia, worsening psoriasis, glomerulonephritis and vitiligo) [17].

This case study raises the question of the indications for autoimmunity baseline screening in asymptomatic patients prior to the initiation of CPIs, including a careful medical history assessment and a baseline autoimmunity laboratory evaluation, to individually assess the autoimmunity risk. Patients with pre-existing disease or asymptomatic autoimmune disorder are at risk of worsening or developing the disease under CPI and should therefore be closely monitored.

A retrospective study published by Menzies et al. sought to explore the safety and efficacy of anti-PD-1 treatment in melanoma patients with pre-existing autoimmune disorders (AIDs) and a history of irAEs during ipilimumab treatment. Of the 119 patients included, 52 had a pre-existing autoimmune disorder, and 20 (38%) had a flare of the autoimmune disorder requiring immunosuppression [18]. In case of suspected induced AIDs, the assessment of the kinetics of respective autoantibody titers can be helpful for the diagnosis and may aid in the early recognition and management of treatment-related adverse events [19].

In conclusion, we have demonstrated here that a severe disabling neuropathy could be associated with neuro-Sjögren's syndrome induced by pembrolizumab, underlining the fact that a particular type of CTD can be de novo induced in patients with no prior clinical or laboratory evidence of autoimmune disorders. Clinicians are challenged to rapidly identify these complications and promptly initiate immunosuppression or immunomodulatory treatment, which is essential to optimize clinical outcome if administered in a timely manner. To date, however, the optimal duration of immunosuppressive treatment and the risks of late serious toxicities remain unknown.

Abbreviations

AIT: Autoimmune toxicity; ASGB: Accessory salivary glands biopsy; CPIs: Checkpoint inhibitors; CSF: Cerebrospinal fluid; CTD: Connective tissue disease; ESR: Erythrocyte sedimentation rate; irAEs: Immune-related adverse events; PD-1: Programmed death 1 receptor; PD-L1: Programmed deathligand 1; SNAPs: Sensory nerve action potentials; SNN: Sensory neuronopathy

Acknowledgments

The authors would like to thank Professor Francois Spertini from the Department of Immunology and Allergy, CHUV; Professor Stefano La Rosa and Dr. Nicola Dattner from the Department of Pathology, CHUV; Dr. Alexandre Ponti from the Department of Radiology, CHUV; and Dr. Andreas Hottinger from the department of Neurology and Medical Oncology, CHUV.

Funding

Not applicable.

Availability of data and materials

The datasets used and/or analyzed during the current study are available from the corresponding author on reasonable request.

Authors' contributions

JG wrote the manuscript and prepared the figures and tables. MO conceive the manuscript, wrote the manuscript and prepared the figures and tables.

All authors wrote, commented on and corrected the manuscript. All authors read and approved the final manuscript.

Ethics approval and consent to participate Not applicable.

Consent for publication

Yes

Competing interests

The authors declare that they have no competing interests.

Publisher's Note

Springer Nature remains neutral with regard to jurisdictional claims in published maps and institutional affiliations.

Author details

¹Department of Medicine, Division of Immunology and Allergy, Lausanne University Hospital CHUV, Rue du Bugnon 46, CH-1011 Lausanne, Switzerland. ²Department of Medical Oncology, Lausanne University Hospital CHUV, Rue du Bugnon 46, CH-1011 Lausanne, Switzerland. ³Ludwig Institute for Cancer Research, Chemin des Boveresses 155, CH-1066 Epalinges, Switzerland. ⁴Vaccination and Immunotherapy Center, Lausanne University Hospital CHUV, Rue du Bugnon 17, CH-1011 Lausanne, Switzerland. ⁵Department of Neurology, Lausanne University Hospital CHUV, Rue du Bugnon 46, CH-1011 Lausanne, Switzerland. ⁶Medical School Pitié-Salpêtrière, Sorbonne University, 91 Boulevard de l'Hôpital, F-75013 Paris, France.

Received: 13 July 2018 Accepted: 11 October 2018 Published online: 22 October 2018

References

- Postow MA, Sidlow R, Hellmann MD. Immune-related adverse events associated with immune checkpoint blockade. N Engl J Med. 2018;378(2): 158–68.
- Kao JC, Liao B, Markovic SN, Klein CJ, Naddaf E, Staff NP, Liewluck T, Hammack JE, Sandroni P, Finnes H, et al. Neurological complications associated with anti-programmed death 1 (PD-1) antibodies. JAMA Neurol. 2017;74(10):1216–22.
- Robert C, Schachter J, Long GV, Arance A, Grob JJ, Mortier L, Daud A, Carlino MS, McNeil C, Lotem M, et al. Pembrolizumab versus lpilimumab in Advanced Melanoma. N Engl J Med. 2015;372(26):2521–32.
- Andtbacka R.H. et al., Talimogene Laherparepvec Improves Durable Response Rate in Patients With Advanced Melanoma. J Clin Oncol. 2015 Sep 1;33(25): 2780–8. https://doi.org/10.1200/JCO.2014.58.3377. Epub 2015 May 26.
- Camdessanche JP, Jousserand G, Ferraud K, Vial C, Petiot P, Honnorat J, Antoine JC. The pattern and diagnostic criteria of sensory neuronopathy: a case-control study. Brain. 2009;132(Pt 7):1723–33.
- Graham RC, Hughes RA. A modified peripheral neuropathy scale: the overall neuropathy limitations scale. J Neurol Neurosurg Psychiatry. 2006;77(8):973–6.
- Shiboski CH, Shiboski SC, Seror R, Criswell LA, Labetoulle M, Lietman TM, Rasmussen A, Scofield H, Vitali C, Bowman SJ, et al. 2016 American College of Rheumatology/European league against rheumatism classification criteria for primary Sjogren's syndrome: a consensus and data-driven methodology involving three international patient cohorts. Arthritis Rheumatol. 2017;69(1):35–45.
- Camdessanche JP, Jousserand G, Franques J, Pouget J, Delmont E, Creange A, Kuntzer T, Maisonobe T, Abba K, Antoine JC, et al. A clinical patternbased etiological diagnostic strategy for sensory neuronopathies: a French collaborative study. J Peripher Nerv Syst. 2012;17(3):331–40.
- Kuntzer T, Antoine JC, Steck AJ. Clinical features and pathophysiological basis of sensory neuronopathies (ganglionopathies). Muscle Nerve. 2004; 30(3):255–68.
- Antoine JC, Robert-Varvat F, Maisonobe T, Creange A, Franques J, Mathis S, Delmont E, Kuntzer T, Lefaucheur JP, Pouget J, et al. Identifying a therapeutic window in acute and subacute inflammatory sensory neuronopathies. J Neurol Sci. 2016;361:187–91.
- Mori K, Iijima M, Koike H, Hattori N, Tanaka F, Watanabe H, Katsuno M, Fujita A, Aiba I, Ogata A, et al. The wide spectrum of clinical manifestations in Sjogren's syndrome-associated neuropathy. Brain. 2005;128(Pt 11):2518–34.

- Teulings HE, Limpens J, Jansen SN, Zwinderman AH, Reitsma JB, Spuls PI, Luiten RM. Vitiligo-like depigmentation in patients with stage III-IV melanoma receiving immunotherapy and its association with survival: a systematic review and meta-analysis. J Clin Oncol. 2015;33(7):773–81.
- Kong BY, Micklethwaite KP, Swaminathan S, Kefford RF, Carlino MS. Autoimmune hemolytic anemia induced by anti-PD-1 therapy in metastatic melanoma. Melanoma Res. 2016;26(2):202–4.
- King J, de la Cruz J, Lutzky J. Ipilimumab-induced thrombotic thrombocytopenic purpura (TTP). J Immunother Cancer. 2017;5:19.
- Shiuan E, Beckermann KE, Ozgun A, Kelly C, McKean M, McQuade J, Thompson MA, Puzanov I, Greer JP, Rapisuwon S, et al. Thrombocytopenia in patients with melanoma receiving immune checkpoint inhibitor therapy. J Immunother Cancer. 2017;5:8.
- Le Burel S, Champiat S, Routier E, Aspeslagh S, Albiges L, Szwebel TA, Michot JM, Chretien P, Mariette X, Voisin AL, et al. Onset of connective tissue disease following anti-PD1/PD-L1 cancer immunotherapy. Ann Rheum Dis. 2018;77(3):468–70.
- Harrington KJ, Michielin O, Malvehy J, Pezzani Gruter I, Grove L, Frauchiger AL, Dummer R. A practical guide to the handling and administration of talimogene laherparepvec in Europe. Onco Targets Ther. 2017;10:3867–80.
- Menzies AM, Johnson DB, Ramanujam S, Atkinson VG, Wong ANM, Park JJ, McQuade JL, Shoushtari AN, Tsai KK, Eroglu Z, et al. Anti-PD-1 therapy in patients with advanced melanoma and preexisting autoimmune disorders or major toxicity with ipilimumab. Ann Oncol. 2017;28(2):368–76.
- Puzanov I, Diab A, Abdallah K, Bingham CO 3rd, Brogdon C, Dadu R, Hamad L, Kim S, Lacouture ME, LeBoeuf NR, et al. Managing toxicities associated with immune checkpoint inhibitors: consensus recommendations from the Society for Immunotherapy of Cancer (SITC) toxicity management working group. J Immunother Cancer. 2017;5(1):95.

Ready to submit your research? Choose BMC and benefit from:

- fast, convenient online submission
- · thorough peer review by experienced researchers in your field
- rapid publication on acceptance
- support for research data, including large and complex data types
- gold Open Access which fosters wider collaboration and increased citations
- maximum visibility for your research: over 100M website views per year

At BMC, research is always in progress.

Learn more biomedcentral.com/submissions

