Original Article - Robotics/Laparoscopy

Investig Clin Urol 2017;58:235-240. https://doi.org/10.4111/icu.2017.58.4.235 pISSN 2466-0493 • eISSN 2466-054X



Patient and nonradiographic tumor characteristics predicting lipid-poor angiomyolipoma in small renal masses: Introducing the BEARS index

Tyler M. Bauman¹, Aaron M. Potretzke², Alec J. Wright¹, Joel M. Vetter¹, Theodora A. Potretzke³, R. Sherburne Figenshau¹

¹Division of Urologic Surgery, Washington University School of Medicine, St. Louis, MO, Departments of²Urology and ³Radiology, Mayo Clinic, Rochester, MN, USA

Purpose: To create a simple model using clinical variables for predicting lipid-poor angiomyolipoma (AML) in patients with small renal masses presumed to be renal cell carcinoma (RCC) from preoperative imaging.

Materials and Methods: A series of patients undergoing partial nephrectomy (PN) for renal masses ≤ 4 cm was identified using a prospectively maintained database. Patients were excluded if standard preoperative imaging was not consistent with RCC. Chi square and Mann-Whitney U analyses were used to evaluate differences in characteristics between patients with AML and other types of pathology. A logistic regression model was constructed for multivariable analysis of predictors of lipid-poor AML.

Results: A total of 730 patients were identified that underwent PN for renal masses ≤ 4 cm between 2007–2015, including 35 with lipid-poor AML and 620 with RCC. In multivariable analysis, the following features predicted AML: female sex (odds ratio, 6.89; 95% confidence interval, 2.35–20.92; p<0.001), age <56 years (2.84; 1.21–6.66; p=0.02), and tumor size <2 cm (5.87; 2.70–12.77; p<0.001). Sex, age, and tumor size were used to construct the BEnign Angiomyolipoma Renal Susceptibility (BEARS) index with the following point values for each particular risk factor: female sex (2 points), age <56 years (1 point), and tumor size <2 cm (2 points). Within the study population, the BEARS index distinguished AML from malignant lesions with an area under the curve of 0.84. **Conclusions:** Young female patients with small tumors are at risk for having lipid-poor AML despite preoperative imaging consistent with RCC. Identification of these patients may reduce the incidence of unnecessary PN for benign renal lesions.

Keywords: Angiomyolipoma; Decision support techniques; Nephrectomy; Renal cell carcinoma

This is an Open Access article distributed under the terms of the Creative Commons Attribution Non-Commercial License (http://creativecommons.org/licenses/by-nc/4.0) which permits unrestricted non-commercial use, distribution, and reproduction in any medium, provided the original work is properly cited.

INTRODUCTION

Renal cell carcinoma (RCC) represents 4% of all new diagnosed malignancies, with over 62,000 new cases expected in 2016 [1]. Many of these newly diagnosed malignancies include incidental, small, and localized lesions, attributable to the widespread use of abdominal imaging modalities [2]. Surgical management with partial nephrectomy (PN) is the standard approach for most small renal lesions concerning for RCC, with very favorable outcomes [3,4]. Imaging modalities are highly useful for stratifying patients at risk for renal malignancy; however, upwards of 30% of excised

Corresponding Author: R. Sherburne Figenshau

Division of Urologic Surgery, Department of Surgery, Washington University School of Medicine, 4960 Children's Place, Campus Box 8242, St. Louis, MO 63110, USA TEL: +1-314-454-2235, FAX: +1-314-367-5016, E-mail: figenshaur@wudosis.wustl.edu

www.icurology.org

Received: 9 January, 2017 · Accepted: 15 February, 2017

Bauman et al

ICUROLOGY

lesions ultimately show benign pathology [5]. While there are certainly indications for excision of benign tumors, these lesions are often unnecessarily surgically excised due to ambiguity of diagnosis and risk of malignancy. Distinguishing oncocytoma or lipid-poor angiomyolipoma (AML) from RCC is difficult [6-8], and it is clear that better preoperative risk models are needed to prevent unnecessary surgeries for benign lesions.

AMLs are benign kidney lesions that are normally distinguished from RCC on imaging due to fat content. RCC rarely contains macroscopic adiposity, while close to 5% of AMLs do not exhibit macroscopic fat upon standard imaging and are classified as "lipid-poor AML" [7,8]. Previous studies have used imaging characteristics to help with distinguishing lipid-poor AML from RCC [9-16]. Despite this progress, detection of lipid-poor AML remains difficult, and directly conflicting results exist in the literature for some imaging findings [15.16]. While there is a noted association of AML with age and sex [17], there are few models that accurately predict lipid-poor AML using preoperative patient characteristics. Therefore, the objective of this study was to use clinical variables to create a simple model for predicting lipid-poor AML in patients with small renal masses presumed to be RCC from preoperative imaging.

MATERIALS AND METHODS

1. Patient cohort

The Washington University Institutional Review Board approved the prospective collection of patient data used in this study (approval number: 201304085). Using a consented, de-identified, prospectively maintained database, all patients undergoing PN between 2007 and 2015 were retrospectively identified. Only patients with preoperative imaging suspicious for malignancy were included, and this was defined as solid enhancing masses or complicated renal cysts classified as Bosniak category III or IV [18] Patient were excluded if given a previous diagnosis of von Hippel-Landau syndrome, tuberous sclerosis, or Birt-Hogg-Dubé syndrome, or if more than one renal mass was resected or preoperative imaging was suspicious for benign lesions. The final cohort of patients underwent a single PN for a single renal lesion with curative intent for presumed RCC.

2. Surgical technique

Surgical approach was impacted by the following factors: patient habitus, tumor location, history of abdominal surgery, and surgeon and patient preference. A transperitoneal approach was used for laparoscopic operations with clamping of the renal vessels [19]. Open PN was used for larger endophytic tumors and was based on surgeon preference. Robotic-assisted PN (RAPN) operations were performed with a retroperitoneal or transperitoneal approach [20]. Off-clamp technique was chosen based on tumor location, patient characteristics, and surgeon preference [21].

3. Data collection

Staff data managers and physicians prospectively collected patient demographics, perioperative outcomes, and tumor characteristics. AML was considered "lipidpoor" and was included in this study if adiposity was not observed on preoperative imaging and if the lesion was considered suspicious for malignancy. Preoperative computed tomography (CT) or magnetic resonance imaging (MRI) was interpreted by fellowship-trained genitourinary radiologists before the time of surgery, and genitourinary pathologists were responsible for making the final diagnosis.

4. Statistical analysis

Chi-square analysis, Fisher exact test, or Mann-Whitney U-test were used to evaluate the association of preoperative variables with lipid-poor AML. Logistic regression was used for multivariable modeling of predictors of lipid-poor AML using the following variables: sex, age at surgery, preoperative hemoglobin, history of hypertension, and tumor size. Point values for the final model were created by normalization of odds ratios to the lowest value from multivariate analysis, where the lowest odds ratio was assigned a point value of one. All analysis was performed using R v3.1.3 (R Foundation for Statistical Computing, Vienna, Austria), and a 2-tailed p-value <0.05 was considered significant in all analyses.

RESULTS

A total of 730 patients underwent PN at our institution between 2007–2015 for renal masses ≤ 4 cm, including 110 patients (15.1%) with benign pathology upon final diagnosis (Table 1). Of these 110 patients, 35 patients (31.8%) were diagnosed with AML All cases of AML were retrospectively confirmed to be lipid-poor AML by evaluation of surgical pathology reports.

Differences in patient characteristics between patients with RCC (n=620) and lipid-poor AML (n=35) were then investigated (Supplementary Table 1). Compared to patients with RCC, patients with AML were significantly younger (p=0.01), more likely to be female (p<0.001), had smaller

ICUROLOGY

Table 1. Demographics of patients undergoing partial nephrectomy
for ≤4-cm lesions presumed to be RCC from preoperative imaging

for ≤4-cm lesions presumed to be RCC from prec Characteristic	Value
	value
Type of partial nephrectomy	26 (2.6)
Open	26 (3.6)
Laparoscopic	84 (11.5)
RAPN	615 (84.2)
Laparoscopic converted to open	1 (0.1)
RAPN converted to open	4 (0.5)
History of diabetes	
No	515 (78.7)
Yes	139 (21.3)
Missing data	76
History of hypertension	
No	254 (38.8)
Yes	400 (61.2)
Missing data	76
Tumor laterality	
Left	344 (47.1)
Right	386 (52.9)
Perioperative complications	
No complications	589 (88.8)
Complications	74 (11.2)
Missing data	67
Perioperative blood transfusion	
No transfusion	635 (95.5)
Perioperative transfusion	30 (4.5)
Missing data	65
Charlson comorbidity index	
0	342 (52.2)
1	135 (20.6)
2	93 (14.2)
≥3	84 (12.8)
Missing	76
Tumor histology	
Benign	110 (15.1)
Angiomyolipoma	35 (31.8)
Oncocytoma	55 (50.0)
Complex cyst	6 (5.5)
Other	14 (12.7)
Malignant	620 (84.9)
Age at surgery (y) (n=730)	57.5±12.1
Body mass index (kg/m ²) (n=698)	30.6±6.9
Nephrometry score (n=544)	7.2±1.8
Radiographic tumor size (cm) (n=730)	2.5±0.8
Preoperative hemoglobin (g/dL) (n=611)	13.9 (1.5)
Preoperative creatinine (mg/dL) (n=658)	0.93 (0.34)

Values are presented as number (%) or mean±standard deviation. RCC, renal cell carcinoma; RAPN, robotic-assisted partial nephrectomy. tumors (p<0.001) and lower nephrometry (p=0.003) scores, were less likely to have hypertension (p=0.02), and had lower preoperative creatinine (p<0.001) and hemoglobin (p=0.04). Within individual components of the nephrometry score, tumors in lipid-poor AML patients were located further from the collecting system (low N) (p=0.02) and were more likely to be highly exophytic (low E) (p=0.001). There was no significant difference in body mass index, comorbidity status, tumor laterality, anterior/posterior tumor location, tumor location relative to polar lines, or presence of diabetes mellitus between patients with RCC and lipid-poor AML.

A multivariable model was constructed to compare features and demographics of \leq 4-cm masses in AML and RCC patients (Table 2). The following features independently predicted AML: female sex (odds ratio, 6.89; 95% confidence interval, 2.35–20.92; p<0.001), age <56 years (2.84; 1.21–6.66; p=0.02), and tumor size <2 cm (5.87; 2.70–12.77; p<0.001).

We hypothesized that these features could be used to create a simple model to distinguish lipid-poor AML from RCC in patients with \leq 4-cm renal masses (Table 3). Sex, age, and tumor size were used to construct the BEnign Angiomyolipoma Renal Susceptibility (BEARS) index, where the following point values were assigned for each particular risk factor: female sex (2 points), age <56 (1 point), and tumor size <2 cm (2 points). Within the study population, the BEARS index distinguished AML from RCC lesions with an area under the curve of 0.84 (p<0.0001) (Fig. 1). Probability estimates for predicting lipid-poor AML were generated based of BEARS index values (Supplementary Table 2).

DISCUSSION

The ability to distinguish benign from malignant renal lesions preoperatively is important for preventing unnecessary surgeries, undue morbidity, and excessive medical costs. However, benign lesions such as oncocytoma and lipid-poor AML cannot be reliably distinguished from RCC with standard imaging modalities [6-8]. Previous studies have investigated whether preoperative characteristics can predict benign histology after PN [22,23]. Both Jeon et al. [23] and Fujita et al. [22] reported that female sex and age at surgery were independently predictive of benign lesions. Further, Jeon et al. [23] found that earlier year of surgery was associated with benignity, while Fujita et al. [22] observed a relationship of exophyticity with benign lesions. Interestingly, AML was highly represented in the cohorts from Jeon et al. [23] (43.2% AML) and Fujita et al. [22] (41.6% AML), which led us to hypothesize that the high AML representation was driving the predictive factors observed

Bauman et al

ICUROLOGY

Table 2. Multivariable analysis of preoperative predictors of angiomyolipoma vs. malignant histology in renal masses <4 cm

Characteristic	Odds ratio (95% CI)	p-value
Sex		
Male	Reference	-
Female	6.89 (2.35–20.92)	<0.001
Age at surgery (y)		
≥56	Reference	-
<56	2.84 (1.21–6.66)	0.02
Radiographic tumor size (cm)		
≥2	Reference	
<2	5.87 (2.70–12.77)	<0.001
History of hypertension		
No	Reference	
Yes	0.60 (0.27–1.36)	0.22
Preoperative hemoglobin (g/dL)	0.96 (0.71-1.30)	0.81

Cl, confidence interval.

Table 3. The BEARS index for prediction of angiomyolipoma in renal masses $\leq 4 \text{ cm}$

Characteristic	Points
Sex	
Male	0
Female	2
Age at surgery (y)	
≥56	0
<56	1
Radiographic tumor size (cm)	
≥2	0
<2	2

BEARS, BEnign Angiomyolipoma Renal Susceptibility.

in these studies. This was further corroborated by our institutional experience, where sex and age did not predict benignity in a cohort of patients with higher oncocytoma representation (51.2%) and a lower proportion of AML (28.6%).

There is a known association of AML with middleaged females [17], and in this study, both age and sex were strong predictors of lipid-poor AML in multivariate analysis, suggesting that these variables also apply to lipid-poor AML in addition to lipid-rich AML. Interestingly, we limited our cohort to patients with tumors ≤ 4 cm given the small size of most lipid-poor AMLs and difficulty in management of small renal masses [24]. Despite limiting our cohort to tumors ≤ 4 cm, tumor size was the second strongest predictor of AML in our patients, with an odds ratio of 5.87. By combining these variables to create the BEARS index, we were able to accurately distinguish lipid-poor AML from RCC with an AUC of 0.84. From these data, we conclude that younger female patients with renal tumors ≤ 2 cm are at high risk of having AML instead of RCC, and alternative

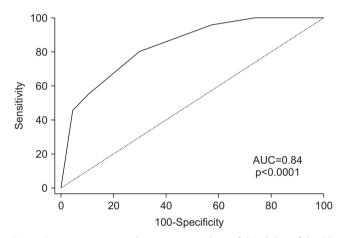

Fig. 1. Receiver operating characteristic analysis of the ability of the BEnign Angiomyolipoma Renal Susceptibility (BEARS) index to differentiate lipid-poor angiomyolipoma and renal cell carcinoma in renal masses \leq 4 cm. The BEARS index was calculated for each patient using sex, tumor size, and age at surgery. The index significantly predicted lipid-poor angiomyolipoma histology after partial nephrectomy (area under the curve [AUC]=0.84; p<0.0001).

management decisions, including possible biopsy, should be considered before extirpative therapy in these patients.

Previously, multiple studies have used imaging features in attempt to distinguish lipid-poor AML from RCC and other lesions [9-16]. Authors have found myriad predictive factors of lipid-poor AML, including high attenuation on unenhanced CT [14,25,26], a low T2-weighted signal intensity on MRI [11,12], and homogenous tumor enhancement on contrast CT [13,14], among other factors. However, it has been historically challenging to reliably distinguish lipidpoor AML from RCC based upon radiographic data alone [6-8]. There is difficulty in replicating results from previous studies, as conflicting results exist in the literature for some

ICUROLOGY

imaging results [15,16]. Further, most patients receive either MRI or CT imaging, but not both modalities; therefore, imaging studies where only one modality is used limits applicability to all patients. Herein, we introduce the BEARS index, a simple model to predict the likelihood of AML in patients with small renal masses ≤ 4 cm. This model was highly accurate in classifying patients with masses ≤ 4 cm as lipid-poor AML, and the included components are readily available at most institutions, substantially increasing the potential clinical applicability. Through risk stratification and preoperative counseling, simple models such as the BEARS index may significantly reduce the number of patients undergoing unnecessary PN for benign lesions.

Limitations of the current study are inherently attributable to the retrospective design. There was variability in imaging protocols used for renal mass characterization. The number of patients with lipid-poor AML is a limitation, though few studies exist with larger cohorts. The BEARS index was created from and validated in the same cohort of patients; while the index was accurate in classifying AML in this set of patients, the instrument still needs to be validated externally.

CONCLUSIONS

Young female patients with small tumors are at risk for having lipid-poor AML despite preoperative imaging consistent with RCC. Identification of these patients may reduce the incidence of unnecessary PN for benign renal lesions.

CONFLICTS OF INTEREST

The authors have nothing to disclose.

SUPPLEMENTARY MATERIALS

Scan this QR code to see the supplementary Tables, or visit http://icurology.org/src/sm/icu-58-235-s001.pdf.



REFERENCES

1. Siegel RL, Miller KD, Jemal A. Cancer statistics, 2016. CA Cancer J Clin 2016;66:7-30.

- Chow WH, Devesa SS, Warren JL, Fraumeni JF Jr. Rising incidence of renal cell cancer in the United States. JAMA 1999;281: 1628-31.
- 3. Kim SP, Thompson RH, Boorjian SA, Weight CJ, Han LC, Murad MH, et al. Comparative effectiveness for survival and renal function of partial and radical nephrectomy for localized renal tumors: a systematic review and meta-analysis. J Urol 2012;188:51-7.
- Campbell SC, Novick AC, Belldegrun A, Blute ML, Chow GK, Derweesh IH, et al. Guideline for management of the clinical T1 renal mass. J Urol 2009;182:1271-9.
- Marszalek M, Ponholzer A, Brössner C, Wachter J, Maier U, Madersbacher S. Elective open nephron-sparing surgery for renal masses: single-center experience with 129 consecutive patients. Urology 2004;64:38-42.
- 6. Prasad SR, Surabhi VR, Menias CO, Raut AA, Chintapalli KN. Benign renal neoplasms in adults: cross-sectional imaging findings. AJR Am J Roentgenol 2008;190:158-64.
- Fujii Y, Komai Y, Saito K, Iimura Y, Yonese J, Kawakami S, et al. Incidence of benign pathologic lesions at partial nephrectomy for presumed RCC renal masses: Japanese dual-center experience with 176 consecutive patients. Urology 2008;72:598-602.
- Hafron J, Fogarty JD, Hoenig DM, Li M, Berkenblit R, Ghavamian R. Imaging characteristics of minimal fat renal angiomyolipoma with histologic correlations. Urology 2005;66:1155-9.
- Davenport MS, Neville AM, Ellis JH, Cohan RH, Chaudhry HS, Leder RA. Diagnosis of renal angiomyolipoma with hounsfield unit thresholds: effect of size of region of interest and nephrographic phase imaging. Radiology 2011;260:158-65.
- Kim JY, Kim JK, Kim N, Cho KS. CT histogram analysis: differentiation of angiomyolipoma without visible fat from renal cell carcinoma at CT imaging. Radiology 2008;246:472-9.
- Sasiwimonphan K, Takahashi N, Leibovich BC, Carter RE, Atwell TD, Kawashima A. Small (<4 cm) renal mass: differentiation of angiomyolipoma without visible fat from renal cell carcinoma utilizing MR imaging. Radiology 2012;263:160-8.
- Jhaveri KS, Elmi A, Hosseini-Nik H, Hedgire S, Evans A, Jewett M, et al. Predictive value of chemical-shift MRI in distinguishing clear cell renal cell carcinoma from non-clear cell renal cell carcinoma and minimal-fat angiomyolipoma. AJR Am J Roentgenol 2015;205:W79-86.
- Jinzaki M, Tanimoto A, Narimatsu Y, Ohkuma K, Kurata T, Shinmoto H, et al. Angiomyolipoma: imaging findings in lesions with minimal fat. Radiology 1997;205:497-502.
- Kim JK, Park SY, Shon JH, Cho KS. Angiomyolipoma with minimal fat: differentiation from renal cell carcinoma at biphasic helical CT. Radiology 2004;230:677-84.
- 15. Mytsyk Y, Borys Y, Komnatska I, Dutka I, Shatynska-Mytsyk I.

ICUROLOGY

Bauman et al

Value of the diffusion-weighted MRI in the differential diagnostics of malignant and benign kidney neoplasms - our clinical experience. Pol J Radiol 2014;79:290-5.

- Sasamori H, Saiki M, Suyama J, Ohgiya Y, Hirose M, Gokan T. Utility of apparent diffusion coefficients in the evaluation of solid renal tumors at 3T. Magn Reson Med Sci 2014;13:89-95.
- Hajdu SI, Foote FW Jr. Angiomyolipoma of the kidney: report of 27 cases and review of the literature. J Urol 1969;102:396-401.
- Bosniak MA. The current radiological approach to renal cysts. Radiology 1986;158:1-10.
- Bhayani SB. Laparoscopic partial nephrectomy: fifty cases. J Endourol 2008;22:313-6.
- 20. Benway BM, Wang AJ, Cabello JM, Bhayani SB. Robotic partial nephrectomy with sliding-clip renorrhaphy: technique and outcomes. Eur Urol 2009;55:592-9.
- Sandhu GS, Kim EH, Tanagho YS, Bhayani SB, Figenshau RS. Robot-assisted partial nephrectomy: off-clamp technique. J Endourol 2013;27:4-7.
- 22. Fujita T, Iwamura M, Wakatabe Y, Nishi M, Ishii D, Matsumoto

K, et al. Predictors of benign histology in clinical T1a renal cell carcinoma tumors undergoing partial nephrectomy. Int J Urol 2014;21:100-2.

- 23. Jeon HG, Lee SR, Kim KH, Oh YT, Cho NH, Rha KH, et al. Benign lesions after partial nephrectomy for presumed renal cell carcinoma in masses 4 cm or less: prevalence and predictors in Korean patients. Urology 2010;76:574-9.
- 24. Hindman N, Ngo L, Genega EM, Melamed J, Wei J, Braza JM, et al. Angiomyolipoma with minimal fat: can it be differentiated from clear cell renal cell carcinoma by using standard MR techniques? Radiology 2012;265:468-77.
- 25. Takahashi N, Leng S, Kitajima K, Gomez-Cardona D, Thapa P, Carter RE, et al. Small (< 4 cm) renal masses: differentiation of angiomyolipoma without visible fat from renal cell carcinoma using unenhanced and contrast-enhanced CT. AJR Am J Roentgenol 2015;205:1194-202.
- 26. Yang CW, Shen SH, Chang YH, Chung HJ, Wang JH, Lin AT, et al. Are there useful CT features to differentiate renal cell carcinoma from lipid-poor renal angiomyolipoma? AJR Am J Roentgenol 2013;201:1017-28.