# **Role of the Extracellular Matrix** in Muscle Injuries

### **Histoarchitectural Considerations for Muscle Injuries**

Ramon Balius,\*<sup>†</sup> MD, PhD, Xavier Alomar,<sup>‡</sup> MD, PhD, Carles Pedret,<sup>†§||</sup> MD, PhD, Marc Blasi,<sup>¶#</sup>, Gil Rodas,\*\* MD, PhD, Ricard Pruna,\*\* MD, PhD, Jose Peña-Amaro,<sup>††</sup> MD, PhD, and Tomás Fernández-Jaén,<sup>‡‡</sup> MD, PhD

Keywords: muscle injuries; sport injuries; extracellular matrix; connective tissue; muscle injury anatomy

In recent years, different classifications of muscle injury have been proposed based on topographic location within the bone-tendon-muscle chain.<sup>1,3,4,7</sup> Furthermore, because the degree and level of extracellular matrix (ECM) involvement might vary greatly, we propose to include histoarchitectural considerations in the gross anatomic description of muscle injuries.

<sup>‡</sup>Clínica Creu Blanca, Barcelona, Spain.

<sup>#</sup>Àrea d'Estructura i Funció del Cos Humà, Facultat de Medicina i Ciències de la Salut, Universitat Internacional de Catalunya, Barcelona, Spain.

\*\*FC Barcelona Medical Services, FIFA Medical Center of Excellence, Barcelona, Spain.

<sup>††</sup> Department of Morphological Sciences, Histology Section, Faculty of Medicine, University of Córdoba, Maimónides Institute for Biomedical Research IMIBIC, Córdoba, Spain.

The authors declared that they have no conflicts of interest in the authorship and publication of this contribution. AOSSM checks author disclosures against the Open Payments Database (OPD). AOSSM has not conducted an independent investigation on the OPD and disclaims any liability or responsibility relating thereto.

The Orthopaedic Journal of Sports Medicine, 6(9), 2325967118795863 DOI: 10.1177/2325967118795863 © The Author(s) 2018

### ANATOMIC DESCRIPTION OF MUSCLE INJURIES

Most muscle injuries occur at the myoconnective junction (MCJ), which plays both a mechanical and a structural role within the muscle organ. MCJ lesions can occur in 2 different muscle histological structures: the musculotendinous junction (MTJ) and the myofascial unit (MFU) (Figure 1).

The MTJ corresponds to the interface of muscle-tendon and aponeurosis and is the most frequently affected structure. The MTJ contributes mainly to the transmission of force instead of providing structural muscle framing, so that injuries in this area lead to a greater degree of disability than those in other areas.

The MFU is adjacent to the MTJ. The MFU has greater functional implications in contributing to overall muscle structural framing than to mechanical force transmission. Thus, the term *unit* instead of *junction* better reflects the fact that the cytoskeleton of the muscle fiber is linked to the proteins of the ECM through its sarcolemma all along its length.<sup>2</sup>

However, these 2 components of the MCJ cannot be understood as independent elements because they are a continuum of different types of connective tissue and the related muscle fibers. The transition between one and the other can be clearly identified in gross anatomy. The MTJ is composed of dense, regular connective tissue, which macroscopically has a fibrous and whitish aspect. In contrast, the MFU is composed of irregular and/or loose connective tissue; thus, macroscopically the MFU appears as a translucent to transparent layer. However, from a clinical and imaging perspective, it is sometimes complicated to define whether the injured area corresponds to the MTJ or MFU. Thus, we agree that the injury is located at the MTJ when the connective tissue component injured is identified through magnetic resonance imaging as a dark line on T2; if no line can be seen, the injury is then placed at the MFU. Examples of MTJ and MFU injuries are hamstring injuries and some of the proximal peripheral injuries of the rectus femoris, respectively.

<sup>&</sup>lt;sup>II</sup>Address correspondence to Carles Pedret, MD, PhD, Clínica Mapfre de Medicina del Tenis, C/Muntaner 40, 08011, Barcelona, Spain (email: carlespedret@gmail.com) (Twitter: @carlespedret).

<sup>\*</sup>Consell Català de l'Esport, Generalitat de Catalunya, Barcelona, Spain.

<sup>&</sup>lt;sup>†</sup>Sports Medicine Department, Clínica Diagonal, Barcelona, Spain.

<sup>&</sup>lt;sup>§</sup> Sports Medicine and Imaging Department, Clínica Mapfre de Medicina del Tenis, Barcelona, Spain.

<sup>&</sup>lt;sup>¶</sup>Department of Fundamental Care and Medical-Surgical Nursing, Faculty of Medicine and Health Sciences (Bellvitge Campus), University of Barcelona, Barcelona, Spain.

<sup>&</sup>lt;sup>‡‡</sup>Clínica CEMTRO, Madrid, Spain; GESMUTE Group, SETRADE, Madrid, Spain.

This open-access article is published and distributed under the Creative Commons Attribution - NonCommercial - No Derivatives License (http://creativecommons.org/ licenses/by-nc-nd/4.0/), which permits the noncommercial use, distribution, and reproduction of the article in any medium, provided the original author and source are credited. You may not alter, transform, or build upon this article without the permission of the Author(s). For article reuse guidelines, please visit SAGE's website at http://www.sagepub.com/journals-permissions.

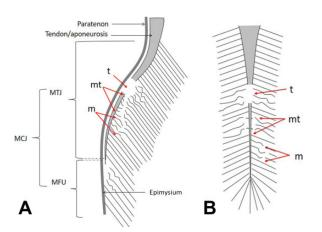

**Figure 1.** (A) Peripheral myoconnective junction (MCJ) injury. (B) Internal or central MCJ injuries. m, muscular; MFU, myofascial union; mt, musculotendinous; MTJ, musculotendinous junction; t, tendinous.

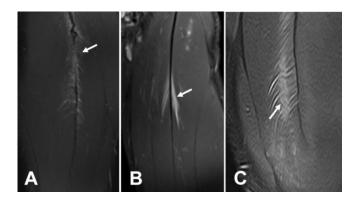

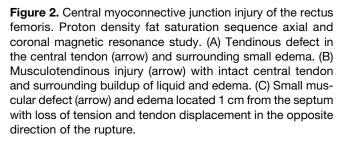

Another important consideration for MCJ injuries is that they can be found at 2 levels in relation to the muscle belly: peripheral MCJ injuries (Figure 1A), usually occurring in unipennate muscles, and internal or central MCJ injuries (Figure 1B), usually occurring in bipennate muscles. These injuries are classically known as central tendon injuries and are typical of the rectus femoris muscle.

## HISTOARCHITECTURAL DESCRIPTION OF MUSCLE INJURIES

All injuries at any MCJ, including both peripheral and central MCJs, affect muscle fibers and their surrounding ECM. However, ECM characteristics vary depending on the histoarchitectural level affected (Figure 2). This fact has an important clinical implication, because it directly influences specific aspects of tissue repair and therefore return to play and risk of reinjury.<sup>5,6</sup> Depending at which specific level the ECM is affected, injuries can be described as tendon, musculotendinous, or muscular ECM injuries.

Tendon ECM injuries are characterized by a significant destruction of the tendon ECM (t in Figure 1), resulting in a clear gap as shown by imaging techniques. This type of injury occurs at the MTJ and must be distinguished from that known as a "free tendon injury," where the injury is purely tendinous and does not affect the MTJ or even the MCJ itself.

Musculotendinous ECM injuries are characterized by a lesser involvement of the tendon ECM at the MTJ that may or may not result in a focal tendon thinning but with no evident tendinous gap when observed by imaging techniques. The involvement of the ECM mainly concerns the perimysium when it converges into the tendon. The torn muscle fibers are partially separated from their surrounding ECM, with a portion of the muscle fiber still anchored to the tendon-aponeurosis (mt in Figure 1) while the other is retracted toward the opposite direction.

Muscular ECM injuries occur farther from the MCJ and are classically referred to as intramuscular injuries (*m* in Figure 1). They have less ECM involvement and exclusively affect the MFU (perimysium and/or endomysium). The connective tissue affected in MFU detachment injuries cannot be directly detected with imaging methods.

Involvement of the histoarchitecture at the 3 levels mentioned can coexist in the same injury. Based on the amount of ECM affected and the specific histoarchitectural levels involved, the injury will entail a longer time for return to play with a higher probability of torpid evolution. Likewise, when the injury is intramuscular and imaging does not show an effect on the ECM, the prognosis of the injury will be better than for injuries that do affect the ECM.

### CONCLUSION

Two injuries in the same macroscopic or gross anatomic topographical location and with the same treatment could evolve differently based on the type of specific microscopic or histoarchitectural ECM involvement. Thus, the amount of involvement of the ECM plays an important role in both prognosis and reinjury. Therefore, studying the anatomic and topographical location of the injury will help physicians make more specific and precise diagnoses for muscle injuries and allow for better understanding of some reinjury patterns.

### REFERENCES

- 1. Chan O, Del Buono A, Best TM, et al. Acute muscle strain injuries: a proposed new classification system. *Knee Surg Sports Traumatol Arthrosc.* 2012;20:2356-2362.
- Gumerson JD, Michele DE. The dystrophin-glycoprotein complex in the prevention of muscle damage. J Biomed Biotechnol. 2011;2011: 210797.

- Mueller-Wohlfahrt H-W, Haensel L, Mithoefer K, et al. Terminology and classification of muscle injuries in sport: the Munich consensus statement. *Br J Sports Med.* 2013;47:342-350.
- Pollock N, James SLJ, Lee JC, et al. British athletics muscle injury classification: a new grading system. Br J Sports Med. 2014;48:1347-1351.
- Pollock N, Patel A, Chakraverty J, et al. Time to return to full training is delayed and recurrence rate is higher in intratendinous ("c") acute hamstring injury in elite track and field athletes: clinical application of

the British Athletics Muscle Injury Classification. Br J Sports Med. 2016;50:305-310.

- Prakash A, Entwisle T, Schneider M, et al. Connective tissue injury in calf muscle tears and return to play: MRI correlation. *Br J Sports Med*. 2018;52(14):929-933.
- Valle X, Tol Alentorn-Geli E, et al. Muscle injuries in sports: a new evidence-informed and expert consensus-based classification with clinical application. Sports Med. 2017;47(7):1241-1253.