Adult-onset X-linked adrenal hypoplasia congenita caused by a novel mutation in DAX1/NR0B1: A case report and literature review

YUHAN WANG¹, XIUFEN LIU², XIAONA XIE¹, JINGJING HE¹ and YING GAO¹

Departments of ¹Endocrinology and Metabolism and ²Ophthalmology, The First Hospital of Jilin University, Changchun, Jilin 130021, P.R. China

Received April 15, 2022; Accepted July 18, 2022

DOI: 10.3892/etm.2022.11565

Abstract. Adrenal hypoplasia congenita (AHC) is a rare X-linked recessive disease caused by mutations in the nuclear receptor subfamily 0, group B, member 1 (NR0B1) gene, which is also referred to as dosage-sensitive sex-reversal, adrenal hypoplasia congenita, in the critical region of the X chromosome, gene 1 (DAX1). This gene is expressed in the hypothalamus, anterior pituitary and steroidogenic tissues, including the gonads and adrenal cortex. Adult-onset forms of X-linked AHC are a significant cause of concern. In the present study, the case of a 21-year-old male who exhibited adrenal insufficiency and hypogonadotropic hypogonadism was described. The patient initially presented with nausea, vomiting, fatigue and dizziness. The laboratory results demonstrated that the patient had hyponatremia, a low basal cortisol concentration and increased adrenocorticotropic hormone levels. Molecular genetic examination revealed a novel frameshift mutation (c.1005delC, p.V336Cfs*36). Following steroid supplementation, the patient's vomiting, fatigue and dizziness rapidly improved. To the best of our knowledge, the present study was the first case report of adult-onset X-linked AHC with this novel frameshift mutation. Furthermore, the present study highlighted differences in the clinical presentation of adult-onset forms of X-linked AHC. This may therefore alert medical professionals to the need to perform genetic analysis for DAX1 mutations in adolescents and adults with primary adrenal insufficiency and hypogonadotropic hypogonadism.

Introduction

Adrenal hypoplasia congenita (AHC) is a rare X-linked recessive disease caused by mutations in the nuclear receptor subfamily 0, group B, member 1 gene (NR0B1), which is also referred to as dosage-sensitive sex-reversal, adrenal hypoplasia congenita, in the critical region of the X chromosome, gene 1 (DAX1). The DAX1 gene is located on the short arm of chromosome X (Xp21.3-p21.2) and is primarily expressed in the hypothalamus, anterior pituitary and steroidogenic tissues, including the gonads and adrenal cortex, and it has a crucial role in the development and function of these tissues (1). Primary adrenal insufficiency is usually the initial sign of AHC and it most frequently presents in infancy or early childhood, with a median age of 3 weeks at presentation (2). Furthermore, absent or arrested pubertal development due to hypogonadotropic hypogonadism (HH) is a hallmark of the disease, which leads to the absence of secondary sexual characteristics, severely reduced testicular volume and micropenis (3). A high variability in adrenal and gonadal manifestations has previously been observed, including delayed-onset primary adrenal insufficiency, precocious puberty in early childhood and extreme pubertal delay in heterozygous female carriers, thus expanding the complex nature of X-linked AHC.

Adult-onset forms of X-linked AHC are increasingly reported, as primary adrenal insufficiency begins later in adulthood (age, \geq 18 years), and this type of X-linked AHC is less detrimental than the childhood-onset one. Compared with classical AHC, only a small number of reports regarding adult-onset forms of X-linked AHC have been published (4-14) and the underlying mechanisms of this atypical phenotype have remained to be fully elucidated. In the present study, a case of adult-onset X-linked AHC with a frameshift mutation, which is novel, was described.

Case report

A 21-year-old male initially was referred to the First Hospital of Jilin University (Changchun, China) in September 2020 with nausea, vomiting, fatigue and dizziness, which were progressively worsening over an 8-day period. The patient was otherwise normal until the age of 14 years, when he

Correspondence to: Dr Ying Gao or Dr Xiaona Xie, Department of Endocrinology and Metabolism, The First Hospital of Jilin University, 71 Xinmin Street, Changchun, Jilin 130021, P.R. China E-mail: g_y@jlu.edu.cn E-mail: xiexn@jlu.edu.cn

Key words: DAX1, NR0B1, X-linked adrenal hypoplasia congenita, primary adrenal insufficiency, hypogonadotropic hypogonadism

failed to undergo puberty. However, this was self-reported by the patient, and he did not present to the hospital for personal reasons. A physical examination indicated that the patient exhibited a decreased testicular volume (bilateral, 5 ml), a small penis (3.5 cm) and a shrill voice, and had no beard or pubic hair (Tanner stage 2). Whole-body skin pigmentation was first observed by the patient two years earlier. A closer examination revealed hyperpigmentation of the oral mucosa and nail bed. The height of the patient was 175 cm and the patient's BMI was 20.25 kg/m². The patient's blood pressure was 90/55 mmHg and the heart rate was 110 beats/min. Various laboratory parameters measured are presented in Table I. Thyroid function tests demonstrated increased thyroid-stimulating hormone levels (6.806 µIU/ml); however, free triiodothyronine and free thyroxine levels were normal. Hypothalamus-pituitary-gonad (HPG) axis evaluation determined that the patient had low testosterone levels of 0.72 nmol/l [normal range (NR), 5.03-23.11 nmol/l] and basal serum follicle-stimulating hormone (FSH) and luteinizing hormone (LH) levels of 2.03 IU/l (NR, 0.9-10.9 IU/l) and 0.76 IU/l (NR, 2.8-6.8 IU/l), respectively. The peak LH level was 0.3 IU/l (NR, \geq 12 IU/l) and the peak FSH level was 1.6 IU/l following the gonadotropin-releasing hormone (GnRH) test (100 µg intravenous gonadorelin). The basal cortisol concentration was 30.29 nmol/l (NR, 240-619 nmol/l), whereas the adrenocorticotropic hormone (ACTH) concentration was 440.4 pmol/l (NR, 1.6-13.9 pmol/l). Blood test results demonstrated that the patient had hyponatremia (sodium level, 129 mmol/l; NR, 137-147 mmol/l), markedly increased plasma renin activity (>500 μ IU/ml), low aldosterone levels (below the lower limit of detection; <0.97 ng/dl) and normal serum potassium levels. The serum prolactin concentration was 968.30 mIU/l (NR, 87-392 mIU/l), the insulin-like growth factor-1 level was 48 ng/ml (NR, 128-464 ng/ml) and the growth hormone level was normal. Furthermore, MRI of the pituitary gland demonstrated that the patient had a relatively small pituitary gland (height, 3 mm; NR, 4-7 mm). An adrenal CT scan was also performed but the results did not demonstrate any abnormalities. The bone age of the patient was 7 years and the epiphyseal line was visible. Furthermore, the chest X-ray was normal and there was no evidence of tuberculosis.

DAX1 is responsible for X-linked AHC characterized by primary adrenal insufficiency and HH (1). Based on the aforementioned physical examination and laboratory results, genetic analysis of the DAX1 gene (1) was then performed. Written informed consent was obtained from the patient and the patient's family. The present study was performed in adherence to the tenets of The Declaration of Helsinki and was approved by the Ethics Committee of the First Hospital of Jilin University (Changchun, China). Genomic DNA was extracted from leukocytes by a CWE9600 Blood DNA Kit (CoWin Biosciences) according to the manufacturer's protocol. The DAX1 (NC_000023, cDNA, NM_000475) exons were amplified by PCR using specific primer pairs: Forward, 5'-CCGACACTCTCCTGATCACTG-3'; reverse, 5'-AAG TACTTGCCCTGCTTCCA-3', which were designed and synthesized by BGI Tech Co. Ltd. PCR was performed using 50 µl volumes containing 200 ng genomic DNA, 200 µM dNTPs, 20 pmol of each primer, 1.5 mM MgCl₂ and 2.5 U of Taq polymerase (TsingKe Biological Technology). PCR Table I. Endocrinologic characteristics of the proband.

Test	The proband	Reference range		
8 am Cortisol, nmol/l	30.29	240.0-619.0		
8 am ACTH, nmol/l	440.4	1.6-13.9		
Basal LH, IU/l	0.76	2.8-6.8		
Basal FSH, IU/l	2.03	0.9-10.9		
Testosterone, nmol/l	0.72	5.03-23.11		
Renin activity, µIU/ml	>500	2.8-39.9		
Aldosterone, ng/dl	<0.97	3.0-23.6		
Prolactin, mIU/l	968.30	87-392		
GH, ng/ml	0.11	0.02-1.23		
IGF-1, ng/ml	48	128-464		
TSH, μ IU/ml	6.806	0.35-4.94		
FT3, pmol/l	5.27	2.43-6.01		
FT4, pmol/l	13.87	9.01-19.05		

ACTH, adrenocorticotropic hormone; LH, luteinizing hormone; FSH, Follicle stimulating hormone; GH, growth hormone; IGF-1, insulin-like growth factor-1; TSH, thyroid-stimulating hormone; FT3, free tri-iodothyronine; FT4, free thyroxine.

was performed using a Bio-Rad T100 instrument (Bio-Rad Laboratories, Inc.) at 95°C for 10 min, 35 cycles of 94°C for 30 sec, 60°C for 30 sec and 72°C for 45 sec, followed by elongation at 72°C for 5 min. The revealed variants were confirmed by Sanger sequencing of PCR products (Mygenostics Co. Ltd). The ClinVar (www.ncbi.nlm.nih.gov/clinvar/), Human Gene Mutation Database (HGMD; www.hgmd.cf.ac.uk) and Genome Aggregation Database (gnomAD; http://gnomad. broadinstitute.org) were used to obtain the variants' information, including gene information, variant consequence, minor allele frequency, altered protein function and related disease information. Genomic positions refer to the Human Genome February 2009 assembly (GRCh37/hg19; www.ncbi.nlm.nih. gov/assembly/GCF_000001405.13/). The molecular genetic examination of the proband revealed a novel frameshift mutation leading to a deletion of one base pair at nucleotide 1,005 in exon 1 (c.1005delC). The mutation resulted in a valine-to-cysteine frameshift mutation in codon 336 and introduced a premature stop codon at position 372 (p.V336Cfs*36). According to the American College of Medical Genetics and Genomics Standards Guidelines (15), this variant is classified as likely pathogenic. Detection of this novel mutation confirmed the diagnosis of adult-onset X-linked AHC. As expected, the mother of the patient was a heterozygous carrier of the same mutation and the patient's sister was also heterozygous for the mutation. The father had the normal allele (Fig. 1).

Based on the clinical findings and laboratory results, a diagnosis of primary adrenal insufficiency was established. Oral hydrocortisone (30 mg/d) and testosterone undecanoate (40 mg/d) were prescribed. Following steroid supplementation, the patient's vomiting, fatigue and dizziness rapidly improved. After two months of treatment, the patient's serum testosterone concentration increased from 0.72 to 1.73 nmol/l. Furthermore, the basal cortisol concentration was 31.8 nmol/l and the ACTH concentration was 440.4 pmol/l. The patient

	Age at diagnosis,					
First author, year	years	Presentation	Mutation	Family history	Fertility	(Refs.)
Tabarin <i>et al</i> , 2000	28	PAI (fatigue, nausea, abdominal pain, dizziness, body weight loss) HH (low testicular volume, impaired libido, sparse facial, thoracic and pubic hair)	p.Ile439Ser	Heterozygous mother	Not mentioned	(7)
Sekiguchi et al, 2007	18	PAI (mild skin pigmentation) HH (small testes)	c.915delG p.Glu305Hisfs67	Affected younger brother	No children	(14)
Raffin-Sanson <i>et al</i> , 2013	19	PAI (fatigue, sore throat, dizziness) HH (oligospermia)	A nonsense mutation W39X	Affected brother and young nephew	Father to two children	(5)
Ozisik et al, 2003	20	PAI (nausea, fatigue and hyperpigmentation) HH (small testes, azoospermia)	A nonsense mutation Q37X	No family history	Not mentioned	(11)
Kyriakakis <i>et al</i> , 2017	30	PAI (hyperpigmentation, hyponatremia) HH (small left testis, ejaculatory failure, azoospermia)	c.836C>T p.Pro279Leu	No family history	Infertility	(6)
Kyriakakis et al, 2017	19	PAI (hyperpigmentation) HH (low libido)	c.775T>C p.Ser259Pro	Affected brother	No children	(6)
Guclu <i>et al</i> , 2010	22	PAI (hyperpigmentation, weakness) HH (small testes, eunuchoidal habitus)	A nonsense mutation W39X	Affected elder brother	Not mentioned	(12)
Oh et al, 2017	28	PAI	c.706A>G p.Ser259Pro	Affected brother and maternal cousin	Normal	(4)
Hasegawa et al, 2021	28	PAI (general fatigue, sustained fevers and skin hyperpigmentation) HH	c.884A>T p.Leu295His	Affected elder brother	Not mentioned	(8)
Vargas <i>et al</i> , 2020	41	PAI (salt craving and hyperpigmentation) HH (decreased testicular volume, decreased libido and erectile dysfunction)	c.1133A>G p.Tyr378Cys	Affected brother and maternal uncle	Not mentioned	(9)
Vargas et al, 2020	36	PAI (dizziness, fatigue and hyperpigmentation) HH (oligoasthenoteratozoospermia)	c.1133A>G p.Tyr378Cys	Affected brother and maternal uncle	Father to a healthy son	(9)
Vargas <i>et al</i> , 2020	64	PAI (refractory hypotension, nausea and hyperpigmentation) HH (decreased testicular volume, decreased libido and erectile dysfunction)	c.1133A>G p.Tyr378Cys	Affected nephews	Father to a healthy son	(9)
Gerards et al, 2017	38	PAI (fatigue, dizziness, nausea, vomiting and skin pigmentation) HH (impaired libido, small testes, gynecomastia, reduced pubic hair, azoospermia)		Affected maternal male cousins	No children	(13)
Mantovani et al, 2002	28	HH (small testes, eunuchoidal habitus)	A missense mutation p.Tyr380Asp	No family history	Not mentioned	(10)

Table II. Cases of adult-onset X-linked adrenal hypoplasia congenita (all patients were male) caused by nuclear receptor subfamily 0, group B, member 1 mutations in the literature.

Table	II.	Continued.

First author, year	Age at diagnosis, years	Presentation	Mutation	Family history	Fertility	(Refs.)
Present study	21	PAI (fatigue, dizziness, nausea, vomiting and skin pigmentation) HH (small testes and no pubic hair)	c.1005delC, p.V336Cfs*36	Heterozygous mother and sister	Not married and no fertility requireme nts	-

continued the aforementioned treatment under the guidance of an endocrinologist.

Discussion

The DAX1 gene encodes for a protein that is an orphan member of the nuclear receptor superfamily. Compared with other members of the nuclear receptor superfamily, the amino-terminus of DAX1 lacks a characteristic zinc-finger DNA-binding domain (16). Exon 1 encodes the amino-terminal region, which contains 3.5 repeated sequences of ~66-67 amino acids, each of which harbors an LXXLL motif, which is implicated in protein-protein interactions. The carboxyl-terminal region is a homologue of the nuclear receptor ligand binding domain (LBD) and is encoded by exons 1 and 2 (17). To date, >200 different mutations in the DAX1 gene have been described, most of which are frameshift or nonsense mutations that cause premature truncation of the protein. Most missense mutations cluster at the carboxyl-terminal region of the NR0B1 protein and relatively few missense mutations occur in the amino-terminal region. This may be due to the function of protein-protein interaction domains harboring repeated LXXLL being redundant (16). To the best of our knowledge, there are only 14 DAX1 mutations present in adulthood (Table II). Of these, 10 are missense mutations clustered within the LBD (4-10) and three are nonsense mutations at the amino terminus (Fig. 2) (11-13). Only one frameshift mutation, which causes delayed-onset X-linked AHC, has previously been reported (14). In the present study, the mutation identified in the patient was a novel frameshift mutation, which, to the best of our knowledge, has not previously been reported. Structural and functional analysis indicated that amino acids 314-352 of the LBD of DAX1 attached to the loop connecting helices H5 and H7, which is relatively loose in the LBD. Large deletions in this region do not alter the subcellular localization or the corepressor function of DAX1 (18). Changes in this region may be associated with milder phenotypes; however, a frameshift mutation c.999_1000insCTCA, p. Leu335ThrfsX389) has been previously reported in a pediatric male patient with classic early-onset AHC (19). These findings suggested an effect of modifier genes or environmental factors on the clinical presentation of AHC.

A normal basal cortisol level should not exclude the diagnosis of X-linked AHC. The response to synacthen (an ACTH analogue) stimulation, which is useful in assessing the adrenal reserve, is usually impaired. In a previously reported case, the diagnosis of covert compensated primary adrenal failure is important for the clinical monitoring of endocrine and reproductive functions and for early treatment prior to an adrenal crisis (10). The diagnosis of delayed-onset X-linked AHC is challenging in early adolescence, as the clinical manifestations may be similar to the constitutional delay of growth and puberty (20). Sequencing of DAX1 makes it possible to diagnose atypical X-linked AHC with no evident adrenal insufficiency (16). Male family members unexpectedly died in adolescence or adulthood, which suggests that undiagnosed adrenal crisis may be a leading cause of early death (9). Female relatives (sisters, nieces and maternal aunts) of the proband should also be provided with genetic testing. Furthermore, their pubertal development and HPG axis should be assessed, as they may potentially be heterozygous carriers or may also be affected by the disease (21-23). A limitation of the present study was that there was no access to other maternal relatives of the proband. Genetic testing of only the parents and sister of the proband was performed, and there may be other potential patients and carriers of X-linked AHC in the patient's family.

Patients who present with adrenal insufficiency require effective management with steroid supplementation. In a previous case, the elder brother of the proband died unexpectedly after intensive physical activity with no timely initiation of steroid supplementation (12). Therefore, raising awareness of glucocorticoid dose adjustment during illness, including respiratory and gastrointestinal infections, or stress, is of great importance (17). It is widely accepted that testosterone replacement is effective in stimulating virilization for pubertal and adult patients who suffer from HH (16). Exogenous gonadotrophin or pulsatile GnRH has been used to induce fertility in affected males; however, attempts to induce spermatogenesis have been unsatisfactory. Despite elevated serum gonadotrophin, testosterone and an enlarged testicular volume, semen characteristics frequently remain unchanged (7,11). A DAX1 knockout mouse model previously demonstrated that the DAX1 protein serves an essential role in the integrity of the seminiferous tubule epithelium. Furthermore, a primary defect in spermatogenesis may be caused by disruption of DAX1 expression (24), which is also supported by human studies. A low serum inhibin B level, despite elevated serum FSH levels, also indicates primary Sertoli-cell dysfunction independent of gonadotrophin insufficiency (25). Only 4 of 14 reported patients with adult-onset of X-linked AHC were fertile. A patient

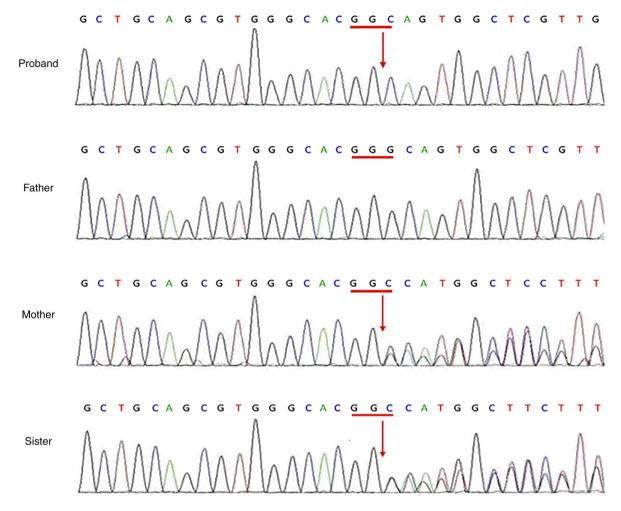

Figure 1. Partial sequence of the X chromosome, gene 1 from the proband and the proband's family. The base change c.1005delC that leads to the frameshift mutation p.V336Cfs*36 is presented. The proband's mother and sister were heterozygous for this mutation, whereas the father has the normal allele. All the above were obtained by reverse Sanger sequencing.

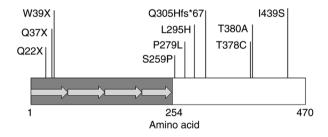

Figure 2. Overview of the nuclear receptor subfamily 0, group B, member 1 mutations in adult-onset X-linked adrenal hypoplasia congenita. The arrows indicate 3.5 repeated sequences of ~66-67 amino acids.

with adult-onset adrenal insufficiency and normal gonadotrophic function produced a healthy son following *in vitro* fertilization and a second healthy son after spontaneous conception (5). Spontaneous fertility has also been reported in the kin of an affected patient who had experienced very late-onset AHC, the patient's affected uncle and affected brother produced children prior to a diagnosis of X-linked AHC (9). The majority of patients with AHC face infertility, varying from low libido and erectile dysfunction to oligospermia or azoospermia. However, an assisted reproduction technique using testis sperm extraction and intracytoplasmic injection has been used in a patient with X-linked AHC and azoospermia following repeated courses of gonadotropin therapy. This therefore highlights the potential for producing children that do not have the disease (26).

In conclusion, the present study, described for the first time a case of adult-onset X-linked AHC with a novel frameshift mutation (c.1005delC, p.V336Cfs*36). Structural and functional analysis indicated that changes in 314-352 amino-acids of the LBD of DAX1 may be associated with delayed-onset adrenal insufficiency. For this atypical phenotype of X-linked AHC, correct diagnosis and timely treatment are important. The present study indicated that the genetic analysis of DAX1 mutations should be performed in adolescents and adults with primary adrenal insufficiency and HH.

Acknowledgements

The authors would like to thank Dr Siwen Liu (Gene Diagnosis Center of The First Hospital of Jilin University, Changchun, China) for providing genetic analysis data for this study.

Funding

No funding was received.

Availability of data and materials

The datasets used and/or analyzed during the present study are available from the corresponding author on reasonable request.

Authors' contributions

YW and XX conceived the study and drafted the manuscript. YW, XL, YG and JH contributed to clinical data collection, analysis and manuscript editing. YG and XL confirm the authenticity of all the raw data. XX and YG supervised the work. All authors read and approved the final manuscript.

Ethics approval and consent to participate

The Ethics Committee of the First Hospital of Jilin University (Changchun, China) approved the study.

Patient consent for publication

Informed written consent was obtained from the patient and the patient's family for publication of this report and any accompanying images.

Competing interests

The authors declare that they have no competing interests.

References

- 1. Guo W, Burris TP and McCabe ER: Expression of DAX-1, the gene responsible for X-linked adrenal hypoplasia congenita and hypogonadotropic hypogonadism, in the hypothalamic-pituitary-adrenal/gonadal axis. Biochem Mol Med 56: 8-13, 1995.
- 2. Reutens AT, Achermann JC, Ito M, Ito M, Gu WX, Habiby RL, Donohoue PA, Pang S, Hindmarsh PC and Jameson JL: Clinical and functional effects of mutations in the DAX-1 gene in patients with adrenal hypoplasia congenita. J Clin Endocrinol Metab 84: 504-511, 1999.
- 3. Young J: Approach to the male patient with congenital hypo-gonadotropic hypogonadism. J Clin Endocrinol Metab 97: 707-718 2012 07-718, 2012
- 4. Oh CM, Chun S, Lee JE, Lee JS, Park S, Gee HY and Kim SW: A novel missense mutation in NR0B1 causes delayed-onset primary adrenal insufficiency in adults. Clin Genet 92: 344-346, 2017.
- 5. Raffin-Sanson ML, Oudet B, Salenave S, Brailly-Tabard S, Pehuet M, Christin-Maitre S, Morel Y and Young J: A man with a DAX1/NR0B1 mutation, normal puberty, and an intact hypothalamic-pituitary-gonadal axis but deteriorating oligospermia during long-term follow-up. Eur J Endocrinol 168: K45-K50, 2013
- 6. Kyriakakis N, Shonibare T, Kyaw-Tun J, Lynch J, Lagos CF, Achermann JC and Murray RD: Late-onset X-linked adrenal hypoplasia (DAX-1, NR0B1): Two new adult-onset cases from a single center. Pituitary 20: 585-593, 2017. 7. Tabarin A, Achermann JC, Recan D, Bex V, Bertagna X,
- Christin-Maitre S, Ito M, Jameson JL and Bouchard P: A novel mutation in DAX1 causes delayed-onset adrenal insufficiency and incomplete hypogonadotropic hypogonadism. J Clin Invest 105: 321-328, 2000. 8. Hasegawa Y, Takahashi Y, Kezuka Y, Obara W, Kato Y,
- Tamura S, Onodera K, Segawa T, Oda T, Sato M, et al: Identification and analysis of a novel NR0B1 mutation in late-onset adrenal hypoplasia congenita and hypogonadism. J Endocr Soc 5: bvaa176, 2020.

- 9. Vargas MCC, Moura FS, Elias CP, Carvalho SR, Rassi N, Kunii IS, Dias-da-Silva MR and Costa-Barbosa FA: Spontaneous fertility and variable spectrum of reproductive phenotype in a family with adult-onset X-linked adrenal insufficiency harboring a novel DAX-1/NR0B1 mutation. BMC Endocr Disord 20: 21, 2020.
- 10. Mantovani G, Ozisik G, Achermann JC, Romoli R, Borretta G, Persani L, Spada A, Jameson JL and Beck-Peccoz P: Hypogonadotropic hypogonadism as a presenting feature of late-onset X-linked adrenal hypoplasia congenita. J Clin Endocrinol Metab 87: 44-48, 2002.
- Ozisik G, Mantovani G, Achermann JC, Persani L, Spada A, Weiss J, 11 Beck-Peccoz P and Jameson JL: An alternate translation initiation site circumvents an amino-terminal DAX1 nonsense mutation leading to a mild form of X-linked adrenal hypoplasia congenita. J Clin Endocrinol Metab 88: 417-423, 2003.
- 12. Guclu M, Lin L, Erturk E, Achermann JC and Cangul H: Puberty, stress, and sudden death. Lancet 376: 1512, 2010.
- Gerards J, Ritter MM, Kaminsky E, Gal A, Hoeppner W and Quinkler M: A novel stop mutation (p.(Gln22*)) of DAX1 (NR0B1) results in late-onset X-linked adrenal hypoplasia congenita. Endocrinol Diabetes Metab Case Rep 2017: 17-0054, 2017. 14. Sekiguchi Y, Hara Y, Matsuoka H, Hayashi Y, Katsumata N and
- Hirata Y: Sibling cases of Addison's disease caused by DAX-1 gene mutations. Intern Med 46: 35-39, 2007.
- 15. Richards S, Aziz N, Bale S, Bick D, Das S, Gastier-Foster J, Grody WW, Hegde M, Lyon E, Spector E, et al: Standards and guidelines for the interpretation of sequence variants: A joint consensus recommendation of the American College of Medical Genetics and Genomics and the Association for Molecular Pathology. Genet Med 17: 405-424, 2015.
- 16. Jadhav U, Harris RM and Jameson JL: Hypogonadotropic hypogonadism in subjects with DAX1 mutations. Mol Cell Endocrinol 346: 65-73.2011.
- 17. Suntharalingham JP, Buonocore F, Duncan AJ and Achermann JC: DAX-1 (NR0B1) and steroidogenic factor-1 (SF-1, NR5A1) in human disease. Best Pract Res Clin Endocrinol Metab 29: 607-619, 2015.
- 18. Sablin EP, Woods A, Krylova IN, Hwang P, Ingraham HA and Fletterick RJ: The structure of corepressor Dax-1 bound to its target nuclear receptor LRH-1. Proc Natl Acad Sci USA 105: 18390-18395, 2008
- 19. Wang CL, Fen ZW and Liang L: A de novo mutation of DAX1 in a boy with congenital adrenal hypoplasia without hypogonadotropic hypogonadism. J Pediatr Endocrinol Metab 27: 343-347, 2014.
- 20 Young J, Xu C, Papadakis GE, Acierno JS, Maione L, Hietamäki J, Raivio T and Pitteloud N: Clinical management of congenital hypo-
- gonadotropic hypogonadism. Endocr Rev 40: 669-710, 2019.
 21. Seminara SB, Achermann JC, Genel M, Jameson JL and Crowley WF Jr: X-linked adrenal hypoplasia congenita: A mutation in DAX1 expands the phenotypic spectrum in males and females. J Clin Endocrinol Metab 84: 4501-4509, 1999.
- 22. Merke DP, Tajima T, Baron J and Cutler GB Jr: Hypogonadotropic hypogonadism in a female caused by an X-linked recessive mutation in the DAX1 gene. N Engl J Med 340: 1248-1252, 1999.
- 23. Bernard P, Ludbrook L, Queipo G, Dinulos MB, Kletter GB, Zhang YH, Phelan JK, McCabe ER, Harley VR and Vilain E: A familial missense mutation in the hinge region of DAX1 associated with late-onset AHC in a prepubertal female. Mol Genet Metab 88: 272-279, 2006.
- 24. Park SY, Meeks JJ, Raverot G, Pfaff LE, Weiss J, Hammer GD and Jameson JL: Nuclear receptors Sf1 and Dax1 function cooperatively to mediate somatic cell differentiation during testis development. Development 132: 2415-2423, 2005.
- 25. Bergadá I, Andreone L, Bedecarrás P, Ropelato MG, Copelli S, Laissue P, Rey RA and Campo S: Seminiferous tubule function in delayed-onset X-linked adrenal hypoplasia congenita associated with incomplete hypogonadotrophic hypogonadism. Clin Endocrinol (Oxf) 68: 240-246, 2008.
- 26. Frapsauce C, Ravel C, Legendre M, Sibony M, Mandelbaum J, Donadille B, Achermann JC, Siffroi JP and Christin-Maitre S: Birth after TESE-ICSI in a man with hypogonadotropic hypogonadism and congenital adrenal hypoplasia linked to a DAX-1 (NR0B1) mutation. Hum Reprod 26: 724-728, 2011.



COSE This work is licensed under a Creative Commons Attribution-NonCommercial-NoDerivatives 4.0 International (CC BY-NC-ND 4.0) License.