

Citation: Zhang W, He W, Shi Y, Gu H, Li M, Liu Z, et al. (2016) High Expression of KIF20A Is Associated with Poor Overall Survival and Tumor Progression in Early-Stage Cervical Squamous Cell Carcinoma. PLoS ONE 11(12): e0167449. doi:10.1371/journal.pone.0167449

Editor: William B. Coleman, University of North Carolina at Chapel Hill School of Medicine, UNITED STATES

Received: August 11, 2016

Accepted: November 14, 2016

Published: December 12, 2016

Copyright: © 2016 Zhang et al. This is an open access article distributed under the terms of the Creative Commons Attribution License, which permits unrestricted use, distribution, and reproduction in any medium, provided the original author and source are credited.

Data Availability Statement: All relevant data are within the manuscript and its Supporting Information file.

Funding: The authors received no specific funding for this work.

Competing Interests: The authors have declared that no competing interests exist.

RESEARCH ARTICLE

High Expression of KIF20A Is Associated with Poor Overall Survival and Tumor Progression in Early-Stage Cervical Squamous Cell Carcinoma

Weijing Zhang¹[©], Weiling He²[©], Yongjie Shi³[©], Haifeng Gu¹, Min Li¹, Zhimin Liu¹, Yanling Feng¹, Nianzhen Zheng⁴, Chuanmiao Xie¹*, Yanna Zhang¹*

1 Sun Yat-Sen University Cancer Center, State Key Laboratory of Oncology in South China, Collaborative Innovation Center for Cancer Medicine, Guangzhou, People's Republic of China, 2 Department of Gastrointestinal Surgery, The First Affiliated Hospital of Sun Yat-Sen University, GuangZhou, People's Republic of China, 3 Department of Clinical Examination, The Second Affiliated Hospital of Guangzhou Medical University, Guangzhou, People's Republic of China, 4 Eight-year program, Zhongshan Medical School, Sun Yat-Sen University, Guangzhou, People's Republic of China

So These authors contributed equally to this work.

* xiechm@sysucc.org.cn (CX); zhangyn@sysucc.org.cn (YZ)

Abstract

Background

The kinesin family member 20a (KIF20A) protein has been implicated in the development and progression of many human cancers; however, its precise function and role in cervical cancer remain largely unclear. This study aimed to investigate the expression profile and prognostic value of KIF20A in patients with early-stage cervical squamous cell carcinoma.

Methods

We examined the mRNA and protein levels of KIF20A in eight cervical cancer cell lines and eight paired cervical cancer samples, compared with normal cervical epithelial cells and adjacent normal cervical tissues, respectively. Immunohistochemistry was performed to detect the expression of KIF20A in paraffin-embedded specimens from 169 early-stage cervical squamous cell carcinoma patients. Statistical analyses were applied to analyze the association between KIF20A expression and clinical variables, as well with patient survival.

Results

The mRNA and protein expression levels of KIF20A were significantly elevated in cervical cancer cell lines and lesions compared with normal cells and corresponding normal tissues (P < 0.05). Immunohistochemistry analysis in 169 cervical cancer cases revealed that increased KIF20A expression was strongly associated with human papillomavirus (HPV) infection (P = 0.008), clinical stage (P = 0.001), tumor recurrence (P = 0.016), vital status (P < 0.001), the property of the surgical margin (P = 0.032), the lymphovascular space involvement (P = 0.014), and pelvic lymph node metastasis (P = 0.001). The overall survival and disease-free survival of patients with high levels of KIF20A expression were significantly

poorer than those with low KIF20A expression. KIF20A was an independent survival prognostic factor, as evidenced by univariate and multivariate analysis.

Conclusions

Our results illustrate that elevated KIF20A expression correlates with HPV infection, clinical stage, tumor recurrence, lymphovascular space involvement, pelvic lymph node metastasis, and poor outcome in early-stage cervical squamous cell carcinoma patients. KIF20A aberrant expression is a novel independent unfavorable prognostic factor and may present a potential therapeutic target for cervical cancer.

Introduction

Cervical cancer is the third most common cancer in women worldwide and accounts for the death of ~20 million women per year [1], with cervical squamous cell carcinoma (SCC) accounting for ~85–90% of all cervical cancer cases [2]. Persistent infection with high-risk human papillomavirus (HPV) types is the major causative agent of cervical cancer [3]. Standard treatments include surgical resection, chemotherapy, and radiotherapy, which are administered according to the clinical stage [5]. More recently, advances in early detection methods and preventative treatments, such as the Pap smear screening program and the HPV vaccine, have improved the prognosis of patients with cervical cancer [4]. Despite this, the clinical outcome of a large number of cervical cancer patients remains unsatisfactory as a result of tumor recurrence and metastasis [6].

Pathological factors including tumor diameter, pelvic lymph node metastasis (PLNM), lymph vascular space invasion, depth of the stromal invasion, and parametral extension have been implicated in the prognosis of cervical cancer patients [7]. While many novel oncogenes (such as *URG4*, *CISD2*, *C14ORF166*, and *B3GNT3*) are associated with the progression and prognosis of cervical cancer [8–11], they are not sufficient or accurate enough to predict patient prognosis. Thus, novel molecular biomarkers are required to predict the prognosis of patients with cervical SCC.

One potential biomarker for cervical SCC is the kinesin family member 20a (KIF20A) protein. KIF20A is 890 amino acid microtubule-associated motor protein responsible for intracellular organelle transport and cell division [12]. KIF20A, also known as RAB6KIFL/MKlp2, was first identified as localizing to the Golgi apparatus, where it was involved in the dynamics of this organelle [13]. Since then, KIF20A has been implicated in mitosis, cell adhesion, spreading, migration, and proliferation[14–21]. In addition, recent studies suggest that KIF20A is involved in tumor progression and angiogenesis [16–18,22–30].

With regards to its role in tumorigenesis, KIF20A has been shown to be essential for chromosome segregation and mitosis in breast cancer, and KIF20A expression correlates with poor disease-free survival (DFS) in patients with ER-positive breast cancer [16, 22]. Similarly, studies have implicated KIF20A expression in pancreatic cancer [17, 23], human bladder tumors [25, 26], gastric tumors [27], head and neck malignant tumors [29], and lung cancers [30]. Moreover, KIF20A contributes to both normal and pathologic hepatocyte proliferation, and is linked to tumor aggressiveness in human hepatocellular carcinomas [18]. In addition, decreased levels of endogenous KIF20A in pancreatic ductal adenocarcinoma cells altered the subcellular localization of the DLG5 protein (a scaffolding molecule involved in cell-cell contact) from the cytoplasmic membranes to the cytoplasm, resulting in drastically attenuated

Characteristic	Number of cases (%) (%)
Age (years)	
≤46	86 (50.9)
>46	83 (49.1)
FIGO stage	
IB1	74 (43.8)
IB2	25 (14.8)
IIA1	52 (30.8)
IIA2	18 (10.6)
Tumor size (cm)	
<4	129 (76.3)
≥4	40 (23.7)
Squamous cell carcinoma antig	
 ≤1.5	80 (47.3)
	89 (52.7)
HPV Infection	
No	33 (19.5)
Yes	136 (80.5)
Pelvic lymph node metastasis	
No	121 (71.6)
Yes	48 (28.4)
Tumor recurrence	
No	155 (91.7)
Yes	14 (8.3)
Vital status (at last follow-up)	
Alive	141 (83.4)
Dead	28 (16.6)
Differentiation grade	
G1	53 (31.4)
G2	101 (59.7)
G3	15 (8.9)
Myometrium invasion	
<1/2	64 (37.9)
>1/2	105 (62.1)
Property of surgical margin	100 (02.1)
No	156 (92.3)
Yes	13 (7.7)
Infiltration of parauterine organ	
No	160 (94.7)
Yes	9 (5.3)
Lymphovascular space involver	
No	142 (84.0)
Yes	27 (16.0)
	27 (10.0)
Chemotherapy	82 (49 5)
No Yes	82 (48.5)
	87 (51.5)
Radiotherapy	160 (05 0)
No	162 (95.9)
Yes	7 (4.1)

 Table 1. Clinicopathological characteristics and tumor expression of KIF20A in patients with earlystage cervical squamous cell carcinoma.

(Continued)

 Table 1. (Continued)

Characteristic	Number of cases (%) (%)	
Concurrent chemotherapy a	d radiotherapy	
No	153 (90.5)	
Yes	16 (9.5)	
Expression of KIF20A		
Low or none	110 (65.1)	
High	59 (34.9)	

doi:10.1371/journal.pone.0167449.t001

pancreatic cancer cell growth [24]. Furthermore, KIF20A is suggested to be a novel melanoma-associated antigen, and a potential diagnostic and prognostic marker of melanoma [28]. However, to date, few researchers have reported the role of KIF20A in cervical SCC.

The purpose of this study was to examine the expression pattern of KIF20A in cervical cell lines and human cervical SCC specimens. We further explored the association of KIF20A expression with the clinicopathological features in early-stage cervical SCC and its relationship with patient survival.

Methods

Ethics statement

Prior to the study, informed consent was obtained from all participants and ethical approval was obtained from the Research Ethics Committee of the Sun Yat-Sen University Cancer Center. In detail, all patients were informed that specimens which obtained from them would be used in different kinds of scientific studies in our hospital before their operations. Then they signed their written consents. Moreover, the ethics committees of Sun yat-sen University Cancer Center have approved this consent procedure.

Cell lines

Eight human cervical cancer cell lines (HeLa, ME-180, HeLa229, SiHa, CasKi, HCC94, MS751, C33A) were provided by the ATCC Cell Biology Collection. They were maintained in RPMI-1640 medium (GIBCO BRL), which was supplemented with 10% fetal bovine serum (HyClone Laboratories, Logan, UT) and 1% antibiotics (100 U/ml penicillin and 100 µg/ml streptomycin), in the Department of Experimental Research. A primary culture of normal cervical epithelial cells was obtained from a biopsy of non-cancerous cervical epithelium and was grown in complete Keratinocyte SFM medium (Invitrogen, Carlsbad, CA, USA). Cell cultures were maintained at 37°C with 5% CO2, and the medium was renewed every 2–3 days.

Patient and tissue specimens

Eight pairs of cervical SCC specimens and matched tumor-adjacent morphologically normal samples were obtained from the resection tissues of cervical cancer patients treated by radical hysterectomy and lymphadenectomy at the Sun Yat-Sen University Cancer Center in 2015. Patients did not receive immunotherapy, chemotherapy, or radiation before the surgery. The tissues were immediately snap-frozen in liquid nitrogen and stored at -80°C until use for investigation purposes.

In this study, a collection of 169 cervical SCC and their matched adjacent tissues were obtained from the archives of Department of Pathology of Sun Yat-Sen University Cancer Center from 2007 to 2010, and then used for immunohistochemistry (IHC) staining.

Clinicopathological information assessed included: age, tumor stage, tumor size, SCC antigen (SCC-Ag), HPV infection, PLNM, tumor recurrence, vital status, differentiation grade, myometrium invasion, property of surgical margin, infiltration of parauterine organ, lymphovascular space involvement, chemotherapy, radiation and concurrent chemotherapy, and radiotherapy. They were collected from patients' medical records and are summarized in Table 1 and S1 Table. Our hospital used polymerase chain reaction detection of HPV to determine the pre-operative high risk TYPES of human papillomavirus infection results of patients. The tests detected 13 high risk TYPES of human papillomavirus, including HPV16,18,31,33,35,39,45,51,52,56,58,59 and 68. And the normal range of the HPV testing results is from 0.00-1.00. Patients with results more than 1 will be classified as groups infected with one or more types of these 13 high-risk types of HPVs. And they were separated into group "HPV infection(+)". Patients with results less than 1 were separated into group "HPV infection(-)". In our study, 136 cervical cancer patients showed HPV infection(+), while 33 cervical cancer patients were HPV infection(-). The tumor stages of all the patients were defined according to the International Federation of Gynecologists and Obstetricians (FIGO) staging system [31]. Histological type and grade were diagnosed according to the World Health Organization (WHO) criteria [32]. None of the patients received chemotherapy, radiotherapy or immunotherapy before the surgery. Patients who died from unknown causes or in an emergency were excluded from this study. The 169 patients were in IB1-IIA2 stage of cervical SCC and all received a radical hysterectomy and lymphadenectomy. The median age of the cervical cancer patients was 46 years, ranging from 23 to 68 years. Patients were followed up regularly in the clinic. In accordance with our treatment guidelines in clinic, high-risk factors of cervical cancer included PLNM, positive surgical margin, positive lymphovascular space involvement, deep stromal invasion, positive parametrial involvement, high differentiation grade, and large tumor size (>4 cm). Patients with any of high-risk factors received postoperative chemotherapy and/or radiotherapy. In detail, patients with only deep stromal invasion or positive surgical margins received radiotherapy while patients with only lymphovascular space involvement, high differentiation grade, or large tumor size (>4cm) received chemotherapy.

Quantitative and real-time RT-PCR analysis

Total RNA from cultured cell lines and eight surgically dissected tumor and matched tumoradjacent tissues was isolated using the Trizol reagent (Invitrogen, Carlsbad, CA) as per manufacturer's instructions. Agilent Bioanalyzer 2100 was used to evaluate the RNA quality (RIN: 2.4-8.8; median 5.9). For PCR-mediated synthesis and amplification of KIF20A cDNA, an initial amplification reaction using KIF20A-specific primers was performed with a denaturation step at 95°C for 10 min, followed by 30 denaturation cycles at 95°C for 60 s, primer annealing at 55°C for 30 s, and primer extension at 72°C for 30 s. A final extension at 72°C for 5 min was carried out before the reaction was stopped and stored at 4°C on completion of the cycling steps. KIF20A-specific primers were designed using the Primer Express v 2.0 software (Applied Biosystems) as follows: forward 5' -TAACAAGGGCCTAACCCTCA-3' and reverse 5' -TGCTCTGTCGTCTCTACCTCC-3'. To control the variability in expression levels, expression data of KIF20A were normalized to the expression of the housekeeping gene, GADPH. Primers for GADPH were 5' -TTGAGGTCAATGAAGGGGTC-3' and 5' -GAAGGTGAAGGT CGGAGTCA-3'. Quantitative RT-PCR was performed in a total volume of 10 μ l using the Light-Cycler 480 instrument (Roche Diagnostics, Penzberg, Germany) with the following conditions: 95°C for 5 min, followed by 45 cycles of 95°C for 30 s, 55°C for 30 s, and 72°C for 15 s, and a final extension step of 72°C for 5 min. The relative quantitative value was expressed by

the 2- $\Delta\Delta$ Ct method, where Ct represents the threshold cycle for each transcript. All samples were analyzed in triplicate in three independent experiments.

Western blot analysis

Total protein from the cervical tissues and cell lines were extracted with cell lysis buffer, and the protein concentration was quantified using an Enhanced BCA Protein Assay Kit. Western blots were performed according to standard methods in our previous publication [33]. Briefly, we separated equal amounts of protein samples (30 μ g) on 9% SDS polyacrylamide gels and transferred them to PVDF membranes (Immobilon P, Millipore, Bedford, MA). Anti-KIF20A rabbit polyclonal (1:1000, Thermo) and anti-Rabbit (1:2000, Santa Cruz Biotechnology, Santa Cruz, CA) antibodies were used to detect KIF20A protein. After detection, the blotted membranes were stripped, and anti- α -Tubulin was detected using a mouse monoclonal antibody (1:2000, Sigma). The secondary antibody (anti-mouse antibody, Santa Cruz Biotechnology, Santa Cruz, CA) was diluted 1:2000 in both samples. KIF20A signals were visualized on X-ray film using enhanced chemiluminescence (Amersham; Buckinghamshire, UK).

Immunohistochemical assessment

All paraffin-embedded cervical cancer tissues and surrounding non-tumor tissues from 169 early-stage cervical SCC patients were cut into 4-µm-thick serial sections. The procedures of immunohistochemical (IHC) staining were carried out with standard protocols [33]. In detail, paraffin tissue slides (4 µm) were dried at 60°C for 1 h, deparaffinized for 10 min in xylene (twice), and rehydrated through a series of incubations in graded ethanol solutions (100%, 100%, 95%, 90%, and 80%) for 5 min, respectively. Endogenous peroxidase activity was blocked with 3% hydrogen peroxide in methanol for 15 min at room temperature to quench endogenous peroxidase activity. Following this, all deparaffinized sections were immersed and boiled in buffered ethylenediaminetetraacetic acid (pH 8.0) for 2 min in a pressure cooker to retrieve antigen, and then cooled to room temperature. After that, sections were immersed with 1% bovine serum albumin (BSA) to avoid the non-specific binding. Subsequently, the slides were immunostained with a primary antibody against KIF20A (Thermo, USA) diluted at 1:100 at 4°C overnight in a moist chamber. Phosphate buffered saline (PBS) was used as a negative control. After washing with PBS buffer, the slides were incubated with prediluted anti-rabbit secondary antibody (Abcam) and then incubated with streptavidin-horseradish-peroxidase complex (Abcam). The tissue sections were immersed in 3-amino-9-ethylcarbazole, counterstained with 10% Mayer's haematoxylin, dehydrated and mounted in Crystal Mount. For visualization, tissue slides were stained with DAB (3,3-diaminobenzidine) for 1 min at room temperature. Finally, sections were counterstained with hematoxylin, dehydrated, and mounted.

The sections were reviewed and scored independently by two observers (pathologists) who were blinded to knowledge of the clinicopathological data. To evaluate IHC expression of KIF20A, we applied a scoring system based on multiplying the proportion of positively stained tumor cells and the intensity of staining. The staining intensity (SI) was graded according to the following criteria: 0, no staining; 1, weak staining; 2, modest staining; and 3, strong staining. The proportion of positive tumor cells was scored as follows: 0 (no positive tumor cells); 1 (<10% positive tumor cells); 2 (10–50% positive tumor cells); 3 (51–80% positive tumor cells), and 4 (>80% positive tumor cells). The slides were rescored if the difference between the two pathologist's scores was >3. In the statistical analysis, a final staining score equal or less than 4 was used to categorize tumors with low KIF20A expression, and a score equal or more than 6 was used for high KIF20A expression.

Statistical analysis

All calculations were carried out using SPSS version 18.0 (SPSS Inc., Chicago, IL, USA). We assessed the relationship between KIF20A expression with clinical and histomorphological characteristics by the Chi-square test or Fishers' exact test. The overall survival (OS) and DFS curves in association with KIF20A expression were plotted using Kaplan-Meier method and the difference between the groups was tested by log-rank test. Multivariate analysis was conducted independently for each biomarker including only significant clinical/histomorphological factors from the univariate analysis. Univariate and multivariate survival analyses were conducted using the Cox regression model. All *P*-values were two-sided, and statistical significance was set at a value of P < 0.05.

Results

KIF20A is overexpressed in human cervical cancer

All eight cervical cancer cell lines exhibited significantly elevated protein and mRNA (up to 5-fold) levels of KIF20A compared with normal cervical epithelial cells (P < 0.05; Fig 1). KIF20A expression was also significantly higher in the eight human cervical cancer tissues compared with the paired attached non-cancerous cervical tissues at both the transcriptional (up to 9-fold) and translational levels (P < 0.05; Fig 2A and 2B). In agreement with the result of the Western blot analysis and real-time RT-PCR assay, IHC analysis indicated aberrant expression of the KIF20A protein in early-stage cervical SCC lesions (Fig 2C).

Upregulation of KIF20A is associated with clinicopathological parameters of early-stage cervical SCC

In this study, 169 paraffin-embedded cervical early-stage SCC tissue specimens were obtained for IHC analysis. The relationships between KIF20A protein expression in cervical SCC patients and several clinicopathological variables are summarized in Tables 2 and 3. KIF20A staining was mainly observed in the cytoplasm and rarely in the nucleus of epithelial cells (Fig 3A). Following IHC staining, KIF20A expression was assessed as positive in 59/169 (34.9%) cases, and weakly positive or negative in 110 cases (65.1%). Notably, the staining of KIF20A protein in most cancerous lesions in the primary cervical tumors was statistically higher than that in the surrounding adjacent normal cervical regions. Moreover, the KIF20A protein expression was generally negative in normal cervical tissues, weak in stage IB1 and IB2 cervical SCC tissues, and strong in stage IIA1 and IIA2 cervical SCC tissues. A significant positive correlation between KIF20A protein staining and tumor grades was observed (P < 0.05, Fig 3A).

Chi-squared test and Fisher's exact test were conducted to detect the associations among the protein expression levels of KIF20A protein and the clinical features of early-stage cervical SCC patients (Table 2). Analysis of the 169 early-stage cervical SCC samples indicated that KIF20A protein expression was markedly correlated with HPV infection (P = 0.008), FIGO stage (P = 0.001), tumor recurrence (P = 0.016), vital status (P < 0.001), the property of the surgical margin (P = 0.032), lymphovascular space involvement (P = 0.014), and PLNM (P = 0.001; Table 2). No significant difference between KIF20A protein expression and other clinicopathological features, such as age, SCC-Ag, tumor size, differentiation grade, myometrium invasion, or infiltration of the parauterine organ was observed (P > 0.05; Table 2). Patients with increased KIF20A protein expression showed no obvious tendency to receive chemotherapy, radiation and concurrent chemotherapy, or radiotherapy. Association coefficient analyses were performed to reveal the correlation between KIF20A protein expression



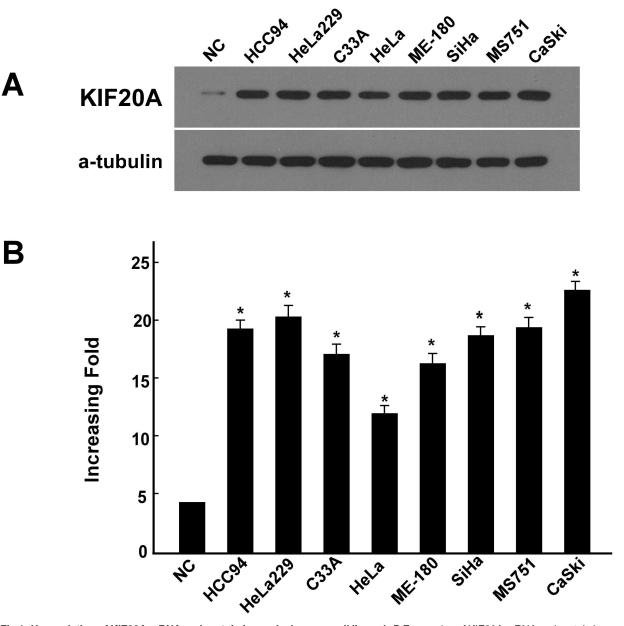

Fig 1. Upregulation of KIF20A mRNA and protein in cervical cancer cell lines. A, B Expression of KIF20A mRNA and protein in cervical cancer cell lines (HeLa, ME-180, HeLa229, SiHa, CasKi, HCC94, MS751, C33A) and normal cervical cell lines were examined by Western blotting (A) and qPCR (B). Expression levels were normalized against α -Tubulin and GAPDH respectively. Error bars represent the standard deviation of the mean (SD) calculated from three parallel experiments. *P < 0.05.

doi:10.1371/journal.pone.0167449.g001

levels and clinicopathological parameters, and the results were consistent with the above mentioned data (Table 3).

Aberrant KIF20A protein expression is correlated with poor prognosis of patients with early-stage cervical SCC

We further analyzed the impact of KIF20A protein overexpression on OS. Kaplan–Meier survival analysis and log-rank test were applied to investigate whether patients with KIF20A-positive samples had a poorer survival rate than those patients with KIF20A-negative samples.

Α Patient 1 Patient 2 Patient 3 Patient 4 Patient 5 Patient 6 Patient 7 Patient 8 ANT Т ANT Т ANT т ANT Т ANT T ANT Т ANT T ANT т KIF20A **α-Tubulin** B 10 8 Increasing Fold 6 4 2 2 3 5 6 7 1 4 8 **Patient** С Patient 3 Patient 1 Patient 2 Patient 4 ANT ANT ANT Patient 6 Patient 5 Patient 7 Patient 8 ANT ANT ANT ANT

Fig 2. Aberrant expression of KIF20A mRNA and protein in early-stage cervical squamous cell carcinoma tissues. (A) Representative images of western blotting analyses of KIF20A protein expression in eight matched pairs of cervical cancer tissue samples (T) and adjacent noncancerous tissues (ANT). α -Tubulin was used as the loading control. (B) The average T/ANT ratios of KIF20A mRNA expression in the paired cervical cancer (T) and adjacent noncancerous tissue sections (ANT) were quantified using qPCR and normalised against GAPDH. The error bars represent the standard deviation of the mean (SD), which was calculated from three parallel experiments. (C) Immunohistochemical staining of KIF20A protein in eight pairs of matched early-stage cervical squamous cell carcinoma tissues. *P < 0.05.

doi:10.1371/journal.pone.0167449.g002

PLOS ONE

Table 2. Correlation between KIF20A protein expression and the clinicopathologic features of patients with early-stage cervical squamous cell carcinoma.

Characteristic		Total		KIF20A	Chi-squared test P-		
			No or weak expression	Moderate or strong expression	value	value	
Age (years)	≤46	86	60 (35.5)	26 (15.4)	0.194	0.202	
	>46	83	50 (29.6)	33 (19.5)			
HPV infection	No	33	28 (16.6)	5 (3.0)	0.008	0.008	
	Yes	136	82 (48.5)	54 (31.9)			
FIGO stage	IB1	74	60 (35.5)	14 (8.3)	0.001	-	
	IB2	25	16 (9.5)	9 (5.3)			
	IIA1	52	25 (14.8)	27 (16.0)			
	IIA2	18	9 (5.3)	9 (5.3)			
Squamous cell carcinoma antigen	≤1.5	80	58 (34.3)	22 (13.0)	0.055	0.075	
(ng/ml)	>1.5	89	52 (30.8)	37 (21.9)			
Tumor size (cm)	<4	129	89 (52.7)	40 (23.7)	0.056	0.061	
	≥4	40	21 (12.4)	19 (11.2)			
Tumor recurrence	No	155	105 (62.1)	50 (29.6)	0.016	0.021	
	Yes	14	5 (3.0)	9 (5.3)			
/ital status (at last follow-up)	Alive	141	101 (59.8)	40 (23.7)	<0.001	<0.001	
	Dead	28	9 (5.3)	19 (11.2)			
Differentiation grade	G1	53	34 (20.1)	19 (11.2)	0.445	-	
	G2	101	64 (37.9)	37 (21.9)			
	G3	15	12 (7.1)	3 (1.8)			
Chemotherapy	No	82	53 (31.4)	29 (17.2)	0.904	1.000	
	Yes	87	57 (33.7)	30 (17.7)	0.904		
Radiotherapy	No	162	106 (62.7)	56 (33.1)	0.652	0.696	
	Yes	7	4 (2.4)	3 (1.8)			
Concurrent chemotherapy and	No	153	101 (59.8)	52 (30.8)	0.436	0.425	
radiotherapy	Yes	16	9 (5.3)	7 (4.1)			
Myometrium invasion	<1/2	64	45 (26.6)	19 (11.2)	0.266	0.319	
	≥1/2	105	65 (38.5)	40 (23.7)			
Property of surgical margin	No	156	98 (58.0)	58 (34.3)	0.032	0.035	
	Yes	13	12 (7.1)	1 (0.6)			
nfiltration of parauterine organ	No	160	104 (61.5)	56 (33.1)	0.919	1.000	
	Yes	9	6 (3.6)	3 (1.8)			
Lymphovascular space	No	142	98 (58.0)	44 (26.0)	0.014	0.026	
nvolvement	Yes	27	12 (7.1)	15 (8.9)			
Pelvic lymph node metastasis	Absent	121	88 (52.1)	33 (19.5)	0.001	0.001	
-	Present	48	22 (13.0)	26 (15.4)			

doi:10.1371/journal.pone.0167449.t002

PLOS ONE

Using the log-rank test, we revealed that the survival time was markedly different between these two groups. Kaplan-Meier analysis demonstrated that KIF20A-positive patients exhibited significantly reduced OS (log-rank, P < 0.001) and DFS (log-rank, P = 0.007) times than KIF20A-negative patients (Fig 3B and 3C). The cumulative 5-year survival rate was 65.2% in patients with a high level of KIF20A expression, compared with the 92.1% (P < 0.001) in their counterparts. These results indicate that upregulation of KIF20A protein expression was correlated with strongly poorer prognosis compared with those exhibiting low KIF20A expression (P < 0.001).



Table 3. Correlation between KIF20A protein expression and the clinicopathological characteristics of patients with early-stage cervical squa-	
mous cell carcinoma.	

Variable	KIF20A protein expression				
	Spearman's correlation coefficient	P-value			
Age	0.100	0.196			
HPV infection	0.204	0.008			
FIGO Stage	0.305	<0.001			
Pelvic lymph node metastasis	0.254	0.001			
Squamous cell carcinoma antigen	0.147	0.056			
Tumor size	0.147	0.056			
Recurrence	0.185	0.016			
Vital status	0.308	<0.001			
Differentiation grade	-0.049	0.525			
Survival time	-0.147	0.056			
Chemotherapy	-0.009	0.905			
Radiotherapy	0.035	0.655			
Concurrent chemotherapy and radiotherapy	0.060	0.439			
Myometrium invasion	0.086	0.269			
Property of surgical margin	-0.165	0.032			
Infiltration of parauterine organ	-0.008	0.919			
Lymphovascular space involvement	0.189	0.014			

doi:10.1371/journal.pone.0167449.t003

The prognostic value of different levels of KIF20A protein expression was also explored when stratifying the early-stage cervical SCC patients according to their age, HPV infection, FIGO stage, PLNM, SCC-Ag, tumor size, differentiation grade, chemotherapy, radiotherapy, concurrent chemotherapy and radiotherapy, myometrium invasion, the property of the surgical margin, infiltration of the parauterine organ, and lymphovascular space involvement. Expression of KIF20A protein was strongly associated with the OS duration of patients with age >46 years (log-rank test, P = 0.022, Fig 4A), with age \leq 46 years (log-rank test, P = 0.001, Fig 4B), with FIGO stage IB1–IB2 (log-rank test, P = 0.009, Fig 4C), with FIGO stage IIA1– IIA2 (log-rank test, P = 0.020, Fig 4D), with tumor size ≥ 4 cm (log-rank test, P = 0.047, Fig 4E), with tumor size <4 cm (log-rank test, P < 0.001, Fig 4F), with SCC-Ag >1.5 ng/ml (logrank test, P < 0.001, Fig 4G), with HPV infection (log-rank test, P < 0.001, Fig 4H), with PLNM (log-rank test, P = 0.044, Fig 4I), without PLNM (log-rank test, P = 0.028, Fig 4I), with histological differentiation grade 1-2 (log-rank test, P < 0.001, Fig 4K), with histological differentiation grade 2–3 (log-rank test, P = 0.004, Fig 4L), with myometrium invasion $\geq 1/2$ (logrank test, P = 0.003, Fig 5A), with myometrium invasion < 1/2 (log-rank test, P = 0.007, Fig 5B), without the property of the surgical margin (log-rank test, P < 0.001, Fig 5C), without infiltration of the parauterine organ (log-rank test, P < 0.001, Fig 5D), without lymphovascular space involvement (log-rank test, P < 0.001, Fig 5E), with chemotherapy (log-rank test, P = 0.010, Fig 5F), without chemotherapy (log-rank test, P = 0.010, Fig 5G), without radiotherapy (log-rank test, P < 0.001, Fig 5H), and without concurrent chemoradiotherapy (log-rank test, *P* < 0.001, Fig 5I).

Univariate Cox regression analysis revealed that clinical variables, including upregulation of KIF20A protein (P < 0.001), PLNM (P < 0.001), SCC-Ag (P = 0.003), and tumor recurrence (P < 0.001) were significantly correlated with OS (Table 4). Following this, in the multivariate analysis, KIF20A protein overexpression (P = 0.032; RR = 2.557, 95% CI: 1.086–6.021), PLNM (P = 0.025; RR = 2.509, 95% CI: 1.124–5.601), SCC-Ag (P = 0.020, RR = 3.175, 95% CI: 1.199–

Α

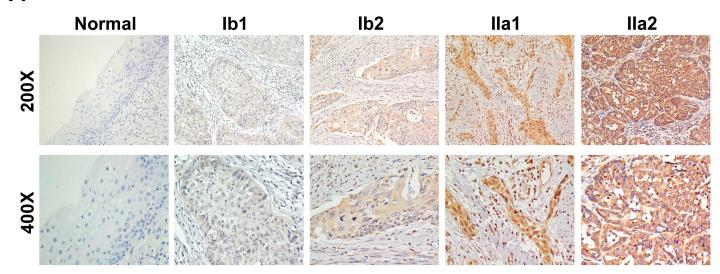

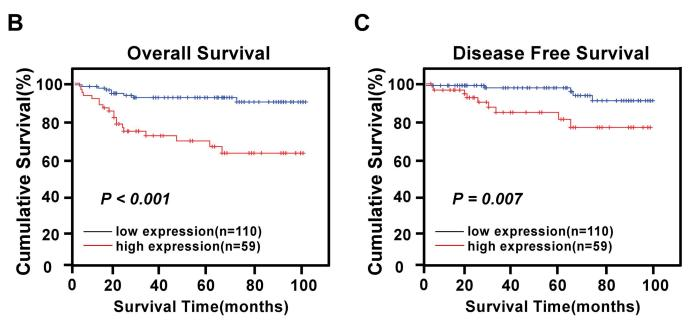

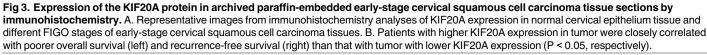

doi:10.1371/journal.pone.0167449.g003

8.408), and tumor recurrence (P = 0.014, RR = 2.951, 95% CI: 1.249–6.974) remained independent poor prognostic factors for OS in the early-stage cervical SCC patients (Table 4).

Discussion

This is the first study to explore the KIF20A expression pattern and its association with the clinicopathological features of early-stage cervical SCC. We found that KIF20A expression is

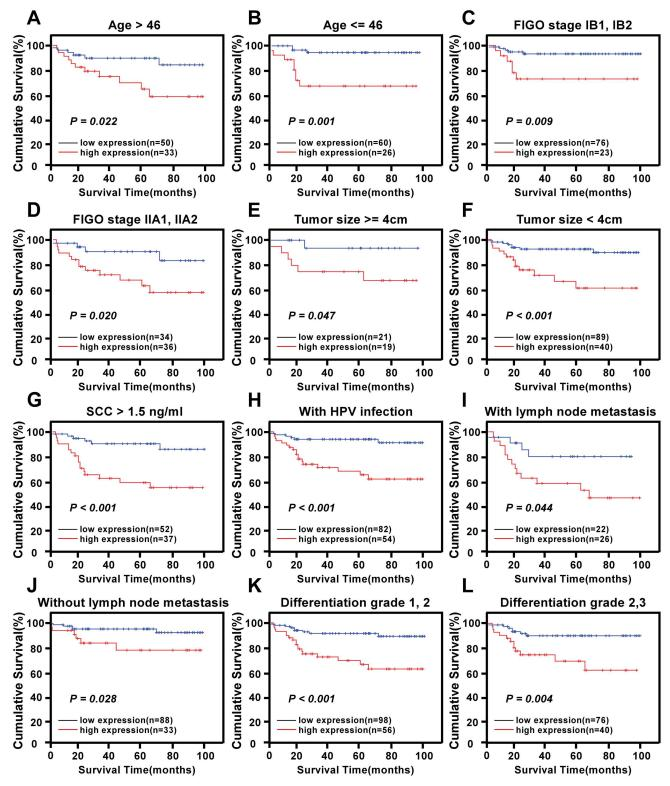

Fig 4. Kaplan-Meier curves of univariate analysis data (log-rank test) in select patient subgroups. Survival curves for the patients (A) with age > 46 years, (B) with age \leq 46 years, (C) at stages IB1-IB2, (D) at stages IIA1-IIA2, (E) with tumor size \geq 4cm, (F) with tumor size < 4cm, (G) with SCC > 1.5ng/ml, (G) with HPV infection, (H) with lymph node metastasis, (I) without lymph node metastasis, (J) at differentiation grade 1,2, (K) at differentiation grade 2,3.(P < 0.05, respectively).

doi:10.1371/journal.pone.0167449.g004

PLOS ONE

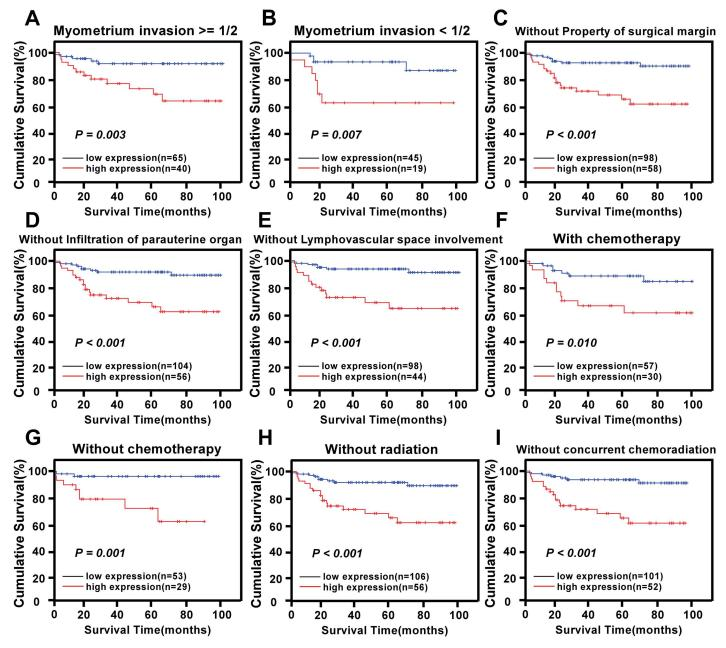

Fig 5. Survival curves for the patients in select patient subgroups (log-rank test). OS rates for patients (A) with myometrium $\geq 1/2$, (B) with myometrium<1/2, (C) without property of surgical margin, (D) without infiltration of parauterine organ, (E) without lymphovascular space involvement, (F) with chemotherapy, (G) without chemotherapy, (H) without radiation, (I) without concurrent chemoradiation.(P < 0.05, respectively).

doi:10.1371/journal.pone.0167449.g005

PLOS ONE

upregulated at both the transcriptional and translational levels in human cervical cancer. This upregulation was significantly correlated with the following factors in cervical cancer patients: HPV infection, FIGO stage, tumor recurrence, vital status, the property of the surgical margin, lymphovascular space involvement, and PLNM. Furthermore, survival analysis revealed that expression of the KIF20A protein was an independent novel biomarker associated with poorer survival outcomes in cervical cancer patients.



	Univariate analysis			Multivariate analysis		
	No. of patients	P	Regression coefficient(SE)	Ρ	Relative risk	95% confidence interval
Pelvic lymph node metastasis		< 0.001	1.465 (0.387)	0.025	2.509	1.124–5.601
Absent	121					
Present	48					
Squamous cell carcinoma antigen (ng/ml)		0.003	1.480 (0.494)	0.020	3.175	1.199–8.408
≤1.5	80					
>1.5	89					
KIF20A		< 0.001	1.487 (0.405)	0.032	2.557	1.086–6.021
Low expression	110					
High expression	59					
Recurrence		< 0.001	1.686 (0.420)	0.014	2.951	1.249–6.974
No	155					
Yes	14					

Table 4. Univariate and multivariate analyses of prognostic factors in early-stage cervical squamous cell carcinoma using a Cox-regression model.

doi:10.1371/journal.pone.0167449.t004

Our results are in agreement with previous studies, which demonstrate KIF20A is overexpressed at both the mRNA and protein levels in several human malignant tumors, including bladder cancer, gastric cancer, pancreatic cancer, hepatocellular cancer, head and neck cancer, lung cancer, breast cancer, and melanoma [14,16–17,19–21,23,28–30,34–35]. As the proliferation and migration of pancreatic ductal adenocarcinoma cells were significantly reduced by silencing *KIF20A* [19], KIF20A has been suggested as a novel anti-cancer drug target. Yamashita et al. suggested that immunotherapy with KIF20A may be a viable therapeutic option [28]. Indeed, KIF20A-specific Type 1 helper T cell responses have been identified in head and neck malignant tumor patients [29]. Moreover, KIF20A peptides were shown to cause expansion of HLA-A2-restricted cytotoxic T cells in HLA-A2 transgenic mice without causing autoimmunity, and those T cells successfully exhibited cytotoxic responses to cancer cells expressing KIF20A [23]. Therefore, KIF20A is a promising target for peptide-based immunotherapy for the treatment of malignancies [23].

In this study, we found that KIF20A protein expression is significantly associated with a number of advanced-disease factors, which suggests that it plays an important role in carcinogenesis and aggressiveness in cervical cancer. However, its precise mechanism of action remains unclear. KIF20A may promote the motility and invasiveness of cancer cells by transporting the RNA-binding protein IGF2BP3 and its transcripts towards the cell protrusions along microtubules, as shown in pancreatic cancer cells [17]. In breast cancer, KIF20A expression was shown to modulate mitotic spindle formation and mitotic catastrophe, which is important in paclitaxel-mediated cell death and senescence [35]. Elevated levels of KIF20A have also been correlated with ANCCA (AAA nuclear co-regulator cancer associated) levels in breast cancer tumors, whose overexpression is associated with poor patient outcomes [16]. Furthermore, knockdown of KIF20A strongly impeded proliferation and induced apoptosis of both tamoxifen-sensitive and tamoxifen-resistant breast cancer cells [16]. Another study showed that KIF20A/Mklp2 inhibition interferes with in vitro angiogenesis in the absence of mitosis [20]. Dysregulation of Mad2 (mitotic arrest deficient 2) was also shown to cause cytokinesis failure by misregulating KIF20A and the chromosome passenger complex, and so contributes to chromosome instability and tumorigenesis [14]. Finally, inhibition of KIF20A specifically induced potent p53-independent apoptosis at non-DNA damaging concentrations in Ewing sarcoma cell lines [21]. Therefore, KIF20A has a diverse range of functions that may

together contribute to the increased tumorigenesis observed in patients with cervical SCC with high KIF20A expression. However, the precise mechanisms by which KIF20A impacts cervical cancer progression and patient prognosis requires further investigation.

In addition to KIF20A expression, we found that the SCC-Ag was an independent prognostic factor associated with poorer survival outcomes in cervical cancer patients. SCC-Ag has previously been identified as a tumor marker for the diagnosis and monitoring of cervical carcinoma [36], and radioimmunoassay for this antigen is potentially useful in clinical care [37]. Indeed, measurement of SCC-Ag levels in human body fluids (mainly in serum) was shown to be useful for diagnosis, therapy monitoring, and early recurrence detection of uterine cervical cancer [38]. It is reported that serum SCC-Ag levels are related to tumor stage, tumor size, depth of stromal invasion, lymph-vascular space status, parametrial involvement, and LNM status [39]. Indeed, SCC-Ag mRNA levels for the molecular diagnosis of sentinel LNM in cervical cancer more accurately identifies patients at risk for recurrence than the routine histology does [40]. Previous studies have elucidated that aberrant serum SCC-Ag can precede the clinical diagnosis of relapse in 46–92% of cases [41]. Preoperative levels of SCC-Ag are also useful for predicting the status of post-surgical high-risk factors in women with SCC of the uterine cervix who undergo radical hysterectomy [42]. Other studies indicate that the serum SCC-Ag marker is not useful for early detection for cervical cancer but is useful indicator for advanced stage and prognosis of the disease [43]. They can also be used to guide appropriate treatment choice; for example, elevated pretreatment levels of SCC-Ag indicate a poor response to neoadjuvant chemotherapy [44] and can detect disease recurrence in patients treated with concurrent chemoradiotherapy [45]. In keeping with these previous observations, our study demonstrated that serum SCC-Ag level is an independent prognostic biomarker in early-stage cervical SCC. Nonetheless, it still remains debatable whether serum SCC-Ag levels may represent a prognostic variable and be useful for earlier diagnosis of relapse [46, 47]. Other studies have found that SCC-Ag level is not an outstanding predictive biomarker for pelvic and paraaortic LNM [48]. Recently, several reports raised the issue that the cutoff levels for SCC-Ag employed in various studies are different, thus affecting the sensitivity and specificity of prediction [49]. Therefore, it is necessary to explore biomarkers other than SCC-Ag to predict clinical outcomes in patients with cervical SCC. Our findings proved that KIF20A was an independent prognostic factor associated with poorer survival outcomes in cervical SCC patients. Whether KIF20A is better than SCC-Ag to predict clinical outcomes in patients with cervical SCC needs further studies.

Our present study also showed that elevation of KIF20A protein expression is markedly correlated with HPV infection. Persistent infection (i.e., 10 to 20 years) with high-risk HPV types can progress to cervical cancer [50, 51]. In particular, the *E*6 and *E*7 HPV genes are known to be oncogenic [52]. These E6/E7 oncoproteins have been shown to upregulate A3B (a major mutagenic protein) expression in HPV-induced tumorigenesis [53]. Other proteins, such as KLF13 and DGCR8, have also been implicated in HPV-induced tumorigenesis [54, 55]. In this study, aberrant KIF20A protein expression was observed in HPV-positive cervical cancer samples (31.9%), whereas HPV-negative specimens expressed low levels of KIF20A (16.6%). Moreover, the expression of KIF20A protein was significantly associated with the OS duration of patients with HPV infection. Our results suggest that KIF20A might make the cervix more prone to HPV infection, which provides insight into the HPV-induced carcinogenesis process. Nevertheless, more extensive work needs to be carried out to determine the molecular mechanisms of the association between KIF20A expression and HPV infection.

PLNM has also been shown to be an independent prognostic parameter in cervical cancer [56]. The overall 5-year survival rate of early-stage cervical cancer patients without PLNM is 81%, while in those with PLNM it is reduced to 53% [57]. PLNM is also useful for determining

the optimal postoperative therapy (e.g., after radical hysterectomy plus lymphadenectomy, patients with PLNM should receive postoperative chemotherapy and radiation). Unfortunately, current clinical examinations (such as computed tomography or magnetic resonance imaging) show low accuracy [58], and in developing countries (such as China), the increasing costs and waiting time of these clinical examinations might delay diagnosis and treatment. Therefore, molecular markers of PLNM in cervical cancer are urgently required. The current data suggest that PLNM may act as an independent indicator of poor clinical outcomes in early-stage cervical SCC patients. In addition, high level expression of the KIF20A protein was strongly correlated with PLNM. Interestingly, KIF20A protein overexpression can serve as a good prognostic marker of poor postoperative OS for cervical cancer patients with a positive pelvic lymph node status. These demonstrations imply that KIF20A expression may help us to identify patients with PLNM, and that these patients should undergo more aggressive therapy in order to reduce cancer mortality. However, a detailed understanding of the mechanisms of KIF20A in regulating PLNM of early-stage cervical cancer is still necessary.

While the present study proved the prognostic significance of KIF20A protein expression in patients with early-stage SCC, there were some limitations, including its small sample size. Therefore, further studies with a larger sample size are needed to validate our results. It is interesting to detect the expression pattern of serum KIF20A protein or mRNA expression levels and analyze the relationship between it and clinicopathological data. Moreover, functional analysis of KIF20A protein modification during tumor proliferation and metastasis is required to provide information on its functional significance in the progression of cervical cancer.

Conclusions

In conclusion, our study suggests that the expression levels of KIF20A contribute to progression of cervical cancer. KIF20A protein expression in early-stage cervical squamous cell cancer was significantly associated with aggressive clinicopathological features and it is a good predictor for HPV infection, FIGO stage, lymphovascular space involvement, and pelvic lymph node metastasis. Furthermore, KIF20A protein was identified as an independent marker for predicting the clinical outcome of early-stage cervical squamous cell cancer patients.

Supporting Information

S1 Table. The basic clinical characteristics of all samples. (XLS)

Author Contributions

Conceptualization: CX YZ WZ. Data curation: YS WH. Formal analysis: NZ ZL. Funding acquisition: YZ CX. Investigation: YS WH. Methodology: WH HG. Project administration: YZ WZ. Resources: YZ CX. Software: YS.

Supervision: YZ.

Validation: ML YF.

Visualization: WZ.

Writing – original draft: WZ WH.

Writing – review & editing: YZ CX.

References

- Siegel R, Naishadham D, Jemal A. Cancer statistics, 2012. CA Cancer J Clin. 2012; 62: 10–29. doi: 10. 3322/caac.20138 PMID: 22237781
- Di Saia PJ, Creasman WT. Clinical Gynecologic Oncology. 6th ed. St. Louis, MO, USA: Mosby; 2002 53–112.
- Zur Hausen H. Papillomaviruses and cancer: from basic studies to clinical application. Nat Rev Cancer. 2002; 2:342–50. doi: 10.1038/nrc798 PMID: 12044010
- Richardson LA, El-Zein M, Ramanakumar AV, Ratnam S, Sangwa-Lugoma G, Longatto-Filho A, et al. HPV DNA testing with cytology triage in cervical cancer screening: Influence of revealing HPV infection status.Cancer Cytopathol. 2015 Jul 31.
- Landoni F, Sartori E, Maggino T, Zola P, Zanagnolo V, Cosio S, et al. Is there a role for postoperative treatment in patients with stage Ib2-IIb cervical cancer treated with neo-adjuvant chemotherapy and radical surgery? An Italian multicenter retrospective study. Gynecol Oncol. 2014 Mar; 132(3):611–7. doi: 10.1016/j.ygyno.2013.12.010 PMID: 24342439
- Kim HJ, Rhee WJ, Choi SH, Nam EJ, Kim SW, Kim S, et al. Clinical outcomes of adjuvant radiation therapy and prognostic factors in early stage uterine cervical cancer. Radiat Oncol J. 2015 Jun; 33(2):126–33. doi: 10.3857/roj.2015.33.2.126 PMID: 26157682
- Biewenga P, van der Velden J, Mol BW, Stalpers LJ, Schilthuis MS, van der Steeg JW, et al. Prognostic model for survival in patients with early stage cervical cancer. Cancer. 2011 Feb 15; 117(4):768–76. doi: 10.1002/cncr.25658 PMID: 20922801
- Zhang L, Huang H, Zhang L, Hou T, Wu S, Huang Q, et al. URG4 overexpression is correlated with cervical cancer progression and poor prognosis in patients with early-stage cervical cancer. BMC Cancer. 2014 Nov 26; 14:885. doi: 10.1186/1471-2407-14-885 PMID: 25427922
- Liu L, Xia M, Wang J, Zhang W, Zhang Y, He M. CISD2 expression is a novel marker correlating with pelvic lymph node metastasis and prognosis in patients with early-stage cervical cancer. Med Oncol. 2014 Sep; 31(9):183. doi: 10.1007/s12032-014-0183-5 PMID: 25134919
- 10. Zhang W, Ou J, Lei F, Hou T, Wu S, Niu C, et al. C14ORF166 overexpression is associated with pelvic lymph node metastasis and poor prognosis in uterine cervical cancer. Tumour Biol. 2015 Jul 29.
- Zhang W, Hou T, Niu C, Song L, Zhang Y.B3GNT3 Expression Is a Novel Marker Correlated with Pelvic Lymph Node Metastasis and Poor Clinical Outcome in Early-Stage Cervical Cancer. PLoS One. 2015 Dec 28; 10(12):e0144360. doi: 10.1371/journal.pone.0144360 PMID: 26709519
- Lai F, Fernald AA, Zhao N, Le Beau MM. cDNA cloning, expression pattern, genomic structure and chromosomal location of RAB6KIFL, a human kinesin-like gene. Gene. 2000 May 2; 248(1–2):117–25. PMID: 10806357
- Echard A, Jollivet F, Martinez O, Lacapere JJ, Rousselet A, Janoueix-Lerosey I, et al. (1998) Interaction of a Golgi-associated kinesin-like protein with Rab6. Science 279: 580–585 PMID: 9438855
- 14. Lee SH, McCormick F, Saya H. Mad2 inhibits the mitotic kinesin MKIp2.J Cell Biol. 2010 Dec 13; 191 (6):1069–77. doi: 10.1083/jcb.201003095 PMID: 21149564
- Reichert N, Wurster S, Ulrich T, Schmitt K, Hauser S, Probst L, et al. Lin9, a subunit of the mammalian DREAM complex, is essential for embryonic development, for survival of adult mice, and for tumor suppression.Mol Cell Biol. 2010 Jun; 30(12):2896–908. doi: 10.1128/MCB.00028-10 PMID: 20404087
- Zou JX, Duan Z, Wang J, Sokolov A, Xu J, Chen CZ, et al. Kinesin family deregulation coordinated by bromodomain protein ANCCA and histone methyltransferase MLL for breast cancer cell growth, survival, and tamoxifen resistance. Mol Cancer Res. 2014 Apr; 12(4):539–49. doi: <u>10.1158/1541-7786</u>. MCR-13-0459 PMID: 24391143

- Taniuchi K, Furihata M, Saibara T. KIF20A-mediated RNA granule transport system promotes the invasiveness of pancreatic cancer cells. Neoplasia. 2014 Dec; 16(12):1082–93. doi: 10.1016/j.neo.2014.10. 007 PMID: 25499221
- Gasnereau I, Boissan M, Margall-Ducos G, Couchy G, Wendum D, Bourgain-Guglielmetti F, et al. KIF20A mRNA and its product MKlp2 are increased during hepatocyte proliferation and hepatocarcinogenesis. Am J Pathol. 2012 Jan; 180(1):131–40. doi: 10.1016/j.ajpath.2011.09.040 PMID: 22056911
- Stangel D, Erkan M, Buchholz M, Gress T, Michalski C, Raulefs S, et al. Kif20a inhibition reduces migration and invasion of pancreatic cancer cells J Surg Res. 2015 Jul; 197(1):91–100. doi: 10.1016/j.jss. 2015.03.070 PMID: 25953216
- Exertier P, Javerzat S, Wang B, Franco M, Herbert J, Platonova N, et al. Impaired angiogenesis and tumor development by inhibition of the mitotic kinesin Eg5. Oncotarget. 2013 Dec; 4(12):2302–16. doi: 10.18632/oncotarget.1490 PMID: 24327603
- Pishas KI, Adwal A, Neuhaus SJ, Clayer MT, Farshid G, Staudacher AH, et al. XI-006 induces potent p53-independent apoptosis in Ewing sarcoma. Sci Rep. 2015 Jun 22; 5: 11465. doi: <u>10.1038/</u> srep11465 PMID: 26095524
- Wonsey DR, Follettie MT. Loss of the forkhead transcription factor FoxM1 causes centrosome amplification and mitotic catastrophe. Cancer Res. 2005 Jun 15; 65(12):5181–9. doi: <u>10.1158/0008-5472</u>. CAN-04-4059 PMID: 15958562
- Imai K, Hirata S, Irie A, Senju S, Ikuta Y, Yokomine K, et al. Identification of HLA-A2-restricted CTL epitopes of a novel tumour-associated antigen, KIF20A, overexpressed in pancreatic cancer. Br J Cancer. 2011 Jan 18; 104(2):300–7. doi: 10.1038/sj.bjc.6606052 PMID: 21179034
- 24. Taniuchi K, Nakagawa H, Nakamura T, Eguchi H, Ohigashi H, Ishikawa O, et al. Down-regulation of RAB6KIFL/KIF20A, a kinesin involved with membrane trafficking of discs large homologue 5, can attenuate growth of pancreatic cancer cell.Cancer Res. 2005 Jan 1; 65(1):105–12. PMID: 15665285
- Lu Y, Liu P, Wen W, Grubbs CJ, Townsend RR, Malone JP, et al. Cross-species comparison of orthologous gene expression in human bladder cancer and carcinogen-induced rodent models. Am J Transl Res. 2010 Sep 20; 3(1):8–27. PMID: 21139803
- 26. Ho JR, Chapeaublanc E, Kirkwood L, Nicolle R, Benhamou S, Lebret T, et al. Deregulation of Rab and Rab effector genes in bladder cancer. PLoS One. 2012; 7(6):e39469. doi: <u>10.1371/journal.pone.</u> 0039469 PMID: 22724020
- Claerhout S, Lim JY, Choi W, Park YY, Kim K, Kim SB, et al. Gene expression signature analysis identifies vorinostat as a candidate therapy for gastric cancer. PLoS One. 2011; 6(9):e24662. doi: 10.1371/ journal.pone.0024662 PMID: 21931799
- Yamashita J, Fukushima S, Jinnin M, Honda N, Makino K, Sakai K, et al. Kinesin family member 20A is a novel melanoma-associated antigen. Acta Derm Venereol. 2012 Nov; 92(6):593–7 doi: 10.2340/ 00015555-1416 PMID: 22854760
- 29. Tomita Y, Yuno A, Tsukamoto H, Senju S, Kuroda Y, Hirayama M, et al. Identification of promiscuous KIF20A long peptides bearing both CD4+ and CD8+ T-cell epitopes: KIF20A-specific CD4+ T-cell immunity in patients with malignant tumor. Clin Cancer Res. 2013 Aug 15; 19(16):4508–20. doi: 10. 1158/1078-0432.CCR-13-0197 PMID: 23714729
- 30. Fang H, Yamaguchi R, Liu X, Daigo Y, Yew PY, Tanikawa C, et al. Quantitative T cell repertoire analysis by deep cDNA sequencing of T cell receptor α and β chains using next-generation sequencing (NGS). Oncoimmunology. 2015 Jan 7; 3(12):e968467. eCollection 2014. doi: 10.4161/21624011.2014.968467 PMID: 25964866
- Benedet JL, Bender H, Jones H 3rd, Ngan HY, Pecorelli S (2000) FIGO staging classifications and clinical practice guidelines in the management of gynecologic cancers. FIGO Committee on Gynecologic Oncology. Int J Gynaecol Obstet 70: 209–262. PMID: 11041682
- Tavassoli FA, Devilee P: World Health Organization Classification of Tumors, Pathology & Genetics Tumours of the Breast and Female Genital Organs. Lyon: IARC Press; 2003.
- Zhang W, Niu C, He W, Hou T, Sun X, Xu L, et al. Upregulation of centrosomal protein 55 is associated with unfavorable prognosis and tumor invasion in epithelial ovarian carcinoma. Tumour Biol. 2015 Nov 28.
- 34. Kitagawa M, Fung SY, Hameed UF, Goto H, Inagaki M, Lee SH. Cdk1 coordinates timely activation of MKlp2 kinesin with relocation of the chromosome passenger complex for cytokinesis.Cell Rep. 2014 Apr 10; 7(1):166–79. doi: 10.1016/j.celrep.2014.02.034 PMID: 24656812
- 35. Khongkow P, Gomes AR, Gong C, Man EP, Tsang JW, Zhao F, et al. Paclitaxel targets FOXM1 to regulate KIF20A in mitotic catastrophe and breast cancer paclitaxel resistance. Oncogene. 2015 May 11.
- Bedkowska GE, Lawicki S, Szmitkowski M. Tumor markers useful in the diagnostics and monitoring of endometrial and cervical cancer. Postepy Hig Med Dosw (Online). 2007; 61: 122–8.

- Kato H, Torigoe T. Radioimmunoassay for tumor antigen of human cervical squamous cell carcinoma. Cancer 1977; 40: 1621–8. PMID: 332328
- Markowska J. Tumor makrers in cervical cancer. Ginekol Pol. 2007 Sep; 78(9):715–8. PMID: 18159826
- Gadducci A, Tana R, Cosio S, Genazzani AR. The serum assay of tumour markers in the prognostic evaluation, treatment monitoring and follow-up of patients with cervical cancer: a review of the literature. Crit Rev Oncol Hematol. 2008 Apr; 66(1):10–20. doi: 10.1016/j.critrevonc.2007.09.002 PMID: 17964182
- 40. Yuan SH, Liang XF, Jia WH, Huang JL, Wei M, Deng L, et al. Molecular diagnosis of sentinel lymph node metastases in cervical cancer using squamous cell carcinoma antigen. Clin Cancer Res. 2008 Sep 1; 14(17):5571–8. doi: 10.1158/1078-0432.CCR-08-0346 PMID: 18765550
- 41. esajas MD, Duk JM, de bruijn hW, aalders JG, Willemse Ph, Sluiter W, et al. Clinical value of routine serum squamous cell carcinoma antigen in follow-up of patients with early-stage cervical cancer. J Clin oncol. 2001; 19: 3960–6. doi: 10.1200/jco.2001.19.19.3960 PMID: 11579117
- Ikeda S, Yoshimura K, Onda T, Kasamatsu T, Kato T, Ishikawa M, et al. Combination of squamous cell carcinoma-antigen, carcinoembryonic antigen, and carbohydrate antigen 19–9 predicts positive pelvic lymph nodes and parametrial involvement in early stage squamous cell carcinoma of the uterine cervix. J Obstet Gynaecol Res. 2012 Oct; 38(10):1260–5. doi: <u>10.1111/j.1447-0756.2012.01862.x</u> PMID: 22563932
- Porika M, Vemunoori AK, Tippani R, Mohammad A, Bollam SR, Abbagani S. Squamous Cell Carcinoma Antigen and Cancer Antigen 125 in Southern Indian Cervical Cancer Patients. Asian Pac J Cancer Prev. 2010; 11(6):1745–7. PMID: 21338226
- 44. Li X, Zhou J, Huang K, Tang F, Zhou H, Wang S, et al. The Predictive Value of Serum Squamous Cell Carcinoma Antigen in Patients with Cervical Cancer Who Receive Neoadjuvant Chemotherapy followed by Radical Surgery: A Single-Institute Study. PLoS One. 2015 Apr 10; 10(4):e0122361. doi: 10.1371/ journal.pone.0122361 PMID: 25860888
- **45.** Yoon SM, Shin KH, Kim JY, Seo SS, Park SY, Moon SH, et al. Use of serum squamous cell carcinoma antigen for follow-up monitoring of cervical cancer patients who were treated by concurrent chemoradiotherapy. Radiat Oncol. 2010 Sep 15; 5: 78. doi: 10.1186/1748-717X-5-78 PMID: 20840788
- 46. Gaarenstroom Kn, Kenter GG, bonfrer JM, Korse CM, Van de Vijver MJ, Fleuren GJ, et al. Can initial serum cyfra 21–1, SCC antigen, and tPa levels in squamous cell cervical cancer predict lymph node metastases or prognosis? Gynecol oncol. 2000; 77: 164–70. doi: <u>10.1006/gyno.2000.5732</u> PMID: 10739706
- 47. Chang tC, Law KS, hong Jh, Lai Ch, ng KK, hsueh S, et al. Positron emission tomography for unexplained elevation of serum squamous cell carcinoma antigen levels during follow-up for patients with cervical malignancies: a phase ii study. Cancer. 2004; 101: 164–71. doi: 10.1002/cncr.20349 PMID: 15222002
- Lekskul N, Charakorn C, Lertkhachonsuk AA, Rattanasiri S, Israngura Na Ayudhya N. The Level of Squamous Cell Carcinoma Antigen and Lymph Node Metastasis in Locally Advanced Cervical Cancer Asian Pac J Cancer Prev. 2015; 16(11):4719–22. PMID: 26107230
- 49. Duk JM, Groenier KH, de Bruijn HW, Hollema H, ten Hoor KA, van der Zee AG, et al. Pretreatment serum squamous cell carcinoma antigen: a newly identified prognostic factor in early-stage cervical carcinoma. J Clin Oncol. 1996; 14 (1):111–8. doi: 10.1200/jco.1996.14.1.111 PMID: 8558185
- 50. Doorbar J. The papillomavirus life cycle. J Clin Virol. 2005; 2(Suppl 1):S7-S15
- Lin YJ, Fan LW, Tu YC. Perceived Risk of Human Papillomavirus Infection and Cervical Cancer among Adolescent Women in Taiwan. Asian Nurs Res (Korean Soc Nurs Sci). 2016 Mar; 10(1):45–50.
- Cesur Ö, Nicol C, Groves H, Mankouri J, Blair GE, Stonehouse NJ.The Subcellular Localisation of the Human Papillomavirus (HPV) 16 E7 Protein in Cervical Cancer Cells and Its Perturbation by RNA Aptamers. Viruses. 2015 Jun 26; 7(7):3443–61. doi: 10.3390/v7072780 PMID: 26131956
- Mori S, Takeuchi T, Ishii Y, Kukimoto I. Identification of APOBEC3B promoter elements responsible for activation by human papillomavirus type 16 E6. Biochem Biophys Res Commun. 2015 May 8; 460 (3):555–60. doi: 10.1016/j.bbrc.2015.03.068 PMID: 25800874
- 54. Zhang W, Hong S, Maniar KP, Cheng S, Jie C, Rademaker AW, et al. KLF13 regulates the differentiation-dependent human papillomavirus life cycle in keratinocytes through STAT5 and IL-8. Oncogene. 2016 Apr 4. [Epub ahead of print]
- 55. Liu F, Zhang S, Zhao Z, Mao X, Huang J, Wu Z, et al. MicroRNA-27b up-regulated by human papillomavirus 16 E7 promotes proliferation and suppresses apoptosis by targeting polo-like kinase2 in cervical cancer. Oncotarget. 2016 Feb 20. [Epub ahead of print]

- 56. Shang C, Zhu W, Liu T, Wang W, Huang G, Huang J, et al. Characterization of long non-coding RNA expression profiles in lymph node metastasis of early-stage cervical cancer. Oncol Rep. 2016 Mar 29. [Epub ahead of print]
- Yeh SA, Wan Leung S, Wang CJ, Chen HC. Postoperative radiotherapy in early stage carcinoma of the uterine cervix: Treatment results and prognostic factors. Gynecol Oncol 1999; 72:10–5. doi: 10.1006/ gyno.1998.5217 PMID: 9889023
- Hacker NF, Vermorken JB (2015). Cervical cancer. In 'Berek & Hacker's Gynecologic oncology, Eds Berek JS and Hacker NF. Wolters Kluwer, Philadelphia, 326–80.