

IMAGE | SMALL BOWEL

## Small Bowel Metastasis from Renal Cell Carcinoma Identified on Capsule Endoscopy

Daniel L. Cohen, MD

Gastrointestinal Diagnostic Centers, Pembroke Pines, FL

An elderly man presented with iron deficiency anemia and intermittent rectal bleeding. His past medical history was significant for a renal cell carcinoma resected 9 years earlier. After a colonoscopy and upper endoscopy were unremarkable, he underwent a small bowel capsule endoscopy, which revealed an ulcerated mass in the jejunum (Figure 1 and Video 1). Surgical resection was performed, and the pathology revealed metastatic renal cell carcinoma, clear cell type (Figure 2). The pathology was compared to the tumor from the patient's prior nephrectomy and was found to be identical. While renal cell carcinoma only accounts for 7% of metastases to the small bowel,<sup>1</sup> these have occurred even up to 20 years after initial surgery.<sup>2</sup> This case highlights the benefits of capsule endoscopy in the diagnosis of small bowel lesions, including metastatic renal cell carcinoma.<sup>1,2</sup>

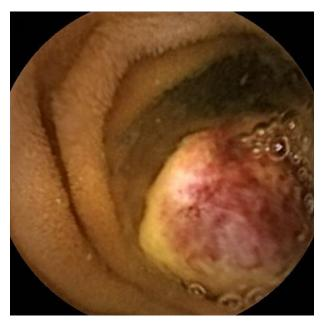

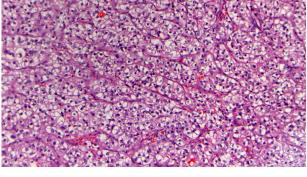

Figure 2. Histology of the jejunal mass confirms a renal cell carcinoma, clear cell type.

**Video 1.** Small bowel video capsule endoscopy shows an ulcerated mass in the jejunum, which proved to be a renal cell carcinoma metastasis. *Please view video at http://acgcasereports.gi.org/?p=329.* 

Figure 1. An ulcerated mass is seen in the jejunum on small bowel capsule endoscopy.

## References

- 1. Vashi PG, Abboud E, Gupta D. Renal cell carcinoma with unusual metastasis to the small intestine manifesting as extensive polyposis: Successful management with intraoperative therapeutic endoscopy. *Case Rep Gastroenterol.* 2011;5(2):471-8.
- Vazquez C, Berrueta J, De Simone F, et al. Small-intestinalbleeding due to metastatic renal cell cancer. *Endoscopy*. 2011;43(suppl 2):E13.

Disclosures

Author contributions: D.L. Cohen completed all aspects of article creation and is the guarantor of the article.

Financial disclosure: No financial support was received. The author declares that there are no conflicts of interest.

Received: July 19, 2013; Accepted: August 30, 2013

ACG Case Rep J 2013;1(1):3. doi:10.14309/crj.2013.3. Published online: October 8, 2013.

Correspondence: Daniel L. Cohen, MD, 2245 N. University Drive, Pembroke Pines, FL 33024 (docdannycohen@yahoo.com)

**Copyright:** © 2013 Cohen. This is an open-access article distributed under the terms of the Creative Commons Attribution License, which permits unrestricted use, distribution, and reproduction in any medium, provided the original author and source are credited.