Neurological Images/Videos

Iran J Neurol 2017; 16(3): 162-3

Coiled distal internal carotid artery (ICA) aneurysm in transcranial sonography

Received: 10 Mar. 2017 Accepted: 18 May 2017

Masoud Mehrpour, Fahimeh Haji-Akhoundi, Babak Zamani

Department of Neurology, Firoozgar Hospital, Iran University of Medical Sciences, Tehran, Iran

Keywords

Doppler Transcranial Sonography; Aneurysm; Internal Carotid Artery

A 45-year-old man presented with a thunderclap headache. Brain computed tomography (CT) scan without contrast showed massive subarachnoid hemorrhage (SAH). We transferred him to the angiography unit where he was diagnosed with a left (Lt) distal internal carotid artery (ICA) aneurysm. We secured the aneurysm using 8 coils. He was stable the following days.

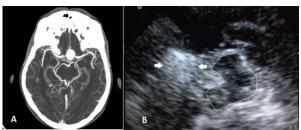

Figure 1. A. Axial brain computed tomography (CT)-angiography showing a giant left (Lt) distal internal carotid artery (ICA) aneurysm. B. Axial transcranial sonogram (mesencephalic level): Butterfly-shaped midbrain was encircled for better visualization (solid lines). Arrows indicate the coiled distal ICA aneurysm.

He was monitored via daily transcranial sonography (TCS) for the potential development of vasospasm. In TCS, the coiled distal ICA aneurysm was visualized as a round hyperechoic mass anterior to the midbrain. There was no aneurysm refilling on consequent evaluations. Unenhanced TCS is proposed as a screening tool for coiled aneurysm refilling.¹

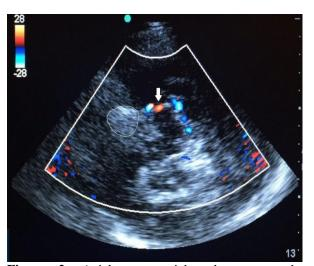

Figure 2. Axial transcranial color sonography (mesencephalic level); coiled aneurysm was encircled. There was no refilling within the aneurysm. Arrow indicates posterior cerebral artery (PCA).

Conflict of Interests

The authors declare no conflict of interest in this study.

Acknowledgments

None.

References

 Turner CL, Higgins JN, Gholkar A, Mendelow AD, Molyneux AJ, Kerr RS, et al. Intracranial aneurysms treated with endovascular coils: Detection of recurrences using unenhanced and contrast-enhanced transcranial colorcoded duplex sonography. Stroke 2005; 36(12): 2654-9. **How to cite this article:** Mehrpour M, Haji-Akhoundi F, Zamani B. Coiled distal internal carotid artery (ICA) aneurysm in transcranial sonography. Iran J Neurol 2017; 16(3): 162-3.