CLINICAL IMAGE

Anal tuberculosis presenting as refractory perianal abscess

Kotaro Sasahara¹ | Keiichiro Kitahama² | Satoshi Aiko² | Ho Namkoong^{1,3}

Correspondence

Ho Namkoong, Laboratory of Clinical Immunology and Microbiology, National Institute of Allergy and Infectious Diseases, NIH, Bethesda, MD, USA.

Email: hounamugun@gmail.com

Abstract

Although most cases occur in immunocompromised individuals, anal tuberculosis can occur in the absence of HIV infection. Anal tuberculosis should be considered in the differential diagnosis of chronic or recurrent anal fistulas.

KEYWORDS

anal fistula, anal tuberculosis, perianal abscess

1 | CLINICAL IMAGES

A 45-year-old man presented with a 1-month history of anal pain and bleeding. He was diagnosed with a perianal abscess, which did not heal after incision and drainage. Subsequently, he underwent radical surgery for an anal fistula (Figure 1). Histology revealed an epithelioid granuloma with caseous necrosis and giant cells (Figure 2). Ziehl-Neelsen stain was performed, and the result was negative. Chest X-ray was performed prior to the surgery, which was considered negative. However, a small nodular lesion was found in the right middle lung field by a retrospective review. Although sputum examination (smear, polymerase chain reaction, and culture) yielded negative results for tuberculosis, a gastric aspirate culture was positive for Mycobacterium tuberculosis. Taken together, he was diagnosed with extrapulmonary tuberculosis manifesting with an anal tuberculoma. Human immunodeficiency virus screening test was negative. The lesions improved with standard tuberculosis treatment.

Anal tuberculosis is a rare type of tuberculosis, accounting for 0.7% of extrapulmonary tuberculosis. Although most cases occur in immunocompromised individuals, such as those with HIV infection, this case illustrates that anal tuberculosis can occur in the absence of HIV infection. Anal

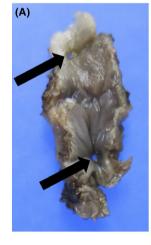

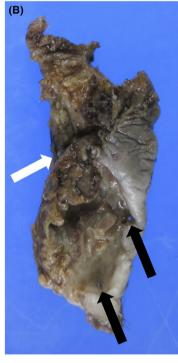

FIGURE 1 Macroscopic findings of the primary rectal fistula (A: black circle), secondary perianal fistula (B: white circle), and fistula tract (C: gray circle)

This is an open access article under the terms of the Creative Commons Attribution-NonCommercial License, which permits use, distribution and reproduction in any medium, provided the original work is properly cited and is not used for commercial purposes.

© 2021 The Authors. Clinical Case Reports published by John Wiley & Sons Ltd.

¹Department of Pulmonary Medicine, Eiju General Hospital, Tokyo, Japan

²Department of Surgery, Eiju General Hospital, Tokyo, Japan

³Laboratory of Clinical Immunology and Microbiology, National Institute of Allergy and Infectious Diseases, NIH, Bethesda, MD, USA

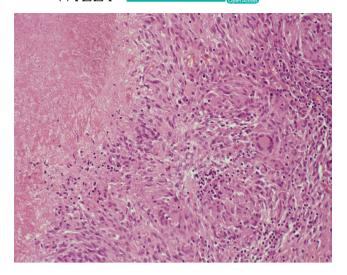

FIGURE 2 Microscopic examination of the perianal fistula showing caseous necrosis surrounded by epithelioid cells and giant cells

tuberculosis should be considered in the differential diagnosis of chronic or recurrent anal fistulas.

ACKNOWLEDGMENTS

Published with written consent of the patient.

CONFLICT OF INTEREST

The authors have declared that no conflict of interest.

AUTHOR CONTRIBUTIONS

Kotaro Sasahara: involved in patient care and wrote the original draft preparation. Keiichiro Kitahama: involved in patient

care and edited the draft. Satoshi Aiko: involved in patient care and edited the draft. Ho Namkoong: involved in patient care, performed investigation, and wrote the original draft preparation.

DATA AVAILABILITY STATEMENT

Derived data supporting the findings of this study are available from the corresponding author (HN) on request.

ORCID

Ho Namkoong https://orcid.org/0000-0001-6181-4284

REFERENCES

- Alvarez Conde JL, Gutiérrez Alonso VM, Del Riego TJ, García Martínez I, Arizcun Sánchez-Morate A, Vaquero PC. Perianal ulcers of tubercular origin: A report of 3 new cases. *Rev Esp Enferm Dig*. 1992;81(1):46-48.
- 2. Tago S, Hirai Y, Ainoda Y, Fujita T, Kikuchi K. Perianal tuberculosis: A case report and review of the literature. *World J Clin Cases*. 2015;3(9):848-852.

How to cite this article: Sasahara K, Kitahama K, Aiko S, Namkoong H. Anal tuberculosis presenting as refractory perianal abscess. *Clin Case Rep.* 2021;9:e04177. https://doi.org/10.1002/ccr3.4177