J Korean Neurosurg Soc 52 : 240-242, 2012

Copyright © 2012 The Korean Neurosurgical Society

#### Case Report

# Transposition of Anterior Choroidal Artery and Posterior Communicating Artery Origin

#### Chan Young Choi, M.D., Chae Heuck Lee, M.D.

Department of Neurosurgery, Ilsan Paik Hospital, Inje University, Goyang, Korea

The anterior choroidal artery has several kinds of variations. Among them, the transposition of anterior choroidal artery and posterior communicating artery origins has been extremely rare. We report a case with cerebral aneurysm arising from posterior communicating artery which origin was distal to the anterior choroidal artery and review the relevant literature.

Key Words : Cerebral aneurysm · Anterior choroidal artery · Posterior communicating artery · Transposition.

## INTRODUCTION

The anterior choroidal artery (AchoA) supplies several important structures including the optic tract, geniculate body, posterior limb of internal capsule, globus pallidus, cerebral peduncle, uncus, amygdala, ventrolateral nucleus of thalamus, and choroid plexus. The vascular injury of AchoA may result in severe neurological deficits such as hemiplegia, hemianesthesia, hemianopsia, decreased consciousness, and extrapyramidal symptoms. Therefore, complete knowledge about vascular anatomy of AchoA is very important before surgical or endovascular manipulations. Although several detailed reports about anatomical variations of AchoA have been reported, transposition of AchoA as to posterior communicating artery (PcomA) origin was demonstrated only in 3 reports<sup>2-4</sup>). We report a case with ruptured cerebral aneurysm arising from PcomA, which originated from the internal carotid artery (ICA) distal to the origin of AchoA.

# **CASE REPORT**

A 40-year-old woman presented with sudden onset of headache. Computed tomography (CT) revealed subarachnoid hemorrhage (SAH) which was slightly predominant in the left basal and sylvian cisterns. Two small aneurysms arose from both distal supraclinoid ICA, these were observed on CT angiograms (Fig. 1). Cerebral angiography demonstrated a small aneurysm arising from left fetal type of PcomA with suspicion of rupture and the other small aneurysm originating from right PcomA or perforating branch of ICA. In this study, left AChoA originated from ICA proximal to the origin of fetal type of PcomA (Fig. 2). The patient underwent neck clipping of left PcomA aneurysm. These findings were confirmed during operation (Fig. 3).

### DISCUSSION

AchoA usually arises from the posterolateral wall of ICA, a few mm distal to the origin of PcomA, and it provides blood supply to the important neural structures around crural and ambient cisterns. These regions may also receive perforating branches arising from ICA frequently. The AchoA can have several variations in the course, size, number, branching pattern, and brain region supplied by this artery<sup>1)</sup>. Among them, there have been several anomalies related to the origin of AchoA including transposition of AchoA and PcomA, origin from PcomA, origin from junction of ICA and PcomA, and origin from middle cerebral artery<sup>4,5)</sup>. The clinical findings of transposed AchoA cases including present one are summarized in Table 1. All of the transpositions of AchoA occurred in the left side. Among all the cases, only two were associated with ipsilateral

<sup>•</sup> Received : December 26, 2011 • Revised : July 5, 2012 • Accepted : September 17, 2012

<sup>•</sup> Address for reprints : Chan Young Choi, M.D.

Department of Neurosurgery, Ilsan Paik Hospital, Inje University, 170 Juhwa-ro, Ilsanseo-gu, Goyang 411-706, Korea

Tel: +82-31-910-7730, Fax: +82-31-915-0885, E-mail: cychoi@paik.ac.kr

This is an Open Access article distributed under the terms of the Creative Commons Attribution Non-Commercial License (http://creativecommons.org/licenses/by-nc/3.0) which permits unrestricted non-commercial use, distribution, and reproduction in any medium, provided the original work is properly cited.

ruptured cerebral aneurysms arising from AchoA or PcomA. Another one had an ipsilateral unruptured AchoA aneurysm. Our case showed SAH due to ruptured aneurysm arising from fetal type of PcomA among multiple cerebral aneurysms founded and AchoA originating from ICA proximal to PcomA. The contralateral PcomA and AchoA were normal. Typically, AchoA runs posteromedially within the crural cistern and continues ambient cistern to enter the choroidal fissure. The proximal portion of this artery is cisternal segment and following portion becomes intraventricular segment<sup>1)</sup>. The transposed AchoA in the previous cases including ours did not seem to affect the vascular

territory or course despite of unusual vascular arrangements. The AchoA can be exposed or manipulated in surgical approaches into the pathological lesions around temporal lobe or involving supraclinoid ICA. Although the AchoA aneurysms accounting for 4% of all cerebral aneurysms are not so common, vascular injury of AchoA with small caliber supplying the eloquent areas may be critical because of the possibility of significant morbidity and mortality. And, another caution is that AchoA do not have significant collateral flows despite a potential anastomosis with posterior choroidal artery<sup>3)</sup>. We tried to preserve PcomA itself and all perforating branches arising from it because of the possibility to compromise the collateral flows of fetal type PcomA.

# CONCLUSION

It is notable that careful review of the preoperative angiograms helps to find unexpected vascular anomalies which may impose an additional surgical risk.

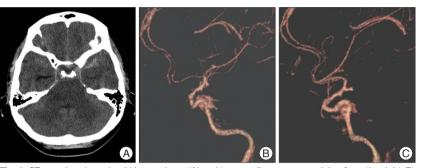

**Fig. 1.** CT reveals subarachnoid hemorrhage (A) and two small aneurysms arising from the right (B) and left (C) distal supraclinoid ICAs on the lateral CT angiograms. The left cerebral aneurysm with more elongated shape seems to be ruptured. CT : computed tomography.

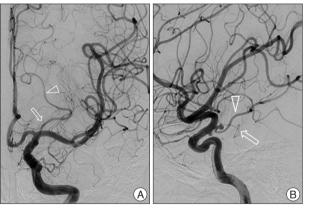

**Fig. 2.** Left AP (A) and lateral (B) ICA angiograms show a small aneurysm arising from fetal type PcomA, posterior cerebral artery (arrow head), and a transposition of the origins of PcomA and AchoA (arrow). The AchoA is arising from ICA proximal to the origin of PcomA. ICA : internal carotid artery, PcomA : posterior communicating artery, AchoA : anterior choroidal artery.

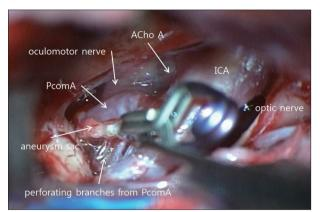

**Fig. 3.** Intraoperative photograph shows a cerebral aneurysm arising from left fetal type PcomA which origin is distal to AchoA. Aneurysm sac is well clipped and all perforating branches arising from PcomA are also preserved. ICA : internal carotid artery, PcomA : posterior communicating artery, AchoA : anterior choroidal artery.

Table 1. Summary of cases have	ing transposed AchoA
--------------------------------	----------------------

	Sex/Age	Symptoms	Associated disease	Angiographic findings
Hara et al. <sup>2)</sup>	M/32	Headache	Rt vestibular schwannoma	Transposition of Lt AchoA
Moyer and Flamm <sup>3)</sup>	F/36	Coma, SAH	Polycystic kidney disease, multiple sclerosis	Transposition of Lt AchoA, multiple aneurysms including ipsilateral ruptured PcomA aneurysm
Nomura et al. <sup>4)</sup>	F/57	Headache	None	Transposition of Lt AchoA, ipsilateral unruptured AchoA aneurysm
Present case	F/40	Headache, SAH	None	Transposition of Lt AchoA, multiple aneurysms including ipsilateral ruptured PcomA aneurysm

AchoA : anterior choroidal artery, Lt : left, PcomA : posterior communicating artery, Rt : right, SAH : subarachnoid hemorrhage

### References

- 1. Baskaya MK, Coscarella E, Gomez F, Morcos JJ : Surgical and angiographic anatomy of the posterior communicating and anterior choroidal arteries. **Neuroanatomy 3** : 38-42, 2004
- Hara N, Koike T, Akiyama K, Toyama M : Anomalous origin of anterior choroidal artery. Neuroradiology 31 : 88, 1989
- 3. Moyer DJ, Flamm ES : Anomalous arrangement of the origins of the anterior choroidal and posterior communicating arteries. Case report. J

Neurosurg 76 : 1017-1018, 1992

- 4. Nomura M, Kida S, Kita D, Hasegawa M, Matsui O, Yamashita J : Anomalous origin of anterior choroidal artery associated with an aneurysm. Acta Neurochir (Wien) 142 : 1067-1068, 2000
- Rhoton AL : The supratentorial arteries in Rhoton AL (ed) : Cranial anatomy and surgical approaches. Baltimore : Lippincott Williams & Wilkins, 2008