

RESEARCH

Open Access



# Neurobrucellosis: report of 54 cases

HamidReza Naderi<sup>1</sup>, Fereshte Sheybani<sup>1\*</sup> , Ashkan Parsa<sup>2</sup>, Mahboubeh Haddad<sup>1</sup> and Farzaneh khoroushi<sup>3</sup>

## Abstract

**Background:** Brucellosis is among the most widespread zoonotic diseases worldwide. Although rare, nervous system involvement due to *Brucella* infection is a major diagnostic challenge in endemic regions.

**Patients and methods:** This study was a cross-sectional investigation of hospitalized adults with neurobrucellosis from March 2007 to February 2017. We described the clinical characteristics, radiographical and laboratory features, and clinical outcomes of patients with neurobrucellosis.

**Results:** Fifty-four patients with neurobrucellosis were included. The median age was 35 (interquartile range, 25–50) years, and 32 (59%) cases were male. Thirty-four (63%) patients were stockmen or shepherds. The most common clinical manifestations were fever in 49 (91%) cases, headache in 47 (87%), decreased consciousness in 12 (22%), and seizures in 6 (11%). Meningeal signs were detected in 36 (67%) cases. *Brucella* species were isolated in five cases from blood or cerebrospinal fluid (CSF). The median of CSF leukocytes was 75 per  $\mu\text{L}$ , CSF protein 83 mg/dL, and CSF glucose 39 mg/dL. Only two cases had severe hypoglycorrhachia and one CSF protein  $\geq 500$  mg/dL. No patient died during hospitalization.

**Conclusions:** The symptoms of neurobrucellosis could be mild and nonspecific and the classic triad of meningitis is uncommon. Mild CSF pleocytosis of fewer than 50 leukocytes per microliter of CSF was common but severe hyperproteinorrhachia and severe hypoglycorrhachia were rare in neurobrucellosis. Differentiation between neurobrucellosis and systemic brucellosis is important, because more prolonged treatment is indicated for neurobrucellosis, and it could be associated with a broad spectrum of complications that require close follow-up.

**Keywords:** Neurobrucellosis, CNS infection, Zoonosis, Meningoencephalitis

## Introduction

Although the incidence of human brucellosis has been reduced to a low level in western European countries and the United States and eradicated in some countries [1, 2], it is among the most widespread zoonotic diseases, being endemic in the Middle East, Mediterranean Europe, Africa and many South American countries [3]. In Iran, human brucellosis remains a huge burden [4], with an increasing trend: brucellosis-related incidence had increased from 88,450 in 2009 to 198,030 in 2015 and, mortality from 244 in 2009 to 578 in 2015 [5]. A variety

of factors have been proposed which make the eradication of brucellosis challenging in Iran. Among these factors, some traditional habits such as eating traditionally prepared soft cheese and the use of unpasteurized dairy products by many villagers and also the urban population are among the most important concerns [2].

Nervous system involvement is an infrequent complication of brucellosis that occurs in 3–10% of patients with brucellosis [6–8]. Although globally rare, neurobrucellosis is reported relatively common in countries that are endemic for brucellosis. It has been estimated that neurobrucellosis comprises 0.5% of all episodes of community-acquired CNS infections [9]. Among patients who are admitted due to a variety of complications associated with brucellosis in Iran, 1.4–8% have brucella meningoencephalitis [10–12]. Neurobrucellosis can be

\*Correspondence: fereshtesheybani@gmail.com

<sup>1</sup> Department of Infectious Diseases and Tropical Medicine, Faculty of Medicine, Mashhad University of Medical Sciences, Mashhad, Iran  
Full list of author information is available at the end of the article



classified into three categories including acute meningitis or meningoencephalitis, chronic peripheral form (radiculopathy), and chronic CNS infection (meningoencephalitis, myelitis, cerebellar involvement, cranial nerve palsies) [13].

Diagnosis of neurobrucellosis among laboratory-confirmed cases of brucellosis is confirmed by isolation of brucella from CSF and/or positive anti-Brucella antibodies in CSF [14]. However, diagnosis can be challenging, since serological testing can sometimes yield negative results [15] and the sensitivity of culture-based methods varies depending on laboratory techniques and quantity of bacteria in the CSF [16]. Other diagnostic methods such as CSF metagenomic next-generation sequencing (mNGS) and 16 s rRNA sequencing technique are also used in diagnosing neurobrucellosis [17]; however, they are rarely available in the endemic areas. Although other nonspecific CSF parameters such as CSF oligoclonal bands have also been introduced as rapid and useful diagnostic tools, information regarding the value of these tests in confirmation of diagnosis of neurobrucellosis is limited [18].

Despite a low mortality rate, neurological sequelae remain frequent after neurobrucellosis [19]. It has been estimated that 20–30% of patients with neurobrucellosis developed neurological sequelae [14]. Here, we described the clinical and laboratory characteristics of 54 episodes of neurobrucellosis in adults hospitalized in two main referral centers for CNS infections in Mashhad, Iran.

## Methods

The study was a cross-sectional investigation that was conducted in two main referral centers for CNS infections in Mashhad, Iran. Mashhad is the second largest city in Iran that is located in the northeast of the country. All individuals ( $\geq 15$  years) who were diagnosed with neurobrucellosis between March 2007 to February 2017 were included in the study. Information regarding age, sex, job, history of consumption of unpasteurized dairy products, clinical characteristics, radiographic and laboratory features, and clinical outcome were recorded retrospectively using a checklist.

Brucellosis was diagnosed based on suspected clinical findings and isolation of *Brucella* species from blood culture and/or positive serum anti-brucella antibodies.

Neurobrucellosis among laboratory-confirmed cases of brucellosis is diagnosed by the presence of any one of the following criteria: (1) suspected symptoms and signs of neurobrucellosis such as severe and persistent headache that interferes with the patients normal activity, insomnia, confusion, depression, behaviour change, incontinence, and neck stiffness, and any neurological finding in examination (2) isolation of brucella from CSF and/or

positive anti-Brucella antibodies in CSF, (3) presence of lymphocytic pleocytosis, elevated protein and decreased glucose levels in CSF, or (4) cranial MRI or CT scan findings [14].

Over the period of the study, conventional culture media were used for CSF culture and standard BACTEC™ Plus Aerobic/F bottles for blood cultures. Conventional culture media were incubated for 14–21 days and BACTEC bottles for 1 week.

According to the Iranian national protocol for diagnosis and management of brucellosis in the endemic areas, the cutoff titre of 1/80 in Wright, 1/40 in Coombs tests, and 1/40 in 2ME (2-Mercaptoethanol) test were considered positive, considering other important differential diagnosis and ruling them out. In CSF, a cutoff titre of 1/8 in Wright test was considered positive. Patients with neurobrucellosis were treated with a triple-drug regimen including ceftriaxone, doxycycline, and rifampin for 4 weeks, followed by doxycycline and rifampin for at least 4 months. In those who did not receive or complete a 4-week parenteral ceftriaxone, trimethoprim–sulfamethoxazole was included in the initial regimen as the third agent.

## Statistics

Continuous data were described with median and interquartile ranges and categorical variables with frequency and percentage.

## Research ethics

The ethics committee of Mashhad University of Medical Sciences approved this study with the code of IR.MUMS.MEDICAL.REC.1397.138.

## Results

From March 2007 to February 2017, 54 cases of CNS infections caused by *Brucella* species were diagnosed. The median age of patients was 35 [interquartile range (IQR), 25–50] years, with an age range of 1–69 years, and 32 (59%) cases were male. Thirty-four (63%) patients were stockmen or shepherds and 51 (94%) mentioned the consumption of unpasteurized dairy products (Table 1).

The most common clinical manifestation was fever reported by 49 patients (91%), followed by headache in 47 (87%), nausea and vomiting in 35 (65%), decreased consciousness in 12 (22%), seizures in 6 (11%), and behaviour changes in 8 (5%). Meningeal signs were positive in 36 (67%) cases, focal neurologic deficits in 7 (13%), and papilledema in 6 (11%). Neurologic deficits included cranial nerve (CN) III palsy, bilateral CN VI palsy, combined CN III and VI palsy, and sensorineural hearing loss (CN VIII), each in one. One patient had left hemiparesis, two had decreased visual acuity, and one experienced

**Table 1** Characteristics of patients

Number of cases	54
Age, years	35 [IQR, 25, 50]
Sex, male%	32 (60%)
Stockman	34 (63%)
Consumption of unpasteurized dairy products	51 (94%)
Symptoms and signs	
Fever	49 (91%)
Headache	47 (87%)
Nausea and vomiting	35 (65%)
Sweating	13 (24%)
Altered behavior	8 (15%)
Seizures	6 (11%)
Signs	
Meningeal signs	36 (67)
Focal neurologic deficits	13 (25)
Decreased consciousness	12 (22)
Laboratory data	
CSF leukocytes (/ $\mu$ L)	75 [IQR, 14, 205]
Lymphocyte predominance (%)	84 [IQR, 68, 94]
CSF protein (mg/dL)	83 [IQR, 43, 145]
CSF glucose (mg/dL)	39 [IQR, 24, 56]
ESR, mm/hour	11 [IQR, 6, 20]
CRP, mg/dL	5 [IQR, 0, 32]
Serologic and microbiological tests	
Serum Wright	1/1320 [IQR, 1/160, 1/640]
Serum 2ME-Wright	1/1320 [IQR, 1/160, 1/640]
Serum Coombs-Wright	1/320 [IQR, 1/232, 1/500]
CSF Wright	1/4 [IQR, 1/2, 1/6]
Positive blood culture	3 (5)
Positive CSF culture	2 (4)
Abnormal neuroimaging findings* (n = 49)	6 (13)
Mortality	0

IQR interquartile range, CSF cerebrospinal fluid, CRP C-reactive protein, ESR erythrocyte sedimentation rate, 2ME 2-Mercaptoethanol

\*Abnormal neuroimaging findings included meningeal enhancement, ischemic foci in frontal lobe, frontal and temporoparietal high signal foci in T2/FLAIR (brain MRI), and hypodense lesions in cerebellum (brain CT scan)

total blindness. A classic triad of meningitis was found in seven (13%) cases.

*Brucella* species were isolated in four cases, including two cases with positive blood cultures, one with positive CSF culture, and one with both blood and CSF cultures (Table 2). The organism was isolated within 96 h in all patients who had positive blood cultures. The median of serum Wright, serum 2ME-Wright, serum Coombs-Wright, and CSF Wright were 1/320 [IQR, 1/60–1/640], 1/320 [IQR, 1/60–1/640], 1/320 [IQR, 1/232–1/500], and 1/4 [IQR, 1/2–1/6], respectively.

The median of CSF leukocytes was 75 [IQR, 14–205] per  $\mu$ L and 24 (44%) cases had less than 50 CSF leukocytes per  $\mu$ L. Nine (17%) cases had CSF leukocytes  $\leq$  5/ $\mu$ L. The predominance of polymorphonuclear cells was found in 6 (11%) cases. The median of CSF protein and glucose were 83 [IQR, 43–145] mg/dL and 39 [IQR, 24–56] mg/dL, respectively. Only two cases had severe hypoglycorrhachia, defined as CSF glucose  $\leq$  10 mg/dL and one, CSF protein  $\geq$  500 mg/dL.

Neuroimaging studies including brain CT and/or MRI were performed in 47 cases of whom 6 (13%) showed abnormalities. Abnormal neuroimaging findings included meningeal enhancement on post-contrast T1-weighted MR images (Fig. 1), ischemic foci in the frontal lobe on diffusion-weighted MR images, frontal and temporoparietal high signal foci on T2/FLAIR MR images (Fig. 2), and hypodense lesions in cerebellum on brain CT scan.

All patients survived at the time they were discharged from the hospital. However, one patient developed total blindness, one with pseudotumor cerebri-like presentation required CSF shunt insertion, one patient with sensory-neural hearing loss and one with left hemiparesis.

## Discussion

To the best of our knowledge, this is the largest report of patients with neurobrucellosis in Iran and one of the largest worldwide. Our study showed that the most common symptoms of neurobrucellosis are fever, headache, and nausea and vomiting, and the most frequent signs

**Table 2** Frequency of abnormal CSF and neuroimaging findings in patients with neurobrucellosis

	n (%)
Isolation of brucella from CSF and/or positive anti- <i>Brucella</i> antibodies in CSF	15 (28)
Isolation of brucella from CSF	2 (4)
Positive anti- <i>Brucella</i> antibodies in CSF	13 (24)
Presence of lymphocytic pleocytosis, elevated protein and decreased glucose levels in CSF	50 (92)
Lymphocytic pleocytosis in CSF	44 (82)
Elevated protein in CSF	39 (72)
Decreased glucose levels in CSF	28 (52)
Cranial MRI or CT scan findings	6 (11)

CSF: cerebrospinal fluid; MRI: magnetic resonance imaging; CT: computed tomography



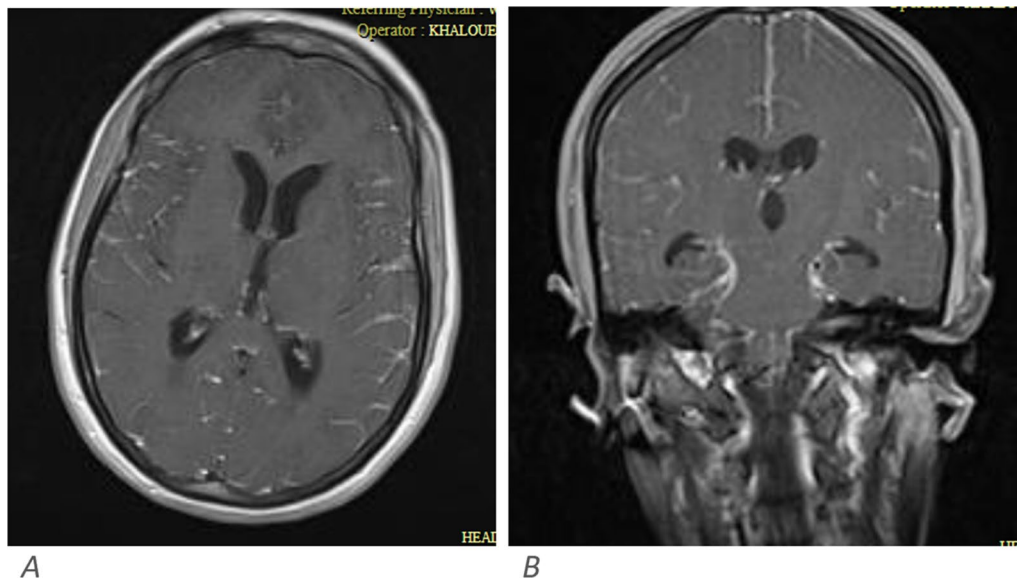

**Fig. 1** Axial (A) and coronal (B) post contrast T1-weighted images show diffuse leptomeningeal enhancement



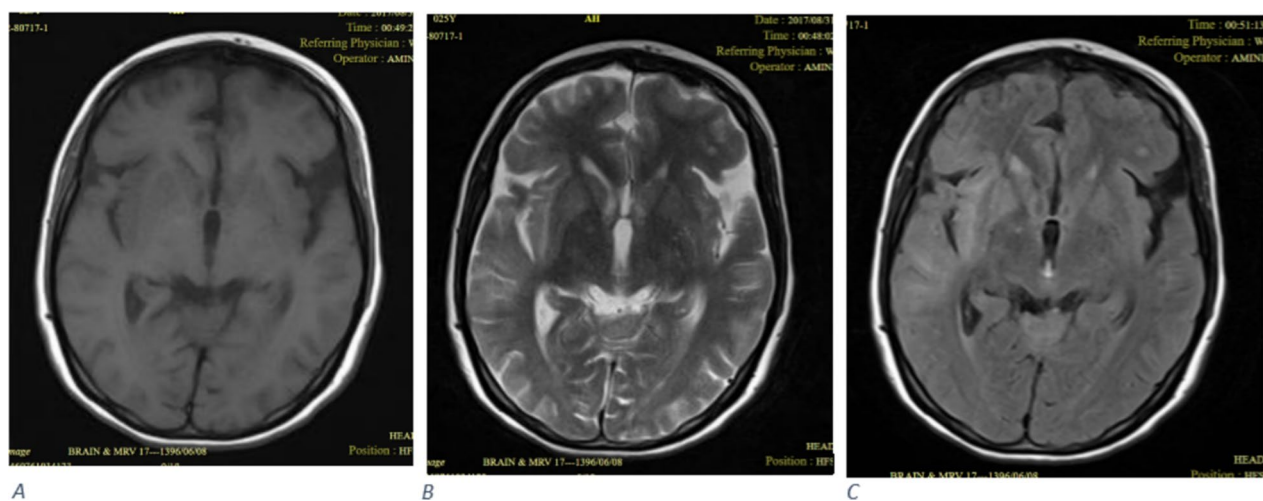

**Fig. 2** A T1-weighted image shows low signal intensity involving right frontotemporal lobe. B T2-weighted image demonstrated increased signal intensity in the right frontotemporal lobe. C FLAIR image demonstrated increased signal intensity in the right frontotemporal lobe

were meningismus and cranial nerve palsies. The classic triad of meningitis was uncommon and occurred in only 13% of patients with neurobrucellosis. Therefore, mild and nonspecific symptoms of *Brucella* meningitis might be attributed to systemic brucellosis rather than CNS involvement. Nevertheless, the differentiation between systemic brucellosis and neurobrucellosis is important, because more prolonged treatment is indicated for the latter [20]. Furthermore, neurobrucellosis might be

associated with a wide spectrum of morbidities [8, 21] that requires close monitoring of neurologic status.

Altered behavior and seizures, although less frequent, occur in 15% and 11% of patients, respectively. Behavior changes within the last month of the presentation were even more frequent (60%) in a previous report of 48 cases of neurobrucellosis in Turkey [14], as compared to our study. These changes are usually mild but patients can also present with frank psychosis [22–24]. Therefore, any altered behavior in a febrile person with epidemiological

factors for brucellosis could be suggestive of neurobrucellosis and should be evaluated further.

About half of our patients with neurobrucellosis had mild CSF pleocytosis of fewer than 50 leukocytes per microliter of CSF, including 17% with five or fewer leukocytes per microliter. Previous studies showed that in cases with CSF leukocytes fewer than 50 per microliter, non-infectious neurological disorders should be considered as the main differential diagnoses [25]; however, neurobrucellosis is another important diagnosis that should be considered in those with compatible clinical syndromes and predisposing epidemiological factors. Although lymphocytic pleocytosis was a prominent feature occurring in 90%, about one in ten cases had CSF polymorphonuclear cell predominance.

The yield of *Brucella* culture from CSF of patients with neurobrucellosis is low (5–30%) [6] and most cases with neurobrucellosis are diagnosed by serological methods [14]. In our study, only five episodes of neurobrucellosis (9%) were confirmed by culture-based blood and/or CSF microbiological tests. Previously, another case series that provided information regarding culture-confirmed cases of neurobrucellosis from Iran reported positive blood or CSF culture in 5 out of 31 episodes, all of which were caused by *B. melitensis* [26].

Neuroimaging findings in neurobrucellosis are variable and can resemble other infectious or inflammatory conditions. Four patterns of CNS involvement on imaging have been described in patients with neurobrucellosis: normal, inflammation, white matter changes and vascular changes. Inflammation is recognized by granulomas, or meningeal, perivascular space, or lumbar nerve roots enhancement [27]. Vascular involvement can also be seen, resulting in lacunar infarcts, small haemorrhages or venous thrombosis [28].

One of the most important differentials for neurobrucellosis in TB endemic areas is neurotuberculosis [29]. In fact, in the countries which are endemic to TB and brucellosis, differentiation between neurotuberculosis and neurobrucellosis is very challenging. Several criteria such as Thwaites and Lancet scoring systems have been introduced for the rapid diagnosis of TB meningitis. However, they can misdiagnose neurobrucellosis as neurotuberculosis [30]. Clinically, hearing loss due to vestibulocochlear nerve involvement has been reported as a frequent and unique feature of neurobrucellosis in differentiation from neurotuberculosis [14]. Accordingly, electrophysiological studies have been suggested to detect subclinical vestibulocochlear nerve involvement, as it may assist in pointing toward the diagnosis of neurobrucellosis [29]. Our study showed CSF protein > 500 mg/dL and severe hypoglycorrhachia were uncommon among cases of neurobrucellosis. Therefore, when a very high CSF protein level

is among the known features of neurotuberculosis, it is uncommon in neurobrucellosis and should raise the possibility of neurotuberculosis or other differentials as the most probable diagnosis.

## Conclusions

Neurobrucellosis is a diagnostic challenge in *Brucella* endemic areas. The symptoms could be mild and non-specific and the classic triad of meningitis is uncommon. Behavior changes are among the important clinical features are neurobrucellosis. Differentiation between neurobrucellosis and systemic brucellosis is important, because more prolonged treatment is indicated for neurobrucellosis and it could be associated with a wide spectrum of complications that require close neurologic monitoring.

Mild CSF pleocytosis of fewer than 50 leukocytes per microliter of CSF was common and identified in about half of the cases of neurobrucellosis. Nevertheless, severe hyperproteinorrhachia and severe hypoglycorrhachia were rare in neurobrucellosis. The yield of *Brucella* culture from CSF and blood is low in cases of neurobrucellosis and the culture-confirmed diagnosis was made in less than 10% of patients.

An important differential for neurobrucellosis in TB endemic areas is neurotuberculosis. When a very high CSF protein level is among the known features of neurotuberculosis, it is rare in neurobrucellosis and should raise the possibility of neurotuberculosis as a more probable diagnosis.

## Acknowledgements

This research was conducted with support from the vice-chancellor for research of Mashhad University of Medical Sciences (Research Project Number 970134 and ethic code of IR.MUMS.MEDICAL.REC.1397.138).

## Author contributions

HN, FS, and AP designed the study. MH and AP performed the research and analyzed the data. FS wrote the first draft of the paper, HN, AP, MH, and FK revised the paper. HR, FS, AP, MH, and FK have read and approved the final manuscript. All authors read and approved the final manuscript.

## Funding

None.

## Availability of data and materials

The data sets generated during the current study are available from the corresponding author on reasonable request.

## Declarations

### Ethics approval and consent to participate

The ethics committee of Mashhad University of Medical Sciences approved this study with the code of IR.MUMS.MEDICAL.REC.1397.138.

### Consent for publication

Not applicable.

### Competing interests

The authors declare that they have no competing interests.

**Author details**

<sup>1</sup>Department of Infectious Diseases and Tropical Medicine, Faculty of Medicine, Mashhad University of Medical Sciences, Mashhad, Iran. <sup>2</sup>Faculty of Medicine, Mashhad University of Medical Sciences, Mashhad, Iran. <sup>3</sup>Department of Radiology, Faculty of Medicine, Mashhad University of Medical Sciences, Mashhad, Iran.

Received: 15 June 2022 Accepted: 9 October 2022

Published online: 14 October 2022

**References**

- Dean AS, Crump L, Greter H, Schelling E, Zinsstag J. Global burden of human brucellosis: a systematic review of disease frequency. *PLoS Negl Trop Dis*. 2012. <https://doi.org/10.1371/journal.pntd.0001865>.
- Leylabadlo HE, Bialvaei AZ, Samadi KH. Brucellosis in Iran: why not eradicated? *Clin Infect Dis*. 2015;61(10):1629–30.
- Boschirolu M-L, Foulongne V, O'Callaghan D. Brucellosis: a worldwide zoonosis. *Curr Opin Microbiol*. 2001;4(1):58–64.
- Pappas G, Papadimitriou P, Akritidis N, Christou L, Tsianos EV. The new global map of human brucellosis. *Lancet Infect Dis*. 2006;6(2):91–9.
- Piroozi B, Moradi G, Safari H, Mohamadi P, Alinia C, Shirzadi MR, et al. Incidence, mortality, and burden of human brucellosis and its geographical distribution in Iran during 2009–2015. *Iran J Public Health*. 2019;48:20–7.
- Turgut M, Haddad FS, De Divitiis O. Neurobrucellosis: clinical, diagnostic and therapeutic features. 2015.
- Buzgan T, Karahocagil MK, Irmak H, Baran AI, Karsen H, Evirgen O, et al. Clinical manifestations and complications in 1028 cases of brucellosis: a retrospective evaluation and review of the literature. *Int J Infect Dis*. 2010;14(6):e469–78.
- Gul HC, Erdem H, Bek S. Overview of neurobrucellosis: a pooled analysis of 187 cases. *Int J Infect Dis*. 2009;13(6):e339–43.
- Erdem H, Inan A, Guven E, Hargreaves S, Larsen L, Shehata G, et al. The burden and epidemiology of community-acquired central nervous system infections: a multinational study. *Eur J Clin Microbiol Infect Dis*. 2017;36(9):1595–611.
- Hatami H, Hatami M, Soori H, Janbakhsh AR, Mansouri F. Epidemiological, clinical, and laboratory features of brucellar meningitis. *Arch Iran Med*. 2010;13(6):486–91.
- Asadipooya K, Dehghanian A, Omrani GH, Abbasi F. Short-course treatment in neurobrucellosis: a study in Iran. *Neurol India*. 2011;59(1):101–3.
- Ranjbar M, Rezaiee AA, Hashemi SH, Mehdipour S. Neurobrucellosis: report of a rare disease in 20 Iranian patients referred to a tertiary hospital. *EMHJ*. 2009;15(1):143–8.
- Mandell G, Raphael D, John B. Mandell, Douglas, and Bennett's principles and practice of infectious diseases. 9th ed. Amsterdam: Elsevier; 2019.
- Guven T, Ugurlu K, Ergonul O, Celikbas AK, Gok SE, Comoglu S, et al. Neurobrucellosis: clinical and diagnostic features. *Clin Infect Dis*. 2013;56(10):1407–12.
- Papadopoulos VE, Patas K, Tountopoulou A, Velonakis G, Boufidou F, Chatzipanagiotou S, et al. Seronegative neurobrucellosis—do we need new neurobrucellosis criteria? *Int J Infect Dis*. 2021;111:124–6.
- Alişkan H. The value of culture and serological methods in the diagnosis of human brucellosis. *Mikrobiyoloji bulteni*. 2008;42(1):185–95.
- Fan S, Ren H, Wei Y, Mao C, Ma Z, Zhang L, et al. Next-generation sequencing of the cerebrospinal fluid in the diagnosis of neurobrucellosis. *Int J Infect Dis*. 2018;67:20–4.
- Daif AK. The value of oligoclonal bands in neurobrucellosis. *Ann Saudi Med*. 1991;11(4):411–3.
- Gul HC, Erdem H, Bek S. Overview of neurobrucellosis: a pooled analysis of 187 cases. *IJID*. 2009;13(6):e339–43.
- Bennett JE, Dolin R, Blaser MJ. Mandell, Douglas, and Bennett's principles and practice of infectious diseases. 2019.
- Ceran N, Turkoglu R, Erdem I, Inan A, Engin D, Tireli H, et al. Neurobrucellosis: clinical, diagnostic, therapeutic features and outcome. Unusual clinical presentations in an endemic region. *Braz J Infect Dis*. 2011;15(1):52–9.
- Sheybani F, Sarvghad MR, Bojdi A, Naderi HR. Brucellar psychosis. *Arch Iran Med*. 2012;15(11):723–5.
- Montazeri M, Sadeghi K, Khalili H, Davoudi S. Fever and psychosis as an early presentation of Brucella-associated meningoencephalitis: a case report. *Med Princ Pract*. 2013;22(5):506–9.
- Obuaya C-C, Gangatharan GT, Karra E. Brucella-induced acute psychosis: a novel cause of acute psychosis. *Case Rep Infect Dis*. 2021;2021:6649717.
- Østergaard AA, Sydenham TV, Nybo M, Andersen ÅB. Cerebrospinal fluid pleocytosis level as a diagnostic predictor? A cross-sectional study. *BMC Clin Pathol*. 2017;17:15.
- Haji-Abdolbagi M, Rasooli-Nejad M, Jafari S, Hasibi M, Soudbakhsh A. Clinical and laboratory findings in neurobrucellosis: review of 31 cases. *Arch Iran Med*. 2008;11(1):21–5.
- Kizilkilic O, Calli C. Neurobrucellosis. *Neuroimaging Clin N Am*. 2011;21(4):927–37,ix.
- Erdem H, Senbayrak S, Meriç K, Batirel A, Karahocagil MK, Hasbun R, et al. Cranial imaging findings in neurobrucellosis: results of Istanbul-3 study. *Infection*. 2016;44(5):623–31.
- Kesav P, Vishnu VY, Khurana D. Is neurobrucellosis the Pandora's box of modern medicine? *Clin Infect Dis*. 2013;57(7):1056–7.
- Erdem H, Senbayrak S, Gencer S, Hasbun R, Karahocagil MK, Sengoz G, et al. Tuberculous and brucellosis meningitis differential diagnosis. *Travel Med Infect Dis*. 2015;13(2):185–91.

**Publisher's Note**

Springer Nature remains neutral with regard to jurisdictional claims in published maps and institutional affiliations.

**Ready to submit your research? Choose BMC and benefit from:**

- fast, convenient online submission
- thorough peer review by experienced researchers in your field
- rapid publication on acceptance
- support for research data, including large and complex data types
- gold Open Access which fosters wider collaboration and increased citations
- maximum visibility for your research: over 100M website views per year

At BMC, research is always in progress.

Learn more [biomedcentral.com/submissions](https://biomedcentral.com/submissions)

