

RESEARCH

Tumor-induced osteomalacia: experience from three tertiary care centers in India

Rimesh Pal¹, Sanjay Kumar Bhadada¹, Awesh Singhare², Anil Bhansali¹, Sadishkumar Kamalanathan³, Manoj Chadha², Phulrenu Chauhan², Ashwani Sood⁴, Vandana Dhiman¹, Dinesh Chandra Sharma⁵, Uma Nahar Saikia⁶, Debajyoti Chatterjee⁶ and Vikas Agashe⁷

¹Department of Endocrinology, Post Graduate Institute of Medical Education and Research, Chandigarh, India

²Department of Endocrinology, P D Hinduja Hospital and Medical Research Centre, Mumbai, India

³Department of Endocrinology, Jawaharlal Institute of Post Graduate Medical Education and Research, Pondicherry, India

⁴Department of Nuclear Medicine, Post Graduate Institute of Medical Education and Research, Chandigarh, India

⁵Division of Endocrinology, Rabindranath Tagore Medical College, Udaipur, India

⁶Department of Histopathology, Post Graduate Institute of Medical Education and Research, Chandigarh, India

⁷Department of Orthopaedics, P D Hinduja Hospital and Medical Research Centre, Mumbai, India

Correspondence should be addressed to S K Bhadada: bhadadask@rediffmail.com

Abstract

Tumor-induced osteomalacia (TIO) is a rare paraneoplastic syndrome characterized by recalcitrant hypophosphatemia. Reports from the Indian subcontinent are scarce, with most being single center experiences involving few patients. Herein, we conducted a retrospective analysis of 30 patients of TIO diagnosed at three tertiary care hospitals in India. Patients with persistent hypophosphatemia (despite correction of hypovitaminosis D), normocalcemia, elevated alkaline phosphatase, low TmP/GFR and elevated or 'inappropriately normal' FGF23 levels were labeled as having TIO. They were sequentially subjected to functional followed by anatomical imaging. Patients with a well-localized tumor underwent excision; others were put on phosphorous and calcitriol supplementation. The mean age at presentation was 39.6 years with female:male ratio of 3:2. Bone pain (83.3%) and proximal myopathy (70%) were the chief complaints; 40% of cases had fractures. The mean delay in diagnosis was 3.8 years. Tumors were clinically detectable in four patients (13.3%). The mean serum phosphate was 0.50 mmol/L with a median serum FGF23 level of 518 RU/mL. Somatostatin receptor-based scintigraphy was found to be superior to FDG-PET in tumor localization. Lower extremities were the most common site of the tumor (72%). Tumor size was positively correlated with serum FGF23 levels. Twenty-two patients underwent tumor resection and 16 of them had phosphaturic mesenchymal tumors. Surgical excision led to cure in 72.7% of patients whereas disease persistence and disease recurrence were seen in 18.2% and 9.1% of cases, respectively. At the last follow-up, serum phosphate in the surgically treated group was significantly higher than in the medically managed group.

Key Words

- ▶ tumor-induced osteomalacia
- ▶ FGF23
- ▶ hypophosphatemia
- ▶ phosphaturic mesenchymal tumor

Endocrine Connections
(2019) **8**, 266–276

Introduction

Tumor-induced osteomalacia (TIO), also known as oncogenic osteomalacia, is a rare paraneoplastic syndrome characterized by persistent hypophosphatemia. The basic pathophysiology of underlying hypophosphatemia is increased renal phosphate wasting consequent to raised

levels of circulating phosphatonins. The best-characterized phosphatonin is fibroblast growth factor 23 (FGF23), a 32kDa polypeptide consisting of 251 amino acids (1). In addition, other phosphatonins like secreted frizzled protein-4, matrix extracellular phosphoglycoprotein

(MEPE), FGF 7 and certain non-collagenous matrix proteins called SIBLING have also been implicated (2, 3, 4, 5, 6, 7). In most cases, small, benign, mesenchymal soft tissue tumors are responsible for the increased FGF23 production (8, 9). Besides causing phosphaturia, FGF23 inhibits renal 1α -hydroxylase, the enzyme that converts 25-hydroxy vitamin D to its active form, 1,25-dihydroxy vitamin D (10). Low levels of active vitamin D further impairs intestinal absorption of phosphate and deters mineralization of the osteoid matrix. Chronic hypophosphatemia leads to skeletal manifestations of osteomalacia in adults and rickets in children (11). Adults complain of bone pains, fatigue, proximal myopathy and fragility fractures (12). Untreated TIO leads to significant morbidity and can be debilitating (13). Fortunately, complete tumoral excision leads to rapid normalization of biochemical parameters and resolution of symptoms (14). Around 300 cases of TIO have been reported worldwide, however reports from the Indian subcontinent are limited (2, 15, 16, 17, 18, 19, 20, 21). Herein, we describe the clinical features, biochemical parameters, imaging modalities and the treatment outcome in 30 patients of TIO diagnosed at three tertiary care hospitals in India.

Materials and methods

A retrospective analysis of the medical records of TIO cases diagnosed at three tertiary care hospitals from January 2011 to December 2017 was conducted.

All patients (more than 18 years of age) who presented to us with symptoms suggestive of osteomalacia (namely bone pain, proximal muscle weakness and/or fragility fractures) underwent a detailed historical evaluation with special emphasis on duration of symptoms and similar family history. All patients who had a similar family history were excluded as they were more likely to be hereditary causes of hypophosphatemic osteomalacia rather than TIO. A thorough physical examination, concentrating on any 'lumps or bumps' present on the body, was performed in all patients.

Blood samples for biochemical investigations were collected after 8 h of overnight fasting. Serum calcium (reference range (RR) 2.15–2.55 mmol/L), inorganic phosphate (RR 0.87–1.45 mmol/L), albumin (RR 4.93–6.96 μ mol/L), alkaline phosphatase (RR 40–129 IU/L) and creatinine (RR 35.36–106.06 μ mol/L) were measured by autoanalyzer (Roche Diagnostics, Modular P 800). Calcium values were corrected for respective serum albumin levels. Serum iPTH (RR 1.6–6.9 pmol/L)

and 25(OH)D (RR 27.1–107 nmol/L) were measured by electrochemiluminescence assay using commercially available kits (Elecsys 2010 system, Roche Diagnostic). Those having hypovitaminosis D at the time of presentation were parenterally supplemented with 6 lakhs IU of cholecalciferol and a biochemical panel was repeated after 4 weeks. Patients who remained symptomatic and continued to have hypophosphatemia even after correction of serum vitamin D levels were suspected of having hypophosphatemic osteomalacia. In them, subsequently, TmP/GFR was calculated with the help of the standard nomogram (22). Finally, those patients having refractory hypophosphatemia, normocalcemia, elevated ALP and low TmP/GFR underwent estimation of serum FGF23 levels, using a two-site enzyme-linked immunosorbent assay (Human FGF23 (C-Term) ELISA, Quidel Immutopics, RR 0–150 RU/mL, the coefficient of variation <10%). Patients with the above biochemical profile and elevated or '*inappropriately normal*' FGF23 levels were labeled as having TIO. Written informed consent for publication of their clinical details and/or clinical images was obtained from all the patients. Ethical clearance for the study was obtained from the Institutional Ethical Committee, Post Graduate Institute of Medical Education and Research, Chandigarh, India.

Biochemical confirmation was followed by imaging studies in an attempt to localize a culprit tumor. Functional imaging was carried out in most cases using somatostatin receptor-based scintigraphy (^{68}Ga -DOTATATE/DOTANOC, $^{99\text{m}}\text{Tc}$ -HYNIC-TOC scintigraphy), although ^{18}F -FDG-PET/CT scan was used in some of the patients. Anatomical tumor localization was done using contrast-enhanced computed tomography (CT) or magnetic-resonance imaging (MRI) depending upon the nature of the suspected lesion with CT being preferred for bony lesions and MRI being preferred for soft tissue lesions. A thorough skeletal survey was performed in all patients including radiographs of the skull, cervical, thoracic, lumbosacral spine (antero-posterior/lateral), bilateral shoulders with proximal humeri, both bones of forearm, hands, rib cage, pelvis, proximal femur and both bones of the leg.

Patients with a well-localized tumor underwent excision, and post-surgery serum phosphate level was monitored daily till it got normalized. Serum FGF23 level was repeated 2 months after tumor resection. Patients with no tumor localization or surgically inaccessible tumors were medically managed with oral phosphate and calcitriol supplementation. Phosphate was supplemented in the form of sodium phosphate granules at a starting dose of 20 mg/kg/day in four to five divided doses which

was gradually hiked up to a dose of 50 mg/kg/day in an attempt to achieve serum phosphate in the low normal range. Calcitriol was supplemented at a starting dose of 20 ng/kg/day in three divided doses and was titrated based on serum iPTH and urinary calcium levels. A baseline ultrasonography of the kidneys was done in all medically treated patients to rule out nephrolithiasis/nephrocalcinosis and was repeated half yearly. Surgically treated patients presenting with recurrence or persistence of symptoms underwent repeat imaging in an attempt to localize any residual or recurrent lesion. Subsequently, they either were reoperated or put on medical management. Serum phosphate levels at the last follow-up were compared between the surgically treated and the medically managed groups.

Statistical analysis was carried out using the Statistical Package for Social Sciences (SPSS) 23.0 software program (SPSS Inc.). Shapiro–Wilk test was used to check normality of data. Normally distributed variables were expressed as mean ± s.d. Correlations between serum phosphorous, FGF23, tumor size and SUV_{max} were calculated using Spearman correlation. Student’s *t*-test (independent samples) was used to compare serum phosphate levels at initial presentation and the last follow-up as well as pre- and postoperative serum FGF23 levels.

Results

Over a period of 7 years from 2011 to 2017, a total of 30 cases of TIO were diagnosed at the three tertiary care hospitals of India. The demographic data and the biochemical investigations of all the 30 TIO patients have been summarized in Table 1. The chief presenting complaints were bone pain (83.3%), followed by proximal muscle weakness (70%). Pathological fractures were seen in 12 patients (40%); the most common site being the neck of femur, however none had vertebral fractures. The mean age of patients with and without fractures was comparable (40.0 vs 40.4 years). Physical examination could locate the culprit tumors in four (13.3%) patients (Table 2). Three of them were visible to the naked eye (patient 8 (over the right leg just below the knee), patient 11 (over the back) and patient 17 (over the lateral aspect of the left leg)) (Fig. 1). Patient 9, a 40-year-old female, had a palpable firm, globular mass in the right gluteal region that was picked up on dedicated physical examination.

Functional localization of the lesion was undertaken in all but one patient (patient 17, who had a visible lump over the lateral aspect of the left leg, in whom

only a contrast-enhanced computerized tomography was performed) (Table 3). Whole-body somatostatin receptor (SSTR)-based scintigraphy was performed in most patients, namely, ⁶⁸Ga-DOTATATE/DOTANOC scintigraphy in 20 patients and ^{99m}Tc-HYNIC-TOC scan in two patients (Fig. 2). ¹⁸F-FDG-PET was performed in six patients while both SSTR-based scintigraphy and FDG-PET was done in one patient (and both had failed to localize any tracer-avid lesion). Subsequently, a definite anatomical lesion could be localized in 25 patients (83.3%). The most common site of tumor localization was the lower extremity (72%) followed by the nasal cavity and paranasal sinuses (16%). One patient had a subcutaneous lesion over the back, while in two patients the lesion was localized in the mandible (patients 2 and 28). Most of the lesions were soft tissue tumors (60%), while the rest (40%) were seen to arise from bones. There was a statistically significant positive correlation between tumor size and FGF23 levels, while there was no significant correlation between SUV_{max} (maximum standardized uptake volume obtained from SSTR-based scintigraphy) and serum FGF23 levels.

Out of the 25 patients in whom a definite tumor could be localized, 22 of them subsequently underwent surgery (patients 1 to 22). The most common histopathology was that of a phosphaturic mesenchymal tumor (16 patients, 72.7%) (Fig. 3) followed by hemangiopericytoma (3 patients, 13.6%). Two patients had giant cell tumors (patients 3 and 14), while one had an arteriovenous hemangioma of the left nasal cavity (patient 4). Postoperatively, serum phosphorous normalized in 18 patients, two of them (9.1%) had a local recurrence and required reoperation (patients 12 and 16). Serum phosphorous did not normalize in four patients (18.2%)

Table 1 Summary of the demographic data and biochemical investigations of all the 30 TIO patients.

Parameter	Value
Mean age (range)	39.6 ± 11.9 (19–67) years
Female:Male	3:2
Mean delay in diagnosis (range)	3.8 (0.5–15) years
Mean serum phosphate (range)	0.50 ± 0.13 (0.23–0.78) mmol/L
Mean TmP GFR (range)	0.36 ± 0.16 (0.07–0.74) mmol/L
Mean corrected serum calcium	2.24 ± 0.18 mmol/L
Median serum ALP (IQR)	230 (177–404) IU/L
Median serum iPTH (IQR)	6.76 (5.37–10.27) pmol/L
Median serum 25(OH)D (IQR)	75.4 (52.1–129) nmol/L
Median serum FGF23 (IQR)	518 (102–6235) RU/mL



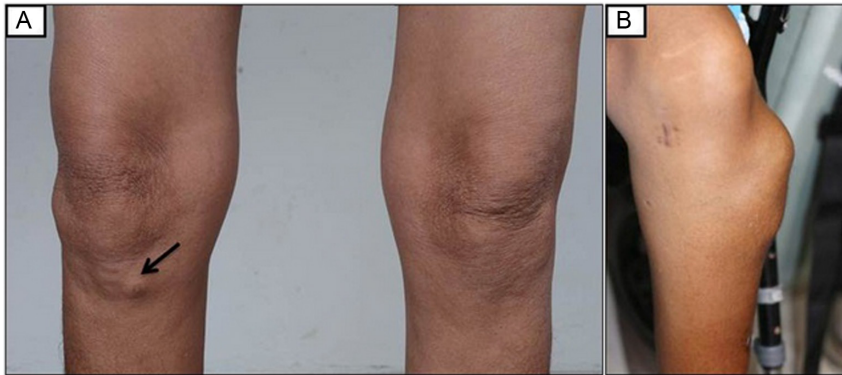

Figure 1

Clinical photographs of patient 8 showing a small lump just below the medial aspect of the right knee (A, marked in black arrow) and patient 17 showing a large lobulated lump over the lateral aspect of the upper left leg (B).

with persistent disease (patients 2, 3, 14 and 19). They were subsequently put on oral phosphorous and calcitriol supplementation. Postoperative serum FGF23 levels were available in 17 patients and there was a statistically significant decline in FGF23 levels compared to baseline ($P=0.002$). Patient 2 had persistent disease and postoperative FGF23 levels showed a rise (307 vs 201 RU/mL at baseline). In another patient with persistent disease (patient 14), FGF23 remained high (1216 vs 3990 RU/mL at baseline).

Surgery could not be done in eight patients; five of them did not have tumor localization (patients 23, 25, 26, 28, 29), one had a surgically inaccessible tumor (patient 27) and two patients were not willing for surgery (patients 24, 30). They were put on medical management. Baseline mean serum phosphate in the medically and surgically managed groups was almost similar (0.45 vs 0.55 mmol/L,

$P=0.217$). At their last follow-up, the mean serum phosphorous in the surgically treated group was higher than the medically treated group (1.00 vs 0.80 mmol/L, $P=0.006$).

Discussion

We have herein presented a retrospective series of 30 cases of TIO diagnosed at three tertiary care institute of the country over a period of 7 years. Our patients had a relatively younger age at presentation. Bone pain and proximal myopathy were the principal presenting complaints; fractures were seen in only 40% of the patients. The detailed physical examination was rewarding in four patients for detecting the primary lesion. SSTR-based scintigraphy proved superior to conventional

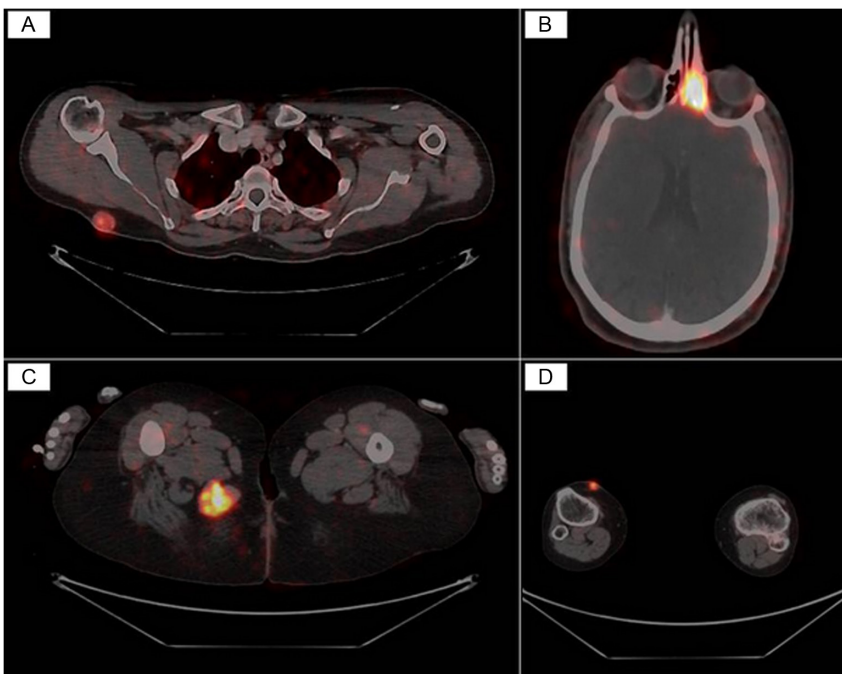

Figure 2

Fused ^{68}Ga -DOTATATE PET/CT images showing focal tracer-avid lesions over the right back (A, patient 11), left nasal cavity (B, patient 10), right gluteal region (C, patient 9) and medial aspect of the leg just below the right knee (D, patient 8).

Table 2 Demographic data and biochemical investigations of individual TIO patients ($n = 30$).

Patient	Age/sex	Phosphate (mmol/L)	Corrected calcium (mmol/L)	ALP (IU/L)	iPTH (pmol/L)	25(OH) D (nmol/L)	TmP GFR (mmol/L)	FGF23 (RU/mL)	Phosphate at last follow-up (mmol/L)
1	55/M	0.55	2.28	395	6.04	59.9	0.07	288	1.03
2	28/M	0.42	2.15	314	7.48	174	0.19	201	0.68
3	26/F	0.23	2.05	343	28.95	64.9	0.19	918	0.71
4	52/F	0.58	2.30	351	5.63	27.2	0.19	814	1.10
5	34/F	0.65	2.28	240	4.52	174	0.17	148	1.36
6	51/M	0.52	2.50	178	6.42	135	0.25	264	1.20
7	36/F	0.48	2.23	324	3.17	74.9	0.23	1239	1.20
8	44/F	0.48	2.30	476	7.35	56.9	0.42	349	1.23
9	40/F	0.42	2.18	149	4.45	38.9	0.34	523	1.55
10	58/M	0.39	2.18	160	10.19	81.9	0.18	513	1.49
11	53/F	0.23	2.35	180	8.29	113	0.20	1936	1.13
12	56/F	0.78	2.30	490	4.73	39.9	0.46	550	0.65
13	41/F	0.45	2.03	212	31.60	160	0.52	1771	1.00
14	30/M	0.71	2.18	173	6.37	115	0.65	3990	0.32
15	49/M	0.55	2.20	141	13.68	187	0.29	2581	1.13
16	36/F	0.65	2.08	467	6.51	84.9	0.39	2407	0.97
17	43/F	0.29	2.35	189	11.88	152	0.45	4298	0.90
18	37/M	0.39	2.23	160	10.53	123	0.55	6435	1.03
19	67/M	0.45	2.35	433	5.65	74.4	0.74	244	0.65
20	29/F	0.42	2.03	528	6.03	67.1	0.40	102	0.87
21	42/M	0.55	2.20	475	5.31	53.2	0.50	257	1.03
22	25/M	0.42	2.23	488	2.00	48.9	0.40	2620	0.90
23	38/F	0.45	2.50	220	5.40	75.9	0.29	1110	0.78
24	28/M	0.58	2.35	324	9.65	44.4	0.53	193	0.71
25	52/F	0.48	2.13	340	8.48	102	0.11	258	0.78
26	28/F	0.74	2.33	139	4.44	127	0.61	669	0.87
27	19/M	0.71	2.30	212	18.02	48.4	0.36	341	0.74
28	31/F	0.58	2.25	188	7.01	53.9	0.46	451	0.84
29	35/F	0.48	2.28	160	9.41	42.7	0.36	197	0.94
30	26/F	0.39	2.30	178	13.51	174	0.36	1628	0.81

FDG-PET in localizing the culprit tumors. Soft tissue tumors were more commonly encountered than bony tumors with thighs being the predominant site. The most common histological tumor subtype was phosphaturic mesenchymal tumor-mixed connective tissue type. Surgical excision led to cure in 72.7% of patients; disease persistence and disease recurrence were seen in 18.2% and 9.1% of cases, respectively.

The mean age of our patients at the time of initial presentation was 39.6 years which is about half a decade earlier than what has been reported in world literature (23, 24, 25). It is however in congruence with an earlier report from India (15), possibly implying that TIO tends to present somewhat earlier in our population. There was a female:male ratio of 3:2. Usually, TIO shows no gender predilection and tends to affect males and females equally (24, 26, 27), hence, the female dominance of our series could merely reflect referral bias. However, occasional case series depicting a female preponderance has been reported in the past (28, 29). Most of our patients complained of bone pain

and proximal muscle weakness. However, only 40% of our patients had radiologically proven pathological fractures. This appears fairly low when compared to world literature that has reported fracture rates as high as 84–100% (23, 24). The mean delay in presentation was 3.8 years, which is very similar to earlier reports (23, 30). Thirteen percent of the tumors were clinically identifiable as palpable or visible lumps, highlighting the importance of a thorough head-to-toe examination.

Biochemical investigations revealed hypophosphatemia and normocalcemia in all patients. Hypophosphatemia was severe in 60% of the patients having serum phosphate levels below 0.50 nmol/L. Only 43.3% of the cases were vitamin D deficient or insufficient, as opposed to 70–100% of the general population in the Indian subcontinent (31). This is because most of our patients had been supplemented with vitamin D as an empirical treatment at primary care hospitals. The calculated TmP/GFR was low (compared to age- and sex-specific reference range) in all the patients, implying renal phosphate wasting. Serum FGF23 levels were elevated above the upper limit of the

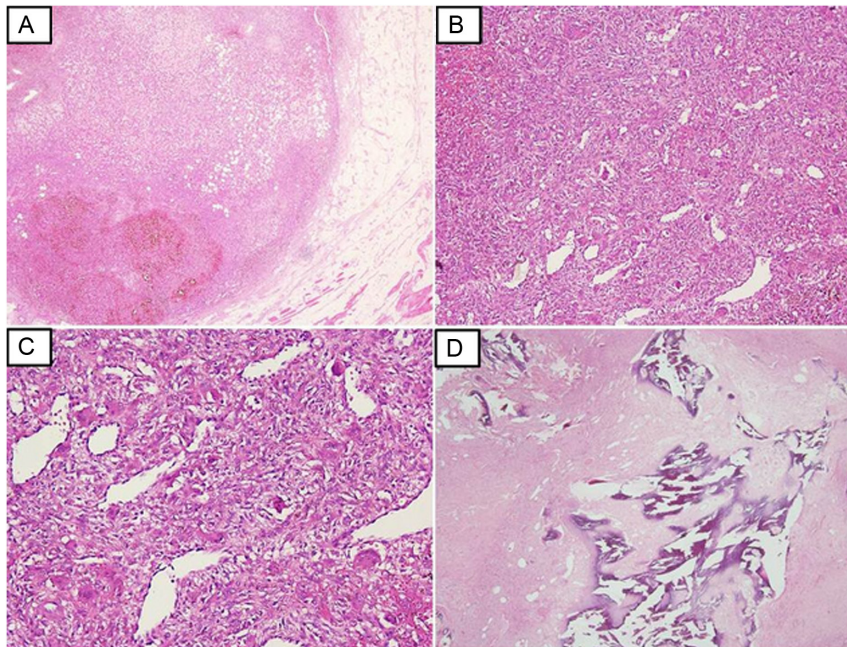

**Figure 3**

Photomicrograph of a phosphaturic mesenchymal tumor-mixed connective tissue type. (A) Photomicrograph showing a relatively well-circumscribed and focally tissue permeating mass (hematoxylin and eosin; 20 \times). (B and C) Myoid spindle cell component along with hemangiopericytomatous blood vessels and scattered osteoclastic giant cells and siderophages (hematoxylin and eosin) (100 \times ; 4b) (200 \times ; 4c). (D) Other areas showing areas of grungy calcification along with the spindle cell component (hematoxylin and eosin; 40 \times).

assay range in all but two patients (patients 5 and 20). These two patients had serum FGF23 levels of 102 and 147 RU/mL with a corresponding serum phosphate of 0.42 and 0.65 nmol/L, respectively, implying 'inappropriately normal' FGF23 for the degree of hypophosphatemia (30, 32). Moreover, estimation of FGF23 in our patients was done with C-terminal assay, the sensitivity of which does not reach 100% (33, 34). Other phosphatonins could also be implicated in causing phosphaturia in these two patients (4, 5, 6, 7, 35). We could not find any statistically significant correlation between serum phosphate and FGF23 levels ($r_s = -0.22$, $P = 0.24$), probably because serum phosphate correlates with FGF23 measured by the intact assay rather than by the C-terminal assay (36).

Functional imaging (SSTR-based scintigraphy or FDG-PET) could localize a tracer-avid lesion in 28 out of 29 patients. However subsequent attempt at anatomical localization could pinpoint a culprit lesion in only 25 patients. The concordance rate between SSTR-based scintigraphy and anatomical imaging (defined as the ability of both the imaging modalities to localize a common lesion) was 100%, while concordance between FDG-PET and anatomical imaging was only 50%. The superiority of SSTR-based scintigraphy over FDG-PET in localizing culprit lesions in TIO is well documented in world literature (37, 38, 39). Most of the localized lesions were of soft tissue origin (60%). Forty percent of the tumors were seen to arise from bones, similar to what has been reported in most case series (24, 28). Although recent literature supports no clear anatomical

predilection for the tumors (11), we found a striking lower limb predominance (72%); thighs being the most common site. Two of our patients had multifocal benign tumors (patients 19 and 21), something that has rarely been reported (16, 21, 40, 41). One of them (patient 21), a 42-year-old male (16), had an FDG-avid nodule in the right leg (measuring 0.9 \times 0.6 \times 1.0 cm) and a synchronous non-FDG-avid nodule in the left thigh that was picked up on MRI (measuring 0.8 \times 0.7 cm). Excision of the FDG-avid nodule did not lead to the resolution of hypophosphatemia. However, when the non-FDG-avid lesion was removed, hypophosphatemia settled, and serum FGF23 came down to 22 RU/mL.

Data on tumor size (as noted on CT/MRI) was available in 17 patients. Tumor size and serum phosphate were negatively correlated, though not statistically significant ($r_s = -0.13$, $P = 0.61$); on the contrary, there was a statistically significant positive correlation between tumor size and serum FGF23 levels ($r_s = 0.57$, $P = 0.016$), highlighting the fact that tumor size probably dictates the FGF23 levels. Data on maximum standardized uptake volume (SUV_{max}) from ^{68}Ga -labeled peptide scintigraphy was available in 15 patients. No statistically significant correlation between SUV_{max} and serum FGF23 levels ($r_s = -0.17$, $P = 0.51$) was found. Since SUV_{max} is a surrogate marker of SSTR expression (42), it may be inferred that signal transduction via somatostatin receptors is possibly not involved in the regulation of FGF23 secretion by the tumor tissue. As firm evidence to our hypothesis is the

Table 3 Various functional and anatomical imaging modalities used for tumor localization and histopathology of the tumors that were excised.

Patient	Functional imaging used	Site localized on functional imaging	Anatomical imaging used	Site localized on anatomical imaging	Tissue of origin	Histopathology
1	⁶⁸ Ga-DOTATATE	Right thigh	CEMRI	Concordant	Soft tissue	PMTMCT
2	⁶⁸ Ga-DOTATATE	Mandible	CECT	Concordant	Bone	HPT
3	⁶⁸ Ga-DOTATATE	Head of left fibula	CECT	Concordant	Bone	GCT
4	⁶⁸ Ga-DOTATATE	Right nasal cavity	CECT	Concordant	Soft tissue	AV hemangioma
5	⁶⁸ Ga-DOTATATE	Right thigh	CEMRI	Concordant	Soft tissue	PMTMCT
6	⁶⁸ Ga-DOTATATE	Shaft of right femur	CECT	Concordant	Bone	PMTMCT
7	⁶⁸ Ga-DOTATATE	Right maxillary sinus	CECT	Concordant	Soft tissue	PMTMCT
8	⁶⁸ Ga-DOTATATE	Right leg	CECT	Concordant	Soft tissue	PMTMCT
9	⁶⁸ Ga-DOTATATE	Right gluteal region	CEMRI	Concordant	Soft tissue	PMTMCT
10	⁶⁸ Ga-DOTATATE	Left nasal cavity	CECT	Concordant	Soft tissue	HPT-sinonasal type
11	⁶⁸ Ga-DOTATATE	Right back	CECT	Concordant	Soft tissue	PMTMCT
12	⁶⁸ Ga-DOTATATE	Right pelvic blade	CEMRI	Concordant	Bone	PMTMCT
13	⁶⁸ Ga-DOTANOC	Right thigh	CECT	Concordant	Soft tissue	PMTMCT
14	FDG-PET	Left thigh	CECT	Concordant	Soft tissue	GCT
15	⁶⁸ Ga-DOTANOC	Right acetabulum	CEMRI	Concordant	Bone	PMTMCT
16	FDG-PET	Left nasal cavity	CECT	Concordant	Soft tissue	HPT-lipomatous type
17	NOT DONE	NA	CECT	Left proximal fibula	Bone	PMTMCT
18	⁶⁸ Ga-DOTANOC	Right heel	CEMRI	Concordant	Soft tissue	PMTMCT
19	^{99m} Tc-HYNIC-TOC	Right medial femoral condyle and S2 vertebral body	CECT	Concordant	Bone	PMT – osteoblastoma-like variant
20	^{99m} Tc-HYNIC-TOC	Left thigh	CEMRI	Concordant	Soft tissue	PMTMCT
21	FDG-PET	Right thigh	CECT and CEMRI	Left thigh	Soft tissue	PMTMCT
22	FDG-PET	Right proximal fibular shaft	CECT	Concordant	Bone	PMTMCT
23	FDG-PET	Left ala of sacrum	CEMRI	Not localized	NA	NA
24	⁶⁸ Ga-DOTATATE	Head of left femur	CEMRI	Concordant	Bone	NA
25	⁶⁸ Ga-DOTATATE	Right patella	CECT	Not localized	NA	NA
26	⁶⁸ Ga-DOTATATE and FDG-PET	Not localized	NOT DONE	NA	NA	NA
27	⁶⁸ Ga-DOTATATE	Right obturator muscle	CEMRI	Concordant	Soft tissue	NA
28	⁶⁸ Ga-DOTATATE	Mandible	CECT	Not localized	NA	NA
29	FDG-PET	C4 vertebra	CECT	Not localized	NA	NA
30	⁶⁸ Ga-DOTATATE	Mid-left fibula	CECT	Concordant	Bone	NA

NA, not applicable.

fact that octreotide, a somatostatin receptor ligand, is largely ineffective in correcting the biochemical abnormalities in TIO (43, 44, 45).

All the resected tumors ($n=22$) were benign in nature. Sixteen of them (72.7%) were found to have phosphaturic mesenchymal tumors (PMT) with the mixed connective tissue variant (PMTMCT) being most commonly seen in 15 patients, while one had an osteoblastoma-like variant. Three patients (13.6%) had hemangiopericytomas while two had giant cell tumors (GCTs) and the other harbored an arteriovenous hemangioma. The present data is consistent with world literature showing a predominance of PMTMCT cases (23, 24).

Although surgery remains the mainstay of therapy, other treatment modalities have been tried with varying degrees of success. Image-guided ablation using different techniques (including percutaneous ethanol ablation, radiofrequency ablation and cryoablation) offers a minimally invasive and safe treatment option for patients with inoperable TIO. However efficacy varies, and long-term effects are not known (46, 47, 48). Radiotherapy, as either an adjuvant or a primary treatment modality, remains a viable option for unresectable or incompletely resected tumors (49, 50). Deliberate total parathyroidectomy as a novel treatment approach has also been advocated in refractory cases (2).

Cinacalcet and octreotide have been tried with variable success (51, 52). In addition, anti-FGF23 antibody, also known as KRN23 (Burosumab) is being evaluated for the treatment of TIO (53).

Postoperatively serum phosphorous normalized in 18 out of 22 patients over a period of 3 days to 2 months. Two patients (9.1%) had a local recurrence within 6 months and had to be reoperated. A local recurrence rate of <5% has been reported in world literature (54), mostly in patients harboring a malignant tumor or in whom the operating surgeon was not able to resect the tumor en bloc; the latter being the most likely reason in our two patients. In four patients (18.2%), serum phosphorous never got normalized, and they were believed to have persistent disease. Disease persistence following surgical excision is well documented in literature (55). Repeat SSTR-based scintigraphy in these four patients revealed a new tracer-avid lesion in the right femur in one patient and the right foot of another patient. However, CEMRI was inconclusive. The other two patients had local residues but were unwilling for repeat surgery.

Postoperative FGF23 levels showed a statistically significant decline compared to preoperative values (Fig. 4). However, contrary to our expectations, FGF23 levels did not fall below the upper limit of the reference range of the assay (0–150RU/mL) in four patients with unequivocal evidence of clinical and biochemical cure. This highlights the fact that the percentage decline in FGF23 after surgery, rather than the absolute value, correlates with disease cure. The mean percentage decline in FGF23 that was associated with clinical and biochemical cure was 81.1% (range 27.5%–99.2%).

Serum phosphate in the surgically treated group was significantly higher at their last follow-up compared to the medically managed group ($P=0.006$) (Fig. 5). However, even within the medically managed group, serum phosphate level at the last follow-up was significantly higher compared to baseline values ($P=0.001$). Thus, phosphate and calcitriol supplementation in TIO patients, in whom the tumor cannot be localized, does improve biochemical milieu, whether this translates into improved quality of life is however debatable.

The principal strength of the study is the relatively large sample size. Prior case series from India were mostly single center experiences and had included no more than nine patients (15). On the contrary, this was a multicenter study involving 30 patients with cases being recruited from three tertiary care hospitals catering to the northern, western and southern parts of the nation. In addition, somatostatin receptor-based scintigraphy was used in

most of the patients which is the best imaging modality as per published literature. Moreover, an attempt was made to correlate tumor characteristics with serum FGF23 levels (which might bear therapeutic implications) which, to the best of our knowledge, have never been reported earlier. The primary limitation of our study is the fact that not all of our patients underwent surgery; eight patients in whom either the tumor could not be anatomically localized or was unwilling for surgery were put on medical management. Hence, data on tumor histology was not available in these eight patients. Lastly, we measured serum FGF23 levels by C-terminal ELISA technique that measures both intact FGF23 and C-terminal fragments of FGF23. Traditionally it was believed that intact FGF23 was the only biologically active molecule mediating phosphaturia (56). Hence estimation of both intact and C-terminal fragments of FGF23 would theoretically overestimate the actual bioactivity of the circulating molecule.

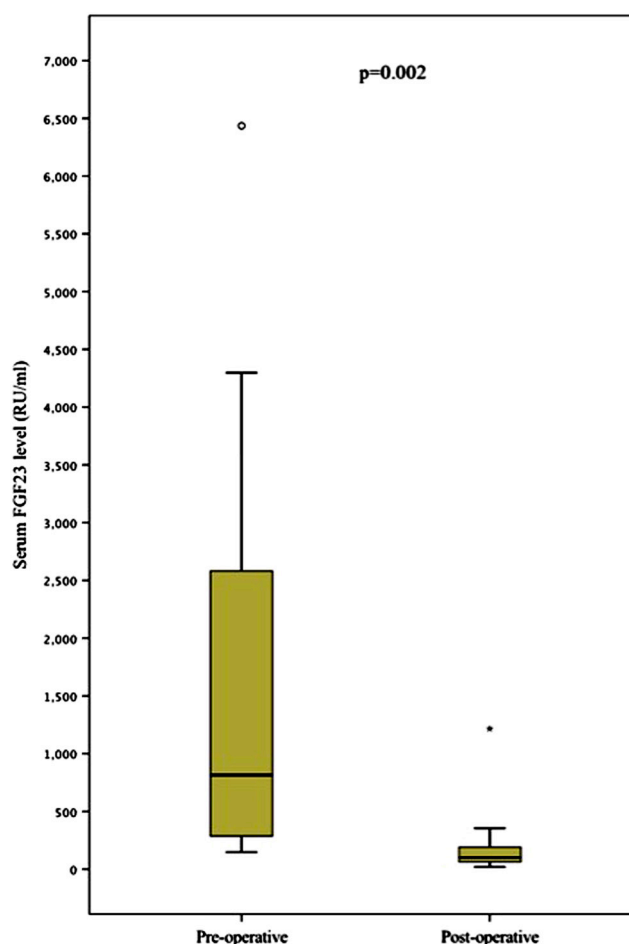

Figure 4 Box and whisker plot showing preoperative and postoperative serum FGF23 levels in 17 surgically treated TIO patients ($P = 0.002$).

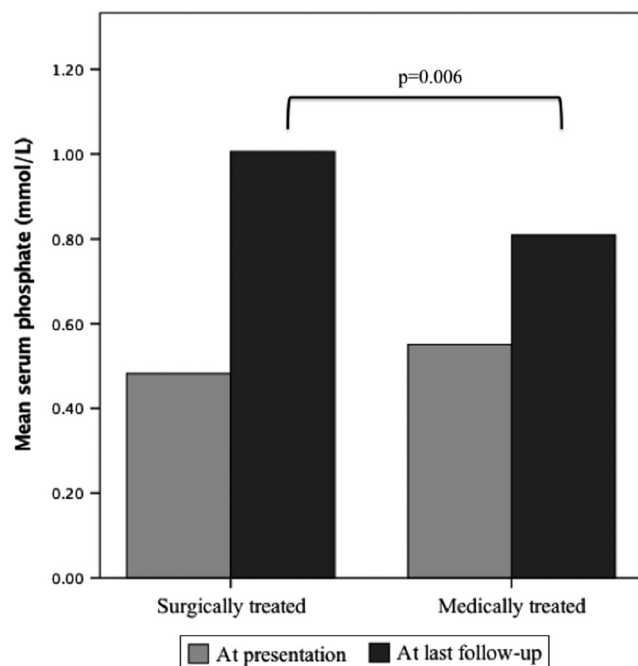

Figure 5 Bar diagram showing serum phosphate levels in surgically ($n = 22$) and medically ($n = 8$) treated TIO patients as measured at presentation ($P = 0.217$) and at their last follow-up ($P = 0.006$).

However, animal studies have shown that carboxyl terminal fragments of FGF23 are phosphaturic (57); the same might hold true for humans as well, and in fact, estimation of FGF23 by C-terminal ELISA might correlate better with bioactivity.

In conclusion, TIO should always be kept as a differential diagnosis while evaluating a patient for osteomalacia. Persistent hypophosphatemia despite normalization of vitamin D status in the absence of a similar family history strengthens the possibility of TIO. A thorough physical examination is always rewarding and might obviate the need for imaging. Serum FGF23 levels may be ‘inappropriately normal’ for the degree of hypophosphatemia. Somatostatin receptor-based scintigraphy should be used as the preferred imaging modality to localize the tumor. Surgical resection offers a definitive cure, however, recurrences do occur and long-term follow-up is necessary.

Declaration of interest

The authors declare that there is no conflict of interest that could be perceived as prejudicing the impartiality of the research reported.

Funding

This research did not receive any specific grant from any funding agency in the public, commercial or not-for-profit sector.

Author contribution statement

R P and S K B helped in the study design. The study was conducted by R P, S K B and A B. Data collection was done by V D, A S, S K, M C, P C, D C S and V A. A S D provided scintigraphy data. U N S and D C provided histopathology data. Data analysis was done by R P and V D. Data interpretation was done by S K B, R P and A B. R P, S K B, S K, A S D and M C helped in drafting the manuscript. S K B, S K, A S D and A S revised the manuscript content. R P, S K B, A B, A S, M C, P C and S K. S K B approved the final version of the manuscript and take responsibility for the integrity of the data analysis.

References

- Liu S & Quarles LD. How fibroblast growth factor 23 works. *Journal of the American Society of Nephrology* 2007 **18** 1637–1647. (<https://doi.org/10.1681/ASN.2007010068>)
- Bhadada SK, Palnitkar S, Qiu S, Parikh N, Talpos GB & Rao SD. Deliberate total parathyroidectomy: A potentially novel therapy for tumor-induced hypophosphatemic osteomalacia. *Journal of Clinical Endocrinology and Metabolism* 2013 **98** 4273–4278. (<https://doi.org/10.1210/jc.2013-2705>)
- Carpenter TO, Ellis BK, Insogna KL, Philbrick WM, Sterpka J & Shimkets R. Fibroblast growth factor 7: an inhibitor of phosphate transport derived from oncogenic osteomalacia-causing tumors. *Journal of Clinical Endocrinology and Metabolism* 2005 **90** 1012–1020. (<https://doi.org/10.1210/jc.2004-0357>)
- Rowe PS, Kumagai Y, Gutierrez G, Garrett IR, Blacher R, Rosen D, Cundy J, Navvab S, Chen D, Drezner MK, et al. MEPE has the properties of an osteoblastic phosphatonin and minihibin. *Bone* 2004 **34** 303–319. (<https://doi.org/10.1016/j.bone.2003.10.005>)
- Schiavi SC & Moe OW. Phosphatonins: a new class of phosphate-regulating proteins. *Current Opinion in Nephrology and Hypertension* 2002 **11** 423–430. (<https://doi.org/10.1097/00041552-200207000-00009>)
- Shaikh A, Berndt T & Kumar R. Regulation of phosphate homeostasis by the phosphatonins and other novel mediators. *Pediatric Nephrology* 2008 **23** 1203–1210. (<https://doi.org/10.1007/s00467-008-0751-z>)
- Berndt T, Craig TA, Bowe AE, Vassiliadis J, Reczek D, Finnegan R, Jan De Beur SM, Schiavi SC & Kumar R. Secreted frizzled-related protein 4 is a potent tumor-derived phosphaturic agent. *Journal of Clinical Investigation* 2003 **112** 785–794. (<https://doi.org/10.1172/JCI18563>)
- Alonso G & Varsavsky M. Tumour-induced osteomalacia: an emergent paraneoplastic syndrome. *Endocrinología y Nutrición* 2016 **63** 181–186. (<https://doi.org/10.1016/j.endonu.2015.10.011>)
- Weidner N. Review and update: oncogenic osteomalacia-rickets. *Ultrastructural Pathology* 1991 **15** 317–333. (<https://doi.org/10.3109/01913129109016242>)
- Perwad F & Portale AA. Vitamin D metabolism in the kidney: regulation by phosphorus and fibroblast growth factor 23. *Molecular and Cellular Endocrinology* 2011 **347** 17–24. (<https://doi.org/10.1016/j.mce.2011.08.030>)
- Minisola S, Peacock M, Fukumoto S, Cipriani C, Pepe J, Tella SH & Collins MT. Tumour-induced osteomalacia. *Nature Reviews Disease Primers* 2017 **3** 17044. (<https://doi.org/10.1038/nrdp.2017.44>)
- Chong WH, Molinolo AA, Chen CC & Collins MT. Tumor-induced osteomalacia. *Endocrine-Related Cancer* 2011 **18** R53–R77. (<https://doi.org/10.1530/ERC-11-0006>)
- Tarasova VD, Trepp-Carrasco AG, Thompson R, Recker RR, Chong WH, Collins MT & Armas LAG. Successful treatment of tumor-induced osteomalacia due to an intracranial tumor by fractionated stereotactic radiotherapy. *Journal of Clinical Endocrinology and Metabolism* 2013 **98** 4267–4272. (<https://doi.org/10.1210/jc.2013-2528>)

- 14 Sun ZJ, Jin J, Qiu GX, Gao P & Liu Y. Surgical treatment of tumor-induced osteomalacia: a retrospective review of 40 cases with extremity tumors. *BMC Musculoskeletal Disorders* 2015 **16** 43. (<https://doi.org/10.1186/s12891-015-0496-3>)
- 15 Jagtap VS, Sarathi V, Lila AR, Malhotra G, Sankhe SS, Bandgar T, Menon P & Shah NS. Tumor-induced osteomalacia: a single center experience. *Endocrine Practice* 2011 **17** 177–184. (<https://doi.org/10.4158/EP10151.OR>)
- 16 Sahoo J, Balachandran K, Kamalanathan S, Das AK, Patro DK, Halanaik D & Badhe B. Tumor(s) induced osteomalacia—a curious case of double trouble. *Journal of Clinical Endocrinology and Metabolism* 2014 **99** 395–398. (<https://doi.org/10.1210/jc.2013-3791>)
- 17 Bhatt AA, Mathews SS, Kumari A & Paul TV. Tumour-induced osteomalacia. *Hong Kong Medical Journal* 2014 **20** 350.e1–350.e2. (<https://doi.org/10.12809/hkmj133981>)
- 18 Ashish G, Mathew J, Thomas N, Kapoor N & Elanthenral S. Phosphaturic mesenchymal tumour in the temporal bone – a rare presentation. *Egyptian Journal of Ear, Nose, Throat and Allied Sciences* 2014 **15** 149–153. (<https://doi.org/10.1016/j.ejenta.2013.12.008>)
- 19 Verma A, Tewari S & Kannaujia A. Perioperative management of patients with severe hypophosphataemia secondary to oncogenic osteomalacia: our experience and review of literature. *Indian Journal of Anaesthesia* 2017 **61** 590–593. (https://doi.org/10.4103/ija.IJA_57_17)
- 20 Dutta D, Pandey RK, Gogoi R, Solanki N, Madan R, Mondal A, Dogra S & Thapa P. Occult phosphaturic mesenchymal tumor of femur cortex causing oncogenic osteomalacia: diagnostic challenges and clinical outcomes. *Endokrynologia Polska* 2018 **69** 205–210. (<https://doi.org/10.5603/EP.a2018.0016>)
- 21 Annamalai AK, Sampathkumar K, Kane S, Shetty NS, Kulkarni S, Rangarajan V, Purandare N, Pai PS, Mahuvakar AD, Shanthi R, *et al.* Needle(s) in the haystack—synchronous multifocal tumor-induced osteomalacia. *Journal of Clinical Endocrinology and Metabolism* 2016 **101** 390–393. (<https://doi.org/10.1210/jc.2015-3854>)
- 22 Walton RJ & Bijvoet OLM. Nomogram for derivation of renal threshold phosphate concentration. *Lancet* 1975 **2** 309–310. ([https://doi.org/10.1016/S0140-6736\(75\)92736-1](https://doi.org/10.1016/S0140-6736(75)92736-1))
- 23 Yu WJ, He JW, Fu WZ, Wang C & Zhang ZL. Reports of 17 Chinese patients with tumor-induced osteomalacia. *Journal of Bone and Mineral Metabolism* 2017 **35** 298–307. (<https://doi.org/10.1007/s00774-016-0756-9>)
- 24 Jiang Y, Xia WB, Xing XP, Silva BC, Li M, Wang O, Zhang HB, Li F, Jing HL, Zhong DR, *et al.* Tumor-induced osteomalacia: an important cause of adult-onset hypophosphatemic osteomalacia in China: report of 39 cases and review of the literature. *Journal of Bone and Mineral Research* 2012 **27** 1967–1975. (<https://doi.org/10.1002/jbmr.1642>)
- 25 Dadoniene J, Miglinas M, Miltiniene D, Vajauskas D, Seinis D, Butenas P & Kacergius T. Tumour-induced osteomalacia: a literature review and a case report. *World Journal of Surgical Oncology* 2016 **14** 4. (<https://doi.org/10.1186/s12957-015-0763-7>)
- 26 Ryan EA & Reiss E. Oncogenous osteomalacia. Review of the world literature of 42 cases and report of two new cases. *American Journal of Medicine* 1984 **77** 501–512. ([https://doi.org/10.1016/0002-9343\(84\)90112-8](https://doi.org/10.1016/0002-9343(84)90112-8))
- 27 Florenzano P, Gafni RI & Collins MT. Tumor-induced osteomalacia. *Bone Reports* 2017 **7** 90–97. (<https://doi.org/10.1016/j.bonr.2017.09.002>)
- 28 Folpe AL, Fanburg-Smith JC, Billings SD, Bisceglia M, Bertoni F, Cho JY, Econs MJ, Inwards CY, Jan De Beur SM, Mentzel T, *et al.* Most osteomalacia-associated mesenchymal tumors are a single histopathologic entity: an analysis of 32 cases and a comprehensive review of the literature. *American Journal of Surgical Pathology* 2004 **28** 1–30. (<https://doi.org/10.1097/00000478-200401000-00001>)
- 29 Qari H, Hamao-Sakamoto A, Fuselier C, Cheng YS, Kessler H & Wright J. Phosphaturic mesenchymal tumor: 2 new oral cases and review of 53 cases in the head and neck. *Head and Neck Pathology* 2016 **10** 192–200. (<https://doi.org/10.1007/s12105-015-0668-3>)
- 30 Zuo QY, Wang H, Li W, Niu XH, Huang YH, Chen J, You YH, Liu BY, Cui AM & Deng W. Treatment and outcomes of tumor-induced osteomalacia associated with phosphaturic mesenchymal tumors: retrospective review of 12 patients. *BMC Musculoskeletal Disorders* 2017 **18** 403. (<https://doi.org/10.1186/s12891-017-1756-1>)
- 31 Ritu G & Gupta A. Vitamin D deficiency in India: prevalence, causalities and interventions. *Nutrients* 2014 **6** 729–775. (<https://doi.org/10.3390/nu6020729>)
- 32 Amblee A, Uy J, Senseng C & Hart P. Tumor-induced osteomalacia with normal systemic fibroblast growth factor-23 level. *Clinical Kidney Journal* 2014 **7** 186–189. (<https://doi.org/10.1093/cjk/sfu004>)
- 33 Smith ER, McMahon LP & Holt SG. Fibroblast growth factor 23. *Annals of Clinical Biochemistry* 2014 **51** 203–227. (<https://doi.org/10.1177/0004563213510708>)
- 34 Imel EA, Peacock M, Pitukcheewanont P, Heller HJ, Ward LM, Shulman D, Kassem M, Rackoff P, Zimering M, Dalkin A, *et al.* Sensitivity of fibroblast growth factor 23 measurements in tumor-induced osteomalacia. *Journal of Clinical Endocrinology and Metabolism* 2006 **91** 2055–2061. (<https://doi.org/10.1210/jc.2005-2105>)
- 35 Jonsson KB, Zahradnik R, Larsson T, White KE, Sugimoto T, Imanishi Y, Yamamoto T, Hampson G, Koshiyama H, Ljunggren O, *et al.* Fibroblast growth factor 23 in oncogenic osteomalacia and X-linked hypophosphatemia. *New England Journal of Medicine* 2003 **348** 1656–1663. (<https://doi.org/10.1056/NEJMoa020881>)
- 36 Burnett S-AM, Gunawardene SC, Bringhurst FR, Jüppner H, Lee H & Finkelstein JS. Regulation of C-terminal and intact FGF 23 by dietary phosphate in men and women. *Journal of Bone and Mineral Research* 2006 **21** 1187–1196. (<https://doi.org/10.1359/jbmr.060507>)
- 37 Agrawal K, Bhadada S, Mittal BR, Shukla J, Sood A, Bhattacharya A & Bhansali A. Comparison of 18F-FDG and 68Ga DOTATATE PET/CT in localization of tumor causing oncogenic osteomalacia. *Clinical Nuclear Medicine* 2015 **40** e6–e10. (<https://doi.org/10.1097/RLU.0000000000000460>)
- 38 Jadhav S, Kasaliwal R, Lele V, Rangarajan V, Chandra P, Shah H, Malhotra G, Jagtap VS, Budyal S, Lila AR, *et al.* Functional imaging in primary tumour-induced osteomalacia: relative performance of FDG PET/CT vs somatostatin receptor-based functional scans: a series of nine patients. *Clinical Endocrinology* 2014 **81** 31–37. (<https://doi.org/10.1111/cen.12426>)
- 39 El-Maouche D, Sadowski SM, Papadakis GZ, Guthrie L, Cottle-Delisle C, Merkel R, Millo C, Chen CC, Kebebew E & Collins MT. Ga-DOTATATE for tumor localization in tumor-induced osteomalacia. *Journal of Clinical Endocrinology and Metabolism* 2016 **101** 3575–3581. (<https://doi.org/10.1210/jc.2016-2052>)
- 40 Arai R, Onodera T, Terkawi MA, Mitsuhashi T, Kondo E & Iwasaki N. A rare case of multiple phosphaturic mesenchymal tumors along a tendon sheath inducing osteomalacia. *BMC Musculoskeletal Disorders* 2017 **18** 79. (<https://doi.org/10.1186/s12891-017-1446-z>)
- 41 Higley M, Beckett B, Schmahmann S, Dacey E & Foss E. Locally aggressive and multifocal phosphaturic mesenchymal tumors: two unusual cases of tumor-induced osteomalacia. *Skeletal Radiology* 2015 **44** 1825–1831. (<https://doi.org/10.1007/s00256-015-2246-x>)
- 42 Campana D, Ambrosini V, Pezzilli R, Fanti S, Labate AMM, Santini D, Ceccarelli C, Nori F, Franchi R, Corinaldesi R, *et al.* Standardized uptake values of 68Ga-DOTANOC PET: A promising prognostic tool in neuroendocrine tumors. *Journal of Nuclear Medicine* 2010 **51** 353–359. (<https://doi.org/10.2967/jnumed.109.066662>)
- 43 Paglia F, Dionisi S & Minisola S. Octreotide for tumor-induced osteomalacia. *New England Journal of Medicine* 2002 **346** 1748–1749; author reply 1748. (<https://doi.org/10.1056/NEJM200205303462215>)
- 44 Ovejero D, El-Maouche D, Brillante BA, Khosravi A, Gafni RI & Collins MT. Octreotide is ineffective in treating tumor-induced osteomalacia: results of a short-term therapy: octreotide ineffective

- in treating tto. *Journal of Bone and Mineral Research* 2017 **32** 1667–1671. (<https://doi.org/10.1002/jbmr.3162>)
- 45 Mékinian A, Ladsous M, Balavoine AS, Carnaille B, Aubert S, Soudan B & Wémeau JL. Curative surgical treatment after inefficient long-acting somatostatin analogues therapy of a tumor-induced osteomalacia. *Presse Médicale* 2011 **40** 309–313. (<https://doi.org/10.1016/j.lpm.2010.10.011>)
- 46 Jadhav S, Kasaliwal R, Shetty NS, Kulkarni S, Rathod K, Popat B, Kakade H, Bukan A, Khare S, Budyal S, *et al.* Radiofrequency ablation, an effective modality of treatment in tumor-induced osteomalacia: a case series of three patients. *Journal of Clinical Endocrinology and Metabolism* 2014 **99** 3049–3054. (<https://doi.org/10.1210/jc.2013-4515>)
- 47 Hesse E, Rosenthal H & Bastian L. Radiofrequency ablation of a tumor causing oncogenic osteomalacia. *New England Journal of Medicine* 2007 **357** 422–424. (<https://doi.org/10.1056/NEJMc070347>)
- 48 Tutton S, Olson E, King D & Shaker JL. Successful treatment of tumor-induced osteomalacia with CT-guided percutaneous ethanol and cryoablation. *Journal of Clinical Endocrinology and Metabolism* 2012 **97** 3421–3425. (<https://doi.org/10.1210/jc.2012-1719>)
- 49 Caudell JJ, Ballo MT, Zagars GK, Lewis VO, Weber KL, Lin PP, Marco RA, El-Naggar AK, Benjamin RS & Yasko AW. Radiotherapy in the management of giant cell tumor of bone. *International Journal of Radiation Oncology, Biology, Physics* 2003 **57** 158–165. ([https://doi.org/10.1016/S0360-3016\(03\)00416-4](https://doi.org/10.1016/S0360-3016(03)00416-4))
- 50 Hautmann AH, Hautmann MG, Kölbl O, Herr W & Fleck M. Tumor-induced osteomalacia: an up-to-date review. *Current Rheumatology Reports* 2015 **17** 512. (<https://doi.org/10.1007/s11926-015-0512-5>)
- 51 Geller JL, Khosravi A, Kelly MH, Riminucci M, Adams JS & Collins MT. Cinacalcet in the management of tumor-induced osteomalacia. *Journal of Bone and Mineral Research* 2007 **22** 931–937. (<https://doi.org/10.1359/jbmr.070304>)
- 52 Seufert J, Ebert K, Müller J, Eulert J, Hendrich C, Werner E, Schütze N, Schulz G, Kenn W, Richtmann H, *et al.* Octreotide therapy for tumor-induced osteomalacia. *New England Journal of Medicine* 2001 **345** 1883–1888. (<https://doi.org/10.1056/NEJMoa010839>)
- 53 Kinoshita Y & Fukumoto S. Anti-FGF23 antibody therapy for patients with tumor-induced osteomalacia. *Clinical Calcium* 2014 **24** 1217–1222.
- 54 Yavropoulou MP, Gerothanasi N, Frydas A, Triantafyllou E, Poullos C, Hytioglou P, Apostolou P, Papatiriou I, Tournis S, Kesisoglou I, *et al.* Tumor-induced osteomalacia due to a recurrent mesenchymal tumor overexpressing several growth factor receptors. *Endocrinology, Diabetes and Metabolism Case Reports* 2015 **2015** 150025. (<https://doi.org/10.1530/EDM-15-0025>)
- 55 Chong WH, Andreopoulou P, Chen CC, Reynolds J, Guthrie L, Kelly M, Gafni RI, Bhattacharyya N, Boyce AM, El-Maouche D, *et al.* Tumor localization and biochemical response to cure in tumor-induced osteomalacia. *Journal of Bone and Mineral Research* 2013 **28** 1386–1398. (<https://doi.org/10.1002/jbmr.1881>)
- 56 Shimada T, Urakawa I, Isakova T, Yamazaki Y, Epstein M, Wesseling-Perry K, Wolf M, Salusky IB & Jüppner H. Circulating fibroblast growth factor 23 in patients with end-stage renal disease treated by peritoneal dialysis is intact and biologically active. *Journal of Clinical Endocrinology and Metabolism* 2010 **95** 578–585. (<https://doi.org/10.1210/jc.2009-1603>)
- 57 Berndt TJ, Craig TA, McCormick DJ, Lanske B, Sitara D, Razzaque MS, Pragnell M, Bowe AE, O'Brien SP, Schiavi SC, *et al.* Biological activity of FGF 23 fragments. *Pflugers Archiv* 2007 **454** 615–623. (<https://doi.org/10.1007/s00424-007-0231-5>)

Received in final form 24 January 2019

Accepted 28 January 2019

Accepted Preprint published online 6 February 2019