

MDPI

Article

Outcomes of Deep Sclerectomy following Failed XEN Gel Stent Implantation in Open-Angle Glaucoma: A Prospective Study

Giorgio Enrico Bravetti 1,* , Kevin Gillmann 1, Harsha L. Rao 2 , André Mermoud 1 and Kaweh Mansouri 1,3

- ¹ Glaucoma Research Center, Montchoisi Clinic, Swiss Visio, 1006 Lausanne, Switzerland
- ² Narayana Nethralaya, 63, Bannerghatta Road, Hulimavu, Bangalore 560099, India
- Department of Ophthalmology, University of Denver, Denver, CO 80208, USA
- * Correspondence: giorgioenrico.bravetti@gmail.com; Tel.: +41-(21)-619-37-42

Abstract: Background: The purpose of this study is to evaluate the outcome of deep sclerectomy (DS) as a secondary procedure following failed ab-interno XEN gel stent implantation in patients with open-angle glaucoma. Methods: Prospective, single-center, non-randomized, interventional study. Consecutive eyes that underwent mitomycin C (MMC) augmented XEN gel stent surgery, with uncontrolled intraocular pressure (IOP) or signs of disease progression, were included to undergo MMC-augmented DS. Primary efficacy outcome was surgical success, defined as complete when the unmedicated IOP was 12 mmHg or less, or 15 mmHg or less and 20% lower than at the timing of XEN failure and defined as qualified when the IOP fulfilled the same conditions with fewer medications than before deep sclerectomy. Secondary measures were mean reduction in IOP and in the number of medications, and the rates of complications. Results: Seventeen eyes were enrolled with a mean age of 72.1 \pm 8.2 years (66.7% women). The mean follow-up was 20.1 \pm 4.9 months, with more than 12-month data available from 15 eyes. Following DS, IOP decreased significantly from 22.6 ± 5.3 mmHg to 12.3 ± 5.5 (45.6%; p < 0.001). Antiglaucoma medications dropped from 1.1 ± 0.9 to 0.3 ± 0.7 . Complete success was obtained in 40% of eyes using the threshold of 12 mmHg or less and a 20% decrease of IOP, and in 60% using the 15 mmHg or less threshold. Adverse events were observed in 20% of eyes (bleb leakage (13.3%); hypotony (6.7%)). No cases of choroidal detachment or hypotony maculopathy were reported. Conclusions: Failed XEN gel stent implantation does not seem to negatively affect the safety and efficacy of subsequent deep sclerectomy surgery.

Keywords: glaucoma; open-angle glaucoma; minimally invasive glaucoma surgery; MIGS; XEN gel stent; non-penetrating glaucoma surgery; deep sclerectomy; safety; secondary procedure



Citation: Bravetti, G.E.; Gillmann, K.; Rao, H.L.; Mermoud, A.; Mansouri, K. Outcomes of Deep Sclerectomy following Failed XEN Gel Stent Implantation in Open-Angle Glaucoma: A Prospective Study. *J. Clin. Med.* 2022, 11, 4784. https://doi.org/10.3390/jcm11164784

Academic Editors: Michele Figus and Karl Mercieca

Received: 28 June 2022 Accepted: 14 August 2022 Published: 16 August 2022

Publisher's Note: MDPI stays neutral with regard to jurisdictional claims in published maps and institutional affiliations.



Copyright: © 2022 by the authors. Licensee MDPI, Basel, Switzerland. This article is an open access article distributed under the terms and conditions of the Creative Commons Attribution (CC BY) license (https://creativecommons.org/licenses/by/4.0/).

1. Introduction

Glaucoma management is currently based on lowering intraocular pressure (IOP) in order to prevent the progressive loss of retinal ganglion cells [1]. In recent years, the development of alternative approaches to traditional filtering surgery has caused a shift in glaucoma management. Minimally invasive glaucoma surgery (MIGS) techniques provide clinicians with a safe, effective, and minimally-invasive surgical alternative, encouraging an early transition from topical therapies to surgery, while delaying, or avoiding, more invasive procedures, such as filtering techniques [2]. The popularity of MIGS is based on the assumption that these procedures have little or no effect on the outcome of subsequent glaucoma surgery. Scarce data, however, are available to support this assumption.

The XEN gel stent (Allergan, Dublin, CA, USA) is one of these surgical options that targets the subconjunctival outflow pathway through an ab-interno placement [3]. It has demonstrated safety and efficacy in lowering IOP in a wide array of situations: as a standalone first-line procedure [4], in eyes with failed prior surgery [5], in combination with cataract surgery [6–8], and in eyes with primary open-angle glaucoma (POAG) and pseudo-exfoliative glaucoma (PEXG) [9,10]. In view of these findings, the XEN gel stent is being

I. Clin. Med. 2022. 11, 4784 2 of 13

increasingly used as a surgical approach in early-to-moderate glaucoma. Nevertheless, as a bleb-creating procedure, a failure of the procedure may impair the efficacy of subsequent filtering surgeries that rely on conjunctival integrity. Despite a recent study demonstrating that mitomycin C (MMC)-augmented trabeculectomy following failed XEN gel stent surgery is technically feasible, and a case report wherein XEN-augmented Baerveldt surgery was used to rescue a failed XEN, data on surgeries following failed XEN gel stents remain scarce [11,12].

The aim of this study was to assess the safety and efficacy of secondary non-penetrating deep sclerectomy (DS) after failed XEN gel stent implantation.

2. Materials and Methods

2.1. Study Design

This was an investigator-initiated, prospective, interventional study, conducted at a single tertiary glaucoma center. The study complies with the tenets of the Declaration of Helsinki and was approved by the local ethical committee (Institutional Review Board). Written informed consent was obtained from all included patients. The study was registered in the National Library of Medicine database (ClinicalTrials.gov identifier, NCT04381611).

2.2. Study Population

Consecutive eyes that underwent secondary DS with MMC following failed XEN gel stent implantation at the same institution (Glaucoma Research Centre, Montchoisi Clinic, Swiss Visio, Lausanne, Switzerland) between October 2015 and April 2018 were prospectively enrolled. Every effort was made to enroll all suitable patients as per the inclusion and exclusion criteria. Inclusion criteria were as follows: a diagnosis of primary or secondary open-angle glaucoma, previous XEN gel stent implantation carried out at the investigation center, uncontrolled glaucoma despite needling revisions and medical therapy. Glaucoma was defined as the association of repeatable visual field defects (persistent scotoma on at least two consecutive standard automated perimetry tests (Octopus, Haag Streit, Koeniz, Switzerland) with a test reliability index ≥15%) and an abnormal optic disc appearance (presence of neuroretinal rim thinning or localized or diffuse retinal nerve fiber layer defects) indicative of glaucoma, as observed under slit-lamp examination or on spectral-domain optical coherence tomography (SD-OCT) imaging (Spectralis OCT, Heidelberg Engineering AG, Heidelberg, Germany). Systematic gonioscopic examination was carried out to confirm angle opening. Glaucoma was considered as uncontrolled when functional and/or structural tests identified persistent signs of progression, or when IOP was persistently above the eye-specific target set by the treating ophthalmologist. The choice of the secondary procedure was left at the discretion of the treating surgeon. In addition, eyes with a post-operative follow-up shorter than 12 months were excluded from this analysis.

2.3. Primary Procedure: XEN Gel Stent

The XEN gel stent has a length of 6 mm, a 150- μ m external diameter, and an inner lumen of 45 μ m that was calculated using Hagen-Poiseuille law in order to avoid post-operative hypotony and achieve a resistance of 6–8 mmHg under physiological conditions of an aqueous production rate of 2 to 2.5 μ L/min [13,14], The aim of the device is to create an artificial pathway through the trabecular meshwork and the sclera, allowing aqueous flow from the anterior chamber (AC) to the subconjunctival space.

All surgeries were conducted at the investigation center by one of two experienced surgeons (A.M. and K.M.), as either standalone or combined procedures, using a standardized ab interno technique previously detailed [7]. In all cases, intraoperative 0.1 mL MMC at a concentration of 0.02% was injected under Tenon's capsule and spread with a microsponge applied to conjunctiva before the implant was injected. The MMC was not washed out.

During the postoperative follow-up, if the treatment target IOP was not achieved after the first post-operative month, or if disease progression was noted, interventional

I. Clin. Med. 2022. 11, 4784 3 of 13

treatment was performed as follows: If obstruction of the AC-tip of XEN Gel Stents was suspected, it was relieved by YAG fibrinolysis [15]; flat blebs were treated by needling revision procedures up to three times; and in other cases, IOP-lowering medications were re-introduced. In cases that were refractory to those measures, non-penetrating DS or glaucoma drainage device surgery was considered on an individual basis.

2.4. Secondary Procedure: Deep Sclerectomy

Enrolled patients all underwent secondary DS following failed primary XEN gel stent implantation.

Since the 1990s, DS has been recognized as a safer alternative to trabeculectomy, offering comparable success rates and minimizing the risk of postoperative complications [16–20]. The essential difference with trabeculectomy is the non-penetrating nature of DS, through the creation of a filtration membrane, the trabeculo-Descemet's membrane (TDM). Moreover, in DS, the excision of the inner scleral flap creates an intrascleral lake, potentially increasing aqueous flow through intrascleral and suprachoroidal pathways, in addition to subconjunctival filtration [21–24].

All the surgical procedures were performed by one of the same glaucoma surgeons who initially performed XEN gel stent implantation (A.M. or K.M.) [25]. When a different site could be selected, the XEN gel stent was left in place. Otherwise, when it was not possible to avoid the old surgical site, the device was removed following conjunctival opening. Three surgical sponges soaked with 0.2 mg/mL MMC were inserted under the conjunctiva for 2–3 min before the scleral dissection. After the sponges were removed, washout was performed. No case had to be converted to a trabeculectomy because of perforation of the TDM.

Beyond the first post-operative month, when the filtration through the TDM was considered to be insufficient because of elevated IOP, a laser goniopuncture (LGPT) was performed with the neodymium (Nd):YAG laser in the anterior thinnest portion of the TDM. After the LGPT opening of the TDM, if the treatment target IOP was not achieved, needling revisions were performed. After the needling revision, IOP-lowering medications were reintroduced postoperatively if the patient's target IOP was not reached.

2.5. Outcome Measures

Success of the secondary procedure was defined either as complete, if the unmedicated IOP at last follow-up visit was \leq 12 mmHg, \leq 15 mmHg, or \leq 18 mmHg, both with and without a relative IOP reduction \geq 20% or more, compared to the last IOP prior to reoperation (DS), or as qualified if the IOP met the same thresholds with fewer medications than immediately before DS. Loss of light perception, serious irreversible complications, IOP over 18 mmHg, or any subsequent glaucoma surgical intervention following DS were considered surgical failures. Further drainage or filtering surgery, surgical revisions, and cyclodestruction were all considered reoperations, and as such, failure of the procedure. LGPTs and needling procedures were not considered reoperations. Secondary efficacy and safety outcome measures included the mean reduction in IOP and topical hypotensive medications, the number of LGPTs and needling revisions required to maintain IOP within individual target ranges, and the rate of surgical failure. Safety endpoints included the rate of intraoperative complications and post-operative AEs during the entire follow-up.

2.6. Statistical Analysis

Descriptive statistics included mean and standard deviation (SD) for normally distributed variables, and median and interquartile range (IQR) for non-normally distributed variables. Kaplan–Meier survival curves were used to assess the cumulative probability of success and failure. Baseline IOP was defined as the mean of the last two preoperative measures. Associations between failure and demographic or clinical variables such as age, gender, ethnicity, diagnosis, or number of preoperative treatments or surgeries were assessed. All tests were two-tailed and a *p*-value less than 0.05 was considered statistically

J. Clin. Med. 2022, 11, 4784 4 of 13

significant. Statistical analyses were performed with commercially available software (StataCorp, College Station, TX, USA).

3. Results

3.1. Baseline Characteristics of Study Population

Out of a total of 149 eyes that underwent XEN standalone or XEN plus phacoemulsification surgery between January 2015 and June 2016, 24 eyes needed subsequent glaucoma interventions because of clinical evidence of failing bleb with elevated IOP, above the individual target range. Out of those, 17 (70.8%) were deemed suitable to undergo secondary MMC-augmented DS and were enrolled in this study. Among the others, 3 eyes (12.5%) underwent surgical bleb revision, 2 (8.3%) had a second XEN gel stent implantation, 1 (4.2%) underwent placement of a Baerveldt glaucoma drainage device (Abbot Inc., Lake Bluff, IL, USA) augmented with the XEN gel stent, and 1 (4.2%) underwent surgical reposition of the XEN gel stent. Two patients were lost to follow-up before their 12-month appointment. Sufficient clinical data were thus available from 15 eyes (62.5%) of 14 patients. These patients were considered eligible for analysis. As only one subject (7.14% of the entire cohort population) had both eyes eligible for the analysis, a statistical correction was not applied for the presence of two eyes from the same patient.

The mean \pm SD follow-up was 20.1 \pm 4.9 months (range 12 to 24). The mean age of the study population at enrolment was 72.1 \pm 8.2 years, 66.7% (n = 10) were female, and 80% (n = 12) were Caucasians. In all, 33.3% had a diagnosis of POAG, followed by PEXG (26.6%). The primary XEN gel stent implantation had been a standalone procedure for 5 eyes (33.3%); the remainder were combined with phacoemulsification (10 eyes, 66.7%). The average time of failure for primary XEN gel stent was 11.1 ± 7.6 months (range, 1 to 28 months). Glaucoma severity as per Hodapp–Parrish–Anderson criteria ranged from mild-to-moderate, with a mean visual field MD of 5.3 ± 2.9 dB at enrolment. Baseline characteristics of the study patients are summarized in Table 1.

Table 1. Baseline demographics and clinical characteristics of study population.

Demographic and Clinical Data	Mean \pm SD (%)
Age (years)	72.1 ± 8.2
Range	53–89
Female gender	10 (66.7%)
Study eye	
Right	8 (53.3%)
Left	7 (46.6%)
Ethnicity	
Caucasian	12 (80%)
Black	2 (13.3%)
Asian	1 (6.7%)
Bilateral cases	1
Diagnosis	
POAG	5 (33.3%)
PEXG	4 (26.6%)
Pigmentary glaucoma	3 (20%)
Other	3 (20%)
Central corneal thickness (µm)	540.1 ± 53.7
pre-XEN Visual field (dBs)	
MD	5.3 ± 2.9
sLV	3.9 ± 1.9

J. Clin. Med. 2022, 11, 4784 5 of 13

Tal	1 1		-		
13	n	Δ		1 6	mt

Demographic and Clinical Data	Mean \pm SD (%)	
pre-XEN OCT RNFL thickness (μm)	85.6 ± 16.5	
pre-XEN BCVA (decimal)	0.8 ± 0.3	
Baseline BCVA (decimal)	0.9 ± 0.2	_
pre-XEN IOP (mmHg)	21.1 ± 3.7	_
Baseline IOP (mmHg)	22.6 ± 5.3	
pre-XEN Medications	1.5 ± 1.1	
Baseline Medications	1.1 ± 0.9	

BCVA = best-corrected visual acuity; dB = decibels; IOP = intraocular pressure; MD = mean deviation; POAG = primary open-angle glaucoma; PEXG = pseudoexfoliation glaucoma; RNFL = retinal nerve fiber layer; SD = standard deviation; sLV = square of loss of variance.

3.2. Safety

No intraoperative complications were noted among the studied cohort, neither at time of primary XEN gel stent surgery nor at time of secondary DS. None of the combined procedures were associated with posterior capsule rupture or the need for anterior vitrectomy.

3.3. Intraocular Pressure, Medication Use and Visual Acuity

Mean medicated IOP before XEN gel stent surgery (pre-XEN), before DS (baseline), and at last follow-up visit after DS were 21.1 ± 3.7 mmHg, 22.6 ± 5.3 mmHg, and 12.3 ± 5.5 mmHg, respectively. Overall, we observed a reduction of 45.6% in IOP between the time of XEN failure and the last follow-up visit after DS (p < 0.001). The number of anti-glaucoma medications concomitantly dropped from 1.5 ± 1.1 (pre-XEN) and 1.1 ± 0.9 (baseline) to 0.3 ± 0.7 , representing a reduction of 72.7% following secondary DS (p = 0.014). At the last follow-up visit, 13.3% of eyes (n = 2) required antiglaucoma medications to achieve target IOP. Antiglaucoma medications and IOP progression throughout the follow-up period are presented in Figures 1 and 2. Mean BCVA at last follow-up visit after DS remained statistically unchanged compared to BCVA at baseline (0.9 ± 0.2 decimals).

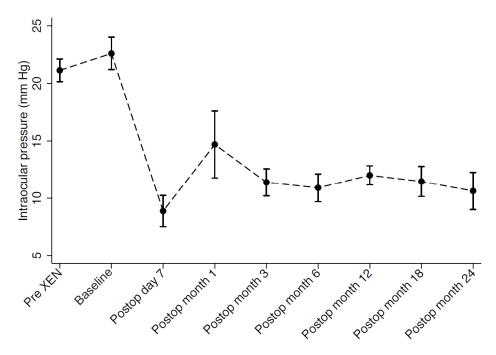

Figure 1. Graph showing mean intraocular pressure through 24 months of follow-up.

J. Clin. Med. 2022, 11, 4784 6 of 13

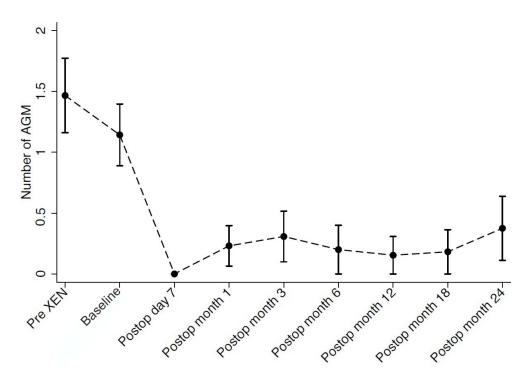

Figure 2. Graph showing the number of antiglaucoma medications (AGM) through 24 months of follow-up.

3.4. Primary Outcome: Surgical Success

Complete success at last follow-up visit was achieved in 40% of eyes using the strictest threshold of 12 mmHg or less with a concomitant 20% IOP reduction from baseline, whereas 60% of eyes achieved an unmedicated IOP of 15 mmHg or less and 66.7% achieved an unmedicated IOP of 18 mmHg or less. Qualified success was obtained in 46.7% of eyes using the 12-mmHg or less and 20% IOP reduction from baseline definition, while 66.7% and 80% of eyes reached a medicated IOP of 15 mmHg or less and 18 mmHg or less, respectively. The Kaplan–Meier survival curves are presented in Figure 3. Out of 15 eyes, 3 (20%) were classified as complete failure due to an uncontrolled intraocular hypertension above 18 mmHg, despite medical treatment and needling revisions, which required further surgical intervention. Among reoperated eyes, 2 underwent surgical bleb revision, and one underwent implantation of the eyeWatch system (Rheon Medical, Lausanne, Switzerland) [26]. The average time of complete failure was 6.3 \pm 6.1 months after secondary surgery. Table 2 presents the surgical success and failure rates against all definitions. Association analysis showed no statistically significant association between surgical outcome and any of the patients' demographics or recorded clinical data.

3.5. Postoperative Interventions

After DS, needling revisions were performed in 46.7% (n = 7) of eyes; 85.7% of them (n = 6) required a single intervention to control their IOP, while 14.3% (n = 1) required two needling interventions over the entire follow-up period. On average, the first needling intervention was performed 6.6 \pm 7.1 months after surgery. The only patient who required more than one needling treatment underwent the procedure at 6 and 24 months, postoperatively. Laser goniopuncture was performed in nine eyes (60.0%), including all eyes that subsequently required a needling intervention. Postoperative interventions are summarized ion Table 3.

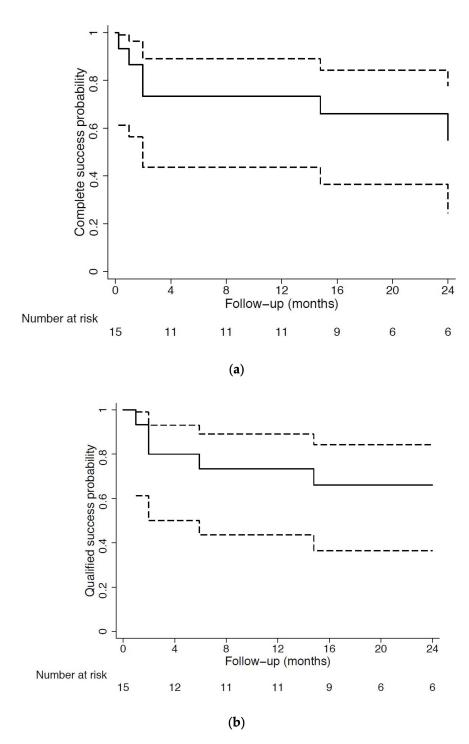

Figure 3. Cumulative probability of complete (a) and qualified (b) success (Kaplan–Meier curves) using the 15 mmHg or less intraocular pressure threshold.

Table 2. Surgical success and failure rates against all definitions.

Definition	Percentage
Complete success (unmedicated)	
Intraocular pressure ≤ 12 mmHg	40
With a reduction of more than 20% from baseline	40
Intraocular pressure ≤ 15 mmHg	60
With a reduction of more than 20% from baseline	60

J. Clin. Med. 2022, 11, 4784 8 of 13

Table 2. Cont.

Definition	Percentage
Intraocular pressure ≤ 18 mmHg	66.7
With a reduction of more than 20% from baseline	66.7
Qualified success (medicated)	
Intraocular pressure ≤ 12 mmHg	46.7
With a reduction of more than 20% from baseline	46.7
Intraocular pressure ≤ 15 mmHg	66.7
With a reduction of more than 20% from baseline	66.7
Intraocular pressure $\leq 18 \text{ mmHg}$	80
With a reduction of more than 20% from baseline	80
Complete failure	20

Table 3. Postoperative interventions during the follow-up.

Postoperative Interventions	Percentage
Total of needling revisions	46.7
# 1 needling revision	85.7
# 2 needling revisions	14.3
Laser Goniopuncture	60

3.6. Postoperative Complications

Three eyes (20.0%) experienced refractory intraocular hypertension, requiring further surgery, two eyes (13.3%) experienced persistent bleb leakage and required conjunctival sutures. The latter occurred at a mean post-operative time of 1.5 ± 0.5 months. One eye (6.7%) experienced persistent hypotony, defined as IOP persistently <5 mmHg without evidence of bleb leakage, choroidal detachment, folds, or loss of visual acuity. This case of hypotony resolved following a 1-month topical treatment of dexamethasone and bromhydrate scopolamine, three times a day. Postoperative complications are reported in Table 4.

Table 4. Postoperative complications during the follow-up.

Postoperative Complications	Percentage
Refractory intraocular hypertension requiring further surgery	20
Persistent bleb leakage requiring conjunctival sutures	13.3
Persistent hypotony, defined as IOP persistently <5 mmHg	6.7

4. Discussion

The current study represents, to the best of our knowledge, the first prospective study describing the outcomes of DS with MMC following failed XEN gel stent with MMC surgery, with a long-term postoperative follow-up. Its results suggest that failed primary XEN implantation may not affect the safety or efficacy outcomes of secondary filtering surgery. Although, in our experience, performing secondary DS was marginally more challenging than a primary procedure, there was a relatively low rate of postoperative AEs following the reoperation. Moreover, no serious sight-treating complications were observed. In terms of efficacy, a good long-term IOP-lowering effect was achieved, with a mean IOP reduction of 45.6% from the medicated IOP levels at the timing of XEN failure. Meanwhile, a concomitant and significant decrease (-72.7%) in antiglaucoma medications was observed. The number of antiglaucoma medications prior to DS seems to be very low (1.1 ± 0.9). The reason behind that probably reflects the Swiss Medical Care System and the real-life environment of the present study. Indeed, the time the patient had to wait from the moment a diagnosis of a failed XEN had been made and the subsequent

J. Clin. Med. 2022, 11, 4784 9 of 13

reoperation is very low (sometimes only days or weeks), so in most of the cases it was not even necessary to give extra antiglaucoma medications to the patient. Furthermore, the rates of surgical failure due to uncontrolled IOP requiring subsequent glaucoma procedures within 24 months (20%) was within the reported rates for primary DS [27–29].

In recent years, studies have demonstrated that, although the success rates of XEN gel stents remain reasonably high at 24 months, its success rates gradually decrease over time. Mansouri et al. [6,7] observed a complete success rate of 62.4% at 1 year versus 51.9% at 2 years, using an 18 mmHg IOP threshold. Our group has identified increasing rates of reoperation (6% at 1 year vs. 11.4% at 2 years) rates that were also observed by other research groups [4,6,7]. These rates were shown to be even higher in Black and Afro-Latino populations, with up to 40% requiring secondary glaucoma surgery by 12 months [30]. Moreover, several studies have found that stent-related complications such as blockage of the internal lumen [15,31], device degradation [32], or device movements [33] can occur months to years after implantation, with a subsequent need of surgical reintervention.

Despite ample data on the frequency and causes of failure of the XEN gel stent, there is a paucity of evidence on how to manage glaucoma patients once this technique fails. Gizzi et al. [11] demonstrated that MMC-augmented trabeculectomy following failed XEN gel stent surgery is technically feasible and effective in lowering IOP. Nevertheless, they observed a significant incidence of early-onset bleb leaks (37.5%), a high rate of hypotony (25%) leading to frequent shallow choroidal detachment (12.5%), and chorioretinal macular folds (12.5%) with resulting visual loss (50% losing two Snellen lines). In comparison, the present study suggests that secondary DS is safer than secondary trabeculectomy following failed XEN gel stent implantation. These conclusions are in keeping with the results of studies and meta-analyses comparing primary DS and primary trabeculectomy [34,35]. Moreover, the results of the present study are similar in terms of IOP reduction, medication reduction, and complication rate to the reported outcomes of primary DS, supporting the assumption that XEN gel stent implantation as a primary procedure has little to no effect on the outcome of subsequent DS [25,36–39].

However, analyses of secondary procedures are required due to the prolonged and cumulative tissue exposure to MMC during the XEN implantation and the subsequent procedures, which might increase the long-term rates of bleb-related complications and altered ciliary body function. For these reasons, it may be advisable that secondary procedures use lower MMC concentrations or exposure time, or less potent antimetabolites such as 5-fluorouracil. Nevertheless, the present study reports low rates of bleb complications despite the use of intraoperative MMC in similar doses to those generally used in trabeculectomy. As a result, we hypothesize that the difference in safety lies in the nature of the two filtering techniques used. Indeed, it has been widely shown that DS is associated with a lower rate of postoperative complications compared to trabeculectomy [16–20], and may have some advantages in high-risk-of-failure eyes. The main technical differences are the non-penetration of the anterior chamber intraoperatively, and the removal of the deeper scleral flap during the DS. The creation of a filtration membrane, the TDM, is responsible for the gradual reduction of the IOP, intra- and postoperatively. Excessive flow in the early postoperative period was suspected to contribute to a number of complications of trabeculectomy. The preservation of the TDM in DS acts as a protective mechanism with this regard. In addition, it was shown that the non-penetrative nature of DS reduces the amount of intraocular inflammation, which is known to contribute to the failure of filtering surgery and may compromise bleb survival [40–42]. After primary DS, shallow AC, hypotony maculopathy, and AC inflammation are infrequent. Furthermore, the excision of the deeper scleral flap creates an additional outflow pathway by forming an intrascleral lake, which is believed to potentiate suprachoroidal flow and reduce pressure on the subconjunctival bleb [21–24]. These mechanisms are thought to further contribute to creating a more diffuse and posterior bleb morphology compared to that achieved through trabeculectomy. All those features are probably responsible for the lower rate of bleb leakage found in the present study (13.3% vs 37.5% after secondary trabeculectomy) [11].

Previously, Laroche et al. [12] used a Baerveldt tube in order to rescue a failed XEN gel stent via a technique previously described for refractory glaucoma [43]. In a patient with a failed XEN gel stent, a 250-Baerveldt tube was inserted in the superonasal quadrant and positioned to be connected with the present XEN implant. The double lumen was then sutured to secure the position. The follow-up of this case report reached only one month postoperatively, reporting an unmedicated IOP of 5 mmHg. Although the XEN-augmented Baerveldt technique constitutes a new and innovative variation of a standard glaucoma drainage device (GDD), by lowering the risks of complications traditionally associated with tube surgeries, such as early postoperative hypotony or long term corneal endothelial cell loss, its relevance to rescuing failed XEN devices appears less relevant. Indeed, patients selected for XEN gel stent implantation generally suffer from early-to-moderate glaucoma and are unlikely to require a device usually reserved for more advanced or refractory cases for a number of years, which may be beyond the XEN gel stent's lifespan. Second, GDD surgery is characterized by a high technical difficulty. In addition, prospective studies on XEN-augmented Baerveldt implantation have reported a high rate of failure and reoperation at 12 months, even if in non-refractory eyes [44,45]. On the other hand, XEN-augmented Baerveldt technique could prove useful to rescue a failed XEN gel stent in cases where conjunctiva is not deemed adequate for filtering surgery.

Study Limitations

The present study has several limitations. First, it was not a randomized controlled comparative study and there was no control group. In particular, the absence of a control group with other filtering or cyclophotoablative surgical procedures seems to be a strong limitation for the value of the results and can be partially explained by the design of the study and by the treatment algorithm used by the surgeons, who generally apply a non-penetrating glaucoma surgery after a failed MIGS. Another limitation was the absence of a preoperative medication washout. This can be explained by the uncontrollable nature of glaucoma in the enrolled cohort, associated with the risk of disease progression over the washout period. Furthermore, the nature of the studied indication implies that only a relatively small number of patients met the inclusion criteria, leading to a potential size bias. The fact that all cases were operated by the same two surgeons, in a single tertiary glaucoma center, may be considered both a limitation and a strength. Finally, another limitation of our study is that it was conducted in a predominantly homogenous (Caucasian) population. More research is needed to evaluate the success of secondary procedures in the longer term and in other ethnicities.

5. Conclusions

The present study suggested that failed MMC-augmented XEN gel stent implantation does not affect the outcomes of subsequent filtering surgery. Furthermore, it demonstrated that secondary deep sclerectomy with MMC following failed MMC-augmented XEN gel stent implantation produced a significant and sustained IOP reduction over 24 months postoperatively. Moreover, this surgical approach remains relatively safe in high-risk-of-failure eyes and seems to display higher success rates and lower rates of AEs compared to MMC-augmented trabeculectomy and XEN-augmented Baerveldt techniques used for the same indication.

Author Contributions: All authors contributed to the study conception and design. Material preparation, data collection, and analysis were performed by A.M., K.M., H.L.R., K.G. and G.E.B. The first draft of the manuscript was written by G.E.B., K.M. and K.G. commented on previous versions of the manuscript. All authors have read and agreed to the published version of the manuscript.

Funding: This research received no external funding.

Institutional Review Board Statement: The study was conducted in accordance with the Declaration of Helsinki and approved by the local ethical committee (Institutional Review Board), (protocol code CER-VD NCT04381611).

Informed Consent Statement: Informed consent was obtained from all subjects involved in the study.

Data Availability Statement: The datasets used and/or analyzed during the current study are available from the corresponding author on reasonable request.

Acknowledgments: Supported in part by the Swiss Glaucoma Research Foundation, Lausanne, Switzerland.

Conflicts of Interest: G.E.B. and K.G. declare that they have no competing interests. H.L.R. acts as a consultant for Santen, Carl-Zeiss Meditec, Allergan. A.M. acts as a consultant for Alcon, Allergan, Santen, Swiss Advanced Vision, Rheon Medical, Glaukos, Diopsys Inc., DeepCube. K.M. acts as a consultant for Santen, Alcon, Allergan, ImplanData, Sensimed, Topcon, Optovue.

Abbreviations

DS deep sclerectomy MMC mitomycin-C IOP intraocular pressure

MIGS minimally invasive glaucoma surgery

POAG primary open angle glaucoma PEXG pseudoexfoliative glaucoma

SD-OCT spectral-domain optical coherence tomography

AC anterior chamber

TDM trabeculo-Descemet's membrane

LGPT laser goniopuncture SD standard deviation IRQ interquartile range MD mean deviation

sLV square of loss of variance RNFL retinal nerve fiber layer BCVA best corrected visual acuity AGM antiglaucoma medications

dB decibel AE adverse event

GDD glaucoma drainage device

References

1. Weinreb, R.N.; Aung, T.; Medeiros, F.A. The pathophysiology and treatment of glaucoma: A review. *JAMA* **2014**, *311*, 1901–1911. [CrossRef]

- 2. Lavia, C.; Dallorto, L.; Maule, M.; Ceccarelli, M.; Fea, A.M. Minimally-invasive glaucoma surgeries (MIGS) for open angle glaucoma: A systematic review and meta-analysis. *PLoS ONE* **2017**, *12*, e0183142. [CrossRef] [PubMed]
- 3. Chaudhary, A.; Salinas, L.; Guidotti, J.; Mermoud, A.; Mansouri, K. XEN Gel Implant: A new surgical approach in glaucoma. *Expert Rev. Med. Devices* **2018**, *15*, 47–59. [CrossRef] [PubMed]
- 4. Schlenker, M.B.; Gulamhusein, H.; Conrad-Hengerer, I.; Somers, A.; Lenzhofer, M.; Stalmans, I.; Reitsamer, H.; Hengerer, F.H.; Ahmed, I.I.K. Efficacy, Safety, and Risk Factors for Failure of Standalone Ab Interno Gelatin Microstent Implantation versus Standalone Trabeculectomy. *Ophthalmology* 2017, 124, 1579–1588. [CrossRef] [PubMed]
- 5. Grover, D.S.; Flynn, W.J.; Bashford, K.P.; Lewis, R.A.; Duh, Y.J.; Nangia, R.S.; Niksch, B. Performance and Safety of a New Ab Interno Gelatin Stent in Refractory Glaucoma at 12 Months. *Am. J. Ophthalmol.* **2017**, *183*, 25–36. [CrossRef] [PubMed]
- Mansouri, K.; Guidotti, J.; Rao, H.L.; Ouabas, A.; D'Alessandro, E.; Roy, S.; Mermoud, A. Prospective Evaluation of Standalone XEN Gel Implant and Combined Phacoemulsification-XEN Gel Implant Surgery: 1-Year Results. J. Glaucoma 2018, 27, 140–147.
 [CrossRef]
- 7. Mansouri, K.; Bravetti, G.E.; Gillmann, K.; Rao, H.L.; Ch'ng, T.W.; Mermoud, A. Two-Year Outcomes of XEN Gel Stent Surgery in Patients with Open-Angle Glaucoma. *Ophthalmol. Glacoma* **2019**, 2, 309–318. [CrossRef]
- 8. Gillmann, K.; Bravetti, G.E.; Rao, H.L.; Mermoud, A.; Mansouri, K. Impact of Phacoemulsification Combined with XEN Gel Stent Implantation on Corneal Endothelial Cell Density: 2-Year Results. *J. Glaucoma* **2020**, *29*, 155–160. [CrossRef]
- 9. Mansouri, K.; Gillmann, K.; Rao, H.L.; Guidotti, J.; Mermoud, A. Prospective Evaluation of XEN Gel Implant in Eyes With Pseudoexfoliative Glaucoma. *J. Glaucoma* **2018**, 27, 869–873. [CrossRef]
- 10. Gillmann, K.; Bravetti, G.E.; Mermoud, A.; Rao, H.L.; Mansouri, K. XEN Gel Stent in Pseudoexfoliative Glaucoma: 2-Year Results of a Prospective Evaluation. *J. Glaucoma* **2019**, *28*, 676–684. [CrossRef]

11. Gizzi, C.; Mohamed-Noriega, J.; Elkarmouty, A.; Scott, A. Trabeculectomy Following Failed Ab Interno Gelatin Microstent: Case Series. *J. Glaucoma* **2018**, 27, e168–e173. [CrossRef] [PubMed]

- 12. Laroche, D.; Ng, C.; Lynch, G. Baerveldt Attached to XEN: A New Technique to Manage Failed XEN Glaucoma Surgery. J. Glaucoma 2018, 27, 382–384. [CrossRef] [PubMed]
- 13. Sheybani, A.; Reitsamer, H.; Ahmed, I.I. Fluid Dynamics of a Novel Micro-Fistula Implant for the Surgical Treatment of Glaucoma. *Investig. Ophthalmol. Vis. Sci.* **2015**, *56*, 4789–4795. [CrossRef] [PubMed]
- 14. Lewis, R.A. Ab interno approach to the subconjunctival space using a collagen glaucoma stent. *J. Cataract. Refract. Surg.* **2014**, *40*, 1301–1306. [CrossRef]
- Gillmann, K.; Mansouri, K.; Bravetti, G.E.; Mermoud, A. Chronic Intraocular Inflammation as a Risk Factor for XEN Gel Stent Occlusion: A Case of Microscopic Examination of a Fibrin-obstructed XEN Stent. J. Glaucoma 2018, 27, 739–741. [CrossRef]
- 16. Ambresin, A.; Shaarawy, T.; Mermoud, A. Deep sclerectomy with collagen implant in one eye compared with trabeculectomy in the other eye of the same patient. *J. Glaucoma* **2002**, *11*, 214–220. [CrossRef]
- 17. Shaarawy, T.; Mansouri, K.; Schnyder, C.; Ravinet, E.; Achache, F.; Mermoud, A. Long-term results of deep sclerectomy with collagen implant. *J. Cataract. Refract. Surg.* **2004**, *30*, 1225–1231. [CrossRef]
- 18. El Sayyad, F.; Helal, M.; El-Kholify, H.; Khalil, M.; El-Maghraby, A. Nonpenetrating deep sclerectomy versus trabeculectomy in bilateral primary open-angle glaucoma. *Ophthalmology* **2000**, *107*, 1671–1674. [CrossRef]
- 19. Schwenn, O.; Springer, C.; Troost, A.; Yun, S.H.; Pfeiffer, N. Deep sclerectomy using a hyaluronate implant versus trabeculectomy. A comparison of two glaucoma operations using mitomycin C. *Ophthalmologe* **2004**, *101*, 696–704. [CrossRef]
- 20. Mermoud, A.; Schnyder, C.C.; Sickenberg, M.; Chiou, A.G.; Hediguer, S.E.; Faggioni, R. Comparison of deep sclerectomy with collagen implant and trabeculectomy in open-angle glaucoma. *J. Cataract Refract. Surg.* **1999**, 25, 323–331. [CrossRef]
- 21. Delarive, T.; Rossier, A.; Rossier, S.; Ravinet, E.; Shaarawy, T.; Mermoud, A. Aqueous dynamic and histological findings after deep sclerectomy with collagen implant in an animal model. *Br. J. Ophthalmol.* **2003**, *87*, 1340–1344. [CrossRef] [PubMed]
- 22. Aptel, F.; Dumas, S.; Denis, P. Ultrasound biomicroscopy and optical coherence tomography imaging of filtering blebs after deep sclerectomy with new collagen implant. *Eur. J. Ophthalmol.* **2009**, *19*, 223–230. [CrossRef] [PubMed]
- 23. Johnson, D.H.; Johnson, M. How does nonpenetrating glaucoma surgery work? Aqueous outflow resistance and glaucoma surgery. *J. Glaucoma* **2001**, *10*, 55–67. [CrossRef] [PubMed]
- 24. Kazakova, D.; Roters, S.; Schnyder, C.C.; Achache, F.; Jonescu-Cuypers, C.; Mermoud, A.; Krieglstein, G. Ultrasound biomicroscopy images: Long-term results after deep sclerectomy with collagen implant. *Graefes Arch. Clin. Exp. Ophthalmol.* **2002**, 240, 918–923. [CrossRef]
- 25. Roy, S.; Mermoud, A. Deep Sclerectomy. Dev. Ophthalmol. 2017, 59, 36–42. [CrossRef]
- 26. Villamarin, A.; Roy, S.; Bigler, S.; Stergiopulos, N. A new adjustable glaucoma drainage device. *Investig. Ophthalmol. Vis. Sci.* **2014**, 55, 1848–1852. [CrossRef]
- 27. Anand, N.; Kumar, A.; Gupta, A. Primary phakic deep sclerectomy augmented with mitomycin C: Long-term outcomes. *J. Glaucoma* **2011**, *20*, 21–27. [CrossRef]
- 28. Sangtam, T.; Roy, S.; Mermoud, A. Outcome and Complications of Combined Modified Deep Sclerectomy and Trabeculectomy for Surgical Management of Glaucoma: A Pilot Study. *Clin. Ophthalmol.* **2020**, *14*, 795–803. [CrossRef]
- 29. Harju, M.; Suominen, S.; Allinen, P.; Vesti, E. Long-term results of deep sclerectomy in normal-tension glaucoma. *Acta Ophthalmol.* **2018**, *96*, 154–160. [CrossRef]
- 30. Laroche, D.; Nkrumah, G.; Ng, C. Real-World Retrospective Consecutive Study of Ab Interno XEN 45 Gel Stent Implant with Mitomycin C in Black and Afro-Latino Patients with Glaucoma: 40% Required Secondary Glaucoma Surgery at 1 Year. *Middle East Afr. J. Ophthalmol.* 2019, 26, 229–234. [CrossRef]
- 31. Gillmann, K.; Bravetti, G.E.; Mansouri, K. Delayed Obstruction of XEN Gel Stent by Cell Debris in Primary Open-angle Glaucoma: A New Insight into the Pathophysiology of Filtration Device Failure. *J. Curr. Glaucoma Pract.* **2019**, *13*, 113–115. [CrossRef] [PubMed]
- 32. Widder, R.A.; Kuhnrich, P.; Hild, M.; Rennings, C.; Szumniak, A.; Rossler, G.F. Intraocular Degradation of XEN45 Gel Stent 3 Years After its Implantation. *J. Glaucoma* **2019**, *28*, e171–e173. [CrossRef] [PubMed]
- 33. Gillmann, K.; Bravetti, G.E.; Mermoud, A.; Mansouri, K. Anterior Chamber XEN Gel Stent Movements: The Impact on Corneal Endothelial Cell Density. *J. Glaucoma* **2019**, *28*, e93–e95. [CrossRef]
- 34. Rulli, E.; Biagioli, E.; Riva, I.; Gambirasio, G.; De Simone, I.; Floriani, I.; Quaranta, L. Efficacy and safety of trabeculectomy vs nonpenetrating surgical procedures: A systematic review and meta-analysis. *JAMA Ophthalmol.* **2013**, *131*, 1573–1582. [CrossRef]
- 35. Eldaly, M.A.; Bunce, C.; Elsheikha, O.Z.; Wormald, R. Non-penetrating filtration surgery versus trabeculectomy for open-angle glaucoma. *Cochrane Database Syst. Rev.* **2014**, *15*, 2. [CrossRef]
- 36. Roy, S.; Mermoud, A. Deep sclerectomy. Dev. Ophthalmol. 2012, 50, 29–36. [CrossRef]
- Mostafaei, A.; Taheri, N.; Ghojazadeh, M.; Latifi, A.; Moghaddam, N. Comparison of the effect of mitomycin C and bevacizumabmethylcellulose mixture on combined phacoemulsification and non-penetrating deep sclerectomy surgery on the intraocular pressure (a clinical trial study). *Int. Ophthalmol.* 2019, 39, 2341–2351. [CrossRef]
- 38. Paletta Guedes, R.A.; Gravina, D.M.; Paletta Guedes, V.M.; Chaoubah, A. Use of a Collagen Matrix Implant as an Adjuvant in Combined Surgery Involving Phacoemulsification and Nonpenetrating Deep Sclerectomy. *J. Glaucoma* **2019**, *28*, 363–366. [CrossRef] [PubMed]

39. Bhartiya, S.; Dhingra, D.; Shaarawy, T. Revisiting Results of Conventional Surgery: Trabeculectomy, Glaucoma Drainage Devices, and Deep Sclerectomy in the Era of MIGS. *J. Curr. Glaucoma Pract.* **2019**, *13*, 45–49. [CrossRef]

- 40. Chiou, A.G.; Mermoud, A.; Jewelewicz, D.A. Post-operative inflammation following deep sclerectomy with collagen implant versus standard trabeculectomy. *Graefes Arch. Clin. Exp. Ophthalmol.* **1998**, 236, 593–596. [CrossRef]
- 41. Dupas, B.; Fardeau, C.; Cassoux, N.; Bodaghi, B.; LeHoang, P. Deep sclerectomy and trabeculectomy in uveitic glaucoma. *Eye* **2010**, 24, 310–314. [CrossRef] [PubMed]
- 42. Siriwardena, D.; Kotecha, A.; Minassian, D.; Dart, J.K.; Khaw, P.T. Anterior chamber flare after trabeculectomy and after phacoemulsification. *Br. J. Ophthalmol.* **2000**, *84*, 1056–1057. [CrossRef] [PubMed]
- 43. D'Alessandro, E.; Guidotti, J.M.; Mansouri, K.; Mermoud, A. XEN-augmented Baerveldt: A New Surgical Technique for Refractory Glaucoma. *J. Glaucoma* **2017**, *26*, e90–e92. [CrossRef] [PubMed]
- 44. Teixeira, F.J.; Sousa, D.C.; Machado, N.M.; Caiado, F.; Barao, R.; Sens, P.; Abegao Pinto, L. XEN-augmented Baerveldt surgical success rate and comparison with the Ahmed Valve. *Acta Ophthalmol.* **2020**, *98*, e870–e875. [CrossRef]
- 45. Bravetti, G.E.; Mansouri, K.; Gillmann, K.; Rao, H.L.; Mermoud, A. XEN-augmented Baerveldt drainage device implantation in refractory glaucoma: 1-year outcomes. *Graefes Arch. Clin. Exp. Ophthalmol.* **2020**, 258, 1787–1794. [CrossRef]