



Since January 2020 Elsevier has created a COVID-19 resource centre with free information in English and Mandarin on the novel coronavirus COVID-19. The COVID-19 resource centre is hosted on Elsevier Connect, the company's public news and information website.

Elsevier hereby grants permission to make all its COVID-19-related research that is available on the COVID-19 resource centre - including this research content - immediately available in PubMed Central and other publicly funded repositories, such as the WHO COVID database with rights for unrestricted research re-use and analyses in any form or by any means with acknowledgement of the original source. These permissions are granted for free by Elsevier for as long as the COVID-19 resource centre remains active.

Scientific letter

Pulmonary embolism in COVID-19. When nothing is what it seems **Tromboembolia pulmonar en la COVID-19. Cuando nada es lo que parece****To the Editor,**

COVID-19 overwhelmed the emergency assistance during the winter/spring of 2020. One of its most common manifestations is bilateral pneumonia, which, in its most severe forms, is associated with profound hypoxemia. This presentation is usually treated as a type of acute respiratory distress syndrome (ARDS). Due to association described between right ventricle (RV) dysfunction and ARDS,¹ some COVID-19 patients may develop this complication. We present a case in which this reasoning was not followed.

A 61-year-old former male smoker, with a history of hypertension treated with angiotensin-converting enzyme inhibitors, attended the emergency room complaining of dyspnea after a 1-week history of dry cough. His blood pressure was 125/90 mmHg, heart rate 136 bpm, respiratory rate 30 bpm, and oxygen saturation (SatO₂) < 85% on room air. Physical examination showed signs of hypoperfusion and use of accessory respiratory muscles. Therefore, a diagnosis of SARS-CoV-2 was suspected and noninvasive mechanical ventilation was started without response. An electrocardiogram (ECG) showed sinus tachycardia, ST-segment elevation in inferior leads, and ST depression in V₂-V₄, I and AvL (figure 1A). Thoracic X-ray revealed bilateral pulmonary infiltrates. Echocardiography showed important RV dilatation, apex hypercontractility, RV lateral wall akinesia, and interventricular septal shift due to pressure overload, as well as an estimated pulmonary arterial systolic pressure (PAsP) > 60 mmHg.

Due to refractory hypoxemia, the patient was intubated and underwent invasive mechanical ventilation. Eventually, persistent hypotension and desaturation developed, requiring crystalloid solution expansion, as well as noradrenaline and dobutamine. Despite the supportive measures, SatO₂ showed no improvement. The echocardiogram was repeated, showing a worsening of the RV, as well as an increase in PAsP. At that time, with suspicion of pulmonary embolism (PE), thrombolytic treatment with alteplase was started, according to clinical practice guidelines. The patient started improving progressively, reaching SatO₂ 90% and hemodynamic stability. Afterward, acute bilateral PE was confirmed by computed tomography angiography (figure 2A) with a finding of diffuse bilateral ground glass opacities in pulmonary parenchyma suggesting an atypical viral infectious etiology (figure 2B). A postreperfusion ECG showed normalization of secondary repolarization changes, with persistence of RV overload (figure 1B). Due to the initial ECG changes, a coronary angiogram was performed showing no significant coronary stenosis.

The patient's SARS-CoV-2 improved during his intensive care unit stay. He tested positive for COVID-19 on reverse transcriptase-polymerase chain reaction. After 4 days of invasive mechanical ventilation, a neurologic examination showed no deficits and weaning was started with good response.

COVID-19 (SARS-CoV-2) challenges both health service resources and diagnosis due to its wide range of complications,² the most threatening being severe acute respiratory insufficiency. However, there have been reports of other life threatening complications, such as PE due to COVID-19. Through this case, we highlight a therapeutic intervention that could have been hard to justify in different settings. We support urgent fibrinolysis in patients with bilateral lung infiltrates and respiratory symptoms suggestive of infectious etiology, complicated with acute PE.

Acute cor pulmonale is a complication of ARDS patients, particularly those with severe hypoxemia.¹ Alveolar collapse, hypoxic pulmonary vasoconstriction and mechanical ventilation increase pulmonary vascular resistance and consequently RV load. Two major differences in contrast with classic ARDS can decrease the risk of RV failure in SARS-CoV-2³: a) a blunted hypoxic pulmonary vasoconstriction, and b) a higher lung compliance. Both factors, along with an increased risk of thromboembolic phenomena,⁴ make PE a highly probable diagnosis when RV failure develops in an infected patient, independently of radiographic characteristics.

The clinical picture was also obscured by an ECG that was highly suggestive of acute myocardial ischemia. Although ST-segment elevation has been described in anteroseptal leads (V₁-V₄) in patients with PE,⁵ there are no data on ST elevation in inferior leads in PE. RV overload is the most widely accepted hypothesis but the underlying mechanism remains unclear. Although embolic events in coronary arteries have been described, in our case, the ECG changes were attributed to profound hemodynamic instability and decreased blood oxygen content leading to myocardial hypoperfusion. Our decision to use fibrinolysis was guided mainly by the presence of signs of RV overload, severe pulmonary hypertension with refractory hypoxemia, persistent hypotension, and McConnell's sign, independently of the possibility of concomitant myocardial ischemia. Severe pulmonary hypertension and McConnell's sign are exceptional in RV infarction. This reasoning is consistent with the very low increase in troponin I, no ischemic changes on ECGs and echocardiograms during follow up, and the normal results of coronary angiography.

We would also like to highlight that, in COVID-19 patients with clinical deterioration without a clear explanation, triple-rule-out computed tomography angiography could provide a cost-effective evaluation of the coronary arteries, aorta, pulmonary arteries, and adjacent intrathoracic structures in patients with chest pain and low or intermediate pretest probability. Nonetheless, in our case, this procedure was not indicated due to high pretest probability and low quality of coronary artery images due to tachycardia and hemodynamic instability.⁶

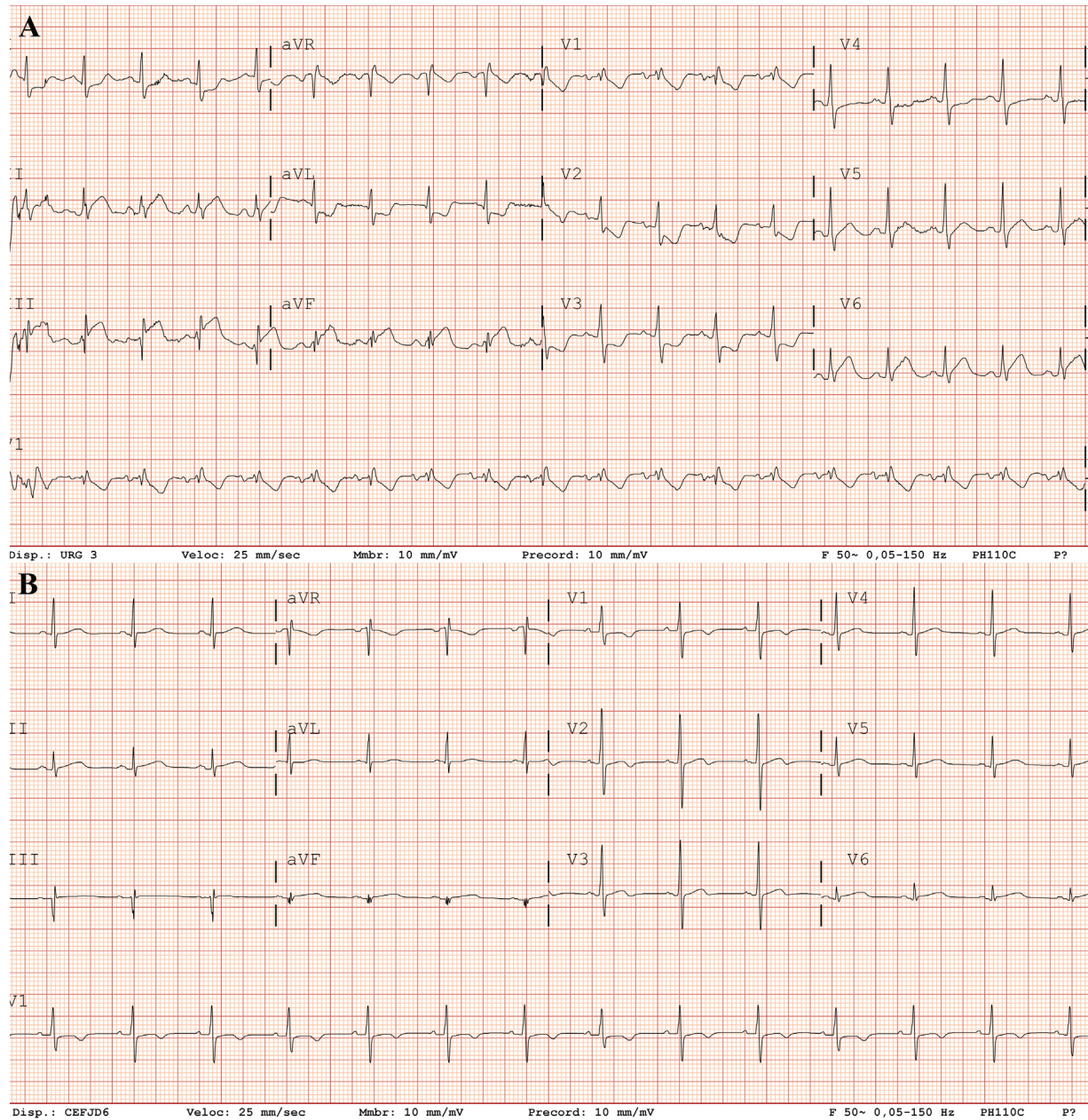

Figure 1. ECG. A: on admission. B: postreperfusion.

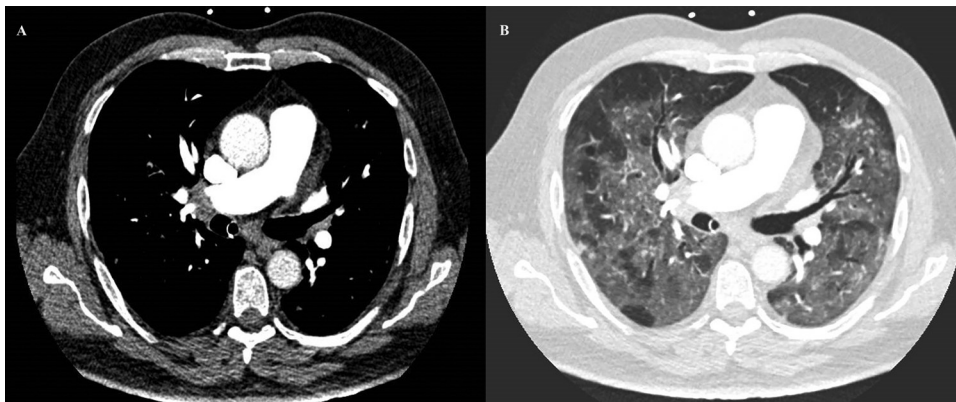

Figure 2. Computed tomography angiography. A: bilateral pulmonary artery embolism. B: bilateral ground glass opacities.

In conclusion, COVID-19 complications challenge our diagnostic skills. As long as we are able to broaden our knowledge of the physiopathology of this disease we can improve our ability to reduce its associated mortality.

Ana-Maria Ioan,^a Alejandro Durante-López,^b Juan Martínez-Milla,^b César Pérez-Calvo,^a and Arnoldo Santos^{a,c,*}

^aIntensive Care Medicine Department, Hospital Fundación Jiménez Díaz, Madrid, Spain

^bDepartment of Cardiology, Hospital Fundación Jiménez Díaz, Madrid, Spain

^cCIBER de Enfermedades Respiratorias (CIBERES), Madrid, Spain

* Corresponding author:

E-mail address: asantosoviedo@yahoo.com (A. Santos).

Available online 27 April 2020

REFERENCES

1. Mekontso Dessap A, Boissier F, Charron C, et al. Acute Cor Pulmonale During Protective Ventilation for Acute Respiratory Distress Syndrome: Prevalence, Predictors and Clinical Impact. *Intensive Care Med.* May 2016;42:862–870. <http://dx.doi.org/10.1007/s00134-015-4141-2>.
2. Driggin E, Madhavan MV, Bikdeli B, et al. Cardiovascular Considerations for Patients, Health Care Workers and Health Systems During the Coronavirus Disease 2019 (COVID-19) Pandemic. *J Am Coll Cardiol.* 2020. <http://dx.doi.org/10.1016/j.jacc.2020.03.031>.
3. Gattinoni L, Coppola S, Cressoni M, Busana M, Rossi S, Chiumello D. Covid-19 Does Not Lead to a "Typical" Acute Respiratory Distress Syndrome. *Am J Respir Crit Care Med.* 2020. <http://dx.doi.org/10.1164/rccm.202003-0817LE>.
4. Zhang Y, Xiao M, Zhang S, et al. Coagulopathy and Antiphospholipid Antibodies in Patients with Covid-19. *N Engl J Med.* 2020. <http://dx.doi.org/10.1056/NEJMc2007575>.
5. Falterman TJ, Martinez JA, Daberkow D, Weiss LD. Pulmonary embolism with ST segment elevation in leads V1 to V4: case report and review of the literature regarding electrocardiographic changes in acute pulmonary embolism. *J Emerg Med.* 2001;21:255–261.
6. Halpern EJ. Triple-Rule-Out CT Angiography for Evaluation of Acute Chest Pain and Possible Acute Coronary Syndrome. *Radiology.* 2009;252:332–345.

<https://doi.org/10.1016/j.rec.2020.04.010>

1885-5857/

© 2020 Sociedad Española de Cardiología. Published by Elsevier España, S.L.U. All rights reserved.

Fatal outcome of COVID-19 disease in a 5-month infant with comorbidities



Evolución mortal de la enfermedad COVID-19 en un lactante de 5 meses con comorbilidad

To the Editor,

SARS-CoV-2 infection in children has been described in around 1% of cases in China.¹ Although data are still limited, most series report mostly mild cases, even in infants. Critically-ill patients represent 0.6% of children and 50% of them are younger than 1 year old.² There have been very few reports of deaths. In a Wuhan series, a 10-month-old infant with intussusception developed multiorgan failure and died, while 3 patients had underlying diseases, representing 1.7% of children.³

Spain is currently in a situation of intense community transmission with more than 100 000 reported cases.

Between 11 and 18 March 2020, 12 children with confirmed SARS-CoV-2 infection were admitted to a large university hospital, 5 (41.6%) of whom had underlying disease (1 liver transplant, 1 vasculitis with hemodialysis, 2 congenital heart disease, and 1 Hurler syndrome with associated dilated cardiomyopathy).

One of the 12 children was a 5-month-old boy who had been diagnosed with heart failure and mucopolysaccharidosis type I-Hurler syndrome at age 1 month. He had moderate dilatation of the left ventricle assessed by echocardiography and computed tomography (figure 1), left ventricular end diastolic diameter 30 mm Z + 3.8, and moderate left ventricular dysfunction (ejection fraction 48%). Enzyme replacement therapy (ERT) with human recombinant α L-iduronidase was started on a weekly basis after neurologist and hematologist consultation as a bridge to bone marrow transplant. After 7 weeks, his function deteriorated, with increased left ventricular volume (left ventricular end diastolic diameter 48 mm Z + 8.5) lower ejection fraction (EF; < 30%) moderate mitral regurgitation, and left atrium enlargement. The patient required admission to intensive care with adrenaline and milrinone drips. A computed tomography scan was performed to rule out coronary artery lesions. The possibility of heart transplant listing was excluded. After intense heart failure therapy, iv drips

were discontinued and the patient was switched to oral therapy with captopril, diuretics, carvedilol and digoxin with a mild improvement, which allowed discharge after 8 weeks. ERT was continued to allow bone marrow transplant if cardiac function improved.

When the patient was 5 months old, he was hospitalized after a 24-hour course of irritability, low-grade fever (below 38 C), cough, runny nose, and vomiting. He showed pallor, slight respiratory distress, and bibasal pulmonary subcrackles. Chest X-ray showed cardiomegaly without consolidations (figure 2A). An electrocardiogram showed sinus rhythm at 160 bpm and biventricular hypertrophy. The last echocardiogram performed 2 weeks before admission showed left ventricular dilation with left ventricular end diastolic diameter 39 mm Z + 7.3 EF 30%, and longitudinal global strain – 10%. Leukocyte count was 21 400/mm³ with 12 890/mm³ neutrophils, and C-reactive protein 36 mg/L. Treatment was started with fluid restriction and conventional oxygen therapy (1–2 LPM).

COVID-19 disease was suspected and SARS-CoV-2 polymerase chain reaction was positive. Captopril was withdrawn in the



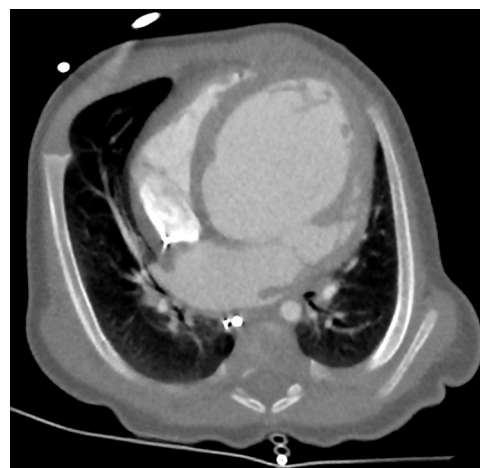

Figure 1. Retrospective electrocardiogram-triggered 320-multidetector cardiac computed tomography angiography image showing marked dilation of the left ventricle.