


ORIGINAL ARTICLE

Non-surgical mechanical therapy of peri-implantitis with or without repeated adjunctive diode laser application. A 6-month double-blinded randomized clinical trial

Andrea Rocuzzo  | Sabrina Klossner | Alexandra Stähli  | Jean-Claude Imber | Sigrun Eick | Anton Sculean | Giovanni E. Salvi 

Department of Periodontology, School of Dental Medicine, University of Bern, Bern, Switzerland

Correspondence

Andrea Rocuzzo, Department of Periodontology, School of Dental Medicine, University of Bern, Freiburgstrasse 7, CH-3010 Bern, Switzerland.

Email: andrea.rocuzzo@zmk.unibe.ch

Funding information

The study was supported by a small grant of the International Team of Implantology (ITI) (Nr.1374-2019).

Abstract

Objectives: The objective of this study is to investigate the outcomes following non-surgical therapy of peri-implantitis (PI) with or without adjunctive diode laser application.

Materials and methods: A double-blinded randomized controlled clinical trial was carried out in 25 subjects with 25 implants diagnosed with PI. Following curettage of granulation tissue, test implants (T) were treated with adjunctive application of a diode laser for 90s (settings: 810nm, 2.5 W, 50Hz, 10 ms), while at control implants (C) non-activated adjunctive diode laser was applied. The entire treatment procedure was performed at days 0 (i.e., baseline), 7 and 14. The primary outcome measure was change in mean pocket probing depth (PPD). Clinical and microbiological outcomes, as well as host-derived inflammatory markers were evaluated at baseline, 3 and 6 months, while radiographic outcomes were assessed at baseline and at the 6-month follow-up.

Results: No statistically significant differences with respect to baseline patient characteristic were observed. After 6 months, both test and control implants yielded statistically significant PPD changes compared with baseline (T: 1.28 and C: 1.47 mm) but without statistically significant difference between groups ($p = .381$). No statistically significant changes in peri-implant marginal bone levels were detected ($p = .936$). No statistically significant differences between test and control implants were observed with respect to microbiological and host-derived parameters ($p > .05$). At the 6-month follow-up, treatment success was observed in 41.7% ($n = 5$) of test and 46.2% ($n = 6$) of control patients, respectively ($p = .821$).

Conclusion: Repeated adjunctive application of diode laser in the non-surgical management of PI failed to provide significant benefits compared with mechanical instrumentation alone.

KEYWORDS

clinical trial, non-surgical therapy, peri-implantitis

This is an open access article under the terms of the [Creative Commons Attribution-NonCommercial-NoDerivs](https://creativecommons.org/licenses/by-nc-nd/4.0/) License, which permits use and distribution in any medium, provided the original work is properly cited, the use is non-commercial and no modifications or adaptations are made.

© 2022 The Authors. *Clinical Oral Implants Research* published by John Wiley & Sons Ltd.

1 | INTRODUCTION

Following the last Consensus Conference on periodontal and peri-implant diseases, peri-implantitis was defined as a pathological condition around dental implants characterized by inflammation in the peri-implant connective tissue and progressive loss of supporting bone (Schwarz et al., 2018). Peri-implantitis is a disease with growing incidence (Derks & Tomasi, 2015; Rognk et al., 2017; Romandini et al., 2021; Schwarz et al., 2017) that, if left untreated, leads to implant loss. The etiological factors of peri-implant infections are similar to those involved in periodontal diseases (Heitz-Mayfield & Lang, 2010). Consequently, the goals of peri-implantitis treatment must be the resolution of peri-implant soft tissue inflammation and stabilization of the bony attachment (e.g., the level of osseointegration) (Javed et al., 2013). This can only be achieved under the condition that the majority of bacterial biofilms and hard deposits are eliminated on the implant surface to obtain a biologically acceptable surface conducive to wound healing (Aoki et al., 2015). Conventional non-surgical treatment procedures of peri-implant lesions showed limited predictability (Heitz-Mayfield & Mombelli, 2014; Karring et al., 2005; Renvert et al., 2008, 2009; A. Rocuzzo et al., 2021). On the other hand, surgical interventions, whether resective (Carcuac et al., 2020; Heitz-Mayfield et al., 2018) or reconstructive (M. Rocuzzo et al., 2020, 2021), yielded more promising clinical and radiographic outcomes (Tomasi et al., 2019). Irrespective of the procedure applied (i.e., surgical vs. non-surgical), decontamination of the implant surface is of paramount importance (Koo et al., 2019) even though it is much more challenging when compared with the decontamination of natural root surfaces (Wong et al., 2017). To increase implant surface decontamination, several adjunctive tools have been proposed and investigated both in pre-clinical and clinical studies such as the use of photodynamic therapy (Romanos et al., 2006; Romanos & Nentwig, 2008) and lasers (Bach et al., 2000; Schwarz, Bieling, et al., 2006; Schwarz et al., 2003; Schwarz, Nuesry, et al., 2006; Sculean et al., 2005). Positive outcomes in terms of changes in pocket probing depth (PPD), bleeding on probing (BoP) and suppuration were reported in a 2-year follow-up single group retrospective study (Mettraux et al., 2016). In that study, implant sites were treated with soft tissue curettage to remove the granulation tissue followed by repeated application of diode laser with a wave length of 810nm (Mettraux et al., 2016). More recently, comparable treatment outcomes were obtained following non-surgical mechanical therapy of peri-implantitis alone or with adjunctive diode laser application with a wave length of 940nm (Alpaslan Yayli et al., 2022).

However, as reported in a best evidence review from the American Academy of Periodontology (Lin et al., 2018), the magnitude of the adjunctive benefits of laser application seems to be limited to short-term changes in BoP.

Therefore, the aim of the present randomized clinical trial was to investigate the adjunctive effects of diode laser application in the non-surgical management of peri-implantitis following a 6-month healing period.

2 | MATERIALS AND METHODS

The study protocol was submitted to and approved by the Ethical Committee of the Canton of Bern (KEK), Switzerland (Nr.: 2019-01163). The investigation was conducted according to the revised principles of the Helsinki Declaration (2013), and signed informed consent was obtained from each patient before entering the study. The trial was registered at [ClinicalTrials.gov](https://www.clinicaltrials.gov) (NCT04565886).

2.1 | Study design and study group allocation

The present study was designed as a prospective, double-blinded, randomized, controlled, clinical trial with a parallel design of 6-month duration. The study flow chart is reported in [Figure 1](#). Data are reported according the Consolidated Standards of Reporting (CONSORT) guidelines. Patients were randomly allocated to the test and control groups following randomization tables, while treatment allocation was concealed by using opaque envelopes which were labelled with the patient study number and opened immediately after local anesthesia administration by an external investigator not involved in the non-surgical intervention or in the outcome evaluations.

2.2 | Hypothesis

The null-hypothesis (H0) was that no statistically significant difference with respect to the mean change in PPD following non-surgical therapy with adjunctive diode laser application would be detected compared with mechanical instrumentation and non-activated diode laser application.

2.3 | Study population

Subjects attending or referred to the Department of Periodontology at the University of Bern, Bern, Switzerland, were consecutively screened for recruitment. One experienced investigator (G.E.S.) evaluated the subjects and was responsible for the patients' enrollment process following the assessment of the inclusion and exclusion criteria.

2.4 | Inclusion criteria

- Male and female patients aged ≥ 18 years.
- Patients in systemic health or with controlled medical conditions.
- Patients with healthy or treated periodontal conditions rehabilitated with cemented or screw-retained implant-supported prostheses.
- Tissue level (TL) implants with an SLA surface (Straumann Dental Implant System, Institute Straumann AG, Basel, Switzerland)

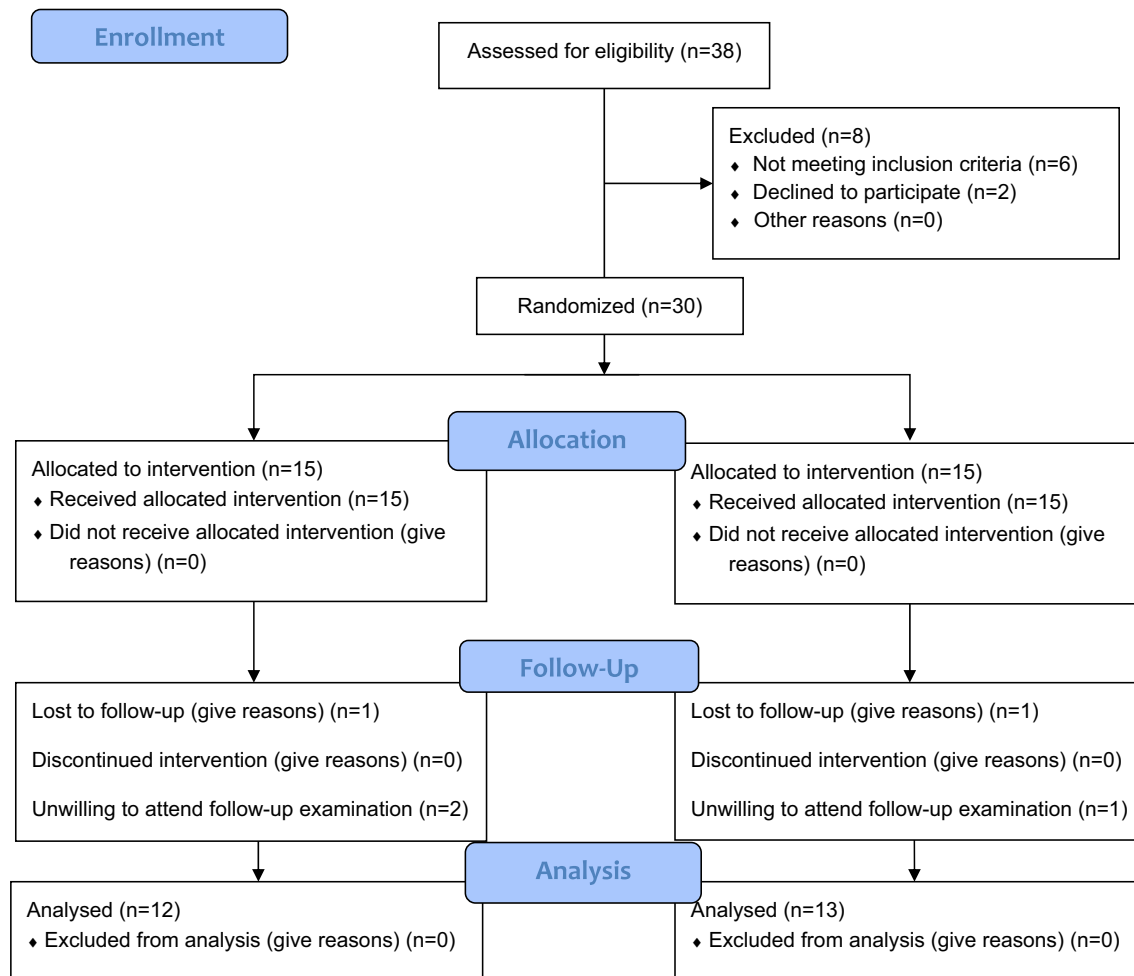

FIGURE 1 Study flow-chart

supporting single-unit crowns (SUCs) or fixed dental prostheses (FDPs).

- PPD > 5 mm.
- Presence of bleeding on probing (BoP) and/or suppuration.
- Radiographic evidence of crestal bone loss ≥ 2 mm based on peri-apical radiographs following delivery of the final restoration.
- Implant-supported prostheses accessible for self-performed plaque control.
- Presence of at least 2 mm of keratinized and attached mucosa (KM).

2.5 | Exclusion criteria

- Systemic diseases that could interfere with the treatment outcome (e.g., uncontrolled diabetes mellitus, chemotherapy, etc.).
- Previous peri-implantitis treatment.
- Implant mobility.
- Full-Mouth Plaque Score (FMPS) > 25%.
- Full-Mouth Bleeding Score (FMBS) > 25%.
- Cigarette smoking > 10 cig./day.
- Intake of antibiotics in the previous 3 months.

2.6 | Intervention

Instructions on the use of manual or power-driven toothbrushes and interdental brushes were provided during the screening session.

As previously reported (Mettraux et al., 2016), following delivery of local anesthesia (Ubistesin Forte; 3M ESPE), the implant surfaces were debrided from hard deposits (i.e., cement excess and/or calculus) using titanium curettes and the inflamed peri-implant soft tissue wall was curetted with stainless steel curettes (Deppeler SA). Following mechanical debridement, the pockets around the implants were rinsed with sterile saline solution. At test implants, adjunctive diode laser (settings: 810 nm, 2.5 W, 50 Hz, 10 ms) was applied 3 × for 30 s (i.e., 90 s per appointment) using a 0.4 mm thick fiber (WhiteStar, Orcos Medical AG, Küsnacht, Switzerland) under permanent sterile saline irrigation. The decontamination procedure of the implant surface with diode laser included the systematic movement of the laser tip along the submucosal implant surface in a vertical and horizontal scanning way. After 4–5 s, the laser tip was checked for blood coagulation in order to prevent heat generation. In cases of blood coagulation, the tip of the fiber was cut off with a scissor. The laser was consequently activated for 4–5 s followed by 2–3 s of standby mode.

At control implants, non-activated adjunctive diode laser was applied. The entire treatment procedure, including mechanical debridement, was performed at days 0 (= baseline), 7 and 14. Adjunctive antiseptics or adjunctive systemic/local antibiotics were not prescribed.

2.7 | Supportive peri-implant care

Supportive care consisting of oral hygiene monitoring and supramucosal prophylaxis by means of carbon fiber curettes and rubber cup with polishing paste was provided at the 3- and 6-month follow-ups. In cases of suppuration or increase in PPD by ≥ 2 mm after 3 and 6 months, rescue treatment was provided. This consisted of submucosal instrumentation with carbon fiber curettes, irrigation with sterile saline solution and adjunctive diode laser application 3× for 30s (settings: 810nm, 2.5 W, 50Hz, 10 ms) according to the randomization table.

2.8 | Clinical and radiographic outcomes

Evaluation of the clinical parameters was performed at baseline (T0), after 3 (T1) and 6 months (T2) following completion of therapy, while the peri-implant marginal bone level changes were evaluated before treatment and the 6-month follow-up. The following clinical variables were recorded by the same blinded and calibrated examiner (A. St.) using a graduated manual periodontal probe (PCP-UNC 15; Hu-Friedy®, Chicago, IL, USA). The applied probing force ranged from 0.15 to 0.25 N.

- plaque index (PII) (O'Leary et al., 1972);
- BoP, evaluated dichotomously with either presence/absence of bleeding within 30s following probing;
- suppuration on probing (SoP), with either presence/absence of suppuration after probing and
- peri-implant PPD, measured from the mucosal margin to the bottom of the probable pocket and evaluated at six sites per implant (i.e., disto-buccal, mid-buccal, mesio-buccal, mesio-lingual/palatal, mid-lingual/palatal, disto-lingual/palatal).

The implant-supported restorations were not removed prior to the assessment of the clinical parameters nor for delivery of treatment.

2.9 | Radiographic assessment

The radiographic assessment was performed following the methodology proposed by Schmid et al. (2020, 2021). Analog radiographs from intraoral dental films (Kodak Ultraspeed DF 58—Eastman Kodak Company, New York, USA) were scanned and digitized using Microtek TMA 1600 and Microtek ScanPotter (settings on Mac OS X: 1600dpi, Diafilm, Format.tif). Subsequently, each radiographic

image was calibrated and evaluated by means of the software ImageJ (National Institutes of Health, Bethesda, MD, USA). Based on the fact that all patients were rehabilitated with Straumann Tissue Level implants, the known distance between two implant threads (e.g., 1.25 mm) $\times 3$ (1.25 mm $\times 3 = 3.75$ mm) was used to calibrate the radiographs. Following identification of the mesial and distal edge of the implant shoulder, a line was drawn between these two points and used as landmark. Measurements of the mesial and distal bone levels were taken from these 2 points perpendicular to the connecting line to the first bone to-implant contact (BIC). In order to accurately identify the true radiographic linear distance IS-BIC, the height of the supracrestal machined neck (i.e., 2.8mm for standard implants and 1.8mm for standard plus implants) was subtracted from the measured values. All positive values were defined as bone gain while bone loss was defined by negative values. All radiographic measurements were assessed in duplicate by two blinded and calibrated examiners (J.-C.I and S.K.).

2.10 | Treatment success

Treatment success was considered a scenario with PPD ≤ 5 mm with absence of BoP or PPD ≤ 4 mm irrespective of presence/absence of BoP and no further marginal bone loss detectible between baseline and 6 months (Blanco et al., 2022; Carcuac et al., 2016). All patients whose implants did not meet the success criteria were informed and additional treatment was offered according to their needs.

2.11 | Crevicular fluid sampling and analysis

Peri-implant crevicular fluid (PICF) samples for quantification of the host-derived biomarkers interleukin-1beta (IL-1b), IL-10 and matrix-metalloproteinase-8 (MMP-8) were collected by means of sterile paper strips (Periopaper, Oraflow Inc., Smithtown, NY, USA). PICF samples were collected from a determined site (e.g., site with the deepest PPD at the baseline examination) around each experimental unit. The implant was first isolated with cotton rolls and a saliva ejector and then, air-dried. The paper strips were placed at the entrance of the crevice and left in place for 30s. Subsequently, the paper strips were placed into a screw top plastic vial and placed immediately into dry ice. Paper strips were stored at -80°C until assayed. Samples were eluted at 4°C overnight into 700 μl phosphate-buffered saline containing proteinase inhibitors (Sigma-Aldrich, St Louis, MO, USA), a day before analysis. After being centrifuged at $400\times g$ for 4 min, the paper strips were removed and 100 μl aliquots of the supernatant were used. The concentrations of total MMP-8, IL-1 β and IL-10 were determined using commercially available enzyme-linked immunosorbent assay kits (R&D Systems Europe Ltd., Abingdon, UK) according to the manufacturer's instructions. The detection levels of the kits ranged from 1 $\mu\text{g}/\text{site}$ for IL-1 β and IL-10 to 50 $\mu\text{g}/\text{site}$ for MMP-8.

2.12 | Submucosal bacterial sampling and analysis

Following crevicular fluid sampling, biofilm sampling was performed at the same site. Sterile paper points were inserted until the bottom of the pocket. The samples were placed in separate Eppendorf tubes and forwarded to microbiological analysis. DNA was extracted using the Chelex method. Then, two multiplex-real-time qPCR runs were performed. The first run quantified *Aggregatibacter actinomycetemcomitans*, *Porphyromonas gingivalis*, *Tannerella forsythia* and *Treponema denticola* and the second run *Fusobacterium nucleatum* and *Campylobacter rectus*. PCR amplifications were carried out as described recently (Jentsch et al., 2020). The results are given as bacterial counts \log_{10} .

2.13 | Data analysis

Sample size calculation was performed considering PPD change as the primary outcome variable. More specifically, assuming a mean of 1.0 mm PPD difference between study groups and a standard deviation in PPD of 0.9 mm in each group at the 6-month follow-up (de Tapia et al., 2019; Schwarz et al., 2010), 12 experimental subjects and 12 control subjects were needed to reject the null hypothesis with an alpha error of 0.05 and a beta error of 0.2 and a statistical power of 80%. In order to compensate for attrition over the 6-month follow-up, 15 patients/group were allocated to intervention. Each patient contributed with one dental implant only and was, therefore, considered as the statistical unit. Descriptive analysis was performed providing absolute and relative frequencies for categorical variables and mean, standard deviation, 95% confidence intervals or medians, for continuous variables. Normal distribution of the

quantitative measures was checked by Shapiro-Wilk's test. Two-sample *t*-test was used to compare means of normally distributed parameters between both implant groups and paired *t*-test was used for intra-groups over time comparisons. For non-normally distributed parameters, Mann-Whitney's and Wilcoxon's tests were used respectively. All multiple post-hoc comparisons were corrected by Bonferroni's criteria. Chi-square independence, Fisher's exact test and two-sample *t*-test were used to assess the association between sociodemographic and implant characteristics by group. The assessment of the linear radiographic measurements by two examiners yielded a Cohen's kappa coefficient of 0.72 across all radiographs. The calculated inter-examiner agreement with Dahlberg's *d* test was 0.23 and 0.29 mm at mesial and distal sites, respectively and the intra-class correlation coefficient (ICC) was 0.92 and 0.90 providing a very high level of reproducibility of the performed radiographic measurements. All the tests were two-tailed and the level of significance was set at 5%. The statistical analysis was performed with a commercially available dedicated software (SPSS 15.0, Chicago, IL, USA).

3 | RESULTS

3.1 | Subject accountability

Thirty-eight patients were assessed for their eligibility prior to entering the study. Of these, 8 patients were excluded: 6 because they did not meet the inclusion criteria, while 2 were not willing to participate (Figure 1). Consequently, 30 patients with 30 implants were enrolled and randomly allocated to test or control group, respectively. The last treatment appointment took place in May 2021.

	Total	Test group	Control group	<i>p</i> -value
Number of patients	25	12	13	
Number of implants	25	12	13	
Age, mean \pm SD	64.0 \pm 12.9	67.3 \pm 12.2	61.0 \pm 13.2	.232 (t-test)
Gender				
Male, number (%)	13 (52)	6 (50)	7 (53.8)	.848 (χ^2)
Female, number (%)	12 (48)	6 (50)	6 (46.2)	
Tobacco				
Smokers \leq 10 cig./day, number (%)	5 (20)	3 (25)	2 (15.4)	.645 (Fisher's exact test)
Never smokers, number (%)	20 (80)	9 (75)	11 (84.6)	
Implant position				
Maxilla, number (%)	11 (44)	5 (41.7)	6 (46.2)	.821 (χ^2)
Mandible, number (%)	14 (56)	7 (58.3)	7 (53.8)	
Screw or cemented				
Screw retained, number (%)	9 (36)	4 (33.3)	5 (38.5)	1.000 (Fisher's exact test)
Cemented, number (%)	16 (64)	8 (66.7)	8 (61.5)	

TABLE 1 Sociodemographic data at baseline (T0)

Note: *p*-values obtained from Chi-square test, Fisher's exact test and two-sample *t*-test.

TABLE 2 Mean clinical parameters measured at baseline (T0), 3 months (T1) and 6 months (T2)

	Baseline (T0)			3-month (T1)			6-month (T2)								
	Test group	Control group	p-value	Test group	Control group	p-value	Changes T1-T0 test group	Changes T1-T0 control group	p-value	Changes T2-T0 test group	Changes T2-T0 control group	p-value			
PD	5.40±0.81 (4.89-5.92)	5.29±0.52 (4.98-5.61)	.694	4.28±0.58 (3.91-4.65)	3.76±0.69 (3.34-4.17)	.053	-1.13±0.80 (-1.63 to -0.62)	-1.54±0.51 (-1.85 to -1.23)	.134	4.13±0.82 (3.60-4.65)	3.82±0.88 (3.29-4.35)	.381	-1.28±0.70 (-1.72 to -0.83)	-1.47±0.68 (-1.89 to -1.06)	.484
							p < .001	p < .001					p < .001	p < .001	
PDd	7.00±1.13 (m = 7.0)	7.23±1.09 (m = 7.0)	.689	5.58±0.79 (m = 6.0)	4.92±0.86 (m = 5.0)	.087	-1.42±1.31 (m = -1.0)	-2.31±0.95 (m = -2.0)	.068	5.33±1.23 (m = 5.5)	4.77±1.24 (m = 5.0)	.320	-1.67±1.07 (m = -2.0)	-2.46±0.97 (m = -3.0)	.087
BOP	62.5±30.3 (43.3-81.7)	62.8±21.7 (49.7-75.9)	.976	52.8±34.7 (30.7-74.8)	43.6±14.5 (34.8-52.4)	.390	-9.7±36.5 (-32.9 to 13.5)	-19.2±21.3 (-32.1 to 6.31)	.431	47.2±33.2 (26.1-68.3)	47.4±27.9 (30.6-64.3)	.986	-15.3±30.5 (-34.7 to 4.12)	-15.4±31.5 (-34.4 to 3.67)	.993
							p = .801	p = .085					p = .305	p = .262	
BOPm	91.7±28.9 (m = 100)	100±0.0 (m = 100)	.728	83.3±38.9 (m = 100)	100±0.0 (m = 100)	.503	-8.4±51.5 (m = 0.0)	0.0±0.0 (m = 0.0)	.728	83.3±38.9 (m = 100)	100±0.0 (m = 100)	.503	-8.4±51.5 (m = 0.0)	0.0±0.0 (m = 0.0)	.728
SOP	58.3±51.5 (m = 100)	38.5±50.6 (m = 0.0)	.406	8.3±28.9 (m = 0.0)	15.4±37.6 (m = 0.0)	.769	-50.0±52.2 (m = -50.0)	-23.1±43.8 (m = 0.0)	.270	16.7±38.9 (m = 0.0)	7.7±27.7 (m = 0.0)	.728	-41.6±51.5 (m = 0.0)	-30.8±48.0 (m = 0.0)	.650
							p = 1.000	p = 1.000					p = .050	p = .092	
PI	8.3±16.7 (m = 0.0)	3.8±10.0 (m = 0.0)	.650	13.9±13.9 (m = 16.7)	11.5±19.7 (m = 0.0)	.437	5.6±26.9 (m = 16.7)	7.7±22.2 (m = 0.0)	.650	9.7±13.2 (m = 0.0)	10.3±27.7 (m = 0.0)	.470	1.4±25.1 (m = 0.0)	6.5±30.1 (m = 0.0)	.769
KM	2.33±0.99 (1.70-2.96)	2.77±0.99 (2.17-3.37)	.283	2.23±0.79 (1.72-2.73)	2.12±0.46 (1.84-2.40)	.663	-0.10±0.42 (-0.37 to 0.16)	-0.65±0.83 (-1.15 to -0.15)	.048	2.27±0.91 (1.69-2.85)	2.50±0.65 (2.11-2.89)	.473	-0.06±0.95 (-0.67 to 0.54)	-0.27±0.81 (-0.76 to 0.22)	.562
							p = 1.000	p = .005					p = 1.000	p = .840	

Note: Mean ± SD (95%CI) or median (m). For normally distributed parameters (PD, BOP, KM), two-sample and paired t-tests were used for between and within-groups comparisons respectively. For non-normally distributed parameters (PDd, BOPm, SOP, PI), Mann-Whitney's and Wilcoxon's tests were used for between and within-groups comparisons respectively. Bonferroni's corrections were applied for multiple comparisons. Bold values indicates statistically significant differences.

Abbreviations: BOP, bleeding on probing (%); BOPm, % of implants with at least 1 site with BOP; KM, keratinized mucosa (mm); PD, probing depth (mm); PDd, deepest probing depth (mm); PI, presence of plaque (%); SOP, suppuration on probing (%).

3.5 | Treatment success

At the final 6-month evaluation, treatment success was observed in 41.7% ($n = 5$) of test and 46.2% ($n = 6$) of control patients, respectively ($p = .821$) (Table 4).

3.6 | Host-derived biomarkers outcomes

The biomarker levels of IL-1 β and IL-10 did not change over time neither in the test nor in the control groups. In the test group, a decrease in the levels of MMP-8 was observed from T0 to T1 ($p = .169$) and from T0 to T2 ($p = .028$). A statistically significant difference in the biomarker levels between test and control groups was never recorded at any time point (Table 5).

3.7 | Microbiological outcomes

A statistically significant difference in selected bacterial counts between test and control groups was not observed at any timepoint. At T1 to T0, counts of *P. gingivalis*, *T. forsythia*, *F. nucleatum* and *C. rectus* decreased in the test group and of *P. gingivalis*, *T. denticola* and *F. nucleatum* in the control group, respectively ($p < .05$). Only the counts of *F. nucleatum* were statistically significantly lower ($p = .028$) in the control group when comparing the timepoints T0 to T2 (Table 6).

4 | DISCUSSION

The aim of the present randomized controlled trial (RCT) was to assess the adjunctive effect of repeated applications of diode laser to treat peri-implantitis lesions by means of a non-surgical approach. The outcomes failed to detect any statistically significant difference in clinical, radiographic and microbiological outcomes after 6 months of follow-up. Therefore, the null hypothesis could not be rejected.

Comparable treatment outcomes were recently obtained following non-surgical mechanical therapy of peri-implantitis alone or with adjunctive diode laser application (Alpaslan Yayli et al., 2022). It should, however, be pointed out, that adjunctive diode laser with a higher wavelength (i.e., 940nm) was applied in that study (Alpaslan Yayli et al., 2022).

Despite the recently published large body of evidence on the different treatment modalities to re-establish healthy peri-implant conditions (Bianchini et al., 2019; Monje et al., 2020; Ramanauskaitė et al., 2018; A. Rocuzzo et al., 2021), only few studies investigated the non-surgical adjunctive efficacy of a diode laser to treat peri-implantitis (Lin et al., 2018). More specifically, only one RCT with a split-mouth design (Arisan et al., 2015) including 10 patients and 48 implants reported data comparable with those obtained in the present investigation. When focusing on the magnitude of PPD reduction, the 6-month results of the present study revealed a greater improvement compared with those reported by Arisan et al. (2015). A plausible explanation might be the higher baseline PPD values in the present study (i.e., 5.40mm test and 5.29mm control) compared with those reported by Arisan et al. (i.e., 4.71mm test and 4.38mm control) (Arisan et al., 2015). Indeed, a strict correlation between the magnitude of PPD reduction following peri-implantitis treatment irrespective of the intervention provided (i.e., surgical/non-surgical) and the initial PPD has been demonstrated (Monje et al., 2021).

One of the major concerns on the use of diode laser is the risk of heat development with consequent damage of the peri-implant hard and soft tissues. The results of the present study confirm those previously published by Mettraux et al. (2016). Indeed, no adverse events such as pain and swelling were reported by the patients, indicating that peri-implant tissues hotspots could be avoided.

Peri-implant bleeding after gentle probing is a clinical finding difficult to be properly interpreted (Monje et al., 2021). Several anatomic and technical factors might lead to the clinical misinterpretation of bleeding on probing as a sign of trauma to the soft tissues instead of true mucosal inflammation (Hashim et al., 2018). Consequently, it is nowadays widely accepted that the evaluation of the efficacy of the treatment of peri-implantitis should include a composite outcome (Sanz & Chapple, 2012). In the present study, 41.7% of test and 46.3% of control implants were defined as success at the 6-month follow-up. These results are consistent with those of recent publications following non-surgical treatment of peri-implantitis and reporting similar percentages of treatment success (i.e., approximately 50%) (Nart et al., 2020) thus underlining the challenges faced to achieve disease resolution. Nevertheless, it has to be emphasized that the results of the present study revealed that additional surgical treatment could be avoided in approximately half of the cases by means of non-surgical therapy, irrespective of the adjunctive application of a diode laser.

TABLE 4 Treatment success

	Total	Test group	Control group	p-value
Number of patients	25	12	13	
Number of implants	25	12	13	
Success				
No, number (%; 95% CI)	14 (56; 34.9–75.6)	7 (58.3; 27.7–84.8)	7 (53.8; 25.1–80.9)	.821 (χ^2)
Yes, number (%; 95% CI)	11 (44; 24.4–65.1)	5 (41.7; 15.2–72.3)	6 (46.2; 19.2–74.9)	

Note: p-values obtained from Chi-square test. 95% CI computed with exact binomial distribution.

TABLE 5 Levels of selected biomarkers at baseline (T0), 3 months (T1) and 6 months (T2)

	Baseline (T0)		3 months (T1)		6 months (T2)		p-value
	Test group	Control group	Test group	Control group	Test group	Control group	
IL-1 β (pg/site) p-value vs. T0	20.78 [6.56, 48.86]	3.63 [2.03, 22.86]	18.23 [6.14, 60.89] 0.859	2.99 [1.46, 10.70] 0.929	15.77 [1.61, 42.45] 1.000	8.45 [1.67, 31.49] 0.480	1.000
IL-10 (pg/site) p-value vs. T0	10.32 [4.13, 15.91]	14.07 [11.87, 19.45]	6.69 [1.71, 15.30] 0.093	15.49 [0.00, 17.20] 0.328	11.68 [7.89, 15.60] 0.799	14.89 [12.71, 17.10] 0.594	.093
MMP-8 (ng/site) p-value vs. T0	6.79 [5.38, 9.71]	5.10 [2.79, 8.78]	2.05 [0.61, 11.80] 0.169	4.09 [2.79, 8.78] 0.646	2.93 [1.64, 5.22] 0.028	10.63 [2.55, 12.46] 0.239	.069

Note: Median [25 percentile, 75 percentile]. All comparisons were conducted with Mann-Whitney's and Wilcoxon's tests for between and within-groups comparisons respectively. Bonferroni's corrections were applied for multiple comparisons.

Abbreviations: IL, interleukin; MMP, matrix metallo protease.

With respect to mean peri-implant marginal bone level changes, no statistically significant differences were detected in the two groups, at the 6-month follow-up examination. This might be related to the short observation period (i.e., 6 months) to detect considerable bone level changes (De Waal et al., 2021; Merli et al., 2020). On the other hand, a recent 12-month study evaluating the adjunctive use of systemic metronidazole to the non-surgical treatment of peri-implantitis reported positive results in terms of radiographic bone gain (2.33 mm vs. 1.13 mm), suggesting a correlation between antibiotics intake and the higher bone fill (Blanco et al., 2022). Nevertheless, it must be emphasized that the radiographic assessment of the present study revealed that none of the treated sites experienced progressive peri-implant marginal bone loss.

Even-though the application of diode laser leads to a prompt decrease in microbial load, it has been previously demonstrated that re-colonization of the implant surfaces occurs very fast following treatment (Dostalova & Jelinkova, 2013). Our results corroborate this finding, indicating that at the 3- and 6-month follow-up examination no relevant differences in bacterial counts were noticed between the test and the control group. A few bacterial species were selected for microbiological analysis in the present study. As shown in studies analyzing the whole microbiome relative higher amounts of *P. gingivalis*, *T. forsythia* and *F. nucleatum* are found in peri-implantitis lesions when compared with peri-implant health (Al-Ahmad et al., 2018). In addition, the effects of non-surgical therapy of peri-implantitis on bacterial counts are reported in different ways. Adjunctive systemic metronidazole reduced the counts of *P. gingivalis* and *T. forsythia* up to 6 months, whereas there was no effect without antibiotics (Blanco et al., 2022). In a study by our group, *P. gingivalis*, *F. nucleatum* and *T. forsythia* were found in decreased proportions 6 and 12 months after adjunctive application of local minocycline or photodynamic therapy (Bassetti et al., 2014). In that study, the levels of IL-1 β and MMP-8 decreased only in the local antibiotics group (Bassetti et al., 2014). In the present study, no major positive effects on microbiological and host-derived parameters were observed, irrespective of adjunctive diode laser application.

Unlike the majority of the published studies for the non-surgical treatment of peri-implantitis (Blanco et al., 2022; Nart et al., 2020), where several implant types and implant surfaces were pooled and treated, this study evaluated the outcomes of submucosal mechanical instrumentation with or without diode laser application on implants with the same surface characteristics, consequently eliminating this important confounding factor. Indeed, recent data suggested a plausible link between implant surface characteristics and the chances of successfully treating peri-implantitis lesions (M. Rocuzzo et al., 2017, 2020, 2021). Nevertheless, it has to be pointed out that the generalizability of the results of the present study to implants with different micro- and macro-designs characteristics might be questionable.

The present study has some limitations including the relatively small sample size and the short-term follow-up (i.e., 6 months). In addition, the evaluation of a larger number of bacterial species and host-derived biomarkers may have provided additional relevant

TABLE 6 Counts (Log_{10}) of selected bacteria at baseline (T0), 3 months (T1) and 6 months (T2)

	Baseline (T0)			3 months (T1)			6 months (T2)			p-value
	Test group	Control group	p-value	Test group	Control group	p-value	Test group	Control group	p-value	
A.a. p-value vs. T0	0.00 [0.00, 2.41]	0.00 [0.00, 0.00]	.497	0.00 [0.00, 2.21] 1.000	0.00 [0.00, 1.09] 0.180	.808	0.00 [0.00, 0.00] 0.180	0.00 [0.00, 0.00] 0.317	.503	
P.g. p-value vs. T0	6.99 [5.74, 7.42]	6.04 [5.00, 6.75]	.181	5.72 [1.31, 7.20] 0.013	5.35 [0.00, 6.23] 0.028	.432	5.18 [0.00, 7.02] 0.051	5.57 [0.00, 6.25] 0.116	.860	
T.f. p-value vs. T0	6.28 [5.92, 7.24]	6.12 [5.05, 6.72]	.345	5.70 [5.41, 6.80] 0.013	4.44 [3.14, 5.34] 0.123	.057	5.53 [5.01, 6.42] 0.093	5.18 [4.38, 6.71] 0.575	.657	
T.d. p-value vs. T0	0.00 [0.00, 4.94]	3.20 [0.00, 5.06]	.497	0.00 [0.00, 4.30] 0.463	1.97 [0.00, 3.73] 0.046	.702	1.83 [0.00, 5.61] 0.735	0.00 [0.00, 4.95] 0.173	.710	
F.n. p-value vs. T0	7.69 [6.82, 7.94]	7.14 [6.37, 7.56]	.079	6.90 [5.39, 7.08] 0.002	6.39 [5.31, 6.83] 0.013	.381	7.09 [5.50, 7.26] 0.182	6.32 [5.55, 6.68] 0.028*	.114	
C.r. p-value vs. T0	6.10 [5.62, 6.75]	2.94 [0.00, 6.80]	.356	4.64 [0.00, 6.37] 0.017	0.00 [0.00, 5.97] 0.068	.796	5.32 [0.00, 6.03] 0.069	3.95 [0.00, 5.86] 0.686	.815	

Note: Median [25 percentile, 75 percentile]. Mann–Whitney’s and Wilcoxon’s tests were used for between- and within-groups comparisons respectively. Bonferroni’s correction applied for multiple comparisons. Bold values indicates statistically significant differences.

Abbreviations: A.a., *Aggregatibacter actinomycetemcomitans*; C.r. *Campylobacter rectus*; F.n., *Fusobacterium nucleatum*; P.g. *Porphyromonas gingivalis*; T.d., *Treponema denticola*; T.f., *Tannerella forsythia*.

information. Furthermore, it has to be stated that the main focus of this study was set on PPD changes and that the assessment of peri-implant soft tissue margin changes (i.e., mucosal recession) was lacking, even though the presence of at least 2 mm of keratinized and attached mucosa at all treated implants sites at the latest follow-up might provide an indirect information on the quality of the peri-implant soft tissue conditions.

In conclusion, within their limits the present results have shown that the repeated adjunctive application of diode laser in conjunction with non-surgical mechanical treatment of peri-implantitis, failed to provide significant benefits compared with mechanical instrumentation alone.

AUTHOR CONTRIBUTIONS

Andrea Rocuzzo and Giovanni E. Salvi conceived the idea and led the writing; Andrea Rocuzzo performed the treatment; Sabrina Klossner, Alexandra Stähli, Jean-Claude Imber and Sigrun Eick collected, analyzed and interpreted the data and Sigrun Eick and Anton Sculean critically revised the manuscript.

ACKNOWLEDGMENTS

The authors thank Mr. Juan Luis Gómez Martínez (stHalley Statistics) for his valuable help in statistical analysis. Open access funding provided by Universitat Bern. Open access funding provided by Universitat Bern.

CONFLICT OF INTEREST

The authors declare no potential conflict of interests with respect to this study. A.R. was the recipient of a 3-year scholarship from the Clinical Research Foundation (CFR) for the Promotion of Oral Health, Brienz, Switzerland. A.R. is the recipient of a 1-year scholarship from the International Team of Implantology (ITI). J.-C.I. was the recipient of a 1-year scholarship from the Osteology Foundation.

DATA AVAILABILITY STATEMENT

The data that support the findings of this study are available on request from the corresponding author. The data are not publicly available due to privacy or ethical restrictions.

ORCID

Andrea Rocuzzo  <https://orcid.org/0000-0002-8079-0860>

Alexandra Stähli  <https://orcid.org/0000-0002-5631-3300>

Giovanni E. Salvi  <https://orcid.org/0000-0001-5523-3192>

REFERENCES

- Al-Ahmad, A., Muzafferiy, F., Anderson, A. C., Wölber, J. P., Ratka-Krüger, P., Fretwurst, T., Nelson, K., Vach, K., & Hellwig, E. (2018). Shift of microbial composition of peri-implantitis-associated oral biofilm as revealed by 16S rRNA gene cloning. *Journal of Medical Microbiology*, 67(3), 332–340. <https://doi.org/10.1099/jmm.0.000682>
- Alpaslan Yayli, N. Z., Talmac, A. C., Keskin Tunc, S., Akbal, D., Altindal, D., & Ertugrul, A. S. (2022). Erbium, chromium-doped: Yttrium, scandium, gallium, garnet and diode lasers in the treatment of peri-implantitis: Clinical and biochemical outcomes in a randomized-controlled clinical trial. *Lasers in Medical Science*, 37(1), 665–674. <https://doi.org/10.1007/s10103-021-03436-5>
- Aoki, A., Mizutani, K., Schwarz, F., Sculean, A., Yukna, R. A., Takasaki, A. A., Romanos, G. E., Taniguchi, Y., Sasaki, K. M., Zeredo, J. L., Koshy, G., Coluzzi, D. J., White, J. M., Abiko, Y., Ishikawa, I., & Izumi, Y. (2015). Periodontal and peri-implant wound healing following laser therapy. *Periodontology 2000*, 68(1), 217–269. <https://doi.org/10.1111/prd.12080>
- Arisan, V., Karabuda, Z. C., Arıcı, S. V., Topçuoğlu, N., & Külekçi, G. (2015). A randomized clinical trial of an adjunct diode laser application for the nonsurgical treatment of peri-implantitis. *Photomedicine and Laser Surgery*, 33(11), 547–554. <https://doi.org/10.1089/pho.2015.3956>
- Bach, G., Neckel, C., Mall, C., & Krekeler, G. (2000). Conventional versus laser-assisted therapy of periimplantitis: A five-year comparative study. *Implant Dentistry*, 9(3), 247–251. <https://doi.org/10.1097/00008505-200009030-00010>
- Bassetti, M., Schär, D., Wicki, B., Eick, S., Ramseier, C. A., Arweiler, N. B., Sculean, A., & Salvi, G. E. (2014). Anti-infective therapy of peri-implantitis with adjunctive local drug delivery or photodynamic therapy: 12-month outcomes of a randomized controlled clinical trial. *Clinical Oral Implants Research*, 25(3), 279–287. <https://doi.org/10.1111/clr.12155>
- Bianchini, M. A., Galarraga-Vinueza, M. E., Apaza-Bedoya, K., De Souza, J. M., Magini, R., & Schwarz, F. (2019). Two to six-year disease resolution and marginal bone stability rates of a modified resective-implantoplasty therapy in 32 peri-implantitis cases. *Clinical Implant Dentistry and Related Research*, 21(4), 758–765. <https://doi.org/10.1111/cid.12773>
- Blanco, C., Pico, A., Dopico, J., Gándara, P., Blanco, J., & Liñares, A. (2022). Adjunctive benefits of systemic metronidazole on non-surgical treatment of peri-implantitis. A randomized placebo-controlled clinical trial. *Journal of Clinical Periodontology*, 49(1), 15–27. <https://doi.org/10.1111/jcpe.13564>
- Carcuac, O., Derks, J., Abrahamsson, I., Wennström, J. L., & Berglundh, T. (2020). Risk for recurrence of disease following surgical therapy of peri-implantitis—a prospective longitudinal study. *Clinical Oral Implants Research*, 31(11), 1072–1077. <https://doi.org/10.1111/clr.13653>
- Carcuac, O., Derks, J., Charalampakis, G., Abrahamsson, I., Wennström, J., & Berglundh, T. (2016). Adjunctive systemic and local antimicrobial therapy in the surgical treatment of peri-implantitis: A randomized controlled clinical trial. *Journal of Dental Research*, 95(1), 50–57. <https://doi.org/10.1177/0022034515601961>
- de Tapia, B., Valles, C., Ribeiro-Amaral, T., Mor, C., Herrera, D., Sanz, M., & Nart, J. (2019). The adjunctive effect of a titanium brush in implant surface decontamination at peri-implantitis surgical regenerative interventions: A randomized controlled clinical trial. *Journal of Clinical Periodontology*, 46(5), 586–596. <https://doi.org/10.1111/jcpe.13095>
- De Waal, Y. C. M., Vangsted, T. E., & Van Winkelhoff, A. J. (2021). Systemic antibiotic therapy as an adjunct to non-surgical peri-implantitis treatment: A single-blind RCT. *Journal of Clinical Periodontology*, 48(7), 996–1006. <https://doi.org/10.1111/jcpe.13464>
- Derks, J., & Tomasi, C. (2015). Peri-implant health and disease. A systematic review of current epidemiology. *Journal of Clinical Periodontology*, 42(Suppl. 16), S158–S171. <https://doi.org/10.1111/jcpe.12334>
- Dostalova, T., & Jelinkova, H. (2013). Lasers in dentistry: Overview and perspectives. *Photomedicine and Laser Surgery*, 31(4), 147–149. <https://doi.org/10.1089/pho.2013.3493>
- Hashim, D., Cionca, N., Combescure, C., & Mombelli, A. (2018). The diagnosis of peri-implantitis: A systematic review on the predictive value of bleeding on probing. *Clinical Oral Implants Research*, 29(Suppl. 16), 276–293. <https://doi.org/10.1111/clr.13127>

- Heitz-Mayfield, L. J., & Lang, N. P. (2010). Comparative biology of chronic and aggressive periodontitis vs. peri-implantitis. *Periodontol* 2000, 53, 167–181. <https://doi.org/10.1111/j.1600-0757.2010.00348.x>
- Heitz-Mayfield, L. J., & Mombelli, A. (2014). The therapy of peri-implantitis: A systematic review. *The International Journal of Oral & Maxillofacial Implants*, 29, 325–345. <https://doi.org/10.11607/jomi.2014suppl.g5.3>
- Heitz-Mayfield, L. J. A., Salvi, G. E., Mombelli, A., Loup, P. J., Heitz, F., Kruger, E., & Lang, N. P. (2018). Supportive peri-implant therapy following anti-infective surgical peri-implantitis treatment: 5-year survival and success. *Clinical Oral Implants Research*, 29(1), 1–6. <https://doi.org/10.1111/clr.12910>
- Javed, F., Hussain, H. A., & Romanos, G. E. (2013). Re-stability of dental implants following treatment of peri-implantitis. *Interventional Medicine and Applied Science*, 5(3), 116–121. <https://doi.org/10.1556/imas.5.2013.3.4>
- Jentsch, H. F. R., Heusinger, T., Weickert, A., & Eick, S. (2020). Professional tooth cleaning prior to non-surgical periodontal therapy: A randomized clinical trial. *Journal of Periodontology*, 91(2), 174–182. <https://doi.org/10.1002/jper.19-0023>
- Karring, E. S., Stavropoulos, A., Ellegaard, B., & Karring, T. (2005). Treatment of peri-implantitis by the vector system. *Clinical Oral Implants Research*, 16(3), 288–293. <https://doi.org/10.1111/j.1600-0501.2005.01141.x>
- Koo, K. T., Khoury, F., Keeve, P. L., Schwarz, F., Ramanauskaitė, A., Sculean, A., & Romanos, G. (2019). Implant surface decontamination by surgical treatment of periimplantitis: A literature review. *Implant Dentistry*, 28(2), 173–176. <https://doi.org/10.1097/id.0000000000000840>
- Lin, G. H., Suárez López Del Amo, F., & Wang, H. L. (2018). Laser therapy for treatment of peri-implant mucositis and peri-implantitis: An American Academy of Periodontology best evidence review. *Journal of Periodontology*, 89(7), 766–782. <https://doi.org/10.1902/jop.2017.160483>
- Merli, M., Bernardelli, F., Giulianelli, E., Carinci, F., Mariotti, G., Merli, M., Pini-Prato, G., & Nieri, M. (2020). Short-term comparison of two non-surgical treatment modalities of peri-implantitis: Clinical and microbiological outcomes in a two-factorial randomized controlled trial. *Journal of Clinical Periodontology*, 47(10), 1268–1280. <https://doi.org/10.1111/jcpe.13345>
- Mettraux, G. R., Sculean, A., Burgin, W. B., & Salvi, G. E. (2016). Two-year clinical outcomes following non-surgical mechanical therapy of peri-implantitis with adjunctive diode laser application. *Clinical Oral Implants Research*, 27(7), 845–849. <https://doi.org/10.1111/clr.12689>
- Monje, A., Amerio, E., Farina, R., Nart, J., Ramanauskaitė, A., Renvert, S., Rocuzzo, A., Salvi, G. E., Schwarz, F., Trombelli, L., & Wang, H. L. (2021). Significance of probing for monitoring peri-implant diseases. *International Journal of Oral Implantology*, 14(4), 385–399.
- Monje, A., Pons, R., Rocuzzo, A., Salvi, G. E., & Nart, J. (2020). Reconstructive therapy for the management of peri-implantitis via submerged guided bone regeneration: A prospective case series. *Clinical Implant Dentistry and Related Research*, 22(3), 342–350. <https://doi.org/10.1111/cid.12913>
- Nart, J., Pons, R., Valles, C., Esmatges, A., Sanz-Martín, I., & Monje, A. (2020). Non-surgical therapeutic outcomes of peri-implantitis: 12-month results. *Clinical Oral Investigations*, 24(2), 675–682. <https://doi.org/10.1007/s00784-019-02943-8>
- O'Leary, T. J., Drake, R. B., & Naylor, J. E. (1972). The plaque control record. *Journal of Periodontology*, 43(1), 38. <https://doi.org/10.1902/jop.1972.43.1.38>
- Ramanauskaitė, A., Becker, K., Juodzbalys, G., & Schwarz, F. (2018). Clinical outcomes following surgical treatment of peri-implantitis at grafted and non-grafted implant sites: A retrospective analysis. *International Journal of Implant Dentistry*, 4(1), 27. <https://doi.org/10.1186/s40729-018-0135-5>
- Renvert, S., Roos-Jansaker, A. M., & Claffey, N. (2008). Non-surgical treatment of peri-implant mucositis and peri-implantitis: A literature review. *Journal of Clinical Periodontology*, 35(Suppl. 8), 305–315. <https://doi.org/10.1111/j.1600-051X.2008.01276.x>
- Renvert, S., Samuelsson, E., Lindahl, C., & Persson, G. R. (2009). Mechanical non-surgical treatment of peri-implantitis: A double-blind randomized longitudinal clinical study. I: Clinical results. *Journal of Clinical Periodontology*, 36(7), 604–609. <https://doi.org/10.1111/j.1600-051X.2009.01421.x>
- Rocuzzo, A., Stähli, A., Monje, A., Sculean, A., & Salvi, G. E. (2021). Peri-Implantitis: A clinical update on prevalence and surgical treatment outcomes. *Journal of Clinical Medicine*, 10(5), 1107. <https://doi.org/10.3390/jcm10051107>
- Rocuzzo, M., Fierravanti, L., Pittoni, D., Dalmaso, P., & Rocuzzo, A. (2020). Implant survival after surgical treatment of peri-implantitis lesions by means of deproteinized bovine bone mineral with 10% collagen: 10-year results from a prospective study. *Clinical Oral Implants Research*, 31(8), 768–776. <https://doi.org/10.1111/clr.13628>
- Rocuzzo, M., Mirra, D., Pittoni, D., Ramieri, G., & Rocuzzo, A. (2021). Reconstructive treatment of peri-implantitis infrabony defects of various configurations: 5-year survival and success. *Clinical Oral Implants Research*, 32(10), 1209–1217. <https://doi.org/10.1111/clr.13818>
- Rocuzzo, M., Pittoni, D., Rocuzzo, A., Charrier, L., & Dalmaso, P. (2017). Surgical treatment of peri-implantitis intrabony lesions by means of deproteinized bovine bone mineral with 10% collagen: 7-year-results. *Clinical Oral Implants Research*, 28(12), 1577–1583. <https://doi.org/10.1111/clr.13028>
- Rokn, A., Asroosta, H., Akbari, S., Najafi, H., Zayeri, F., & Hashemi, K. (2017). Prevalence of peri-implantitis in patients not participating in well-designed supportive periodontal treatments: A cross-sectional study. *Clinical Oral Implants Research*, 28(3), 314–319. <https://doi.org/10.1111/clr.12800>
- Romandini, M., Lima, C., Pedrinaci, I., Araoz, A., Soldini, M. C., & Sanz, M. (2021). Prevalence and risk/protective indicators of peri-implant diseases: A university-representative cross-sectional study. *Clinical Oral Implants Research*, 32(1), 112–122. <https://doi.org/10.1111/clr.13684>
- Romanos, G., Crespi, R., Barone, A., & Covani, U. (2006). Osteoblast attachment on titanium disks after laser irradiation. *The International Journal of Oral & Maxillofacial Implants*, 21(2), 232–236.
- Romanos, G. E., & Nentwig, G. H. (2008). Regenerative therapy of deep peri-implant infrabony defects after CO₂ laser implant surface decontamination. *The International Journal of Periodontics & Restorative Dentistry*, 28(3), 245–255.
- Sanz, M., & Chapple, I. L. (2012). Clinical research on peri-implant diseases: Consensus report of working group 4. *Journal of Clinical Periodontology*, 39(Suppl. 12), 202–206. <https://doi.org/10.1111/j.1600-051X.2011.01837.x>
- Schmid, E., Morandini, M., Rocuzzo, A., Ramseier, C. A., Sculean, A., & Salvi, G. E. (2020). Clinical and radiographic outcomes of implant-supported fixed dental prostheses with cantilever extension. A retrospective cohort study with a follow-up of at least 10years. *Clinical Oral Implants Research*, 31(12), 1243–1252. <https://doi.org/10.1111/clr.13672>
- Schmid, E., Rocuzzo, A., Morandini, M., Ramseier, C. A., Sculean, A., & Salvi, G. E. (2021). Clinical and radiographic evaluation of implant-supported single-unit crowns with cantilever extension in posterior areas: A retrospective study with a follow-up of at least 10years. *Clinical Implant Dentistry and Related Research*, 23(2), 189–196. <https://doi.org/10.1111/cid.12973>
- Schwarz, F., Becker, K., Sahn, N., Horstkemper, T., Rousi, K., & Becker, J. (2017). The prevalence of peri-implant diseases for two-piece

- implants with an internal tube-in-tube connection: A cross-sectional analysis of 512 implants. *Clinical Oral Implants Research*, 28(1), 24–28. <https://doi.org/10.1111/clr.12609>
- Schwarz, F., Bieling, K., Bonsmann, M., Latz, T., & Becker, J. (2006). Nonsurgical treatment of moderate and advanced periimplantitis lesions: A controlled clinical study. *Clinical Oral Investigations*, 10(4), 279–288. <https://doi.org/10.1007/s00784-006-0070-3>
- Schwarz, F., Derks, J., Monje, A., & Wang, H. L. (2018). Peri-implantitis. *Journal of Clinical Periodontology*, 45(Suppl. 20), S246–S266. <https://doi.org/10.1111/jcpe.12954>
- Schwarz, F., Nuesry, E., Bieling, K., Hertel, M., & Becker, J. (2006). Influence of an erbium, chromium-doped yttrium, scandium, gallium, and garnet (Er,Cr:YSGG) laser on the reestablishment of the biocompatibility of contaminated titanium implant surfaces. *Journal of Periodontology*, 77(11), 1820–1827. <https://doi.org/10.1902/jop.2006.050456>
- Schwarz, F., Rothamel, D., Sculean, A., Georg, T., Scherbaum, W., & Becker, J. (2003). Effects of an Er:YAG laser and the vector ultrasonic system on the biocompatibility of titanium implants in cultures of human osteoblast-like cells. *Clinical Oral Implants Research*, 14(6), 784–792. <https://doi.org/10.1046/j.0905-7161.2003.00954.x>
- Schwarz, F., Sahm, N., Schwarz, K., & Becker, J. (2010). Impact of defect configuration on the clinical outcome following surgical regenerative therapy of peri-implantitis. *Journal of Clinical Periodontology*, 37(5), 449–455. <https://doi.org/10.1111/j.1600-051X.2010.01540.x>
- Sculean, A., Schwarz, F., & Becker, J. (2005). Anti-infective therapy with an Er:YAG laser: Influence on peri-implant healing. *Expert Review of Medical Devices*, 2(3), 267–276. <https://doi.org/10.1586/17434440.2.3.267>
- Tomasi, C., Regidor, E., Ortiz-Vigón, A., & Derks, J. (2019). Efficacy of reconstructive surgical therapy at peri-implantitis-related bone defects. A systematic review and meta-analysis. *Journal of Clinical Periodontology*, 46(Suppl. 21), 340–356. <https://doi.org/10.1111/jcpe.13070>
- Wong, R. L., Hiyari, S., Yaghsezi, A., Davar, M., Lin, Y. L., Galvan, M., Tetradis, S., Camargo, P. M., & Piri, F. Q. (2017). Comparing the healing potential of late-stage periodontitis and peri-implantitis. *The Journal of Oral Implantology*, 43(6), 437–445. <https://doi.org/10.1563/aaid-joi-D-17-00157>

SUPPORTING INFORMATION

Additional supporting information can be found online in the Supporting Information section at the end of this article.

How to cite this article: Rocuzzo, A., Klossner, S., Stähli, A., Imber, J-C, Eick, S., Sculean, A., & Salvi, G. E. (2022). Non-surgical mechanical therapy of peri-implantitis with or without repeated adjunctive diode laser application. A 6-month double-blinded randomized clinical trial. *Clinical Oral Implants Research*, 33, 900–912. <https://doi.org/10.1111/clr.13969>