# SHORT REPORT Open Access

# Type II acquired cutis laxa associated with recurrent urticarial vasculitis: brief report

Amelia Nabatanzi<sup>1</sup>, Siqi Da<sup>1</sup>, Musa Male<sup>2</sup>, Siyuan Chen<sup>1</sup> and Changzheng Huang<sup>1\*</sup>

# **Abstract**

**Background:** Cutis laxa is a connective tissue disease characterized by loose, wrinkled, and redundant skin. It is either inherited or acquired. In most cases, acquired cutis laxa is associated with neoplasms, drugs, and autoimmune diseases. We present a rare case of acquired cutis laxa following a recurrent urticaria-like eruption in the absence of an autoimmune disease, neoplasm, drugs and or syndrome.

**Case presentation:** We report a case of a 45-year-old Chinese lady with a 1-year history of widespread pruritic urticarial eruption and a 6-month history of progressive skin wrinkling. On examination, the patient appeared older than her actual age, with apparent wrinkling on the mid-torso with generalized smooth, erythematous macules and wheals. A family history of similar conditions was absent. Biopsy revealed hypersensitivity and atrophy. Following the Food and Drug Administration (FDA) guidelines, we administered antihistamines, which relieved the itching, but her hyperpigmentation and cutis laxa never improved.

**Conclusion:** Our case shows that the decrease of elastic fibers may be associated with the infiltration of inflammatory cells in the dermis. This supports the hypothesis that chemical mediators may play a major role in the destruction of elastic fibers, thus causing cutis laxa. In addition, we advise practitioners to take a complete clinical and family history to determine if the condition is inherited or acquired.

Keywords: Acquired cutis laxa, Urticarial vasculitis, Elastolysis activity, Dermal elastin

## **Background**

Acquired cutis laxa is a phenotype of cutis laxa affecting dermal elastin [1]. It has two forms; type I and type II. Type I can either be localized or generalized involving visceral organs, such as respiratory, cardiovascular, gastrointestinal, and genitourinary systems [2, 3]; elasticity of the skin in type I can be observed both in inflammatory and non-inflammatory areas. Type II is localized post-inflammatory elastolysis, where skin elasticity occurs over the inflammatory area without involving visceral organs [4, 5]. It is seen mostly in adults; onset is abrupt mainly with a cephalocaudal

predisposition [3]. We present a case of a 45-year-old Chinese lady with progressing skin wrinkling after the urticaria-like eruption. To our knowledge, this is the first case documenting acquired cutis laxa following urticarial vasculitis in the absence of an autoimmune disease, neoplasm, drugs, and syndrome.

# **Case presentation**

Our patient, a 45-year-old Chinese lady, was healthy up until February 2017, when she presented to a clinic in her hometown with generalized, pruritic, mildly painful, erythematous macules and wheals all over her body. They noted lesions persisted for 2–3 days and left hyperpigmented marks on disappearing. They diagnosed her with chronic urticaria, which was controlled with oral antihistamines. Around October 2017, her skin had become atrophic, loose, and sagging, specifically around

<sup>&</sup>lt;sup>1</sup> Department of Dermatology, Union Hospital, Tongji Medical College, Huazhong University of Science and Technology, Wuhan 430022, China Full list of author information is available at the end of the article



<sup>\*</sup>Correspondence: hcz0501@126.com

her mid-torso region. The local clinic continued her on antihistamines for the urticarial wheals, and they advised her that once urticarial wheals improved, the skin would go back to normal. With no change in symptoms, the patient was then referred to our hospital.

The patient came to us in March 2018, with a chief complaint of a 1-year history of widespread pruritic urticarial eruption and a 6-month history of progressive skin wrinkling, which gave her an aged appearance. She reported no family history of a similar condition. On examination, the 45-year-old lady appeared older than her actual age, with loose, saggy, and wrinkled skin on the anterior and posterior trunk. She had multiple 2–5 cm of smooth, erythematous wheals on the upper extremities, and extensive skin atrophy and hyperpigmentation on the trunk (Fig. 1). She had unilateral right supraclavicular (14.4\*5.6 mm), bilateral cervical (R=19.9\*5.4 mm, L=13.4\*5.9 mm), auxiliary (R=14.4\*4.6 mm, L=16.2\*6.7 mm) and inguinal (R=27.9\*4.1 mm, L=17.0\*4.1 mm) swelling of lymph nodes. No fever, joint and bone pain.

Incision biopsy for hematoxylin–eosin (HE) and Verhoeffvan Gieson stain was done from the right-side flank and showed neutrophilic infiltration of the interstitial dermis and extravasated erythrocytes. Biopsy also revealed decreased elasticity of dermal tissue with clustered fibers or fragmented with infiltrated inflammatory changes in collagen. There was a breakdown of erythrocytes, peripheral nerve infiltration, deposition of elastin, and separation of collagen bundles confirmed the diagnosis (Fig. 2).

Additional examination included; blood test: 40-75%), Neutrophils=38.5% (normal range is lymphocytes = 54.9% (normal range is 20-50%). White blood cell 4.06 G/L (normal range is 3.5-9.5 g/L), alpha antitrypsin (109 mg/mL), urine test, fecal test, ESR, liver, and kidney function tests, tb-ab, T-SPOT, ANA test, ANCA, and serum complement test (s) were normal. IgG 7.36 g/L (normal range 7.3–15.6 g/L), IgA I.35 (normal range 0.82–4.53 g/L), IgE 191.6 IU/mL (normal range 1–190 IU/mL), IgM 8.91 g/L (normal range 0.46–3.04 g/L), CRP 18.9 mg/L (normal range is < 8.00 mg/L) and KTG test (167.2).)

# **Discussion and conclusion**

Acquired cutis laxa may be associated with autoimmune diseases such as systemic lupus erythematosus, inflammatory processes including chronic urticaria, and urticarial vasculitis, as well as reduced alpha antitrypsin

[5, 6]. The proposed mechanism by which these factors are associated with acquired cutis laxa revolves around the loss of elastic fibers [1, 7]. An immune-mediated mechanism has also been postulated to cause cutis laxa [4, 8], in which case the activated neutrophils produce elastase, which breaks down collagen fibers and induces elastolysis [7, 9]. Our patients had elevated levels of CRP, IgE, and IgM. Elevated IgE is consistent with an allergic reaction, while elevated CRP and IgM are consistent with an acute infection that induced lymphadenopathy. Additionally, histopathology showed neutrophilic infiltration between collagen fibers and leukocytoclasia around blood vessels, which the characteristic features of acquired cutis laxa [1]. According to published literature, autoimmune diseases deposit immunoglobulins in the dermis, which causes the destruction of elastic tissue resulting in acquired cutis laxa [3, 10]; however, in this case, the acquired cutis laxa followed an inflammatory condition.

A few authors reported acquired cutis laxa after urticarial vasculitis; however, it was in the setting of an autoimmune disease such as systemic lupus erythematosus, IgA myeloma [3, 11]; but our patient presented with loose, saggy, and wrinkled skin on the anterior and posterior trunk without systemic symptoms. Although these are symptoms of cutis laxa, they can overlap with other diseases such as mid-dermal elastolysis, which presents with erythema reticulated plaques with patches of fine wrinkling [12]. Granulomatous slack skin may also present in the same way as acquired cutis laxa, but it is characterized by painless purple plaques and redundant sagging skin [13].

The relationship between acquired cutis laxa and urticaria-like eruption is still not clear. Moreover, Fornieri C et al. stated that the increase in protein elastin turn-over and reduction of serum alpha antitrypsin by fibroblasts increases elastolytic activity [1]. However, our case differs from Fornieri et al. findings since the acquired cutis laxa occurred after urticaria-like skin lesions without an underlying systemic condition. Therefore, we propose that future research should focus on chemical mediators involved in the breakdown of elastic fibers, which causes elastolysis. Finally, it's crucial to get a complete history to determine if the condition is systemic or acquired.

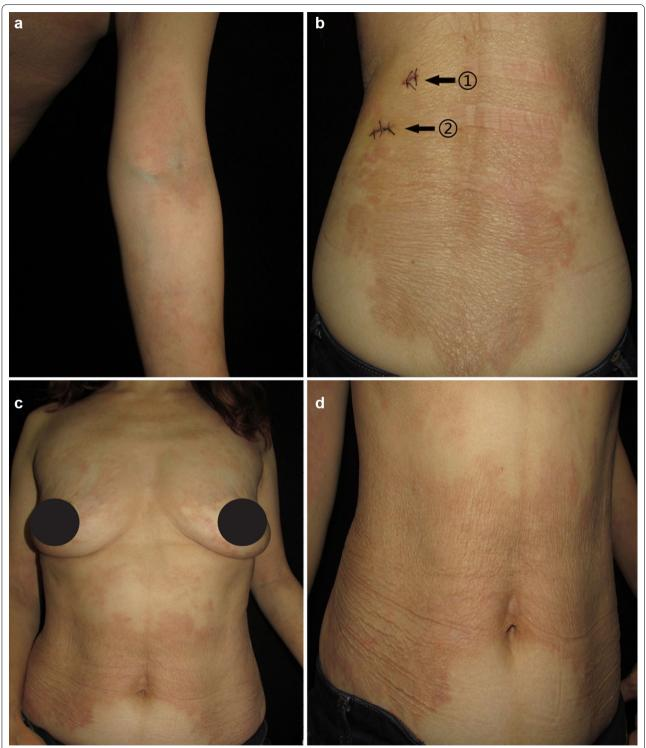

**Fig. 1** Showing clinical picture. **a** Erythematous wheals on the elbow, extending towards the upper arm. **b–d** Skin atrophy, wrinkles, and hyperpigmentation on the lateral and anterior side of the torso, respectively. ① and ②, sites for biopsy

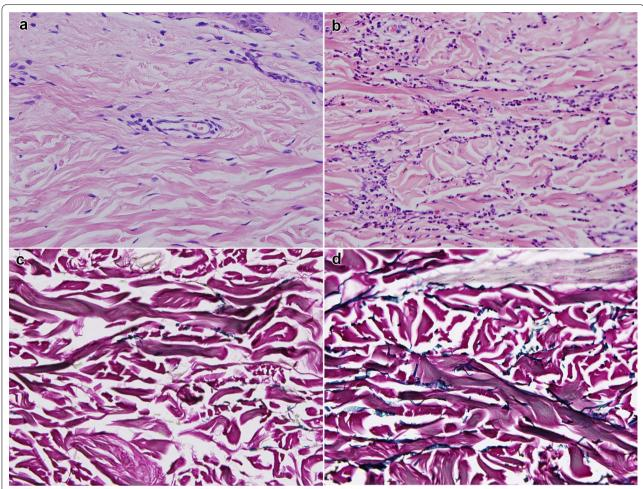

**Fig. 2** Showing histology findings. **a** (From biopsy site ①) and **b** (from biopsy site ②), multiple neutrophils, with few eosinophils and no edema with deposition of elastin and collagen bundle fragmentation in deep dermis (HE × 200). **c** (From biopsy site ①) and **d** (from biopsy site ②) dispersed elastin showing an amorphous substance and fragmentation of elastic fibers positive with Verhoeff-van Gieson stain (× 400)

## **Abbreviations**

ESR: erythrocyte sedimentation rate; T-SPOT: tuberculosis-spot; ANA: antinuclear antibody; ANCA: antineutrophil cytoplasmic antibodies; SLE: systemic lupus erythematosus; IgG: immunoglobulin G; IgM: immunoglobulin M; IgA: immunoglobulin A; CRP: C-reactive protein; KTG: kinetic turbidimetric (1,3) beta-p-glucan detection; HE: hematoxylin—eosin.

# Acknowledgements

National Natural Science Foundation of China for the financial support.

## Statement on any prior presentation

None.

# Reprint requests

Chang Zheng Huang.

# Limitations

None.

# Authors' contributions

CH made the diagnosis and provided additional information on differential diagnosis; SD interpreted all patient's data from history to when patient was admitted to our hospital, AN approved of care and wrote a manuscript,

MM had the role of overall editing. All authors read and approved the final manuscript.

#### Funding

This work was supported partially by grants from the National Natural Science Foundation of China (No. 81472886 to Changzheng Huang).

# Availability of data and materials

All data and materials can be obtained by email to the corresponding author.

## Ethics approval and consent to participate

An informed and written consent was obtained from the patient prior to publication.

# Consent for publication

This case report was approved and obtained by the institutional review board at Huazhong University of Science and Technology, Union Hospital.

# Competing interests

The authors declare that they have no competing interests.

#### **Author details**

 Department of Dermatology, Union Hospital, Tongji Medical College, Huazhong University of Science and Technology, Wuhan 430022, China.
Department of Urology, Tongji Hospital, Tongji Medical College, Huazhong University of Science and Technology, Wuhan, China.

Received: 21 July 2019 Accepted: 25 December 2019 Published online: 03 January 2020

#### References

- Fornieri C, Quaglino D, Lungarella G, Cavarra E, Tiozzo R, Giro MG, et al. Elastin production and degradation in cutis laxa acquisita. J Invest Dermatol. 1994;103(4):583–8.
- Siqueira MF, Ministerio PA, Valadares ER, Purisch S, Bambirra EA, Pardini VC. Cutis laxa associated to cardiac failure. J Pediatr (Rio J). 1999;75(1):63–8.
- Golisch KB, Gottesman SP, Ferrer P, Culpepper KS. Cutis laxa acquisita after urticarial vasculitis in SLE patients. Am J Dermatopathol. 2018;40(6):433–7.
- Chun SI, Yoon J. Acquired cutis laxa associated with chronic urticaria. J Am Acad Dermatol. 1995;33(5 Pt 2):896–9.
- Lewis KG, Bercovitch L, Dill SW, Robinson-Bostom L. Acquired disorders of elastic tissue: part II. Decreased elastic tissue. J Am Acad Dermatol. 2004;51(2):165–85.
- Sun T, Evans HE, Degnan T. Acquired alpha-1-antitrypsin deficiency and dysgammaglobulinemia. Ann Clin Lab Sci. 1980;10(2):149–54.

- Reed WB, Horowitz RE, Beighton P. Acquired cutis laxa. Primary generalized elastolysis. Arch Dermatol. 1971;103(6):661–9.
- 8. Lewis PG, Hood AF, Barnett NK, Holbrook KA. Postinflammatory elastolysis and cutis laxa. A case report. J Am Acad Dermatol. 1990;22(1):40–8.
- 9. Schwartz E, Cruickshank FA, Lebwohl MG. Elastase-like protease and elastolytic activities expressed in cultured dermal fibroblasts derived from lesional skin of patients with *Pseudoxanthoma elasticum*, actinic elastosis, and cutis laxa. Clin Chim Acta. 1988;176(2):219–24.
- Demitsu T, Kakurai M, Azuma R, Hiratsuka Y, Umemoto N, Yoneda K. Neutrophilic, urticaria-like erythema associated with immunoglobulin A monoclonal gammopathy of undetermined significance. J Dermatol. 2008;35(5):293–6.
- Turner RB, Haynes HA, Granter SR, Miller DM. Acquired cutis laxa following urticarial vasculitis associated with IgA myeloma. J Am Acad Dermatol. 2009;60(6):1052–7.
- Gambichler T. Mid-dermal elastolysis revisited. Arch Dermatol Res. 2010;302(2):85–93.
- Goldsztajn KO, Moritz Trope B, Ribeiro Lenzi ME, Cuzzi T, Ramos ESM. Granulomatous slack skin. Histopathology diagnosis preceding clinical manifestations by 12 years. J Dermatol Case Rep. 2012;6(4):108–12.

#### **Publisher's Note**

Springer Nature remains neutral with regard to jurisdictional claims in published maps and institutional affiliations.

# Ready to submit your research? Choose BMC and benefit from:

- fast, convenient online submission
- thorough peer review by experienced researchers in your field
- rapid publication on acceptance
- support for research data, including large and complex data types
- gold Open Access which fosters wider collaboration and increased citations
- maximum visibility for your research: over 100M website views per year

#### At BMC, research is always in progress.

**Learn more** biomedcentral.com/submissions

