

Polymorphous low-grade adenocarcinoma with cavernous sinus involvement presenting as third nerve palsy

Alison X. Chan^a, Aimee Chang^a, Jiun L. Do^a, Sonya J. Koo^b, Grace Lin^c, Derek S. Welsbie^{a,*}

^a Viterbi Family Department of Ophthalmology and Shiley Eye Institute, University of California San Diego, La Jolla, CA, USA

^b Department of Radiology, University of California San Diego, La Jolla, CA, USA

^c Department of Pathology, University of California San Diego, La Jolla, CA, USA

ARTICLE INFO

Keywords:

Polymorphous low-grade adenocarcinoma
Glaucoma
Third nerve palsy
Neuro-ophthalmology

ABSTRACT

Purpose: Polymorphous low-grade adenocarcinoma is a tumor of the salivary glands that typically localizes within the oral cavity. We present a case of isolated third cranial nerve palsy as the initial presentation of polymorphous low-grade adenocarcinoma involving the left cavernous sinus in a patient status post glaucoma surgery.

Observations: A 68-year-old woman status post glaucoma drainage device implantation in her left eye presented with an isolated left third nerve palsy ten weeks postoperatively. Differential diagnoses included microvascular ischemic neuropathy, postoperative ptosis, and compressive mass. MRI revealed a left cavernous sinus mass, and subsequent excisional biopsy revealed a diagnosis of polymorphous low-grade adenocarcinoma.

Conclusions: There are few cases reporting polymorphous low-grade adenocarcinoma originating from and extending beyond the nasopharynx. This report emphasizes an unexpected neuro-ophthalmic manifestation of this salivary gland tumor.

1. Introduction

Isolated third cranial nerve palsy is a neuro-ophthalmologic presentation that can be secondary to a number of etiologies, including compressive masses. Polymorphous low-grade adenocarcinoma (PLGA) is a tumor of the minor salivary glands that classically presents as an intraoral painless mass of the hard palate, tongue, upper lip, or tonsils.¹ Extraoral presentations of PLGA are rare. We report a case of PLGA presenting as a left cavernous sinus mass causing third nerve palsy in a patient status post glaucoma surgery.

2. Case report

A 68-year-old female status post glaucoma drainage device (GDD) implantation in her left eye (OS) presented for a follow-up at the glaucoma clinic at the ten-week post-operative mark. The patient's prior post-operative course had been unremarkable. She reported a new five-day history of worsening left upper lid ptosis and retro-orbital headache. She denied changes in visual acuity, weakness, fever, dysphagia, sense of smell, or voice.

Her past medical history was remarkable for hypertension,

hyperlipidemia, and a forty-year history of uncontrolled type 2 diabetes on insulin complicated by neuropathy and nephropathy.

The patient had a past ocular history of bilateral primary open angle glaucoma that was more severe in the left eye as well as proliferative diabetic retinopathy. Her past ocular surgical history included a superotemporal GDD implantation OS four years prior, an inferonasal Baerveldt GDD implantation ten weeks ago, bilateral panretinal photocoagulation for proliferative diabetic retinopathy, and cataract surgery OS.

The patient underwent an uncomplicated inferonasal GDD implantation OS ten weeks prior with good subsequent IOP control. Her 10-2 Humphrey Visual Field testing showed a defect consistent with her glaucoma (Fig. 1) with corresponding superior and inferior thinning of the retinal nerve fiber layer (RNFL) on optical coherence tomography (OCT) (Fig. 2). Visual acuity was essentially unchanged from her pre-operative baseline and varied between 20/60 to 20/80.

Upon examination, she was found to have severe left upper eyelid ptosis (margin reflex distance of -4 mm) with hypotropia and exotropia in primary gaze and impaired supraduction, infraduction, and adduction past the midline. No relative afferent pupillary defect was noted, though efferent function of both pupils was impaired from past surgery. Visual

* Corresponding author. 9415 Campus Point Dr #0946, La Jolla, CA, USA.

E-mail address: dwelsbie@health.ucsd.edu (D.S. Welsbie).

<https://doi.org/10.1016/j.ajoc.2022.101460>

Received 29 July 2021; Received in revised form 23 February 2022; Accepted 24 February 2022

Available online 11 March 2022

2451-9936/© 2022 Published by Elsevier Inc. This is an open access article under the CC BY-NC-ND license (<http://creativecommons.org/licenses/by-nc-nd/4.0/>).

Fig. 1. Humphrey Visual Field 10-2 SITA Standard of the left eye showing advanced glaucoma at a) first presentation to glaucoma clinic and b) most recent clinic encounter.

acuity was 20/70 and IOP was 7 mm Hg. Corneal sensation was intact. No exophthalmometry was performed at the time. Given an isolated palsy of cranial nerve III, inability to adequately evaluate pupillary involvement, and concern for an acute vascular process such as an aneurysm or stroke, the patient was sent to the emergency department for urgent imaging and further evaluation. Brain magnetic resonance imaging (MRI) and computed tomography (CT) of the head revealed a 3.4 × 2.3 × 3.6 cm left cavernous sinus mass which extended laterally into the sphenoid wing, medially across the midline, anteriorly into the left sphenoid sinus, superiorly past the clivus, and inferiorly into the left nasopharynx, eroding the skull base (Figs. 3 and 4). The remainder of her neurologic exam was unremarkable, and otolaryngology exam showed no suspicious masses or mucosal lesions of the oral cavity.

Ten days after presentation, she underwent an excisional biopsy and resection of the skull base by neurosurgery and otolaryngology. Histopathology revealed a low-grade adenocarcinoma with small bland nuclei and minimal pleomorphism. The tumor shows variable growth patterns including tubular (Fig. 5A), cribriform (Fig. 5B), and solid (Fig. 5C). No overt biphasic epithelial-myoepithelial pattern, squamous differentiation, or chondromyxoid matrix is identified. By immunohistochemical staining, the tumor was positive for CK7 with diffuse staining showing no suggestion of luminal-abluminal distinction (Fig. 5D). The tumor was p63 positive and p40 negative (Fig. 5E and F). A p63 positive and p40 negative immunophenotype has been reported to be very helpful in distinguishing polymorphous low grade adenocarcinomas from other salivary gland neoplasms with morphologic overlap such as

Fig. 1. (continued).

adenoid cystic carcinoma and pleomorphic adenoma.² Overall, given the morphology and immunophenotype, the findings were most compatible polymorphous low grade adenocarcinoma (PLGA).

Further surgical resection was not recommended due to tumor involvement of the third cranial nerve and apposition to a carotid aneurysm. Upfront external beam radiation therapy followed by stereotactic boost was recommended. The patient received 56 Gy in 28 fractions with volumetric modulated arc therapy (VMAT) based planning and daily image-guided radiation therapy (IGRT). MRI brain at this time revealed a stable size and distribution of the tumor. Subsequently, the primary tumor was boosted with an additional 12 Gy in 4 fractions, for a total cumulative dose of 68 Gy, using a stereotactic technique that spared normal brain, brainstem, and optic structures. Given the risk of cancer recurrence and morbidity of treatment, the patient will be followed by an oncologist for a minimum of 5 years.

3. Discussion

PLGA is a rare, malignant tumor of minor salivary glands that typically presents as an asymptomatic mass within the hard palate of the oral cavity.³ Most commonly it presents in the sixth or seventh decade of life with a 2:1 predilection for females.⁴ High rates of perineural invasion have been reported.⁵ The 10-year relative survival is 98.8%, and complete surgical resection is the preferred treatment of choice.⁶ To our knowledge, there are four previously reported cases of PLGA arising from the nasopharynx; of these only two cases extended beyond the nasopharynx (Table 1).⁷⁻¹⁰ In our patient, the tumor likely arose from salivary gland tissue in the nasopharynx and ascended along the vidian nerve before invading the cavernous sinus. These prior cases presented with a variety of clinical symptoms ranging from ringing or fullness of the ear, epistaxis, nasal obstruction or headache.⁹ Our case is the first to report a cranial nerve palsy as the initial presentation of PLGA arising in

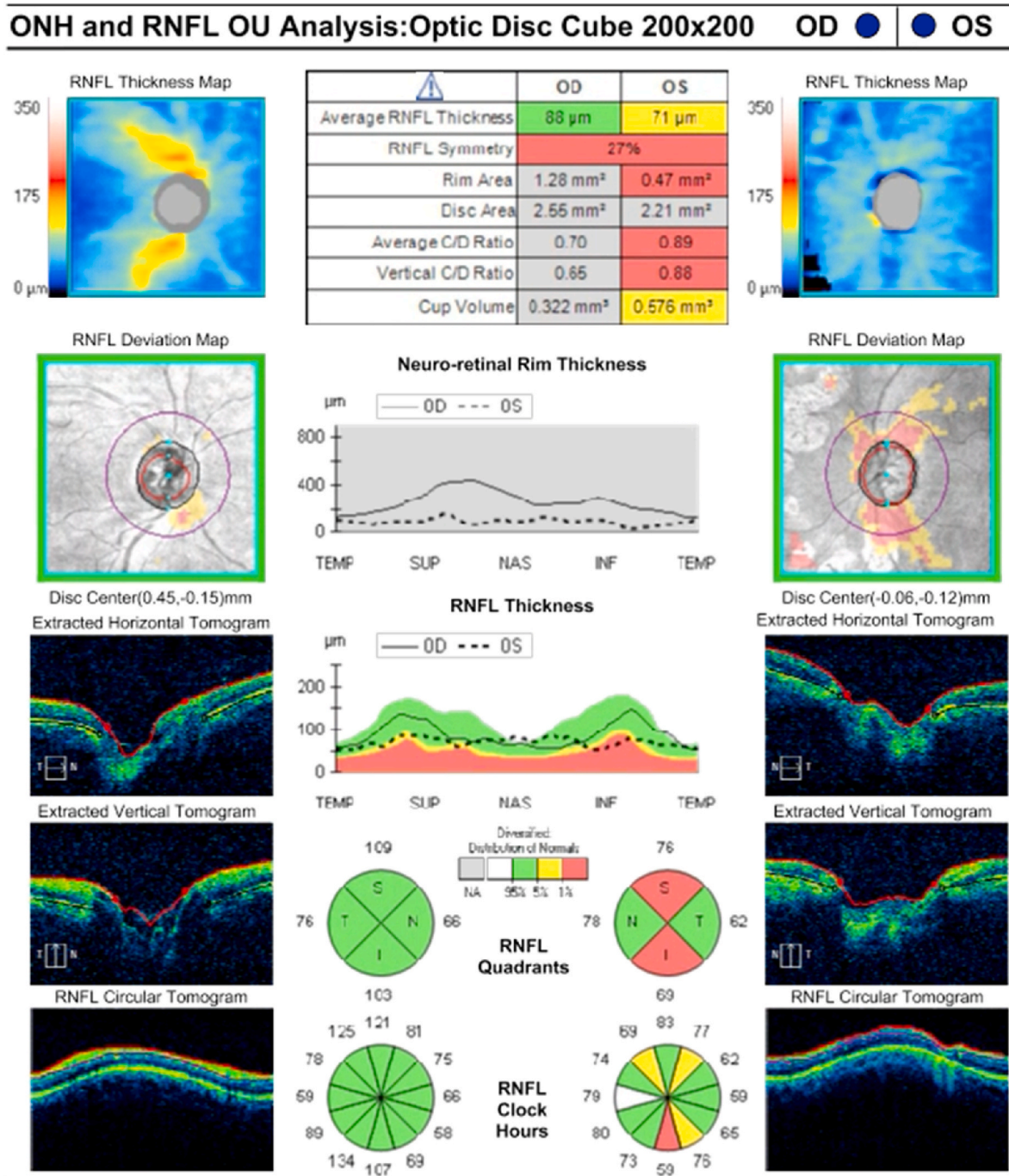

Fig. 2. OCT corresponding to earliest visual field testing (Fig. 1a) shows superior and inferior RNFL thinning of the left eye.

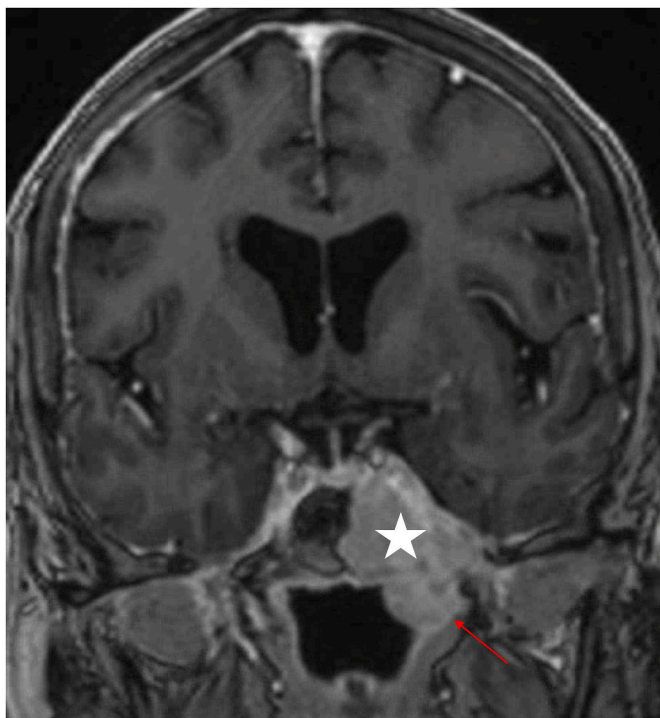

Fig. 3. Contrast-enhanced coronal T1 MRI showing a lobulated enhancing lesion in the left cavernous sinus that extends laterally into left sphenoid wing, medially across midline, anteriorly into the left sphenoid sinus and inferiorly into the left nasopharynx (red arrow), eroding the skull base. The mass encases and narrows the petrous segment of the left internal carotid artery and effaces the left foramen ovale and rotundum. (For interpretation of the references to colour in this figure legend, the reader is referred to the Web version of this article.)

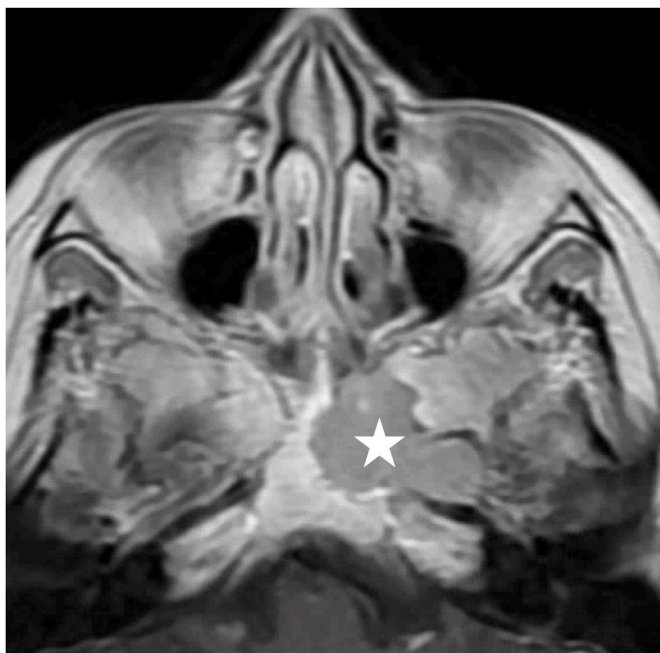

Fig. 4. Contrast-enhanced axial T1 MRI. The left cavernous sinus lobulated enhancing lesion extends laterally into left sphenoid wing and medially across midline.

the nasopharynx, emphasizing that ophthalmologists may be among the first physicians to encounter patients with symptomatic intracranial tumors.^{11,12}

Our case was seen in clinic for a ten-week post-operative follow up after GDD implantation. Ptosis is a known postoperative complication following routine intraocular surgery.¹³ In glaucoma surgeries, ptosis can occur due to compression by the lid speculum and increased manipulation of the conjunctiva or eyelid to expose the bulbar surface of the globe.^{13–15} A previous study by Roddy et al. reports that the rate of ptosis in GDD patients is significantly higher at three months post-operatively.¹⁴ Assessing extraocular movements during routine follow up is therefore important in distinguishing between postoperative ptosis and a cranial nerve palsy.

Cavernous sinus syndrome is a common sequelae of intracranial tumors and presents with multiple cranial neuropathies, proptosis, chemosis, ophthalmoplegia, or Horner syndrome.¹⁶

Our patient presented with only isolated involvement of the third cranial nerve and no other symptoms of cavernous sinus syndrome were noted, emphasizing the insidious growth of PLGA. Acquired third nerve palsies are classified as either pupil-sparing or pupil-involving. A common cause for pupil-sparing third nerve palsy is microvascular ischemia from diabetic neuropathy, while common causes for pupil-involving cranial nerve palsies are compressive lesions such as aneurysm of the posterior communicating artery or tumor.^{17,18} Of note, in a fair number of cases, compressive lesions do not result in pupillary abnormalities.¹⁹

Imaging guidelines are nuanced for patients older than 50 years old with cranial nerve palsy.²⁰ Current guidelines suggest that close observation is appropriate in patients who are older than 50 years of age, have known risk factors for third nerve palsy, and present with no pupillary abnormalities.^{21,22} However, pupillary abnormalities are not uncommon after eye surgeries and limit reliable assessment of pupillary involvement.²³ Further, pupillary constriction and dilation are less dynamic in patients with known diabetic neuropathy.²⁴ Neuroimaging should therefore be considered in this subset of patients, regardless of the presence of known risk factors for an ischemic cranial nerve palsy. The involvement of multiple cranial nerves would likewise necessitate neuroimaging.²²

4. Conclusion

There are few cases reporting PLGA originating from the nasopharynx. Here, we report a case of a 68-year-old woman in which a third cranial nerve palsy was the presenting sign of a malignancy originating from the nasopharynx and involving the cavernous sinus.

Patient consent

Consent to publish the case report was not obtained. This report does not contain any personal information that could lead to the identification of the patient.

Funding sources

Research to Prevent Blindness – Physician Scientist Award (DSW).
Glaucoma Research Foundation – Shaffer Grant (JLD).

Authorship

All authors attest that they meet the current ICMJE criteria for Authorship.

Declaration of competing interest

The authors have no conflicts of interest to disclose.

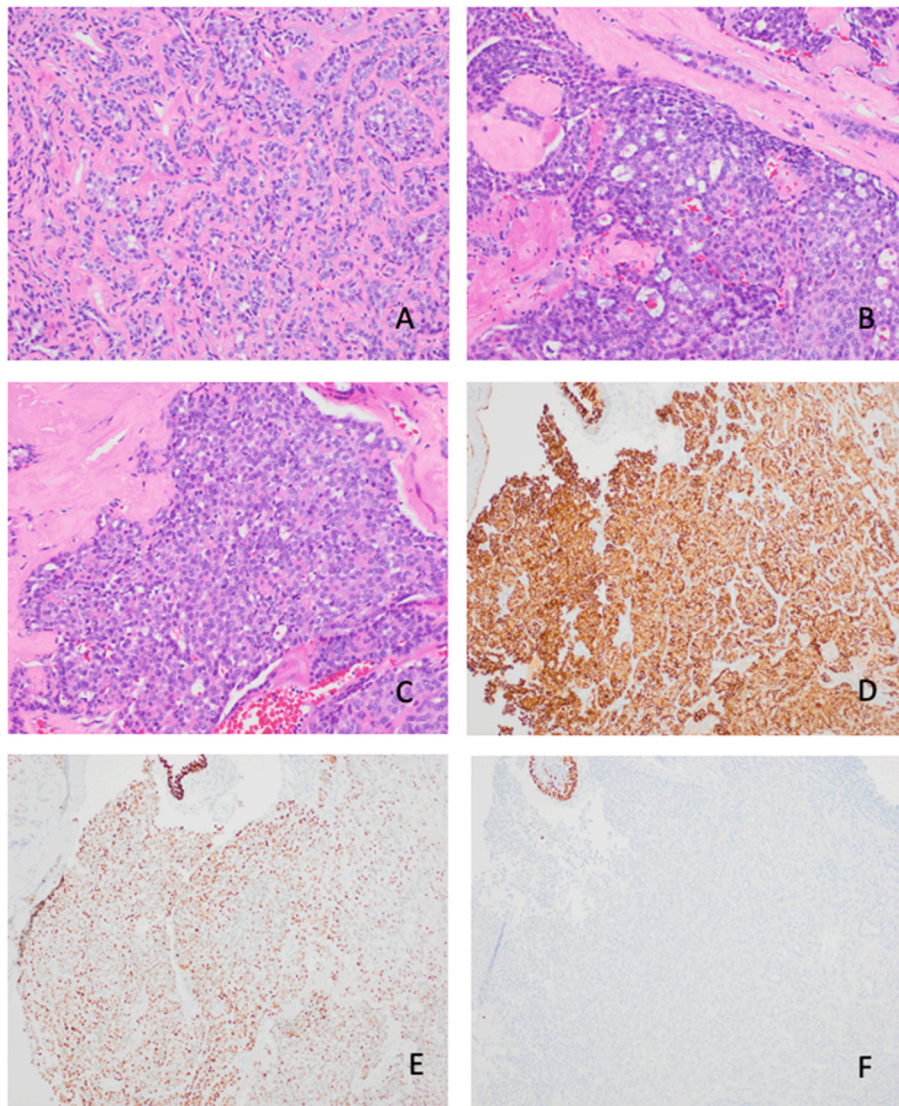

Fig. 5. A: Tubular pattern (H&E, 200x); B: Cribriform pattern (H&E, 200x); C: Solid pattern (H&E, 200x); D: Tumor is positive for CK7 immunostain (10x); E: Tumor is positive for p63 immunostain (10x); F: Tumor is negative for p40 immunostain (10x).

Table 1

Prior cases of extraoral presentation of polymorphous low-grade adenocarcinoma.

Prior cases	Location of tumor spread
Wenig et al., 1989	Nasopharynx
Lengyel et al., 2000	Nasopharynx with intracranial involvement through the paraclival skull base
Wei et al., 2008	Nasopharynx
Turri-Zanoni et al., 2016	Nasopharynx with intracranial spread to the infratemporal fossa and parapharyngeal space

Acknowledgements

None.

References

- Tomar R, Garg N, Agarwal S. Polymorphous low grade adenocarcinoma of lip clinically mimicking squamous cell carcinoma: an unusual presentation. *J Cytol.* 2015;32(1):59–61. <https://doi.org/10.4103/0970-9371.155241>.
- Rooper L, Sharma R, Bishop JA. Polymorphous low grade Adenocarcinoma has a consistent p63+/p40– immunophenotype that helps distinguish it from adenoid cystic carcinoma and cellular pleomorphic adenoma. *Head Neck Pathol.* 2015;9(1). <https://doi.org/10.1007/s12105-014-0554-4>.
- Chatura KR. Polymorphous low grade adenocarcinoma. *J Oral Maxillofac Pathol.* 2015;19(1):77–82. <https://doi.org/10.4103/0973-029X.157206>.
- Surya V, Tupkari JV, Joy T, Verma P. Histopathological spectrum of polymorphous low-grade adenocarcinoma. *J Oral Maxillofac Pathol.* 2015;19(2):266. <https://doi.org/10.4103/0973-029X.164555>.
- Perez-Ordóñez B, Linkov I, Huvos AG. Polymorphous low-grade adenocarcinoma of minor salivary glands: a study of 17 cases with emphasis on cell differentiation. *Histopathology.* 1998;32(6):521–529. <https://doi.org/10.1046/j.1365-2559.1998.t01-2-00410.x>.
- Patel TD, Vazquez A, Marchiano E, Park RC, Baredes S, Eloy JA. Polymorphous low-grade adenocarcinoma of the head and neck: a population-based study of 460 cases. *Laryngoscope.* 2015;125(7):1644–1649. <https://doi.org/10.1002/lary.25266>.
- Wenig BM, Harpaz N, DelBridg C. Polymorphous low-grade adenocarcinoma of seromucous glands of the nasopharynx. A report of a case and a discussion of the morphologic and immunohistochemical features. *Am J Clin Pathol.* 1989;92(1): 104–109. <https://doi.org/10.1093/ajcp/92.1.104>.
- Lengyel E, Somogyi A, Gódey M, Szerdahelyi A, Németh G. Polymorphous low-grade adenocarcinoma of the nasopharynx. Case report and review of the literature. *Strahlenther Onkol.* 2000;176(1):40–42. <https://doi.org/10.1007/pl00002304>.
- Wei Y-C, Huang C-C, Chien C-Y, Hwang J-C, Chen W-J. Polymorphous low-grade adenocarcinoma of the nasopharynx: a case report and brief review. *J Clin Pathol.* 2008;61(10):1124–1126. <https://doi.org/10.1136/jcp.2008.059642>. LP.
- Turri-Zanoni M, Battaglia P, Dallan I, Locatelli D, Castelnovo P. Multiportal combined transnasal transoral transpharyngeal endoscopic approach for selected skull base cancers. *Head Neck.* 2016;38(6):E2440–E2445. <https://doi.org/10.1002/hed.24405>.

11. Sefi-Yurdakul N. Visual findings as primary manifestations in patients with intracranial tumors. *Int J Ophthalmol*. 2015;8(4):800–803. <https://doi.org/10.3980/j.issn.2222-3959.2015.04.28>.
12. Ortiz-Pérez S, Sánchez-Dalmau BF, Molina-Fernández JJ, Adán-Civera A. [Neuro-ophthalmological manifestations of pituitary adenomas. The usefulness of optical coherence tomography]. *Rev Neurol*. 2009;48(2):85–90.
13. Park AJ, Eliassi-Rad B, Desai MA. Ptosis after glaucoma surgery. *Clin Ophthalmol*. 2017;11:1483–1489. <https://doi.org/10.2147/OPTH.S134562>.
14. Roddy GW, Zhao B, Wang F, et al. Increased rate of ptosis following glaucoma drainage device placement and other anterior segment surgery: a prospective analysis. *Graefe's Arch Clin Exp Ophthalmol = Albr von Graefes Arch für Klin und Exp Ophthalmol*. 2020;258(7):1533–1541. <https://doi.org/10.1007/s00417-020-04630-x>.
15. Crosby NJ, Shepherd D, Murray A. Mechanical testing of lid speculæ and relationship to postoperative ptosis. *Eye*. 2013;27(9):1098–1101. <https://doi.org/10.1038/eye.2013.133>.
16. Lee JH, Lee HK, Park JK, Choi CG, Suh DC. Cavernous sinus syndrome: clinical features and differential diagnosis with MR imaging. *AJR Am J Roentgenol*. 2003;181(2):583–590. <https://doi.org/10.2214/ajr.181.2.1810583>.
17. Fang C, Leavitt JA, Hodge DO, Holmes JM, Mohney BG, Chen JJ. Incidence and etiologies of acquired third nerve palsy using a population-based method. *JAMA Ophthalmol*. 2017;135(1):23–28. <https://doi.org/10.1001/jamaophthalmol.2016.4456>.
18. Chou P-Y, Wu K-H, Huang P. Ptosis as the only manifestation of diabetic superior division oculomotor nerve palsy: a case report. *Medicine (Baltim)*. 2017;96(46). <https://doi.org/10.1097/MD.00000000000008739>. e8739-e8739.
19. Jacobson DM. Relative pupil-sparing third nerve palsy: etiology and clinical variables predictive of a mass. *Neurology*. 2001;56(6):797–798. <https://doi.org/10.1212/WNL.56.6.797>. LP.
20. Lee AG, Hayman LA, Brazis PW. The evaluation of isolated third nerve palsy revisited: an update on the evolving role of magnetic resonance, computed tomography, and catheter angiography. *Surv Ophthalmol*. 2002;47(2):137–157. [https://doi.org/10.1016/s0039-6257\(01\)00303-4](https://doi.org/10.1016/s0039-6257(01)00303-4).
21. Galtrey CM, Schon F, Nitkunan A. Microvascular non-arteritic ocular motor nerve palsies-what we know and how should we treat? *Neuro Ophthalmol*. 2014;39(1):1–11. <https://doi.org/10.3109/01658107.2014.963252>.
22. Khaku A, Patel V, Zacharia T, Goldenberg D, McGinn J. Guidelines for radiographic imaging of cranial neuropathies. *Ear Nose Throat J*. 2017;96(10-11):E23–E39. <https://doi.org/10.1177/0145561317096010-1106>.
23. Martucci A, Cesareo M, Napoli D, et al. Evaluation of pupillary response to light in patients with glaucoma: a study using computerized pupillometry. *Int Ophthalmol*. 2014;34(6):1241–1247. <https://doi.org/10.1007/s10792-014-9920-1>.
24. Jain M, Devan S, Jaisankar D, Swaminathan G, Pardhan S, Raman R. Pupillary abnormalities with varying severity of diabetic retinopathy. *Sci Rep*. 2018;8(1):5636. <https://doi.org/10.1038/s41598-018-24015-9>.