2(1), 1–8, 2020 | doi:10.1093/noajnl/vdaa116 | Advance Access date 9 September 2020

# Rosette-forming glioneuronal tumor: an illustrative case and a systematic review

# Caleb P. Wilson, Arpan R. Chakraborty, Panayiotis E. Pelargos, Helen H. Shi, Camille K. Milton, Sarah Sung, Tressie McCoy, Jo Elle Peterson, and Chad A. Glenn

Department of Neurosurgery, University of Oklahoma Health Sciences Center, Oklahoma City, Oklahoma, USA (C.P.W., A.R.C., P.E.P., H.H.S., C.K.M., S.S., T.M., C.A.G.); Department of Pathology, University of Oklahoma Health Sciences Center, Oklahoma City, Oklahoma, USA (J.E.P.)

**Corresponding Author**: Caleb P. Wilson, BS, Department of Neurosurgery, University of Oklahoma Health Sciences Center, 1000 N Lincoln Boulevard, Suite 4000, Oklahoma City, OK 73104, USA (caleb-wilson@ouhsc.edu).

#### Abstract

**Background**. Rosette-forming glioneuronal tumors (RGNTs) are rare, low-grade, primary CNS tumors first described in 2002 by Komori et al. RGNTs were initially characterized as a World Health Organization (WHO) grade I tumors typically localized to the fourth ventricle. Although commonly associated with an indolent course, RGNTs have the potential for aggressive behavior.

**Methods.** A comprehensive search of PubMed and Web of Science was performed through November 2019 using the search term "rosette-forming glioneuronal tumor." Preferred Reporting Items for Systematic Reviews and Meta-Analyses (PRISMA) guidelines were followed. English, full-text case reports and series with histopathological confirmation were included. Patient demographics, presentations, MRI features, tumor location, treatment, and follow-up of all 130 cases were extracted.

**Results.** A 19-year-old man with a history of epilepsy and autism presented with acute hydrocephalus. MRI scans from 2013 to 2016 demonstrated unchanged abnormal areas of cortex in the left temporal lobe with extension into the deep gray-white matter. On presentation to our clinic in 2019, the lesion demonstrated significant progression. The patient's tumor was identified as RGNT, WHO grade I. One hundred thirty patients were identified across 80 studies.

**Conclusion**. RGNT has potential to transform from an indolent tumor to a tumor with more aggressive behavior. The results of our systematic review provide insight into the natural history and treatment outcomes of these rare tumors.

#### **Key Points**

- Rosette-forming glioneuronal tumors have aggressive potential.
- While usually stable after resection, RGNT has been shown to occasionally recur.

The rosette-forming glioneuronal tumor (RGNT) is a rare, lowgrade, primary CNS tumor that was first described in 2002 in a case series by Komori et al., in which the authors differentiated RGNT as a distinct entity from the dysembryoplastic neuroepithelial tumor.<sup>1</sup> In 2007, the RGNT was designated as a World Health Organization (WHO) Grade I tumor and described as a slow-growing tumor typically localized to the fourth ventricle and composed of neurocytes that form neurocytic rosettes and glial components similar to those of the pilocytic astrocytoma.<sup>2</sup> In the 2016 WHO classification, the RGNT was again classified as a Grade I tumor and listed under the category of "neuronal and mixed neuronal-glial tumors."<sup>3</sup> Various other anatomical sites of origin have been reported, including the supratentorial ventricles,<sup>4</sup> pineal gland,<sup>5</sup> hypothalamus,<sup>6</sup> optic chiasm,<sup>78</sup> and spinal cord.<sup>9-11</sup> Due to the rarity of the RGNT, little is known about its epidemiology and natural history. In this study, we present the

© The Author(s) 2020. Published by Oxford University Press, the Society for Neuro-Oncology and the European Association of Neuro-Oncology. This is an Open Access article distributed under the terms of the Creative Commons Attribution License (http://creativecommons.org/licenses/by/4.0/), which permits unrestricted reuse, distribution, and reproduction in any medium, provided the original work is properly cited.

### Importance of the Study

Because the current literature on RGNT is still so limited, little is definitively understood about the epidemiology, anatomical distribution, and even treatment of these tumors, especially since there is a subset of cases with tumors that recurred. Not only does our case and review of the literature unveil the more aggressive clinical course that is possible with these tumors, but it also highlights other unique characteristics.

case of a man with autism spectrum disorder and epilepsy who was diagnosed at 19 years of age with a RGNT. His prior MRI demonstrated stable appearance of nonspecific cortical abnormalities of the left temporal lobe that were thought to be related to his epilepsy. His case highlights the natural history of RGNT and presents a tumor in an uncommon anatomical location spanning from the temporal lobe into the basal ganglia extending to involve the cerebellum. In addition, we report the results of a systematic review of the literature pertaining to this rare neoplasm, analyzing key features of RGNT.

## **Case Presentation**

#### Consent

Patient consent was obtained for inclusion in this case report. No identifying details have been disclosed.

#### History and Physical Examination

A 19-year-old man with a history of autism spectrum disorder and simple partial epilepsy manifested by occasional generalized tonic-clonic seizures since childhood presented to our emergency department. He was first diagnosed with infantile spasms around the age of 3 months with up to 8 episodes per day and began antiepileptic therapy at that time. His childhood seizure semiology consisted of episodes of gaze deviation toward his right hand and right arm jerks, lasting 2-3 min. He also had repeated episodes of looking at his right hand, collapsing toward his right side, and heavy breathing. These episodes occurred 2-3 times weekly but were interspersed with asymptomatic periods lasting for several weeks. At the age of 6 years in 2005, the patient underwent an MRI during epilepsy workup, which revealed no pathological findings. Another MRI in 2013 demonstrated left temporal lobe cortical abnormalities with extension into the deep gray-white matter. The initial impression was focal hemimegaloencephaly of the mesial left temporal lobe with some polymicrogyria/ pachygyria complex or possibly gliomatosis cerebri as read by neuroradiologists. There was no concern for neoplasm at the time. An MRI in 2016 showed the stable

For instance, our case involves fairly novel locations; there are only 13 other documented cases of the tumor in the third ventricle and only 2 others involving the temporal lobe. We also found that the gender preference, previously documented as at least a 2:1 females:males, was actually closer to 1:1 (68 females and 62 males). Other important findings are detailed in the manuscript.

cortical lesions with a slight increase in the T2 signal in the superior cerebellar vermis.

In 2019, at age 19, the patient presented acutely with hydrocephalus manifested by a 2-week history of vomiting and progressive lethargy. Prior to this, he spent his days playing video games and was able to ambulate without difficulties. Upon presentation to the emergency room, he was very lethargic and had difficulties walking, repeatedly leaning, and falling toward his left side. MRI findings at this time showed dramatic expansion of the previously stable left temporal lobe lesion with involvement of the left gangliocapsular region, bilateral thalami, tectum, and cerebellum. In addition, a new nonenhancing cystic component within the left foramen of Monro and third ventricle was identified, resulting in acute obstructive hydrocephalus. The MRI scans from 2013, 2016, and 2019 are shown in Figure 1.

#### **Operative Course**

On the day of presentation, an external ventricular drain (EVD) was placed to alleviate his hydrocephalus, resulting in mental status improvement. Shortly thereafter, an endoscopic biopsy of the third ventricle lesion along with septum pellucidotomy was performed. The initial evaluation of the pathology demonstrated concern for possible RGNT. However, only the rosette-forming neuronal component of the tumor was present within the nonenhancing third ventricular component. Given these results and the extensive nature of the tumor, a second procedure was planned.

The patient underwent both left temporal craniotomy for mesial temporal lobe tumor resection and frontal interhemispheric craniotomy for resection of the intraventricular tumor components. There were no complications intraoperatively, and the patient was transferred to the neurological intensive care unit in stable condition.

#### Postoperative Course

His final pathology was consistent with RGNT. The postoperative exam was significant for central fever and autonomic dysregulation likely secondary to the tumor and its resection near the hypothalamus. Attempts were made to wean his EVD. However, a follow-up CT scan showed

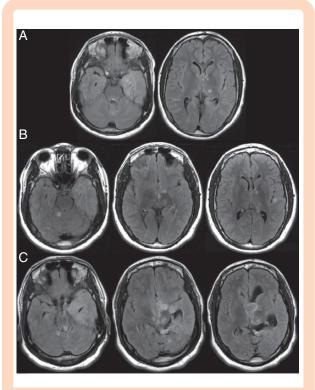

Figure 1. Axial Flair MRI demonstrating RGNT over a 6-year surveillance period. (A) 2013 MRI showing left temporal lobe cortical abnormalities with extension into the deep gray-white matter. (B) Surveillance MRI taken in 2016 that demonstrated stable cortical lesions with slight increase in the T2 signal in the superior cerebellar vermis. (C) MRI in 2019 at presentation to our institution with dramatic expansion of the previously stable left temporal lobe lesion with involvement of the left gangliocapsular region, bilateral thalami, tectum, and cerebellum. In addition, a new non-enhancing cystic component within the left foramen of Monro and third ventricle was identified, resulting in acute obstructive hydrocephalus.

an interval increase in the size of the left lateral ventricle. Symptoms of hydrocephalus continued, and the patient subsequently underwent ventriculoperitoneal shunt placement.

The patient developed a proximal shunt malfunction later that month requiring revision. Gross examination demonstrated tissue buildup within the ventricular catheter fenestrations. Approximately 3 weeks later, the patient again presented with worsening hydrocephalus. Repeat revision of the proximal catheter and shunt valve was performed. At 8 months follow-up, the patient was clinically stable and back to baseline function.

# Search Strategy and Collection Criteria

A comprehensive literature review using PubMed and Web of Science was performed through November 2019 following Preferred Reporting Items for Systematic Reviews and Meta-Analyses (PRISMA) guidelines. Articles related to RGNTs were identified using the search term "rosette-forming glioneuronal tumor." Upon removing duplicates, titles and abstracts were screened for relevant articles. English, full-text case reports and series were included. Non-English, abstract-only text, and review articles were excluded. Studies without mention of histopathological confirmation of the RGNT were further excluded. Ultimately, 80 references meeting the selection criteria were included.<sup>1,4-82</sup> Patient demographics, presentations, MRI features, tumor location, treatment, and follow-up of all 130 cases (when available) were extracted and summarized. Patient presentations, genetic characteristics of tumors, recurrence analysis, and surgical follow-up are shown in Tables 1–3 and Supplementary Table 1, respectively.

# Discussion

#### Grading

The RGNT is a rare neoplasm, with 130 patients across 80 studies having been identified in the literature. RGNT is currently classified as a benign tumor,<sup>3</sup> although many authors report sudden onset of aggressive behavior after prolonged periods of stability. While the most cases of RGNT have an excellent postresection prognosis without any deterioration, the outcome of our illustrative case and systematic review call this indolent nature into question. Our patient's 6 years of MRIs demonstrate that RGNT has the potential to become rapidly progressive and infiltrative after years of dormancy. Our patient's tumor showed significant progression on his scan an additional 3 years later. This MRI also revealed a second tumor in the foramen of Monroe. This type of progression is not unique to our case. Of the 91 cases in our review that reported follow-up, 13 demonstrated either recurrence (with or without malignant transformation) or rapid progression/dissemination, totaling 14% of the cases with reported follow-up.

However, there is much inconsistency with regard to the natural history of these tumors. Chiba et al. described a tumor that was only biopsied at first but demonstrated rapid progression of the tumor as well as a new lesion in only 6 months.<sup>25</sup> A case described by Cabezas et al. presented with a secondary intraspinal lesion and leptomeningeal spread of the tumor.<sup>21</sup> Silveira et al. also described the dissemination of tumor with drop metastasis in the lumbar spine only 1 month after initial imaging and biopsy of the tumor.<sup>69</sup> Other reports have described similarly quick tumor recurrences postoperatively after 4 months<sup>6</sup> and 9 months.<sup>75</sup> However, recurrences have also been reported as late as 9 years after initial resection.<sup>28</sup> Morris et al. described a particularly aggressive RGNT case in a 6-year-old boy.57 In this case, the tumor progressed and extended into the proximal cervical spinal cord 2 years after initial treatment involving both resection and chemotherapy.<sup>57</sup> Another round of chemotherapy did not stop the tumor from further progression, so the tumor was totally resected.<sup>57</sup> Unfortunately, the tumor recurred yet again 3 years later.<sup>57</sup> There are even 2 cases that describe an RGNT with malignant transformation to glioblastoma after several years.<sup>40,49</sup> As a greater number of cases are

3

reported, it appears that some RGNTs may not be as indolent as previously thought.

#### Epidemiology

RGNT most commonly arises in young adults, as in the case of our 19-year-old patient. However, the youngest reported patient was 4 years old, and the oldest was 81 years old.<sup>25,26</sup> The mean age of diagnosis is 29.8 years, which is very similar to earlier findings.<sup>1,11,25</sup> However, we noted a much less dramatic gender preference with a female:male ratio of 1.1:1 (68 females and 62 males) in contrast to previous reports describing a female predominance closer to 2:1.<sup>1,5,42,76</sup>

#### Presenting Symptoms

Common presenting symptoms of RGNT from our review include headache (71%), ataxia/gait disturbance (25%), vomiting/nausea (24%), visual disturbances (21%), and vertigo/dizziness (16%). Several cases were also found incidentally (13%). Presenting symptoms are displayed in Table 1.

#### **Imaging Characteristics**

The location of our patient's tumor makes this case unique from other reports. The original lesion remained stable in the patient's temporal lobe before progressing to involve the gangliocapsular region, bilateral thalami, tectum, and cerebellum. To our knowledge, only 2 other cases report any involvement of the temporal lobe with RGNT,<sup>56,80</sup> and only 6 others had involvement of the cerebellum.<sup>42,43,66,74,76</sup> The appearance of the second mass is also notable, especially with its growth into the third ventricle and foramen of Monro. While there have been 13 other reports of RGNT invasion of the third ventricle, to our knowledge, this is the first case to demonstrate invasion and blockage of the foramen of Monro.

#### Genetics/Molecular Markers

The origin of RGNT has yet to be elucidated due to the rarity of the tumor and its indolent course. It has been hypothesized that the neoplasm originates from pluripotent

Table 1. Presenting Symptoms					
Presenting Symptom	Number of Cases	Percentage			
Headache	79/112	71%			
Ataxia	28/112	25%			
Vomiting/nausea	27/112	24%			
Visual disturbances	24/112	21%			
Vertigo/dizziness	18/112	16%			
Loss of consciousness	4/112	4%			
Dysarthria	3/112	3%			
Incidental	14/112	13%			

cells of the subependymal plate,<sup>60</sup> and Chakraborti et al. showed an evidence of differentiation of stem cells in their case series on RGNT.<sup>83</sup> Many genetic mutations have also been found in association with RGNT. The most common genetic marker associated with RGNT is the *PIK3CA* mutation.<sup>28,29,51,74,84,85</sup> *FGFR1* mutations have also been implicated in tumor pathogenesis<sup>51,84-86</sup> as well as *IDH1*,<sup>40</sup> *KIAA1549/BRAF* gene fusion,<sup>20</sup> *PPP1R1A*,<sup>51</sup> and *RNF21*.<sup>51</sup>

Most cases presented in the literature did not test any molecular markers, and among those that did, most did not test for the now-known genetic associations such as PIK3CA and FGFR1. However, a recent retrospective cohort study was able to obtain tissue samples of 18 different patients with RGNT for comprehensive genomic testing.84 Sequencing of those samples revealed that all 18 contained an FGFR1 mutation with 13 carrying a comorbid PIK3CA mutation. The findings of this study confirm that constitutive activation of the FGFR signaling likely plays a role in a large portion of these tumors. Because constitutive Pl<sub>a</sub>K pathway activation (caused by *PIK3CA* mutation) has also been implicated in several of the cases in our review as well as in the previously mentioned cohort study, RGNT may commonly be a multiple-pathway disease, which is typically more characteristic of high-grade tumors.<sup>84</sup>The findings of this study were not included in our genetics summary table (Table 2) due to publication after our initial database search.

Additionally, a few cases have been found in association with neurofibromatosis type 1,<sup>7,45,68</sup> as well as 2 with Noonan syndrome<sup>44,51</sup> and 1 with multiple sclerosis.<sup>70</sup> Interestingly, there was one case that presented 4 months after a grade II diffuse astrocytoma.<sup>22</sup> Future research in this area may provide further answers about the pathogenesis of RGNT as well as direction for future drug therapy. A summary of the *PIK3CA* and *FGFR1* genetic results from the literature review is given inTable 2.

#### Treatment

Currently, surgery is the mainstay of treatment. Because RGNT has historically been thought of as indolent, gross total resection (GTR) is typically only attempted if there is very low risk of damaging surrounding structures. Subtotal resection (STR), partial resection (PR), and simple biopsy with observation have all been employed for these tumors due to the risk of doing more harm with unnecessary aggressive removal.<sup>23,37,67</sup> Among the cases that reported treatment (116 cases), 62 underwent GTR (53%), 32 underwent STR (28%), 7 underwent a partial resection (6%), and 4 underwent a biopsy only (3%). Other adjunctive treatments included radiotherapy (9 cases, 8%) and chemotherapy (4 cases, 3%). Though there is not a large enough sample size of recurrences to draw significant conclusions regarding the most effective treatment plan, Morris et al. postulate a pattern of delayed recurrence of tumor for patients that receive GTR as opposed to earlier recurrence for those that receive STR.<sup>57</sup> Although the results of our analysis are not quite as striking, the average time to tumor recurrence for patients that underwent GTR was longer at 6.17 years compared to 2.92 years to recurrence for patients that underwent STR. However, even with this small sample size, the probability of recurrence approximates 10% with either GTR or STR. Thus, while RGNT might have a more aggressive nature than previously thought, aggressive resection in all cases may not be warranted. Based on the potential for a rapidly progressive clinical course, it is our opinion that gross total resection should be pursued when feasible. Surgical follow-up data for each case, including location and treatment, are displayed in Supplemental Table 1. Recurrence data are summarized in Table 3.

The effectiveness of chemotherapy and radiotherapy as primary or adjunctive therapy remains unclear. These therapies have very rarely been applied to RGNT treatment and typically only in cases of recurrent or disseminated tumors. We identified only one case, described by Morris et al., in which chemotherapy was not effective at limiting the rapid spread of RGNT.<sup>57</sup> In this case, 4 cycles of vincristine, etoposide, and carboplatin were given after the initial resection, which resulted in stable tumor remnant for 2 years. When the tumor recurred and extended into the spinal cord, another chemotherapy regimen was attempted using weekly vinblastine for 6 months, which did not halt

Table 2. Genetics Table

the progression of tumor growth.<sup>57</sup> However, all other reported uses of chemotherapy (3) and all reported uses of radiotherapy (9) in cases of RGNT have yielded stable tumor remnant and no recurrence for varying lengths of follow-up.

# Conclusion

RGNT is a rare low-grade central nervous tumor usually localized within the fourth ventricle that is typically managed with surgical resection and often remains stable at follow-up. We present a case with stable tumor size and character on imaging for 3 years and sudden progression with a development of a secondary lesion 3 years later. Upon review of the literature, there are many examples of rapid progression, recurrences, and even malignant transformation, calling RGNT's indolent reputation into question. There is insufficient evidence to support adjunctive treatment such as chemotherapy and radiotherapy in prevention of

lable 2.	Genetics lable									
	Cachia 2014 <sup>22</sup>	Ellezam 2012 <sup>28</sup>	Ellezam 2012 <sup>28</sup>	Ellezam 2012 <sup>28</sup>	Eye 2017 <sup>29</sup>	Kitamura 2018 <sup>47</sup>	Kitamura 2018 <sup>47</sup>	Kitamura 2018 <sup>47</sup>	Lin 2016 <sup>51</sup>	Thommen 2013 <sup>74</sup>
PIK3CA	Exon 9: G>A E545K	Exon 9: A>G E542K	Exon 20: >G H1047R	Exon 20: A>G H1047R	Exon 9: G>A E545K	Wild type	Wild type	Exon 20: A>G H1047R	Exon 20: A>G H1047R	Exon 20: A>G H1047R
FGFR1	NT	ΝΤ	ΝΤ	NT	NT	Exon 14: A>G K656E and A>G D652G	Exon 14: A>G K656E and A>G D652G	Exon 12: C>A N546K [Glial compo- nent only]	Exon 12: C>A N546K	NT

NT, not tested.

#### Table 3. Recurrence Analysis Table

Procedure	Total Cases	Number of Recurrences	Time to Recurrence	Mean Time to Recurrence	Relative % of Recurrences	Paper	Adjunctive Treatment
GTR	62	6	10 years	6.17 years	9.70%	Jacques <sup>39</sup>	None
			9 years			Ellezam <sup>28</sup>	None
			7 years			Kwon <sup>49</sup>	None
			4 years			Ramos <sup>64</sup>	None
			4 years			Ellezam <sup>28</sup>	None
			3 years <sup>a</sup>			Morris <sup>57</sup>	None
STR	32	3	6 years	2.92 years	9.40%	Jayapalan <sup>40</sup>	None
			2 years <sup>a</sup>			Morris <sup>57</sup>	Chemotherapy
			9 months			Thurston <sup>75</sup>	None
PR	7	1	4 months	4 months	14%	Yamamoto <sup>6</sup>	None
Biopsy only	4	2	6 months	3.5 months	50%	Chiba <sup>25</sup>	None
			1 month			Silveira <sup>69</sup>	None

GTR, gross total resection; PR, partial resection; STR, subtotal resection.

<sup>a</sup>Same patient. First received STR + chemo, then GTR after initial recurrence.

recurrence, but GTR and STR seem to have similar effectiveness as measured by patient survival and tumor recurrence. Further research is necessary to uncover the pathogenesis and genetic basis of RGNT so that better targeted therapies for aggressive cases that may be developed.

# **Supplementary Data**

Supplementary data are available at *Neuro-Oncology Advances* online.

# **Keywords**

case report | Rosette-forming glioneuronal tumor | systematic review

# Acknowledgments

Author contributions: Project administration: C.A.G.; Writing—original draft: C.P.W. and A.R.C.; Writing—review and editing: C.P.W., A.R.C., P.E.P., H.H.S., C.K.M., and C.A.G.; Resources: P.E.P., H.H.S., S.S., T.M., and J.E.P.

**Conflict of interest statement.** This research received no specific grant from any funding agency in the public, commercial or not-for-profit sectors. There are no competing interests with regards to this project.

# References

- Komori T, Scheithauer BW, Hirose T. A rosette-forming glioneuronal tumor of the fourth ventricle: infratentorial form of dysembryoplastic neuroepithelial tumor? Am J Surg Pathol. 2002;26(5):582–591.
- Louis DN, Ohgaki H, Wiestler OD, et al. The 2007 WHO classification of tumours of the central nervous system. *Acta Neuropathol.* 2007;114(2):97–109.
- Wen PY, Huse JT. 2016 World Health Organization classification of central nervous system tumors. *Continuum (Minneap Minn)*. 2017;23(6, Neuro-oncology):1531–1547.
- Xiong J, Liu Y, Chu SG, et al. Rosette-forming glioneuronal tumor of the septum pellucidum with extension to the supratentorial ventricles: rare case with genetic analysis. *Neuropathology*. 2012;32(3):301–305.
- Solis OE, Mehta RI, Lai A, et al. Rosette-forming glioneuronal tumor: a pineal region case with IDH1 and IDH2 mutation analyses and literature review of 43 cases. *J Neurooncol.* 2011;102(3):477–484.
- Yamamoto T, Matsubara T, Satomi K, et al. Rosette-forming glioneuronal tumor originating in the hypothalamus. *Brain Tumor Pathol.* 2015;32(4):291–296.
- Scheithauer BW, Silva AI, Ketterling RP, Pula JH, Lininger JF, Krinock MJ. Rosette-forming glioneuronal tumor: report of a chiasmal-optic

nerve example in neurofibromatosis type 1: special pathology report. *Neurosurgery.* 2009;64(4):E771–2; discussion E772.

- Bharadwaj R, Chickabasaviah YT, Rao S, et al. Rosette-forming glioneuronal tumor in the optic pathway of a child. *J Pediatr Hematol Oncol.* 2019;42(7):655–658.
- Anan M, Inoue R, Ishii K, et al. A rosette-forming glioneuronal tumor of the spinal cord: the first case of a rosette-forming glioneuronal tumor originating from the spinal cord. *Hum Pathol.* 2009;40(6):898–901.
- Collin A, Adle-Biassette H, Lecler A. Rosette-forming glioneuronal tumor of spinal cord. World Neurosurg. 2018;119:242–243.
- Duan L, Zhang Y, Fu W, Geng S. Rosette-forming glioneuronal tumor originating from the spinal cord: report of 2 cases and literature review. *World Neurosurg.* 2017;98:875.e1–875.e7.
- Adachi J, Nishikawa R, Hirose T, Matsutani M. Mixed neuronalglial tumor of the fourth ventricle and successful treatment of postoperative mutism with bromocriptine: case report. *Surg Neurol.* 2005;63(4):375–379.
- Albanese A, Mangiola A, Pompucci A, et al. Rosette-forming glioneuronal tumour of the fourth ventricle: report of a case with clinical and surgical implications. *J Neurooncol.* 2005;71(2):195–197.
- Allinson KS, O'Donovan DG, Jena R, Cross JJ, Santarius TS. Rosetteforming glioneuronal tumor with dissemination throughout the ventricular system: a case report. *Clin Neuropathol.* 2015;34(2):64–69.
- Alnaami I, Aronyk K, Lu JQ, Johnson ES, O'Kelly C. Rosette-forming glioneuronal tumors in the posterior third ventricle. *Can J Neurol Sci.* 2013;40(6):885–888.
- Alturkustani M, Ang LC. Rosette-forming glioneuronal tumour of the 4th ventricle in a NF1 patient. *Can J Neurol Sci.* 2012;39(1):95–96.
- Arai A, Sasayama T, Tamaki M, et al. Rosette-forming glioneuronal tumor of the fourth ventricle–case report. *Neurol Med Chir (Tokyo)*. 2010;50(3):224–228.
- Bera G, Das A, Chatterjee S, Chatterjee U. Rosette-forming glioneuronal tumor: a rare posterior fossa tumor in an adolescent. *J Pediatr Neurosci.* 2017;12(2):168–171.
- Beuriat PA, Tauziede-Espariat A, Pages M, Varlet P, Di Rocco F. Rosetteforming glioneuronal tumor outside the fourth ventricle: a case-based update. *Childs Nerv Syst.* 2016;32(1):65–68.
- Bidinotto LT, Scapulatempo-Neto C, Mackay A, et al. Molecular profiling of a rare rosette-forming glioneuronal tumor arising in the spinal cord. *PLoS One.* 2015;10(9):e0137690.
- Cabezas SG, Blanch RS, Sanchez-Sanchez R, Eito AP. Rosette-forming glioneuronal tumour (RGNT) of the fourth ventricle: a highly aggressive case. *Brain Tumor Pathol.* 2015;32(2):124–130.
- Cachia D, Prado MP, Theeler B, Hamilton J, McCutcheon I, Fuller GN. Synchronous rosette-forming glioneuronal tumor and diffuse astrocytoma with molecular characterization: a case report. *Clin Neuropathol.* 2014;33(6):407–411.
- Cebula H, Chibbaro S, Santin MN, Kremer S, Chaussemy D, Proust F. Thalamic rosette-forming a glioneuronal tumor in an elderly patient: Case report and literature review. *Neurochirurgie*. 2016;62(1):60–63.
- Chen SY, Wang W, Wang LM, et al. Glioneuronal tumours with features of rosette-forming glioneuronal tumours of the fourth ventricle and dysembryoplastic neuroepithelial tumours: a report of three cases. *Histopathology*. 2016;68(3):378–387.
- Chiba K, Aihara Y, Eguchi S, Tanaka M, Komori T, Okada Y. Rosetteforming glioneuronal tumor of the fourth ventricle with neurocytoma component. *Childs Nerv Syst.* 2014;30(2):351–356.
- Damodaran O, Robbins P, Shivapathasundram G, Bynevelt M, Lee GYF. Rosette-forming glioneural tumor of the fourth ventricle: surgery complicated by cerebellar mutism in an elderly patient. *Neurosurg Q*. 2013;23(2):122–126.

- Eastin M, Shah KJ, Newell KL, Chamoun R. Rosette-forming glioneuronal tumor of the thalamus. *Clin Neuropathol.* 2016;35(5):326–328.
- Ellezam B, Theeler BJ, Luthra R, Adesina AM, Aldape KD, Gilbert MR. Recurrent PIK3CA mutations in rosette-forming glioneuronal tumor. *Acta Neuropathol.* 2012;123(2):285–287.
- Eye PG, Davidson L, Malafronte PJ, Cantrell S, Theeler BJ. PIK3CA mutation in a mixed dysembryoplastic neuroepithelial tumor and rosette forming glioneuronal tumor, a case report and literature review. *J Neurol Sci.* 2017;373:280–284.
- Frydenberg E, Laherty R, Rodriguez M, Ow-Yang M, Steel T. A rosetteforming glioneuronal tumour of the pineal gland. *J Clin Neurosci.* 2010;17(10):1326–1328.
- Fushimi Y, Miyasaki A, Taki H, et al. Rosette-forming glioneuronal tumor of the fourth ventricle with bilateral olivary degeneration. *Jpn J radiol.* 2011;29(6):445–448.
- Gao C, Xie R, Cao XY, Huang FP. Rosette-forming glioneuronal tumor of the fourth ventricle. a rare neoplasm of the central nervous system. *Neurosciences (Riyadh)*. 2009;14(3):292–293.
- Gessi M, Lambert SR, Lauriola L, Waha A, Collins VP, Pietsch T. Absence of KIAA1549-BRAF fusion in rosette-forming glioneuronal tumors of the fourth ventricle (RGNT). *J Neurooncol.* 2012;110(1):21–25.
- Gessi M, Waha A, Setty P, Waha A, Pietsch T. Analysis of KIAA1549-BRAF fusion status in a case of rosette-forming glioneuronal tumor of the fourth ventricle (RGNT). *Neuropathology*. 2011;31(6): 654–657.
- Ghosal N, Furtado SV, Hegde AS. Rosette forming glioneuronal tumor pineal gland and tectum: an intraoperative diagnosis on smear preparation. *Diagn Cytopathol.* 2010;38(8):590–593.
- Hakan T, Aker FV. Rosette-forming glioneuronal tumour of the fourth ventricle: case report and review of the literature. *Folia Neuropathol.* 2016;54(1):80–87.
- Haryu S, Saito R, Kanamori M, et al. Rosette-forming glioneuronal tumor: rare case presented with spontaneous disappearance of contrast enhancement. *NMC Case Rep J.* 2015;2(2):65–67.
- Hsu C, Kwan G, Lau Q, Bhuta S. Rosette-forming glioneuronal tumour: imaging features, histopathological correlation and a comprehensive review of literature. *Br J Neurosurg.* 2012;26(5):668–673.
- Jacques TS, Eldridge C, Patel A, et al. Mixed glioneuronal tumour of the fourth ventricle with prominent rosette formation. *Neuropathol Appl Neurobiol*. 2006;32(2):217–220.
- Jayapalan RR, Mun KS, Wong KT, Sia SF. Malignant transformation of a rosette-forming glioneuronal tumor with IDH1 mutation: a case report and literature review. *World Neurosurg X*. 2019;2:100006.
- Jiménez-Heffernan JA, Romero J, Bárcena C, Cañizal JM. Cytological features of rosette-forming glioneuronal tumor of the fourth ventricle. *Diagn Cytopathol.* 2019;47(10):1082–1085.
- Johnson M, Pace J, Burroughs JF. Fourth ventricle rosette-forming glioneuronal tumor. Case report. J Neurosurg. 2006;105(1):129–131.
- Joseph V, Wells A, Kuo YH, et al. The 'rosette-forming glioneuronal tumor' of the fourth ventricle. *Neuropathology*. 2009;29(3):309–314.
- Karafin M, Jallo GI, Ayars M, Eberhart CG, Rodriguez FJ. Rosette forming glioneuronal tumor in association with Noonan syndrome: pathobiological implications. *Clin Neuropathol*. 2011;30(6):297–300.
- Kemp S, Achan A, Ng T, Dexter MA. Rosette-forming glioneuronal tumour of the lateral ventricle in a patient with neurofibromatosis 1. *J Clin Neurosci.* 2012;19(8):1180–1181.
- 46. Kinno M, Ishizawa K, Shimada S, et al. Cytology is a useful tool for the diagnosis of rosette-forming glioneuronal tumour of the fourth ventricle: a report of two cases. *Cytopathology*. 2010;21(3):194–197.
- Kitamura Y, Komori T, Shibuya M, et al. Comprehensive genetic characterization of rosette-forming glioneuronal tumors: independent component analysis by tissue microdissection. *Brain Pathol.* 2018;28(1):87–93.

- Kumar M, Samant R, Ramakrishnaiah R, et al. Rosette-forming glioneuronal tumor of the fourth ventricle. *Radiol Case Rep.* 2013;8(1):740.
- Kwon SM, Kim JH, Byun J, et al. Malignant transformation of a rosette-forming glioneuronal tumor to glioblastoma. *World Neurosurg.* 2019;130:271–275.
- Li YM, Li WQ, Pan Y, et al. Rosette-forming glioneuronal tumour of the fourth ventricle with previous intratumoural haemorrhage: case report and review of the literature. *J Int Med Res.* 2009;37(3):958–966.
- 51. Lin FY, Bergstrom K, Person R, et al. Integrated tumor and germline whole-exome sequencing identifies mutations in MAPK and PI3K pathway genes in an adolescent with rosette-forming glioneuronal tumor of the fourth ventricle. *Cold Spring Harb Mol Case Stud.* 2016;2(5):a001057.
- Luan S, Zhuang D, Sun L, Huang FP. Rosette-forming glioneuronal tumor (RGNT) of the fourth ventricle: case report and review of literature. *Clin Neurol Neurosurg.* 2010;112(4):362–364.
- Maiti TK, Arimappamagan A, Mahadevan A, Yasha TC, Pandey P, Santosh V. Rare pathologies in the posterior third ventricular region in children: case series and review. *Pediatr Neurosurg.* 2015;50(1):42–47.
- Makita K, Ohta T, Yamamuro S, et al. Gene alteration of rosetteforming glioneuronal tumor in a supurasellar lesion. *Int J Clin Exp Med.* 2016;9(3):6873–6881.
- Marhold F, Preusser M, Dietrich W, Prayer D, Czech T. Clinicoradiological features of rosette-forming glioneuronal tumor (RGNT) of the fourth ventricle: report of four cases and literature review. *J Neurooncol.* 2008;90(3):301–308.
- Matyja E, Grajkowska W, Kunert P, Marchel A. A peculiar histopathological form of dysembryoplastic neuroepithelial tumor with separated pilocytic astrocytoma and rosette-forming glioneuronal tumor components. *Neuropathology*. 2014;34(5):491–498.
- Morris C, Prudowsky ZD, Shetty V, et al. Rosette-forming glioneuronal tumor of the fourth ventricle in children: case report and literature review. *World Neurosurg.* 2017;107:1045.e9–1045.e16.
- Nair AR, Gopalakrishnan CV, Kapilamoorthy TR, Radhakrishnan N. Rosette forming glioneuronal tumor of the fourth ventricle in squash cytology smear. J Cytol. 2014;31(4):215–217.
- Ogut B, Memis L, Emmez OH, Oner AY, Uluoglu O. Rosette forming glioneuronal tumour of fourth ventricle: a case report. *Virchows Arch.* 2015;467:S210.
- Pimentel J, Resende M, Vaz A, et al. Rosette-forming glioneuronal tumor: pathology case report. *Neurosurgery*. 2008;62(5):E1162–3; discussion E1163.
- Podlesek D, Geiger K, Hendry DJ, Schackert G, Krex D. Rosette-forming glioneuronal tumor of the fourth ventricle in an elderly patient. J Neurooncol. 2011;103(3):727–731.
- Pradhan R, Mondal S, Pal S, Chatterjee S, Banerjee A, Bhattacharyya D. Rosette-forming glioneuronal tumor of the fourth ventricle. *Neurol India*. 2017;65(5):1176–1177.
- Rainov NG, Wagner T, Heidecke V. Rosette-forming glioneuronal tumor of the fourth ventricle. *Cent Eur Neurosurg.* 2010;71(4):219–221.
- Ramos AA, Vega IF, Batista KP, Fernandez VM, Sanchez CR, Vega MAA. Rosette-forming glioneuronal tumour of the fourth ventricle. Not always a foreseeable development. *Contemp Oncol (pozn).* 2018;22(4):270–274.
- Sekar A, Rudrappa S, Gopal S, Ghosal N, Rai A. Rosette-forming glioneuronal tumor in opticochiasmatic region-novel entity in new location. *World Neurosurg.* 2019;125:253–256.
- Shah MN, Leonard JR, Perry A. Rosette-forming glioneuronal tumors of the posterior fossa. *J Neurosurg Pediatr.* 2010;5(1):98–103.
- Sharma P, Swain M, Padua MD, Ranjan A, Lath R. Rosetteforming glioneuronal tumors: a report of two cases. *Neurol India*. 2011;59(2):276–280.

- Sieg EP, Payne R, Langan S, Specht CS. Case report: a rosette-forming glioneuronal tumor in the tectal plate in a patient with neurofibromatosis type I. *Cureus*. 2016;8(11):e857.
- Silveira L, DeWitt J, Thomas A, Tranmer B. Disseminated rosetteforming glioneuronal tumor with spinal drop metastasis, a uniquely aggressive presentation of rare tumor. *World Neurosurg.* 2019;132:7–11.
- Simmons DB, Clark ME, Mathis DA, Sladky JH. Rosette-forming glioneuronal tumour in a patient with multiple sclerosis. *Histopathology*. 2015;67(5):751–753.
- Sumitomo N, Ishiyama A, Shibuya M, et al. Intractable epilepsy due to a rosette-forming glioneuronal tumor with a dysembryoplastic neuroepithelial background. *Neuropathology*. 2018;38(3):300–304.
- Tan CC, Gonzales M, Veitch A. Clinical implications of the infratentorial rosette-forming glioneuronal tumor: case report. *Neurosurgery*. 2008;63(1):E175–6; discussion E176.
- Tanaka F, Matsukawa M, Kogue R, et al. A case of a rosette-forming glioneuronal tumor arising from the pons with disappearance of contrast enhancement. *Radiol Case Rep.* 2019;14(8):899–902.
- 74. Thommen F, Hewer E, Schäfer SC, Vassella E, Kappeler A, Vajtai I. Rosette-forming glioneuronal tumor of the cerebellum in statu nascendi: an incidentally detected diminutive example indicates derivation from the internal granule cell layer. *Clin Neuropathol.* 2013;32(5): 370–376.
- Thurston B, Gunny R, Anderson G, et al. Fourth ventricle rosette-forming glioneuronal tumour in children: an unusual presentation in an 8-yearold patient, discussion and review of the literature. *Childs Nerv Syst.* 2013;29(5):839–847.
- Vajtai I, Arnold M, Kappeler A, et al. Rosette-forming glioneuronal tumor of the fourth ventricle: report of two cases with a differential diagnostic overview. *Pathol Res Pract.* 2007;203(8):613–619.

- Wang Y, Xiong J, Chu SG, et al. Rosette-forming glioneuronal tumor: report of an unusual case with intraventricular dissemination. *Acta Neuropathol.* 2009;118(6):813–819.
- Xiong J, Ding L, Chen H, Chen H, Wang Y. Mixed glioneuronal tumor: a dysembryoplastic neuroepithelial tumor with rosette-forming glioneuronal tumor component. *Neuropathology*. 2013;33(4):431–435.
- 79. Xu J, Yang Y, Liu Y, et al. Rosette-forming glioneuronal tumor in the pineal gland and the third ventricle: a case with radiological and clinical implications. *Quant Imaging Med Surg.* 2012;2(3):227–231.
- Yapıcıer Ö, Demir MK, Jaafar E, Bozbuğa M. Mesial temporal lobe rosette-forming glioneuronal tumor: an unusual location for a rare tumor. *Acta Neurol Belg.* 2020;120(2):465–467.
- **81.** Yin B, Liu L, Chen XR, Li K, Geng DY. Rosette-forming glioneuronal tumor of the fourth ventricle. *J Neuroradiol.* 2012;39(2):129–130.
- Zhang J, Babu R, McLendon RE, Friedman AH, Adamson C. A comprehensive analysis of 41 patients with rosette-forming glioneuronal tumors of the fourth ventricle. *J Clin Neurosci.* 2013;20(3):335–341.
- Chakraborti S, Mahadevan A, Govindan A, et al. Rosette-forming glioneuronal tumor – evidence of stem cell origin with biphenotypic differentiation. *Virchows Arch.* 2012;461(5):581–588.
- 84. Sievers P, Appay R, Schrimpf D, et al. Rosette-forming glioneuronal tumors share a distinct DNA methylation profile and mutations in FGFR1, with recurrent co-mutation of PIK3CA and NF1. *Acta Neuropathol.* 2019;138(3):497–504.
- Yamada S, Nobusawa S, Yamazaki T, et al. An epilepsy-associated glioneuronal tumor with mixed morphology harboring FGFR1 mutation. *Pathol Int.* 2019;69(6):372–377.
- Halfpenny A, Ferris SP, Grafe M, et al. A case of recurrent epilepsyassociated rosette-forming glioneuronal tumor with anaplastic transformation in the absence of therapy. *Neuropathology*. 2019;39(5):389–393.