Extraskeletal Ewing's Sarcoma of the Hard Palate

Extraskeletal Ewing's sarcoma (EES) is a rare soft tissue tumor morphologically indistinguishable from the more common Ewing's sarcoma of bone. We report a case of EES arising in the hard palate of 34-yr-old male patient. Microscopically, the monotonous small round cells without neuronal differentiation showed membranous positive immunoreactivity for MIC2/CD99 and vimentin. Ultrastructurally, the tumor cells showed a few intracytoplasmic organelles without evidence of neuro-secretory granules or neurofilaments. The *EWS-FL11* chimeric gene was identified using the nested reverse transcriptase-polymerase chain reaction.

Mi Seon Kang, Hye Kyoung Yoon, Jung Bae Choi*, Jae Wook Eum*

Departments of Pathology and Otorhinolaryngology-Head & Neck Surgery*, Pusan Paik Hospital, College of Medicine, Inje University, Busan, Korea

Received : 7 February 2005 Accepted : 11 April 2005

Address for correspondence

Mi Seon Kang, M.D. Department of Pathology, Pusan Paik Hospital, 633-165 Gaegum-dong, Busanjin-gu, Busan 614-735, Korea Tel : +82.51-890-6043, Fax : +82.51-893-9322 E-mail : pathkang@inje.ac.kr

Key Words : Sarcoma, Ewing's; Palate, Hard

INTRODUCTION

Ewing's sarcoma (ES) is a small, round, blue cell malignancy that most commonly arises in the skeleton of adolescents and young adults (1). A rare subset of ES, known as extraskeletal Ewing's sarcoma (EES) arises in soft tissue rather than in relationship to bone. EES shares histologic, immunohistochemical, and molecular findings with bone ES. The principal sites of EES are the chest wall, lower extremities, and paravertebral region. The head and neck have seldom been involved as the primary site of EES (2-5). Here we report a case of extraskeletal ES of the hard palate in a young man aged 34 yr. To our knowledge, there is no previously reported instance of this tumor at this site.

CASE REPORT

A 34-yr-old male patient was admitted our hospital with a painless swelling of the left hard palate (Fig. 1). It was incidentally detected 4 months previously with a maximum diameter of 3 cm, and did not exhibit ulceration. A paranasal sinus CT-scan revealed a contrast-enhancing mass lesion in left side hard palate with focal bony destruction (Fig. 2).

The patient underwent local excision of the mass lesion. The tissue specimen was fragmented containing several pieces of solid mass and the cut surface was pale tan without showing hemorrhage or necrosis.

Histological examination of hematoxylin-eosin stained sections showed a homogeneous population of closely packed small neoplastic cells with abundant fibrovascular stroma (Fig.

3). Remnant salivary gland tissue was observed at the tumor's periphery (Fig. 4). Most of the individual cells had scanty cytoplasm, indistinct borders and round or oval nuclei with fine powdery chromatin (Fig. 5). The tumor cells were arranged haphazardly without neural or Homer-Wright rosettes. Mitosis was rare. Some of the tumor cells had a moderate amount of intracytoplasmic glycogen as demonstrated by PAS stain totally abolished after diastase pretreatment. A panel of immunohistochemical stains was performed. The tumor cells were positive for CD99/MIC2 and vimentin and negative for; the leukocyte common antigen, pancytokeratin, cytokeratin 7, neuron-specific enolase, chromogranin, synaptophysin, smooth muscle actin and S-100 protein. The CD99/MIC2 stain exhibited strong membranous staining (Fig. 6). Histologic and immunohistochemical findings were compatible with ES. Ultrastructurally, the tumor cells showed a few intracytoplasmic organelles without evidence of neurosecretory granules or neurofilaments. The RT-PCR showed the presence of the EWS-FLI-1 fusion transcript, which is of the t(11;22) translocation characteristic of ES and primitive neuroectodermal tumor (Fig. 7).

After resection, the patient was treated with multiagent chemotherapy with ifosfamide, cisplatin and etoposide combined with 6,800 cGy of radiotherapy. Eight months later, paranasal sinus CT scan reveals no evidence of recurrence.

DISCUSSION

ES is one of the most controversial tumors. Ever since its first description by James Ewing (6) as a "diffuse endothe-

lioma", remarkable evolution in the concepts regarding its histogenesis and relation with other small round cell tumors, including primitive neuroectodermal tumor (PNET). Recent immunoperoxidase and cytogenic studies indicate that PNET and ES are the same entity showing varying degrees of neuroectodermal differentiation and they are categorized into a group known as the Ewing family of tumors (7, 8).

Some studies require histologic evidence of rosette formation, others require immunohistochemical evidence of neural differentiation, with or without rosettes for a diagnosis of PNET. Schmidt et al. (9) suggested that a tumor was designated a PNET if it had Homer-Wright rosettes on light microscopy or co-expressed two or more neural markers by immunohistochemistry. Using these criteria, they found that patients with PNET had a more aggressive clinical course than those

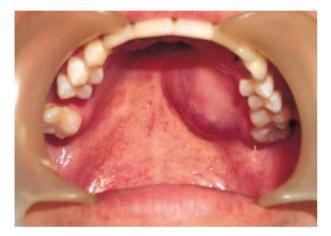

Fig. 1. A nodular submucosal tumor is noted on the left side of hard palate.

with EES. In our case, tumor cells showed no rosette formation and were negative on immunohistochemical stains for neuron-specific enolase, S-100 protein, chromogranin, and synaptophysin. The tumor cells only showed positive staining for CD99/MIC and vimentin. The CD99/MIC2 identified by the 013 antibody, which is a useful immunohistochemical marker for ES (10). CD99/MIC2 is a cell surface glycoprotein found in virtually all ES and PNET, having been shown in up to 98% of ES and PNET. But it is also detected other

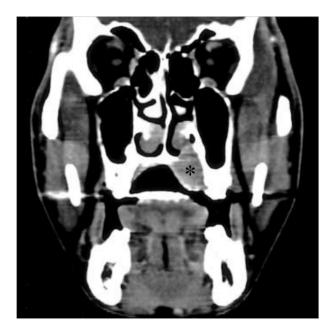

Fig. 2. The paranasal CT scan showing a contrast-enhancing mass lesion in left side hard palate with focal bony destruction (*).

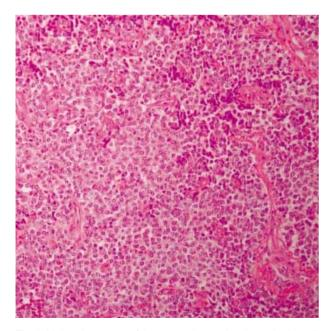

Fig. 3. Light microscopy of the tumor shows closely packed small round cells with abundant thin-walled vessels (H&E, \times 40).

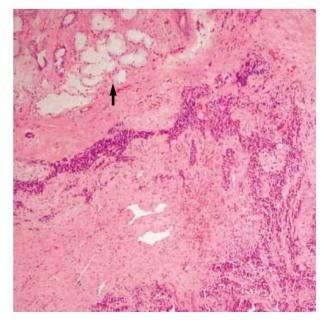

Fig. 4. Acini of minor salivary gland are seen at the periphery of tumor (arrow) (H&E, \times 10).

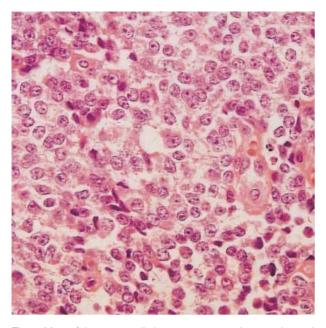

Fig. 5. Most of the tumor cells have scanty cytoplasm and round or oval nuclei with fine powdery chromatin (H&E, \times 400).

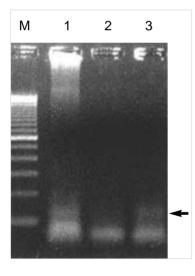

Fig. 7. *EWS/FL11* chimeric gene of approximately 260 bp is identified by RT-PCR in this case (arrow) (M, size marker; lane 1, positive control; lane 2, negative control; lane 3, this case).

small round cell tumors in the differential diagnosis such as T-lymphoblastic lymphoma, poorly differentiated synovial sarcoma, small cell osteosarcoma, rhabdomyosarcoma, desmoplastic small round cell tumor, small cell carcinoma, and Merkel cell carcinoma and it should be used as part of a panel of immunostains, given it's lack of complete specificity (11). The current case could exclude the possibility of other small round cell tumors, such as lymphoma, rhabdomyosarcoma, poorly differentiated synovial sarcoma, by negative immunoreactivities for leukocyte common antigen, desmin, and cytokeratin (9).

Although the exact etiology remains unknown, more than 95% of ES/PNET show the characteristic translocation t(11; 22)(q24;q12) or the variant t(21;22)(q22;q12) (7). These translocations fuse the 5'portion of the *EWS* gene on chro-

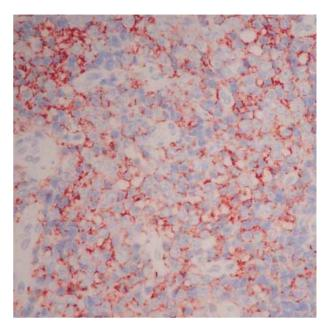

Fig. 6. Strong membranous MIC2/CD99 immunoreactivity (LSAB, × 200).

mosome 22q12 to either *FL11* on 11q24 or *ERG* on 21q22. The resultant fusion genes (*EWS/FL11* or *EWS/ERG*) express chimeric proteins, which are capable of cell transformation and act as aberrant transcription factors. Identification of the fusion transcripts *EWS/FL11* or *EWS/ERG* by RT-PCR or fluorescent in situ hybridization serves as a sensitive and specific diagnostic test for ES/PNET.

Various therapeutic modalities have been developed (12). Early and confident diagnosis coupled with modern chemoand radiotherapy has greatly improved the prognosis of ES/ PNET. This approach has been successful in our patient: surgical excision followed by chemotherapy and radiotherapy resulted in no clinical evidence of recurrence by the nine-month follow-up examination.

REFERENCES

- 1. Dehner LP. Primitive neuroectodermal tumor and Ewing's sarcoma. Am J Surg Pathol 1993; 17: 1-13.
- 2. Boor A, Jurkovic I, Friedmann I, Plank L, Kocan P. *Extraskeletal Ewing's sarcoma of the nose. J Laryngol Otol 2001; 115: 74-6.*
- Chao TK, Chang YL, Sheen TS. Extraskeletal Ewing's sarcoma of the scalp. J Laryngol Otol 2000; 114: 73-5.
- Kim K, Jung HS, Lee JH, Shon KM, Lee SY. Extraskeletal Ewing sarcoma of cervical epidural region: Cases Report. J Korean Radiol Soc 2003; 48: 85-9.
- 5. Kim JT, Chung DS, Han YM, Park YS, Kang JK. Extraskeletal cervical epidural Ewing's Sarcoma-Case Report and Review of the Literature. J Korean Neurosurg Soc 2002; 32: 48-51.
- 6. Ewing J. Diffuse endothelioma of bone. Proc NY Pathol Soc 1921; 21: 17-24.

- Delattre O, Zucman J, Melot T, Garau XS, Zucker JM, Lenoir GM, Ambros PF, Sheer D, Turc-Carel C, Triche TJ, Aurias A, Thomas G. *The Ewing's family of tumours-a subgroup of small-round-cell tumors defined by specific chimeric transcripts. N Engl J Med 1994; 331:* 294-9.
- Zucman J, Melot T, Desmaze C, Ghysdael J, Plougastel B, Peter M, Zucker JM, Triche TJ, Sheer D, Turc-Carel C. *Combinatorial generation of variable fusion proteins in the Ewing family of tumours*. *EMBO J 1993; 12: 4481-7.*
- Schmidt D, Herrmann C, Jurgens H, Harms D. Malignant peripheral neuroectodermal tumor and its necessary distinction from Ewing's sarcoma: a report from the Kiel Pediatric Tumor Registry. Cancer

1991; 68: 2251-9.

- Weidner N, Tjoe J. Immunohistochemical profile of monoclonal antibody 013: antibody that recognizes glycoprotein p30/32MIC2 and is useful in diagnosing Ewing's sarcoma and peripheral neuroepithelioma. Am J Surg Pathol 1994; 18: 486-94.
- 11. Weiss SW, Goldblum JR. Enzinger and Weiss's soft tissue tumors. 4th edn. St. Louis: Mosby Inc, 2001; 1303.
- Wexler LH, DeLaney TF, Tsokos M, Avila N, Steinberg SM, Weaver-McClure L, Jacobson J, Jarosinski P, Hijazi YM, Balis FM, Horowitz ME. Ifosfamade and etoposide plus vincristin, doxorubicin and cyclophosphamide for newly diagnosed Ewing's sarcoma family of tumors. Cancer 1996; 78: 901-11.