

Case report: marantic endocarditis in renal cell carcinoma: nephrectomy a treatment

Andrew Z. Harris 💿 *, Ian Ternouth, and Bhavesh D. Lallu

Taranaki Base Hospital, Taranaki District Health Board, David Street, Westown, New Plymouth 4310, New Zealand

Received 19 April 2021; first decision 13 May 2021; accepted 19 October 2021; online publish-ahead-of-print 4 November 2021

Background	Marantic endocarditis (non-bacterial thrombotic endocarditis) is a rare condition that involves non-infectious thrombotic lesions typically of the aortic and mitral valves. It is predominantly associated with malignancy and less commonly systemic lupus erythematosus. In this case, we report a patient with marantic endocarditis secondary to a renal cell carcinoma that was successfully treated with nephrectomy and anticoagulation.
Case summary	A 65-year-old male patient with embolic signs and symptoms was found to have non-infective thrombotic vegeta- tions on three cardiac valves through transoesophageal echocardiography. Computed tomography revealed a 70 mm renal mass that confirmed to be a grade two clear-cell renal cell carcinoma. Nephrectomy and anticoagula- tion led to resolution of the embolic symptoms and of the valvular vegetations.
Discussion	The diagnosis of marantic endocarditis requires high clinical suspicion in a patient who presents with features of embolization. Incidence is highest in patients with an underlying malignancy, particularly adenocarcinoma. This case highlights the importance of echocardiography in diagnosis, removal of the source of thrombus, and prompt treatment with anticoagulation.
Keywords	Marantic • Endocarditis • Cancer • Embolism • Echocardiography • Stroke • Case report
ESC Curriculum	2.2 Echocardiography • 4.11 Endocarditis • 4.9 Multivalvular disease

Learning points

- To demonstrate diagnosis and effective treatment in marantic endocarditis, particularly in the context of neoplasm.
- To highlight the importance of echocardiography in diagnosing valvular disease.

Introduction

Marantic endocarditis (non-bacterial thrombotic endocarditis) is a rare condition that involves non-infectious thrombotic lesions typically of the aortic and mitral valves.¹ It is predominantly associated with malignancy and less commonly systemic lupus erythematosus. It is often diagnosed post-mortem as an autopsy finding. Ante-mortem, it typically presents with embolic signs and symptoms. The highest incidence has been in patients with adenocarcinoma of the pancreas, lung, colon, ovary, and prostate. $^{\rm 1-4}$

The prominent symptomatology of marantic endocarditis is embolization. This can manifest systemically as symptoms of stroke or transient ischaemic attack. The main stay of treatment in marantic endocarditis is removing the source of the immune-mediated deposition of thrombus, as despite therapeutic dose anticoagulation, new valvular vegetations can form.^{5,6} Early anticoagulation and removal of

Supplementary Material Editor: Katharine Kott

^{*} Corresponding author. Tel: +64 273832570, Email: andrew.harris@tdhb.org.nz

Handling Editor: Elizabeth Paratz

Peer-reviewers: Amr Idris; Nidhi Madan

Compliance Editor: Kajaluxy Ananthan

[©] The Author(s) 2021. Published by Oxford University Press on behalf of the European Society of Cardiology.

This is an Open Access article distributed under the terms of the Creative Commons Attribution-NonCommercial License (https://creativecommons.org/licenses/by-nc/4.0/), which permits non-commercial re-use, distribution, and reproduction in any medium, provided the original work is properly cited. For commercial re-use, please contact journals.permissions@oup.com

the source of thrombus can lead to reversal of symptoms and resolution of valvular lesions as shown in this clinical case. We emphasize the importance of clinical suspicion for marantic endocarditis as a differential diagnosis when a patient presents with signs of embolus and has valvular lesions on echocardiography, often on the background of malignancy.^{2–6}

Timeline

Days post admission Events -2 Onset of neurology. 0 Admission day—negative non-contrast comput- tomography (CT) of the head, blood cultures 2 Magnetic resonance imaging (MRI) showing sma occipital foci—embolus. 4 Decrease in Glasgow Coma Scale (GCS) to 3—intubated and ventilated. 5 Transthoracic echocardiography (TTE) showing vegetations. Antibiotics commenced. Cerebra fluid sample negative. 7 Transcesophageal echocardiography (TOE) cor valvular vegetations. Autoimmune and neuro of bloods sent. 8 CT chest/abdo/pelvis showing right renal mass- cell carcinoma. 10 Antibiotics stopped post-CT result, TOE result multiple negative blood cultures—marantic endocarditis diagnosis considered. 11 Right nephrectomy performed—returned to im	taken.
 Admission day—negative non-contrast compute tomography (CT) of the head, blood cultures Magnetic resonance imaging (MRI) showing sma occipital foci—embolus. Decrease in Glasgow Coma Scale (GCS) to 3—intubated and ventilated. Transthoracic echocardiography (TTE) showing vegetations. Antibiotics commenced. Cerebra fluid sample negative. Transoesophageal echocardiography (TOE) cor valvular vegetations. Autoimmune and neuro of bloods sent. CT chest/abdo/pelvis showing right renal mass- cell carcinoma. Antibiotics stopped post-CT result, TOE result multiple negative blood cultures—marantic endocarditis diagnosis considered. 	taken.
 Admission day—negative non-contrast computition to to to to to to the head, blood cultures Magnetic resonance imaging (MRI) showing smale occipital foci—embolus. Decrease in Glasgow Coma Scale (GCS) to 3—intubated and ventilated. Transthoracic echocardiography (TTE) showing vegetations. Antibiotics commenced. Cerebrative fluid sample negative. Transoesophageal echocardiography (TOE) convalvular vegetations. Autoimmune and neuro of bloods sent. CT chest/abdo/pelvis showing right renal mass-cell carcinoma. Antibiotics stopped post-CT result, TOE result multiple negative blood cultures—marantic endocarditis diagnosis considered. 	taken.
 tomography (CT) of the head, blood cultures Magnetic resonance imaging (MRI) showing sma occipital foci—embolus. Decrease in Glasgow Coma Scale (GCS) to 3—intubated and ventilated. Transthoracic echocardiography (TTE) showing vegetations. Antibiotics commenced. Cerebra fluid sample negative. Transoesophageal echocardiography (TOE) cor valvular vegetations. Autoimmune and neuro of bloods sent. CT chest/abdo/pelvis showing right renal mass- cell carcinoma. Antibiotics stopped post-CT result, TOE result multiple negative blood cultures—marantic endocarditis diagnosis considered. 	taken.
 occipital foci—embolus. Decrease in Glasgow Coma Scale (GCS) to 3—intubated and ventilated. Transthoracic echocardiography (TTE) showing vegetations. Antibiotics commenced. Cerebra fluid sample negative. Transoesophageal echocardiography (TOE) cor valvular vegetations. Autoimmune and neuro of bloods sent. CT chest/abdo/pelvis showing right renal mass- cell carcinoma. Antibiotics stopped post-CT result, TOE result multiple negative blood cultures—marantic endocarditis diagnosis considered. 	u
 Decrease in Glasgow Coma Scale (GCS) to 3—intubated and ventilated. Transthoracic echocardiography (TTE) showing vegetations. Antibiotics commenced. Cerebra fluid sample negative. Transoesophageal echocardiography (TOE) cor valvular vegetations. Autoimmune and neuro of bloods sent. CT chest/abdo/pelvis showing right renal mass- cell carcinoma. Antibiotics stopped post-CT result, TOE result multiple negative blood cultures—marantic endocarditis diagnosis considered. 	
 3—intubated and ventilated. Transthoracic echocardiography (TTE) showing vegetations. Antibiotics commenced. Cerebra fluid sample negative. Transoesophageal echocardiography (TOE) cor valvular vegetations. Autoimmune and neuro of bloods sent. CT chest/abdo/pelvis showing right renal mass-cell carcinoma. Antibiotics stopped post-CT result, TOE result multiple negative blood cultures—marantic endocarditis diagnosis considered. 	
 Transthoracic echocardiography (TTE) showing vegetations. Antibiotics commenced. Cerebra fluid sample negative. Transoesophageal echocardiography (TOE) cor valvular vegetations. Autoimmune and neuro of bloods sent. CT chest/abdo/pelvis showing right renal mass-cell carcinoma. Antibiotics stopped post-CT result, TOE result, multiple negative blood cultures—marantic endocarditis diagnosis considered. 	
 vegetations. Antibiotics commenced. Cerebra fluid sample negative. 7 Transoesophageal echocardiography (TOE) cor valvular vegetations. Autoimmune and neuro of bloods sent. 8 CT chest/abdo/pelvis showing right renal mass- cell carcinoma. 10 Antibiotics stopped post-CT result, TOE result multiple negative blood cultures—marantic endocarditis diagnosis considered. 	
 fluid sample negative. 7 Transoesophageal echocardiography (TOE) corvalvular vegetations. Autoimmune and neuro of bloods sent. 8 CT chest/abdo/pelvis showing right renal mass-cell carcinoma. 10 Antibiotics stopped post-CT result, TOE result multiple negative blood cultures—marantic endocarditis diagnosis considered. 	valvular
 7 Transoesophageal echocardiography (TOE) corvalvular vegetations. Autoimmune and neuro of bloods sent. 8 CT chest/abdo/pelvis showing right renal mass-cell carcinoma. 10 Antibiotics stopped post-CT result, TOE result multiple negative blood cultures—marantic endocarditis diagnosis considered. 	al spinal
 valvular vegetations. Autoimmune and neuro of bloods sent. 8 CT chest/abdo/pelvis showing right renal mass- cell carcinoma. 10 Antibiotics stopped post-CT result, TOE result, multiple negative blood cultures—marantic endocarditis diagnosis considered. 	
of bloods sent. 8 CT chest/abdo/pelvis showing right renal mass- cell carcinoma. 10 Antibiotics stopped post-CT result, TOE result. multiple negative blood cultures—marantic endocarditis diagnosis considered.	firming
 8 CT chest/abdo/pelvis showing right renal mass- cell carcinoma. 10 Antibiotics stopped post-CT result, TOE result. multiple negative blood cultures—marantic endocarditis diagnosis considered. 	nal panel
cell carcinoma. 10 Antibiotics stopped post-CT result, TOE result multiple negative blood cultures—marantic endocarditis diagnosis considered.	
10 Antibiotics stopped post-CT result, TOE result, multiple negative blood cultures—marantic endocarditis diagnosis considered.	-? Renal
multiple negative blood cultures—marantic endocarditis diagnosis considered.	
endocarditis diagnosis considered.	and
0	
11 Right performed—returned to in	
······································	ensive
care unit post-surgery.	2
13 Unfractionated heparin infusion commenced Da	,
post-operation. Alert, orientated, GCS now	
14 Switched over to low molecular weight heparin 17 Discharged from hospital and bridged to warfar	
17 Discharged from hospital and bridged to warfar Post discharge	
2 months Follow-up TOE showing healing valvular lesions	MRI
brain showing no further emboli.	. 1 11 M
4 months Further TOE showing resolution of all valvular l	
6 months MRI brain showing no further emboli at 6 mont	esions

Case presentation

A 65-year-old Caucasian man presented with a 2-day history of sudden-onset headache, weakness, visual disturbance, and a background of unintentional weight loss. He experienced gaitdisturbance, difficulty with word-finding, and left-sided visual impairment. He had associated nausea and vomiting. His wife describes confusion, muddled speech, and weakness. He had no history of head trauma preceding the neurological disturbance.

A systemic review revealed a 3-month history of an unintentional 15 kg weight loss.

Past medical history included: migraines in his 20s, with his last episode 40 years ago; type 2 diabetes mellitus diagnosed in his 20s (T2DM), treated with Vildagliptin and metformin since 2012, previously diet controlled; hypertension treated with Cilazapril; a leftsided cataract and progressive right wet macular degeneration.

On physical examination, significant findings were a heart rate of 69 beats per minute, blood pressure of 177/95 mmHg, respiratory rate 16 breaths per minute, oxygen saturations of 97%, while breathing room air, and a temperature of 36.7°C. He had no significant peripheral stigmata of infective endocarditis and was clinically euvolaemic. On cardiovascular examination, he had a new ejection systolic murmur heard loudest over the aortic region, radiating to the carotids, a clear chest on auscultation and no pitting oedema. On neurological examination, he had a left-sided hemianopia with left visual inattention. No focal deficit in tone, power, or sensation was identified. Left plantar reflex was up-going and he had impaired left-sided coordination characterized by past pointing and dysdiadochokinesia.

Initial investigations showed blood results with no remarkable features other than a creatinine of 120 μ mol/L and an estimated glomerular filtration rate of 54 mL/min/1.73 m², with a normal white cell count of 8.8 \times 10⁹/L and a C-reactive protein of <5 mg/L. His blood sugar was 9.7 mmol/L with serum ketones of 0.8 mmol/L, procalcitonin was negative.

Electrocardiogram showed sinus tachycardia at rate of 105 beats per minute, otherwise normal. His chest X-ray was normal.

Non-contrast computed tomography (CT) of the head was performed which showed no acute intracranial findings. Magnetic resonance imaging (MRI) without IV contrast and magnetic resonance angiography of the head and neck with contrast showed a small foci of right occipital lobe restricted diffusion in keeping with embolic infarction (*Figure 1*). Time-of-flight sequencing demonstrated unremarkable cerebral vasculature.

On Day 4 of admission, the patient had a reduction in level of consciousness with a Glasgow Coma Scale (GCS) of 3 requiring intubation and mechanical ventilation. There was significant discordance between the relatively minor neuroimaging findings and the patient's neurological status. Infectious/autoimmune encephalitis was considered in the differential diagnosis.

A cerebral spinal fluid (CSF) sample: including CSF protein study, *Cryptococcus neoformans*, N-methyl-D-aspartate (NMDA) receptor antibody, and a central nervous system polymerase chain reaction (PCR) screen were sent to query a cause for reduced consciousness. The CSF sample showed a raised protein level of 1.35 g/L (0.15–0.40) and glucose of 6.9 mmol/L (2.8–4.4). NMDA receptor antibodies were negative.

Transthoracic echocardiography (TTE) showed normal left ventricular systolic function with a subjective ejection fraction of >55%, and suspicious lesions on the aortic and mitral valves. Transoesophageal echocardiography (TOE) was performed which identified an 8×5 mm echogenic vegetation on the pulmonary valve and vegetations on the mitral and aortic valve (*Figure 2*). These findings were in keeping with the clinical finding of a new ejection systolic murmur heard loudest in the aortic region.

Intravenous amoxicillin 2 g Q4H and acyclovir were started after the TTE. After discussion with the infectious disease unit, ceftriaxone 2 g Q12h and was added while awaiting blood cultures. These returned negative.

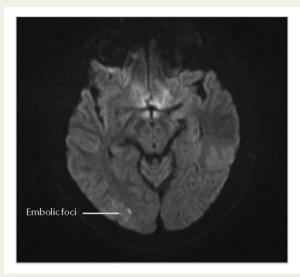

Figure I Diffusion weighted imaging sequence magnetic resonance imaging brain: small foci of diffusion restriction in the right occipital lobe.

A panel of bloods involving; antinuclear antibodies (ANA), antineutrophil cytoplasmic antibodies (ANCA), anti-rheumatoid factor, HIV screen, carcinoembryonic antigen (CEA), and CA19-9 were sent; all returned negative. Anti-neuronal antibodies were sent including antihu, Ri, Yo, Ma1, Ma2, anti-cv2/CRMP, amphiphysin, sox-1, zic-4, Tr, Tritin, and recoverin paraneoplastic antibody; all were negative.

Computed tomography chest/abdomen/pelvis was performed looking for neoplastic disease. A $61 \times 63 \times 70$ mm right renal heterogeneous soft-tissue mass with a large necrotic centre was identified that was consistent with a right renal cell cancer without evidence of metastasis (*Figure 3*). Antibiotics were stopped on Day 10 of admission after CT result showing renal mass, multiple negative blood cultures, and TOE confirming valvular lesions, supporting a differential diagnosis of marantic endocarditis.

On Day 11, the patient underwent nephrectomy, which was uncomplicated. An unfractionated heparin infusion was started on Day 2 postoperation, switching to therapeutic dose of low-molecular weight heparin after 24 h. The patient rapidly regained consciousness and returned to baseline neurological function post-nephrectomy. On Day 13 of admission, he was alert, orientated, and GCS 15 with no residual neurology.

On discharge, he was bridged onto warfarin for on-going anticoagulation. On a follow-up TOE, 2 and 4 months later the lesions steadily resolved (*Figure 4*). Anticoagulation was stopped at 4 months.

Discussion—marantic endocarditis (non-bacterial thrombotic endocarditis)

Marantic endocarditis is characterized by sterile vegetations composed of fibrin-platelet thrombi which form on valvular leaflets.⁵ They primarily form on the aortic and mitral valves, and rarely form on the right side of heart.¹ Marantic endocarditis typically occurs in patients with advanced cancer or SLE. Malignancies include

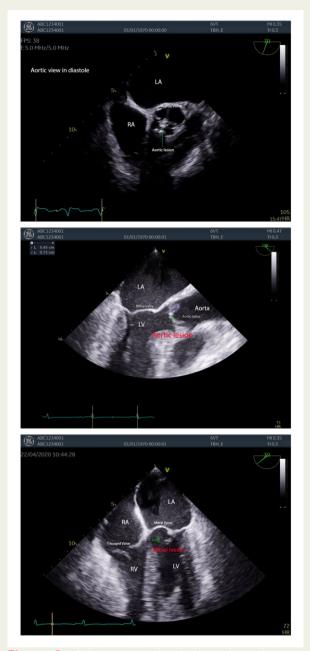

Figure 2 Initial transoesophageal echocardiography images showing valvular lesions. Labelled images of a mitral lesion, aortic lesion in diastole, and a long-axis view of an aortic lesion.

adenocarcinoma of the pancreas, lung, colon, ovary, and prostate.^{1–4} We report a clinical first in renal cell carcinoma.

In an autopsy study, non-bacterial thrombotic endocarditis was found in 0.9–1.6% of their adult population.¹ It is a difficult diagnosis to make ante-mortem due to patients remaining asymptomatic until an embolic event. Most cases of marantic endocarditis are diagnosed post-mortem.^{4,5}

The prominent symptomology of marantic endocarditis is embolization. This can manifest systemically as symptoms of stroke or transient ischaemic attack.⁶ Ischaemic stroke is usually characterized by multiple small foci of infarction, most easily visualized on

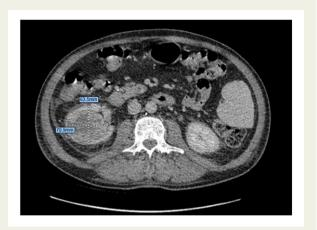

Figure 3 Computed tomography abdomen/pelvis—axial demonstrating right-sided renal mass with necrotic core.

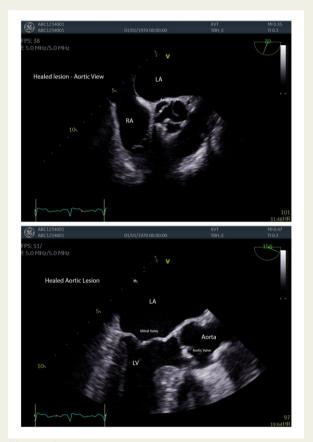

Figure 4 Images of aortic and mitral valves as lesions healed post anticoagulation.

diffusion weighted MRI.⁶ Emboli to the nervous system, kidneys, spleen, extremities, and coronary arteries are most common.^{2,3} Systemic embolization is reported in 14–91% of cases with pulmonary embolism in 50% of all cases.⁶ Embolization is common due to the friable nature of the sterile thrombotic lesions; the lack of inflammation results in a poor adhesion to the valves they reside on.^{4–7}

The pathogenesis centres around the release of proinflammatory cytokines which cause endothelial damage leading to formation and deposition of platelet and fibrin complexes, and immune complexes on the cardiac valves. This process is occurring on a background of a hyper-coagulative state caused by malignancies or systemic inflammation.^{1–3}

Echocardiography is the gold standard for detecting valvular lesions ante-mortem. Transoesophageal echocardiogram is preferential to TTE as it is more sensitive.⁸ It can be difficult to differentiate sterile lesions from those of infective endocarditis. The features on echocardiography include small, sessile lesions with irregular borders, which are broad based, friable and are heterogeneous in density. Most commonly presenting on the mitral and aortic valves, and rarely the pulmonary; as seen in our reported case.⁹

Discussion of management and follow-up

The main stay of treatment in marantic endocarditis is removing the source of the immune-mediated deposition of thrombus, as despite therapeutic dose anticoagulation, new valvular vegetations can form.^{2,5} The initial choice of anticoagulation is unfractionated or low-molecular weight heparin, as it has been shown that patients on warfarin can have recurrent thromboembolism in cancer associated marantic endocarditis.^{7,10}

Prior to results of the blood cultures, we commenced treatment with broad-spectrum intravenous antibiotics presuming an infectious cause of emboli.

Computed tomography abdominal scans revealed a soft-tissue mass with a large necrotic centre that was consistent with renal cell cancer (*Figure 3*). With multiple blood cultures remaining negative and evidence of multi-valvular thrombi on TOE/TTE, marantic endocarditis was put forward as a differential diagnosis.

Previous literature involving ovarian causes of marantic endocarditis have shown reduction in valvular thrombus after resection of the primary tumour, resolution of neurological symptoms, and no further thromboembolic events while on long-term anticoagulation.⁷

Follow-up MRI at 2- and 6 months demonstrated no new embolic infarcts, in keeping with clinical improvement.

Follow-up echocardiogram at 2 months showed remission of all cardiac vegetations. At 4 months, TOE demonstrated full resolution of vegetations of all affected valves, with no signs of destruction.

Conclusion

We present the first published case of marantic endocarditis secondary to renal cell carcinoma (see *Table 1*). This was treated through nephrectomy and therapeutic anticoagulation. We reflect on the importance of high clinical suspicion required in patients with signs of embolism, and valvular vegetations on echocardiography in the context of neoplasm. Due to the close correlation of marantic endocarditis and underlying neoplasms, it is vital to diagnose early so the underlying cause can be treated and therapeutic anticoagulation can be commenced.

Table I Literature review summary	iew summary			
Author/date	Title	Setting/context	Purpose	Findings
Deppisch, L.M. and Fayemi, A.O., 1976	Z Z	New York	Largest autopsy study over 10-year period investigating incidence and causes of NBTE	 65 cases of NBTE with an incidence of 1.6%. Malignancy found in 51 of 65 cases. Adenocarcinoma of lung, pancreas, and gastric cancer found. No cases of renal cell cancer described.
Gonzalez Q., Candela M.J., Vidal C., Roman J., and Aramburo P., 1991	Non-bacterial thrombotic endocarditis in cancer patients	Mexico, Clinica Puerta de Hierro	Autopsy study of 1640 adult patients over 24-year period	 10 cases of NBTE among 1640 adults. 8 of 10 had malignancy. Adenocarcinoma was highest risk—especially pancreatic cancer (10.34% vs. 1.55%). Other causes were lung, colon, and ovarian.
el-Shami K., Griffiths E., and Streiff M., 2007	Nonbacterial thrombotic endocarditis in cancer patients: pathogenesis, diagnosis, and treatment	The Sidney Kimmel Comprehensive Cancer Centre	A review of the causes, diag- nosis, and treatment of Marantic Endocarditis	 Most common causes of 1705 total patients are advanced adenocarcinoma of the pancreas, lung, colon, ovarian, and prostate. No cases of renal cell cancer described.
Umeojiako W.I., Kasouridis I., Sargent R., and Ghani S., 2019	Atypical marantic endocarditis	UK, Darent Valley Hospital	Case report of a 44-year-old man with marantic endocarditis	 Marantic endocarditis secondary to metastatic small cell lung cancer.
Aryana A., Esterbrooks D.J., and Morris P.C., 2006	Nonbacterial thrombotic endocarditis with recurrent embolic events as manifest- ation of ovarian neoplasm	USA, Massachusetts General Hospital	Case report of a 43-year-old woman with marantic endocarditis	 Marantic endocarditis secondary to ovarian clear cell adenocarcinoma.

Lead author biography



The lead author, Andrew Z. Harris, is a second year house officer from Christchurch, New Zealand. He completed a Bachelor of Science in Genetics before pursuing Medicine at the University of Auckland. He has a particular interest in cardiology and echocardiography.

Supplementary material

Supplementary material is available at European Heart Journal - Case Reports online.

Acknowledgements

Permission obtained from all authors involved and the patient in the clinical case.

Slide sets: A fully edited slide set detailing this case and suitable for local presentation is available online as Supplementary data.

Consent: The authors confirm that written consent for submission and publication of this case report including images and associated text has been obtained from the patient in line with COPE guidance.

Conflict of interest: None declared.

Funding: None declared.

References

- Deppisch LM, Fayemi AO. Non-bacterial thrombotic endocarditis: clinicopathologic correlations. Am Heart J 1976;92:723–729.
- el-Shami K, Griffiths E, Streiff M. Nonbacterial thrombotic endocarditis in cancer patients: pathogenesis, diagnosis, and treatment. Oncologist 2007;12:518–523.
- Borowski A, Ghodsizad A, Cohnen M, Gams E. Recurrent embolism in the course of marantic endocarditis. Ann Thorac Surg 2005;79:2145–2147.
- Lopez JA, Ross RS, Fishbein MC, Siegel RJ. Nonbacterial thrombotic endocarditis: a review. Am Heart J 1987;113:773–784.
- Umeojiako WI, Kasouridis I, Sargent R, Ghani S. Atypical marantic endocarditis. BMJ Case Rep 2019;12:e232057.
- Singhal AB, Topcuoglu MA, Buonanno FS. Acute ischemic stroke patterns in infective and nonbacterial thrombotic endocarditis: a diffusion-weighted magnetic resonance imaging study. Stroke 2002;33:1267–1273.
- Aryana A, Esterbrooks DJ, Morris PC. Nonbacterial thrombotic endocarditis with recurrent embolic events as manifestation of ovarian neoplasm. J Gen Intern Med 2006;21:C12–C15.
- Liu J, Frishman WH. Nonbacterial thrombotic endocarditis. Cardiol Rev 2016;24: 244–247.
- Roldan CA, Qualls CR, Sopko KS, Sibbitt WL. Transthoracic versus transesophageal echocardiography for detection of Libman-Sacks endocarditis: a randomized controlled study. *The J Rheumatol* 2008;**35**:224–229.
- Salem DN, Stein PD, Al-Ahmad A, Bussey HI, Horstkotte D, Miller N et al. Antithrombotic therapy in valvular heart disease—native and prosthetic: the Seventh ACCP Conference on Antithrombotic and Thrombolytic Therapy. *Chest* 2004;**126**:4575–4825.