

Case Report: Coexistence of Anti-Glomerular Basement Membrane Disease, Membranous Nephropathy, and IgA Nephropathy in a Female Patient With Preserved Renal Function

Wei Qu, Nan Liu, Tianhua Xu, Binyao Tian, Meng Wang, Yanqiu Li, Jianfei Ma and Li Yao*

The coexistence of anti-glomerular basement membrane (GBM) disease, idiopathic

Department of Nephrology, The First Hospital of China Medical University, Shenyang, China

membranous nephropathy (IMN), and IgA nephropathy in one patient is a very rare case, which has not yet been reported. Whether the three diseases are correlated and the underlying mechanism remain unknown. Herein, we report a 48-year-old female patient that was admitted because of proteinuria and abnormal renal function, which was diagnosed as anti-GBM disease, idiopathic membranous nephropathy, and IgA nephropathy by renal biopsy. The patient received treatment including high-dose methylprednisolone pulse therapy, plasma exchange, and intravenous infusion of both cyclophosphamide (CTX) and rituximab. In the follow-up, the titer of the anti-GBM antibody gradually decreased, renal function was restored, and urinary protein was reduced, without significant adverse effects.

Keywords: anti-glomerular basement membrane disease, membranous nephropathy, IgA nephropathy, immunotherapy, case report

INTRODUCTION

Anti-glomerular basement membrane (GBM) disease, an autoimmune glomerular disease, develops in genetically susceptible individuals exposed to some environmental factors (McAdoo and Pusey, 2017). It is characterized by linear deposition of immunoglobulin G (IgG) along the GBM. Anti-GBM disease is histologically associated with extensive crescent formation and clinically with rapidly progressive glomerulonephritis (RPGN) (Kojima et al., 2019). Membranous nephropathy (MN) is the most common cause of nephrotic syndrome in the elderly, characterized by subepithelial immune complex deposition along the GBM (Khorsan et al., 2019). IgA nephropathy is one of the most common autoimmune glomerular diseases worldwide, which features significant IgA1 deposition in the glomerular mesangium. It manifests as symptoms from asymptomatic mild hematuria and proteinuria to rapidly progressive crescentic glomerulonephritis (Khorsan et al., 2019).

Previous research has reported concurrent anti-GBM disease and MN, coexistence of anti-GBM disease and IgA nephropathy, and concurrent MN and IgA nephropathy. However, the coexistence of the three in one patient has not yet been reported. Herein, we report a patient with a coexisting anti-GBM disease, MN, and IgA nephropathy, which have been successfully treated.

OPEN ACCESS

Edited by:

Edgar Jaimes, Memorial Sloan Kettering Cancer Center, United States

Reviewed by:

Jorge E. Rojas-Rivera, University Hospital Fundación Jiménez Díaz, Spain Yu Hsiang Chou, National Taiwan University, Taiwan

*Correspondence:

Li Yao liyao_cmu@163.com

Specialty section:

This article was submitted to Inflammation Pharmacology, a section of the journal Frontiers in Pharmacology

Received: 15 February 2022 Accepted: 28 April 2022 Published: 01 June 2022

Citation:

Qu W, Liu N, Xu T, Tian B, Wang M, Li Y, Ma J and Yao L (2022) Case Report: Coexistence of Anti-Glomerular Basement Membrane Disease, Membranous Nephropathy, and IgA Nephropathy in a Female PatientWith Preserved Renal Function. Front. Pharmacol. 13:876512. doi: 10.3389/fphar.2022.876512

1

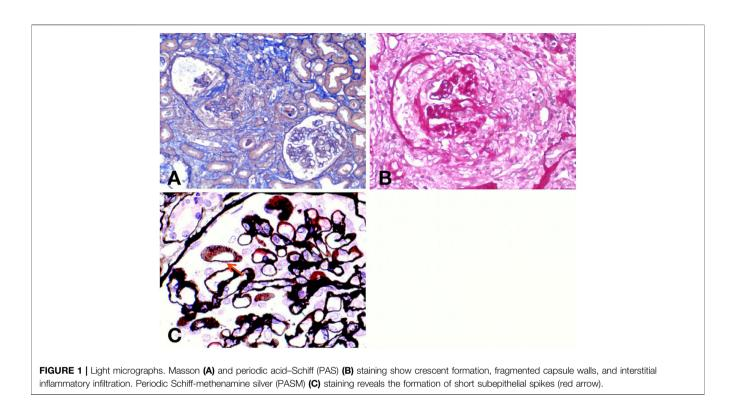

CASE PRESENTATIONS

A 48-year-old female patient developed symptoms such as lowgrade fever, cough, and fatigue after catching a cold 1 month before admission. Half a month before admission, medical examination showed serum creatinine of 0.9 mg/dl. hemoglobin of 10.8 g/dl, serum albumin of 3.8 g/dl, and quantitative urinary protein excretion of 1.1 g/d; 1 week before admission, the serum creatinine level was 1.47 mg/dl, serum albumin was 3.4 g/dl, and the patient was positive for the anti-GBM antibody. She was admitted in April 2021, when her urine output was within the normal range, and she had no low-back pain, gross hematuria, eyelid edema, and edema of the lower extremities. The patient did not report fever, chest distress, shortness of breath, rash, and significant change in body mass and denied a medical history of sinusitis, hypertension, and diabetes mellitus. Laboratory examination indicated quantitative urinary protein excretion of 1.0 g/d, urinary protein 1+, urinary alpha-1-microglobulin (a1-MG) of 1.57 mg/L, microalbumin (MA) of 27.5 mg/dl, urine transferring (TRU) of 1.53 mg/dl, urine immunoglobulin-G (IgU) of 4.34 mg/dl, red blood cells of 222.62/HPF, and abnormal morphology reaching 80%. In addition, the total serum protein (6.23 g/dl), serum albumin (3.09 g/dl), serum creatinine (1.74 mg/dl), estimated glomerular filtration rate (eGFR) (47.7 ml/min), hemoglobin (9.7 g/dl), C-reactive protein (5.91 mg/dl), and anti-GBM antibody (551 U/ml, using the ELISA method) were also measured. The patient was negative for both the antineutrophil cytoplasmic antibody and the antibody to M-type phospholipase A2 receptor (PLA2R) (4.13 RU/ml, using the ELISA method) in serum; serum C3

and C4 levels were normal. No abnormality was found in the electrocardiogram, computerized tomography of the lung, and cardiac and abdominal ultrasonography.

A renal biopsy was performed. Light microscopy showed global sclerosis (with evidence in the form of crescent formation revealed) in three, formation of large fibrous crescents in two, and segmental fragmentation of capsule walls accompanied by necrosis of capillary loops in two, of 16 glomeruli. Diffuse thickening of the GBM and mild proliferation of mesangial cells and matrix were also observed, which also revealed multi-focal (25%-50%) atrophy of renal tubules and multi-focal (25%-50%) mononuclear cell infiltration in the renal interstitium. Formation of short subepithelial spikes, podocyte swelling, and vacuolar degeneration were also observed (Figures 1A-C). Immunofluorescence (IF) demonstrated fine granular deposition of IgG (+++), PLA2R (+), THSD7A (-), IgG1 (++), IgG2 (-), IgG3 (-), IgG4 (+++), C1q (-), IgM (-), Fib (-), and C4 (-) along glomerular capillary walls; segmental while weak line-like change areas of some glomerular capillary wall and glomerular capsule wall due only to IgG; and lumpy deposition of IgA (+++) and C3 (++) in the mesangial area (Figures 2A-C). Mild, irregular thickening of the GBM (about 300-900 nm) was observed by electron microscopy, together with swelling of glomerular epithelial cells and vacuolar degeneration. Electron microscopy also showed diffuse foot process fusion, electron-dense deposits in the subepithelial side of the GBM, responses in the GBM, and mesangial cell and matrix proliferation. Electron-dense deposits were observed in the mesangial area (Figures 3A,B).

The patient was diagnosed with acute kidney injury, anti-GBM disease, MN at stage II, IgA nephropathy (Oxford classification in IgA nephropathy, M0E0S1T1-C0), and hypertension. Although classical

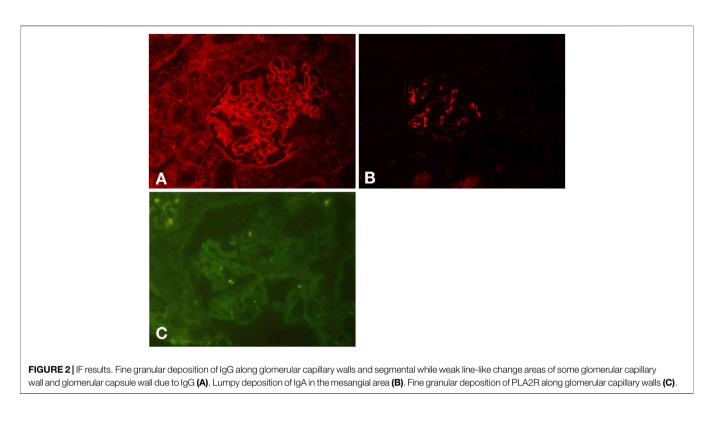

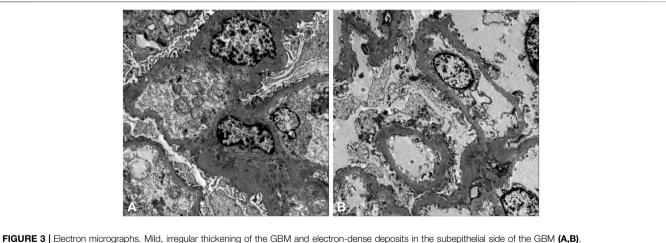

linear deposition of IgG along the GBM was not observed, intensive immunotherapy was also administrated to the patient considering the high titer of the anti-GBM antibody and the significant danger of anti-GBM disease. Meanwhile, the MN and IgA nephropathy were also treated by intravenous infusion of methylprednisolone (mPSL) (500 mg) for 3 days, sequential combination therapy with prednisolone (50 mg) by daily oral administration in the morning, plasma exchange (four times), and intravenous infusion of cyclophosphamide (CTX) (1.0 g), and to alleviate the disease, we added rituximab (200 mg). On discharge, the anti-GBM antibody was detected at the titer of 58.50 U/mL (by ELISA), and the serum creatinine level was 1.1 mg/dl. Regular clinical follow-up was conducted

after discharge, and the orally administrated dose of prednisolone was gradually reduced (**Figure 4**). Throughout the 5 months of follow-up, the titer of the anti-GBM antibody was found to decrease to a normal range, the serum creatinine level stabilized, and the quantitative urinary protein excretion and urine red blood cells gradually decreased to a normal level. The patient was generally in good condition.

DISCUSSION

Many cases have reported the coexistence of anti-GBM disease and MN. The GBM injury during the course of MN may induce

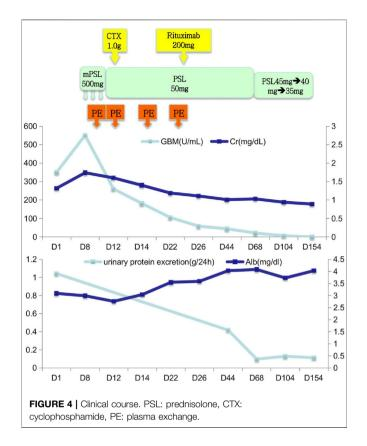

the release of normal or altered GBM matter, thus producing the anti-GBM antibody (Klassen et al., 1974; Pettersson et al., 1984; Thitiarchakul et al., 1995). Zhang et al. established the MN model in the DBA/1 mice through immunization with a3 (IV) NC1 (Zhang et al., 2012). The mice developed the circulating antibody against the a3 (IV) NC1; the antibody is bound to the kidney while the mice show characteristics of MN. The a3 (IV) NC1 in the GBM is generally derived from podocyte (Abrahamson et al., 2009). When the anti-a3NC1 autoantibody is bound to a3 (IV), it may produce subepithelial immune complexes (Jia et al., 2014). At present, a dual mechanism has been proposed to elucidate the pathological physiology for MN occurring after an anti-GBM disease or concurrent MN and anti-GBM disease. In the first stage, the antibody is combined with antigenic structures anchored on glomerular capillary walls to produce linear deposition of IgG, thus promoting upregulation of basement membrane antigens synthesized and secreted by podocytes. In the second stage, multi-specific antibodies react with these basement membrane components to form immune complexes in the subepithelial areas in situ (Nasr et al., 2003).

Compared with the anti-GBM disease alone, patients with the coexisting anti-GBM disease and MN showed a narrower autoantigen spectrum for the circulating anti-GBM antibody. Only the α 3 chain of type IV collagen was identified in the GBM from the serum of most patients with coexisting anti-GBM disease and MN, while multiple α chains of type IV collagen were detected in the serum of most patients with anti-GBM disease alone. Probably due to the decreased overall antibody reactivity in patients with the coexisting anti-GBM disease and MN (Jia et al., 2014), these patients demonstrated high retention of renal function (Hirayama et al., 2008). Jia et al. compared eight cases with concurrent anti-GBM disease and MN and 30 cases with anti-GBM disease alone and found that the former group was reported to have lower incidence rates of oliguresis, anuria, and gross hematuria. Compared with patients with anti-GBM disease alone, those with concurrent anti-GBM disease and MN excreted much urinary protein. At diagnosis, the serum creatinine level of patients with the anti-GBM disease alone was higher than that of patients with both diseases (Jia et al., 2014). The IgG1 and IgG3 subclasses of the anti-GBM antibody were found to influence the progression of renal injury in patients with the anti-GBM disease (Zhao et al., 2009). Troxell et al. demonstrated the relationship of the pathogenetic sequences of anti-GBM disease and MN with prognosis in terms of the kidney. Five patients with MN apparently prior to anti-GBM glomerulonephritis showed poor prognosis of kidney and progressed to end-stage renal disease. Of five patients, four with anti-GBM glomerulonephritis obviously prior to MN retained renal function (Troxell et al., 2006).

Superimposition of anti-GBM disease on latent IgA nephropathy can possibly explain the coexistence of anti-GBM disease and IgA nephropathy. Previous research also hypothesized that IgA-related immune complexes may promote immunologic and inflammatory events, causing conformational changes and exposure of GBM antigens and thus the development of the anti-GBM antibody (Trpkov et al., 1998). The abnormity of IgA molecules may be another factor in the pathogenesis of IgA nephropathy with the anti-GBM disease. Deposition of abnormal galactose deficient IgA1 antibody causes the formation of new GBM antigens, thus triggering autoimmune responses (Cui et al., 2006). Seasonal viral infections and repeated intestinal mucosal irritation are separately presumed to be parts of the pathological physiology of anti-GBM disease and IgA nephropathy and may be common links for the coexistence of the two diseases (Alchi et al., 2015). However, it is challenging to determine whether the anti-GBM disease in the patient is secondary to IgA nephropathy because there is still no established marker with which to distinguish primary from secondary anti-GBM disease.

Suh et al. found that compared with patients with the anti-GBM disease accompanied by immune complex deposition (40%), patients with the concurrent anti-GBM disease and IgA nephropathy reported fewer oliguria symptoms (10%). The percentage of glomeruli with crescents in patients with the concurrent anti-GBM disease and IgA nephropathy (59%) was lower than that in patients with the anti-GBM disease accompanied by immune complex deposition (93.8%) (Suh et al., 2019). Most patients with the combined anti-GBM disease and IgA nephropathy did not show lung involvement. According to an existing retrospective analysis of a limited number of cases, patients with the concurrent anti-GBM disease and IgA nephropathy had a better prognosis than those with anti-GBM disease alone or with anti-GBM disease accompanied by immune complex deposition. IgA nephropathy complicated with MN has also been reported in previous research, which shows clinical and pathological features of both diseases. Patients with concurrent IgA nephropathy and MN exhibited similar clinical features to MN patients, while their severity was lower than that in patients with IgA nephropathy (Chen et al., 2018). Previous research suggested that patients with concurrent IgA nephropathy and IMN showed a lower proportion of segmental sclerosis (Chen et al., 2017) and better prognosis compared with those with MN alone.

Although it remains unclear which glomerular disease occurred first in the patient reported here, the preserved renal function indicates that the anti-GBM disease might occur before MN and IgA nephropathy might be latent for a longer time. There is also a probability that the patient shows a favorable prognosis due to being complicated with IgA nephropathy. In view of this, IF staining was performed for IgG subclasses, which mainly revealed IgG4 deposition and was positive for PLA2R, indicating PLA2R-associated MN. The serum anti-PLA2R titer level can reflect disease activity, and the PLA2R-associated MN with negative serum anti-PLA2R may be in the initial stage of the disease, with less damage to the glomerular filtration membrane and less urine protein. It also explains why the pathological type of the patient was MN but the level of proteinuria was low. Serum anti-PLA2R negativity may also be because the positive rate of serum anti-PLA2R was about 70.0%-80.0%. The staining was negative for IgG3 deposition, which might indicate a favorable prognosis with respect to the kidney. The three diseases may also have potential causal relationships, which warrant further indepth research and analysis of more cases. In addition, the probability of concurrence of the three diseases also needs to be considered.

The use of plasma exchange and high-dose cytotoxic drugs to remove circulating antibodies and inhibit antibody production is a therapeutic strategy for anti-GBM diseases (McAdoo and Pusey, 2017). Cytotoxic therapy is generally limited to the short-term treatment for several months of anti-GBM disease due to the low recurrent risk of the disease. Immunosuppressive therapy of IgA nephropathy remains controversial and is limited to high-risk groups. More intensive or longer immunosuppressive therapies are probably necessary for patients with the concurrent anti-GBM disease and IgA nephropathy (McAdoo and Pusey, 2017). Rituximab has recently been used in some patients with anti-GBM diseases and significantly reduced the titer of the anti-GBM

REFERENCES

- Abrahamson, D. R., Hudson, B. G., Stroganova, L., Borza, D. B., and St John, P. L. (2009). Cellular Origins of Type IV Collagen Networks in Developing Glomeruli. J. Am. Soc. Nephrol. 20 (7), 1471–1479. doi:10.1681/ASN.2008101086
- Alchi, B., Griffiths, M., Sivalingam, M., Jayne, D., and Farrington, K. (2015). Predictors of Renal and Patient Outcomes in Anti-GBM Disease: Clinicopathologic Analysis of a Two-Centre Cohort. *Nephrol. Dial. Transpl.* 30 (5), 814–821. doi:10.1093/ndt/gfu399
- Chen, P., Shi, S. F., Qu, Z., Zhao, N., Xie, X. F., Lv, J. C., et al. (2018). Characteristics of Patients with Coexisting IgA Nephropathy and Membranous Nephropathy. *Ren. Fail* 40 (1), 213–218. doi:10.1080/0886022X.2018.1455591

antibody, showing favorable clinical effects after treatment (Jain et al., 2018; van Daalen et al., 2018). Therefore, intensive immunosuppressive therapy was selected for the patient (considering the three diseases) and obtained satisfactory results.

CONCLUSION

The research reports a patient with a concurrent anti-GBM disease, IMN, and IgA nephropathy. Although the pathological examination of the kidney did not suggest a classical presentation of the anti-GBM disease, plasma exchange and intensive immunotherapy were also used. The renal function and proteinuria improved with the treatment. The patient showed a favorable prognosis probably because it was complicated with IMN and IgA nephropathy. However, the potential links between the three diseases require further research.

DATA AVAILABILITY STATEMENT

The original contributions presented in the study are included in the article/Supplementary Material. Further inquiries can be directed to the corresponding author.

ETHICS STATEMENT

The patients/participants provided their written informed consent to participate in this study.

AUTHOR CONTRIBUTIONS

WQ and LY conceived and designed the case report. WQ wrote the manuscript. JM and YL contributed to the clinical diagnosis and treatment. NL contributed to the pathology diagnosis, immunohistochemistry, and its photographic material. TX, BT, and MW collected all data and follow-up. All authors critically revised the manuscript for important intellectual content, provided approval of the final version, and agreed to be accountable for all aspects of the work. All authors contributed to the article and approved the submitted version.

- Chen, X., Chen, Y., Shi, K., Lv, Y., Tong, H., Zhao, G., et al. (2017). Comparison of Prognostic, Clinical, and Renal Histopathological Characteristics of Overlapping Idiopathic Membranous Nephropathy and IgA Nephropathy versus Idiopathic Membranous Nephropathy. *Sci. Rep.* 7 (1), 11468. doi:10. 1038/s41598-017-11838-1
- Cui, Z., Zhao, M. H., Wang, S. X., Liu, G., Zou, W. Z., and Wang, H. Y. (2006). Concurrent Antiglomerular Basement Membrane Disease and Immune Complex Glomerulonephritis. *Ren. Fail* 28 (1), 7–14. doi:10.1080/ 08860220500461195
- Hirayama, K., Yamagata, K., Kobayashi, M., and Koyama, A. (2008). Antiglomerular Basement Membrane Antibody Disease in Japan: Part of the Nationwide Rapidly Progressive Glomerulonephritis Survey in Japan. *Clin. Exp. Nephrol.* 12 (5), 339–347. doi:10.1007/s10157-008-0051-8

- Jain, R., Dgheim, H., and Bomback, A. S. (2018). Rituximab for Anti-glomerular Basement Membrane Disease. *Kidney Int. Rep.* 4 (4), 614–618. doi:10.1016/j. ekir.2018.12.002
- Jia, X. Y., Hu, S. Y., Chen, J. L., Qu, Z., Liu, G., Cui, Z., et al. (2014). The Clinical and Immunological Features of Patients with Combined Anti-glomerular Basement Membrane Disease and Membranous Nephropathy. *Kidney Int.* 85 (4), 945–952. doi:10.1038/ki.2013.364
- Khorsan, R., Hanna, R. M., Ameen, K., Arman, F., Nobakht, N., Hasnain, H., et al. (2019). Primary Membranous Nephropathy with Concomitant IgA Nephropathy. *Saudi J. Kidney Dis. Transpl.* 30 (2), 531–536. doi:10.4103/1319-2442.256863
- Klassen, J., Elwood, C., Grossberg, A. L., Milgrom, F., Montes, M., Sepulveda, M., et al. (1974). Evolution of Membranous Nephropathy into Anti-glomerularbasement-membrane Glomerulonephritis. N. Engl. J. Med. 290 (24), 1340–1344. doi:10.1056/NEJM197406132902403
- Kojima, T., Hirose, G., Komatsu, S., Oshima, T., Sugisaki, K., Tomiyasu, T., et al. (2019). Development of Anti-glomerular Basement Membrane Glomerulonephritis during the Course of IgA Nephropathy: a Case Report. *BMC Nephrol.* 20 (1), 25. doi:10.1186/s12882-019-1207-3
- McAdoo, S. P., and Pusey, C. D. (2017). Anti-glomerular Basement Membrane Disease. Clin. J. Am. Soc. Nephrol. 12 (7), 1162–1172. doi:10.2215/CJN. 01380217
- Nasr, S. H., Ilamathi, M. E., Markowitz, G. S., and D'Agati, V. D. (2003). A Dual Pattern of Immunofluorescence Positivity. *Am. J. Kidney Dis.* 42 (2), 419–426. doi:10.1016/s0272-6386(03)00664-4
- Pettersson, E., Törnroth, T., and Miettinen, A. (1984). Simultaneous Antiglomerular Basement Membrane and Membranous Glomerulonephritis: Case Report and Literature Review. *Clin. Immunol. Immunopathol.* 31 (2), 171–180. doi:10.1016/0090-1229(84)90237-x
- Suh, K. S., Choi, S. Y., Bae, G. E., Choi, D. E., and Yeo, M. K. (2019). Concurrent Anti-glomerular Basement Membrane Nephritis and IgA Nephropathy. J. Pathol. Transl. Med. 53 (6), 399–402. doi:10.4132/jptm.2019.08.05
- Thitiarchakul, S., Lal, S. M., Luger, A., and Ross, G. (1995). Goodpasture's Syndrome Superimposed on Membranous Nephropathy. A Case Report. Int. J. Artif. Organs 18 (12), 763–765. doi:10.1177/039139889501801203
- Troxell, M. L., Saxena, A. B., and Kambham, N. (2006). Concurrent Antiglomerular Basement Membrane Disease and Membranous

Glomerulonephritis: a Case Report and Literature Review. Clin. Nephrol. 66 (2), 120–127. doi:10.5414/cnp66120

- Trpkov, K., Abdulkareem, F., Jim, K., and Solez, K. (1998). Recurrence of Anti-GBM Antibody Disease Twelve Years after Transplantation Associated with De Novo IgA Nephropathy. *Clin. Nephrol.* 49 (2), 124–128.
- van Daalen, E. E., Jennette, J. C., McAdoo, S. P., Pusey, C. D., Alba, M. A., Poulton, C. J., et al. (2018). Predicting Outcome in Patients with Anti-GBM Glomerulonephritis. *Clin. J. Am. Soc. Nephrol.* 13 (1), 63–72. doi:10.2215/ CJN.04290417
- Zhang, J. J., Malekpour, M., Luo, W., Ge, L., Olaru, F., Wang, X. P., et al. (2012). Murine Membranous Nephropathy: Immunization with α3(IV) Collagen Fragment Induces Subepithelial Immune Complexes and FcγR-independent Nephrotic Syndrome. J. Immunol. 188 (7), 3268–3277. doi:10.4049/jimmunol. 1103368
- Zhao, J., Yan, Y., Cui, Z., Yang, R., and Zhao, M. H. (2009). The Immunoglobulin G Subclass Distribution of Anti-GBM Autoantibodies against rHalpha3(IV)NC1 Is Associated with Disease Severity. *Hum. Immunol.* 70 (6), 425–429. doi:10. 1016/j.humimm.2009.04.004

Conflict of Interest: The authors declare that the research was conducted in the absence of any commercial or financial relationships that could be construed as a potential conflict of interest.

Publisher's Note: All claims expressed in this article are solely those of the authors and do not necessarily represent those of their affiliated organizations or those of the publisher, the editors, and the reviewers. Any product that may be evaluated in this article, or claim that may be made by its manufacturer, is not guaranteed or endorsed by the publisher.

Copyright © 2022 Qu, Liu, Xu, Tian, Wang, Li, Ma and Yao. This is an open-access article distributed under the terms of the Creative Commons Attribution License (CC BY). The use, distribution or reproduction in other forums is permitted, provided the original author(s) and the copyright owner(s) are credited and that the original publication in this journal is cited, in accordance with accepted academic practice. No use, distribution or reproduction is permitted which does not comply with these terms.