

CASE REPORT

Skinfold over toenail is pathognomonic for the popliteal pterygium syndrome in a Congolese family with large intrafamilial variability

Gerye Mubungu^{1,2,3}, Aimé Lumaka^{1,2,3,4}, Rosette Matondo¹, Gloire Mbayabo^{1,2}, Deborah Tuka¹, Claudarche Kayembe¹, Didier Mulowhe⁵, Antoine Molua⁵, Bruno-Paul Tady^{1,2}, Emmanuel Nkidiaka¹, Paulo Bunga¹, Prosper Lukusa Tshilobo^{1,2,3,4} & Koenraad Devriendt⁴

¹Department of Pediatrics, Faculty of Medicine, University of Kinshasa, Democratic Republic of the Congo

²Center for Human Genetics, Faculty of Medicine, University of Kinshasa, Democratic Republic of the Congo

³Institut National de Recherche Biomédicale, Democratic Republic of the Congo

⁴Center for Human Genetics, Catholic University of Leuven, Belgium

⁵Department of Medical Imaging, Faculty of Medicine, University of Kinshasa, Democratic Republic of the Congo

Correspondence

Koenraad Devriendt, Centre for Human Genetics, University Hospitals, University of Leuven, Herestraat 49, Bus 602, 3000 Leuven, Belgium. Tel: + 32 16 34 59 03; Fax: + 32 16 34 60 60; Email: koenraad.devriendt@uzleuven.be

Funding Information

This work was made possible in part by a grant GOA/2012/015.

Received: 7 April 2014; Revised: 25 May 2014; Accepted: 25 May 2014

Clinical Case Reports 2014; 2(6): 250–253

doi: 10.1002/ccr3.101

Key Clinical Message

We report on three related Congolese popliteal pterygium syndrome (PPS) patients concordant only for the skinfold over the toenail. Mutation analysis revealed that the three affected individuals carried a heterozygous missense mutation in the Exon 4, NM_006147.2:c.250C>T; p.Arg84Cys. This is the first molecularly confirmed PPS family from central Africa.

Keywords

Central Africa, oligodactyly, popliteal pterygium syndrome, pyramidal skinfold, synnathia.

Introduction

The popliteal pterygium syndrome (PPS, OMIM 119500) is a rare autosomal dominant disorder affecting about 1 in 300,000 births [9]. Clinical manifestations include cleft lip/palate, lower lip pits, synnathia, ankyloblepharon filiforme, pterygium in the popliteal region, pyramidal skinfold overlying the nail of the hallux, syndactyly, oligodactyly, and abnormal genitalia [5]. The condition is caused by mutations in the Interferon Regulatory Factor 6 (*IRF6*) gene. The inheritance is autosomal dominant, and there is marked intra- and interfamilial variability in the phenotype [6, 12]. Of interest, the association of cleft lip and/or palate with the typical feature of lower lip pits has been recognized as a separate disorder, the Van Der Woude Syndrome (VWS, OMIM 119300) [10]. Since both disorders are observed in the same family and can

be caused by the same mutations in the *IRF6*, the term “*IRF6* related disorders” was coined to indicate the spectrum, with VWS and PPS being the milder and the severe variants, respectively [3, 5].

Only few African VWS/PPS patients have been reported thus far, many of them lacking molecular diagnosis [1, 7, 8, 18]. From a scientific point of view, it is of interest to perform clinical and genetic studies in Africa, for well characterized disorders with phenotypic and genetic heterogeneity. First, as evidenced by a recent study on secondary variants in exome sequencing, existing databases lack sufficient data on individuals from African descent [4]. Next, differences in genetic background may result in different phenotypes, and may offer additional opportunities in identifying modifiers. Here, we report a pedigree of African patients from Democratic Republic of Congo, with PPS, molecularly confirmed.

Observation

This is a clinical case report of a male new born who was admitted at the Pediatric department of the University Hospitals, University of Kinshasa, 9 h after birth because of congenital malformations. He was the seventh child of unrelated Congolese parents. Pregnancy and delivery were uneventful. Morphological features were consistent with 39.5 weeks of gestational age (Finnström scale). Weight was 3340 g (P -P), length 47 cm (P -P) and occipital-frontal circumference (OFC) 36 cm (>P₉₀). Dysmorphic manifestations included ankyloblepharon filiforme of the right eye, syngnathia, and isolated left-sided cleft lip. There was bilateral pterygium extending from the proximal part of the thigh to the heel, and hampering extension movements. He had a bilateral skinfold overlying the nail of the second toe, dysplastic toenails, bilateral feet oligodactyly, syndactyly of the second and third toes on the left foot, and cryptorchidism (Fig. 1A). A CT-Scan excluded bony malformations of the oral region (data available on request).

The 42-year-old father had lower lip pits and a skinfold over the nail of the right hallux (Fig. 1B). Index's 16-year-old sister had fibrous bands extending from the mid-thigh to the heels, bilaterally, and a pyramidal skinfold covering part of the right hallux's nail (Fig. 1C). Both the father and sister had normal intelligence and had normal development. Clinical examination of the mother and one index's brother was normal. The other siblings were not available for clinical examination, but reportedly were normal.

The child was discharged from the hospital at age 2 weeks, without surgical treatment, and was lost to follow-up.

Genomic DNA was extracted from peripheral lymphocytes by the salt saturation method [15] at the genetic laboratory of Institut National de Recherche Biomédicale in Kinshasa. The exons 3 to 9 of the *IRF6* were Sanger sequenced at the Center for Human Genetics of University of Leuven in Belgium. The primer sequences are available on request. Mutation analysis revealed that the index, his father and the affected sister carried a heterozygous missense mutation in the Exon 4, NM_006147.2: c.250C>T; p.Arg84Cys. The mother as well as the unaffected brother did not carry the mutation (Fig. 2).

Discussion

We report on three PPS patients from a Congolese pedigree. The index presented with a severe phenotype comprising malformations of oral region (cleft lip, syngnathia), skin (ankyloblepharon, pterygia, and skinfolds), extremities (oligosyndactyly), and genitalia (crypt-

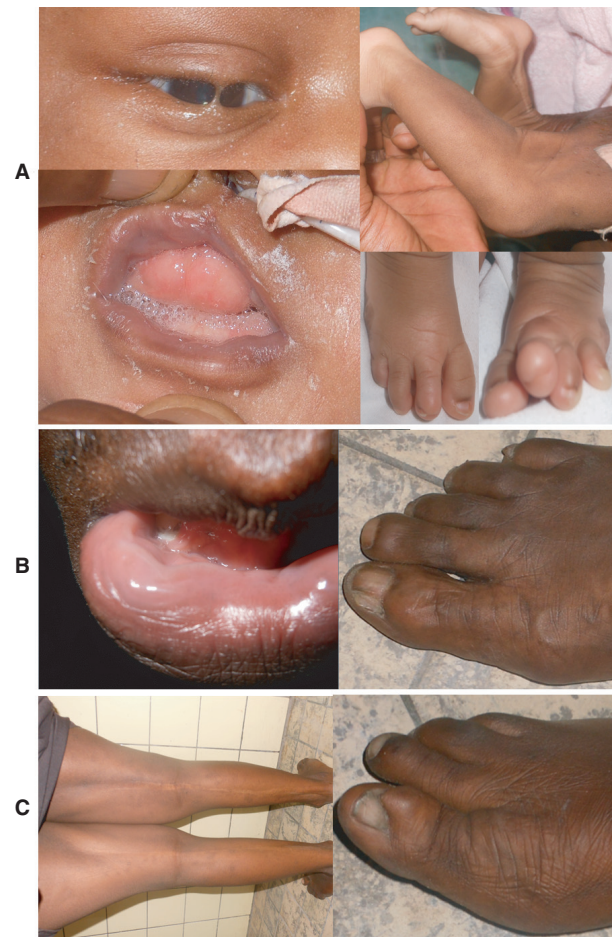

Figure 1. Abnormal features in the family. (A) shows dysmorphic features in the index: note from top to bottom and right to left the ankyloblepharon filiforme of the left eye, unilateral cleft lip, syngnathia, bilateral popliteal webbing, bilateral oligodactyly, syndactyly of second and third fingers on left foot, skinfold overlying second toes, and dysplastic nails. From left to right, (B) shows lower lip pits and the skinfold mildly overlying the dysplastic hallux's nail. (C) Index's sister presenting, from left to right, with fibrous bands extending from mid-thigh to heels and pyramidal skinfold over right hallux's nail.

orchidism). His sister had a moderate phenotype with skin defects (pterygia and unilateral pyramidal skinfold). The father was mildly affected and presented only with lower lip pits and a unilateral skinfold. The condition in this family shows a large variability both in terms of number and severity of abnormal features. Similar large intra-familial variability was previously reported [6, 12, 16].

The only feature shared by the three affected individuals is the skinfold over toenail. It is suggested that the skinfold over the hallux is sufficiently pathognomonic to consider the diagnosis of PPS when it is associated with cleft lip and/or palate, even in the absence of a distinct

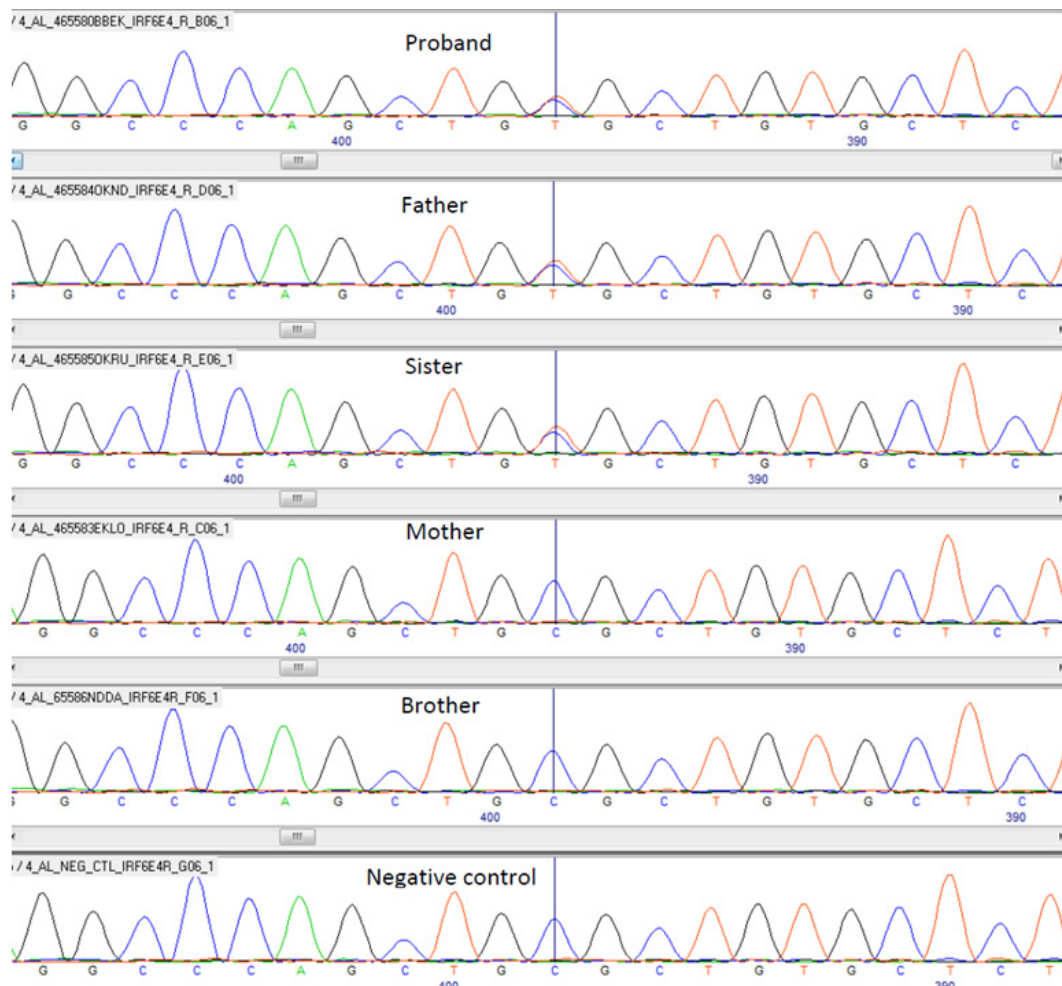

Figure 2. Partial electropherogram of *IRF6* Exon 4. Note the C>T heterozygous missense mutation in the index, his father and elder sister but absent in his mother, his unaffected brother and a nonrelated Congolese negative control.

popliteal pterygium [5, 11, 12]. Whereas lip pits have been observed in a small number of other syndromes (such as Kabuki and Simpson–Golabi–Behmel syndrome), the skinfold over the toe nail has only been reported in PPS thus far. Consistent with that suggestion, the skinfold over the toenail is associated with cleft lip in the index. In addition, the skinfold feature cosegregates with the *IRF6* mutation in the current Congolese family. However, there are two different topographies for the skinfolds in this family: the classical position, that is, over the hallux's nail in the father and sister; and an unusual position in the index, on the second toenails. In addition, the shape of the skinfold in pyramidal only in the sister. This unusual topography and the variable shape add to the clinical variability reported so far in PPS.

The genetics of clinical variability in *IRF6*-related disorders is not fully understood. Genotype–phenotype correlations revealed that mutations causing PPS are mainly

restricted in the highly conserved DNA-binding domain (exons 3 and 4), whereas those causing VWS are observed in both in- and out- of the DNA-binding domain, mostly in exons 3, 4, 7, and 9 [2]. In the present family, a recurrent missense mutation (c.250C>T; p.Arg84Cys) was resides in the DNA-binding domain. The p.Arg84Cys (rs121434226 C>T) mutation was previously associated with PPS in families of northern European descent [13]. The present report further confirms previous genotype–phenotype associations observed in other populations. Also, recent genetic association studies suggested that mutations in *FOXE1*, *TGFB3*, and *TFAP2A* genes could influence condition's severity [14]. Nongenetic modifiers had also been suggested [17]. Clinical and genetic characterization of multiple VWS/PPS families from Central Africa will be useful in future association studies.

Thus far, this is the first molecularly confirmed PPS family to be reported from central Africa. This rarity may

be explained in part by the large phenotype variability, which complicates diagnosis and delays genetic counseling. This is especially true in Africa where there is limited access to genetic testing.

Acknowledgment

The authors would like to thank members of the reported family for their cooperation. This work was made possible in part by a grant GOA/2012/015.

Conflict of Interest

None declared.

References

- Butali, A. M. P. A., W. L. Adeyemo, M. A. Eshete, L. A. Gaines, D. Even, R. O. Braimah, et al. 2014. Novel IRF6 mutations in families with Van Der Woude syndrome and popliteal pterygium syndrome from sub-Saharan Africa. *Mol. Genet. Genomic Med.* 2: 254–260.
- de Lima, R. L., S. A. Hoper, M. Ghassibe, M. E. Cooper, N. K. Rorick, S. Kondo, et al. 2009. Prevalence and nonrandom distribution of exonic mutations in interferon regulatory factor 6 in 307 families with Van der Woude syndrome and 37 families with popliteal pterygium syndrome. *Genet. Med.* 11:241–247.
- de Medeiros, F., L. Hansen, E. Mawlad, H. Eiberg, C. Asklund, N. Tommerup, et al. 2008. A novel mutation in IRF6 resulting in VWS-PPS spectrum disorder with renal aplasia. *Am. J. Med. Genet. A* 146A:1605–1608.
- Dorschner, M. O., L. M. Amendola, E. H. Turner, P. D. Robertson, B. H. Shirts, C. J. Gallego, et al. 2013. Actionable, pathogenic incidental findings in 1,000 participants' exomes. *Am. J. Hum. Genet.* 93:631–640.
- Durda, K. M., B. C. Schutte, and J. C. Murray. 2011. IRF6-related disorders. *in* R. A. Pagon, M. P. Adam, T. D. Bird, C. R. Dolan, C. T. Fong and K. Stephens, eds., *GeneReviews*. Seattle (WA). Available at <http://www.ncbi.nlm.nih.gov/books/NBK1407/> (accessed 11 August 2014)
- Escobar, V., and D. Weaver. 1978. Popliteal pterygium syndrome: a phenotypic and genetic analysis. *J. Med. Genet.* 15:35–42.
- Eshete, M., and S. Befikadu. 2009. Popliteal pterygium syndrome—a case report. *Ethiop. Med. J.* 47:175–177.
- Eshete, M., P. E. Gravenm, T. Topstad, and S. Befikadu. 2011. The incidence of cleft lip and palate in Addis Ababa, Ethiopia. *Ethiop. Med. J.* 49:1–5.
- Froster-Iskenius, U. G. 1990. Popliteal pterygium syndrome. *J. Med. Genet.* 27:320–326.
- Ghassibe, M., N. Revencu, B. Bayet, Y. Gillerot, R. Vanwijck, C. Verellen-Dumoulin, et al. 2004. Six families with van der Woude and/or popliteal pterygium syndrome: all with a mutation in the IRF6 gene. *J. Med. Genet.* 41:e15.
- Hennekam, R. C. M., I. D. Krantz, and J. E. Allanson. 2010. Popliteal pterygium syndrome (facio-genito-popliteal syndrome). Pp. 862–865 *in* Hennekan Raul, Krantz Ian D., Allanson Judith E. eds., *Gorlin's syndromes of the head and neck* (5 edn.). Oxford University Press (pub.), New York, NY.
- Khan, S. N., K. G. Hufnagle, and R. Pool. 1986. Intrafamilial variability of popliteal pterygium syndrome: a family description. *Cleft Palate J.* 23:233–236.
- Kondo, S., B. C. Schutte, R. J. Richardson, B. C. Bjork, A. S. Knight, Y. Watanabe, et al. 2002. Mutations in IRF6 cause Van der Woude and popliteal pterygium syndromes. *Nat. Genet.* 32:285–289.
- Leslie, E. J., J. Standley, J. Compton, S. Bale, B. C. Schutte, and J. C. Murray. 2013. Comparative analysis of IRF6 variants in families with Van der Woude syndrome and popliteal pterygium syndrome using public whole-exome databases. *Genet. Med.* 15:338–344.
- Miller, S. A., D. D. Dykes, and H. F. Polesky. 1988. A simple salting out procedure for extracting DNA from human nucleated cells. *Nucleic Acids Res.* 16:1215.
- Soekarman, D., J. M. Cobben, A. Vogels, P. H. Spauwen, and J. P. Fryns. 1995. Variable expression of the popliteal pterygium syndrome in two 3-generation families. *Clin. Genet.* 47:169–174.
- Wu, T., K. Y. Liang, J. B. Hetmanski, I. Ruczinski, M. D. Fallin, R. G. Ingersoll, et al. 2010. Evidence of gene-environment interaction for the IRF6 gene and maternal multivitamin supplementation in controlling the risk of cleft lip with/without cleft palate. *Hum. Genet.* 128:401–410.
- Zaki, M. S., A. K. Kamel, L. K. Effat, and M. O. El-Ruby. 2012. Bartsocas-Papas syndrome with variable expressivity in an Egyptian family. *Genet. Couns.* 23:269–279.