

DOI: 10.7759/cureus.4676

Acute Pancreatitis Secondary to Use of Appetite Suppressant: Garcinia cambogia

Umair Iqbal ¹, Hafsa Anwar ², Hafiz Umair Siddiqui ³, Asif Mehmood ⁴

1. Internal Medicine, Geisinger Commonwealth School of Medicine, Danville, USA 2. Internal Medicine, Jinnah Sindh Medical University, Karachi, PAK 3. Surgery, Miller Family Heart and Vascular Institute, Cleveland Clinic, Cleveland, USA 4. Internal Medicine, Geisinger Medical Center, Danville, USA

☑ Corresponding author: Umair Iqbal, umairiqbal_dmc@hotmail.com
Disclosures can be found in Additional Information at the end of the article

Abstract

Due to the global epidemic of obesity, weight loss and appetite suppressant herbal products are quite popular. As these medications are not United States Food and Drug Administration-approved and are regulated as dietary supplements, little evidence exists regarding their safety. This case discusses an 82-year-old man with the past medical history of obesity who presented to the emergency department with abdominal pain in the epigastric region. His serum lipase was elevated, and an abdominal computed tomography revealed acute pancreatitis (AP). He reported two episodes of AP in the past. He denied any alcohol use and reported no recent changes in his medications. He reported taking *Garcinia cambogia* (GC) recently as an appetite suppressant. Due to prior cholecystectomy, no alcohol abuse, no recent changes in medications and recent use of GC, a likely etiology of AP was thought to be secondary to the use of GC. He was treated with bowel rest and intravenous fluid hydration with significant improvement in his symptoms. He was advised to avoid GC in the future. Clinicians should be vigilant in evaluating their patients with AP and should get a meticulous history regarding their use of over-the-counter medications and herbal products.

Categories: Internal Medicine, Gastroenterology

Keywords: garcinia cambogia, acute pancreatitis, appetite suppressants, weight loss medications

Introduction

An obesity epidemic is on the rise globally, causing weight loss medications to gain popularity; however, they carry a significant risk of adverse events [1-2]. Herbal supplements are not United States Food and Drug Administration-approved and are regulated as dietary products. Acute pancreatitis (AP) is one of the more common causes of hospitalization [3]. Common etiologies of AP include gallstones, alcohol, and medications [3]. *Garcinia cambogia* (GC) has been shown to be effective as an appetite suppressant. Hydroxy citric acid is an active ingredient of this herbal product, which competitively inhibits adenosine triphosphate citrate lyase and prevents the conversion of citrate to oxaloacetate and acetyl coenzyme A [4]. This results in a reduction in fatty acid synthesis. Several adverse effects have been reported secondary to the use of GC [5-12]. Herein, we discuss the case of an elderly man who presented to the emergency department with abdominal pain and was found to have acute pancreatitis (AP) likely secondary to the consumption of GC.

Received 05/06/2019
Review began 05/09/2019
Review ended 05/11/2019
Published 05/16/2019

© Copyright 2019

Iqbal et al. This is an open access article distributed under the terms of the Creative Commons Attribution

License CC-BY 3.0., which permits unrestricted use, distribution, and reproduction in any medium, provided the original author and source are

Case Presentation

An 82-year-old man with a past medical history significant for obesity, AP secondary to cholelithiasis, prior cholecystectomy, hypertension, hyperlipidemia, diabetes mellitus,

How to cite this article

Iqbal U, Anwar H, Siddiqui H, et al. (May 16, 2019) Acute Pancreatitis Secondary to Use of Appetite Suppressant: Garcinia cambogia. Cureus 11(5): e4676. DOI 10.7759/cureus.4676

pulmonary embolism, and nonischemic cardiomyopathy presented to the emergency department with concerns of abdominal discomfort for two days. The patient reported discomfort in the epigastric region, which was non-radiating. He reported nausea but no vomiting. He reported at least two bouts of AP in the past. The patient denied any fevers, chills, lightheadedness, headaches, chest pain, shortness of breath, hematochezia, numbness, or melena. His medications included aspirin, apixaban, atorvastatin, metformin, metoprolol, spironolactone, and ramipril.

The patient reported taking GC as an appetite suppressant. On physical exam, tenderness was noted in the epigastric area, and bowel sounds were positive. His serum lipase was elevated to >600 U/L (reference range, 16 to 63 U/L), white blood cell count was 11.7 K/µL (reference range, 4.5 to 11 K/µL), hemoglobin was 13.4 g/dL (reference range, 13.5 to 17.5 g/dL), bilirubin was 0.5 mg/dL (reference range, 0.1 mg/dl to 1.2 mg/dl), alkaline phosphatase was 66 IU/L (reference range 44 to 147 IU/L), alanine aminotransferase was 12 U/L (reference range, 10 U/L to 40 U/L), aspartate aminotransferase was 17 U/L (reference range, 10 to 40 U/L), and lactic acid was 0.9 mmol/L (reference range, 0.5 to 2.0 mmol/L). A computed tomography scan of the abdomen revealed fat stranding around his pancreas, which was concerning for AP (Figure 1).

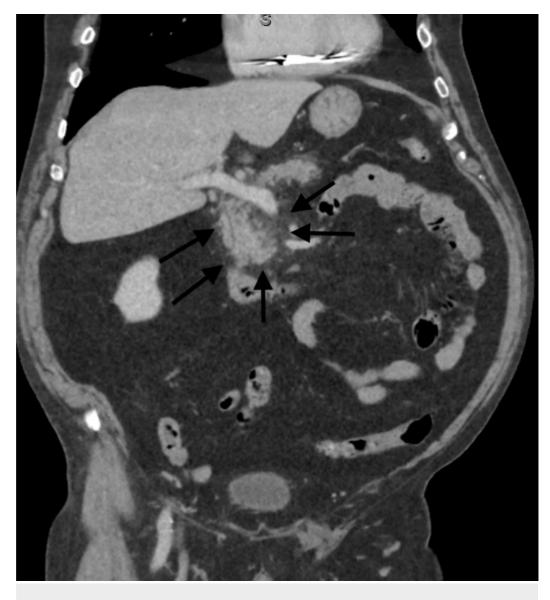

FIGURE 1: Coronal view of CT scan of abdomen pelvis in porto-venous phase showing fat stranding (black arrows)

surrounding the head of the pancreas, compatible with acute pancreatitis

CT, computed tomography

The patient denied any use of alcohol. Triglycerides levels were 146 mg/dL (reference range, <200 mg/dL). He was hospitalized and treated with adequate intravenous hydration, nothing by mouth, with remarkable improvement in his symptoms within 24 hours of presentation. He tolerated regular oral diet on discharge from the hospital. Due to his relatively recent consumption of GC and no recent changes in any other medications, a likely etiology of AP was thought to be secondary to the use of this herbal product. His care team recommended he avoid the use of GC in the future.

Discussion

The consumption of dietary and herbal supplements is rising worldwide [2]. GC is a fruit found in Southeast Asia and West Africa. GC has been marketed as a weight loss supplement, and several studies have been conducted to evaluate its efficacy in animals and humans. GC has been reported to increase the release of serotonin in the brain and can lead to suppression of appetite [13]. It has also been shown to reduce carbohydrate metabolism by inhibition of pancreatic alpha-amylase and intestinal alpha-glucosidase [14]. However, a meta-analysis of nine randomized controlled trials revealed a very small reduction in weight using GC compared to placebo [15]. The study concluded that GC might cause short-term weight loss effects, but the clinical significance of the small effects remained unclear and requires future larger prospective trials.

Multiple cases have been reported in the past regarding AP secondary to the use of GC. Grigos et al. reported an elderly woman who presented with abdominal pain and was found to have AP secondary to use of GC [5]. Similarly, Bystrak et al. reported a case of diabetic ketoacidosis and AP secondary to regular use of GC in a middle-aged woman with diabetes [6]. The pathogenesis regarding how GC increases the risk of AP is unclear. Reactive oxygen species plays a pivotal role in the pathogenesis of AP. GC increases lipid peroxidation and upregulates the superoxide dismutase and glutathione peroxidase messenger Ribonucleic acid (RNA) expression, which might be a secondary compensatory response due to increased oxidative stress from use of GC [16]. Lipid peroxidation also increases oxidative stress and might increase the risk of AP in patients consuming GC [17]. GC can also cause other serious adverse events including hepatoxicity [7-8]. Lunsford et al. reported a case of fulminant hepatic failure secondary to ingestion of GC in a young man who eventually required orthotopic liver transplantation [7]. Corey et al. also reported a case of acute liver failure secondary to use of GC requiring liver transplantation [8]. There have also been reports of acute necrotizing eosinophilic myocarditis, rhabdomyolysis, serotonin toxicity, and nephropathy secondary to use GC [9-12].

Conclusions

Consumption of GC increases the risk of AP. Given its only small short-term effect on weight loss, GC should be avoided until larger prospective trials are done to evaluate its efficacy and safety in the general population. Physicians should obtain a thorough clinical history regarding the use of herbal supplements in patients with AP, as patients usually underreport their use of these products.

Additional Information

Disclosures

Human subjects: Consent was obtained by all participants in this study. **Conflicts of interest:** In compliance with the ICMJE uniform disclosure form, all authors declare the following: **Payment/services info:** All authors have declared that no financial support was received from any organization for the submitted work. **Financial relationships:** All authors have declared that they have no financial relationships at present or within the previous three years with any organizations that might have an interest in the submitted work. **Other relationships:** All authors have declared that there are no other relationships or activities that could appear to have influenced the submitted work.

References

- GBD 2015 Obesity Collaborators, Afshin A, Forouzanfar MH, et al.: Health effects of overweight and obesity in 195 countries over 25 years. N Engl J Med. 2017, 377:13-27. 10.1056/NEJMoa1614362
- 2. Geller AI, Shehab N, Weidle NJ, et al.: Emergency department visits for adverse events related to dietary supplements. N Engl J Med. 2015, 373:1531-1540. 10.1056/NEJMsa1504267
- Forsmark CE, Baillie J, AGA Institute Clinical Practice and Economics Committee, AGA Institute Governing Board: AGA Institute technical review on acute pancreatitis.
 Gastroenterology. 2007, 132:2022-2044. 10.1053/j.gastro.2007.03.065
- 4. Shara M, Ohia SE, Schmidt RE, et al.: Physico-chemical properties of a novel (-)-hydroxycitric acid extract and its effect on body weight, selected organ weights, hepatic lipid peroxidation and DNA fragmentation, hematology and clinical chemistry, and histopathological changes over a period of 90 days. Mol Cell Biochem. 2004, 260:171-186.
- 5. Grigos A, Benmoussa J, Sandhu J, Chaucer B, Clarke M, SH Patel: Acute pancreatitis secondary to Garcinia cambogia; the unknown cost of herbal supplements. J Pancreas. 2016, 17:316-317.
- 6. Bystrak T, Cervera-Hernandez ME, Reddy N, King Z, Bratberg J: Garcinia ambogia, diabetic ketoacidosis, and pancreatitis. R I Med J. 2017, 100:48-50.
- 7. Lunsford KE, Bodzin AS, Reino DC, Wang HL, Busuttil RW: Dangerous dietary supplements: Garcinia cambogia-associated hepatic failure requiring transplantation. World J Gastroenterol. 2016, 22:10071-10076. 10.3748/wjg.v22.i45.10071
- 8. Corey R, Werner KT, Singer A, et al.: Acute liver failure associated with Garcinia cambogia use. Ann Hepatol. 2016, 15:123-126. 10.5604/16652681.1184287
- 9. Allen SF, Godley RW, Evron JM, Heider A, Nicklas JM, Thomas MP: Acute necrotizing eosinophilic myocarditis in a patient taking Garcinia cambogia extract successfully treated with high-dose corticosteroids. Can J Cardiol. 2014, 30:1732-13. 10.1016/j.cjca.2014.08.025
- 10. Li JW, Bordelon P: Hydroxycitric acid dietary supplement-related herbal nephropathy. Am J Med. 2011, 124:5-6. 10.1016/j.amjmed.2011.03.015
- 11. Lopez AM, Kornegay J, Hendrickson RG: Serotonin toxicity associated with Garcinia cambogia over-the-counter supplement. J Med Toxicol. 2014, 10:399-401. 10.1007/s13181-014-0390-7
- 12. Dehoney S, Wellein M: Rhabdomyolysis associated with the nutritional supplement Hydroxycut. Am J Health Syst Pharm. 2009, 66:142-148. 10.2146/ajhp070640
- 13. Toromanyan E, Aslanyan G, Amroyan E, Gabrielyan E, Panossian A: Efficacy of Slim339 in reducing body weight of overweight and obese human subjects. Phytother Res. 2007, 21:1177-1181. 10.1002/ptr.2231
- 14. Yamada T, Hida H, Yamada Y: Chemistry, physiological properties, and microbial production of hydroxycitric acid. Appl Microbiol Biotechnol. 2007, 75:977-982. 10.1007/s00253-007-0962-4
- 15. Onakpoya I, Hung SK, Perry R, Wider B, Ernst E: The use of Garcinia extract (hydroxycitric acid) as a weight loss supplement: a systematic review and meta-analysis of randomised clinical trials. J Obes. 2011, 2011:509038. 10.1155/2011/509038
- Kim YJ, Choi MS, Park YB, Kim SR, Lee MK, Jung UJ: Garcinia cambogia attenuates dietinduced adiposity but exacerbates hepatic collagen accumulation and inflammation. World J Gastroenterol. 2013, 19:4689-5701. 10.3748/wjg.v19.i29.4689
- 17. Batcioglu K, Gul M, Uyumlu AB, Esrefoglu M: Liver lipid peroxidation and antioxidant capacity in cerulein-induced acute pancreatitis. Braz J Med Biol Res. 2009, 42:776-782. 10.1590/S0100-

879X2009000900001