CASE REPORT

Open Access

A case series of post COVID-19 mucormycosis—a neurological prospective



Tamer Roushdy^{*} and Eman Hamid

Abstract

Background: Direct neurological manifestations of coronavirus disease whether peripheral or central are reported worldwide. Yet, along the 3rd wave of the pandemic especially in India, an associated angioinvasive opportunistic infection with mucormycosis in COVID-19 cases is emerging.

Case presentation: The current case series which represents 4 patients with mucormycosis post COVID-19 is one of a few if not the first case series that discusses post COVID-19 mucormycosis from a neurological prospective in a tertiary hospital in Egypt.

All cases but one presented with total ophthalmoplegia, and only one was diagnosed as a cavernous sinus thrombosis; meanwhile, orbital cellulitis and orbital apex syndrome were responsible of ophthalmoplegia in two cases.

Mortality reached 25%, and the case that died suffered cutaneous as well as rhino-cerebral type with a delayed presentation to hospital.

Conclusion: A rare but fatal fungal infection is ought to be nowadays kept in mind in COVID-19 active cases as well as in recovered COVID-19 patients, especially those who have comorbid medical conditions as uncontrolled diabetes and who were treated with large doses of corticosteroids.

Keywords: Coronavirus, COVID-19, Mucormycosis, Orbital cellulitis, Orbital apex syndrome, Cavernous sinus thrombosis

Background

Severe acute respiratory syndrome coronavirus 2 (SARS-CoV-2) is besieging the world for more than a year since its declaration by the World Health Organization as a pandemic in March 2020. Its effect on central nervous system has been reported along many studies and reviews either through affecting vascular system in different ways leading to strokes [1] or through retrograde extension to the brain through the olfactory nerve [2].

Olfactory nerve affection in coronavirus disease of the year 2019 (COVID-19) is well known. Anosmia and hyposmia have been reported by many COVID-19 patients worldwide [3].

* Correspondence: Tamer.roushdy@med.asu.edu.eg

Yet, it seems that different cranial nerves are being affected by COVID-19 either directly in the context of the acute virus infection phase like the olfactory nerve or as a result of complications related to coronavirus.

In this case series, different cranial nerves involved in 4 cases suffering mucormycosis as an opportunistic fungal infection post COVID-19 infection are presented with a highlight on different anatomical and pathological explanations for such cranial nerve affection (Table 1).

A formal written consent was obtained from all cases to publish their medical history, laboratory results, and imaging for radiological as well as clinical lesions.

Case presentation

Patient 1

A 59-year-old female, with uncontrolled diabetes mellitus (DM), suffered COVID-19 in January 2021 with a

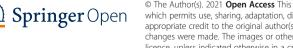

© The Author(s). 2021 Open Access This article is licensed under a Creative Commons Attribution 4.0 International License, which permits use, sharing, adaptation, distribution and reproduction in any medium or format, as long as you give appropriate credit to the original author(s) and the source, provide a link to the Creative Commons licence, and indicate if changes were made. The images or other third party material in this article are included in the article's Creative Commons licence, unless indicated otherwise in a credit line to the material. If material is not included in the article's Creative Commons licence and your intended use is not permitted by statutory regulation or exceeds the permitted use, you will need to obtain permission directly from the copyright holder. To view a copy of this licence, visit http://creativecommons.org/licenses/by/4.0/.

Neurology Department, Faculty of Medicine, Ain Shams University, 38 Abbasia, PO 11591, Cairo, Egypt

	i Jender	Gender Age Medical history	COVID-19 infection date	Time of presentation	Cranial nerves involved	Mucormycosis type (clinical Culture/pathology and radiological basis)	Culture/pathology	Fate
Patient F 1		59 DM	January 2021	21 days post a negative PCR 14 days since sinusitis	II, III, IV, V2, VI, VII	II, III, IV, V2, VI, Rhino-orbito-cerebral and VII cutaneous	Not obtained (died pre-operation)	Died
Patient M 2		80 DM, HTN, operated cancer colon, chronic renal impairment	April 2021 t	30 days post a negative PCR Incidental presentation of palatal blackish ulcer	=	Rhino-orbito-cerebral	Not obtained (discharged against medical will before procedure)	Alive
Patient M 3		73 DM, HTN, ISHD and cardiac stenting	April 2021	14 days post a negative PCR 10 days since sinusitis	III, IV, VI	Rhino-orbito-cerebral	Positive pathology going with mucormycosis	Alive with a lost eye
Patient M 4		59 DM, HTN	March 2021	10 days post a negative PCR 6 days since sinusitis	III, IV, VI	Rhino-orbito-cerebral	Positive culture (zygomycetes)	Alive

Table 1 Clinical characteristics of the cases

positive polymerase chain reaction (PCR) and was managed with broad spectrum antibiotics for bacterial pneumonia on top of viral pneumonitis and corticosteroids in a dose exceeding 90 mg per day.

The patient presented to the hospital 21 days post COVID-19 with 2 weeks duration of unilateral right facial swelling and deviation of angle of the mouth to the left, complete ophthalmoplegia, no perception of light, and ptosis along the right eye.

An elevated skin lesion with dark discoloration along the forehead and right cheek as well as decreased sensation along maxillary division of trigeminal nerve was noted (Fig. 1A).

PCR for COVID-19 was negative; complete blood count (CBC) showed moderate leukocytosis 17.4×10^3 /mm³ with relative neutrophilia 88% (range 35.0–80.0), absolute neutrophilia 15.31 (range 1.8–7.7) and relative lymphopenia 10.8% (range 18–44), C-reactive protein (CRP) 65 (negative < 6.0), glycated hemoglobin (HbA1C) 12, and serum sodium (Na) 131.4 mmol/L (range 136–145).

Magnetic resonance imaging (MRI) brain and magnetic resonance venography (MRV) with cavernous view as well as MRI orbit with contrast on a 1.5 Tesla super conductive system revealed diffuse enhancement mucosal thickening, along the right maxillary, ethmoidal, and frontal sinuses with occlusion of the right ostiomeatal complex, retro-orbital diffuse edema with faint enhancement, chronic small vessel disease, and intact venous system with no filling defects (Fig. 1B, C).

Direct ophthalmoscope revealed right dilated unreactive pupil, intact anterior segment, and pale disc with suspected retinal artery occlusion.

Dermatology consultation for the forehead lesion provisionally diagnosed it as cutaneous mucormycosis for true cut excision biopsy. Otolaryngology plan was to perform excision biopsy through endoscopic as well as external approach.

The patient was placed on broad spectrum antibiotics, and systemic amphotericin B was initiated. Yet, on the next day prior to the scheduled surgery, the patient

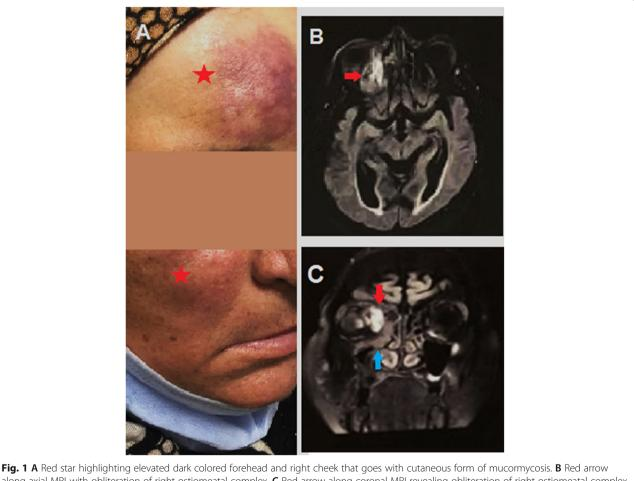

Fig. 1 A Red star highlighting elevated dark colored forehead and right cheek that goes with cutaneous form of mucormycosis. B Red arrow along axial MRI with obliteration of right ostiomeatal complex. C Red arrow along coronal MRI revealing obliteration of right ostiomeatal complex with infiltration of infection to the right orbital cavity. Blue arrow showing maxillary, ethmoid and frontal sinusitis all around the right orbital cavity

suddenly suffered a disturbance in conscious level with a Glasgow coma scale (GCS) 4/15 and was transferred to the intensive care unit (ICU) intubated and ventilated. Later on the same day, the patient died.

Patient 2

Patient 2 was an 80-year-old male, diabetic, hypertensive, with history of operated cancer colon in 2011 and chronic renal impairment. COVID-19 for this patient was in April 2021 for which he received corticosteroids. The patient presented 30 days later in May 2021 with hard palate sluggish ulcer 1 cm diameter, blackish, and painless not communicating with nasal cavity, with accompanied decrease in visual acuity in the right eye to the degree of seeing objects at 2 m.

PCR for COVID-19 was negative; CBC showed normal leukocyte count 8.2×10^3 /mm³ with relative neutrophilia 84.1% (range 40.0–80.0) and relative lymphopenia 6.7% (range 20–40), CRP 35 (negative < 6.0), HbA1C 9.5, serum creatinine 2.1, and Na 117 mmol/L (range 136–145).

MRI paranasal sinuses performed prior admission at 3 Tesla high field MRI unit revealed near pan sinusitis especially along bilateral frontal, ethmoidal, maxillary sinuses, and left sphenoid. Both ethmoid sinuses show predominantly fungal sinusitis with bacterial sinusitis, while the left maxillary show more bacterial but with fungal component. No abnormal extension of the inflammatory process towards the cavernous sinus regions was noted. Both orbits had normal appearance except for mild form of the left optic neuritis that needed post intravenous contrast study that was inapplicable secondary to renal impairment (Figs. 2 and 3).

The patient was planned for evacuation and drainage of the sinuses under general anesthesia after correcting his hyponatremia.

Broad spectrum antibiotics and systemic amphotericin B were administered. Steroid therapy for optic neuritis was considered yet not initiated upon relative request, and the patient was discharged against medical will.

Patient 3

A 73-year-old male patient, diabetic, hypertensive, with ischemic heart with coronary stenting, had COVID-19 infection in April 2021 for which he received dexamethasone 8 mg/2 ml ampoule for 7 days and third-generation cephalosporin.

Two weeks post COVID-19, the patient presented with headache, nasal congestion, complete left ophthalmoplegia, complete ptosis, and conjunctival chemosis (Fig. 4A).

PCR for COVID-19 was negative; CBC was normal, CRP 37.6 (negative < 6), HbA1C 9.5, and Na 127 mmol/ L (136–145).

Computed tomography (CT) of the paranasal sinuses without intravenous contrast revealed pan sinusitis much more evident along the left side with obliterated ostiomeatal complex, abnormal fatty stranding surrounding the distal left side optic nerve close to the optic foramen suspicious of orbital cellulitis (Fig. 4).

MRI orbit with contrast revealed diffuse enhancing mucosal thickening with internal fluid level and true diffusion restriction denoting acute sinusitis in the left

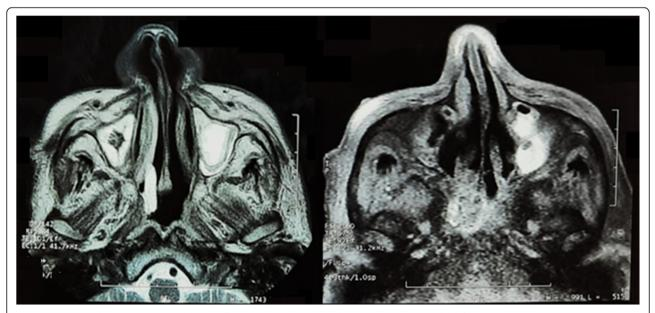

Fig. 2 Axial MRI without contrast along the maxillary sinus showing bilateral sinusitis yet more on the left side with hypo intense margins that goes radiologically with fungal infection with heavy metals deposition and hyper intense center that represents bacterial nature

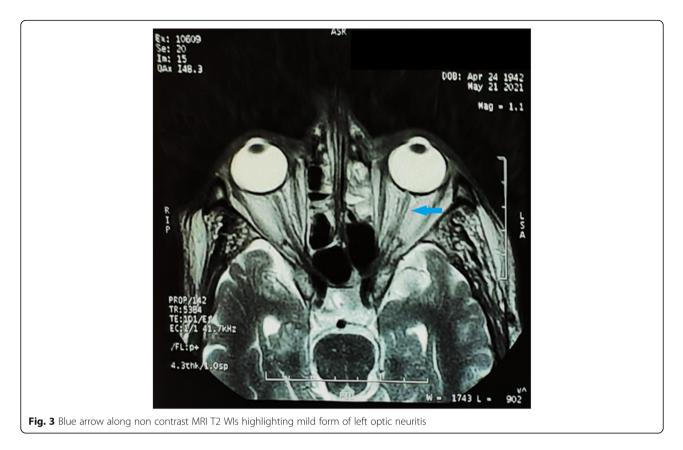

frontal, ethmoidal, and maxillary sinuses, with left orbital fat diffuse edema with faint enhancement confirming orbital cellulitis.

The patient was placed on systemic and topical eye antibiotics and systemic liposomal amphotericin B in a dose of 0.7 mg/kg intravenous once per day over 6 h for 14 days; drainage and biopsy for the sinuses was performed.

Postoperatively, the patient's headache improved, yet his eye motion was not regained.

Specimen for an excised infected polypoid lesion was sent for pathological assessment. Microscopic description was in favor of mucormycosis in which there was a partially ulcerated and partially hyperplastic respiratory epithelium. The subepithelial tissue was edematous, congested with dense mixed inflammatory cellular infiltrate rich in neutrophils. Foci of suppuration were seen, with few fungal hyphae, thick walled, non-septate and with irregular branching and occasionally at right angles.

Patient 4

Patient 4 was a 59-year-old male, with uncontrolled DM, and hypertensive, with history of COVID-19 in March 2021.

The patient presented with 6 days duration of right total ophthalmoplegia, ptosis, conjunctival chemosis, and proptosis (Fig. 5) and blackish discoloration of hard palate.

PCR for COVID-19 was negative; CBC showed moderate leukocytosis 15.3×10^3 /mm³ with relative neutrophilia 87.9% (range 40.0–80.0), absolute neutrophilia 13.4 (range 2.0–7.0), and relative lymphopenia 1.2% (range 1.0–3.0), erythrocyte sedimentation rate (ESR) 75 mm/h (range 2– 20), HbA1C 12.2, and Na 130 mmol/L (136–145).

CT paranasal sinuses revealed pan sinusitis along the right maxillary, ethmoidal, and frontal sinuses with obliteration of the ostiomeatal complex.

MRV cavernous view with contrast showed enhancement and filling defect.

A provisional diagnosis of rhino-cerebralmucormycosis and associated cavernous sinus thrombosis was considered, and the patient underwent complete drainage of the sinuses; the culture revealed growth of zygomycetes fungi as well as Klebsiella multiple-drug resistant (MDR).

The patient initiated full dose anticoagulant, systemic amphotericin B in a dose of 0.7 mg/kg intravenous once per day over 6 h for a total of 14 days and amikacin antibiotic based on maxillary sinus culture and sensitivity with an excellent recovery and no residual eye motion defect.

Discussion

COVID-19 infection does not stand only at the acute phase. It has consequences in patients who are either

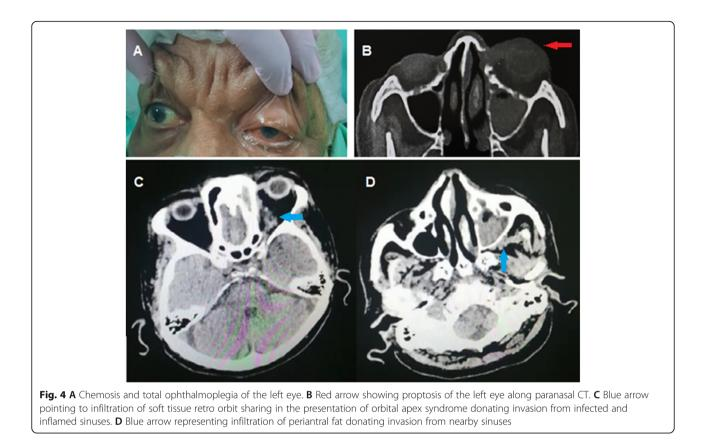

immunocompromised, with uncontrolled diabetes, and who are treated for long periods with high doses of steroids [4].

Opportunistic infection with fungi in nasal sinuses is rare, yet it is being reported nowadays in the COVID-19 pandemic [5]. Mucormycosis caused by mucormycetes

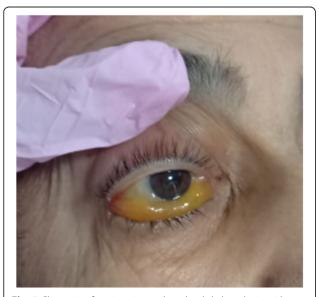

Fig. 5 Chemosis of conjunctiva and total ophthalmoplegia with ptosis elevated by the examiner's finger

molds has five forms based on site of spread being sinuses, orbital and brain (rhino-orbito-cerebral), pulmonary, gastrointestinal, cutaneous, and disseminated [4].

Mucormycosis is diagnosed through different approaches. According to centers for disease control and prevention (CDC), facial swelling, headache, nasal or sinus congestion, and blackish discoloration within nose or palate are a clinical diagnostic approach. Radiological diagnosis is reachable through CT or MRI, and laboratory diagnosis is obtainable either by culture or pathology [6–8].

Along this case series, we have collected 4 cases of post COVID-19 mucormycosis that were presented for suspicion of cavernous sinus thrombosis to neurology department of Ain Shams University Specialized hospital along the first 5 months of 2021 along the third wave of the pandemic.

Four cases in a 5-month duration encountered in a single hospital are considered a relative breakthrough in incidence of such type of rare opportunistic disease. In a retrospective study conducted in children's cancer hospital 57357 in Egypt along a decade from 2007 to 2017, only 45 cases developed mucormycosis [9]. Another study in 2010 by Zaki and Colleagues that was conducted at the same tertiary hospital where the current case series took place reported 10 cases within 12 months' duration [10].

In the 2010 study, only 2 (20%) cases had a sinus mucormycosis, while in the current case series, 100% of

Laboratory wise, besides the uncontrolled diabetes in the four patients which is considered a risk factor for compromised immunity, the four patients had hyponatremia as a baseline presentation. Low serum Na is a common finding in viral and bacterial infections and is reported in COVID-19 cases. Yet, for fungal infection, it is rarely described [11, 12].

Mucormycosis in the current study is represented from neurological prospective rather than pathological or surgical ones.

Three cases had total ophthalmoplegia, and only one of them was proven to have cavernous sinus thrombosis as a responsible cause for ophthalmoplegia, whereas the other 2 cases total ophthalmoplegia was secondary to direct spread or indirect inflammatory process involving the orbital cavity and causing orbital cellulitis.

Two cases had vision affection: one had a demyelinating signal along the optic nerve shown in non-contrast T2 WIs with a recommendation of post contrast study that was inapplicable secondary to renal impairment. The second patient had dilated unreactive pupil with a suspected retinal artery occlusion in direct ophthalmoscope.

Reduction in visual acuity in cases with mucormycosis is explainable on the basis of infarctions in blood vessels supplying retina or optic nerve, compression on the nerve along its course within cavernous sinus, or direct infection and necrosis [13, 14].

Isolated optic neuritis or retro-bulbar optic neuropathy is infrequently reported with mucormycosis. In the current case series, patient 2 was a probable mucormycosis case based on the European Organization for Research and Treatment of Cancer and Mycoses Study Group (EORTC/MSC) with clinical and radiological signs going with optic neuritis that was a result of inflammatory response rather than direct invasion rather than the one reported by Kahloun and colleagues [15].

Prognosis in mucormycosis is poor secondary to the nature of such opportunistic angioinvasive fungal infection that affects immunocompromised patients with uncontrolled diabetes which is a common risk factor in most cases, besides the delay in presentation to emergency units.

Patient 1 in the current series presented to hospital following 2 weeks duration with cutaneous as well as sinus suspicion of post COVID-19 fungal infection and II, III, IV, V2, and VI cranial nerve affection representing what is termed orbital apex syndrome, besides lower motor neuron facial on top of the swollen face and forehead. The next day and prior to the scheduled operation, the patient suddenly deteriorated and died.

Delayed presentation and combined cutaneous as well as rhino-orbito-cerebral types may rationalize aggressiveness of infection and fatality in such case.

This highlights the importance of time in seeking medical care in such cases, as the other three cases sought medical advice in an earlier course and only one case was left with a lost eye as a lifelong consequence.

A 25% mortality in this collected case series of 5 months is considered high if compared to 10% in 10 cases along Zaki and colleagues' 12 months duration case series [10].

Conclusion

Mucormycosis is a rare and occasionally fatal opportunistic infection that affects immunocompromised patients. Most patients who encounter mucormycosis are diabetic with uncontrolled diabetes.

In the COVID-19 era, the rate of mucormycosis seems to be increasing, and the earlier the presentation to hospitals, the better the outcome.

A standard dose recommended by the World Health Organization based on the RECOVERY trial that is 6 mg of dexamethasone once daily for no more than 7-10 days should be strictly adhered to and lower doses should be considered in immunocompromised or diabetic patients.

Abbreviations

SARS-CoV-2: Severe acute respiratory syndrome coronavirus 2; COVID-19: Coronavirus disease of the year 2019; DM: Diabetes mellitus; PCR: Polymerase chain reaction; CBC: Complete blood count; CRP: C-reactive protein; HbA1C: Glycated hemoglobin; Na: Sodium; MRI: Magnetic resonance imaging; MRV: Magnetic resonance venography; GCS: Glasgow coma scale; ICU: Intensive care unit; CT: Computed tomography; ESR: Erythrocyte sedimentation rate; MDR: Multiple drug resistant; CDC: Centers for Disease Control and Prevention; EORTC/MSC: European organization for research and treatment of cancer and mycoses study group

Acknowledgements

Not applicable

Authors' contributions

All authors have read and approved the manuscript. TR: concept behind the work, drafting the manuscript, collecting the cases, analyzing cases' investigations. EH: concept behind the work, revision of the manuscript.

Funding

No funds were received to fulfill this work.

Availability of data and materials

The corresponding author takes full responsibility for the data, has full access to all of the data, and has the right to publish any and all data separate and apart from any sponsor.

Declarations

Competing interest

The authors declare that there is no competing interest.

Ethics approval and consent to participate

All procedures performed in the study were in accordance with the ethical standards of the Faculty of Medicine, Ain Shams University Research and Ethical Committee, and with the 1964 Helsinki declaration and its later

amendments or comparable ethical standards. An approval from the local ethical committee of faculty of medicine Ain Shams University was approved.

Consent for publication

Written informed consent was obtained from participants or next of kin for publication of this case series and accompanying images. We obtained approval from research ethics committee on April 2020.

Received: 1 June 2021 Accepted: 13 July 2021 Published online: 26 July 2021

References

- Roushdy T, Hamid E. A review on SARS-CoV-2 and stroke pathogenesis and outcome. Egypt J Neurol Psychiatr Neurosurg. 2021;57(1):63. https://doi. org/10.1186/s41983-021-00319-y.
- Meinhardt J, Radke J, Dittmayer C, Franz J, Thomas C, Mothes R, et al. Olfactory transmucosal SARS-CoV-2 invasion as a port of central nervous system entry in individuals with COVID-19. Nat Neurosci. 2021;24(2):168–75. https://doi.org/10.1038/s41593-020-00758-5.
- Aziz M, Goyal H, Haghbin H, Lee-Smith WM, Gajendran M, Perisetti A. The association of "loss of smell" to COVID-19: a systematic review and metaanalysis. Am J Med Sci. 2021;361(2):216–25. https://doi.org/10.1016/j.amjms.2 020.09.017.
- Ribes JA, Vanover-Sams CL, Baker DJ. Zygomycetes in human disease. Clin Microbiol Rev. 2000;13(2):236–301. https://doi.org/10.1128/CMR.13.2.236.
- Dyer O. Covid-19: India sees record deaths as "black fungus" spreads fear. BMJ. 2021;373:n1238. https://doi.org/10.1136/bmj.n1238.
- Centers for Disease Control and Prevention, National Center for Emerging and Zoonotic Infectious Diseases (NCEZID), Division of Foodborne, Waterborne, and Environmental Diseases (DFWED): symptoms of mucormycosis, January 14, 2021. https://www.cdc.gov/fungal/diseases/ mucormycosis/symptoms.html.
- Herrera DA, Dublin AB, Ormsby EL, Aminpour S, Howell LP. Imaging findings of rhinocerebral mucormycosis. Skull Base. 2009;19(2):117–25. https://doi. org/10.1055/s-0028-1096209.
- Therakathu J, Prabhu S, Irodi A, Sudhakar SV, Yadav VK, Rupa V. Imaging features of rhinocerebral mucormycosis: a study of 43 patients. Egypt J Radiol Nucl Med. 2018;49(2):447-52. https://doi.org/10.1016/j.ejrnm.2018.01. 001.
- Madney Y, Khedr R, Ahmed N, El-Mahallawy H, Youssef A, Taha H, et al. Overview and outcome of mucormycosis among children with cancer: report from the Children's Cancer Hospital Egypt. Mycoses. 2019;62(11):984– 9. https://doi.org/10.1111/myc.12915.
- Zaki SM, Elkholy IM, Elkady NA, Abdel-Ghany K. Mucormycosis in Cairo, Egypt: review of 10 reported cases. Med Mycol. 2014;52(1):73–80. https://doi. org/10.3109/13693786.2013.809629.
- Kashef Hamadani BH, Franco-Paredes C, McCollister B, Shapiro L, Beckham JD, Henao-Martínez AF. Cryptococcosis and cryptococcal meningitis: new predictors and clinical outcomes at a United States academic medical centre. Mycoses. 2018;61(5):314–20. https://doi.org/10.1111/myc.12742.
- Królicka AL, Kruczkowska A, Krajewska M, Kusztal MA. Hyponatremia in infectious diseases-a literature review. Int J Environ Res Public Health. 2020; 17(15):5320. https://doi.org/10.3390/ijerph17155320.
- Sano T, Kobayashi Z, Takaoka K, Ota K, Onishi I, lizuka M, et al. Retrobulbar optic neuropathy associated with sphenoid sinus mucormycosis. Neurol Clin Neurosci. 2018 Sep;6(5):146–7. https://doi.org/10.1111/ncn3.12216.
- Alsuhaibani AH, Al-Thubaiti G, Al Badr FB. Optic nerve thickening and infarction as the first evidence of orbital involvement with mucormycosis. Middle East Afr J Ophthalmol. 2012;19(3):340–2. https://doi.org/10.4103/ 0974-9233.97957.
- Kahloun R, Abroug N, Ksiaa I, Mahmoud A, Zeghidi H, Zaouali S, et al. Infectious optic neuropathies: a clinical update. Eye Brain. 2015;7:59–81. https://doi.org/10.2147/EB.S69173.

Publisher's Note

Springer Nature remains neutral with regard to jurisdictional claims in published maps and institutional affiliations.

Submit your manuscript to a SpringerOpen[®] journal and benefit from:

- Convenient online submission
- ► Rigorous peer review
- Open access: articles freely available online
- High visibility within the field
- Retaining the copyright to your article

Submit your next manuscript at > springeropen.com