

ORIGINAL ARTICLE

Evolution of bisphosphonate-related osteonecrosis of the jaw in patients with multiple myeloma and Waldenstrom's macroglobulinemia: a retrospective multicentric study

A Andriani, MT Petrucci, T Caravita, M Montanaro, N Villivà, A Levi, A Siniscalchi, V Bongarzoni, F Pisani, M De Muro, U Coppetelli, G Avvisati, A Zullo, A Agrillo and D Gaglioti on behalf of GIMEMA: gruppo laziale MIELOMA MULTIPLIO

Bisphosphonates (BPs) are used intravenously to treat cancer-related conditions for the prevention of pathological fractures. Osteonecrosis of the jaw (BRONJ) is a rare complication reported in 4–15% of patients. We studied, retrospectively, 55 patients with multiple myeloma or Waldenstrom's macroglobulinemia followed up from different haematological departments who developed BRONJ. All patients were treated with BPs for bone lesions and/or fractures. The most common trigger for BRONJ was dental alveolar surgery. After a median observation of 26 months, no death caused by BRONJ complication was reported. In all, 51 patients were treated with antibiotic therapy, and in 6 patients, this was performed in association with surgical debridement of necrotic bone, in 16 with hyperbaric O₂ therapy/ozonotherapy and curettage and in 12 with sequestrectomy and O₂/hyperbaric therapy. Complete response was observed in 20 cases, partial response in 21, unchanged in 9 and worsening in 3. The association of surgical treatment with antibiotic therapy seems to be more effective in eradicating the necrotic bone than antibiotic treatment alone. O₂ hyperbaric/ozonotherapy is a very effective treatment. The cumulative dosage of BPs is important for the evolution of BRONJ. Because the most common trigger for BRONJ was dental extractions, all patients, before BP treatment, must achieve an optimal periodontal health.

Blood Cancer Journal (2012) 2, e62; doi:10.1038/bcj.2012.9; published online 23 March 2012

Keywords: bisphosphonate; osteonecrosis; pamidronate; zoledronate; multiple myeloma

INTRODUCTION

Bisphosphonates (BPs) have been mainly used in onco-haematology for the treatment of patients with solid tumour and bone metastasis such as lung, breast and prostate cancer.^{1,2} They are also prescribed for patients with hypercalcaemia, multiple myeloma (MM), Waldenstrom's macroglobulinemia (WM), as well as for osteoporosis and Paget's disease.^{3–6} Among the different BPs, the most widely used BPs in oncology and haematology are pamidronate and zoledronic acid.⁷ At the cell level, BPs act by blocking osteoclast function in several ways: inhibiting the osteoclast formation from monocytes,⁸ reducing osteoclasts' life cycle⁹ and inhibiting the osteoclastic activity on the bone surface.¹⁰ At the molecular level, BPs are deemed to modulate osteoclast function, interacting with a surface cell receptor or with an intracellular enzyme.¹¹ Considering that they are not metabolised for long, they are internalized in the osteoclasts, causing their death (osteoclast apoptosis).¹² In addition to the anti-reabsorption effect on the bone, an anti-angiogenetic effect on animals has been recently described.¹³ BPs can inhibit the endothelial cell function both *in vivo* and *in vitro*.¹⁴ The cells treated with BPs have shown a decreased proliferation capability, an increased apoptosis degree and a reduced capillary vessel formation.^{15,16} Other effects are immunomodulating and antineoplastic.^{17,18} As adverse effects, BP treatment produces flu-like symptoms, fatigue, gastrointestinal disorders, anaemia, dyspnoea and oedemas.¹⁹ Oral and oesophageal mucosal ulcerations were also observed.^{20,21} In 2003, following the clinical observations by Marx and Stern,²² a possible implication of BPs in the development of maxillary osteonecrosis

was postulated. Later, this hypothesis was also supported by several authors who highlighted a strong correlation between intra-oral bone necrosis and BP treatment, especially after tooth avulsion or other oral cavity surgeries.^{23–26} This problem has been described in neoplastic and non-neoplastic diseases during long-term treatment with BPs with an incidence between 4 and 15% as reported in different papers.²⁴ The most common clinical finding is an area of ulcerated mucosa and an exposed devitalized bone.²⁷ The exposed bone surface is irregular, and the surrounding soft tissue is often inflamed for secondary mucosal infection and is painful.^{28–30}

The treatment objectives for patients with BP-related osteonecrosis of the jaw (BRONJ) are to eliminate pain, control infection of the soft and hard tissue, minimize the progression of bone necrosis and eliminate exposed bone.¹⁹

The aim of this retrospective multicentric study is to describe the clinical aspects and the evolution of the osteonecrotic lesions in MM and WM patients treated with BPs and followed up for more than 6 years.

PATIENTS AND METHODS

We studied retrospectively 55 patients with MM or WM followed up at 10 haematological departments of our region from January 2003 to January 2009. Radiological investigations and biopsies were performed to confirm clinical diagnosis of BRONJ. Clinical diagnosis was based on the following criteria: exposed or necrotic bone of maxilla or mandible with or without pain, evidence of regional soft-tissue inflammatory swelling or infection,

Table 1. Characteristics of the population studied

<i>Patients 55</i>	
16 Males; 39 females	
Median age 72 years (range 56–95)	
<i>Immunoglobulin isotype</i>	
IgG-k	25 patients
IgG-λ	6 patients
IgA-k	12 patients
IgA-λ	3 patients
MM-k	3 patients
MM-λ	1 patient
WM IgM-k	5 patients
<i>Type of Bisphosphonate used</i>	
Pamidronate	1 patient (1.8%)
Zoledronic acid	36 patients (65.5%)
Pamidronate/Zoledronic acid	18 patients (32.7%)
<i>Mean cumulative dose</i>	
Pamidronate	2.022 mg (range 90–6.750 mg)
Zoledronic acid	84 mg (range 4–256 mg)

Table 2. Site and trigger of ONJ

<i>SITE of ONJ</i>	
Mandible	29 patients (52.7%)
Mandible and maxilla	4 patients (7.3%)
Maxilla	22 patients (40%)
<i>Trigger for ONJ</i>	
Dentoalveolar surgery (including extractions)	43 patients (78.4%)
Dental implant placement	3 patients (5.4%)
Periodontal disease	5 patients (9%)
Dental prosthesis	3 patients (5.4%)
No trigger	1 patient (1.8%)

exposed bone with pathological fracture with pain, swelling or cutaneous fistula. All patients, but two, were on chemotherapy; none of them was previously irradiated in the head and neck region or had evidence of MM bone disease in the jaw. Patients characteristics are summarized in Table 1; the female/male ratio > 2 is noteworthy.

Anatomic localization of the BRONJ was as follows: mandible in 29 patients (52.7%), maxilla in 22 patients (40%) and mandible and maxilla in 4 cases (7.3%). The most common trigger for BRONJ was dental-alveolar surgery, including extractions (43 patients, 78.4%), dental implant placement (3 patients, 5.4%), periodontal disease (5 patients, 9%) and dental prosthesis (3 patients, 5.4%); apparently, only 1 patient (1.8%) developed BRONJ spontaneously (Table 2). The staging of BRONJ according to the algorithm described by Ruggiero *et al.*¹⁹ was as follows: 4/55 patients (7.3%) had stage 1 BRONJ, 46 patients (83.8%) had stage 2 BRONJ and 5 patients (9%) had stage 3 BRONJ. Once BRONJ was diagnosed, all patients discontinued BP therapy. At the time of diagnosis, 12 patients were in remission of the haematological disease (according to the classification of the International Myeloma working group),²⁸ whereas the others were in disease plateau or progression.

According to the clinical BRONJ presentation, patients were treated with different approaches.

A group of patients received only antibiotic therapy, broad spectrum or more specific according to culture antibiogram, in association with local treatment with benzidamine (that is, quinolone or penicillin plus metronidazole). A second group received antibiotic therapy in association with local washes and surgical debridement of necrotic bone. Another group received antibiotic therapy, O₂ hyperbaric/ozonotherapy with or without surgical debridement and the last group underwent sequestrectomy (surgical removal of a fragment of dead bone that has separated from

Table 3. Treatment and response

<i>Type of treatment</i>	
Antibiotic only	19 patients
Antibiotic+curettage	6 patients
Antibiotic+hyperbaricO ₂ / Ozonotherapy+curettage	16 patients
Antibiotic+hyperbaricO ₂ / Ozonotherapy+sequestrectomy	12 patients
No treatment	2 patients
<i>Overall response to treatment</i>	
Resolution	20 patients (36.4%)
Improvement	21 patients (38.2%)
No change	9 patients (16%)
Progression	3 patients (0.05%)
Not evaluable	2 patients (3.6%)

healthy tissue as a result of disease) or partial ostectomy. Ozonotherapy was performed as described from Petrucci *et al.*⁵ Infact, hyperbaric O₂ therapy, by locally increasing the O₂ content of the blood, produces a significant reduction in the risk of wound infection.³¹

In 19 patients (34.5%), antibiotic therapy was the only treatment used. Two patients (4%) refused therapy. Six patients (11%) received antibiotic therapy in association with surgical debridement of necrotic bone. Sixteen patients (29%) were treated with antibiotic therapy in combination with ozonotherapy and surgical debridement; 12 patients (22%) required sequestrectomy in association with antibiotic and O₂/hyperbaric therapy (Table 3).

Statistical analysis

Statistical comparisons among subgroups were carried out using the Chi-squared test with Yates' correction for small numbers and Student's *t*-test as appropriate. A stepwise discriminant regression analysis was performed. The individually tested dependent variables included the following: cure and amelioration of BRONJ and other clinical data. Independent variables included sex, site of BRONJ, type of monoclonal gammopathy, type of BP used and eventually the sequence, total dosage of BP, type of treatment if medical, surgeon or both, with or without O₂ therapy. A cut-off for dosage of zoledronic acid was chosen at a total dose of 80, 100, 110, 120 and 130 mg, considering the distribution of the success rates at progressive values of these variables. The odds ratio and relative 95% confidence interval were also calculated. Differences were considered significant at a 5% probability level.

RESULTS

After < 12 months from the start of the treatment with BPs BRONJ was observed in 10 patients (18%); after 12–24 months in 16 patients (29%); between 24 and 36 months in 10 patients (18%); between 36 and 48 months in 4 patients; and after > 48 months in 15 patients (Figure 1).

After a median observation time of 28 months (range 4–110 months), no deaths for BRONJ complication were reported. An intact mucosa was observed in 20 patients (37.7%), 21 patients (39.6%) still had an intra-oral lesion with improving secondary infection and pain, the clinical finding was unchanged in 9 patients (16.3%) and 3 patients (5.4%) developed extra-oral fistula and fracture due to extensive osteonecrosis with fracture. Two female patients were not evaluable: one refused any treatment and the other was lost at follow-up. From our data, we found that conservative treatment should be used because it can assure a good quality of life for these patients. Table 4 summarizes the response type obtained with the different proposed treatment.

From the data, it appears that the combination of atb + curettage/sequestrectomy is able to obtain a complete resolution of the BRONJ in > 40–60% and > 60% patients, respectively.

A statistical analysis performed considering the percentage of response (resolution, improvement and stabilization/failure) between the two groups of patient treated with or without O₂

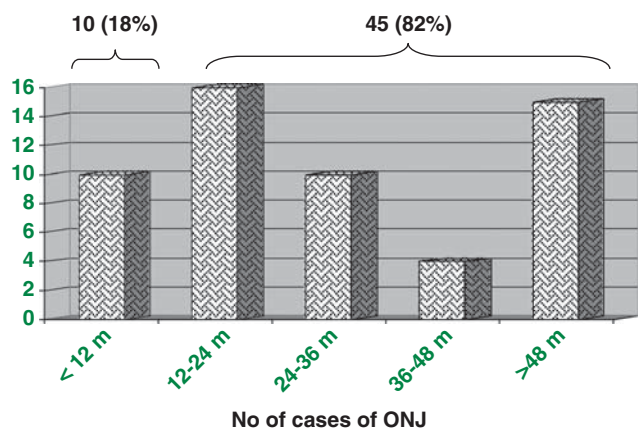

Figure 1. The number of cases of BRONJ observed during follow-up (months) after the start of BPs: total number of events 55 cases.

Table 4. Response to different treatments in 53 patients^a

	Total patients	Resolution	Improvement	No change/ progression
Antibiotic (Abt) only	19	2 (10.5%)	10 (52.6%)	7 (36.9%)
Abt+Curettage	22	10 (45.5%)	9 (40.9%)	3 (13.6%)
Abt+Sequestrectomy	12	8 (66.6%)	2 (16.7%)	2 (16.7%)
O ₂ hyperbaric/ozonotherapy	27	12 (44.4%)	13 (48.2%)	2 (7.4%)
No O ₂ hyperbaric/ozonotherapy	26	8 (30.8%)	8 (30.8%)	10 (38.4%)

^aTwo pts were not evaluable: one refused treatment and one was lost to follow-up.

therapy /ozonotherapy (27 patients, 50.9% vs 26 patients, 49.1%) showed a significant difference ($P < 0.007$) in favour of the group treated with O₂ therapy/ozonotherapy (Table 5).

Univariate and multivariate analyses were performed to find the different influence of some factors on the evolution of BRONJ: type and total dosage of BPs (80, 100, 110, 120 and 130 mg of zoledronic acid), sex and trigger; none of these factors showed a statistical difference (Table 5). Otherwise, with the Z-test for trend, between the number of patients who reached a resolution of BRONJ, we found a statistical difference in the group treated with low dose of zoledronic acid (Figure 2).

DISCUSSION AND CONCLUSION

BP treatment is generally considered as supportive treatment in neoplastic disease metastasizing to bone. In a large number of trials the efficacy of these drugs, as reduction in pathologic fractures,¹⁹ bone lesions progression has been reported and advantage in progressive free survival and overall survival²⁶ is reported. The complex mechanisms of action of BPs are under investigation, and not all activities are well known. In our retrospective analysis, we have selected a homogeneous population with MM and WM treated in different haematological departments. Because of their clinical characteristics, MM patients are the best candidates to be treated with BPs. However, because of the prolonged time of BP treatment in MM patients, the BRONJ has been observed more frequently.³² Despite this, no prospective randomized trials have been designed to clearly define the etiopathology of this complication. The other in our retrospective study, we confirm that the incidence of this complication is between 4 and 15%, and an important factor for BRONJ is the cumulative dosage of BPs received. In the majority of the cases, BRONJ is associated with surgical intervention in the bone of

Table 5. Univariate analysis for the following values

Variables	Responders	Not responders	P-value
Sex			
Males	29	8	0.20
Female	11	5	
O₂ therapy			
Yes	25	2	0.007
Not	16	10	
Localization			
Superior maxilla	18	4	0.20
Inferior maxilla	20	7	
Teeth extraction			
Yes	28	7	0.20
Not	13	5	
Total dosage of bisphosphonate			
< 80 mg	19	5	0.24
> 80 mg	22	7	
< 100 mg	24	5	0.10
> 100 mg	16	8	
< 110 mg	29	6	0.14
> 110 mg	12	6	
< 120 mg	34	8	0.10
> 120 mg	7	4	
< 130 mg	35	8	0.10
> 130 mg	6	4	
Bisphosphonate			
Zoledronic acid	26	9	0.20
Zoledronic acid plus pamidronate	14	3	

As considering the percentage of response (resolution, improvement and stabilization/failure) between the two groups of patient treated with or without O₂ therapy/ozonotherapy, there is a significance difference ($P < 0.007$) in the group treated with O₂ therapy/ozonotherapy.

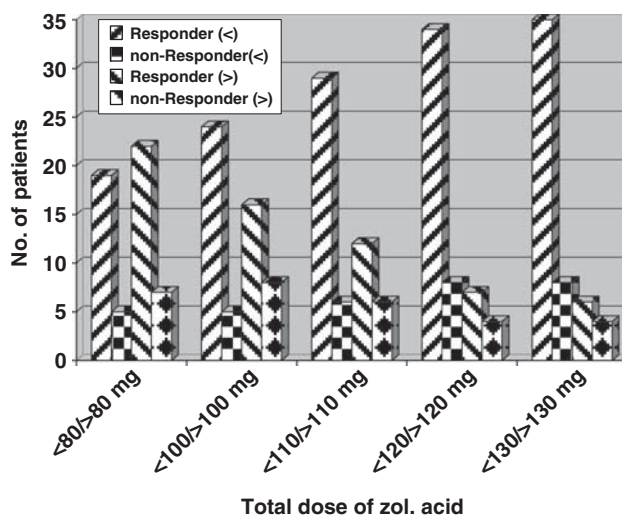

Figure 2. Probability of resolution or improvement of BRONJ at different cut-offs of total dosage of zoledronic acid administration (<80 vs >80 mg; <100 vs >100 mg; <110 vs >110 mg; <120 vs >120 mg; and <130 vs >130 mg).

the jaw. In our study, with the longitudinal clinical follow-up of 28 months (range 4–110 months), we demonstrated that the majority of the patients reached the remission of the BRONJ with

conservative treatment and that only in 21.8% of cases surgical treatment and sequestrectomy was necessary (12/53 patients). At the moment, we do not know which is the best treatment for this complication. In our experience, we find that antibiotic treatment is insufficient to reach a resolution but can obtain exclusively a containment of the disease; only 10.5% of patients with BRONJ reached complete response with only antibiotics. If necessary, debridement and sequestrectomy assure most efficacy (45.5% and 66.6% of resolution, respectively). In addition, our data show that O₂ hyperbaric/ozonotherapy is very active in the treatment, because 44.4% of patients obtain complete resolution of BRONJ in comparison with 30.8% of patients who did not perform this procedure. In only 7.4% of patients not treated with O₂ hyperbaric/ozonotherapy no change or progression of the lesion was seen. These data underline the need for the prevention of the BRONJ.³³

It is important to evaluate oral situation before and during BP treatment. A dental examination with preventive dentistry must be performed before starting therapy, and some cautions must be used if dental problems appear during therapy. The use of antibiotics for germ eradication, the indication to avoid tooth removal and dental implants and the implementation of non-surgical control of periodontal disease are universally recognized. Treatment and time of BP therapy must be decided in single patients, because only with personalized schedules we can reduce or avoid this complication. The treatment should be used not > 1–2 years. Antibiotic treatment should be used immediately when the diagnosis is suspected, and conservative surgical approach must be used if necessary. Although BRONJ is a late complication of the use of BPs, this complication interferes with the quality of life of the patients but not on survival, because no death was observed to be due to infective complications during prolonging treatment for MM. The use of new guidelines with the purpose to prevent BRONJ seems to reduce the risk of appearance of this complication.

CONFLICT OF INTEREST

The authors declare no conflict of interest.

REFERENCES

- Brown JE, Coleman RE. The role of bisphosphonates in breast cancer: the present and future role of bisphosphonates in the management of patients with breast cancer. *Breast Cancer Res* 2002; **4**: 24–29.
- Aapro M, Abrahamsson PA, Body JJ, Coleman RE, Colomer R, Costa L et al. Guidance on the use of bisphosphonates in solid tumours: recommendations of an expert panel. *Ann Oncol* 2008; **19**: 420–432.
- Donath J, Krasznai M, Fornet B, Gergely Jr P, Poor G. Effect of bisphosphonate in patient with Paget's disease of the skull. *Rheumatology* 2004; **43**: 89–94.
- Bone HG, Hosking D, Devogelaer JD, Tucci JR, Emkey RD, Tonino RP. Ten Years' Experience with Alendronate for Osteoporosis in Postmenopausal Women. *N Engl J Med* 2004; **350**: 1189–1199.
- Zojer N, Keck AV, Pecherstorfer M. Comparative Tolerability of Drug Therapies for Hypercalcaemia of Malignancy. *Drug Saf* 1999; **5**: 389–406.
- Terpos E, Sezer O, Croucher PJ, García-Sanz R, Boccadoro M, San Miguel J et al. The use of bisphosphonates in multiple myeloma: recommendations of an expert panel on behalf of the European Myeloma Network. *Ann Oncol* 2009; **20**: 1303–1317.
- Mehrotra B, Ruggiero S. Bisphosphonate complications including osteonecrosis of the jaw. *Hematology Am Soc Hematol Educ Program* 2006; **515**: 356–360.
- Rogers MJ, Gordon S, Benford HL, Coxon FP, Luckman SP, Monkkonen J et al. Cellular and molecular mechanisms of action of bisphosphonates. *Cancer* 88; **12**: 2961–2978.
- Suzuki K, Takeyama S, Sakai Y, Yamada S, Shinoda H. Current Topics in Pharmacological Research on Bone Metabolism: Inhibitory Effects of Bisphosphonates on the Differentiation and Activity of Osteoclasts. *J Pharmacol Sci* 2006; **100**: 189–194.
- Suzuki K, Takeyama S, Kikuchi T, Yamada S, Sodek J, Shinoda H. Osteoclast Responses to Lipopolysaccharide, Parathyroid Hormone and Bisphosphonates in Neonatal Murine Calvaria Analyzed by Laser Scanning Confocal Microscopy. *J Histochem Cytochem* 2005; **53**: 1525–1537.
- Vitte C, Fleisch H, Guenther HL. Bisphosphonates induce osteoblasts to secrete an inhibitor of osteoclast-mediated resorption. *Endocrinology* 1996; **137**: 2324–2333.
- Ito M, Amizuka N, Nakajima T, Ozawa H. Ultrastructural and cytochemical studies on cell death of osteoclasts induced by bisphosphonate treatment. *Bone* 1999; **25**: 447–452.
- Vincenzi B, Santini D, Dicuonzo G, Battistoni F, Gavasci M, La Cesa A et al. Zoledronic acid-related angiogenesis modifications and survival in advanced breast cancer patients. *J Interferon Cytokine Res* 2005; **25**: 144–151.
- Delibas T, Altundag K, Kanlioglu Y. Why osteonecrosis of the jaw after bisphosphonate treatment is more frequent in multiple myeloma than in solid tumors. *J Oral Maxillofac Surg* 2006; **64**: 995–996.
- Plotkin LI, Weinstein RS, Parfitt AM, Roberson PK, Manolagas SC, Bellido T. Prevention of osteocyte and osteoblast apoptosis by bisphosphonates and calcitonin. *J Clin Invest* 1999; **104**: 1363–1374.
- Wood J, Bonjean K, Ruetz S, Bellahcene A, Devy L, Foidart JM et al. Novel antiangiogenic effects of the bisphosphonates compound zoledronic acid. *J Pharmacol Exp Ther* 2002; **32**: 1055–1061.
- Santini D, Vespasiani Gentilucci U, Vincenzi B, Picardi A, Vasaturo F, La Cesa A et al. The antineoplastic role of bisphosphonates: from basic research to clinical evidence. *Ann Oncol* 2003; **14**: 1468–1476.
- Mariani S, Muraro M, Pantaleoni F, Fiore F, Nuschak B, Peola S et al. Effector gamma delta T cells and tumor cells as immune targets of zoledronic acid in multiple myeloma. *Leukemia* 2005; **19**: 664–670.
- Ruggiero SL, Dodson TB, Assael LA, Landesberg R, Marx RE, Mehrotra B. American Association of Oral and Maxillofacial Surgeons position paper on bisphosphonate-related osteonecrosis of the jaws-2009 update. *J Oral Maxillofacial surg* 2009; **67**: 2–12.
- Gonzalez- Moles MA, Bagan-Sebastian JV. Alendronate-related oral mucosa ulcerations. *J Oral Pathol Med* 2000; **29**: 514–518.
- Demerjian N, Bolla G, Spreux A. Severe oral ulcerations induced by alendronate. *Clin Rheumatol* 1999; **18**: 349–350.
- Marx RE, Stern D eds). *Oral and Maxillofacial Pathology: A Rationale for Treatment*. Quintessence Publishing: Hanover Park, IL, 2002.
- Montefusco V, Gay F, Spina F, Miceli R, Maniezzo M, Teresa Ambrosini M et al. Antibiotic prophylaxis before dental procedures may reduce the incidence of osteonecrosis of the jaw in patients with multiple myeloma treated with bisphosphonates. *Leuk Lymphoma* 2008; **49**: 2156–2162.
- Bamias A, Kastiris E, Bamia C, Mouloupoulos LA, Melakopoulos I, Bozas G et al. Osteonecrosis of the jaw in cancer after treatment with bisphosphonates: incidence and risk factors. *J Clin Oncol* 2005; **23**: 8580–8587.
- Ripamonti CI, Maniezzo M, Campa T, Fagnoni E, Brunelli C, Saibene G et al. Decreased occurrence of osteonecrosis of the jaw after implementation of dental preventive measures in solid tumour patients with bone metastases treated with bisphosphonates. The experience of the National Cancer Institute of Milan. *Ann Oncol* 2009; **20**: 137–145.
- Pozzi S, Marcheselli R, Sacchi S, Baldini L, Angrilli F, Pennese E et al. Bisphosphonate-associated osteonecrosis of the jaw: a review of 35 cases and an evaluation of its frequency in multiple myeloma patients. Gruppo Italiano Studio Linfomi. *Leuk Lymphoma* 2007; **48**: 56–64.
- The International Myeloma Working group. International uniform response criteria for multiple myeloma. *Leukemia* 2007; **10**: 1–7.
- La Verde N, Bareggi C, Garassino M, Borgonovo K, Sburlati P, Pedretti D et al. Osteonecrosis of the jaw (ONJ) in cancer patients treated with bisphosphonates: how the knowledge of a phenomenon can change its evolution. *Support Care Cancer* 2008; **16**: 1311–1315.
- Badros A, Terpos E, Katodritou E, Goloubeva O, Kastiris E, Verrou E et al. Natural history of osteonecrosis of the jaw in patients with multiple myeloma. *J Clin Oncol* 2008; **26**: 5904–5909.
- Zervas K, Verrou E, Teleioudis Z, Vahsevanos K, Banti A, Mihou D et al. Incidence, risk factors and management of osteonecrosis of the jaw in patients with multiple myeloma: a single centre experience in 303 patients. *Br J Haematol* 2006; **134**: 620–623.
- Petrucchi MT, Gallucci C, Agrillo A, Mustazza MC, Foà R. Role of ozone therapy in the treatment of osteonecrosis of the jaws in multiple myeloma patients. *Haematologica* 2007; **92**: 1289–1290.
- Gertz MA, Koka S. The dilemma of jaw osteonecrosis in patients with multiple myeloma. *Leuk Lymphoma* 2008; **49**: 2037–2039.
- Belda FJ, Aguilera L, García de la Asunción J, Alberti J, Vicente R, Ferrández L et al. Spanish Reduccion de la Tasa de Infeccion Quirurgica Group. Supplemental perioperative oxygen and the risk of surgical wound infection: a randomized controlled trial. *JAMA* 2005; **294**: 2035–2042.



This work is licensed under the Creative Commons Attribution-NonCommercial-No Derivative Works 3.0 Unported License. To view a copy of this license, visit <http://creativecommons.org/licenses/by-nc-nd/3.0/>