ORIGINAL RESEARCH

Integrative clinical and biopathology analyses to understand the clinical heterogeneity of infantile rhabdomyosarcoma: A report from the French MMT committee

Thibault Butel ¹ Marie Karanian ^{2,3} Gaelle Pierron ⁴ Daniel Orbach ⁵
Dominique Ranchere ^{2,3} Nathalie Cozic ⁶ Louise Galmiche ⁷ Aurore Coulomb ⁸
Nadège Corradini $^9 \mid ext{ Brigitte Lacour}^{10,11} \mid ext{Stéphanie Proust}^{12} \mid ext{Florent Guerin}^{13} \mid$
Hélène Boutroux ¹⁴ Angélique Rome ¹⁵ Ludovic Mansuy ¹⁶ Cécile Vérité ¹⁷
Anne-Sophie Defachelles ¹⁸ Franck Tirode ¹⁹ Veronique Minard-Colin ¹

Correspondence

Veronique Minard-Colin, Department of Pediatric and Adolescent Oncology, Gustave Roussy (GR), 114 rue Edouard Vaillant 94800 Villejuif, France.

Email: veronique.minard@gustaveroussy.fr

Abstract

Background: Rhabdomyosarcoma (RMS) in infants is a particular entity with various clinical presentations and outcomes. To better understand the clinical heterogeneity of RMS in infants, an integrative clinical, histological, and molecular analysis was performed.

Thibault Butel and Marie Karanian contributed equally to this study and share first authorship.

This is an open access article under the terms of the Creative Commons Attribution License, which permits use, distribution and reproduction in any medium, provided the original work is properly cited.

 $\ \, {\mathbb O}$ 2019 The Authors. Cancer Medicine published by John Wiley & Sons Ltd.

2698 wileyonlinelibrary.com/journal/cam4 Cancer Medicine. 2020;9:2698–2709.

¹Department of Pediatric and Adolescent Oncology, Gustave Roussy (GR), Villejuif, France

²Department of Biopathology and Univ Lyon, Université Claude Bernard Lyon 1, INSERM 1052, CNRS 5286, Cancer Research Center of Lyon, Lyon, France

³Department of Translational Research and Innovation, Centre Léon Bérard, Lyon, France

⁴Department of Molecular Biology, Institut Curie, Paris, France

⁵Institut Curie, SIREDO Oncology Center (Care, Innovation and research for children and AYA with cancer), PSL Research University, Paris, France

⁶Department of Biostatistics, Gustave Roussy (GR), Villejuif, France

⁷Department of Biopatholgy, Necker Hospital, Paris, France

⁸Department of Biopathology, Trousseau Hospital, Paris, France

⁹Department of Pediatric and Adolescent Oncology, Centre Leon Berard, Lyon, France

¹⁰French National Registry of Childhood Solid Tumors, CHU Nancy, France

¹¹CRESS, UMRS1153, INSERM, Université Paris-Descartes, Paris, France

¹²Department of Pediatric and Adolescent Hematogy and Oncology, CHU Angers, Angers, France

¹³Department of Pediatric Surgery, CHU Bicetre, AP-HP, Le Kremlin-Bicêtre, France

¹⁴Department of Pediatric and Adolescent Hematogy and Oncology, Trousseau Hospital (AP-HP), Paris, France

¹⁵Department of Pediatric and Adolescent Hematogy and Oncology, La Timone Hospital, Marseille, France

¹⁶Department of Pediatric and Adolescent Hematogy and Oncology, Nancy Hospital, Nancy, France

¹⁷Department of Pediatric and Adolescent Hematogy and Oncology, Pellegrin Hospital, Bordeaux, France

¹⁸Department of Pediatric and Adolescent Oncology, Oscar Lambret Centre, Lille, France

¹⁹Department of Translational Research and Innovation, Centre Léon Bérard, Univ Lyon, Université Claude Bernard Lyon 1, INSERM 1052, CNRS 5286, Cancer Research Center of Lyon, Lyon, France

Funding information

This work has been partially funded by family private funds.

Methods: From 1989 to 2015, 37 infants aged less than 6 months with a diagnosis of RMS and archival tumor materials were identified in France. Clinical data, central pathologic review, and molecular profile including RNA sequencing were analyzed. **Results:** Nineteen patients (51%) had embryonal RMS (ERMS) (including three highly differentiated ERMS with *PTCH* deletion), eight (22%) had spindle cell RMS (SRMS) (three *VGLL2*-, one *NTRK*-, and two (*B)RAF*-fusions), six (16%) had alveolar RMS (ARMS) (all *FOXO1*- or *PAX3*-fusion), two had unclassified RMS, and two poorly differentiated RMS were retrospectively diagnosed as rhabdoid tumors (RT) with loss of INI1 expression. The two RT patients died of rapid disease progression. Five-year event-free (EFS) and overall survival (OS) for RMS were 62% (95%CI, 47-82) and 52% (95%CI, 37-72). Eleven patients (31%) relapsed and four (11%) had primary refractory disease (all ERMS). In univariate analysis, EFS and OS were only associated with histology subtype, with 100% survival of known fusion-positive SRMS. RNA cluster expression showed three main clusters: ARMS, ERMS, and "VGLL2-fusion" cluster, consisting of SRMS and ERMS.

Conclusions: Biopathology findings from this study support the different prognosis of infantile RMS. New fusion-positive SRMS has a very good outcome which may allow more conservative treatment in the future.

KEYWORDS

infants, newborns, rhabdoid tumor, rhabdomyosarcoma, spindle cell rhabdomyosarcoma, VGLL2

1 | INTRODUCTION

Rhabdomyosarcoma (RMS) comprises one-third of soft tissue sarcoma occurring in the first year of life and 5%-8% of all malignant tumor at this age. Major subtypes of RMS include alveolar (ARMS) and embryonal (ERMS) tumors. Rarely some other forms are encountered, like spindle cell RMS (SRMS) or sclerosing RMS (ScRMS), often regarded as atypical embryonic forms. SRMS is a poorly defined and heterogeneous morphologic category that seems to be overrepresented in congenital presentations, involves mostly the paratesticular and the head and neck region, and may be associated with a more favorable prognosis. Furthermore, a rare myogenic transcription factor *MYOD1* mutation has been identified in a subset of aggressive ScRMS, occurring mostly in old children and adults. 6,7

RMS in newborns and infants, ~4%-10% of pediatric RMS, is a particular entity with specific clinical presentation and outcome. 1.8-12 It represents a fascinating and difficult medical challenge because: (a) an important heterogeneity within neonatal RMS presentations has been observed, some tumors being very aggressive and resistant to chemotherapy while others are chemosensitive and easily cured, whereas no diagnosis tools existed to distinguish these entities, and (b) the physiologic immaturity of various organs in infants is responsible for the different metabolism of drugs compared to older patients and potential vulnerability to acute and late effects of therapy, particularly

radiotherapy and alkylating agent. ¹³⁻¹⁵ Recently, molecular rearrangement involving *NCOA2* or *VGLL2* genes have been described in 11 infants with SRMS, ^{4,7,16} whereas none of the 30 older children with S/ScRMS were positive for this rearrangements but 10 for *MYOD1* mutation. These *NCOA2*- or *VGLL2*-fusion associated RMS seemed to present more favorable outcomes, with no metastatic spread, although limited numbers of cases and only short follow-up have been reported.

To evaluate the prognosis value of histologic and genetic features in newborns/infants with RMS with modern tools and to correlate with clinical patterns, we reviewed infants with RMS with archival tumor material and treated in France during a 25 years period.

2 | PATIENTS AND METHODS

2.1 | Selection criteria

Our retrospective study included all French infants with RMS aged less than 6 months at diagnosis, with tumor tissue available, and prospectively registered in SIOP and European paediatric Soft tissue sarcoma Study Group (EpSSG) studies or recorded in the French National Cancer Registry (FNCR) from January 1989 to June 2015. An age cutoff of 6 months was chosen to focus on the specificity of congenital

tumors and avoid analysis of high-risk RMS patients older than 6 months randomized for chemotherapy induction and maintenance in the EpSSG RMS2005 trial. In addition to the primary cohort from 1989 to 2015, we identified five cases of SRMS with VGLL2-type fusions diagnosed more recently from 2015 to 2018. Because these cases have less mature follow-up and represent a common molecular subtype, we present their clinical and outcome data in the on-line supplement separately from the 1989-2015 cohort.

2.2 | Clinical data

Analyses were performed on the data derived from three studies: SIOP malignant mesenchymal tumor (MMT)89 (from 1989 to 1995, n=6), MMT95 (1995 to 2003, n=7), and EpSSG RMS2005 (2005 to 2015, n=12). For patients registered in the FNCR (n=12) and not included in these studies, data have been extracted from medical files. Clinical staging was defined according to the TNM system and postoperative staging according to the Intergroup Rhabdomyosarcoma Study group. 17,18 Tumor response evaluation methods are detailed in supporting files.

2.3 | Treatment

Treatment protocols, SIOP MMT 89,¹⁹ SIOP MMT 95,²⁰ and EpSSG RMS 2005,²¹ have been previously reported. As infants less than 6 months old were not randomized but only registered in these studies, we observed heterogeneous and individually tailored treatments. Radiotherapy was avoided and if necessary, brachytherapy was preferred.

The French MMT committee recommended chemotherapy dose adaptations in the MMT95 and RMS 2005 protocols for infants with RMS aged less than 1 year (see supplementary Table A). Drug dose adaptation was analyzed regarding the current French recommendations in the RMS 2005 and the proportion of patients who received less or more than the recommended doses was determined according to three modalities: "underdosage" (dose at least 25% lower than recommendations for one drug or more, vincristine excepted), "overdosage" (dose at least 25% upper than recommendations for one drug or more, vincristine excepted), and adequate age-adapted dosage.

2.4 | Histological data

A centralized histological review of all original slides was performed by two specialized pathologists (DR and MK) to confirm the histological diagnosis and to search for any distinguishing histological features. Diagnosis of RMS was based on morphology and both desmin and myogenin positivity on

immunohistochemistry (IHC). RMS were further classified, according to WHO 2013 for tumors of soft tissue, ²² as ERMS (classical or botryoid), ARMS (with or without confirmation by molecular data), and SRMS. When a tumor did not show the characteristics to be classified in one of these three groups, it was labeled "NOS RMS". When needed, additional staining including MyoD1, AP2B, and INI was performed.

2.5 | Molecular data

Array Comparative Genomic Hybridization (CGH array) and Fluorescence In Situ Hybridization (FISH) were performed on paraffin-fixed tissue. Multiplex reverse transcription polymerase chain reaction (RT-PCR) assay for the most common sarcoma translocations for routine molecular diagnostic practice was performed on frozen sections when available. Depending on tumor tissue availability, next-generation RNA sequencing was performed on paraffin and/or on fresh frozen (FF) tissue. RNA sequencing methods are detailed in supporting files.

2.6 | Statistical considerations

Survival was calculated from the date of the start of treatment to the time of the last follow-up or death. Event-free survival (EFS) was calculated from the date of the start of treatment to the date of first event, such as progression, relapse, second malignancy, or death from any cause. Local control was defined as disappearance of all clinical and radiological signs of disease or as stable residual radiographic images for 6 months after completion of treatment. Additional statistical analysis is detailed in supporting files.

2.7 | Ethical

The study was approved by the Institutional Review Board of Gustave Roussy and the French *Comité de Protection des Personnes Ile-de-France Paris VII-Bicêtre*.

3 | RESULTS

3.1 | Patient characteristics

A total of 37 infants were included in the analysis. Thirteen additional patients were screened but excluded because no tumor sample was available for analysis (n = 6) or because the diagnosis of RMS has not been confirmed by histological review (with different morphologic appearance and/or desmin and myogenin negative—n = 7). Thirty-one cases had

TABLE 1 Patient characteristics

Characteristics	Number of patients (%)
Total	37 (100)
Age (months)	
Median (range)	2.8 (0-5.8)
<1 month	10 (27)
1-3 months	8 (22)
3-6 months	19 (51)
Sex (boys)	22 (59)
Initial site	
HN non-PM	11 (30)
GU BP	11 (30)
Limbs	4 (11)
HN PM	3 (8)
GU non-BP	2 (5)
Other sites	6 (16)
Tumor size > 5 cm	18 (49)
T status	
T1	13 (35)
T2	24 (65)
Lymph Node extension	
N0	31 (84)
N1	6 (16)
IRS stage	
I	3 (9)
II	2 (5)
III	26 (70)
IV	6 (16)
Pathology review	
RMS	35 (95)
Embryonal	19 (54)
Classic	13
Highly differentiated	3
Botryoid variant	2
Anaplastic	1
Spindle cell	8 (24)
Fibrosarcoma-like	4
VGLL2-type	3
Triton-like	1
Alveolar	6 (17)
Not otherwise specified	2 (5)
Rhabdoid tumor	2 (5)

Abbreviations: BP, Bladder-Prostate; GU non-BP, Genitourinary non-Bladder-Prostate; HN non-PM, Head and Neck non-Parameningeal; RMS, rhabdomyosarcoma; T1, Tumor localized to the organ or tissue of origin; T2, Tumor extending beyond the tissue of origin to involve one or more adjacent tissues

adequate tumor material for molecular analysis, either frozen tissue (n = 13), or paraffin-fixed tissue (n = 9), or both (n = 9). Clinical characteristics at diagnosis are summarized in Table 1. The two main primary locations were non-parameningeal head and neck (30%) and bladder/prostate (30%). Six tumors (16%) were metastatic at diagnosis, two of which were revised to malignant rhabdoid tumor (MRT) after pathology review.

3.2 | Pathology review

After pathology review of the 37 cases, 19 (51%) were ERMS, eight (22%) were SRMS, six (16%) were ARMS, and two remained NOS RMS (Table 1). Two additional poorly differentiated tumors, initially diagnosed as ERMS (positive for both desmin and myogenin), were reviewed as MRT with SMARCB1/INI1 loss on IHC and confirmed *SMARCB1/INI1* mutation on RNAseq (Figure 1).

In the group of 19 ERMS, 13 were labeled classical ERMS, two botryoid ERMS, and one anaplastic ERMS.²² Three remaining "rhabdomyoma-like" cases showed high levels of skeletal muscle differentiation and myoblasts with ample eosinophilic, fibrillary cytoplasm were seen throughout tumor tissue. Marked cellular atypia, as evidenced by nuclear size/polymorphism, hyperchromasia, relatively high mitosis index, and infiltrated margins, supported final RMS diagnosis while rhabdomyoma histology was excluded (Figure 2A).

Among the group of eight SRMS, three cases showed a similar "fibromatous-like" aspect with few tumor cells on an abundant sclerosing stroma (Figure 2B). The cells were small with moderate atypia and very few mitoses. These easily recognized tumors were suspected to harbor a VGLL2 rearrangement. Four additional tumors were composed of spindle cells arranged in a fascicular pattern showing a "fibrosarcoma-like" aspect. In a last patient with SRMS, a 4-month-old boy with neurofibromatosis type 1 and bladder/ prostate tumor, both diagnoses of SRMS and malignant peripheral nerve sheath tumor (MPNST) with rhabdomyoblastic differentiation (Triton tumor) were considered. It showed atypical histologic presentation similar to adult-type spindle cell sarcoma consisting of spindle cells with rhabdomyoblastic differentiation in a fascicular architecture and cytonuclear atypia, focal necrosis with high proliferation activity, and heterogeneous staining with desmin, myogenin, and focal staining with proteinS100 without Sox10 expression (Figure S1).

3.3 Molecular characterization

RNAseq was performed for all 31 tumor samples with material available for molecular analysis. Additional RT-PCR was

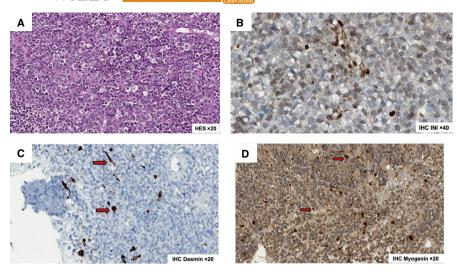

FIGURE 1 Morphology and immunohistochemistry (IHC) of two rhabdoid tumors initially diagnosed as embryonal rhabdomyosarcoma. A, Hematoxylin-eosin-safran [HES] Coloration zoom ×20. B, Loss of nuclear expression of SMARCB1/IN11 on rhabdoïd cells (note the positive blue staining by endothelial and inflammatory cells). C, Positive immunostaining for desmin (red arrow). D, Positive immunostaining for myogenin (red arrow)

performed for 20/31 patients and CGH array for 10/31 patients. Eleven out of the 31 cases (35%) had fusion genes, including nine cases with known gene fusion (Table 2). All except one ARMS had PAX3-FOXO1 fusion. One additional FOXO1negative ARMS had PAX3-positive rearrangement on FISH but no gene fusion was diagnosed on RNAseq. Among the eight SRMS, all three "fibromatous-like" SRMS had VGLL2related fusion, with NCOA2 (n = 2) or CITED2 partner (n = 1). Three "fibrosarcoma-like" SRMS presented three rearranged genes previously described in other sarcomas: TPM3-NTRK1, SYPL1-BRAF, and TOP2B-RAF1. One additional "fibrosarcoma-like" SRMS had no gene fusion on RNAseq on formalin-fixed paraffin-embedded (FFPE) material but no RNAseq was performed on frozen sample (low RNA quality). The last "triton-like" bladder/prostate SRMS had an unknown fusion PPHNL1-BEST3. Two out the three "rhabdomyoma-like" ERMS had *PTCH1* deletion on CGH array, including one with unknown BANZ1-FANCC fusion. No other gene fusion or abnormal CGH was observed in ERMS. No myoD1 mutation was identified in the whole infant RMS cohort.

3.4 Unsupervised expression analysis

The 22 RMS frozen samples and the 18 FFPE sample were expression profiled (for nine tumors both FFPE specimen and frozen sample were sequenced) but analyzed separately because of technical differences. Except for one SRMS with *VGLL2* fusion identified on frozen sample and not in FFPE sample, there were no discrepancies in results from the analysis of FFPE and frozen specimens. Two samples in the frozen series and four in the FFPE series were not included in the expression analysis because of low RNA yield and poor sequencing quality.

First, to confirm the correlation between histology and sample gene expression profiles, we analyzed the 20 RMS frozen sample cases with 184 others soft tissue sarcoma of all age combined.²³ All 20 cases were grouped in RMS subgroups except the MRT case. To identify the potential expression subgroups consensus in the RMS group, we focused on frozen samples only, combining the 19 samples with 26 RMS samples of all age confounded (Figure 3). Cluster expression analysis showed that three-cluster model best fits the data when several clustering conditions were applied. The group 1 was composed of the ARMS (2/19, 10%), the group 2 contained ERMS (5/19, 26%), the group 3, the "VGLL2-fusion" cluster, consisted of all six SRMS and six ERMS (including the two RMS with *PTCH1* deletion).

3.5 | Treatment

The two patients with metastatic MRT diagnosed after pathology review died of rapid disease progression despite intensive therapy and were not further included in the therapy and outcome analysis. All patients received chemotherapy. Nineteen patients (54%) received IVA/ VAC chemotherapies, three (9%) were treated with VA only (one died of toxicity after the first course of VA chemotherapy), and 13 (37%) had anthracycline-based or other intensive regimens either because of insufficient response to IVA/VAC (n = 7), metastatic disease at diagnosis (n = 3), lymph node involvement (n = 1), or two by physician decision. Twenty-eight patients had surgery as part of their first-line therapy, including 21 after chemotherapy. Ten patients had incomplete microscopic (n = 8)or macroscopic (n = 2) secondary surgery: four had additional brachytherapy (one ARMS had nodal relapse) while the other six did not have additional local therapy: three had local relapse (one ARMS, one classic ERMS, and one

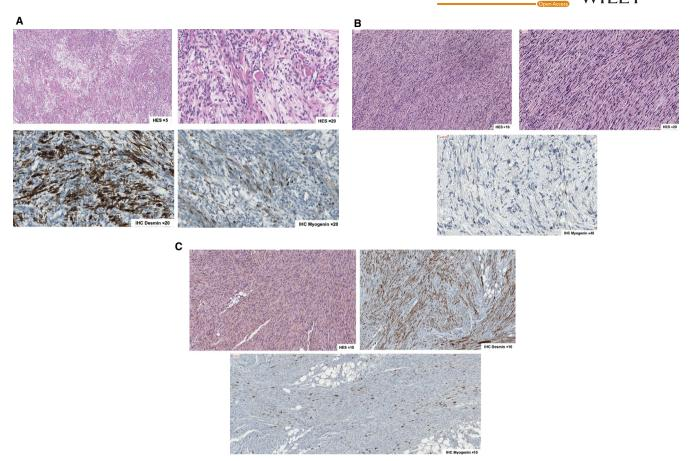

FIGURE 2 Morphology and IHC of representing infantile rhabdomyosarcoma. A, Highly differentiated embryonal rhabdomyosarcoma. Hematoxylin-eosin-safran [HES] coloration zoom ×5; Hematoxylin-eosinsafran [HES] coloration zoom ×20; Positive immunostaining for desmin; Positive immunostaining for myogenin (30%). B, VGLL2-type spindle cell rhabdmyosarcoma. Hematoxylin-eosin-safran [HES] coloration zoom ×10; Hematoxylineosin-safran [HES] coloration zoom ×20; Positive immunostaining for myogenin (2%). C, "Fibrosarcoma-like" spindle cell rhabdomyosarcoma. Hematoxylin-eosin-safran [HES] coloration zoom ×10; Positive immunostaining for desmin; Positive immunostaining for myogenin (5% to 30%)

RMS NOS) and three remain in CR1 (two VGLL2-SRMS and one highly differentiated ERMS). In total, four infants (11%) have been irradiated during first-line therapy, all with brachytherapy.

3.6 | Outcome and prognostic factors

At cutoff date, the mean follow-up of survivors was 6.3 years (range 1-13 years). Five-year overall survival (OS) and EFS rates for all 35 patients were 62% (95%CI, 47-82) and 52% (95%CI, 37-72) (Figure 4). The 5-year OS and EFS rate for patients with localized RMS were, respectively, 65% (95%CI, 49-85) and 56% (95%CI, 41-78). Sixteen infants had events. Eleven patients relapsed (seven deaths), mostly on primary site (n = 6) or regional lymph nodes (n = 3) but also metastatic (n = 2). The median time from diagnosis to relapse was 13 months (range, 5-40). Four patients (11%, all classic ERMS) had primary refractory disease and died of disease progression

(supplementary Table B). One 5-week-old boy died of treatment-related toxicity (see below). In total, 23 patients are alive, of whom 19 in first remission and four in subsequent remission after local relapse. Analysis of 5-year EFS and OS rates by prognostic variables is shown in supplementary Table B. In this small sample size, OS and EFS differed by histology status only, with ARMS having the worst outcome and SRMS achieving the best survivals (Figure 4B,C). Indeed, all except one SRMS ("triton-like" SRMS) are alive in CR1.

3.7 | Chemotherapy toxicity

Doses were escalated successfully for the majority of infants. Half of patients received weight-adapted chemotherapy dose according to national recommendations, while 34% were overdosed and 9% were underdosed. Main chemotherapy toxicities are shown in Supplementary Table C. There was one treatment-related death, a 5-week-old

TABLE 2 Clinicopathologic, molecular features, therapy, and outcome of fusion-positive infantile RMS

Age (m.)	Primary site	Pathology review (subtype)	Fusion gene (CGH abnormalities)	Status (FU, m.)	Chemotherapy	Surgery	RT (type)
8	Retro-auricular	ERMS (highly differentiated)	BANZ1B-FANCC (PTCH1 deletion)	CRI (58)	VA	Yes (conservative R0)	No
0	Paravertebral	SRMS (VGLL2-type)	VGLL2-NCOA2	CR1 (47)	2 Vincristine Cyclo + 4 Vinblastine	Yes (conservative R2)	No
	Cervical	SRMS (VGLL2-type)	VGLL2-CITED2	CR1 (61)	8 VAC/IVA	Yes (conservative R1)	No
1	Forearm	SRMS (VGLL2-type)	VGLL2-NCOA2	CR1 (24)	15 VAC	Yes (conservative R2)	No
0	Thigh	SRMS (Fibrosarcoma-like)	SYPL1-BRAF	CR1 (65)	2 VA + 7 VAC/VAC	Yes (conservative R0)	No
П	Cheek	SRMS (Fibrosarcoma-like)	TPM3-NTRK1	CR1 (138)	3 VA + 4 VAC + 2 VEC	Yes (radical R0)	No
4	Bladder-prostate	SRMS (Triton-like)	PPHLN1-BEST3	Dead	6 IVA	Yes (conservative R0)	No
2	Vagina	SRMS (Fibrosarcoma-like)	TOP2B-RAF1	CR2 (65)	7 doxo-based courses	Yes (conservative R1)	Yes (BT)
4	Retro-auricular	ARMS	PAX3-F0X01	Dead	9 IVA	Yes (conservative R0)	No
4	Nasolabial fold	ARMS	PAX3-F0X01	Dead	6 doxo-based courses	Yes (conservative R2)	Yes (BT)
4	Nasolabial fold	ARMS	PAX3-FOXO1	Dead	12 doxo-based courses	Yes (conservative R0)	No

mycin-D ifosfamide; M, months; R0, complete resection; R1, incomplete microscopic resection; R2, incomplete macroscopic resection; R2MS, spindle cell rhabdomyosarcoma; VA, vincristine actinomycin-D; VAC, vincristine Abbreviations: ARMS, alveolar rhabdomyosarcoma; BT, brachytherapy; CGH, Comparative Genomic Hybridization; CR, complete remission: ERMS, embryonal rhabdomyosarcoma; FU, follow-up; IVA, vincristine actinoactinomycin-D cyclophosphamide; VEC, vincristine etoposide cyclophosphamide.

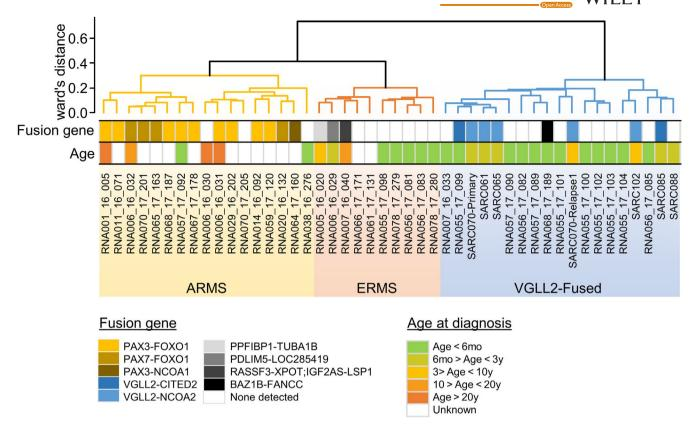

FIGURE 3 Gene expression clusters using unsupervised consensus hierarchical clustering. For comprehensive and didactical reasons, we mixed our samples with 26 other rhabdomyosarcoma samples of all age combined

boy, with clinical and biological symptoms of abrupt sinusoidal obstruction symptoms after chemotherapy overdosage (about 250% of the recommended cyclophosphamide and actinomycin-D doses). Additionally, most frequent grade 3 and 4 toxicities were infections (70%) and three infants (9%), aged 3 weeks, 4 and 5 months, respectively, had grade 3 hepatic veno-occlusive disease after VAC therapy. Twenty-five infants (68%) received ifosfamide. One acute grade 3 tubular toxicity with severe hyponatremia was recorded as well as one acute neurologic toxicity without detailed information. Long-term toxicity was not reviewed.

4 DISCUSSION

This study reviewed clinical, histological, and molecular data of 37 RMS in infants younger than 6 months and treated in France over a 25 years period. SMARCB1/INI1 staining is important in this population with two infants with desmin- and myogenin-positive poorly differentiated metastatic RMS secondarily diagnosed as INI1-deficient RT, with rapid disease progression and death. Moreover, biopathology findings support the different prognosis of this heterogeneous population with fusion-positive SRMS having a very good outcome while ARMS but also ERMS

having an aggressive course with ~50% of treatment failures.

Spindle cell/sclerosing RMS have been redefined in the WHO 2013 classification as a stand-alone pathologic entity, distinct from ERMS.²² However, the definition criteria of SRMS are not consensual, because "spindle cells" are observed in different types of RMS-like ERMS, RMS with VGLL2 rearrangement or with MyoD1 mutation. This morphological term does not define a precise entity but a heterogeneous group with different tumors. Allagio et al reported seven cases of VGLL2-positive RMS which showed a striking resemblance with our cases, with monomorphic tumor cells, delicate and scant eosinophilic cytoplasm, and oval to wavy nuclei.⁵ All tumors presented patchy to diffuse desmin staining, and scattered, multifocal myogenin, and MyoD1 reactivity. Our cohort, along with this published by Allagio and our more recent French experience, confirmed the excellent outcome of VGLL2-type SRMS. Typically, infants present at very young age—but older infants have been also diagnosed-with localized disease, in the back, but also in the head and neck or limbs, and may have poor tumor response to chemotherapy (in the present cohort, among the seven evaluable SRMS, two had partial response and four had SD/minor response). In this cohort, and in addition to cases diagnosed after June 2015 (Table 2), none of the eight VGLL2-type SRMS relapsed.

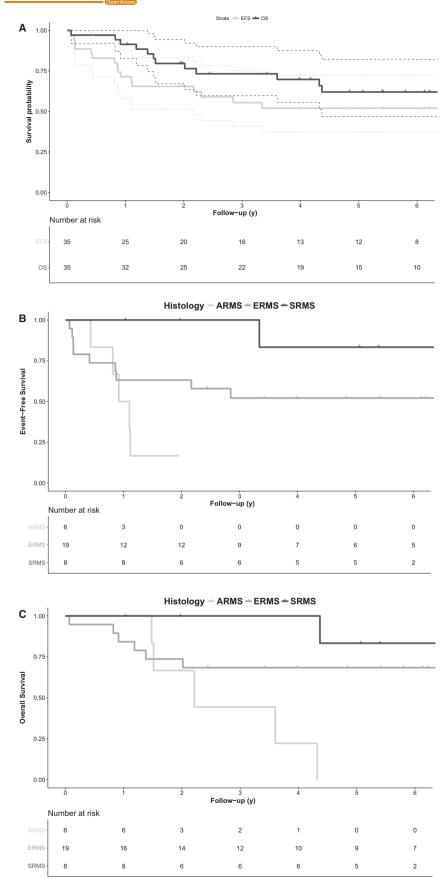

FIGURE 4 Five-year overall (OS) and event-free survivals (EFS) or the whole population. Five-year EFS according to histology subtype. Five-year OS according to histology subtype

Importantly, all infants except one had RMS-tailored chemotherapy but seven had incomplete surgery and one had no local therapy while none had additional radiotherapy. These results, along with those published by others, 4,7,16 allow to recommend a more conservative approach for SRMS in the future, especially avoiding mutilating surgery and/or radiotherapy.

Previous publications reported PTCH1-inactivating mutations (resulting in hedgehog (Hh)-signaling pathway activation) or a deregulation of the Hh-signaling pathway in RMS tumors with high levels of myogenic differentiation. ^{24,25} As previously suggested by others, ²⁴ highly differentiated RMS tumors and rhabdomyomas might form a continuous spectrum of tumors. Notably, no infant had nevoid basal cell carcinoma syndrome (or Gorlin syndrome), characterized by a PTCH1 inactivating mutation. 26,27 Lastly, three SRMS sharing morphological characteristics with spindle cell sarcoma carry fusions (ie, BRAF-SYPL1, TPM3-NTRK, or TOP2B-RAF1) reported in other types of MMT including infantile fibrosarcoma.²⁸⁻³⁴ The nosological status of this subgroup remained uncertain. These specific SRMS may represent "a grey zone" between RMS and other MMT and may benefit from adapted treatment in the future including novel targeted therapies. 28,35-37

The current series also confirms the dismal outcome of ERMS and ARMS in infants. Notably, we observed a significant number of early progressions (11%) when compared with RMS in older patients (2%).³⁸ All occurred in fusion-negative non-highly differentiated ERMS and despite intensive chemotherapy, lead to death. It may suggest a specific biologic substratum of some infantile ERMS although it was not demonstrated in the current RNAseq analysis. Importantly, no myoD1 mutation was observed, even in SRMS, confirming that it occurs mainly in older patients.⁷ Recently, the Children's Oncology Group (COG) reported outcome of 124 children aged ≤24 months, who were enrolled on ARST0331 and ARST0531 trials.³⁹ No SRMS or highly differentiated ERMS were specifically identified. The 5-year EFS and OS rates for the whole cohort were 68% and 82%. EFS was significantly higher among patients who were aged 12 to 24 months, and underwent protocol-specified therapy, including radiotherapy (58% of patients). The 5-year EFS for infants <1 year was 58% which is slightly better that the EFS of 49% of our series in which four infants only (11%) have been irradiated (all brachytherapy) but 83% underwent surgery, underlying the different treatment strategy among cooperative groups.

Finally, after pathology review and molecular analysis, two poorly differentiated desmin- and myogenin-positive RMS (Figure 1) were diagnosed as MRT with INI1 loss both on IHC and transcriptome analysis. Desmin and myogenin expressions were reported here for the first time in RT. It underscores that INI1 immunostaining is required to allow MRT diagnosis, even in desmin/myogenin-positive tumor, and should be systematically performed for poorly differentiated RMS in infants. Indeed, the rhabdoid phenotype is a final common morphologic pathway assumed by poorly differentiated tumors with dissimilar patterns of differentiation. Although genetically similar, recent data demonstrated that RTs may be epigenetically very different with potentially different cellular origin(s)⁴⁰ and do not represent a unified group of neoplasms with regard to cellular lineage. Indeed, the rhabdoid phenotype is a final common morphologic pathway assumed by poorly differentiated tumors with dissimilar patterns of differentiation. 40 Moreover, the clinical phenotype of the two patients (metastatic presentation, primary refractory disease despite intensive therapy, and rapid death), as well as clustering analysis, also support MRT diagnosis.

In conclusion, biopathology findings of our work support the different prognosis of this heterogeneous population of infantile RMS with VGLL2 rearranged SRMS having a very good outcome while ARMS but also ERMS having a clinically aggressive course. Fusion-positive SRMS appear to behave as intermediate malignancy tumor and may benefit from more conservative strategies in the future. For ERMS and ARMS, alternative approaches are required, along with larger studies and international collaborations, to investigate underlining biological mechanisms of tumor aggressiveness especially in infantile ERMS.

ACKNOWLEDGMENTS

We thank pathologists and investigators from the following French Centers for clinical data and tumor materials collection: Angers, Brest, Besancon, Bordeaux (CHU), Bordeaux (Bergonie), Caen, Clermont Ferrand, Lille (Oscar Lambret), Lille (CHU), Lyon, Marseille, Nancy, Nantes, Nice, Paris (Institut Curie), Paris (Trousseau), Reims, Rennes, Rouen, Strasbourg (CHU), Strasbourg (Hautepierre), Toulouse (CHU), Villejuif (Gustave Roussy).

CONFLICT OF INTEREST

None.

AUTHOR CONTRIBUTIONS

All authors have reviewed, discussed, and agreed to their individual contributions prior to submission. Butel T, Karanian M, Pierron G, Ranchère D, Tirode F, and Minard-Colin V: Conceptualization, formal analysis, investigation, funding acquisition, writing original draft. Orbach D, Galmiche L, Colomb A, Corradini N, Lacour B, Proust S, Guerin F, Boutroux H, Rome A, Mansuy L, Vérité C, Desfachelle AS: conceptualization, data curation. Butel T, Cozic N, and Tirode F: data curation, methodology, formal analysis.

ORCID

Franck Tirode https://orcid.org/0000-0003-4731-7817

Veronique Minard-Colin https://orcid.
org/0000-0002-0296-5207

REFERENCES

- Sultan I, Casanova M, Al-Jumaily U, Meazza C, Rodriguez-Galindo C, Ferrari A. Soft tissue sarcomas in the first year of life. Eur J Cancer 1990. 2010;46(13):2449-2456.
- Cavazzana AO, Schmidt D, Ninfo V, et al. Spindle cell rhabdomyosarcoma. A prognostically favorable variant of rhabdomyosarcoma. Am J Surg Pathol. 1992;16(3):229-235.
- Leuschner I, Newton WA, Schmidt D, et al. Spindle cell variants of embryonal rhabdomyosarcoma in the paratesticular region. A report of the Intergroup Rhabdomyosarcoma Study. Am J Surg Pathol. 1993;17(3):221-230.
- Mosquera JM, Sboner A, Zhang L, et al. Recurrent NCOA2 gene rearrangements in congenital/infantile spindle cell rhabdomyosarcoma. Genes Chromosomes Cancer. 2013;52(6):538-550.
- Alaggio R, Zhang L, Sung Y-S, et al. A molecular study of pediatric spindle and sclerosing rhabdomyosarcoma: identification of novel and recurrent VGLL2-related fusions in infantile cases. Am J Surg Pathol. 2016;40(2):224-235.
- Rekhi B, Upadhyay P, Ramteke MP, Dutt A. MYOD1 (L122R) mutations are associated with spindle cell and sclerosing rhabdomyosarcomas with aggressive clinical outcomes. *Mod Pathol*. 2016;29(12):1532-1540.
- Agaram NP, Chen C-L, Zhang L, LaQuaglia MP, Wexler L, Antonescu CR. Recurrent MYOD1 mutations in pediatric and adult sclerosing and spindle cell rhabdomyosarcomas: evidence for a common pathogenesis. *Genes Chromosomes Cancer*. 2014;53(9):779-787.
- Orbach D, Rey A, Oberlin O, et al. Soft tissue sarcoma or malignant mesenchymal tumors in the first year of life: experience of the International Society of Pediatric Oncology (SIOP) Malignant Mesenchymal Tumor Committee. *J Clin Oncol*. 2005;23(19):4363-4371.
- Malempati S, Rodeberg DA, Donaldson SS, et al. Rhabdomyosarcoma in infants younger than 1 year: a report from the Children's Oncology Group. Cancer. 2011;117(15): 3493-3501.
- Ferrari A, Casanova M, Bisogno G, et al. Rhabdomyosarcoma in infants younger than one year old: a report from the Italian Cooperative Group. *Cancer*. 2003;97(10):2597-2604.
- Orbach D, Sarnacki S, Brisse HJ, et al. Neonatal cancer. *Lancet Oncol*. 2013;14(13):e609-620.
- Sparber-Sauer M, Stegmaier S, Vokuhl C, et al. Rhabdomyosarcoma diagnosed in the first year of life: Localized, metastatic, and relapsed disease. Outcome data from five trials and one registry of the Cooperative Weichteilsarkom Studiengruppe (CWS). *Pediatr Blood Cancer*. 2019;66(6):e27652.
- Morgan E, Baum E, Breslow N, Takashima J, D'Angio G. Chemotherapy-related toxicity in infants treated according to the Second National Wilms' Tumor Study. *J Clin Oncol*. 1988;6(1):51-55.
- Lipshultz SE, Karnik R, Sambatakos P, Franco VI, Ross SW, Miller TL. Anthracycline-related cardiotoxicity in childhood cancer survivors. *Curr Opin Cardiol*. 2014;29(1):103-112.

- McGovern SL, Mahajan A. Progress in radiotherapy for pediatric sarcomas. Curr Oncol Rep. 2012;14(4):320-326.
- Meloni-Ehrig A, Smith B, Zgoda JoAnna, et al. Translocation (2;8) (q35;q13): a recurrent abnormality in congenital embryonal rhabdomyosarcoma. *Cancer Genet Cytogenet*. 2009:191(1):43-45.
- Rodary C, Flamant F, Donaldson SS. An attempt to use a common staging system in rhabdomyosarcoma: a report of an international workshop initiated by the International Society of Pediatric Oncology (SIOP). *Med Pediatr Oncol*. 1989;17(3):210-215.
- Lawrence W, Gehan EA, Hays DM, Beltangady M, Maurer HM. Prognostic significance of staging factors of the UICC staging system in childhood rhabdomyosarcoma: a report from the Intergroup Rhabdomyosarcoma Study (IRS-II). *J Clin Oncol*. 1987;5(1):46-54.
- Stevens MCG, Rey A, Bouvet N, et al. Treatment of nonmetastatic rhabdomyosarcoma in childhood and adolescence: third study of the International Society of Paediatric Oncology–SIOP Malignant Mesenchymal Tumor 89. *J Clin Oncol*. 2005;23(12):2618-2628.
- 20. Oberlin O, Rey A, Sanchez de Toledo J, et al. Randomized comparison of intensified six-drug versus standard three-drug chemotherapy for high-risk nonmetastatic rhabdomyosarcoma and other chemotherapy-sensitive childhood soft tissue sarcomas: long-term results from the International Society of Pediatric Oncology MMT95 study. *J Clin Oncol*. 2012;30(20):2457-2465.
- Bisogno G, Jenney M, Bergeron C, et al. Addition of dose-intensified doxorubicin to standard chemotherapy for rhabdomyosarcoma (EpSSG RMS 2005): a multicentre, open-label, randomised controlled, phase 3 trial. *Lancet Oncol*. 2018;19(8):1061-1071.
- Jo VY, Fletcher CDM. WHO classification of soft tissue tumours: an update based on the 2013 (4th) edition. *Pathology (Phila)*. 2014;46(2):95-104.
- Watson S, Perrin V, Guillemot D, et al. Transcriptomic definition of molecular subgroups of small round cell sarcomas. *J Pathol*. 2018;245(1):29-40.
- Teot LA, Schneider M, Thorner AR, et al. Clinical and mutational spectrum of highly differentiated, paired box 3:forkhead box protein o1 fusion-negative rhabdomyosarcoma: a report from the Children's Oncology Group. *Cancer*. 2018;124(9):1973-1981.
- Hettmer S, Teot LA, van Hummelen P, et al. Mutations in Hedgehog pathway genes in fetal rhabdomyomas. J Pathol. 2013;231(1):44-52.
- Hardisson D, Jimenez-Heffernan JA, Nistal M, Picazo ML, Tovar JA, Contreras F. Neural variant of fetal rhabdomyoma and naevoid basal cell carcinoma syndrome. *Histopathology*. 1996;29(3):247-252.
- 27. Tostar U, Malm CJ, Meis-Kindblom JM, Kindblom L-G, Toftgård R, Undén AB. Deregulation of the hedgehog signalling pathway: a possible role for the PTCH and SUFU genes in human rhabdomyoma and rhabdomyosarcoma development. *J Pathol.* 2006;208(1):17-25.
- Wong V, Pavlick D, Brennan T, et al. Evaluation of a congenital infantile fibrosarcoma by comprehensive genomic profiling reveals an LMNA-NTRK1 gene fusion responsive to Crizotinib. *J Natl Cancer Inst.* 2016;108(1):djv307.
- Pavlick D, Schrock AB, Malicki D, et al. Identification of NTRK fusions in pediatric mesenchymal tumors. *Pediatr Blood Cancer*. 2017;64(8):e26433.
- 30. Agaram NP, Zhang L, Sung Y-S, et al. Recurrent NTRK1 gene fusions define a novel subset of locally aggressive lipofibromatosis-like neural tumors. *Am J Surg Pathol*. 2016;40(10):1407-1416.
- Haller F, Knopf J, Ackermann A, et al. Paediatric and adult soft tissue sarcomas with NTRK1 gene fusions: a subset of spindle cell

2709

- sarcomas unified by a prominent myopericytic/haemangiopericytic pattern. *J Pathol*. 2016;238(5):700-710.
- 32. Kao Y-C, Ranucci V, Zhang L, et al. Recurrent BRAF gene rearrangements in myxoinflammatory fibroblastic sarcomas, but not hemosiderotic fibrolipomatous tumors. *Am J Surg Pathol*. 2017;41(11):1456-1465.
- 33. Kao Y-C, Fletcher CDM, Alaggio R, et al. Recurrent BRAF gene fusions in a subset of pediatric spindle cell sarcomas: expanding the genetic spectrum of tumors with overlapping features with infantile fibrosarcoma. *Am J Surg Pathol*. 2018;42(1): 28-38.
- 34. Suurmeijer AJH, Dickson BC, Swanson D, et al. A novel group of spindle cell tumors defined by S100 and CD34 co-expression shows recurrent fusions involving RAF1, BRAF, and NTRK1/2 genes. *Genes Chromosomes Cancer*. 2018;57(12):611-621.
- 35. Al-Rohil RN, Tarasen AJ, Carlson JA, et al. Evaluation of 122 advanced-stage cutaneous squamous cell carcinomas by comprehensive genomic profiling opens the door for new routes to targeted therapies. *Cancer*. 2016;122(2):249-257.
- Doebele RC, Davis LE, Vaishnavi A, et al. An oncogenic NTRK fusion in a patient with soft-tissue sarcoma with response to the tropomyosin-related kinase inhibitor LOXO-101. *Cancer Discov*. 2015;5(10):1049-1057.
- 37. Amatu A, Sartore-Bianchi A, Siena S. NTRK gene fusions as novel targets of cancer therapy across multiple tumour types. *ESMO Open.* 2016;1(2):e000023.

- 38. Minn AY, Lyden ER, Anderson JR, et al. Early treatment failure in intermediate-risk rhabdomyosarcoma: results from IRS-IV and D9803–a report from the Children's Oncology Group. *J Clin Oncol*. 2010;28(27):4228-4232.
- Bradley JA, Kayton ML, Chi Y-Y, et al. Treatment approach and outcomes in infants with localized rhabdomyosarcoma: a report from the soft tissue sarcoma committee of the children's oncology group. *Int J Radiat Oncol Biol Phys.* 2019;103(1):19-27.
- 40. Johann PD, Erkek S, Zapatka M, et al. Atypical teratoid/rhabdoid tumors are comprised of three Epigenetic subgroups with distinct enhancer landscapes. *Cancer Cell*. 2016;29(3):379-393.

SUPPORTING INFORMATION

Additional supporting information may be found online in the Supporting Information section.

How to cite this article: Butel T, Karanian M, Pierron G, et al. Integrative clinical and biopathology analyses to understand the clinical heterogeneity of infantile rhabdomyosarcoma: A report from the French MMT committee. *Cancer Med.* 2020;9:2698–2709. https://doi.org/10.1002/cam4.2713