Neuromyelitis Optica in a Young Woman With Tuberous Sclerosis: Is There an Association?

Journal of Investigative Medicine High Impact Case Reports Volume 10: I–5 © 2022 American Federation for Medical Research DOI: 10.1177/23247096221117808 journals.sagepub.com/home/hic SAGE

Mahmoud Elkhooly, MD^{1,2}, Rube Jacob, MD¹, Samiksha Sirvastava, MD¹, Shitz Sirwastava, MD^{3,4}, Robert Lisak, MD^{1,5}, and Evanthia Bernitsas, MD¹

Abstract

Tuberous sclerosis complex (TSC) is a genetic neurocutaneous disorder that presents with multi-organ involvement, including but not limited to hamartomas in the brain, eyes, heart, lung, liver, kidney, and skin. Neuromyelitis optica spectrum disorder (NMOSD) is an inflammatory, autoimmune, demyelinating, central nervous system disorder, targeting the optic nerves and spinal cord. We report a 30-year-old woman with TSC who developed tingling in the legs that gradually involved her abdomen. Additional symptoms included severe vomiting that lasted for a week and spasms in her legs. One month later, she was hospitalized due to difficulty ambulating and tingling in her hands. Magnetic resonance imaging (MRI) of her spine showed longitudinally extensive upper cervical and lower thoracic cord signal changes. MRI scan of her brain showed few non-specific T2 signal changes along with cortical and subcortical tubers. Aquaporin (AQP4) IgG antibody was found to be positive in both serum and cerebrospinal fluid. Accordingly, she was diagnosed with NMOSD, treated with a 5-day course of intravenous steroids, followed by 5 sessions of plasma exchange. After her initial improvement, she was started on rituximab as maintenance therapy. Two years later, she is clinically stable, and her follow-up MRI showed marked improvement.

Keywords

aquaporin-4 antibody, neuromyelitis optica, tuberous sclerosis complex

Introduction

Neuromyelitis optica spectrum disorder (NMOSD) is an inflammatory demyelinating, autoimmune disease consisting of longitudinal transverse extensive myelitis (LETM) and optic neuritis. Most cases are caused by the aquaporin-4 antibody (AQP4), which causes damage to astrocytes leading to inflammation, demyelination, and degeneration.¹ Tuberous sclerosis complex (TSC) is a multi-systematic, autosomal dominant disorder, caused by a mutation of the TSC1 (encoding hamartin) or TSC2 (encoding tuberin) genes. It presents with epilepsy, autism, mental retardation, and non-malignant tumors in any organ.²

Case Presentation

A 30-year-old woman with TSC, diagnosed by the 2012 International TSC diagnostic criteria,³ was hospitalized with slight difficulty ambulating and tingling in her hands and lower abdomen. Her diagnosis of TSC was made several years ago, and it was based on facial angiofibromas, several subependymal nodules, and multiple bilateral renal cysts. Her current symptoms started 1 month prior to her hospitalization with severe vomiting for a week and tingling in her legs that spread to her abdomen. One week prior to hospital admission, she started having slight balance impairment and episodic spasms in her arms and legs. No sphincter abnormalities were reported. No visual changes.

¹Neurology Department, Wayne State University, Detroit, MI, USA ²Department of Neuropsychiatry, Minia University, Egypt

³Department of Neurology, Rockefeller Neuroscience Institute, West Virginia University, Morgantown, USA

⁴West Virginia Clinical and Translational Science Institute, Morgantown, USA

⁵Department of Biochemistry, Microbiology and Immunology, Wayne State University School of Medicine, Detroit, MI, USA

Received March 29, 2022. Revised July 4, 2022. Accepted July 17, 2022.

Corresponding Author:

Evanthia Bernitsas, MD, Neurology Department, Wayne State University, Detroit, MI 48201, USA. Email: ebernits@med.wayne.edu

Creative Commons Non Commercial CC BY-NC: This article is distributed under the terms of the Creative Commons Attribution. NonCommercial 4.0 License (https://creativecommons.org/licenses/by-nc/4.0/) which permits non-commercial use, reproduction and distribution of the work without further permission provided the original work is attributed as specified on the SAGE and Open Access pages (https://us.sagepub.com/en-us/nam/open-access-at-sage).

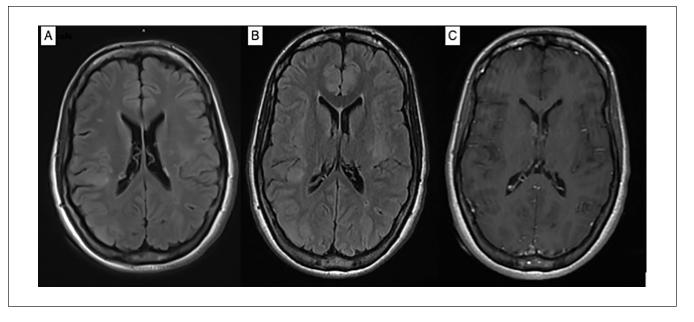

Figure 1. Axial T2 FLAIR showed cortical and subcortical hyperintensities within the brain parenchyma involving the left middle frontal gyrus, right superior frontal gyrus, right parietal cortex, left insula and right occipital lobe, and multiple subependymal nodules (A, B). Axial T1 post-contrast (C) showed enhancing subependymal nodule at the right foramen of Monro and smaller ring enhancing subependymal nodule along the posterior periventricular right white matter.

Past medical history was significant for TSC and epilepsy which was well-controlled on carbamazepine with last seizure being 5 years ago. She also had a recent uncomplicated fibroid ablation. No recent infection, hospitalization, or metabolic abnormality was reported. No family history of neurological conditions or autoimmune diseases. Social history was negative for alcohol, smoking, and illicit drug use. Patient reported mild urinary frequency and urgency. She denied oral or ocular dryness, rash, arthralgia, weight changes, fever, oral or genital ulcers, photosensitivity, Raynaud's phenomenon, fatigue, cognitive changes, easy bruising, and hair loss.

Physical examination showed facial angiofibromas; otherwise, it was unremarkable. Neither lymphadenopathy nor salivary gland swelling was noted. Neurological examination showed intact mental function and cranial nerves, with no afferent pupillary defect. Fundus examination revealed intact disks with no retinal abnormalities or optic nerve hamartoma. Strength was full. She was hyperreflexic throughout. No pathological reflexes were elicited. A sensory level to pinprick and light touch at T5 was present. Romberg sign was negative. Coordination was intact. Gait was ataxic.

Magnetic resonance imaging (MRI) scan of the brain showed multiple cortical and subcortical tubers and subependymal nodules including a suspected giant cell astrocytoma at the right foramen of Monro with no hydrocephalus, along with few T2 white matter signal changes in the periventricular white matter (Figure 1). MRI scan of the cervical spine revealed an area of high T2 signal associated with edema involving the medulla and the upper cervical cord, extending to C2-3 level (Figure 2). MRI scan of the thoracic spine demonstrated a T2 hyperintense signal from T7 through T10, measuring approximately 5.5 cm in craniocaudal dimension with edema most pronounced at T8. Enhancing lesions were not detected (Figure 3).

Differential diagnosis included multiple sclerosis; myelin oligodendrocyte glycoprotein (MOG) syndrome; idiopathic LETM; secondary causes of LETM of metabolic, infectious, autoimmune, and connective tissue etiology, such as Sjogren syndrome (SS); and systematic erythematous lupus (SEL). Given the patient's diagnosis of TSC, neoplastic entities, such as astrocytoma, were also included in the differential. Blood work was significant for positive anti-Sjogren syndrome type A (SSA), anti-Sjogren syndrome type B (SSB), and antinuclear antibody (ANA), otherwise was unremarkable. Cerebrospinal fluid (CSF) analysis was normal with a borderline value of two unique oligoclonal bands. Infectious (EBV, CMV, HHV6, VZV, West Nile virus, Enterovirus) and paraneoplastic panels (ANNA-1, 2, 3; AGNA-1; CRMP-5; PCA-1, 2, Tr; amphiphysin) in both serum and CSF were unremarkable. Further workup was significant for positive AQP-4 IgG of 1:100000 in serum and 1:256 in CSF (Table 1). MR spectroscopy showed a choline (cho) peak and decreased N-acetyl aspartate (NAA) with a relatively low cho/NAA of 1.1. No lactate peak was identified, supporting demyelinating etiology versus neoplastic. Despite treatment with steroids, her symptoms progressed to right-sided weakness and significant balance impairment. Subsequently, 5 sessions of plasma exchange were administered successfully.

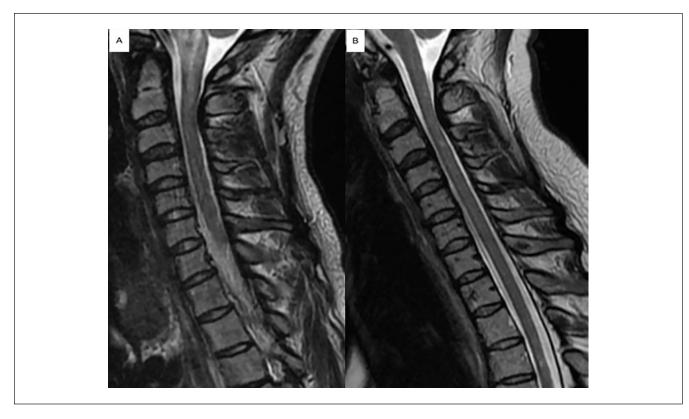

Figure 2. Sagittal T2 of the cervical spine showed an abnormal T2 hyperintense signal associated with edema involving the medulla and the upper cervical cord, extending to C2-3 level (A). Improvement of these signal changes on follow-up scan 2 years later (B).

Patient fulfilled the 2015 international panel diagnostic criteria for NMOSD and was started on rituximab.¹ She received 2 doses intravenously of 1 gr each 2 weeks apart, followed by 1 gr every 6 months. She continued her current treatment and showed significant improvement on follow-up visits.

Discussion

Despite the abundance of MRI findings in TSC, such as focal dysplasias, hamartomas, subependymal nodules, and widespread gray and white matter signal changes, spinal cord abnormalities are rarely seen.⁴ In our patient, extensive involvement of both cervical and thoracic cord was noted which led to the diagnosis of NMOSD, supported by the presence of AQP4-IgG antibody. Although the association of NMOSD with other autoimmune diseases has been extensively studied, its concurrence with TSC is relatively less elucidated. There are few case reports describing a coexistence of TSC and systemic lupus erythematosus (SLE). Singh and colleagues⁵ reported a 26-year-old woman with TSC who developed aggressive SEL with acute and severe renal impairment, not responding to therapeutic interventions. Psarelis and Nikiphorou⁶ reported a 26-year-old asymptomatic woman with TSC, who was referred to rheumatology service after detecting a high anti-ds DNA titer.

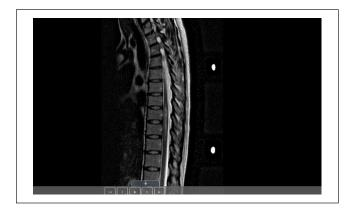

Figure 3. Sagittal T2 of the thoracic spine showed an abnormal T2 hyperintense signal from T7 through T10, measuring 5.5 cm in craniocaudal dimension. The edematous quality of this lesion is most pronounced at T8. There is a similar T2 hyperintense area within the right hemicord and dorsal cord at level T12.

Moreover, Bekkink and colleagues⁷ described the rare combination of SLE, TSC, and fulminant natural killer-cell (NK) leukemia in a 39-year-old woman leading to a fatal outcome.

In TSC, mutations of the TSC1 and TSC2 genes result in an abnormally activated mammalian target of rapamycin pathway (mTOR), one of the main pathways regulating T and B

Table I	۱.	Serum	and	Cereb	prospii	nal	fluid	result	s
---------	----	-------	-----	-------	---------	-----	-------	--------	---

	Result	Reference range
Hemoglobin (g/dL)	10.2	11.5-15.1
White cell count (K/uL)	4.5	3.5-10.6
Na (mEq/L)	137	136-145
Vitamin B12 (pg/mL)	548	180-914
Vitamin E alpha (mg/L)	11.4	5.9-19.4
TSH (mU/L)	0.94	0.45-5.1
ACE	36.2	8-52
Lyme antibody screen	0.1	<0.9
CSF		
Glucose (mg/dL)	69	40-70
Protein (mg/dL)	30	15-45
WBC/cu mm	95 with 98% lymphocytes	0-5
Oligoclonal bands	2	0-2
lgG index	0.52	0-0.85
Infectious panel (EBV, CMV, HHV6, VZV, West Nile Virus, Enterovirus) in the serum	Negative	Negative
Infectious panel (EBV, CMV, HHV6, VZV, West Nile Virus, Enterovirus) in the CSF	Negative	Negative
Paraneoplastic panels (ANNA-1, 2, 3; AGNA-1; CRMP-5; PCA-1, 2, Tr; amphiphysin)	Negative	Negative
in the serum	C	0
Paraneoplastic panels (ANNA-1, 2, 3; AGNA-1; CRMP-5; PCA-1, 2, Tr; amphiphysin) in the CSF	Negative	Negative
Autoimmune panel		
AQP-4 lgG of in serum	1:100000	<i:5< td=""></i:5<>
AQP-4 IgG of in CSF	1:256	<i:5< td=""></i:5<>
SSA (AAU/mL)	117.9	0-24.9
SSB (AAU/mL)	97.5	0-24.9
ANA	1:1280	<i:40< td=""></i:40<>
dsDNA (IU/mL)	Negative	Negative
Complement C3 (mg/dL)	102	86-184
Complement C4 (mg/dL)	29	20-58
MOG antibody	Negative	Negative
Anti-Jo I, anti-RNP, SCL70, anti-SM, Rheumatoid factor, and anticardiolipin antibody	Negative	0-24.9

Abbreviations: Na, sodium; TSH, thyroid-stimulating hormone; ACE, angiotensin converting enzyme; CSF, cerebrospinal fluid; WBCs, white blood cells; EBV, Epstein Barr virus; CMV, cytomegalovirus; HHV6, human herpes virus 6; VZV, varicella zoster virus; ANNA-I, anti-neuronal nuclear antibody type I; ANNA-2, anti-neuronal nuclear antibody type 2; ANNA-3, anti-neuronal nuclear antibody type 3; AGNA-I, anti-glial nuclear antibody type 1; CRMP-5, collapsin-response-mediator protein-5; PCA, Purkinje cell cytoplasmic autoantibody; AQP-4 IgG, aquaporin 4 antibodies; SSA, anti-Sjogren syndrome type A; SSB, anti-Sjogren syndrome type B; ANA, antinuclear antibody; dsDNA, anti-double stranded DNA antibody; anti-Jo I, anti-histidyl-tRNA synthetase; anti-RMP, antinuclear ribonucleoprotein; SCL70, topoisomerase I; anti-SM, anti-Smith antibody; MOG, myelin oligodendrocyte glycoprotein.

cell development, differentiation, metabolism, and function. Subsequently, dysregulation of B and T lymphocytes may lead to abnormal responses and increase the risk for autoimmunity.^{2,8} Furthermore, Short and colleagues⁹ demonstrated increased AQP4-IgG expression by dysfunctional astrocytes in both TSC epileptogenic cortex and astrocyte culture models. As AQP4-IgG is a crucial antibody for the pathogenesis of NMOSD, it is tempting to speculate that the risk for NMOSD may increase in TSC population.⁸

Interestingly, our patient had positive SSA and SSB, even though she did not meet the diagnostic criteria for SS. Several investigators reported a high prevalence of SSA and SSB in NMOSD patients.¹⁰⁻¹³ In a cohort of 48 seropositive AQP4-IgG NMOSD participants, Park and colleagues¹⁰ reported 18 (37.5%) with concomitant positive SSA antibody. Higher AQP4-IgG seropositivity was observed in SSA seropositive compared with the seronegative patients.¹⁰ Estiasari and colleagues¹¹ reported the presence of AQP4-IgG among 31.8% SS patients, 85.7% of whom had LETM. After studying 106 AQP4-IgG seropositive NMOSD participants, Kim and colleagues¹² reported one third of them positive for ANA and anti-SSA, suggesting a high degree of autoimmunity in this population. Lin and colleagues¹³ concluded that SSA/Ro antibody may be associated with NMOSD activity and disability.

This is the first published report of a young patient with TSC and coexisting seropositive NMOSD, two rare diseases that may lead to severe morbidity and adversely affect quality of life. Although the question regarding a common pathogenic mechanism remains unanswered, further studies may shed light on this potential common pathogenesis characterizing both diseases. Reporting such cases is valuable for expanding our understanding of the interplay between genetics and autoimmunity, raising the awareness of coexistence of both diseases and determining whether TSC might confer a higher risk to develop NMOSD.

Author Contributions

All authors contributed to the design of this case report and were involved in final editing. All authors approve of the final manuscript. M.E. and J.R. share an equal amount of work. E.B. is the corresponding author.

Authors' Note

Prior presentation of abstract statement: Part of this work was presented as a poster in the Consortium of MS Centers (CMSC) meeting in 2020, which was held virtually, and the relevant abstract was published in the official journal of the meeting, the International Journal of MS Care, 2020, V22, Issue 52, page 84.

Acknowledgments

We are thankful to our patient and her family.

Declaration of Conflicting Interests

The author(s) declared no potential conflicts of interest with respect to the research, authorship, and/or publication of this article.

Funding

The author(s) received no financial support for the research, authorship, and/or publication of this article.

Ethics Approval

Our institution does not require ethical approval for reporting individual cases or case series. Verbal informed consent was obtained from the patient(s) for their anonymized information to be published in this article.

Informed Consent

Verbal informed consent was obtained from the patient for their anonymized information to be published in this article.

ORCID iD

Mahmoud Elkhooly (iD) https://orcid.org/0000-0002-1299-3906

References

- Wingerchuk DM, Banwell B, Bennett JL, et al. International consensus diagnostic criteria for neuromyelitis optica spectrum disorders. *Neurology*. 2015;85(2):177-189. doi:10.1212/ WNL.000000000001729.
- Curatolo P, Bombardieri R. Tuberous sclerosis. In: Sarnat HB, Curatolo P, eds. *Handbook of Clinical Neurology: Malformations of the nervous system*. Edinburgh: Elsevier; 2008: 129-151.
- Northrup H, Krueger DA; International Tuberous Sclerosis Complex Consensus Group. Tuberous sclerosis complex diagnostic criteria update: recommendations of the 2012 International Tuberous Sclerosis Complex Consensus Conference. Pediatr Neurol. 2013;49(4):243-254. doi:10.1016/j. pediatrneurol.2013.08.001.
- Ridler K, Bullmore ET, De Vries PJ, et al. Widespread anatomical abnormalities of grey and white matter structure in tuberous sclerosis. *Psychol Med.* 2001;31(8):1437-1446. doi:10.1017/s0033291701004561.
- Singh N, Birkenbach M, Caza T, Perl A, Cohen PL. Tuberous sclerosis and fulminant lupus in a young woman. *J Clin Rheumatol.* 2013;19(3):134-137.
- Psarelis S, Nikiphorou E. Coexistence of SLE, tuberous sclerosis and aggressive natural killer-cell leukaemia: coincidence or correlated? *Lupus*. 2017;26:107-108.
- Bekkink MO, Ahmed-Ousenkova YM, Netea MG, et al. Coexistence of systemic lupus erythematosus, tuberous sclerosis and aggressive natural killer-cell leukaemia: coincidence or correlated? *Lupus*. 2016;25:766-771.
- Iwata TN, Ramírez-Komo JA, Park H, Iritani BM. Control of B lymphocyte development and functions by the mTOR signaling pathways. *Cytokine Growth Factor Rev.* 2017;35:47-62.
- Short B, Kozek L, Harmsen H, et al. Cerebral aquaporin-4 expression is independent of seizures in tuberous sclerosis complex. *Neurobiol Dis.* 2019;129:93-101. doi:10.1016/j. nbd.2019.05.003.
- Park JH, Hwang J, Min JH, et al. Presence of anti-Ro/SSA antibody may be associated with anti-aquaporin-4 antibody positivity in neuromyelitis optica spectrum disorder. *J Neurol Sci.* 2015;348:132-135.
- Estiasari R, Matsushita T, Masaki K, et al. Comparison of clinical, immunological and neuroimaging features between antiaquaporin-4 antibody-positive and antibody-negative Sjögren's syndrome patients with central nervous system manifestations. *Mult Scler J.* 2012;18:807-816.
- Kim S-H, Kim W, Li XF, et al. Clinical spectrum of CNS aquaporin-4 autoimmunity. *Neurology*. 2012;78:1179.
- Lin L, Hang H, Zhang J, Lu J, Chen D, Shi J. Clinical significance of anti-SSA/Ro antibody in Neuromyelitis optica spectrum disorders. *Mult Scler Relat Disord*. 2022;58:103494.