*e*cancermedicalscience

A parathyroid carcinoma within a cold thyroid nodule

LL Travaini, G Trifiro and G Paganelli

Nuclear Medicine Division, European Institute of Oncology, Via Ripamonti 435, 20141 Milan, Italy

Abstract

We report the case of a 71-year-old woman who was referred to our institute with a solid nodule in the right thyroid lobe and hypercalcemia. Ultrasound revealed a well-vascularized right thyroid nodule that was identified as a cold area by ^{99m}Tc-sodium pertechnetate scan. Fine-needle aspiration showed a follicular lesion and blood tests revealed hypercalcemia and hyperparathyroidism. A ^{99m}Tc-methoxyisobutylisonitrile (^{99m}Tc-Sestamibi) scan was subsequently performed revealing a focal area of increased uptake in the right thyroid lobe, within the cold area detected by the thyroid scan. A right emithyroidectomy and right superior and inferior parathyroidectomy was performed and histopathological examination showed a parathyroid carcinoma (immunohistochemistry positive for PTH and chromogranin A, Ki-67 10%) associated with follicular hyperplasia.

Published: 18/09/2009

Received: 10/07/2009

ecancer 2009, 3:150 DOI: 10.3332/ecancer.2009.150

Copyright: © the authors; licensee ecancermedicalscience. This is an Open Access article distributed under the terms of the Creative Commons Attribution License (<u>http://creativecommons.org/licenses/by/2.0</u>), which permits unrestricted use, distribution, and reproduction in any medium, provided the original work is properly cited.

Competing Interests: The authors have declared that no competing interests exist.

Correspondence to G Paganelli. Email: divisione.medicinanucleare@ieo.it

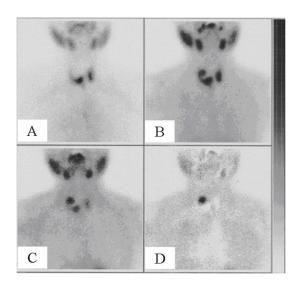

Figure 1: (A) [99m Tc] sodium pertechnetate scan shows a cold area in the upper right thyroid lobe. Early (B) and delayed (C) [99m Tc] Sestamibi scans reveal a focal area of increased uptake in the upper right thyroid lobe, within the cold area detected by the thyroid [99m Tc] sodium pertechnetate scan. (D) Processed image obtained by data subtraction of the [99m Tc] Sestamibi scan from the [99m Tc] sodium pertechnetate scan.

A 71-year-old woman was referred to our institute with a solid nodule in the right thyroid lobe combined with hyperparathyroidism and hypercalcemia. She had a prior history of infiltrating ductal carcinoma (pT1c pN0) for which she had a right quadrantectomy and axillary lymph node dissection.

Ultrasound (US) revealed a $3.5 \times 2.7 \times 2.5$ cm well-vascularized nodule in the right thyroid lobe, characterized by cystic and solid components. Fine-needle aspiration indicated a follicular lesion.

A ^{99m}Tc-sodium pertechnetate scan showed a large cold area in the right thyroid lobe (<u>Figure 1A</u>).

Blood examination revealed a calcium level of 14.5 mg/dl (normal range 8.1–10.4), a phosphate level of 2.1 mg/dl (normal range 2.7–4.5), a parathyroid hormone (PTH) level of 4480 pg/ml (normal range 14.0–72.0) and normal levels of TSH and thyroglobulin.

A ^{99m}Tc-methoxyisobutylisonitrile (^{99m}Tc-Sestamibi) scan subsequently performed revealed a focal area of increased uptake in the right thyroid lobe, within the cold area detected by the thyroid scan (Figure 1B and C) and is clearly evident in the subtraction image (Figure 1D). This area of increased uptake indicated tissue with high-mitochondrial activity probably of parathyroid origin. A right hemithyroidectomy and right superior and inferior parathyroidectomy was performed. Histopathological examination showed a parathyroid carcinoma (immunohistochemically positive for PTH and chromogranin A, Ki-67 10%) associated with follicular hyperplasia.

Discussion

Primary hyperparathyroidism (hPTH) is a disorder that is usually treated by surgery.

In the past, the standard was bilateral neck exploration, but, recently, there has been rapidly developing interest in less invasive surgical management because of the evolution of certain imaging techniques [1–5], which allow precise, preoperative localization of the lesion. ^{99m}Tc-Sestamibi, which was initially introduced for cardiac scintigraphy, was accidentally found to accumulate in parathyroid adenomas [6]. The exact mechanism of its elective uptake in abnormal parathyroid glands remains debatable. High-mitochondrial activity is considered to be the major component of Sestamibi uptake by human parathyroid tissue in patients with pHPT [7,8].

This functional imaging has very high specificity for parathyroid tissue, with only a small number of reports of false-positive uptake into lymph nodes or thyroid nodules [9,10].

High-frequency ultrasonography imaging is a highly sensitive technique [11] in experienced hands, but in patients with thyroid nodules, it is less precise [12–14] and is often unable to differentiate between benign and malignant thyroid nodules.

Although there are only a few reports [15,16], which have addressed the diagnostic importance of US for thyroid disease associated with an increase of hPTH, Mihai *et al* [17] suggest that in cases of hPTH the combined use of ^{99m}Tc-Sestamibi and US are two complementary investigating tools.

However, no clear consensus has been reached regarding which protocol to use in such cases.

Reports of concomitant thyroid disease in patients with hPTH date to the early 1950s, with a prevalence ranging from 22% to 70% [16,18,19]. The cause of this association remains controversial: some authors described it as incidental [20], meanwhile others suggest the presence of goitrogenic factors, such as increased endogenous calcium, epithelial growth factor or moreover insulin-like growth factor [19,21,22], may influence the development of thyroid disease. Recently, Masatsugu *et al* [23] reported that thyroid disease (including non-medullary thyroid carcinoma) occurs frequently in the presence of sporadic hPTH and underlined the importance of pre-operative US for evaluating possible concomitant thyroid disease, especially malignant disease, in order to determine appropriate surgical management.

Here, we report the clinical history of a patient who was suspected to have a follicular thyroid carcinoma (cytology and US findings) with concomitant (incidental) hPTH. A ^{99m}Tc-Sestamibi scan identified an area of increased mitochondrial activity (suggesting parathyroid involvement), overlying an area already reported by US, in the right thyroid lobe.

Unequivocally, the surgery should have been the final decision because of hPTH but, in this particular patient, the US and ^{99m}Tc-Sestamibi scans were discordant on the tissue origin and the cytological diagnosis was wrong.

Conclusion

Imaging in patients with primary hyperparathyroidism has been proven difficult. We suggest that the combination of ^{99m}Tc-Sestamibi scintigraphy, and US may be more informative in such cases.

US, although operator dependent, is relatively cheap and should be carried out first in order to examine the thyroid morphology, the *in situ* parathyroid glands, when visible, and as a guide for the cytologist. A ^{99m}Tc-Sestamibi scan is necessary to detect *extra-situ* parathyroid glands and to characterize thyroid and parathyroid nodules.

References

- 1. Udelsman R, Donovan PI and Sokoll LJ (2000) One hundred consecutive minimally invasive parathyroid exploration Ann Surg 232 331–9 PMID 10973383 doi: 10.1097/00000658-200009000-00005
- Yamashita H, Ohshima A, Uchino S, Watanabe S, Yamashita H and Noguchi S (2000) Endoscopic parathyroidectomy using quick intraoperative intact parathyroid hormone assay *J Clin Surg* 55 767–9
- Thompson GB, Mullan BP, Grant CS, Gorman CA, van Heerden JA, O'Connor MK, Goellner JR and Ilstrup DM (1994) Parathyroid imaging with technetium-99msestamibi: an initial institutional experience Surgery 116 966–72 PMID 7985104
- Caixas A, Berna L, Piera J, Rigla M, Matias-Guiu X, Farrerons J and Puig-Domingo M (1995) Utility of 99mTcsestamibi scintigraphy as a first-line imaging procedure in the preoperative evaluation of hyperparathyroidism Clin Endocrinol (Oxf) 43 525–30 PMID 8548935 doi: 10.1111/j.1365-2265.1995.tb02915.x
- 5. Howe JR (2000) **Minimally invasive parathyoid surgery** Surg Clin North Am **80** 1399–426 <u>PMID 11059711</u> <u>doi:</u> <u>10.1016/S0039-6109(05)70236-X</u>
- Coakley AJ, Kettle AG, Wells CP, O'Doherty MJ and Collins RE (1989) 99Tcm sestamibi—a new agent for parathyroid imaging Nucl Med Commun 10 791-4 <u>PMID</u> 2532313 doi:10.1097/00006231-198911000-00003
- Hetrakul N, Civelek AC, Stagg CA and Udelsman R (2001) In vitro accumulation of technetium-99m-sestamibi in human parathyroid mitochondria Surgery 130 1011–8 PMID 11742331 doi: 10.1067/msy.2001.118371
- O'Doherty MJ, Kettle AG, Wells P, Collins RE and Coakley AJ (1992) Parathyroid imaging with technetium-99msestamibi: preoperative localization and tissue uptake studies *J Nucl Med* 33 313–8 PMID 1531500
- Rossitch JC, Cowan RJ, Ellis MB and Griffith RF (1995) Tc-99m sestamibi for detection of parathyroid adenoma. Comparison of single and dual tracer imaging *Clin Nucl Med* 20 220–1 <u>PMID 7750214</u> <u>doi: 10.1097/00003072-199503000-00006</u>
- 10. Rubello D, Toniato A, Pelizzo MR and Casara D (2000) Papillary thyroid carcinoma associated with parathyroid adenoma detected by pertechnetate-MIBI subtraction scintigraphy *Clin Nucl Med* **25** 898–900 <u>PMID 11079587</u> <u>doi: 10.1097/00003072-200011000-00008</u>
- 11. Gilat H, Cohen M, Feinmesser R, Benzion J, Shvero J, Segal K, Ulanovsky D, and Shpitzer T (2005) Minimally invasive procedure for resection of a parathyroid adenoma: the role of preoperative high-resolution

ultrasonography *J Clin Ultrasound* **33** 283–7 <u>PMID</u> <u>16134156 doi: 10.1002/jcu.20131</u>

- Erbil Y, Barbaros U, Yanik BT, Salmaslioglu A, Tunaci M, Adalet I, Bozbora A and Ozarmagan S (2006) Impact of gland morphology and concomitant thyroid nodules on preoperative localization of parathyroid adenomas Laryngoscope 116 580–5 PMID 16585862 doi: 10.1097/ 01.MLG.0000203411.53666.AD
- Sukan A, Reyhan M, Aydin M, Yapar AF, Sert Y, Canpolat T and Aktas A (2008) Preoperative evaluation of hyperparathyroidism: the role of dual-phase parathyroid scintigraphy and ultrasound imaging *Ann Nucl Med* 22 123–31 <u>PMID 18311537</u> <u>doi: 10.1007/ s12149-007-0086-z</u>
- 14. Barczynski M, Golkowski F, Konturek A, Buziak-Bereza M, Cichon S, Hubalewska-Dydejczyk A, Huszno B and Szybinski Z (2006) Technetium-99m-sestamibi subtraction scintigraphy vs. ultrasonography combined with a rapid parathyroid hormone assay in parathyroid aspirates in preoperative localization of parathyroid adenomas and in directing surgical approach Clin Endocrinol (Oxf) 65 106–13 <u>PMID</u> <u>16817828</u> doi: 10.1111/j.1365-2265.2006.02556.x
- 15. Stark DD, Clark OH, Gooding GA and Moss AA (1983) High resolution ultrasonography and computed tomography of thyroid lesins in patients with hyperparathyroidism *Surgery* **94** 863–8 PMID 6648798
- Regal M, Paramo C, Luna Cano R, Perez Mendez LF, Sierra JM, Rodriguez I and Garcia-Mayor RV (1999) Coexistence of primary hyperparathyroidism and thyroid disease J Endocrinol Invest 22 191–7 <u>PMID</u> <u>10219886</u>
- 17. Mihai R, Simon D and Hellman P (2009) **Imaging for** primary hyperparathyroidism—an evidence-based analysis Langenbecks Arch Surg **394** 765–84 <u>PMID</u> <u>19590890</u> doi: 10.1007/s00423-009-0534-4
- Lever EG, Refetoff S, Straus FH 2nd, Nguyen M and Kaplan EL (1983) Coexisting thyroid and parathyroid disease—are they related? Surgery 94 893–900 PMID 6648801
- dell'Erba L, Baldari S, Borsato N, Bruno G, Calò-Gabrieli G, Carletto M *et al* (2001) Retrospective analysis of the association of nodular goiter with primary and secondary hyperparathyoidism *Eur J Endocrinol* 145 429–34 PMID 11581000 doi: 10.1530/eje.0.1450429
- Burmeister LA, Sandberg M, Carty SE and Watson CG (1997) Thyroid carcinoma found at parathyroidectomy: association with primary, secondary, and tertiary hyperparathyroidism Cancer 79 1611–6 <u>PMID 9118047</u> doi: 10.1002/(SICI)1097-0142(19970415)79:83.0.CO;2

Case Reports

- 21. Maiorano E, Ambrosi A, Giorgino R, Fersini M, Pollice L and Ciampolillo A (1994) Insulin-like growth factor 1 (IGF-1) in multinodular goiters: a possible pathogenetic factor *Pathol Res Pract* **190** 1012–6 <u>PMID 7746734</u>
- 22. McCarty MF (2000) Parathyroid hormone may be a cancer promoter—an explanation for the decrease in cancer risk associated with ultraviolet light, calcium,

and vitamin D Med Hypothesis 54 475–82 PMID 10783492 doi: 10.1054/mehy.1999.0880

 Masatsugu T, Yamashita H, Noguchi S, Nishii R, Koga Y, Watanabe S *et al* (2005) Thyroid evaluation in patients with primary hyperparathyroidism *Endocrinol J* 52 177– 82 <u>PMID 15863944</u>