https://doi.org/10.6065/apem.2017.22.3.197 Ann Pediatr Endocrinol Metab 2017;22:197-202



apem

A rare case of multiple pituitary adenomas in an adolescent Cushing disease presenting as a vertebral compression fracture

Ji-Yeon Song, MD¹, Sue-Jean Mun, MD², Soon-Ki Sung, MD³, Jae-Yeon Hwang, MD⁴, Seung-Kug Baik, MD, PhD⁴, Jee Yeon Kim, MD⁵, Chong-Kun Cheon, MD, PhD¹, Su-Young Kim, MD, PhD¹ Yoo-Mi Kim, MD, PhD¹

¹Department of Pediatrics, Pusan National University Children's Hospital, Yangsan, Departments of ²Otorhinolaryngology, ³Neurosergery, ⁴Radiology, and ⁵Pathology, Pusan National University Yangsan Hospital, Yangsan, Korea

Received: 6 February, 2017 Revised: 16 March, 2017 Accepted: 27 March, 2017

Address for correspondence:

Yoo-Mi Kim, MD, PhD Department of Pediatrics, Pusan National University Children's Hospital, 20 Geumo-ro, Mulgeumeup, Yangsan 50612, Korea Tel: +82-55-360-3173 Fax: +82-55-360-2181 E-mail: ymk@pusan.ac.kr https://orcid.org/0000-0002-8440-5069 Cushing disease in children and adolescents, especially with multiple pituitary adenomas (MPAs), is very rare. We report 17-year-old boy with MPAs. He presented with a vertebral compression fracture, weight gain, short stature, headache, and hypertension. On magnetic resonance imaging (MRI), only a left pituitary microadenoma was found. After surgery, transient clinical improvement was observed but headache and hypertension were observed again after 3 months later. Follow-up MRI showed a newly developed right pituitary microadenoma 6 months after the surgery. The need for careful clinical and radiographic follow-up should be emphasized in the search for potential MPAs in patients with persistent Cushing disease.

Keywords: Adolescent, Cushing disease, Multiple pituitary adenomas, Transsphenoidal surgery

Introduction

Cushing syndrome (CS) is a rare disease in children and adolescents, and the diagnosis and management of pediatric CS are very challenging. CS is a state of chronic hypercortisolism caused by exogenous or endogenous exposure to glucocorticoids¹⁾. The overall incidence of the disease is about 0.7-2.4 cases per million persons per year, approximately 10% of which occur in children^{2,3)}. In infants and children <7 years of age, adrenal causes of CS are the most common, whereas Cushing disease is a common finding in children >7 years of age, accounting for 75%–80% of all cases of endogenous CS^{1,3)}. Ectopic adrenocorticotropic hormone (ACTH) production and tumors that produce corticotropin-releasing hormone (CRH) are very rare in the pediatric group^{2,3)}. Since the most common symptom of pediatric CS is weight gain accompanied by a lack of height gain despite insidious onset, the review of a patient's growth chart is key to distinguishing pediatric CS from simple obesity^{1,3,4)}. Early diagnosis and treatment of CS can lead to a decrease in disease-associated morbidity during childhood⁴⁾. After laboratory confirmation of hypercortisolism, localization, and lateralization are necessary for the diagnosis of CS. A pituitary magnetic resonance imaging (MRI) is a useful diagnostic imaging modality; in addition, bilateral inferior petrosal sinus sampling (IPSS) after CRH administration is helpful in identifying ACTH-secreting adenomas, which are invisible on MRI scans³⁻⁶⁾. The treatment of choice for almost all patients with Cushing disease is surgical removal through transsphenoidal surgery (TSS). Although the success rate of the first TSS is >90% and the recurrence rate is reported to be about 15% with a range of 11.5%-47.4%^{1,6,7)}, all patients require ongoing surveillance for consideration of additional treatment after TSS.

In this report, we present the case of a 17-year-old boy with Cushing disease who presented with obesity and vertebral compression fractures, and show multiple pituitary adenoma (MPA)

This is an Open Access article distributed under the terms of the Creative Commons Attribution Non-Commercial License (http:// ISSN: 2287-1012[Print] creativecommons.org/licenses/by-nc/4.0) which permits unrestricted non-commercial use, distribution, and reproduction in any medium, provided the original work is properly cited.

through a second TSS.

Case report

A 17-year-old boy was referred to Pusan National University Children's Hospital for evaluation of a vertebral compression fracture and obesity. The subject's height and weight were 149.5 cm (-4.1 standard deviation score [SDS]) and 63.6 kg (-0.1 SDS), respectively. The midparental height was 178 cm (father was 178 cm and mother was 165 cm), and there was no family history of pituitary tumors or developmental delay. His body mass index (BMI) was 28.5 kg/m² (3.0 SDS). The subject had gained 23 kg, but he had not grown in height over the course of 4 years (Fig. 1A). Since the patient attended a special school owing to an intellectual disability of unknown origin (intelligence quotient, 65), growth failure and obesity were neglected despite typical Cushingoid features, including a buffalo hump, central obese, moon-shaped face, multiple abdominal striae, relatively thin limbs, hypertrichosis, and acanthosis nigricans that had been apparent for 4 years (Fig. 1B, C). A selective serotonin receptor inhibitor had been prescribed for a mood disorder. The testicular volume was 8 mL, and the Tanner stage III pubic hair was observed. The bone age was 2 years behind his chronological age; in addition, a simple X-ray of the whole spine showed osteopenia and multiple compression fractures on the T9, L2, and L3 vertebral bodies (Fig. 2A). Furthermore, T-scores of the bone mineral densiometry (BMD) at lumbar spine and hip were -4.9 and -2.7, respectively.

Plasma ACTH at 8 AM and 24-hour urinary free cortisol (UFC) levels were elevated to 68.5 pg/mL and 228.5 μ g/day (normal, <50 μ g/day), respectively. Serum cortisol levels at 8 AM and 8 PM were 31.1 μ g/dL and 15.1 μ g/dL, respectively, which represented a loss of diurnal rhythm (Table 1). The serum cortisol, plasma ACTH, and 24-hour UFC levels after a

low-dose dexamethasone suppression test for 2 days (0.5 mg every 6 hours) were 22.9 µg/dL, 86.7 pg/mL, and 1,363.7 µg/

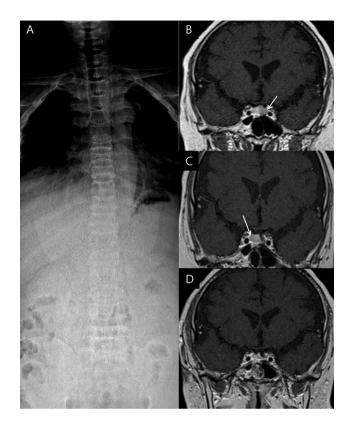

Fig. 2. Simple spinal X-ray and serial pituitary magnetic resonance images of a patient with Cushing disease. (A) Spinal X-ray showing diffuse osteopenia and a compression fracture of the T9, L2, and T3 vertebral bodies. (B) T2-weighted coronal view showing an 8-mm microadenoma in the left pituitary gland (white arrow). (C) T2-weighted coronal view after the first operation showing a 9-mm microadenoma in the right pituitary gland (white arrow). (D) T2-weighted coronal view after the second operation showing a homogenous pituitary gland.

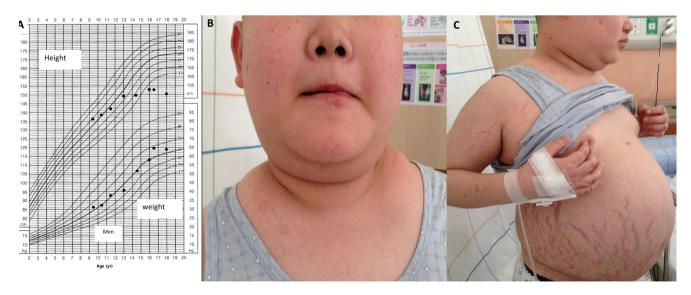

Fig. 1. Growth curve (A) and clinical photos of a patient with Cushing disease showing typical Cushingoid features, including a moon shaped face, buffalo hump, multiple abdominal striae, central obesity, and hypertrichosis (B, C).

day, respectively, and they were not suppressed. A high-dose dexamethasone suppression test for 2 days (2 mg every 6 hours) revealed that the serum cortisol, plasma ACTH, and 24-hour UFC levels were suppressed to 0.75 µg/dL, 27.3 pg/mL, and 5.1 µg/day, respectively. A pituitary MRI suggested an 8-mm microadenoma on the left side of the pituitary gland (Fig. 2A). Bilateral IPSS was performed to confirm the laterality and localization of ACTH secretion from the right or left pituitary gland. The ratio of inferior petrosal sinus (IPS) to the peripheral blood (P) level of ACTH before CRH injection was 9.75 (reference level >2), and the IPS/P after CRH injection was more than 8.67 (reference level >3), which indicated the presence of an ACTH-secreting adenoma. However, all ACTH peaks in the patient's left and right sides were more than 1,500 pg/mL and we could not determine the laterality of ACTH secretion (Table 2). During the operation, the surgeon decided to perform a left microadenomectomy; this was because there was no visible tumor in the right pituitary gland and the pathology results of the biopsied tissue were consistent with an ACTH-secreting adenoma. The gross finding of the specimen revealed a yellow-white soft tissue. Serum cortisol and 24-hour UFC were obtained 2 days after TSS. Morning cortisol and ACTH levels were decreased from 31.1 to $5.7 \,\mu$ g/dL and from 68.5 to $6.7 \,$ pg/mL, respectively. However, the 24-hour UFC level was elevated from 228.5 to 302.1 μ g/day. After the operation, the persistent headache was improved, and hypertensive drugs could be tapered for a while. However, there was no weight reduction. Three months after TSS, the subject's BMI had not improved, and headache and hypertension were observed again.

Serum cortisol, plasma ACTH, and 24-hour UFC levels were increased to 27.2 μ g/dL, 25.4 pg/mL, and 232.2 μ g/day, respectively, for 6 months after the left microadenomectomy. A follow-up pituitary MRI revealed a 9-mm microadenoma, which had not been identified in the previous MRI (Fig. 2B), in

Table 1. Levels of baseline and fellow up	mouning ACTH contical and 24 hour uning	wy free contical according to clinical course
Table 1. Levels of baseline and follow-up	morning ACTT, cortisol, and 24-nour unit	ary free cortisol according to clinical course

		J i i i i			<u> </u>	
Variable	At initial evaluation	Low-dose DXM	High-dose DXM	2 Days after 1st TSS	2 Days after 2nd TSS	The latest evaluation
8 AM Cortisol (µg/dL)	31.12	22.89	0.75	5.74	26.08	20.60
8 AM ACTH (pg/mL)	86.37	79.47	27.32	6.77	20.48	25.31
24-Hour UFC (µg/day)	228.5	136.7	5.1	302.1	229.7	727.6

ACTH, adrenocorticotrophic hormone; DXM, dexamethasone; TSS, transsphenoidal surgery; UFC, urinary free cortisol.

Table 2. Levels of ACTH and ratio of central to peripheral ACTH measured during bilateral inferior petrosal sinus sampling after injection of the corticotropin-releasing hormone

	1 3					
	Peripheral (pg/mL)	IPS (Rt) (pg/mL)	IPS (Lt) (pg/mL)	Rt/peripheral (ratio)	Lt/peripheral (ratio)	Rt/Lt (ratio)
Baseline	33.02	321.9	476.4	9.75	14.43	0.68
1 Min	28.77	863.2	1280	30.00	44.49	0.67
3 Min	63.76	>1,500	>1,500	>23.53	>23.53	1
5 Min	109.7	>1,500	>1,500	>13.67	>13.67	1
10 Min	173.1	>1,500	>1,500	>8.67	>8.67	1

ACTH, adrenocorticotrophic hormone; IPS, inferior petrosal sinus; Rt, right; Lt, left.

Table 3. The laboratory findings and profiles of the hormone in the baseline and provocation tests

Variable	At diagnosis	After 1st TSS	Before 2nd TSS	After 2nd TSS	Latest evaluation	Normal range (baseline)
GH basal/peak (ng/mL)	-	0.065/0.74	-	0.09/1.10	-	0.02-1.23
TSH basal/peak (uIU/mL)	0.9375	0.28/4.54	0.4892	0.3344/5.68	0.4268	0.27-4.2
LH basal/peak (mIU/mL)	1.15	1.85/22.83	1.97	2.68/20.68	2.11	1.7-8.6
FSH basal/peak (mIU/mL)	12.57	14.24/41.47	15.23	10.46/22.06	8.25	1.5-12.4
Cortisol basal/peak (µg/dL)	29.4	14.26/39.36	17.78	22.36/40.44	20.96	6.2-19.4
Prolactin basal/peak (ng/mL)	0.252	2.5/1	-	0.288/5.23	-	4.04-15.2
IGF-1 (ng/mL)	242.3	265.9	249.7	222.7	293	131-490
IGF-BP3 (ng/mL)	4,740	4,740	3,990	4,020	3,420	3,100-7,900
Free T4 (ng/dL)	1.05	0.91	1.02	0.92	0.96	0.7-1.48
Testosterone (ng/mL)	0.190	0.604	0.867	0.714	0.772	1.2-10.19
Total cholesterol (mg/dL)	275	238	139	163	156	0-200
LDL-C (mg/dL)	188	174	91	106	89	0-110
Triglyceride (mg/dL)	244	216	143	121	202	0-150
HbA _{1c} (%)	5.1	-	5.2	5.2	5.5	4–6
Glucose (mg/dL)	95	94	96	94	101	74–100

TSS, transsphenoidal surgery; GH, growth hormone; TSH, thyroid stimulating hormone; LH, lutenizing hormone; FSH, follicle-stimulating hormone; IGF-1, Insulin-like growth factor 1; IGF-BP3, Insulin-like growth factor-binding protein 3; LDL-C, low-density lipoprotein cholesterol; HDA_{1c}, glycosylated hemoglobin.

the right pituitary. The right microadenomectomy was treated with TSS, and the histological findings confirmed an MPA positive for ACTH, growth hormone (GH), thyroid stimulating hormone, gonadotropins (luteinizing hormone and folliclestimulating hormone), and prolactin. The gross finding of the surgical specimen was not different compared to the previous adenoma.

Two days after the second operation, serum cortisol and plasma ACTH levels were consistently elevated to $18.4 \,\mu$ g/dL and 26.6 pg/mL, respectively. Although a follow-up pituitary MRI after the right microadenomectomy demonstrated no evidence of a pituitary tumor (Fig. 2C), serum cortisol, plasma ACTH, and 24-hour UFC levels remained elevated to $17.9 \,\mu$ g/dL, $15.1 \,p$ g/mL, and $416.0 \,\mu$ g/day, respectively. A combined pituitary hormone function test was performed twice after each surgery, only revealing a deficiency in GH (Table 3). However, GH therapy was withheld due to the possibility of invisible tumor growth.

Since hypercortisolemia in this subject was not resolved despite a repeated TSS and since no visible tumor in MRI was identified, we recommended that the patient's parents consider additional options, such as total removal of the pituitary gland, radiotherapy, or bilateral adrenalectomy. However, the patient and his family chose to have a follow-up MRI before deciding on an additional therapeutic option. The patient continued medications of oral calcium carbonate combined with calciferol daily and intravenous bisphosphonate (1 mg/kg/day over 3 consecutive days) every 4 months to treat osteoporosis. There was no additional fracture at the onset of osteoporosis treatment, and the T-scores of BMD at lumbar spine and hip had improved to -4.3 and -2.6, respectively, after 1 year of treatment. The subject was also treated with 3-hydroxy-3-methylglutarylcoenzyme A reductase inhibitor and angiotensin-converting enzyme inhibitor for persistent dyslipidemia and hypertension.

We obtained the written informed consent for publication from the patient and his parents.

Discussion

This report describes an adolescent patient with latediagnosed Cushing disease who showed a compression fracture, rapid weight gain, growth failure, and delay in pubertal progression. This report also shows that the patient needed TSS twice due to 2 distinct pituitary adenomas.

Patients with late-diagnosed CS have more severe medical problems than those who are diagnosed early; these medical problems include cardiovascular risk factors such as diabetes mellitus, hypertension, hyperglycemia, hyperlipidemia, obesity, osteoporosis, and even death¹. Inadequately treated Cushing disease patients have a 4–5 times higher mortality rate than the general population^{1,8}. Therefore, early diagnosis and treatment of Cushing disease is important for a successful prognosis without complications¹.

In general, a pituitary MRI is the main tool used to confirm the presence or absence of a pituitary adenoma; it should be

200 www.e-apem.org

performed in thin sections with a high resolution and contrast (gadolinium). However, microadenomas are more common in Cushing disease, and a ~50% detection rate in MRIs means it is difficult to identify a definite pituitary tumor^{1,3,6)}. To obtain an accurate diagnosis, the most direct method is to measure ACTH in the pituitary venous drainage by IPSS^{9,10)}. IPSS is a highly invasive procedure requiring technical expertise; it has successful catheterization rates that are described in the literature as ranging from 65%-100%¹¹⁾. Since an MRI failed to identify Cushing disease in some patients, bilateral IPSS could be helpful for lateralization of a tumor together with close monitoring of hormone status^{1,3,4,9)}. According to a recent consensus, IPSS should be performed for a microadenoma less than 6 mm in a pituitary MRI⁹. IPSS can also detect an occult ectopic ACTH secreting tumor^{9,10)}. In our subject, bilateral IPSS markedly showed ACTH secretion from the right and left side-despite the visibility of only an 8-mm-sized left pituitary microadenoma on a brain MRI scan. Furthermore, a newly developed right pituitary microadenoma was visible on a repeat brain MRI taken 6 months after the first surgery. The latter microadenoma was confirmed with MPA; however, only the clinical manifestation of hypercortisolemia was present in our case. MPA are defined as two more immunocytochemically and/or morphologically distinct tumors that are detected in only 0.37%-2.6% of surgical specimens and in 1.6%-3.3% of Cushing disease patients^{12,13)}. Therefore, pathologic examination after surgical removal is important for definite diagnosis of MPA¹²⁾. MPA are frequently nonfunctional and small-sized, and they show low imaging detection and high surgical failure^{12,13)}. However, the most common clinical presentation is CS (38%) and then acromegaly (34.9%) for 64 patients with MPAs¹²). Since limited information is available for genetic or epigenetic changes in MPA, the pathogenesis of MPA remains elusive¹².

Selective adenomectomy by TSS is the treatment of choice for Cushing's disease^{1-4,8)}. The remission and recurrence rates after TSS have been reported to be in the ranges of 65%-95% and 8%–35%, respectively¹⁴⁻¹⁶. Several factors may influence remission in Cushing disease, such as preoperative ACTH level, UFC levels, adenoma size, localization on MRI, intraoperative tumor visualization, dural invasion, histological confirmation of corticotroph adenomas, skillful surgery, and age of patient. Monitoring levels of early morning serum cortisol and 24-hour UFC are most commonly used when determining remission or recurrence after TSS⁷⁾. A biochemical cure was defined using a morning serum cortisol level; a cutoff of 5 µg/dL was most widely employed despite a range from $5-10 \mu g/dL$ (50–275.9 nmol/L) during the first week after surgery^{6-8,14,16)}. Since the serum nadir cortisol after initial TSS slightly exceeded 5 µg/ dL and since IPSS before surgery revealed no laterality in this subject, it is difficult to define "incomplete resection" or "recurrence" in our case. Because we also administered a stress dose of hydrocortisone immediately after surgery, free UFC is not a reliable marker to assess endogenous cortisol status. On radiologic findings, recurrence after the initial TSS was apparent; unfortunately, the second operation showed intermediate

failure to reduce hypercortisolism despite inconclusive MRI findings. Since IPSS results were not compatible with imaging at diagnosis and the interval was too short to identify a new adenoma after surgery, occult MPA might have been present at the moment of diagnosis of Cushing disease. Periodic imaging follow-up will be needed in this subject.

In addition to the possibility of incomplete resection of an invisible pituitary adenoma, tumor invasion in the cavernous sinus could be present in this subject. A recent report showed ectopic ACTH-secreting pituitary adenomas, which were found in patients with bilateral peak ACTH on IPSS. The report also showed invisible ACTH-secreting adenomas in patients who were diagnosed with ectopic ACTH-secreting pituitary adenomas in the cavernous sinus or ethmoid sinus¹⁷⁾. In our case, a review of the MRI scans showed no identifiable mass on the follow-up pituitary MRI, and additional treatment was needed for persistent hypercortisolemia. Persistent or recurrent Cushing disease patients can be managed with alternative treatments such as medical therapy, radiotherapy, or total removal of the adrenal or pituitary glands²). As the patient and his family members refused additional brain surgery, we considered medical adrenalectomy, surgical bilateral adrenalectomy, or radiotherapy as treatment options. Bilateral adrenalectomy leads to an immediate reduction in hypercortisolemia, and it requires administration of glucocorticoid and mineralcorticoid hormones as well as monitoring for the possibility of corticotroph tumor progression^{15,18)}. The success rate of radiotherapy is 40%-70% without an immediate therapeutic effect; pituitary insufficiency and infertility are generally expected side effects^{7,8,15)}.

In conclusion, we reported the clinical course of Cushing disease with 2 distinct pituitary adenomas. Since there is no consensus as to the best treatment for relapsing or persistent Cushing disease and since only a few cases of MPA among pediatric Cushing disease have been reported, a close followup of tumor status, severity of hypercortisolism, and patients' perspectives are the major parameters used to determine the best treatment option for each patient. In addition, early recognition and diagnosis of pediatric Cushing disease would lead to earlier recovery, improved growth, and better quality of life.

Conflict of interest

No potential conflict of interest relevant to this article was reported.

Acknowledgments

The authors would like to thank the patient and his parents for participating in this study, which was supported by a research grant from Pusan National University Yangsan Hospital.

References

- 1. Lacroix A, Feelders RA, Stratakis CA, Nieman LK. Cushing's syndrome. Lancet 2015;386:913-27.
- Storr HL, Chan LF, Grossman AB, Savage MO. Paediatric Cushing's syndrome: epidemiology, investigation and therapeutic advances. Trends Endocrinol Metab 2007; 18:167-74.
- 3. Stratakis CA. Cushing syndrome in pediatrics. Endocrinol Metab Clin North Am 2012;41:793-803.
- Storr HL, Savage MO. Management of endocrine disease: paediatric Cushing's disease. Eur J Endocrinol 2015;173: R35-45.
- Güemes M, Murray PG, Brain CE, Spoudeas HA, Peters CJ, Hindmarsh PC, et al. Management of Cushing syndrome in children and adolescents: experience of a single tertiary centre. Eur J Pediatr 2016;175:967-76.
- Storr HL, Drake WM, Evanson J, Matson M, Berney DM, Grossman AB, et al. Endonasal endoscopic transsphenoidal pituitary surgery: early experience and outcome in paediatric Cushing's disease. Clin Endocrinol (Oxf) 2014;80:270-6.
- Petersenn S, Beckers A, Ferone D, van der Lely A, Bollerslev J, Boscaro M, et al. Therapy of endocrine disease: outcomes in patients with Cushing's disease undergoing transsphenoidal surgery: systematic review assessing criteria used to define remission and recurrence. Eur J Endocrinol 2015;172:R227-39.
- 8. Pivonello R, De Leo M, Cozzolino A, Colao A. The treatment of Cushing's disease. Endocr Rev 2015;36:385-486.
- 9. Zampetti B, Grossrubatscher E, Dalino Ciaramella P, Boccardi E, Loli P. Bilateral inferior petrosal sinus sampling. Endocr Connect 2016;5:R12-25.
- Sheth SA, Mian MK, Neal J, Tritos NA, Nachtigall L, Klibanski A, et al. Transsphenoidal surgery for cushing disease after nondiagnostic inferior petrosal sinus sampling. Neurosurgery 2012;71:14-22.
- 11. Potts MB, Shah JK, Molinaro AM, Blevins LS, Tyrrell JB, Kunwar S, et al. Cavernous and inferior petrosal sinus sampling and dynamic magnetic resonance imaging in the preoperative evaluation of Cushing's disease. J Neurooncol 2014;116:593-600.
- 12. Budan RM, Georgescu CE. Multiple pituitary adenomas: a systematic review. Front Endocrinol (Lausanne) 2016;7:1.
- 13. Pu J, Wang Z, Zhou H, Zhong A, Jin K, Ruan L, et al. Isolated double adrenocorticotropic hormone-secreting pituitary adenomas: a case report and review of the literature. Oncol Lett 2016;12:585-90.
- 14. Rutkowski MJ, Flanigan PM, Aghi MK. Update on the management of recurrent Cushing's disease. Neurosurg Focus 2015;38:E16.
- Bertagna X, Guignat L. Approach to the Cushing's disease patient with persistent/recurrent hypercortisolism after pituitary surgery. J Clin Endocrinol Metab 2013;98:1307-

18.

- Chandler WF, Barkan AL, Hollon T, Sakharova A, Sack J, Brahma B, et al. Outcome of transphenoidal surgery for Cushing disease: a single-center experience over 32 years. Neurosurgery 2016;78:216-23.
- 17. Lonser RR, Ksendzovsky A, Wind JJ, Vortmeyer AO,

Oldfield EH. Prospective evaluation of the characteristics and incidence of adenoma-associated dural invasion in Cushing disease. J Neurosurg 2012;116:272-9.

 Savage MO, Chan LF, Afshar F, Plowman PN, Grossman AB, Storr HL. Advances in the management of paediatric Cushing's disease. Horm Res 2008;69:327-33.