

Available online at www.sciencedirect.com

ScienceDirect

journal homepage: www.elsevier.com/locate/radcr



Case report

Giant gossypiboma presenting as a pelvic mass

Hakki Celik, MD^{a,*}, Isil Basara Akin, Associate Professor^a, Canan Altay, Associate Professor^a, Tayfun Bisgin, MD^b, Funda Obuz, Professor^a

ARTICLE INFO

Article history:
Received 15 July 2021
Revised 25 July 2021
Accepted 26 July 2021
Available online 26 August 2021

Keywords:
Gossypiboma
Retained surgical sponge
Radiography
Ultrasonography
Computed Tomography
Surgery

ABSTRACT

Gossypiboma is a foreign object, such as a mass of cotton matrix or a sponge, that is left behind in a body cavity during surgery. It is uncommon, mostly asymptomatic, and hard to diagnose. It may be incorrectly diagnosed preoperatively, which can lead to unnecessary invasive diagnostic procedures and operations. It should be included in the differential diagnosis of soft-tissue masses detected in patients with a history of a prior operation. We present a case of 36-year-old female who referred to emergency room with severe abdominal pain and distension. Imaging revealed a giant intra-abdominal mass resembling a soft tissue tumor, but revealed to be a giant gossypiboma caused by a sponge that was forgotten during previous ectopic pregnancy surgery. This case differs from others with the absence of findings supporting gossypiboma such as calcification or trapped gas bubbles and emphasizes the importance of this potentially life-threatening complication of surgery.

© 2021 The Authors. Published by Elsevier Inc. on behalf of University of Washington.

This is an open access article under the CC BY-NC-ND license (http://creativecommons.org/licenses/by-nc-nd/4.0/)

Gossypiboma is a foreign object, such as a mass of cotton matrix or a sponge, that is left behind in a body cavity during surgery. This word is derived from gossypium (Latin for "cotton") and boma (Swahili for "place of concealment"). Its synonyms; retained surgical sponge, textiloma and cottonoid, are still used [1]. The exact incidence of intra-abdominal foreign bodies is hard to determine mainly due to medico-legal implications. [2,3]. Patients with gossypiboma can remain asymptomatic for years [1]. The manifestations and complications vary widely; thus, diagnosis tends to be difficult, and some cases involve significant patient morbidity. The clinical manifestations of gossypiboma depends on the extent of bacterial contamination and the location of the material within

the body cavity [4]. In this case report, we present a case resembling a soft tissue tumor, but revealed to be a giant intraabdominal gossypiboma caused by a sponge that was forgotten during previous ectopic pregnancy surgery. We aimed to present this case because it differs from other typical cases with the absence of findings supporting gossypiboma such as calcification or trapped gas bubbles.

Case report

A-36-year-old female patient was referred to emergency room in our hospital with severe abdominal pain and distension.

E-mail address: hakkicelikmd@gmail.com (H. Celik).

^a Department of Radiology, Dokuz Eylul University Faculty of Medicine, Izmir, Turkey

^b Department of General Surgery, Dokuz Eylul University Faculty of Medicine, Izmir, Turkey

^{*} Competing interests: All authors have no conflict of interest to declare.

^{*} Corresponding author.

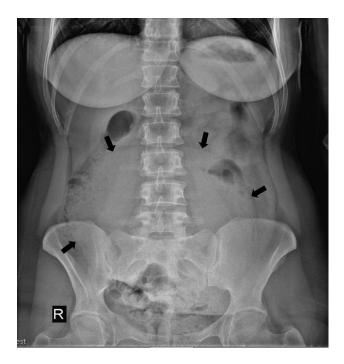

Fig. 1 – Abdominal radiograph shows a barely perceptible, centrally located soft tissue mass.

The pain was constant and localized into whole abdominal quadrants. Physical examination revealed marked tenderness in whole abdomen. The patient had a history of ectopic pregnancy operation seven years ago. Her laboratory tests including white blood cell count and C-reactive protein were in normal limits. Abdominal radiograph showed a centrally located soft-tissue mass (Fig.1). US showed a well-defined cystic mass with distinct hyperechoic wavy structures causing intense posterior acoustic shadowing (Fig. 2). An enhanced abdominal CT scan was performed subsequently. CT revealed an ovoid mass measuring 20 cm in diameter with an enhancing capsule in the umbilical region containing wavy striped high-density areas (Fig. 3). Intraabdominal tumor, abscess and gossypiboma were considered in the differential diagnosis. After the surgical consultation, operation was decided. At exploratory laparotomy, a well-circumscribed firm mass was detected with extensive adhesions to a loop of the small bowel posteriorly (Fig. 4). Numerous adhesions were released, and the pelvic mass was excised with the adherent small bowel and its mesentery. In pathology evaluation, the diagnosis of gossypiboma was verified.

Discussion

Wilson reported the first case of a gossypiboma in 1884. Since the beginning of the twentieth century, it has been recommended to use radiopaque sponges to prevent the gossypiboma cases [4]. Theatre 'swab counts' at the end of a procedure before 'closing up' are typically undertaken to prevent re-

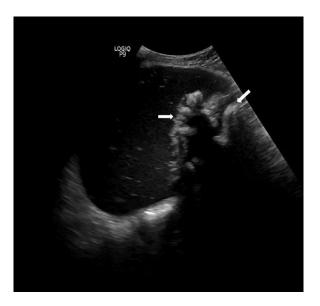

Fig. 2 – Transabdominal ultrasound demonstrates a well-defined cystic mass with distinct hyperechoic wavy structures (arrows) causing intense posterior acoustic shadowing.

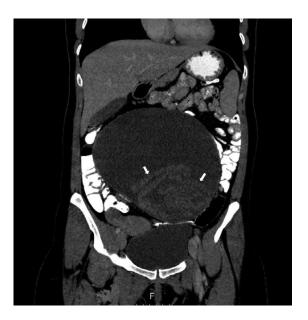

Fig. 3 – Contrast enhanced coronal CT image shows (or demonstrates) a mass with a thin, enhancing capsule in the umbilical region containing wavy striped high-density areas (arrows).

tained foreign bodies [5]. Miscounting surgical sponges could be the cause in our patient.

Intra-abdominal gossypibomas are infrequently reported conditions. They can cause serious complications, and they can remain asymptomatic for years. Clinical manifestations of gossypiboma are related to bacterial contamination and location of the sponge within the body cavity.

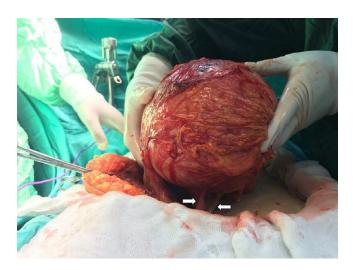

Fig. 4 – At exploratory laparotomy, a well-circumscribed firm mass was found with extensive adhesions to a loop of the small intestine posteriorly (arrows).

Cotton laparotomy sponges can lead to two foreign body reactions when left behind in the human body [6]. The first type is a septic reaction with an exudative response. The human body tries to expel the foreign material either externally or into a hollow viscous creating a fistula or abscess [1]. Patients with this type of reaction are usually symptomatic in the early postoperative phase and require immediate surgical interventions. The second type is an aseptic fibrinous reaction resulting in adhesions, encapsulation and, ultimately, foreign body granuloma formation [6]. This type of reaction is usually clinically silent and may remain inactive for many years after the initial surgery [7].

Gossypiboma may be found incidentally on imaging as a mass or may present with nonspecific complaints mimicking an obstructive pathology, such as abdominal pain, nausea and vomiting [8]. Adhesions and encapsulation are common features of gossypiboma, and the lesion may present as a mass, as in our case. Similarly, the mass in our case was detected as a solid appearance on CT. In such cases, the differential diagnosis typically includes tumors. US findings include wellcircumscribed lesion appearance featuring a waved hyperechoic area with a dense acoustic shadowing. On CT scans, gossypiboma has been classically described in the literature as a well-defined soft tissue mass with a whorled texture or a spongiform pattern with trapped gas bubbles [9]. Although gas bubbles are considered a characteristic feature of gossypiboma on CT scans, they are only present in a minority of cases [9]. In our case, we have not seen any gas bubbles trapped in the mass on CT scan. Calcifications of the wall surrounding the mass may be observed as well. Contrast enhancement may be seen in the capsule as in our patient, but it is not a distinctive finding for gossypiboma.

Gossypiboma may produce serious complications. The most commonly reported complications associated with gossypiboma include intestinal obstruction, abscess formation, erosion of the gastrointestinal or genitourinary tract, leading to fistulas, sepsis and death [10]. The mortality rate

from gossypiboma is strikingly high; it has been estimated as many as 35% of patients with gossypiboma will die from a related complication [1]. Early recognition of gossypiboma followed by immediate surgical retrieval usually results in excellent prognosis. In case of delayed diagnosis, the morbidity and mortality increase substantially as major operations are often required in these situations [1].

Conclusion

Gossypibomas are uncommon, mostly asymptomatic, and hard to diagnose. Gossypiboma should be included in the differential diagnosis of soft-tissue masses detected in patients with a history of a prior operation.

Ethical approval

Not required.

Patient consent

Written informed consent was obtained from the patient for the publication of this case report.

REFERENCES

- [1] Lauwers PR, Van Hee RH. Intraperitoneal gossypibomas: the need to count sponges. World J Surg 2000;24:521–7.
- [2] Kaiser CW, Friedman S, Spurling KP, Slowick T, Kaiser HA. The retained surgical sponge. Ann Surg 1996;224:79–84.
- [3] Gawande AA, Studdert DM, Orav EJ, Brennan TA, Zinner MJ. Risk factors for retained instruments and sponges after surgery from the departments of surgery A. N Engl J Med 2003;348:229–64.
- [4] Hyslop JW, Maull KI. Natural history of the retained surgical sponge. South Med J 1982;75:657–60.
- [5] Yamamura N, Nakajima K, Takahashi T, Uemura M, Nishitani A, Souma Y, et al. Intra-abdominal textiloma. A retained surgical sponge mimicking a gastric gastrointestinal stromal tumor: report of a case. Surg Today 2008;38:552–4.
- [6] Sturdy JH, Baird RM, Gerein AN. Surgical sponges: a cause of granuloma and adhesion formation. Ann Surg 1967;165:128–34.
- [7] Rajput A, Loud PA, Gibbs JF, Kraybill WG. Diagnostic challenges in patients with tumors: Case 1. Gossypiboma (foreign body) manifesting 30 years after laparotomy. J Clin Oncol 2003;21:3700–1.
- [8] Rappaport W, Haynes K. The retained surgical sponge following intra-abdominal surgery: a continuing problem. Arch Surg 1990;125:405–7.
- [9] Kalovidouris A, Kehagias D, Moulopoulos L, Gouliamos A, Pentea S, Vlahos L. Abdominal retained surgical sponges: CT appearance. Eur Radiol 1999;9:1407–10.
- [10] Yildirim S, Tarim A, Nursal TZ, Yildirim T, Caliskan K, Torer N, et al. Retained surgical sponge (gossypiboma) after intraabdominal or retroperitoneal surgery: 14 cases treated at a single center. Langenbeck's arch surg 2006;391:390–5.