

CASE REPORT

Open Access



# A 33-year-old patient with human immunodeficiency virus on antiretroviral therapy with efavirenz-induced complex partial seizures: a case report

Nathan Yakubu Shehu<sup>1\*</sup>, Victor Ojeh<sup>1†</sup>, Godwin Osaigbovo<sup>1†</sup>, Patricia Agaba<sup>1,2</sup> and Oche Agbaji<sup>1,2</sup>

## Abstract

**Background:** Efavirenz is a commonly prescribed antiretroviral drug that is largely well tolerated. However, seizure disorder is a rare side effect. Prompt identification and immediate replacement of efavirenz with an alternative drug would effectively stop the seizures. To the best of our knowledge, we present the first reported case in the literature of complex partial seizures arising due to efavirenz.

**Case presentation:** We report a case of a 33-year-old Nigerian man treated with an efavirenz-based antiretroviral regimen for human immunodeficiency virus infection. He presented with seizures soon after commencement of antiretroviral drugs. His magnetic resonance imaging results were unremarkable. His blood levels of sodium, glucose, urea, and creatinine were within normal limits. However, his electroencephalogram showed intermittent bursts of high-voltage sharp waves and spikes bilaterally over frontotemporoparietal regions, a finding consistent with complex partial seizures. His efavirenz plasma level was 209.55 µg/ml. His seizures stopped following a switch to a non-efavirenz-based regimen.

**Conclusions:** This report brings to light the occurrence of complex partial seizures in patients on efavirenz. It also demonstrates the effective resolution of seizures when efavirenz treatment is replaced with a non-efavirenz-based regimen.

**Keywords:** Efavirenz, Seizures, HIV

## Background

The 2010 global estimate of persons living with HIV was 33.4 million, with about 22.5 million (67 %) living in sub-Saharan Africa [1]. Highly active antiretroviral therapy (HAART) is essential in the reduction of morbidity and mortality related to HIV infection. It improves the quality of life and life expectancy of individuals with HIV infection. HAART results in sustained suppression of plasma HIV viral load and a significant improvement in immune status as measured by absolute and percentage cluster of differentiation 4-positive (CD4<sup>+</sup>) counts [2, 3]. Efavirenz is a commonly prescribed antiretroviral drug.

Although adherence to antiretroviral drug therapies is invaluable in the successful management of patients with HIV [4], adverse drug reactions are a major factor militating against use of these drugs [5]. Efavirenz frequently causes central nervous system (CNS) symptoms such as dizziness and hallucinations [6]; it can also precipitate psychosis, especially in patients with a previous history of psychiatric illness [7]. Seizure disorder is a documented side effect of efavirenz [8]. There are some case reports of efavirenz causing various types of seizure disorders, such as status epilepticus and absence seizures [8, 9].

## Case presentation

A 33-year-old Nigerian man who presented with HIV infection was commenced on HAART (tenofovir 300 mg, emtricitabine 200 mg, and efavirenz 600 mg) for about

\* Correspondence: nyshehu@yahoo.com

†Equal contributors

<sup>1</sup>Jos University Teaching Hospital, Jos, Plateau State, Nigeria

Full list of author information is available at the end of the article

1 month and then developed generalized tonic-clonic seizures that occurred once in 3 months. He had no preceding history of seizures or family history of seizures, nor did he have any history suggestive of CNS infection or any use of psychotropic drugs or other form of drug treatment.

His clinical examination results were normal. His blood pressure was 120/80 mmHg; his baseline CD4 count was 130 cells/mm<sup>3</sup>; his blood sodium and glucose levels were normal at 137 mmol/L and 5.5 mmol/L, respectively; and his urea and creatinine were also within normal limits. Although his magnetic resonance imaging findings were unremarkable, an electroencephalogram showed intermittent bursts of high-voltage sharp waves and spikes bilaterally over frontotemporoparietal regions, consistent with complex partial seizures (Fig. 1). The patient was initially administered sodium valproate with no appreciable control of seizures. His efavirenz plasma level was measured using high-performance liquid chromatography and was found to be 209.55 µg/ml. Efavirenz was subsequently replaced with nevirapine, resulting

in instant resolution of his seizures. He has been seizure free for 3 years and has not required the use of any anticonvulsant. A repeat electroencephalogram showed no sign of seizure activity (Fig. 2).

## Discussion

Efavirenz readily crosses the blood-brain barrier owing to its lipophilic nature. It attains a therapeutic concentration in the cerebrospinal fluid that is about 0.5–1.2 % of its corresponding plasma level [10]. Over 50 % of individuals initiated on an efavirenz-based regimen complain of CNS-related side effects. However, these side effects are usually mild and resolve within 1 month of initiating therapy. A rare but well-documented adverse effect of efavirenz is seizure disorder. Our patient showed evidence of complex partial seizures that persisted despite intervention with an antiepileptic drug (sodium valproate). His seizures resolved following replacement of efavirenz with nevirapine in the antiretroviral regimen.

Measurement of our patient's efavirenz plasma concentration revealed an extremely high value of 209.55 µg/ml (normal range 1–4 µg/ml) [11]. Conflicting findings have





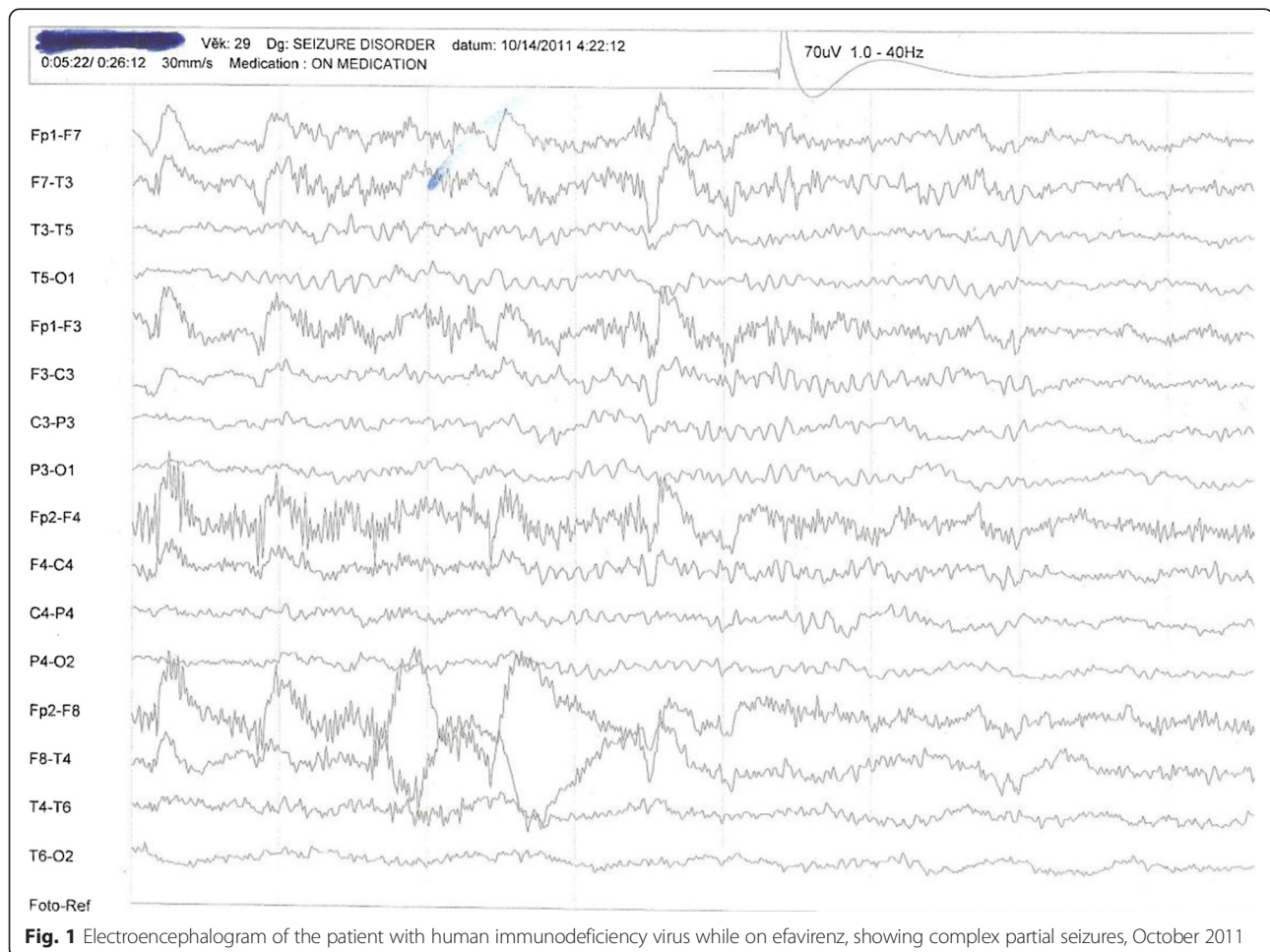

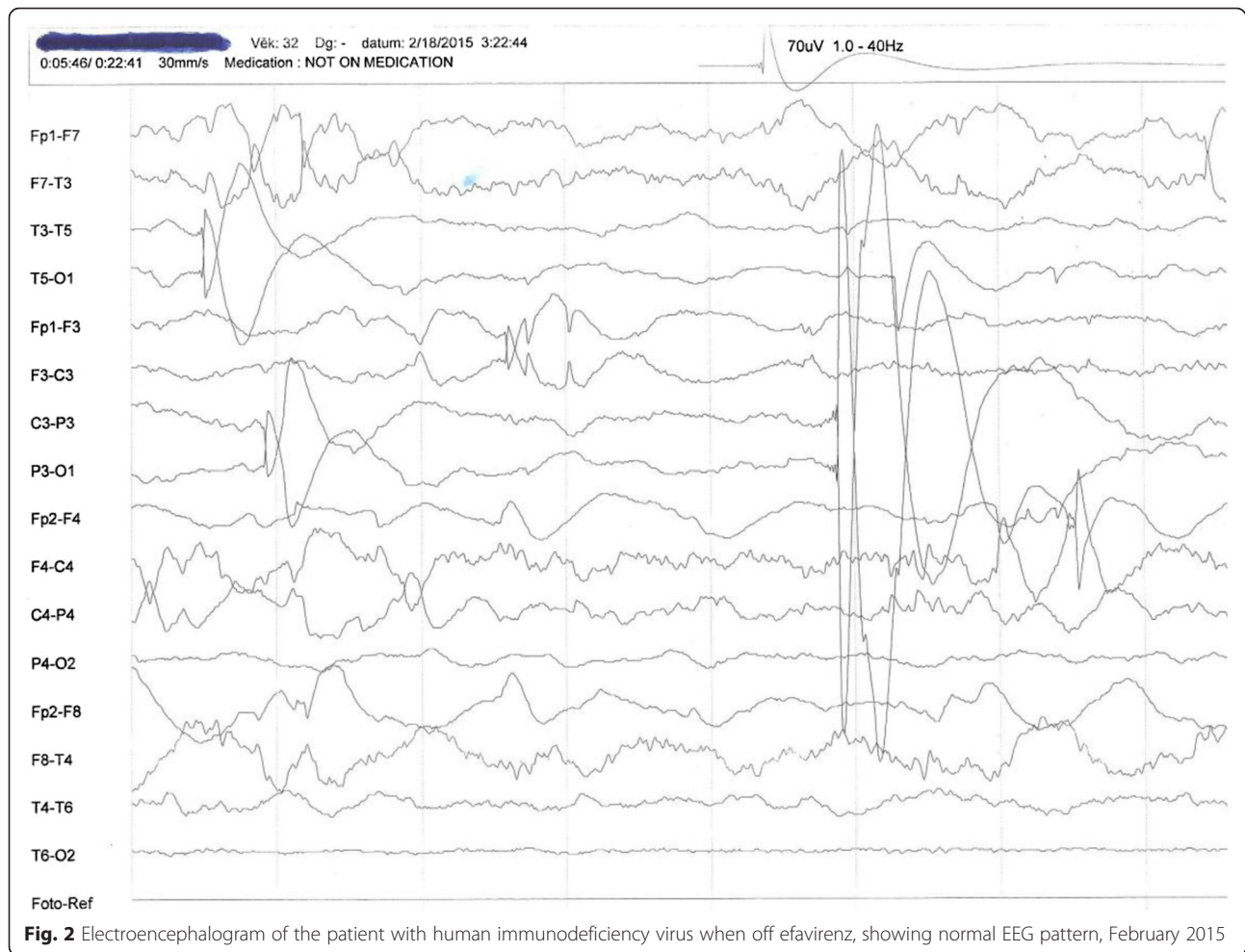

been reported regarding the association between efavirenz plasma levels and neuropsychiatric adverse events. Researchers in some studies have reported that higher efavirenz concentration predisposes patients to CNS toxicity [6, 12], whereas others have reported no relationship at all [14]. The abnormal level of efavirenz observed in our patient may have been due to racial differences in the metabolism of the drug. Patients of African origin tend to have more cytochrome P2B6 (CYP2B6) G516T and CYP2B6 T516T genotypes than their white counterparts and are regarded as poor metabolizers of efavirenz [12, 13]. People who are homozygous for the CYP2B6 516T/T genotype, which is associated with poor efavirenz clearance, are more at risk of efavirenz-induced seizure disorder. The half-life of efavirenz is 40–55 h; in addition, efavirenz is highly protein bound and may be associated with increased adverse effects, including CNS toxicity, especially when taken with food because of increased absorption [14]. The mechanism of efavirenz-induced seizure disorder is unknown; however, it may be a direct epileptogenic effect, especially at high doses or with poor drug clearance and drug-drug interaction [6]. The limitations of our present case are our

inability to determine the patient's cytochrome P450 genotype and that his blood calcium and magnesium levels were not measured.

### Conclusions

This report presents information regarding the occurrence of complex partial seizures in patients receiving efavirenz treatment. It also demonstrably posits that replacing the culpable antiretroviral drug with a non-efavirenz-based regimen can be extremely effective.

### Consent

Written informed consent was obtained from the patient for publication of this case report and any accompanying images. A copy of the written consent is available for review by the Editor-in-Chief of this journal.

### Abbreviations

CD4: cluster of differentiation 4; CNS: central nervous system; CYP2B6: cytochrome P2B6; HAART: highly active antiretroviral therapy.

### Competing interests

The authors declare that they have no competing interests.

**Authors' contributions**

NYS developed the concept of the report and wrote the manuscript. VO cowrote the manuscript and collaborated in the analysis of efavirenz serum levels. GO cowrote the manuscript and interpreted the electroencephalogram. PA developed the concept of the report and reviewed the manuscript. OA developed the concept of the report and reviewed the manuscript. All authors read and approved the final manuscript.

**Acknowledgements**

This work was funded in part by the U.S. Department of Health and Human Services, Health Resources and Services Administration (U51HA02522), and the Centers for Disease Control and Prevention through the AIDS Prevention Initiative in Nigeria (PS 001058). The contents are solely the responsibility of the authors and do not represent the official views of the funding institutions.

**Author details**

<sup>1</sup>Jos University Teaching Hospital, Jos, Plateau State, Nigeria. <sup>2</sup>University of Jos, Jos, Plateau State, Nigeria.

Received: 16 September 2015 Accepted: 18 March 2016

Published online: 13 April 2016

**References**

1. WHO, UNAIDS, UNICEF, Towards universal access: Scaling up priority HIV/AIDS interventions in the health sector. Progress Report 2009. 2010. ISBN 978 92 4 159539 1.
2. Lederman MM, Connick E, Landay A, et al. Immunologic responses associated with 12 weeks of combination antiretroviral therapy consisting of zidovudine, lamivudine, and ritonavir: results of AIDS Clinical Trials Group Protocol 315. *J Infect Dis.* 1998;178:70–9.
3. Autran B, Carcelain G, Li TS, et al. Positive effects of combined antiretroviral therapy on CD4<sup>+</sup> T cell homeostasis and function in advanced HIV disease. *Science.* 1997;277:112–6.
4. Mhaskar R, Alandikar V, Emmanuel P, et al. Adherence to antiretroviral therapy in India: a systematic review and meta-analysis. *Indian J Community Med.* 2013;38(2):74–82.
5. Li H, Wang Z, Cui WG, et al. Study on adherence and interrelated factors of acquired immunodeficiency syndrome patients receiving antiretroviral treatment [in Chinese]. *Zhonghua Liu Xing Bing Xue Za Zhi.* 2005;26(7):507–10.
6. Gutiérrez F, Navarro A, Padilla S, et al. Prediction of neuropsychiatric adverse events associated with long-term efavirenz therapy, using plasma drug level monitoring. *Clin Infect Dis.* 2005;41(11):1648–53.
7. Kenedi CA, Goforth HW. A systematic review of the psychiatric side-effects of efavirenz. *AIDS Behav.* 2011;15(8):1803–18.
8. Strehlau R, Martens L, Coovadia A, et al. Absence seizures associated with efavirenz initiation. *Pediatr Infect Dis J.* 2011;30(11):1001–3.
9. Nijhawan AE, Zachary KC, Kwara A, et al. Status epilepticus resulting from severe efavirenz toxicity in an HIV-infected patient. *AIDS Read.* 2008;18:386–8.
10. Mukonzo JK, Okwera A, Nakasujja N, et al. Influence of efavirenz pharmacokinetics and pharmacogenetics on neuropsychological disorders in Ugandan HIV-positive patients with or without tuberculosis: a prospective cohort study. *BMC Infect Dis.* 2013;13:261. doi:10.1186/1471-2334-13-261.
11. Hirt D, Urien S, Olivier M, et al. Is the recommended dose of efavirenz optimal in young West African human immunodeficiency virus-infected children? *Antimicrob Agents Chemother.* 2009;53:4407–13.
12. Marzolini C, Telenti A, Decosterd LA, et al. Efavirenz plasma levels can predict treatment failure and central nervous system side effects in HIV-1-infected patients. *AIDS.* 2001;15:71–5.
13. van Luin M, Bannister WP, Mocroft A, et al. Absence of a relation between efavirenz plasma concentrations and toxicity-driven efavirenz discontinuations in the EuroSIDA study. *Antivir Ther.* 2009;14(1):75–83.
14. Almond LM, Hoggard PG, Edirisinghe D, Khoo SH, Back DJ. Intracellular and plasma pharmacokinetics of efavirenz in HIV-infected individuals. *J Antimicrob Chemother.* 2005;56:738–44. doi:10.1093/jac/dki308.

Submit your next manuscript to BioMed Central and we will help you at every step:

- We accept pre-submission inquiries
- Our selector tool helps you to find the most relevant journal
- We provide round the clock customer support
- Convenient online submission
- Thorough peer review
- Inclusion in PubMed and all major indexing services
- Maximum visibility for your research

Submit your manuscript at  
www.biomedcentral.com/submit

