



Molecular imaging to support cancer immunotherapy

Pim P van de Donk ¹, Sjoukje F Oosting,¹ Daan G Knapen,¹
Anthonie J van der Wekken,² Adrienne H Brouwers,³
Marjolijn N Lub-de Hooge ^{3,4}, Derk-Jan A de Groot,¹ Elisabeth GE de Vries¹

To cite: van de Donk PP, Oosting SF, Knapen DG, *et al.* Molecular imaging to support cancer immunotherapy. *Journal for ImmunoTherapy of Cancer* 2022;**10**:e004949. doi:10.1136/jitc-2022-004949

Accepted 08 July 2022



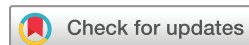

© Author(s) (or their employer(s)) 2022. Re-use permitted under CC BY-NC. No commercial re-use. See rights and permissions. Published by BMJ.

¹Department of Medical Oncology, University Medical Center Groningen, University of Groningen, Groningen, The Netherlands

²Department of Pulmonary Medicine, University Medical Center Groningen, University of Groningen, Groningen, The Netherlands

³Department of Nuclear Medicine and Molecular Imaging, University Medical Center Groningen, University of Groningen, Groningen, The Netherlands

⁴Department of Clinical Pharmacy and Pharmacology, University Medical Center Groningen, University of Groningen, Groningen, The Netherlands

Correspondence to

Dr Elisabeth GE de Vries;
e.g.e.de.vries@umcg.nl

ABSTRACT

The advent of immune checkpoint inhibitors has reinvigorated the field of immuno-oncology. These monoclonal antibody-based therapies allow the immune system to recognize and eliminate malignant cells. This has resulted in improved survival of patients across several tumor types. However, not all patients respond to immunotherapy therefore predictive biomarkers are important. There are only a few Food and Drug Administration-approved biomarkers to select patients for immunotherapy. These biomarkers do not consider the heterogeneity of tumor characteristics across lesions within a patient. New molecular imaging tracers allow for whole-body visualization with positron emission tomography (PET) of tumor and immune cell characteristics, and drug distribution, which might guide treatment decision making. Here, we summarize recent developments in molecular imaging of immune checkpoint molecules, such as PD-L1, PD-1, CTLA-4, and LAG-3. We discuss several molecular imaging approaches of immune cell subsets and briefly summarize the role of FDG-PET for evaluating cancer immunotherapy. The main focus is on developments in clinical molecular imaging studies, next to preclinical studies of interest given their potential translation to the clinic.

INTRODUCTION

The immune system has long been recognized to play a vital role in eliminating malignant cells.¹ The first immunotherapy for cancer dates back to the 19th century with the work of William B. Coley, using bacterial toxins.^{2,3} Since then, several major developments have occurred. The most impactful discovery has been antibodies targeting the immune checkpoints. These immune checkpoint molecules maintain immunological tolerance and avoid autoimmunity under physiological circumstances. Tumors misuse this mechanism to dampen the antitumor immune response. Targeting immune checkpoints allows the immune system to recognize and eliminate the malignant cells. A decade ago, the first immune checkpoint inhibitor (ICI), ipilimumab, was approved to treat metastatic melanoma. This cytotoxic T-lymphocyte-associated antigen 4 (CTLA-4) targeting monoclonal

antibody demonstrated impressive, durable responses in a subset of treated patients. Afterward, eight other ICIs were approved. Most of them target either programmed cell death 1 (PD-1) or programmed death-ligand 1 (PD-L1) (REF 4). However, more recently, the lymphocyte-activation gene 3 (LAG-3) targeting antibody relatlimab was approved by the European Medicines Agency (EMA) and the T cell immunoreceptor with Ig and ITIM domains (TIGIT) targeting antibody tiragolumab received a breakthrough therapy designation from the United States Food and Drug Administration.^{4,5}

Still, many patients do not respond to ICI therapy.⁶ Only a few biomarkers are approved to select patients for ICI therapy. PD-L1 immunohistochemistry (IHC), IHC for mismatch repair (MMR) proteins, PCR-based assays for microsatellite instability, and whole-exome sequencing for tumor mutational burden are currently used for several indications.^{7–9} However, these biomarkers are far from perfect as they do not consistently predict treatment outcomes. Additionally, these assays are performed on tumor tissue samples. The tumor can adapt to the host's immune system and treatment effects. Therefore, previously collected tumor tissue may not accurately reflect the current tumor status. Obtaining new tissue would require an invasive procedure which is not always possible. Moreover, existing approaches do not consider the heterogeneity of tumor characteristics across lesions within a patient. Multiple tumor subclones can be present in one patient and be responsible for resistance to therapy or result in oligo progression of disease.^{10,11}

New molecular imaging tracers are emerging to address this issue. In the past few years, single photon-emission CT (SPECT) and several new positron emission tomography (PET) tracers have been developed to visualize components of the immune system.

These new tracers might allow non-invasive whole-body assessment of immunotherapeutic drug biodistribution, immune checkpoints, and immune cell populations. Moreover, these techniques would permit serial evaluation of the dynamic tumor microenvironment. In this review, we will summarize recent developments and future opportunities for molecular imaging for ICI therapy.

MOLECULAR IMAGING OF IMMUNE CHECKPOINTS

The molecular imaging tracers discussed in this review can be roughly divided into two main groups, being antibody (fragment)-based tracers and a group of smaller molecules, such as adnectins, peptides and small molecule-based tracers. Each of these two approaches has its distinct advantages and disadvantages.

Intact IgG monoclonal antibodies are relatively large proteins of around 150 kDa. Therefore, PET imaging with antibody-based PET tracers is generally performed several days after tracer injection to allow sufficient tracer accumulation at the target site. These antibodies are labeled with radioisotopes with long physical half-lives, such as zirconium-89 (^{89}Zr) or copper-64 (^{64}Cu), to accommodate this imaging schedule. Additionally, the ICIs that are currently approved are all antibodies. Radiolabeling those antibodies provides insight into their biodistribution.

The group of smaller molecules are usually labeled with radioisotopes with a short half-life, such as fluorine-18 (^{18}F) or gallium-68 (^{68}Ga). The small size is thought to result in better tissue penetration and might allow for earlier scanning after tracer injection. Given the smaller size, the clearance is also faster than that of monoclonal antibodies. There are currently no head-to-head comparison studies available.

PD-L1 imaging

PD-L1 is involved in maintaining immunological tolerance and preventing autoimmunity. PD-L1 is commonly expressed by immune cells, such as T-cells and dendritic cells, and non-lymphoid parenchymal tissue cells and tumor cells.¹² To date, multiple different PD-L1 targeting molecular imaging tracers have been evaluated in small clinical trials.

The three approved therapeutic anti-PD-L1 antibodies: atezolizumab, durvalumab, and avelumab have been radiolabeled and are being evaluated for PET imaging in patients.^{13–15} The first-in-human PD-L1 PET imaging study was performed with [^{89}Zr]Zr-atezolizumab in 22 patients with metastatic non-small-cell lung cancer (NSCLC), bladder cancer, and triple-negative breast cancer. They were imaged before starting atezolizumab treatment.¹³ The total tracer dose of 10 mg protein, 2 mg labeled [^{89}Zr]Zr-atezolizumab with 8 mg of unlabeled atezolizumab, was optimal for PET imaging. This study demonstrated tracer uptake in lymphoid tissues such as the spleen, tonsils, healthy lymph nodes, and bone marrow. Furthermore, [^{89}Zr]Zr-atezolizumab uptake in tumor lesions correlated with tumor response to therapy, progression-free survival,

and overall survival. PD-L1 IHC on a fresh tumor biopsy did not predict tumor response.¹³

Two studies have since been published using [^{89}Zr]Zr-durvalumab. The first evaluated [^{89}Zr]Zr-durvalumab PET in 13 patients with NSCLC at two imaging time points. Here patients received 2 mg total protein dose of [^{89}Zr]Zr-durvalumab before ICI therapy and a second tracer administration on the same day as the first 750 mg therapeutic durvalumab dose. This resulted in a twofold higher blood pool activity than in the first PET series. Tracer uptake in tumor lesions, spleen, bone marrow, and liver was lower than during the first PET series, indicating some degree of saturation. Day 5, after tracer injection, was optimal for image acquisition. The tracer biodistribution was similar to that of [^{89}Zr]Zr-atezolizumab. Tracer uptake in tumor lesions of responders was higher than in patients with progressive disease but lacked statistical significance.¹⁵ [^{89}Zr]Zr-durvalumab PET was also performed in 33 patients with metastatic head and neck squamous cell carcinoma.¹⁶ The patients were imaged before durvalumab treatment. Three tracer protein doses were evaluated: 2 mg, 10 mg, and 50 mg. Ten mg resulted in the highest tumor-to-blood ratio, and PET imaging was performed on day 5 after tracer injection. [^{89}Zr]Zr-durvalumab tumor uptake, expressed as standardized uptake value (SUV_{peak}), did not correlate with response to therapy or PD-L1 IHC.

Lastly, PD-L1 PET imaging was performed in patients with a zirconium-89 labeled investigational anti-PD-L1 antibody, [^{89}Zr]Zr-CX-072.¹⁷ It is engineered to be activated by tumor proteases that remove a masking peptide to allow tumor-specific PD-L1 binding.¹⁸ This study aimed to analyze whether this antibody modification would influence the biodistribution pattern. Eight patients were scanned, three received the optimal tracer dose level of 10 mg. Tracer uptake in tumor lesions was highest on day 7 after tracer injection. Tracer biodistribution demonstrated the highest uptake in spleen, liver, and tumor lesions, and in four patients, uptake was observed in tonsils and lymph nodes. Uptake in healthy tissues, like the spleen, was lower (SUV_{mean} : 8.6) than those reported for [^{89}Zr]Zr-atezolizumab and [^{89}Zr]Zr-durvalumab (SUV_{mean} : ~15), most likely due to its antibody design.

Adnectin and peptide-based PET tracers have also been evaluated for PD-L1 PET imaging. The first tracer evaluated in humans was [^{18}F]BMS-986192, a fluorine-18 labeled anti-PD-L1 adnectin.¹⁹ Image acquisition followed 1 hour after tracer injection. The biodistribution demonstrated high uptake in lymphoid tissues, such as the spleen (SUV_{mean} : 15.7±4.0) and bone marrow (SUV_{mean} : 3.2±1.0). Within and between the 13 patients included, there was heterogeneous tumor uptake. [^{18}F]BMS-986192 uptake was also seen in brain metastases.^{19, 20} Tracer uptake correlated with PD-L1 IHC in 13 fresh tumor biopsies but not with response to nivolumab treatment.

The second tracer is gallium-68 labeled WL12, a high-affinity PD-L1-binding small peptide.²¹ In nine patients with NSCLC, image acquisition was performed 1 hour

after tracer injection. Biodistribution demonstrated high uptake in the liver, small intestine, spleen, and kidneys. Tracer uptake in tumor lesions (SUV_{peak}) correlated with PD-L1 IHC staining of 9 tumor biopsies. Treatment response was assessed in only three patients. Therefore, no definitive conclusions can be made regarding tracer uptake in tumor lesions and treatment response.

PD-1 imaging

PD-1 is the receptor for PD-L1 and PD-L2 and is mainly expressed by activated T-cells, regulatory T-cells (T_{regs}), natural-killer T cells, B cells, and monocytes.²² Two of the four approved anti-PD-1 antibodies, namely pembrolizumab and nivolumab, have been radiolabeled and evaluated in patients. A study was performed in 13 patients with NSCLC using 2 mg [^{89}Zr]Zr-nivolumab.¹⁹ Patients were imaged before and during nivolumab treatment. However, only tracer uptake in tumor lesions from the PET scan before treatment is reported. [^{89}Zr]Zr-nivolumab uptake in tumor lesions correlated with PD-1 IHC staining, and tracer uptake was higher in responding lesions, defined as a 30% or more reduction in size compared with baseline. Tumor response to therapy at a patient level, according to the RECIST criteria, was not reported. Biodistribution data revealed the highest uptake (SUV_{mean}) in the spleen (5.8 ± 0.7), liver (4.8 ± 2.2), kidneys (2.8 ± 0.7), and bone marrow (2.5 ± 0.7). For the second PET series, where the tracer injection coincided with the first therapeutic dose of nivolumab (3 mg/kg), lower uptake was reported for the spleen and bone marrow, whereas liver and kidney uptake remained similar. This effect is likely due to partial saturation by nivolumab of the PD-1 binding sites.

Two papers evaluated [^{89}Zr]Zr-pembrolizumab for PD-1 PET imaging. These studies reported similar biodistribution compared with [^{89}Zr]Zr-nivolumab, with high uptake in lymphoid tissues. One study included 12 patients with NSCLC who underwent two [^{89}Zr]Zr-pembrolizumab PET scans.²³ The first scan was performed before pembrolizumab treatment, using a tracer dose of 2 mg of [^{89}Zr]Zr-pembrolizumab and imaging 7 days after tracer injection. The second tracer administration was on the day of the first full therapeutic pembrolizumab dose of 200 mg, with a PET scan 7 days later. Tracer uptake in the spleen and tumor lesions was lower with the 200 mg unlabeled predose than the 2 mg [^{89}Zr]Zr-pembrolizumab dose alone, suggesting that some saturation of PD-1 binding sites occurred. Higher tracer uptake was observed in lesions of responders to pembrolizumab treatment, although this difference did not reach significance. The other [^{89}Zr]Zr-pembrolizumab study performed a PET scan in 18 patients with metastatic melanoma or NSCLC before PD-1 antibody treatment.²⁴ Tracer dose-finding was done for 5 and 10 mg total protein doses. The first six patients were scanned on days 2, 4, and 7 after tracer injection. Optimal imaging results were achieved with a total protein dose of 5 mg and PET imaging on day 7. Higher [^{89}Zr]Zr-pembrolizumab tumor uptake correlated with response to anti-PD-1 therapy (figure 1), progression-free

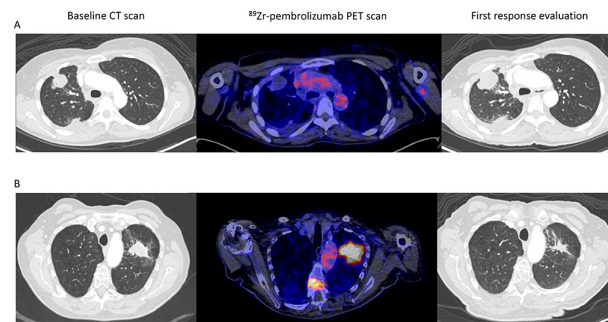

Figure 1 Two examples of [^{89}Zr]Zr-pembrolizumab tumor uptake (scaled 0–8) in patients with metastatic NSCLC and a CT scan before and during PD-1 antibody treatment. (A) On the left, an axial view of the baseline CT scan. In the middle, the [^{89}Zr]Zr-pembrolizumab PET/CT scan before starting treatment shows no uptake in tumor lesions in right lung. On the right, the first CT scan made 40 days on treatment, demonstrating progressive disease. (B) On the left, an axial view of the baseline CT scan before treatment. In the middle, the [^{89}Zr]Zr-pembrolizumab PET/CT scan before starting treatment shows clear uptake in the lung lesion and in a bone metastasis in the spine. On the right, CT scan made 44 days on treatment demonstrating a partial response. NSCLC, non-small-cell lung cancer; PET, positron emission tomography.

survival, and overall survival. Tracer uptake did not differ between NSCLC and melanoma lesions. Biodistribution results are similar to the [^{89}Zr]Zr-nivolumab and [^{89}Zr]Zr-pembrolizumab studies.

CTLA-4 imaging

CTLA-4 is expressed by activated T cells and regulatory T cells. CTLA-4 is upregulated after binding to the T cell receptor to antigen-presenting cells. CTLA-4 competes with the stimulatory molecule CD28 for binding to B7-1 and B7-2 on antigen-presenting cells, resulting in dampening of the immune response. Ipilimumab is currently administered with nivolumab to increase the antitumor efficacy.²⁵ This often also results in more side effects. There is one ongoing CTLA-4 PET imaging trial (NCT03313323), in which [^{89}Zr]Zr-ipilimumab is evaluated patients with melanoma. [^{89}Zr]Zr-ipilimumab PET scans are performed before and after 3 weeks of ipilimumab treatment. A preliminary report about three patients showed high uptake in liver and spleen and uptake in 5 out of 12 tumor lesions.²⁶ In future studies, it could be interesting to see whether tumor uptake of [^{89}Zr]Zr-ipilimumab can identify patients who might benefit from adding ipilimumab to nivolumab.

LAG-3 imaging

LAG-3 is another immune checkpoint that is increasingly being studied for cancer treatment. Fifteen LAG-3 targeting antibodies have been developed, and multiple ongoing trials investigate LAG-3 blockade.²⁷ The LAG-3 antibody relatlimab has been approved in combination with nivolumab to treat patients with melanoma. LAG-3 is an inhibitory receptor, generally found on T-cells, natural-killer cells, B-cells, and dendritic cells.²⁸ The

exact mechanism through which LAG-3 exerts its inhibitory effect has not yet been fully elucidated. However, the intracellular KIEELE motif is considered to play an important role.²⁸ The main target for LAG-3 is major histocompatibility complex II (MHC-II) on antigen-presenting cells. However, several other targets have been identified, such as galectin-3 (Gal-3) and fibrinogen-like protein 1 (FGL1).²⁸ Currently, three clinical PET imaging studies are ongoing evaluating feasibility and safety of LAG-3 PET imaging (NCT04566978, NCT04706715, and NCT03780725). Preliminary results of PET imaging with anti-LAG-3 antibody BI 754111 (^{89}Zr]Zr-BI 754111) in four patients with NSCLC and two with HNSCC progressing on anti-PD-1 treatment were presented.²⁹ The first PET scan, using 4mg protein of ^{89}Zr]Zr-BI 754111, was performed before starting ezabemlimab (anti-PD-1) plus BI 754111 therapy. The second tracer injection coincided with the first therapeutic dose of BI 754111. The first PET series demonstrated uptake in the liver and spleen and heterogeneous tracer uptake in tumor lesions, both within and between patients. The second series showed clear saturating effects of the therapeutic BI 754111 dose of 40 or 600 mg. This study was terminated prematurely by the company. Two ongoing studies use ^{89}Zr -labeled LAG-3 antibody fianlimab (REGN3767) for PET imaging in diffuse large B cell lymphoma and advanced solid tumors.

Other immune checkpoints

Many other immune checkpoint molecules are currently under investigation for potentiating and optimizing ICI treatment regimens. For some of these checkpoints, molecular imaging tracers have already been developed and are currently being evaluated. One of them is TIGIT, which is present on T-cells and NK-cells.³⁰ A gallium-68 labeled peptide targeting TIGIT (^{68}Ga]Ga-GP12) has been evaluated for PET imaging of TIGIT.³¹ PET imaging in a tumor-bearing mouse model revealed optimal tumor-to-muscle ratio 60 min after tracer injection. Pretreatment with excess GP12 reduced the PET signal, whereas pretreatment with an anti-TIGIT monoclonal antibody did not, indicating binding to another epitope. Afterward, first-in-human imaging of TIGIT was performed in two patients with NSCLC receiving 203.5 and 233.1 MBq ^{68}Ga]Ga-GP12. The tracer cleared rapidly from the blood pool, and the optimal imaging time point was 40 min postinjection. The tracer visualized primary and metastatic lesions. An anti-mouse TIGIT antibody PET tracer was also developed. The antibody was labeled with ^{64}Cu] and ^{89}Zr], with superior contrast for ^{89}Zr]. ^{89}Zr]Zr-TIGITmAb detected TIGIT+tumor infiltrating lymphocytes in a melanoma allograft mouse model.³²

T cell immunoglobulin and mucin domain-containing-3 (TIM-3) is another immune checkpoint for which a PET tracer was developed,³³ namely a rat anti-mouse TIM-3-specific monoclonal antibody ^{64}Cu]Cu-NOTA-RMT3-23. ^{64}Cu]Cu-NOTA-RMT3-23 PET visualizes the distribution of TIM-3-positive lymphocytes in melanoma mouse

models. PET signal was restricted mainly to the peritumoral regions.

MOLECULAR IMAGING OF IMMUNE CELLS

T-cells are considered the main effector cells in the antitumor immune response. Therefore, much effort is put into developing PET tracers targeting T-cell lineage markers. Ex vivo labeling of immune cells for imaging is discussed at length elsewhere.³⁴ Several studies have found that T cell infiltration in the tumor is associated with a higher chance of response to ICI therapy.³⁵⁻³⁹ In theory, molecular imaging tracers targeting T-cell subsets could be used to assess the degree of T cell infiltration in all tumor lesions. Additionally, serial PET imaging might serve to detect changes in T-cell densities in the tumor following ICI therapy. As of yet, most knowledge regarding T-cell activation and migration following checkpoint blockade comes from tumor tissue analyses in neoadjuvant studies or studies performing serial biopsies (table 1).^{35 36 40-54} These studies show varying results. Those that report an increase of T-cells in the tumors following ICI therapy sometimes observe this already after one or two treatment cycles. However, most of these studies are relatively small, and their method of assessing T-cell infiltration varies. Multiple studies evaluating neoadjuvant checkpoint blockade only report pathological response rates without specific immunohistochemical staining of T-cells.⁵⁵⁻⁵⁸ These studies provide further, although circumstantial, evidence that the immune response following ICI therapy could take place in a few weeks.

CD8 PET

CD8 +Tcell presence in the tumor before treatment correlates with favorable responses to ICI therapy.³⁵⁻³⁹ Additionally, CD8 +T cells play an essential role in eradicating tumor cells and are thought to be reinvigorated following ICI therapy. Three CD8 targeting PET tracers are being evaluated in several different clinical trials. The first-in-human CD8 PET imaging study used ^{89}Zr]Zr-Df-IAB22M2C (^{89}Zr]Zr-Df-crefmirlimab), a zirconium-89 labeled anti-CD8 minibody.^{59 60} In this phase one study, the biodistribution suggested successful CD8 targeting, with high uptake in the spleen, bone marrow, normal lymph nodes, and uptake in tumor lesions. Work is ongoing to reduce the radioactivity dose,⁶¹ which would further increase its applicability in patient care. The other CD8 PET tracer being evaluated is ^{89}Zr]Zr-Df-88082A, a zirconium-89 labeled one-armed antibody.⁶² A clinical study is ongoing evaluating CD8 PET imaging before and during immunotherapy (NCT04029181). Preliminary results show specific CD8 targeting, with high tracer uptake in the spleen, bone marrow, tonsils, and healthy lymph nodes. Tracer uptake in tumor lesions was variable within and between patients. Tumor uptake was higher in patients with MMR deficient tumors (n=9) than in patients with MMR proficient tumors (n=28).

Table 1 Overview of studies evaluating changes in T-cell infiltration following immune checkpoint inhibitor therapy

Setting	Treatment	Indication	N	Sampling timepoints	Modality of CD8 assessment	Change in T-cell density	Reference
Neoadjuvant	1 cycle pembrolizumab	Melanoma	27	3 weeks	IHC	Increase in CD8 +T cells after therapy	³⁹
Neoadjuvant	1 cycle ipilimumab +2 cycles nivolumab	Colon carcinoma	40	6 weeks	IHC	Higher baseline CD8 expression in dMMR tumors. Expansion of CD8 +T cells for both groups, although more pronounced in dMMR tumors	⁴⁰
Neoadjuvant	2 cycles durvalumab +tremelimumab	Urothelial carcinoma	28	8–10 weeks	Cytometry by time-of-flight	Increase in ICOS +CD4+T cells in tumor lesion of responders (n=5), no change in non-responders. CD8 IHC not reported	⁴¹
Neoadjuvant	1 cycle pembrolizumab	HNSCC	36	13–22 days	RNA sequencing	No changes in CD8 +T cells	⁴²
Neoadjuvant	4 cycles nivolumab or 3 cycles ipilimumab +nivolumab	Melanoma	23	Biopsy week 3–5 and resection after 8–9 weeks	IHC	Increase in CD8 +T cells in on-treatment biopsy for responders	⁴³
Neoadjuvant	3 cycles MEDI6469 (OX40 agonist)	HNSCC	17	8–19 days	Multicolor flow cytometry and multiplex IHC	No change in IHC T cell densities	⁴⁴
Neoadjuvant	1 cycle nivolumab or placebo	Glioblastoma	30	15 days	Multiplex immunofluorescence	No change in IHC T cell densities	⁴⁵
Neoadjuvant	2 cycles durvalumab ±tremelimumab	HNSCC	28	Days 52–72	IHC	No difference in CD8 +T cells in patients with a major pathological response and non-responders	⁴⁶
Neoadjuvant	3 cycles paclitaxel/carboplatin/nivolumab	Non-small cell lung cancer	46	Days 84–91	Multiplex immunofluorescence	Decrease in CD8 +T cell density after treatment	⁴⁷
Neoadjuvant	2 cycles pembrolizumab +IFN α -2b	Melanoma	30	6 weeks	Fluorescence IHC	Expansion of CD8 +T cells and T _{regs} during treatment for the cohort as a whole	⁴⁸
Serial biopsies	CTLA-4 blockade and/ or PD-1 blockade	Melanoma	53	Baseline, early on treatment (2–3 doses), and at progression	IHC	Increase in CD8 +T cells in responders	³⁴
Serial biopsies	Pembrolizumab	Melanoma	46	► Baseline ► 20–60 days ► 80–120 days ► 120 days	IHC	Increase in CD8 T cell density in responders. Stable CD8 numbers in non-responders	⁴⁹

Continued

Table 1 Continued

Setting	Treatment	Indication	N	Sampling timepoints	Modality of CD8 assessment	Change in T-cell density	Reference
Serial biopsies	Pembrolizumab	Melanoma	53	Baseline and on-treatment (median 74 days)	cell single-cell flow cytometry analysis	Increase in T cell frequency. Increase in CD8 +effector memory T cells in responders	⁵⁰
Serial biopsies	Anti-PD1 therapy (not specified)	Melanoma	13	Baseline and early on treatment (14 days)	Multiplex immunofluorescence	Expansion of CD8 +T cells	³⁵
Serial biopsies	Pembrolizumab or nivolumab	Melanoma	23	Baseline and early on-treatment (<2 months)	IHC	Increase of CD68 +macrophages and CD8 + T cells in responders	⁵¹
Serial biopsies	Atezolizumab+bevacizumab	Renal cell cancer	10	Baseline, 15–18 days after bevacizumab and 4–6 weeks after start atezolizumab/bevacizumab.	IHC	No increase in CD8 after atezolizumab/bevacizumab treatment	⁵²
Serial biopsies	Nivolumab with or without ipilimumab	Melanoma	101	Baseline and week 2 or 4 on treatment	RNA sequencing	Increase in CD8 +T cells in responders	⁵³

dMMR, deficient mismatch repair; HNSCC, head and neck squamous cell carcinoma; ICOS, inducible T cell co-stimulator; IFN, interferon; IHC, immunohistochemistry; T_{regs}, regulatory T cells.

Tracer uptake in tumor lesions was associated with CD8 tumor expression stained immunohistochemically, and the autoradiography signal of biopsied lesions. Furthermore, higher tracer uptake in tumor lesions at baseline showed a trend with improved clinical outcomes.⁶³ Serial CD8 PET imaging results for both tracers are not yet available. The third CD8 PET tracer currently being investigated is [⁶⁸Ga]Ga-NODAGA-SNA006 (NCT05126927). [⁶⁸Ga]Ga-NODAGA-SNA006 is a gallium-68 labeled CD8 targeting nanobody. Currently, a phase 1 study is ongoing to evaluate this tracer's safety and imaging characteristics.

CD4 PET

CD4 assists in T-cell activation through interaction with MHC-II on antigen-presenting cells. Several CD4 targeting PET tracers are currently being developed to image immunological processes. To our knowledge, no clinical studies are ongoing evaluating CD4 PET imaging in patients. Preclinical imaging studies have shown specific tracer uptake in lymphoid tissues.^{64–70} With CD4 PET imaging in the context of cancer immunotherapy, it is expected that besides visualizing pro-inflammatory CD4 +T-helper cells, also anti-inflammatory CD4 +T_{regs} will be visualized.

IL-2 imaging

Interleukin-2 (IL-2)-based molecular imaging tracers are another strategy for T-cell imaging. These probes are directed against the high-affinity IL-2 receptor, expressed by T_{regs} and activated effector T-cells. The first study evaluated [^{99m}Tc] labeled IL-2 ([^{99m}Tc]Tc-HYNIC-IL-2) during ICI therapy. Three of the five patients included completed both the baseline and the on-treatment [^{99m}Tc]Tc-HYNIC-IL-2 SPECT scan. Metastatic lesions were visualized, and a positive correlation between tumor lesion size and [^{99m}Tc]Tc-HYNIC-IL-2 uptake was found. Serial imaging during immunotherapy demonstrated increased uptake in some lesions and decreased uptake in others.⁷¹

A study with fluorine-18 labeled IL-2 ([¹⁸F]FB-IL2) was performed in 13 patients with metastatic melanoma. They underwent PET imaging at baseline, and 11 patients also underwent a [¹⁸F]FB-IL2 PET scan during treatment with an ICI. Imaging findings did not correlate with clinical outcomes. Serial [¹⁸F]FB-IL2 PET imaging demonstrated a minor decrease in tracer uptake on-treatment overall, with tracer uptake increasing in some lesions and decreasing in others.⁷²

[¹⁸F]F-AraG PET

Fluorine-18 labeled 9-β-d-arabinofuranosylguanine ([¹⁸F]F-AraG) is being investigated for imaging the immune response in patients with cancer. The guanosine analog [¹⁸F]F-AraG can be phosphorylated by cytoplasmic deoxycytidine kinase and deoxyguanosine kinase in T cells and is afterwards trapped intracellularly.⁷³ This tracer is being evaluated for several indications, such as infection, auto-immune disease, and cancer immunotherapy. Although multiple trials with

this tracer are ongoing, limited clinical data is available. Biodistribution data has been published from six healthy volunteers who underwent an [¹⁸F]F-AraG PET scan, which showed high uptake in the kidneys, liver, bladder, and cervical lymph nodes with low uptake in the brain muscles, and heart.⁷⁴

Granzyme-B PET

A novel approach for PET imaging in immuno-oncology is measuring T-cell activity using granzyme B PET. Granzyme B is a serine-protease released by activated T-cells and NK-cells for eliminating target cells.⁷⁵ Visualization of granzyme might therefore allow early assessment of response to ICI therapy. A major strength of this approach is that it focuses on T-cell activity rather than T-cell presence. Thus, granzyme PET only visualizes proinflammatory processes. Several studies evaluating granzyme B PET for ICI therapy in different mouse models accurately predicted response to ICI therapy.^{76–82} Granzyme B levels were higher in human melanoma tumors responding to ICI therapy.⁷⁸ There is one ongoing clinical trial evaluating granzyme PET with [⁶⁸Ga]Ga-NOTA-hGZP in patients with melanoma and NSCLC treated with pembrolizumab (NCT04169321), two other trials are listed (NCT04721756, NCT05000372), evaluating [¹⁸F]-LY3546117 and [⁶⁸Ga]Ga-grazytracer respectively for granzyme PET imaging, but not yet recruiting.

[¹⁸F]-FDG PET

Fluorine-18 deoxyglucose ([¹⁸F]-FDG)-PET is the most commonly used molecular imaging tracer in oncology. [¹⁸F]-FDG-PET has been well established for staging patients with cancer, including melanoma and NSCLC. [¹⁸F]-FDG-PET is also increasingly studied as a tool for response evaluation during ICI treatment.^{83–89} Although these results show potential for [¹⁸F]-FDG PET, they should be confirmed in adequately powered studies. As of yet, [¹⁸F]-FDG PET serves mainly as a supportive tool for anatomic imaging modalities such as CT and MRI. In a study of 27 patients, [¹⁸F]-FDG PET was able to differentiate viable tumor tissue from residual fibrosis.⁸⁹ Another retrospective study in 104 patients with metastatic melanoma demonstrated that [¹⁸F]-FDG PET 1 year after treatment initiation is better able to assess complete response than anatomical imaging.⁹⁰ Five-year follow-up data were recently published for this cohort showing sustained responses in the majority of patients, especially those with a complete metabolic response on [¹⁸F]-FDG PET.⁹¹ [¹⁸F]-FDG PET is also used for more exploratory analyses such as predicting response to ICI therapy or correlations of tracer uptake in tumor lesions and PD-L1 status.^{92–101} A downside of [¹⁸F]-FDG PET for these exploratory analyses is that glucose metabolism is not tumor-specific. Elevated glucose metabolism can be due to inflammatory processes as well as to metabolic active tumor cells, which complicates these kinds of analyses.



¹⁸F]-FLT PET

Imaging of proliferation, using 3'-deoxy-3'-[¹⁸F]-fluorothymidine ([¹⁸F]-FLT) PET, has also been performed in the context of cancer immunotherapy. After entering the cell, [¹⁸F]-FLT is phosphorylated by thymidine kinase 1 and is subsequently trapped intracellularly. The activity of thymidine kinase 1 is elevated during the S phase of the cell cycle. Therefore, [¹⁸F]-FLT-PET can be used as an indirect measure of cell proliferation. The largest study to date evaluated [¹⁸F]-FLT-PET in 26 patients with advanced NSCLC.¹⁰² [¹⁸F]-FLT-PET scans were performed before, after 2 weeks, and after 6 weeks of anti-PD-1 antibody therapy. In this cohort, changes between the baseline and week 6 [¹⁸F]-FLT-PET scans were able to predict progression of disease with 90.9% accuracy.¹⁰²

FUTURE DIRECTIONS AND CONCLUSIONS

As more immunotherapeutics are making their way into the clinic, the demand for tools to select patients for the right treatment increases. Molecular imaging can provide valuable insight into the interplay between tumors and the immune system. Radiolabeled therapeutic antibodies can visualize the biodistribution of the drug. This might support drug development and show whether the drug reaches its target. Moreover, they can be used to semi-quantitative assess the presence of their target and evaluate the heterogeneity of target expression at different sites of interest. Given the complex mechanisms involved in the immune response, one could foresee that one signal biomarker will not suffice to predict tumor response to ICI. Potentially molecular imaging might well contribute here.

Molecular imaging tracers targeting the PD-1/PD-L1 axis have been most extensively studied to date and have shown potential in discriminating between responders and non-responders. Other immune checkpoints are also being targeted, with multiple new tracers being developed. In the future, these tracers might aid in guiding ICI treatment combinations or even switch to ICI monotherapy in individuals with much higher tracer uptake in tumor lesions.

There are also challenges regarding applying molecular imaging in the setting of cancer immunotherapy. Not all studies demonstrate a correlation between the imaging results and clinical outcomes of the patients. Most studies discussed here are feasibility studies, not adequately powered to evaluate correlations with clinical outcomes. Additionally, there are substantial methodological differences between these studies, making comparison difficult. Future studies should also include a direct comparison to more commonly used biomarkers for immunotherapy to adequately assess the value of these tracers or the potentially improved value when molecular imaging is combined with other biomarkers.

The technology behind molecular imaging is also refining. Total-body PET scanners provide far high sensitivity than previous systems. These new scanners

offer higher image quality, allow for shorter scan times, and require less radioactivity. Reducing radiation exposure is key for patients with durable disease-free survival following ICI therapy and the application of these tracers for other non-cancer indications.

Molecular imaging provides insight for the evaluation of the effects of ICI therapy. However, the studies discussed in this review are of modest size, and therefore, further studies in larger cohorts are warranted to evaluate the impact for patient selection for immunotherapies.

Twitter Elisabeth GE de Vries @VriesElisabeth

Contributors Design: PvdD and EDV. Writing: PvdD. Figure: PvdD. Review and editing: SO, DK, AvdW, AB, ML-dH, D-JAdG and EDV. All authors have read and agreed to the submitted version of the manuscript.

Funding Supported by the Dutch Cancer Society grant POINTING (number 10034).

Competing interests EDV reports an advisory role at Daiichi Sankyo, NSABP, and Sanofi and research funding from Amgen, AstraZeneca, Bayer, Chugai Pharma, Crescendo, CytomX Therapeutics, G1 Therapeutics, Genentech, Nordic Nanovector, Radius Health, Regeneron, Roche, Servier, and Synthon (paid to UMCG). AvdW reports an advisory role at Janssen, Takeda, and Boehringer-Ingelheim (paid to UMCG) and research funding from AstraZeneca, Boehringer-Ingelheim, Pfizer, Roche, and Takeda. ML-dH reports research funding from Merck, Bayer, and Amgen (paid to UMCG). SO reports research funding from Novartis, Pfizer and Celldex Therapeutics (paid to UMCG) and an advisory role at Bristol Myers Squibb (paid to the UMCG).

Patient consent for publication Not applicable.

Ethics approval Not applicable.

Provenance and peer review Commissioned; externally peer reviewed.

Open access This is an open access article distributed in accordance with the Creative Commons Attribution Non Commercial (CC BY-NC 4.0) license, which permits others to distribute, remix, adapt, build upon this work non-commercially, and license their derivative works on different terms, provided the original work is properly cited, appropriate credit is given, any changes made indicated, and the use is non-commercial. See <http://creativecommons.org/licenses/by-nc/4.0/>.

ORCID iDs

Pim P van de Donk <http://orcid.org/0000-0002-0003-525X>

Marjolijn N Lub-de Hooge <http://orcid.org/0000-0002-5390-2791>

REFERENCES

- Hanahan D. Hallmarks of cancer: new dimensions. *Cancer Discov* 2022;12:31–46.
- McCarthy EF. The toxins of William B. Coley and the treatment of bone and soft-tissue sarcomas. *Iowa Orthop J* 2006;26:154–8.
- Wiemann B, Starnes CO. Coley's toxins, tumor necrosis factor and cancer research: a historical perspective. *Pharmacol Ther* 1994;64:529–64.
- Beaver JA, Pazdur R. The wild West of checkpoint inhibitor development. *N Engl J Med* 2022;386:1297–301.
- Twomey JD, Zhang B. Cancer immunotherapy update: FDA-approved checkpoint inhibitors and companion diagnostics. *Aaps J* 2021;23:39.
- Haslam A, Prasad V. Estimation of the percentage of US patients with cancer who are eligible for and respond to checkpoint inhibitor immunotherapy drugs. *JAMA Netw Open* 2019;2:e192535.
- Davis AA, Patel VG. The role of PD-L1 expression as a predictive biomarker: an analysis of all US food and drug administration (FDA) approvals of immune checkpoint inhibitors. *J Immunother Cancer* 2019;7:278.
- Marabelle A, Fakih M, Lopez J, et al. Association of tumour mutational burden with outcomes in patients with advanced solid tumours treated with pembrolizumab: prospective biomarker analysis of the multicohort, open-label, phase 2 KEYNOTE-158 study. *Lancet Oncol* 2020;21:1353–65.
- Marcus L, Lemery SJ, Keegan P, et al. Fda approval summary: pembrolizumab for the treatment of microsatellite instability-high solid tumors. *Clin Cancer Res* 2019;25:3753–8.

- 10 Versluis JM, Hendriks AM, Weppeler AM, *et al.* The role of local therapy in the treatment of solitary melanoma progression on immune checkpoint inhibition: a multicentre retrospective analysis. *Eur J Cancer* 2021;151:72–83.
- 11 Burrell RA, Swanton C. Tumour heterogeneity and the evolution of polyclonal drug resistance. *Mol Oncol* 2014;8:1095–111.
- 12 Keir ME, Liang SC, Guleria I, *et al.* Tissue expression of PD-L1 mediates peripheral T cell tolerance. *J Exp Med* 2006;203:883–95.
- 13 Bensch F, van der Veen EL, Lub-de Hooge MN, *et al.* ⁸⁹Zr-atezolizumab imaging as a non-invasive approach to assess clinical response to PD-L1 blockade in cancer. *Nat Med* 2018;24:1852–8.
- 14 Jagoda EM, Vasalatiy O, Basuli F, *et al.* Immuno-PET imaging of the programmed cell death-1 ligand (PD-L1) using a zirconium-89 labeled therapeutic antibody, avelumab. *Mol Imaging* 2019;18:1536012119829986.
- 15 Smit J, Borm FJ, Niemeijer A-LN, *et al.* Pd-L1 PET/CT imaging with radiolabeled Durvalumab in patients with advanced-stage non-small cell lung cancer. *J Nucl Med* 2022;63:686–693.
- 16 Verhoeff SR, van de Donk PP, Aarntzen EHJG, *et al.* ⁸⁹Zr-DFO-durvalumab PET/CT prior to durvalumab treatment in patients with recurrent or metastatic head and neck cancer. *J Nucl Med* 2022. doi:10.2967/jnumed.121.263470. [Epub ahead of print: 05 May 2022].
- 17 Kist de Ruijter L, Hooiveld-Noeken JS, Giesen D, *et al.* First-In-Human study of the biodistribution and pharmacokinetics of 89Zr-CX-072, a novel Immunopet tracer based on an anti-PD-L1 Probody. *Clin Cancer Res* 2021;27:5325–33.
- 18 Giesen D, Broer LN, Lub-de Hooge MN, *et al.* Probody Therapeutic Design of ⁸⁹Zr-CX-072 Promotes Accumulation in PD-L1-Expressing Tumors Compared to Normal Murine Lymphoid Tissue. *Clin Cancer Res* 2020;26:3999–4009.
- 19 Niemeijer AN, Leung D, Huisman MC, *et al.* Whole body PD-1 and PD-L1 positron emission tomography in patients with non-small-cell lung cancer. *Nat Commun* 2018;9:4664.
- 20 Nienhuis PH, Antunes IF, Glaudemans AWJM, *et al.* ¹⁸F-BMS986192 PET Imaging of PD-L1 in Metastatic Melanoma Patients with Brain Metastases Treated with Immune Checkpoint Inhibitors: A Pilot Study. *J Nucl Med* 2022;63:899–905.
- 21 Zhou X, Jiang J, Yang X, *et al.* First-in-Humans evaluation of a PD-L1-Binding peptide PET radiotracer in non-small cell lung cancer patients. *J Nucl Med* 2022;63:536–42.
- 22 Keir ME, Butte MJ, Freeman GJ, *et al.* Pd-1 and its ligands in tolerance and immunity. *Annu Rev Immunol* 2008;26:677–704.
- 23 Niemeijer A-LN, Oprea-Lager DE, Huisman MC, *et al.* Study of ⁸⁹Zr-Pembrolizumab PET/CT in Patients With Advanced-Stage Non-Small Cell Lung Cancer. *J Nucl Med* 2022;63:362–7.
- 24 Kok IC, Hooiveld JS, van de Donk PP, *et al.* ⁸⁹Zr-pembrolizumab imaging as a non-invasive approach to assess clinical response to PD-1 blockade in cancer. *Ann Oncol* 2022;33:80–8.
- 25 Larkin J, Chiarion-Sileni V, Gonzalez R, *et al.* Five-Year survival with combined nivolumab and ipilimumab in advanced melanoma. *N Engl J Med* 2019;381:1535–46.
- 26 Miedema IH, Zwezerijnen GJ, van Dongen GA. Tumor uptake and biodistribution of 89Zirconium-labeled ipilimumab in patients with metastatic melanoma during ipilimumab treatment. *Clin Cancer Res* 2019;1136.
- 27 Lecocq Q, Keyaerts M, Devoogdt N, *et al.* The next-generation immune checkpoint LAG-3 and its therapeutic potential in oncology: Third time's a charm. *Int J Mol Sci* 2020;22:75.
- 28 Chocarro L, Blanco E, Zuazo M, *et al.* Understanding LAG-3 signaling. *Int J Mol Sci* 2021;22:5282.
- 29 Miedema IH, Zwezerijnen GJ, Thiele A. Tumor uptake of the anti-LAG-3 tracer [⁸⁹Zr]Zr-BI 754111 in HNSCC and NSCLC patients progressing on previous anti-PD-1 treatment. *Eur J Nucl Med Mol Imaging* 2021;48:S301.
- 30 Edwards J, Tasker A, Pires da Silva I, *et al.* Prevalence and cellular distribution of novel immune checkpoint targets across longitudinal specimens in treatment-naïve melanoma patients: implications for clinical trials. *Clin Cancer Res* 2019;25:3247–58.
- 31 Wang X, Zhou M, Chen B, *et al.* Preclinical and exploratory human studies of novel ⁶⁸Ga-labeled D-peptide antagonist for PET imaging of TIGIT expression in cancers. *Eur J Nucl Med Mol Imaging* 2022;49:2584–94.
- 32 Shaffer T, Natarajan A, Gambhir SS. Pet imaging of TIGIT expression on tumor-infiltrating lymphocytes. *Clin Cancer Res* 2021;27:1932–40.
- 33 Wei W, Jiang D, Lee HJ, *et al.* ImmunoPET imaging of Tim-3 in murine melanoma models. *Adv Ther* 2020;3:200018.
- 34 Ponomarev V *et al.* Imaging cellular immunotherapies: from preclinical studies to patients. *J Immunother Cancer* in press. doi:10.1136/jitc-2022-004902
- 35 Chen P-L, Roh W, Reuben A, *et al.* Analysis of immune signatures in longitudinal tumor samples yields insight into biomarkers of response and mechanisms of resistance to immune checkpoint blockade. *Cancer Discov* 2016;6:827–37.
- 36 Edwards J, Wilmott JS, Madore J, *et al.* CD103⁺Tumor-Resident CD8⁺ T Cells Are Associated with Improved Survival in Immunotherapy-Naïve Melanoma Patients and Expand Significantly During Anti-PD-1 Treatment. *Clin Cancer Res* 2018;24:3036–45.
- 37 Ribas A, Comin-Anduix B, Economou JS, *et al.* Intratumoral immune cell infiltrates, FOXP3, and indoleamine 2,3-dioxygenase in patients with melanoma undergoing CTLA4 blockade. *Clin Cancer Res* 2009;15:390–9.
- 38 Wong PF, Wei W, Smithy JW, *et al.* Multiplex quantitative analysis of tumor-infiltrating lymphocytes and immunotherapy outcome in metastatic melanoma. *Clin Cancer Res* 2019;25:2442–9.
- 39 Lee JS, Ruppin E. Multiomics prediction of response rates to therapies to inhibit programmed cell death 1 and programmed cell death 1 ligand 1. *JAMA Oncol* 2019;5:1614–8.
- 40 Huang AC, Orlowski RJ, Xu X, *et al.* A single dose of neoadjuvant PD-1 blockade predicts clinical outcomes in resectable melanoma. *Nat Med* 2019;25:454–61.
- 41 Chalabi M, Fanchi LF, Dijkstra KK, *et al.* Neoadjuvant immunotherapy leads to pathological responses in MMR-proficient and MMR-deficient early-stage colon cancers. *Nat Med* 2020;26:566–76.
- 42 Gao J, Navai N, Alhalabi O, *et al.* Neoadjuvant PD-L1 plus CTLA-4 blockade in patients with cisplatin-ineligible operable high-risk urothelial carcinoma. *Nat Med* 2020;26:1845–51.
- 43 Uppaluri R, Campbell KM, Egloff AM, *et al.* Neoadjuvant and adjuvant pembrolizumab in resectable locally advanced, human papillomavirus-unrelated head and neck cancer: a multicenter, phase II trial. *Clin Cancer Res* 2020;26:5140–52.
- 44 Amaria RN, Reddy SM, Tawbi HA, *et al.* Neoadjuvant immune checkpoint blockade in high-risk resectable melanoma. *Nat Med* 2018;24:1649–54.
- 45 Duhon R, Ballesteros-Merino C, Frye AK, *et al.* Neoadjuvant anti-OX40 (MEDI6469) therapy in patients with head and neck squamous cell carcinoma activates and expands antigen-specific tumor-infiltrating T cells. *Nat Commun* 2021;12:1047.
- 46 Schalper KA, Rodriguez-Ruiz ME, Diez-Valle R, *et al.* Neoadjuvant nivolumab modifies the tumor immune microenvironment in resectable glioblastoma. *Nat Med* 2019;25:470–6.
- 47 Ferrarotto R, Bell D, Rubin ML, *et al.* Impact of Neoadjuvant Durvalumab with or without Tremelimumab on CD8⁺Tumor Lymphocyte Density, Safety, and Efficacy in Patients with Oropharynx Cancer: CIAO Trial Results. *Clin Cancer Res* 2020;26:3211–9.
- 48 Provencio M, Nadal E, Insa A, *et al.* Neoadjuvant chemotherapy and nivolumab in resectable non-small-cell lung cancer (NADIM): an open-label, multicentre, single-arm, phase 2 trial. *Lancet Oncol* 2020;21:1413–22.
- 49 Najjar YG, McCurry D, Lin H, *et al.* Neoadjuvant pembrolizumab and high-dose IFN α -2b in resectable regionally advanced melanoma. *Clin Cancer Res* 2021;27:4195–204.
- 50 Tumeq PC, Harview CL, Yearley JH, *et al.* Pd-1 blockade induces responses by inhibiting adaptive immune resistance. *Nature* 2014;515:568–71.
- 51 Ribas A, Shin DS, Zaretsky J, *et al.* Pd-1 blockade expands intratumoral memory T cells. *Cancer Immunol Res* 2016;4:194–203.
- 52 Vilain RE, Menzies AM, Wilmott JS, *et al.* Dynamic changes in PD-L1 expression and immune infiltrates early during treatment predict response to PD-1 blockade in melanoma. *Clin Cancer Res* 2017;23:5024–33.
- 53 Wallin JJ, Bendell JC, Funke R, *et al.* Atezolizumab in combination with bevacizumab enhances antigen-specific T-cell migration in metastatic renal cell carcinoma. *Nat Commun* 2016;7:12624.
- 54 Grasso CS, Tsoi J, Onyshchenko M, *et al.* Conserved interferon- γ signaling drives clinical response to immune checkpoint blockade therapy in melanoma. *Cancer Cell* 2021;39:122.
- 55 Gao S, Li N, Gao S, *et al.* Neoadjuvant PD-1 inhibitor (Sintilimab) in NSCLC. *J Thorac Oncol* 2020;15:816–26.
- 56 Bott MJ, Yang SC, Park BJ, *et al.* Initial results of pulmonary resection after neoadjuvant nivolumab in patients with resectable non-small cell lung cancer. *J Thorac Cardiovasc Surg* 2019;158:269–76.
- 57 Schoenfeld JD, Hanna GJ, Jo VY, *et al.* Neoadjuvant nivolumab or nivolumab plus ipilimumab in untreated oral cavity squamous cell carcinoma: a phase 2 open-label randomized clinical trial. *JAMA Oncol* 2020;6:1563–70.
- 58 Forde PM, Chaft JE, Pardoll DM. Neoadjuvant PD-1 blockade in resectable lung cancer. *N Engl J Med* 2018;379:e14.

- 59 Farwell MD, Gamache RF, Babazada H, *et al.* CD8-targeted PET Imaging of Tumor Infiltrating T cells in Patients with Cancer: A Phase I First-in-Human Study of ⁸⁹Zr-Df-IAB22M2C, a Radiolabeled anti-CD8 Minibody. *J Nucl Med* 2021;jnumed.121.262485.
- 60 Pandit-Taskar N, Postow MA, Hellmann MD, *et al.* First-in-Humans Imaging with ⁸⁹Zr-Df-IAB22M2C Anti-CD8 Minibody in Patients with Solid Malignancies: Preliminary Pharmacokinetics, Biodistribution, and Lesion Targeting. *J Nucl Med* 2020;61:512–9.
- 61 Korn R, Abbott A, Sunderland J. Dose reduction strategies for optimizing [⁸⁹Zr]Zr-Df-IAB22M2C PET scans using virtual reconstruction (VR) techniques. *Eur J Nucl Med Mol Imaging* 2021;48:EPS-212.
- 62 Gill H, Seipert R, Carroll VM, *et al.* The Production, Quality Control, and Characterization of ZED8, a CD8-Specific ⁸⁹Zr-Labeled Immuno-PET Clinical Imaging Agent. *Aaps J* 2020;22:22.
- 63 de Ruijter LK, van de Donk PP, Hoiveld-Noeken JS, *et al.* Abstract LB037: 89ZED88082A PET imaging to visualize CD8+ T cells in patients with cancer treated with immune checkpoint inhibitor. *Cancer Res* 2021;81:LB037.
- 64 Santangelo PJ, Cicala C, Byrareddy SN, *et al.* Early treatment of SIV+ macaques with an $\alpha_4\beta_7$ mAb alters virus distribution and preserves CD₄⁺ T cells in later stages of infection. *Mucosal Immunol* 2018;11:932–46.
- 65 Freise AC, Zettlitz KA, Salazar FB, *et al.* Immuno-PET in inflammatory bowel disease: imaging CD4-positive T cells in a murine model of colitis. *J Nucl Med* 2018;59:980–5.
- 66 Traenkle B, Kaiser PD, Pezzana S, *et al.* Single-Domain Antibodies for Targeting, Detection, and *In Vivo* Imaging of Human CD4⁺ Cells. *Front Immunol* 2021;12:799910.
- 67 Islam A, Pishesha N, Harmand TJ, *et al.* Converting an Anti-Mouse CD4 Monoclonal Antibody into an scFv Positron Emission Tomography Imaging Agent for Longitudinal Monitoring of CD4⁺ T Cells. *Ji* 2021;207:1468–77.
- 68 Freise AC, Zettlitz KA, Salazar FB, *et al.* ImmunoPET imaging of murine CD4⁺ T cells using anti-CD4 cys-diabody: effects of protein dose on T cell function and imaging. *Mol Imaging Biol* 2017;19:599–609.
- 69 Tavaré R, McCracken MN, Zettlitz KA, *et al.* Immuno-PET of murine T cell reconstitution postadoptive stem cell transplantation using anti-CD4 and anti-CD8 cys-diabodies. *J Nucl Med* 2015;56:1258–64.
- 70 Kristensen LK, Fröhlich C, Christensen C, *et al.* CD4⁺ and CD8a⁺ PET imaging predicts response to novel PD-1 checkpoint inhibitor: studies of Sym021 in syngeneic mouse cancer models. *Theranostics* 2019;9:8221–38.
- 71 Markovic SN, Galli F, Suman VJ, *et al.* Non-Invasive visualization of tumor infiltrating lymphocytes in patients with metastatic melanoma undergoing immune checkpoint inhibitor therapy: a pilot study. *Oncotarget* 2018;9:30268–78.
- 72 van de Donk PP, Wind TT, Hoiveld-Noeken JS, *et al.* Interleukin-2 PET imaging in patients with metastatic melanoma before and during immune checkpoint inhibitor therapy. *Eur J Nucl Med Mol Imaging* 2021;48:4369–76.
- 73 Levi J, Lam T, Goth SR, *et al.* Imaging of activated T cells as an early predictor of immune response to anti-PD-1 therapy. *Cancer Res* 2019;79:3455–65.
- 74 Ronald JA, Kim B-S, Gowrishankar G, *et al.* A PET imaging strategy to visualize activated T cells in acute graft-versus-host disease elicited by allogenic hematopoietic cell transplant. *Cancer Res* 2017;77:2893–902.
- 75 LaSalle T, Austin EE, Rigney G, *et al.* Granzyme B PET imaging of immune-mediated tumor killing as a tool for understanding immunotherapy response. *J Immunother Cancer* 2020;8:e000291.
- 76 Zhao N, Bardine C, Lourenço AL, *et al.* In vivo measurement of granzyme proteolysis from activated immune cells with PET. *ACS Cent Sci* 2021;7:1638–49.
- 77 Capaccione KM, Doubrovin M, Bhatt N, *et al.* Granzyme B PET imaging of the innate immune response. *Molecules* 2020;25:3102.
- 78 Larimer BM, Wehrenberg-Klee E, Dubois F, *et al.* Granzyme B PET imaging as a predictive biomarker of immunotherapy response. *Cancer Res* 2017;77:2318–27.
- 79 Larimer BM, Bloch E, Nesti S, *et al.* The effectiveness of checkpoint inhibitor combinations and administration timing can be measured by granzyme B PET imaging. *Clin Cancer Res* 2019;25:1196–205.
- 80 Goggi JL, Tan YX, Hartimath SV, *et al.* Granzyme B PET imaging of immune checkpoint inhibitor combinations in colon cancer phenotypes. *Mol Imaging Biol* 2020;22:1392–402.
- 81 Goggi JL, Hartimath SV, Xuan TY, *et al.* Granzyme B PET imaging of combined chemotherapy and immune checkpoint inhibitor therapy in colon cancer. *Mol Imaging Biol* 2021;23:714–23.
- 82 Hartimath SV, Ramasamy B, Xuan TY, *et al.* Granzyme B PET imaging in response to in situ vaccine therapy combined with α PD1 in a murine colon cancer model. *Pharmaceutics* 2022;14:150.
- 83 Kaira K, Higuchi T, Naruse I, *et al.* Metabolic activity by ¹⁸F-FDG-PET/CT is predictive of early response after nivolumab in previously treated NSCLC. *Eur J Nucl Med Mol Imaging* 2018;45:56–66.
- 84 Anwar H, Sachpekidis C, Winkler J, *et al.* Absolute number of new lesions on ¹⁸F-FDG PET/CT is more predictive of clinical response than SUV changes in metastatic melanoma patients receiving ipilimumab. *Eur J Nucl Med Mol Imaging* 2018;45:376–83.
- 85 Sachpekidis C, Anwar H, Winkler J, *et al.* The role of interim ¹⁸F-FDG PET/CT in prediction of response to ipilimumab treatment in metastatic melanoma. *Eur J Nucl Med Mol Imaging* 2018;45:1289–96.
- 86 Goldfarb L, Duchemann B, Chouahnia K, *et al.* Monitoring anti-PD-1-based immunotherapy in non-small cell lung cancer with FDG PET: introduction of iPERCIST. *EJNMMI Res* 2019;9:8.
- 87 Castello A, Grizzi F, Qehajaj D, *et al.* ¹⁸F-FDG PET/CT for response assessment in Hodgkin lymphoma undergoing immunotherapy with checkpoint inhibitors. *Leuk Lymphoma* 2019;60:367–75.
- 88 Ito K, Teng R, Schöder H, *et al.* ¹⁸F-FDG PET/CT for Monitoring of Ipilimumab Therapy in Patients with Metastatic Melanoma. *J Nucl Med* 2019;60:335–41.
- 89 Kong BY, Menzies AM, Saunders CAB, *et al.* Residual FDG-PET metabolic activity in metastatic melanoma patients with prolonged response to anti-PD-1 therapy. *Pigment Cell Melanoma Res* 2016;29:572–7.
- 90 Tan AC, Emmett L, Lo S, *et al.* Fdg-Pet response and outcome from anti-PD-1 therapy in metastatic melanoma. *Ann Oncol* 2018;29:2115–20.
- 91 Dimitriou F, Lo SN, Tan AC, *et al.* Fdg-Pet to predict long-term outcome from anti-PD-1 therapy in metastatic melanoma. *Ann Oncol* 2022;33:99–106.
- 92 Lopci E, Toschi L, Grizzi F, *et al.* Correlation of metabolic information on FDG-PET with tissue expression of immune markers in patients with non-small cell lung cancer (NSCLC) who are candidates for upfront surgery. *Eur J Nucl Med Mol Imaging* 2016;43:1954–61.
- 93 Kaira K, Shimizu K, Kitahara S, *et al.* 2-Deoxy-2-[fluorine-18] fluorodeoxyglucose uptake on positron emission tomography is associated with programmed death ligand-1 expression in patients with pulmonary adenocarcinoma. *Eur J Cancer* 2018;101:181–90.
- 94 Takada K, Toyokawa G, Yoneshima Y, *et al.* ¹⁸F-FDG uptake in PET/CT is a potential predictive biomarker of response to anti-PD-1 antibody therapy in non-small cell lung cancer. *Sci Rep* 2019;9:13362.
- 95 Hashimoto K, Kaira K, Yamaguchi O, *et al.* Potential of FDG-PET as prognostic significance after anti-PD-1 antibody against patients with previously treated non-small cell lung cancer. *J Clin Med* 2020;9:725.
- 96 Evangelista L, Cuppari L, Menis J, *et al.* ¹⁸F-Fdg PET/CT in non-small-cell lung cancer patients: a potential predictive biomarker of response to immunotherapy. *Nucl Med Commun* 2019;40:802–7.
- 97 Seban R-D, Mezquita L, Berenbaum A, *et al.* Baseline metabolic tumor burden on FDG PET/CT scans predicts outcome in advanced NSCLC patients treated with immune checkpoint inhibitors. *Eur J Nucl Med Mol Imaging* 2020;47:1147–57.
- 98 Jreige M, Letovanec I, Chaba K, *et al.* ¹⁸F-FDG PET metabolic-to-morphological volume ratio predicts PD-L1 tumour expression and response to PD-1 blockade in non-small-cell lung cancer. *Eur J Nucl Med Mol Imaging* 2019;46:1859–68.
- 99 Grizzi F, Castello A, Lopci E. Is it time to change our vision of tumor metabolism prior to immunotherapy? *Eur J Nucl Med Mol Imaging* 2018;45:1072–5.
- 100 Mu W, Jiang L, Shi Y, *et al.* Non-Invasive measurement of PD-L1 status and prediction of immunotherapy response using deep learning of PET/CT images. *J Immunother Cancer* 2021;9:e002118.
- 101 Ayati N, Sadeghi R, Kiamanesh Z, *et al.* The value of ¹⁸F-FDG PET/CT for predicting or monitoring immunotherapy response in patients with metastatic melanoma: a systematic review and meta-analysis. *Eur J Nucl Med Mol Imaging* 2021;48:428–48.
- 102 Sato M, Umeda Y, Tsujikawa T, *et al.* Predictive value of 3'-deoxy-3'-¹⁸F-fluorothymidine PET in the early response to anti-programmed death-1 therapy in patients with advanced non-small cell lung cancer. *J Immunother Cancer* 2021;9:e003079.