COVID-19-related myocarditis in a 21-year-old female patient

In-Cheol Kim 1, Jin Young Kim2, Hyun Ah Kim 1, and Seongwook Han 1, and

¹Division of Cardiology, Department of Internal Medicine, Cardiovascular Center, Keimyung University Dongsan Hospital, Keimyung University School of Medicine, Daegu, Republic of Korea; ²Department of Radiology, Keimyung University Dongsan Hospital, Keimyung University School of Medicine, Daegu, Republic of Korea; and ³Department of Infectious Disease, Keimyung University Dongsan Hospital, Keimyung University School of Medicine, Daegu, Republic of Korea

* Corresponding author. Division of Cardiology, Cardiovascular Center, Keimyung University Dongsan Hospital, 1035, Dalgubeol-daero, Dalseo-gu, Daegu, Republic of Korea, 42601. Tel: +82 53 258 4629, Fax: +82 53 258 4630, Email: swhan@dsmc.or.kr

A 21-year-old female patient visited our hospital for febrile sensation, coughing, sputum, diarrhoea, and shortness of breath during the coronavirus disease 2019 (COVID-19) outbreak in Daegu, South Korea. Nasopharyngeal swab was positive for COVID-19. Troponin I level was 1.26 ng/mL (<0.3 ng/mL) and NTproBNP was 1929 pg/mL (<125 pg/ mL). The chest radiograph revealed a multifocal consolidation on both lung fields and cardiomegaly (Panel A). Electrocardiography showed nonspecific intraventricular conduction delay and multiple premature ventriccomplexes (Panel Echocardiography showed severe left ventricular (LV) systolic dysfunction (Supplementary material online, Videos S1-S3). A chest computed tomography (CT) revealed a multifocal consolidation and ground-glass

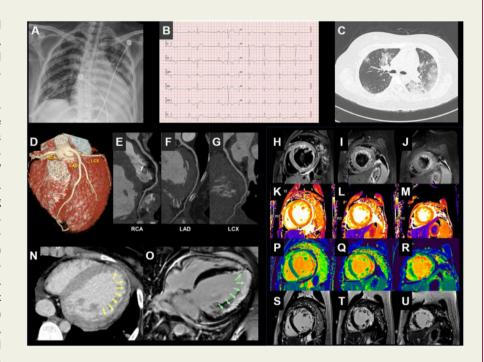

opacification in both lungs in the lower lobe and a peripheral dominant distribution ($Panel\ C$). On the cardiac CT, the coronary arteries were normal ($Panel\ D$ –G), and the myocardium was hypertrophied due to oedema combined with a subendocardial perfusion defect on the lateral left ventricle ($Panel\ N$). Cardiac magnetic resonance imaging (MRI) revealed a diffuse high signal intensity (SI) in the LV myocardium on T2 short tau inversion recovery image ($Panel\ H$ –I; SI ratio of myocardium over skeletal muscle = 2.2), and myocardial wall thickening (LV mass index: 111.3 g/m²), which suggests myocardial wall oedema. On mapping sequence, native T1 ($Pigure\ 1K$ –M); mid-septum, 1431 ms; lateral wall, 1453 ms, reference value \sim 1150 ms) and extracellular volume ($Panels\ P$ –R; mid-septum, 29.7%; lateral wall, 61%; reference value \sim 25%) values were diffusely increased ($Panel\ O$). Extensive transmural late gadolinium enhancement was noted ($Panels\ S$ –U). Myocarditis combined with COVID-19 was confirmed by multimodality imaging.

Supplementary material is available at European Heart Journal online.

Published on behalf of the European Society of Cardiology. All rights reserved. © The Author(s) 2020. For permissions, please email: journals.permissions@oup.com.