



Complete Response With Cetuximab-**Based Treatment of Metastatic Colorectal Cancers: Two Case Reports and Literature Review**

Li Wei^{1†}, Zexiao Lin^{1†}, Sidong Xie^{2†}, Danyun Ruan¹, Wen Jiang³, Yueli Cui³, Sisi Liu³, Tiantian Wang^{1*}, Zhanhong Chen^{1*} and Qu Lin^{1*}

OPEN ACCESS

Edited by:

Giuseppe Palma, G. Pascale National Cancer Institute Foundation (IRCCS), Italy

Reviewed by:

Zhimina Li. Sun Yat-sen University Cancer Center (SYSUCC), China Miaozhen Qiu. Sun Yat-sen University Cancer Center (SYSUCC), China

*Correspondence:

Tiantian Wang wanatt37@mail sysu edu cn Zhanhong Chen chzhanh3@mail.sysu.edu.cn Qu Lin linqu@mail.sysu.edu.cn

[†]These authors have contributed equally to this work

Specialty section:

This article was submitted to Molecular and Cellular Oncology. a section of the iournal Frontiers in Oncology

Received: 20 October 2021 Accepted: 21 January 2022 Published: 16 February 2022

Citation:

Wei L, Lin Z, Xie S, Ruan D, Jiang W, Cui Y, Liu S, Wang T, Chen Z and Lin Q (2022) Complete Response With Cetuximab-Based Treatment of Metastatic Colorectal Cancers: Two Case Reports and Literature Review. Front. Oncol. 12:798515. doi: 10.3389/fonc.2022.798515

¹ Department of Oncology, The Third Affiliated Hospital of Sun Yat-sen University, Guangzhou, China, ² Department of Radiology, The Third Affiliated Hospital of Sun Yat-sen University, Guangzhou, China, ³ Department of Research and Development, Nanjing Geneseeg Technology Inc., Nanjing, China

Metastases typically develop before diagnosis and during the treatment of colorectal cancers, while patients with metastatic colorectal cancers (mCRCs) currently have a poor prognosis. In terms of surgical approaches, adjuvant therapies, and targeted therapies, the treatment of mCRCs has had numerous recent advances. As a targeted agent widely used in mCRCs, cetuximab-based treatment is still under dispute due to its side effects and unstable effect. We present two mCRC cases treated with cetuximab-based therapy, of which two patients achieved complete response and without recurrence for over 22 and 84 months, respectively. To better understand the drug usage, we also reviewed the recent achievements and usage precautions of cetuximab in mCRCs. Present and many previous observations support that cetuximab might be a referred drug in the first-line chemotherapy of mCRCs with wild-type RAS and BRAF and proficient mismatch repair.

Keywords: cetuximab, colorectal cancer, liver metastasis, targeted therapy, complete response

BACKGROUND

Colorectal cancer (CRC) is the development of cancer from the colon or rectum, which has been the third leading cause of cancer-related death in both genders worldwide in 2020 (1). Over 20% of CRC patients have developed metastatic disease at the time of diagnosis, while the liver is the most common site of distant metastases (2). Currently, liver metastasis has become the leading cause of the death of CRC patients, whose 5-year overall survival rate was only ~5% (3). Surgery with adjuvant chemotherapy is the preferred approach for the treatment of CRCs, while targeted therapy is applied when necessary (4).

As epidermal growth factor receptor gene (EGFR) was typically overexpressed in CRCs, anti-EGFR agents, such as cetuximab and panitumumab, were commonly used as adjuvants to CRC chemotherapies (5, 6). Nevertheless, the effect of cetuximab in the first-line chemotherapy of CRCs is still under dispute, even though for patients with wild-type (WT) RAS and BRAF (7-10). We described here two cases of which patients with multiple liver metastatic sigmoid colon cancer and with liver metastasis after the comprehensive treatment of rectal cancer benefitted from cetuximab

1

massively. For better understanding the advantages and limitations of cetuximab-based treatment, related literatures were reviewed in this report as well.

CASE PRESENTATION

Case 1

A 43-year-old man came to our hospital and complained of abdominal pain and constipate lasting for a week in July 2019. Blood test showed a high level of serum carcinoembryonic antigen (CEA) at 45.70 ng/ml and a normal carbohydrate antigen 19-9 (CA19-9) level at 36.73 U/ml. Colonoscopy result indicated a swelling lesion at approximately 55 cm from the anus. Pathogenic biopsy of the lesion suggested that it was a moderately differentiated adenocarcinoma. Computed tomography (CT) and magnetic resonance imaging (MRI) of the abdomen indicated sigmoid colon cancer, which involved the entire intestinal wall and metastasized in the liver and multiple lymph nodes (Figures 1B, C). Besides, targeted next-generation sequencing (NGS) of 425 cancer-related genes with the circulating tumor DNA (ctDNA) from plasma and tumor tissues from related lymph nodes and pelvic nodules revealed the mutation of genes APC c.1450G>T and TP53 c.524G>A at a relatively high mutant allele frequency (1.6%-4.9% and 2.2%-19.1%, respectively) (Figure 1A). Simultaneously, the tumor was proved to be WT RAS and BRAF with proficient mismatch repair

(pMMR). In light of this evidence, the final diagnosis of this patient was metastatic colon cancer at a clinical staging of cT4NxM1a (WT for RAS and BRAF).

The Eastern Cancer Cooperative Group (ECOG) performance status score of this patient was 1, which indicated the feasibility of chemotherapy. According to the National Comprehensive Cancer Network (NCCN) guidelines, the patient was initially treated with folinic acid, 5-fluorouracil and oxaliplatin (FOLFOX) plus cetuximab (six cycles) as the neoadjuvant chemotherapy. Three months later, CT and MRI results indicated the tumor and liver metastases shrank significantly in size, and his serum CEA level decreased to 16.97 ng/ml (Figures 1B-D). Therefore, comprehensive operation was implemented in October 2019, including the laparoscopic-extended resection of the sigmoid colon, the resection of pelvic metastasis, and the artificial ascites ultrasound-guided liver radiofrequency ablation. The postoperative pathological stage of the swelling lesion from sigmoid colon was diagnosed as ypT3N2bM1a. The patient subsequently underwent FOLFOX plus cetuximab (six cycles) and 5-fluorouracil (5Fu) plus cetuximab (seven cycles) as the postoperative chemotherapy consecutively. His serum CEA level dropped to a normal range (<5 ng/ml) from December 2019 (Figure 1D). As oncogenic mutations of APC c.1450G>T and CHD4 c.91C>T were observed from the patient's plasma by a follow-up NGS test in August 2020, the chemotherapy regimen was changed back to FOLFOX plus cetuximab (4 cycles), and the

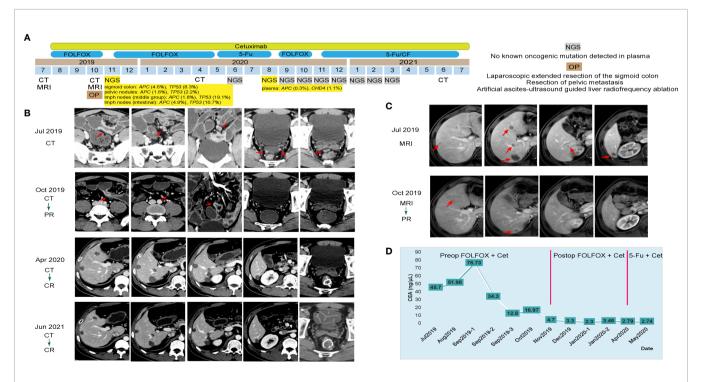

FIGURE 1 | Tumor progression of the patient in case 1. (A) The timeline of diagnosis and treatment. (B) Tumors shrank and disappeared during the course of treatment by computed tomography scans of the patient's abdomen and pelvis; tumors are indicated by red arrows. (C) Tumors shrank and disappeared during the course of treatment by magnetic resonance imaging of the patient's abdomen; tumors are indicated by red arrows. (D) Line chart showing the changes in the levels of carcinoembryonic antigen during the course of treatment.

targeted NGS tests were implemented monthly for the following 7 months (**Figure 1A**). Consequently, no known other oncogenic mutations were detected in the following tests, thus 5Fu/CF (5-fluorouracil and folinic acid) plus cetuximab treatment was started since November 2020 (**Figure 1A**). With continuous 5Fu/CF plus cetuximab treatment (8 cycles in total), his disease maintained complete response (CR), as proved by CT scans in June 2021, and cetuximab monotherapy was started since July 2021 (**Figures 1A, B**).

Case 2

A 56-year-old man went to a hospital due to increased bowel movement and occasional blood stools in December 2013. The initial imaging evaluation with CT indicated rectal cancer with multiple liver and mesangial lymph node metastases. After radical resection in that hospital, his pathogenic biopsy revealed poorly differentiated tubular adenocarcinoma in the rectum (cT3N1M1). NGS-based genetic test of 425 cancer-

related genes revealed multiple oncogenic gene mutation at high frequencies in the patient's rectal tumor tissues (**Table 1**) including *APC* c.3929dupA and *TP53* c.572_574delCTC. Meanwhile, the tumor was proved to be *RAS* and *BRAF* WT and pMMR *via* NGS. Subsequently, the patient received 2 cycles of FOLFOX chemotherapy and radiofrequency ablation twice of liver metastases in 3 months (**Figure 2**). Afterward, he went to our hospital for further examination and recommendations in February 2014. The patient's serum CEA, CA19-9, and cancer antigen 125 (CA125) levels were all normal, but CT images showed multiple nodules in his liver S4 and S4/8, some of which were located around the original ablation site (**Figure 2**). Thus, his final diagnosis was recurrence of rectal cancer and multiple liver metastases after the comprehensive treatments (WT for *RAS* and *BRAF*).

As the patient's ECOG status was 1, he underwent 12 cycles of folinic acid, 5-fluorouracil, and irinotecan (FOLFIRI) plus cetuximab as the second-line chemotherapy. Only mild rash

TABLE 1 | Genetic alternations in the rectal tumor tissues of the patient in case 2.

Genes	Alternations	Coding change	Mutant allele frequency	
APC	p.l1211Dfs*4	c.3929dupA		
AXIN2	p.C9Pfs*9	c.25_29delTGCCT	16.8%	
DICER1	p.R137I	c.410G>T	21.4%	
FBXW7	p.S582L	c.1745C>T	22.1%	
FBXW7	p.E100*	c.298G>T	17.2%	
KMT2B	p.R1477Q	c.4430G>A	31.2%	
LRP1B	p.F2957L	c.8871C>A	22.4%	
TP53	p.P191del	c.572_574delCTC	29.3%	

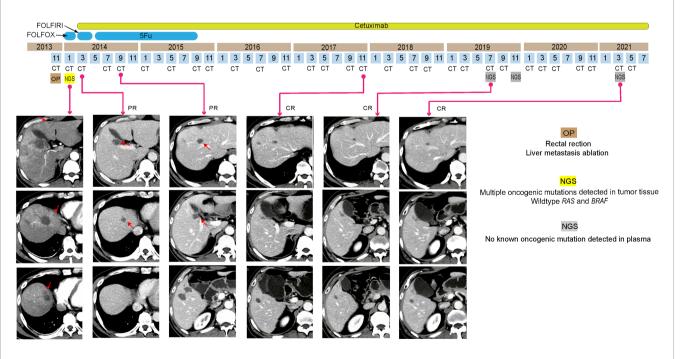

FIGURE 2 | Tumor progression of the patient in case 2. Computed tomography images indicated the shrinkage and disappearance of the hepatic nodules (indicated by red arrows). PR, partial respond; CR, complete respond.

was observed due to the side effect of cetuximab. CT images showed his liver metastases completely disappeared after only 2 months (**Figure 2**). Following 5-fluorouracil (5-Fu) plus cetuximab (12 cycles) and continuous cetuximab monotherapy, no oncogenic mutation was detected in the ctDNA of the patient's plasma by NGS analysis, and no tumor was revealed by CT images from November 2017 to March 2021 (**Figure 2**). Hence, his disease had been CR for over 84 months.

DISCUSSION

Based on the NCCN guidelines, both FOLFOX and FORFIRI are recommended regimens in the first-line chemotherapy of CRCs, while targeted agents, such as bevacizumab and cetuximab, are allowed as additive to these regimens. In the present two cases, cetuximab was used as adjuncts in the neoadjuvant chemotherapy (FOLFOX), first-line chemotherapies (FOLFOX and 5Fu), and second-line chemotherapies (FORFIRI and 5Fu/CF), and a monotherapy drug. During the cetuximab treatment, both primary cancer and liver metastases responded remarkably. Moreover, under continuous cetuximab therapy, metastatic rectal cancer kept CR for an extremely long time (over 7 years) in case 2. Due to the concerns of recurrence and little economic burden, both patients preferred to be treated with cetuximab for the rest of their life.

Cetuximab performed effectively in previous metastatic CRC cases as well, including liver, lung, bone, urinary system, and various lymph node metastases (**Table 2**). Aside from the current chemotherapy regimens, cetuximab could also play critical roles in the regimens of FOLFOXIRI (folinic acid, 5-fluorouracil, oxaliplatin, and irinotecan), ZOL (zoledronic acid), and irinotecan (**Table 2**). In addition, bevacizumab, vascular endothelial growth factor targeted agent in the treatment of CRCs, was proved to be less effective than cetuximab by statistic studies, especially when the tumor developed in the left-sided colon (20–22). However, panitumumab, another recommended anti-EGFR agent for CRCs, could be an alternative to cetuximab, as they effect equivalently (23). In view of the above evidence, cetuximab might be a preferred drug when treating metastatic CRCs.

Despite these achievements, cetuximab along with other anti-EGFR drugs could also bring severe side effects in the CRC treatments, sometimes even life threatening (23). Rash is the most common side effect of cetuximab due to its skin toxicity, which has been observed in over 60% of the related cases (24). Moreover, some rare side effects have also been reported occasionally, such as consciousness lost, interstitial pneumonitis, and subcutaneous abscess (25–27). In our cases, both patients were well tolerated to cetuximab, while only mild rash was observed in case 2.

In the CRC first-line chemotherapy, anti-EGFR monoclonal antibodies have been clinically and statistically confirmed less effective when treating patients with RAS and BRAF mutations (7, 8, 28, 29). However, quite a few studies supported that cetuximab might be effective in KRAS G13D mutation (accounts for approximate 16% of all KRAS mutations) (30, 31). In terms of the microsatellite instability, a recent study implied that cetuximab could even promote disease progression in stage III colon cancer patients with deficient mismatch repairing (5). Thus, the detection of tumor-related genes is necessary prior to the usage of cetuximab, especially for those in mitogen-activated protein kinase (MAPK) signal pathways. Patients in the presented cases were all confirmed WT RAS and BRAF, and pMMR by NGS analysis of both tumors and plasma ctDNA before treatments.

As previous clinical trials generated dramatically contrast outcomes, the effect of cetuximab in the first-line chemotherapy of CRCs is still under controversy. On the one hand, comparative analysis of FOLFIRI with or without cetuximab of mCRC-treatment suggested that cetuximab could reduce the risk of disease progression (32). Moreover, significant improvement was observed in the overall response rates of mCRC treated with FOLFOX plus cetuximab than FOLFOX alone (28). On the other hand, both in North America and Europe, statistical studies of patients with resected stage III colon cancer indicated that there was no improvement of disease-free survival when adding cetuximab to the regimen FOLFOX (9, 33). Besides, addition of cetuximab to chemotherapy and surgery for operable colorectal liver metastases could even result in shorter progression-free survival (10). Therefore, more clinical cases and trials should be conducted for further validations of cetuximabrelated treatment in CRCs, whereas our two cases obviously stand at its positive side.

TABLE 2 | Metastatic colorectal cancer cases benefitted from cetuximab-based treatment.

Reference	Age (y), gender	Distant metastatic site	Cet-based treatment	Response	FUS (m)
Qiu et al. (11)	51, M	Liver	Neo: FOLFOXIRI + cet; 1st: FOLFOX + cet	PR	7
Li et al. (12)	52, M	Liver and lung	3rd: cet + fruquintinib	SD	8
Tokumaru et al. (13)	58, M	Bone	3rd: ZOL + cet	PR	3
Cohen et al. (14)	20, M	Liver	3rd: irinotecan + cet	CR	131
Lu et al. (15)	90, F	Bladder, kidney, and ureter	FOLFIRI + cet without surgery	SD	20
Van et al. (16)	43, F	Liver and lung	1st: FOLFIRI + cet	CR	33
Schoellhammer et al. (17)	68, F	Liver	Neo: FOLFOX + cet	PR	30
Chang and Huang (18)	64, M	Liver, lung, and bone	3rd: FOLFIRI + cet	SD	7
Murono et al. (19)	63, M	Lung and kidney	4th: cet monotherapy	CR	12
Current case 1	43, M	Liver	Neo and 1st: FOLFOX + cet	CR	22
Current case 2	56, M	Liver	2nd: FOLFIRI + cet	CR	86

M, male; F, female; Neo, neoadjuvant chemotherapy; 1st, 2nd, 3rd, and 4th, first-, second-, third-, and fourth-line adjuvant chemotherapy, respectively; Cet, cetuximab; FOLFOXIRI, folinic acid, 5-fluorouracil, oxaliplatin and irinotecan; ZOL, zoledronic acid; PR, partial respond; CR, complete respond; SD, stable disease; FUS, follow-up survival.

Cetuximab-Based Treatment of mCRCs

CONCLUSION

In this report, we described two metastatic CRC cases that benefitted from cetuximab and reviewed its recent success and usage precautions. Data from the present and previous cases indicate both primary and metastatic tumors respond quickly to this anti-EGFR agent, however, only for those with WT RAS and BRAF and pMMR. By-effects after the treatment of cetuximab are varied largely from individuals, which implies the development of predictive biomarkers associated with the sensitivity of cetuximab and other anti-EGFR drugs.

DATA AVAILABILITY STATEMENT

The original contributions presented in the study are included in the article/supplementary material. Further inquiries can be directed to the corresponding authors.

ETHICS STATEMENT

The studies involving human participants were reviewed and approved by Ethical Committee of The Third Affiliated Hospital

REFERENCES

- Sung H, Ferlay J, Siegel RL, Laversanne M, Soerjomataram I, Jemal A, et al. Global Cancer Statistics 2020: Globocan Estimates of Incidence and Mortality Worldwide for 36 Cancers in 185 Countries. CA Cancer J Clin (2021) 71:209– 49. doi: 10.3322/caac.21660
- Reddy TP, Khan U, Burns EA, Abdelrahim M. Chemotherapy Rechallenge in Metastatic Colon Cancer: A Case Report and Literature Review. World J Clin Oncol (2020) 11:959–67. doi: 10.5306/wjco.v11.i11.959
- 3. Zhang MY, Min CC, Fu WW, Liu H, Yin XY, Zhang CP, et al. Early Colon Cancer With Enteropathy-Associated T-Cell Lymphoma Involving the Whole Gastrointestinal Tract: A Case Report. World J Clin cases (2020) 8:5781–9. doi: 10.12998/wicc.v8.i22.5781
- Skelton W, Franke AJ, Iqbal A, George TJ. Comprehensive Literature Review of Randomized Clinical Trials Examining Novel Treatment Advances in Patients With Colon Cancer. J Gastrointest Oncol (2020) 11:790–802. doi: 10.21037/jgo-20-184
- Zaanan A, Shi Q, Taieb J, Alberts SR, Meyers JP, Smyrk TC, et al. Clinical Outcomes in Patients With Colon Cancer With Microsatellite Instability of Sporadic or Familial Origin Treated With Adjuvant Folfox With or Without Cetuximab: A Pooled Analysis of the Petacc8 and N0147 Trials. JCO Precis Oncol (2020) 4:116–27. doi: 10.1200/PO.19.00237
- Yen LC, Uen YH, Wu DC, Lu CY, Yu FJ, Wu IC, et al. Activating Kras Mutations and Overexpression of Epidermal Growth Factor Receptor as Independent Predictors in Metastatic Colorectal Cancer Patients Treated With Cetuximab. Ann Surg (2010) 251:254–60. doi: 10.1097/ SIA.0b013e3181bc9d96
- Lin LI, Chen LL, Wang Y, Meng XY, Liang C, Zhou FX. Efficacy of Cetuximab-Based Chemotherapy in Metastatic Colorectal Cancer According to Ras and Braf Mutation Subgroups: A Meta-Analysis. Mol Clin Oncol (2016) 4:1017–24. doi: 10.3892/mco.2016.836
- 8. Rouyer M, Francois E, Sa Cunha A, Monnereau A, Bignon E, Jove J, et al. Effectiveness of First-Line Cetuximab in Wild-Type Ras Metastatic Colorectal Cancer According to Tumour Braf Mutation Status From the Erebus Cohort. *Br J Clin Pharmacol* (2021) 87:1120–8. doi: 10.1111/bcp.14472
- Taieb J, Tabernero J, Mini E, Subtil F, Folprecht G, Van Laethem JL, et al. Oxaliplatin, Fluorouracil, and Leucovorin With or Without Cetuximab in

of Sun Yat-sen University. The patients/participants provided their written informed consent to participate in this study.

AUTHOR CONTRIBUTIONS

LW, ZL, and SX contributed equally to this report. All authors prepared the manuscript. TW, ZC, and QL designed the clinical treatment for the patients. LW, ZL, and DR were in charge of diagnosis. LW and ZL were in charge of patient care and performed all surgical procedures. All authors contributed to the article and approved the submitted version.

FUNDING

This study was supported by the Natural Science Foundation of Guangdong Province (project number: 2018A0303130282).

ACKNOWLEDGMENTS

We appreciate the patients' approval for sharing their stories and all research staff's efforts in this report.

- Patients With Resected Stage Iii Colon Cancer (Petacc-8): An Open-Label, Randomised Phase 3 Trial. *Lancet Oncol* (2014) 15:862–73. doi: 10.1016/S1470-2045(14)70227-X
- Primrose J, Falk S, Finch-Jones M, Valle J, O'Reilly D, Siriwardena A, et al. Systemic Chemotherapy With or Without Cetuximab in Patients With Resectable Colorectal Liver Metastasis: The New Epoc Randomised Controlled Trial. *Lancet Oncol* (2014) 15:601–11. doi: 10.1016/S1470-2045 (14)70105-6
- Qiu C, Xie S, Cheng N, Lin Q, Shen G, Xiang Z, et al. Case Report: Cetuximab in Combination With Chemotherapy for the Treatment of Multifocal Hepatic Metastases From Colorectal Cancer Guided by Genetic Tests. Front Oncol (2021) 11:612171:612171. doi: 10.3389/fonc.2021.612171
- Li Y, Chen X, Li W, Ye Y, Du X, Sun S, et al. Combination of Anti-Egfr and Anti-Vegf Drugs for the Treatment of Previously Treated Metastatic Colorectal Cancer: A Case Report and Literature Review. Front Oncol (2021) 11:684309:684309. doi: 10.3389/fonc.2021.684309
- Tokumaru Y, Matsuhashi N, Takahashi T, Tanahashi T, Matsui S, Imai H, et al. Efficacy of Combination Therapy With Zoledronic Acid and Cetuximab for Unresectable Rectal Cancer With Bone Metastases: A Case Report. Mol Clin Oncol (2019) 10:571–4. doi: 10.3892/mco.2019.1836
- Cohen R, Sroussi M, Pilati C, Houry S, Laurent-Puig P, Andre T. Unresectable Metastatic Colorectal Cancer Patient Cured With Cetuximab-Based Chemotherapy: A Case Report With New Molecular Insights. *J Gastrointest Oncol* (2018) 9:E23–E7. doi: 10.21037/jgo.2018.05.10
- Lu YM, Chien TM, Lin CH, Chai CY, Huang CN. Epidermal Growth Factor Receptor Inhibitor With Fluorouracil, Leucovorin, and Irinotecan as an Alternative Treatment for Advanced Upper Tract Urothelial Carcinoma: A Case Report. J Med Case Rep (2016) 10:98. doi: 10.1186/s13256-016-0879-6
- 16. Van Bael K, Jansen Y, Seremet T, Engels B, Delvaux G. Neyns B. A Case Report of Long-Term Survival Following Hepatic Arterial Infusion of L-Folinic Acid Modulated 5-Fluorouracil Combined With Intravenous Irinotecan and Cetuximab Followed by Hepatectomy in a Patient With Initially Unresectable Colorectal Liver Metastases. Case Rep Oncol Med (2015) 2015:472037–42. doi: 10.1155/2015/472037
- Schoellhammer HF, Goldner B, Merchant SJ, Kessler J, Fong Y, Gagandeep S.
 Colorectal Liver Metastases: Making the Unresectable Resectable Using

Irreversible Electroporation for Microscopic Positive Margins - A Case Report. BMC Cancer (2015) 15:271–7. doi: 10.1186/s12885-015-1279-9

- Chang PH, Huang JS. Successful Rechallenge of Cetuximab Following Severe Infusion-Related Reactions: A Case Report. Chin J Cancer Res (2014) 26:E10– 2. doi: 10.3978/j.issn.1000-9604.2014.02.02
- Murono K, Kawai K, Kazama S, Tsuno NH, Sunami E, Kitayama J, et al. Colorectal Cancer With Multiple Metachronous Metastasis Achieving Complete Remission 14 Years After Surgical Resection: Report of a Case. Int Surg (2013) 98:49–54. doi: 10.9738/CC172.1
- Stintzing S, Modest DP, Rossius L, Lerch MM, von Weikersthal LF, Decker T, et al. Folfiri Plus Cetuximab Versus Folfiri Plus Bevacizumab for Metastatic Colorectal Cancer (Fire-3): A Post-Hoc Analysis of Tumour Dynamics in the Final Ras Wild-Type Subgroup of This Randomised Open-Label Phase 3 Trial. Lancet Oncol (2016) 17:1426–34. doi: 10.1016/S1470-2045(16)30269-8
- Grassadonia A, Di Marino P, Ficorella C, Cortellini A, Cannita K, Parisi A, et al. Impact of Primary Tumor Location in Patients With Ras Wild-Type Metastatic Colon Cancer Treated With First-Line Chemotherapy Plus Anti-Egfr or Anti-Vegf Monoclonal Antibodies: A Retrospective Multicenter Study. J Cancer (2019) 10:5926–34. doi: 10.7150/jca.34550
- Ottaiano A, De Stefano A, Capozzi M, Nappi A, De Divitiis C, Romano C, et al. First Biologic Drug in the Treatment of Ras Wild-Type Metastatic Colorectal Cancer: Anti-Egfr or Bevacizumab? Results From a Meta-Analysis. Front Pharmacol (2018) 9:441. doi: 10.3389/fphar.2018.00441
- Price TJ, Peeters M, Kim TW, Li J, Cascinu S, Ruff P, et al. Panitumumab Versus Cetuximab in Patients With Chemotherapy-Refractory Wild-Type Kras Exon 2 Metastatic Colorectal Cancer (Aspecct): A Randomised, Multicentre, Open-Label, Non-Inferiority Phase 3 Study. *Lancet Oncol* (2014) 15:569–79. doi: 10.1016/S1470-2045(14)70118-4
- Gurbuz M, Akkus E, Utkan G. Topical Aloe Vera for the Treatment of Cetuximab-Related Acneiform Rash in Colorectal Cancer: A Case Report. J Oncol Pharm Pract (2021) 27:480–4. doi: 10.1177/1078155220937751
- Guerriero C, Ricci F, Paradisi A, Fossati B, Valentini V, Pacelli F, et al. Subcutaneous Abscess as a Side-Effect of Cetuximab Therapy. Eur J Dermatol (2011) 21:277–8. doi: 10.1684/ejd.2010.1231
- Achermann Y, Frauenfelder T, Obrist S, Zaugg K, Corti N. Gunthard HF. A Rare But Severe Pulmonary Side Effect of Cetuximab in Two Patients. BMJ Case Rep (2012) 2012:bcr0320125973. doi: 10.1136/bcr-03-2012-5973
- Fukui T, Suzuki K, Tamaki S, Abe I, Endo Y, Ishikawa H, et al. Temporary Loss of Consciousness During Cetuximab Treatment of a Patient With Metastatic Colon Cancer: A Case Report. Surg Case Rep (2019) 5:145–50. doi: 10.1186/s40792-019-0707-5
- Bokemeyer C, Bondarenko I, Makhson A, Hartmann JT, Aparicio J, de Braud F, et al. Fluorouracil, Leucovorin, and Oxaliplatin With and Without Cetuximab in the First-Line Treatment of Metastatic Colorectal Cancer. J Clin Oncol (2009) 27:663–71. doi: 10.1200/JCO.2008.20.8397

- Kim TW, Peeters M, Thomas A, Gibbs P, Hool K, Zhang J, et al. Impact of Emergent Circulating Tumor DNA Ras Mutation in Panitumumab-Treated Chemoresistant Metastatic Colorectal Cancer. Clin Cancer Res (2018) 24:5602–9. doi: 10.1158/1078-0432.CCR-17-3377
- Osumi H, Shinozaki E, Osako M, Kawazoe Y, Oba M, Misaka T, et al. Cetuximab Treatment for Metastatic Colorectal Cancer With Kras P.G13d Mutations Improves Progression-Free Survival. *Mol Clin Oncol* (2015) 3:1053–7. doi: 10.3892/mco.2015.602
- Zhang H, Yuan L, Liu L, Yan C, Cheng J, Fu Q, et al. Dynamic Alterations of Genome and Transcriptome in Kras G13d Mutant Crc Pdx Model Treated With Cetuximab. BMC Cancer (2020) 20:416–25. doi: 10.1186/s12885-020-06909-v
- Van Cutsem E, Kohne CH, Hitre E, Zaluski J, Chang Chien CR, Makhson A, et al. Cetuximab and Chemotherapy as Initial Treatment for Metastatic Colorectal Cancer. N Engl J Med (2009) 360:1408–17. doi: 10.1056/ NEIMoa0805019
- Alberts SR, Sargent DJ, Nair S, Mahoney MR, Mooney M, Thibodeau SN, et al. Effect of Oxaliplatin, Fluorouracil, and Leucovorin With or Without Cetuximab on Survival Among Patients With Resected Stage Iii Colon Cancer: A Randomized Trial. *JAMA* (2012) 307:1383–93. doi: 10.1001/jama.2012.385

Conflict of Interest: WJ, YC, and SL are employees of Nanjing Geneseeq Technology Inc., China.

The remaining authors declare that the research was conducted in the absence of any commercial or financial relationships that could be construed as a potential conflict of interest

The reviewers MQ and ZL declared a shared parent affiliation with several of the authors LW, ZL, SX, DR, TW, ZC, and QL, to the handling editor at the time of review.

Publisher's Note: All claims expressed in this article are solely those of the authors and do not necessarily represent those of their affiliated organizations, or those of the publisher, the editors and the reviewers. Any product that may be evaluated in this article, or claim that may be made by its manufacturer, is not guaranteed or endorsed by the publisher.

Copyright © 2022 Wei, Lin, Xie, Ruan, Jiang, Cui, Liu, Wang, Chen and Lin. This is an open-access article distributed under the terms of the Creative Commons Attribution License (CC BY). The use, distribution or reproduction in other forums is permitted, provided the original author(s) and the copyright owner(s) are credited and that the original publication in this journal is cited, in accordance with accepted academic practice. No use, distribution or reproduction is permitted which does not comply with these terms.